

# Bone



#### **Bones main functions:**

- **Protection** Bones can serve to protect internal organs, such as the skull protecting the brain or the ribs protecting the heart and lungs.
- **Shape** Bones provide a frame to keep the body supported.
- **Blood production** The marrow, located within the medullary cavity of long bones and interstices of cancellous bone, produces blood cells in a process called haematopoiesis.
- **Mineral storage** Bones act as reserves of minerals important for the body, most notably calcium and phosphorus.
- Fat Storage The yellow bone marrow acts as a storage reserve of fatty acids
- **Movement** Bones, skeletal muscles, tendons, ligaments and joints function together to generate and transfer forces so that individual body parts or the whole body can be manipulated in three-dimensional space. The interaction between bone and muscle is studied in biomechanics.
- **Acid-base balance** Bone buffers the blood against excessive pH changes by absorbing or releasing alkaline salts.
- **Detoxification** Bone tissues can also store heavy metals and other foreign elements, removing them from the blood and reducing their effects on other tissues. These can later be gradually released for excretion.
- Sound transduction Bones are important in the mechanical aspect of hearing.

#### **Bone**

- A rigid form of CT
- Consists of matrix and cells
- Matrix contains:
  - o organic component 35% collagen fibres (95% collagen type I)
  - Inorganic salts 65% #Calcium phosphate (58, 5%) (Hydroxyapatite)
     #Calcium carbonate (6,5%)
     (responsible for hardness and rigidity)

#### 2 types of bone

- spongy (cancellous) (trabecular) (medullary) bone
- compact (dense) (cortical) bone
- Microscopic elements are the same
- Spongy bone consists of bars (trabeculae) which branch and unite to form a meshwork
- Spaces are filled with bone marrow
- Compact bone appears solid but has microscopic spaces
- In long bones the shaft (diaphysis) is compact bone
- And the ends (epiphysis) consists of spongy bone covered with compact bone
- Flat bones consists of 2 plates of compact bone with spongy bone inbetween
- Periosteum covers the bone
- Endosteum lines marrow cavity and spaces
- These 2 layers play a role in the nutrition of bone tissue
- They constantly supply the bone with new osteoblasts for the repair and growth of bone

#### Slide 1







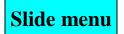





Copyright @ The McGraw-Hill Companies, Inc. Permission required for reproduction or display.



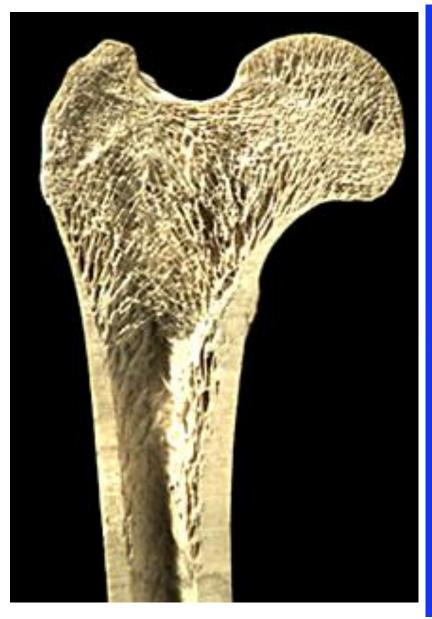

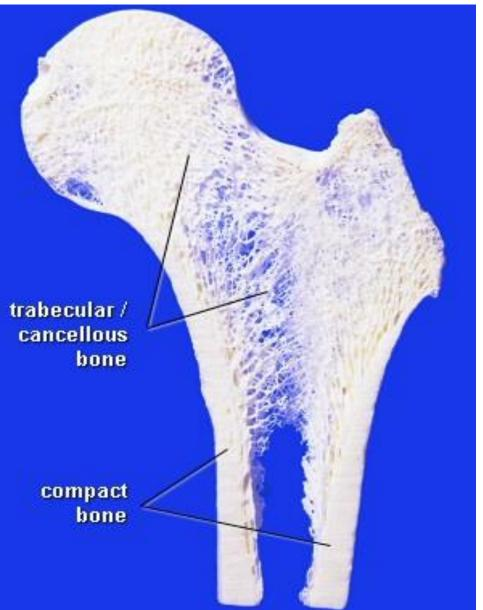

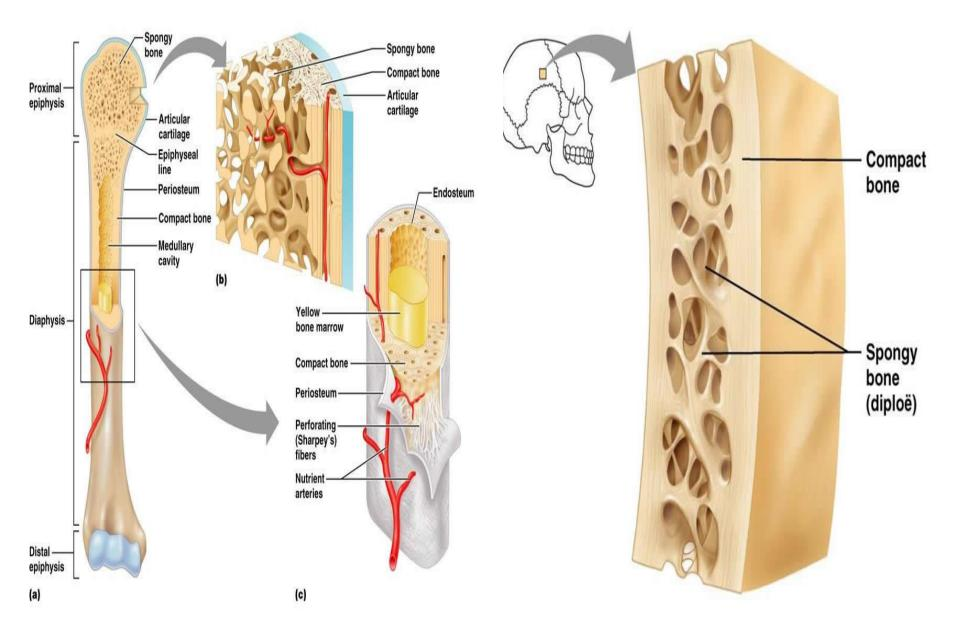

# **Microscopically**

- Bone (cortical and cancellous) all over the body is composed of units called **lamellae** with osteocytes lacunae embedded in between
- In **cortical bone** these lamellae arranged in concentric configuration the **Haversian system** or **osteon** (the basic structural unit )
- An osteon consists of a central Haversian canal
- In which lies vessels nerves and loose CT
- Around the central canal lies rings of lacunae
- A lacuna is a space in the matrix in which lies the osteocyte
- The lacunae are connected through **canaliculi** which radiate from the lacunae
- In the canaliculi are the processes of the osteocytes
- The canaliculi link up with one another and also with the Haversian canal
- The processes communicate with one another in the canaliculi through **gap junctions**
- Between two adjacent rows of lacunae lie the lamellae, 5-7μm thick
- In three dimensions the Haversian systems are cylindrical
- The collagen fibres lie in a spiral in the lamellae
- Perpendicular to the Haversian canals are the **Volkman's canals**
- They link up with the marrow cavity and the Haversian canals
- Some lamellae do not form part of a Haversian system they are the:

Inner circumferential lamellae - around the marrow cavity

Outer circumferential lamellae - underneath the outer surface of the bone
Interstitial lamellae - between the osteons

#### Slide 4





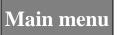

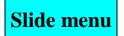





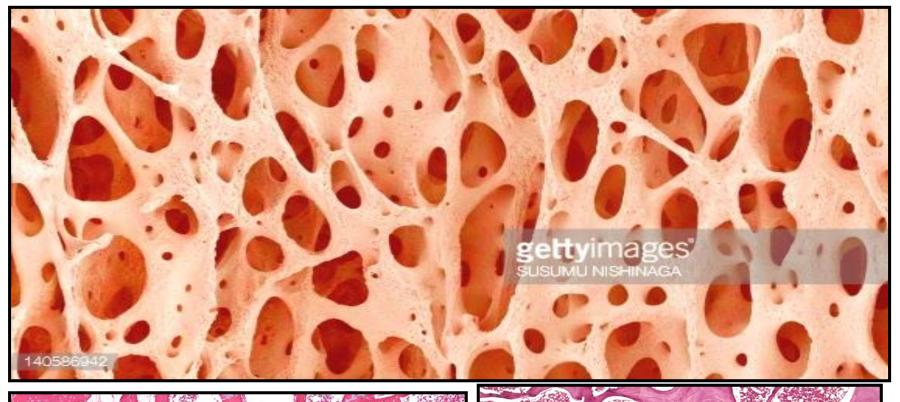

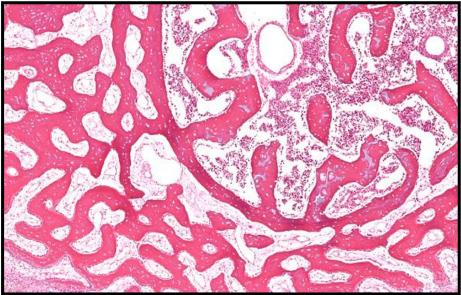

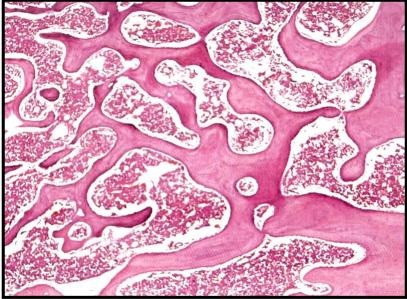

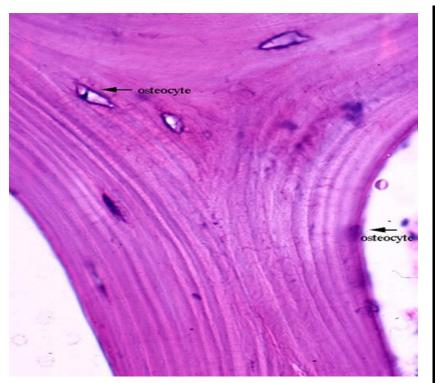

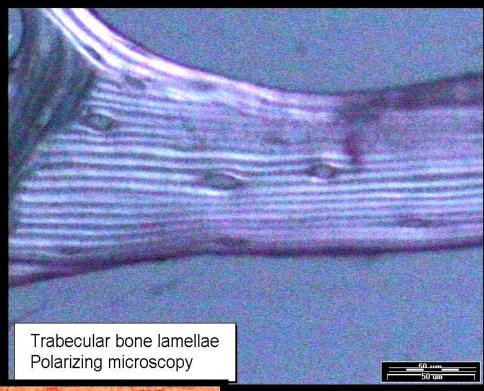

# **Cancellous bone**

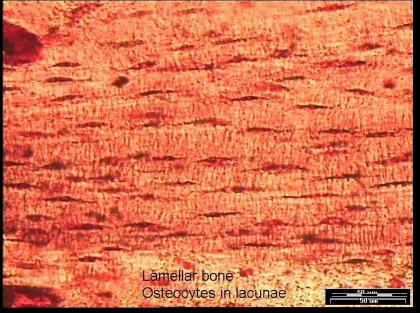

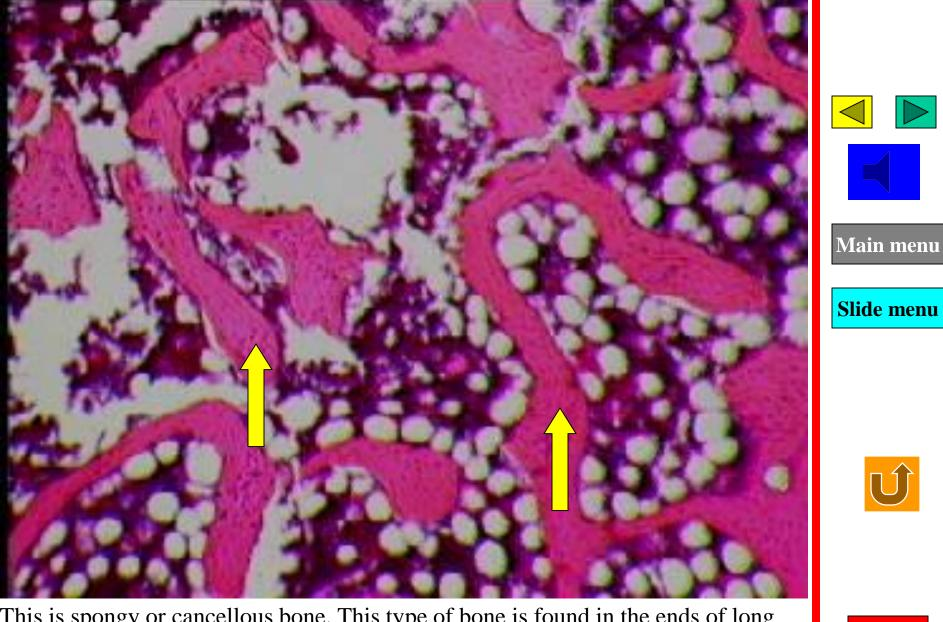

This is spongy or cancellous bone. This type of bone is found in the ends of long bones and between flat bones. The Tindicate trabeculae. The microscopic elements in spongy bone are the same as in compact bone.







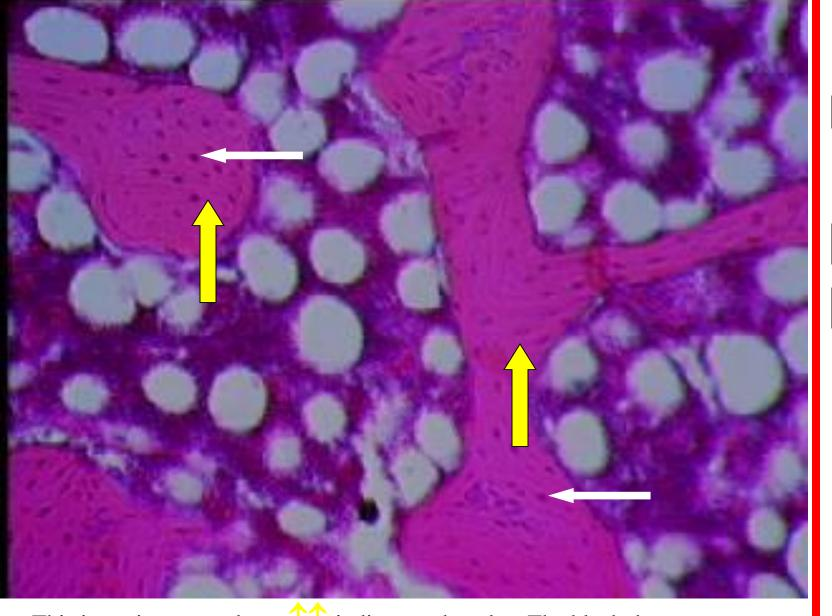

This is again spongy bone indicate trabeculae. The black dots are lacunae.







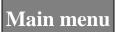

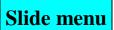





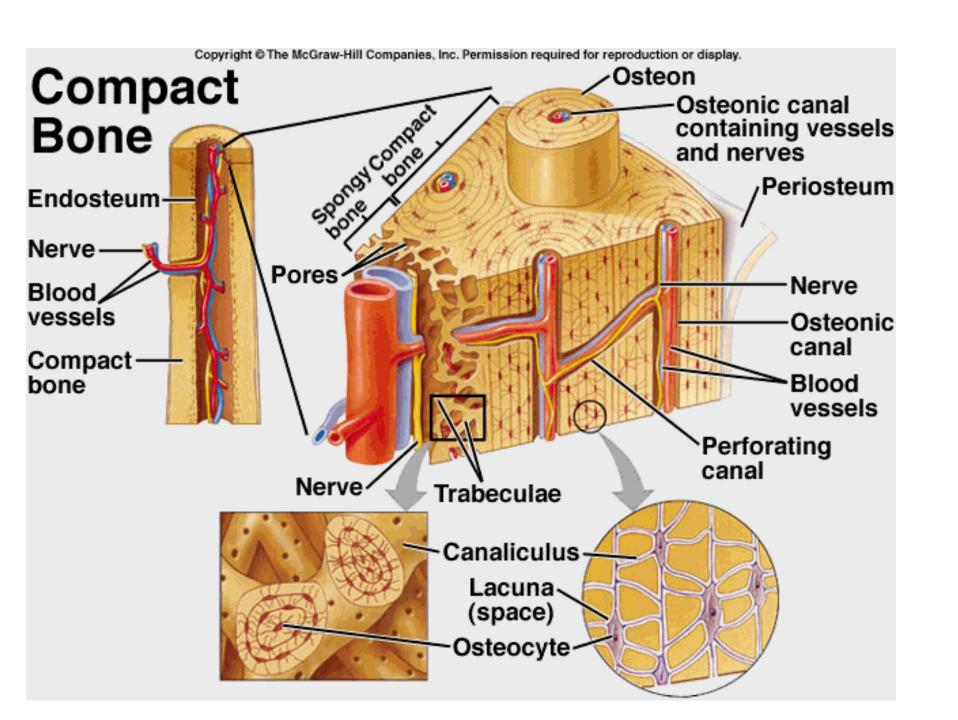

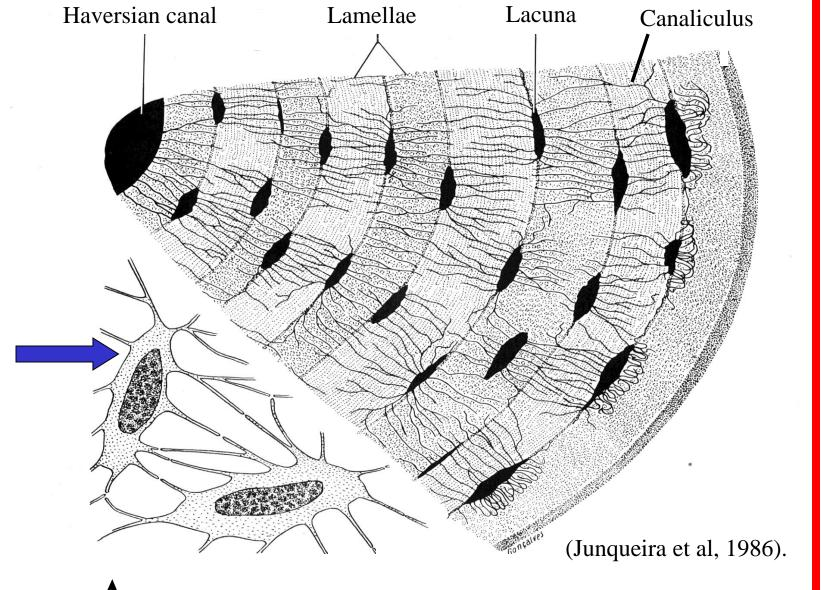

This is at  $\Delta$  section through a haversian system. The different parts of the haversian system has been annotated. The  $\rightarrow$  indicate an osteocyte with it's processes that lie in the canaliculi. Around the osteocyte, in the lacuna is some bone fluid.









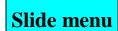





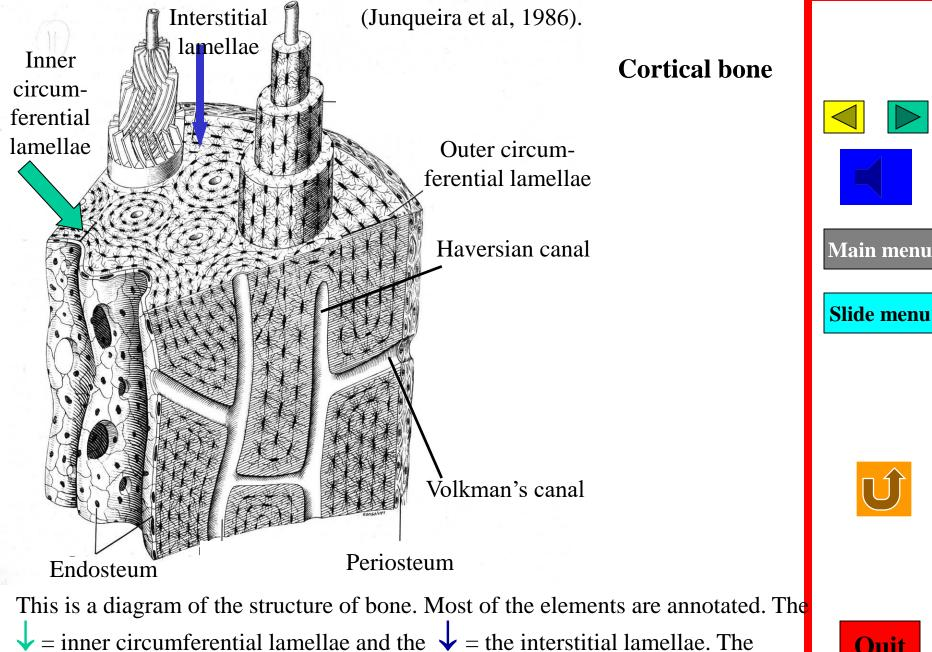

Endosteum lines the Volkman's canals and the Haversian canals and is continuous with the deepest layer of the periosteum.

Quit

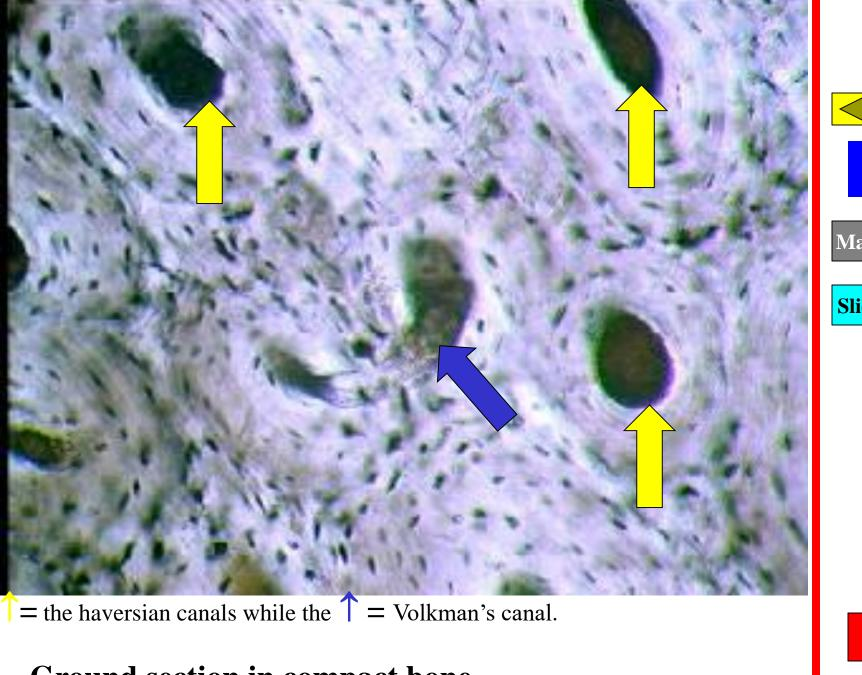

**Ground section in compact bone** 







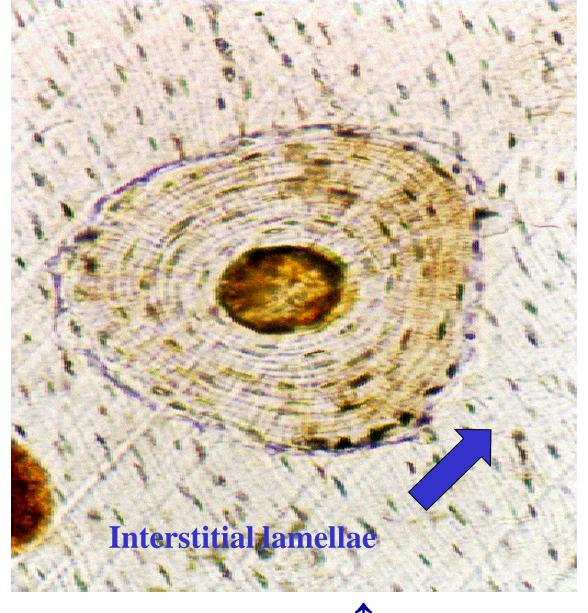

In this slide one can see a haversian system. The  $\uparrow$  = interstitial lamellae that lie around the haversian system.



Slide menu







This is a high powered view of bone. The | =the canaliculi while the | =a lacuna In the lacuna lies an osteocyte with some bone fluid around it while the processes of the osteocyte lie in the canaliculi.









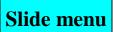





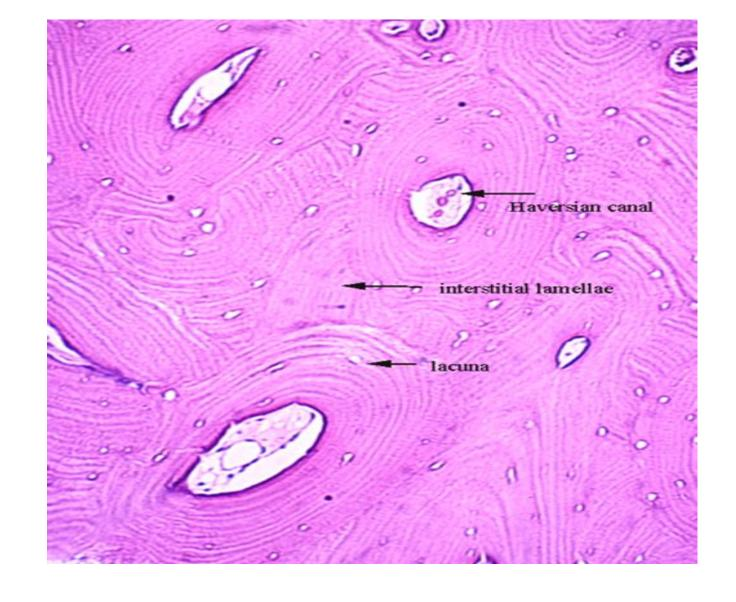

Decalcified section in compact bone

#### Periosteum

- Formed by tough CT, a vascular fibrous sheath covering flat and long bone's shaft (diaphysis) but not the **articulating surfaces**.

#### 2 layers

- Outer fibrous layer
  - Thickest
  - Contains collagen fibres
  - Some fibres enter the bone called **Sharpey's fibres**
  - Contains blood vessels.
  - Also fibrocytes and the other cells found in common CT
- Inner cellular layer
  - Flattened cells (continuous with the endosteum)
  - osteoprogenitor cells which divide and differentiate into osteoblasts
  - spindle shaped
  - little amount of rough EPR
  - poorly developed Golgi complex
  - play a prominent role in bone growth and repair

#### **Endosteum**

- Lines all cavities like marrow spaces, Haversian- and Volkman's canals
- Consists of a single layer of squamous osteoprogenitor cells with a thin reticular CT layer underneath it
- Continuous with the inner layer of periosteum
- Covers the trabeculae of spongy bone
- Cells differentiate into osteoblasts (like the cells of the periosteum)

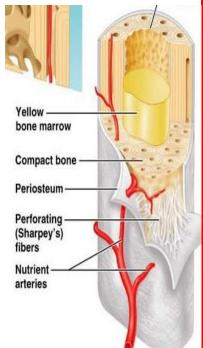







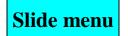





## Bone cells

#### 1. Osteogenic cells

#### 2. Osteoblasts

#### 3. Osteocytes

#### 4. Osteoclasts

#### Osteogenic cells (osteoprogenitor cells)

# spindle shape cell with oval nucleus and basophilic cytoplasm

# essentially inactive osteoblasts which become active during bone growth and fracture (differentiate to osteoblasts)

# present in periosteum and endosteum

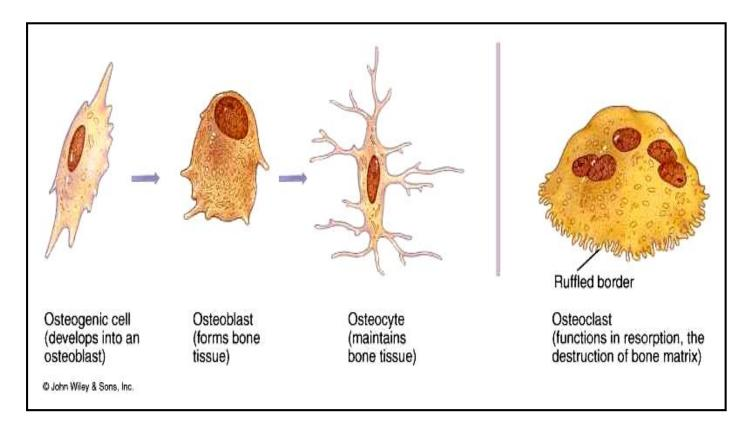

## Osteoblasts (bone forming cells)

- Oval in shape
- Have thin processes
- Rough EPR in one part of the cell (basophilic)
- On the other side is the nucleus
- Golgi and the centrioles in the middle
- Form matrix
- Become trapped in the matrix to give osteocytes
- Synthesise organic matrix and secrete alkaline phosphatase
- Responsible for the **calcification** of the matrix
- The matrix closest to the osteoblasts is not yet calcified and is known as osteoid or prebone. This osteoid is rich in collagen fibers.

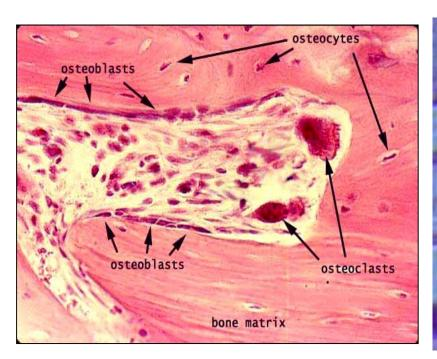

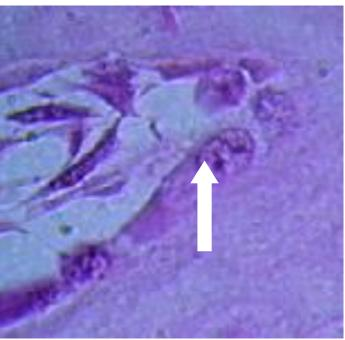







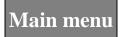

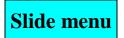





# Osteocytes (bone maintenance cells)

- Basically, an osteoblast that has been enclosed within the bony matrix in a space called the lacuna
- Mature cells with single nucleus
- Less basophilic than the osteoblasts
- Lie trapped in the lacunae
- Their processes lie in the canaliculi
- Processes communicate with one another through gap junctions
- Substances (nutrients, waste products) are passed on from cell to cell
- Aid in the **maintenance** of bone (**not** completely inert cells)

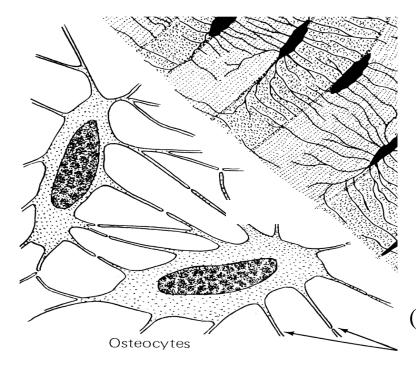

(Junqueira et al, 1986).







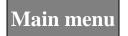

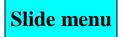





# Osteoclasts (bone breaking cells)

- Very large which vary greatly in shape
- Multinucleate (up to 50)
- On inner and outer surface of bone
- Lie in depressions on the surface called **Howship's lacunae**
- The cell surface facing the bone has short irregular processes microvilli called ruffled border
- releases H ions to provide acidic media
- Has many **lysosomes**, polyribosomes and rough EPR
- Lysosomal enzymes are secreted to digest the bone, like acid phosphatase and collagenase
- Resorb the organic part of bone
- It is thought that osteoclasts arise by fusion of **uninucleated osteoprogenitor** cells or from fused **monocytes** which emigrate from the blood.
- **Bone resorption** is the process by which osteoclasts break down organic part of bone and release the minerals, resulting in a transfer of calcium from bone fluid to the blood.

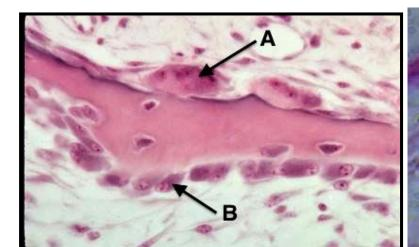

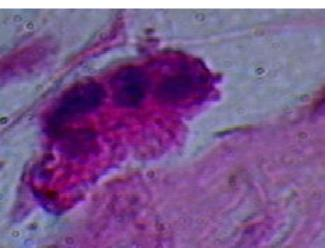







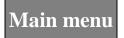

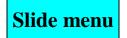





# **Histogenesis (OSTEOGENESIS)**

Osteogenesis is the name given to the development of bone tissue. The first bone to develop is a form of spongy bone known as **woven bone (immature bone or primary bone or bundle bone or non-lamellar bone).** 

Woven bone is **not** usually found in people aged over 14 except for some specific locations including the vicinity of **sutures** of flat bones of the skull, in **tooth sockets**, and some **tendon insertions**. Woven bone also develops temporarily in cases of bone **fracture** and **repair**.

### Lamellar bone (Mature bone, Secondary bone)

Most bone tissue is lamellar bone in which the tissue is well organized and regular.

#### Mature and immature bone

Most of the compact and spongy bone from adult skeleton display the pattern of lamellar bone which classified as adult or **mature bone** (**lamellar bone** or **secondary bone**). On the other hand, the bony tissue initially deposited on the skeleton of developing fetus is called **immature bone** (**woven bone** or **primary bone** or **nonlamellar bone** or **bundle bone**).

It differs from adult bone in several aspects

- •No organized **lamellated** appearance (called nonlamellar or woven bone)
- •It contains more **cells** per unit area than the mature bone
- •The cells tend to be randomly **arranged**
- •The matrix of immature bone has more **ground substance**
- •It **forms** more rapidly than mature bone
- •The **mineral** content is lower in immature bone
- •It is the major bone type in **developing fetus** while mature bone is the major type in **adult** (although in remodeling areas the immature bone is seen regularly)

MB Mature BoneIB Immature Bone

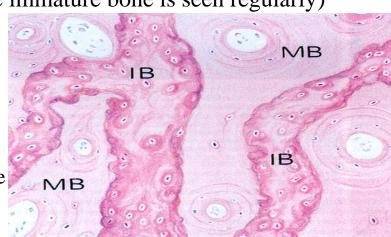

## Histogenesis

Two types of bone development.

- intramembranous ossification
- endochondral ossification

#### Intramembranous ossification

- Intramembranous ossification occurs during the embryonic development of many **flat bones** of the **skull** ("membrane bones") and **jaw**.
- This type of bone development takes place within a membranous, condensed plate of **mesenchymal cells**
- Mesenchymal cells condense to form a **primary ossification centre** (**blastema**)
- Some of the condensed mesenchymal cells change to **osteoprogenitor** cells
- Osteoprogenitor cells change into **osteoblasts** which start to deposit bone
- As the osteoblasts deposit bone some of them become trapped in lacunae in the bone and then change into **osteocytes**
- Osteoblasts lie on the surface of the newly formed bone
- As more and more bone is deposited more and more osteocytes are formed from mesenchymal cells
- The bone that is formed is called a spicule
- This process takes place in many places simultaneously
- Osteogenic cells in the **outer** and **inner** surfaces will proliferate to form **periosteum** and **endosteum** respectively
- The osteogenic cells in the periosteum will differentiate to form compact bone
- The **spicules** fuse to form **trabeculae**
- Blood vessels grow into the spaces between the trabeculae
- Mesenchymal cells in the spaces give rise to hemopoietic tissue







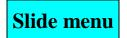





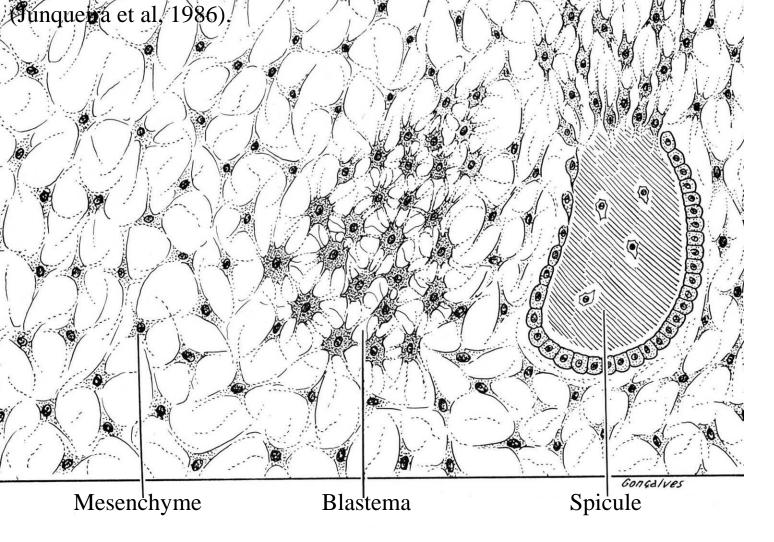

On the left hand side are mesenchymal cells. They condensate to form a blastema. The cells in the blastema change to osteoprogenitor cells which become osteoblasts that deposit a spicule of bone. Osteoprogenitor cells become osteoblasts that position themselves on the spicule and deposit bone. When an osteoblast becomes trapped in bone it is called an osteocyte. Around the spicule are osteoblasts and in the spicule are osteocytes.

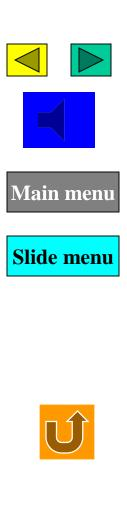

Quit

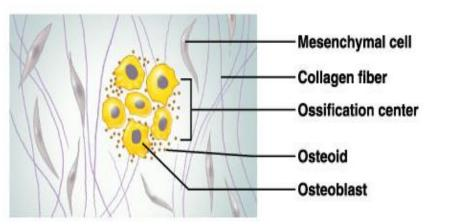

- An ossification center appears in the fibrous connective tissue membrane.
  - Selected centrally located mesenchymal cells cluster and differentiate into osteoblasts, forming an ossification center.

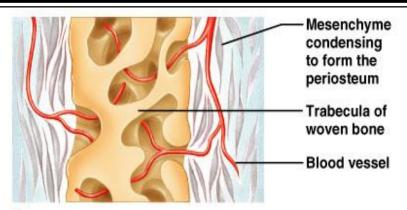

- 3 Woven bone and periosteum form.
  - Accumulating osteoid is laid down between embryonic blood vessels, which form a random network. The result is a network (instead of lamellae) of trabeculae.
  - Vascularized mesenchyme condenses on the external face of the woven bone and becomes the periosteum.

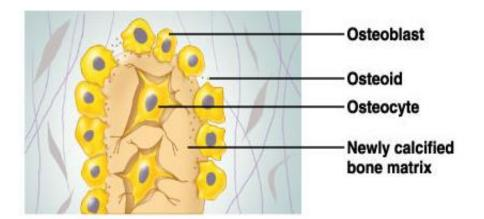

- 2 Bone matrix (osteoid) is secreted within the fibrous membrane.
  - Osteoblasts begin to secrete osteoid, which is mineralized within a few days.
  - · Trapped osteoblasts become osteocytes.

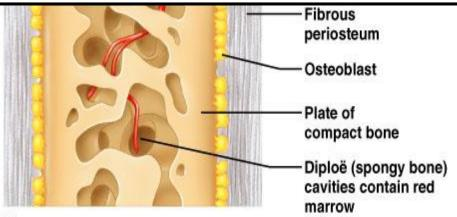

- 4 Bone collar of compact bone forms and red marrow appears.
  - Trabeculae just deep to the periosteum thicken, forming a woven bone collar that is later replaced with mature lamellar bone.
  - Spongy bone (diploë), consisting of distinct trabeculae, persists internally and its vascular tissue becomes red marrow.

#### **Endochondral ossification**

- A **cartilage model** exists this process begins during the **third month** of gestation and typically in the **long bones**.
- Through intramembraneous ossification a collar of bone (periosteal collar) forms around the middle part of the cartilage model
- The **perichondrium** change to a **periostium**
- The bone collar cuts off the nutrient and oxygen supply to the chondrocytes in the cartilage model. The **chondrocytes** then increase in **size and resorb** the surrounding cartilage matrix until only **thin vertical septae** of matrix are left over. These thin plates then calcify after which the chondrocytes die
- The **osteoclasts** make **holes** in the bone collar through which **blood vessels** can now enter the cavities left behind by the chondrocytes
- With the blood vessels **osteoprogenitor cells** enter the tissue
- They position themselves on the calcified cartilage septae, change into osteoblasts and start to deposit bone to form **trabeculae**
- In the mean time the periosteum is depositing bone on the outside of the bone collar making it thicker and thicker
- The trabeculae, consisting of a core of calcified cartilage with bone deposited on top of it, are eventually resorbed by osteoclasts to form the **marrow cavity**
- The area where this happens is the **primary ossification** centre and lies in what is called the **diaphysis** (shaft)
- This process spreads in **two directions** towards the two ends of the bone the epiphysis





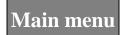

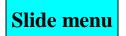





- •At about the time of birth, secondary centres (Epiphyseal centres) of ossification appear in both ends of most long bones. A secondary ossification centre develops from where ossification spreads radially. Here no bone collar forms
- •The outer layer of the original cartilage remains behind to form the articulating cartilage
- •Between the primary and the secondary ossification centres **growth plates** (**epiphyseal plates**) of the **metaphysis** remain
- •This is where the bone grows in length
- •When the child reaches skeletal maturity (18 to 25 years of age), all of the cartilage is replaced by bone, fusing the diaphysis and both epiphyses together (**epiphyseal closure**).

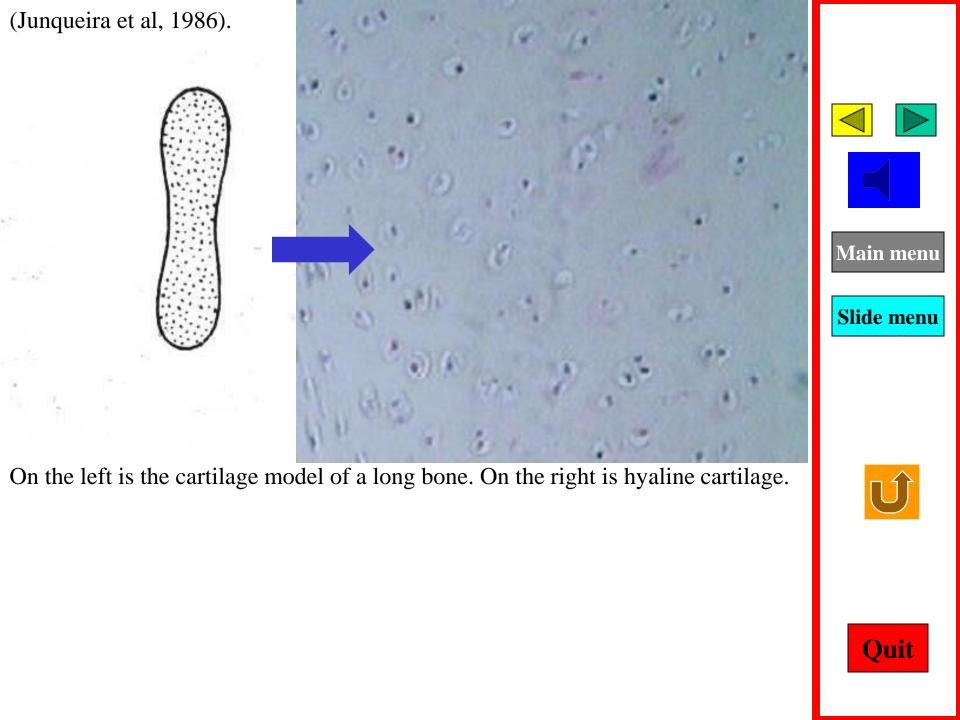

(Junqueira et al, 1986).

collar

# **Proliferation**

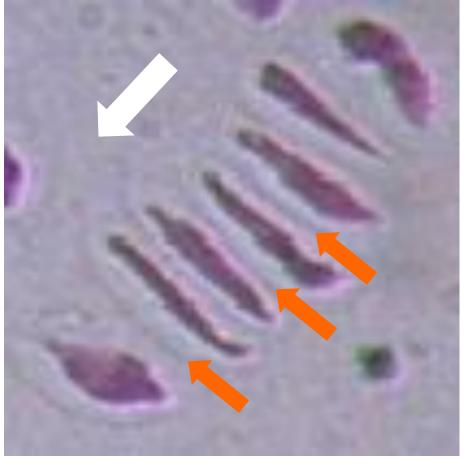

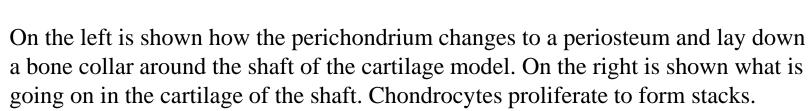

Between the cells are horizontal septae 1. Between the stacks are vertical septae









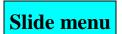





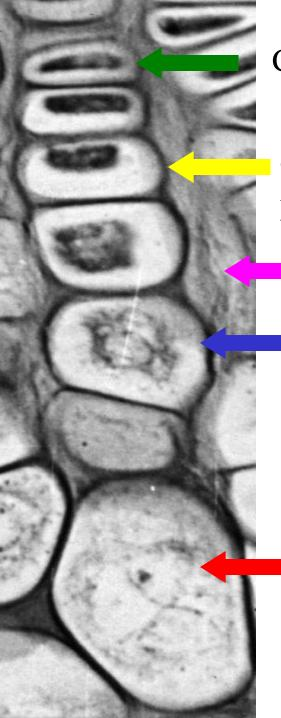

Cell in the proliferation stage

Cell in the hypertrophic stage – cells get progressively bigger.

Vertical septum gets narrower.

Still the hypertrophic stage – cells get progressively bigger.

Cell is at its biggest and start to degenerate









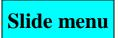





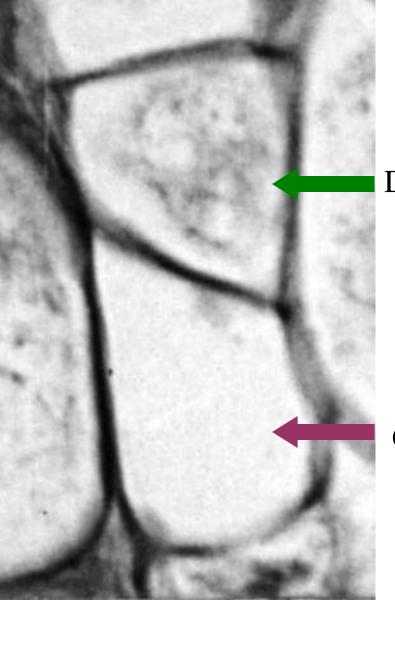

Degenerating cell (Chondrocyte)









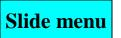





Cell has died and only the empty space remains

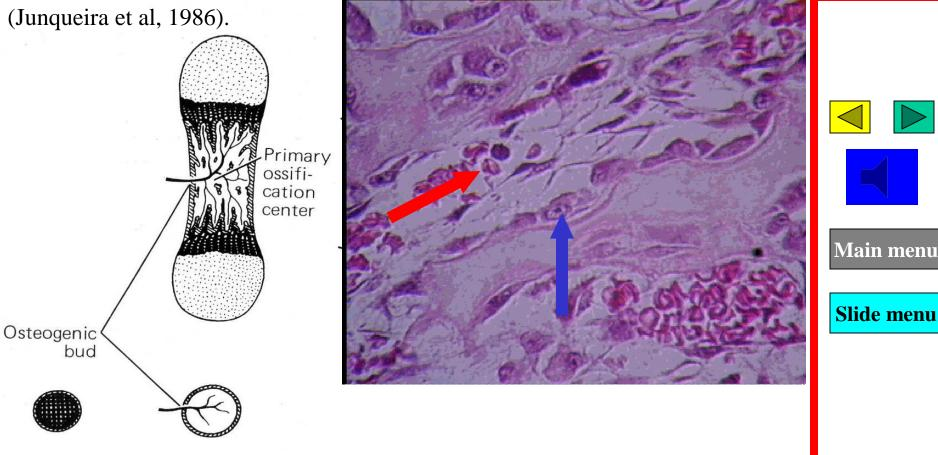

On the left is shown how blood vessels enter through the bone collar. One can also see that the bone that has formed in the center of the shaft has been destroyed to make the marrow cavity.

On the right the  $\rightarrow$  indicate how blood enter the spaces left by the chondrocytes that had died bringing in osteoprogenitor cells. The  $\uparrow$  shows an osteoblast that has positioned itself on the calcified cartilage septum and is now depositing bone.





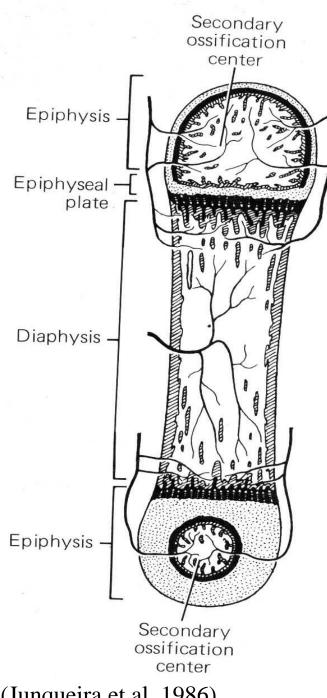

In this drawing the marrow cavity that has formed in the in the shaft (diaphysis) can be seen. In the epiphysis the secondary ossification center is shown. In this center all the previously shown processes have taken place:

**Proliferation** Hypertrophy Calcification Ossification

Between the epiphysis and the diaphysis the epiphyseal plate remains. This is where **Growth in length** of bone takes place.







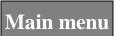

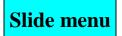





(Junqueira et al, 1986).

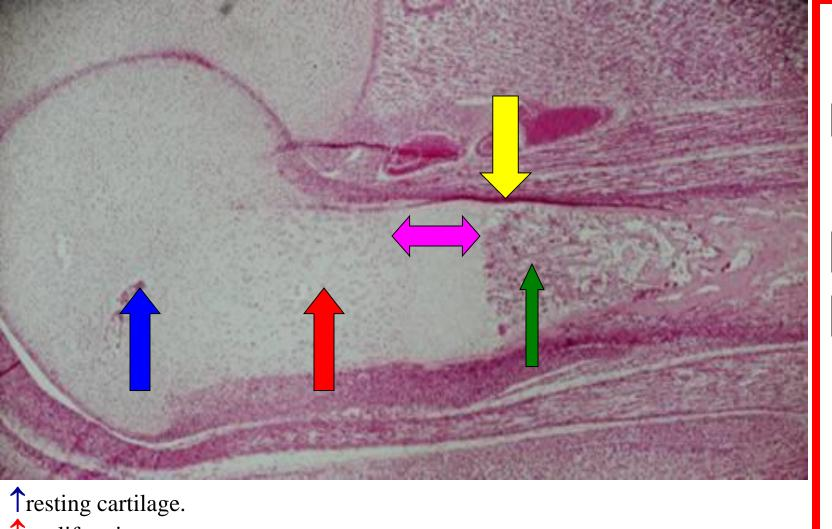

†proliferation zone

- →epiphyseal plate (hypertrophic zone).
- †ossification zone
- ↓ bone collar.

The epiphyseal plate moves to the left and in the process the bone lengthen.









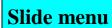





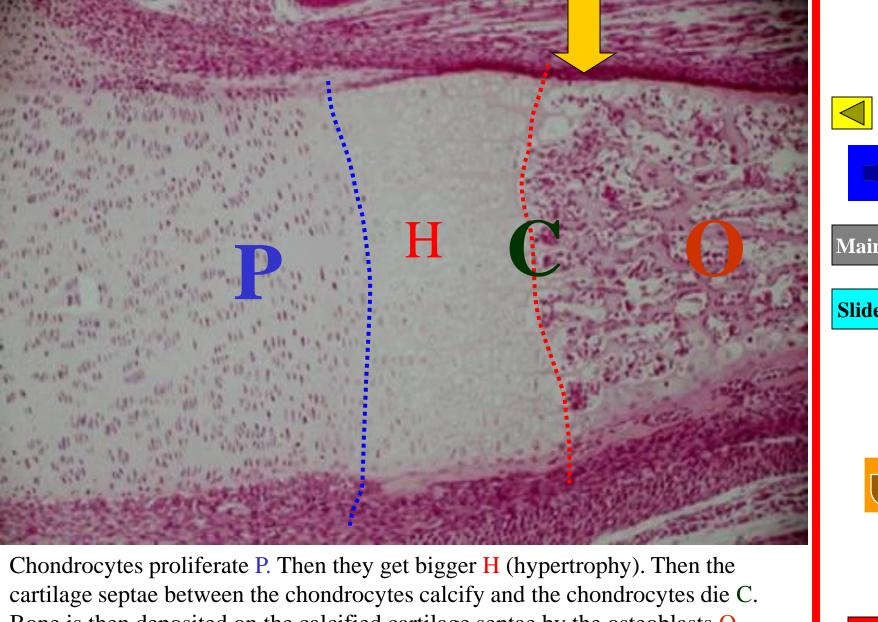

Bone is then deposited on the calcified cartilage septae by the osteoblasts O. bone collar.







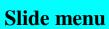





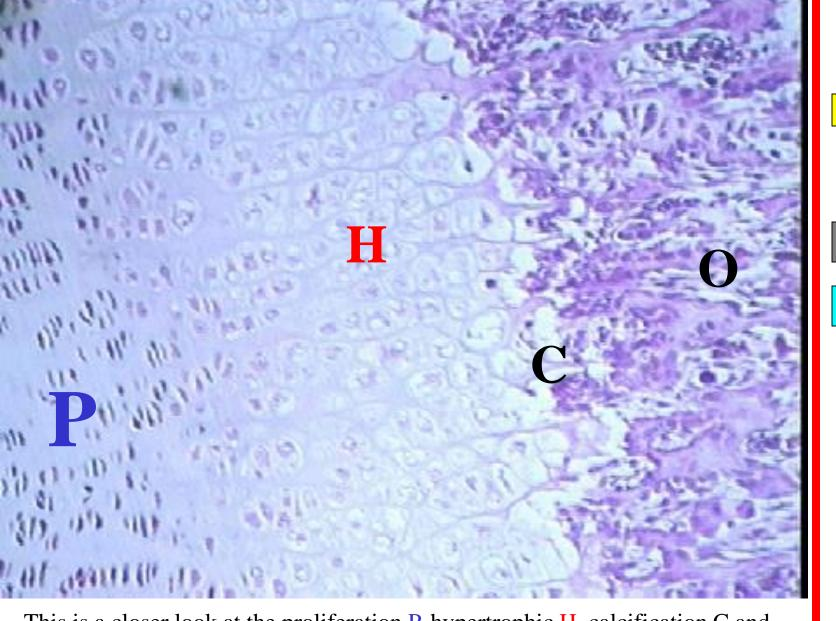

This is a closer look at the proliferation P, hypertrophic H, calcification C and ossification O zones.









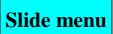





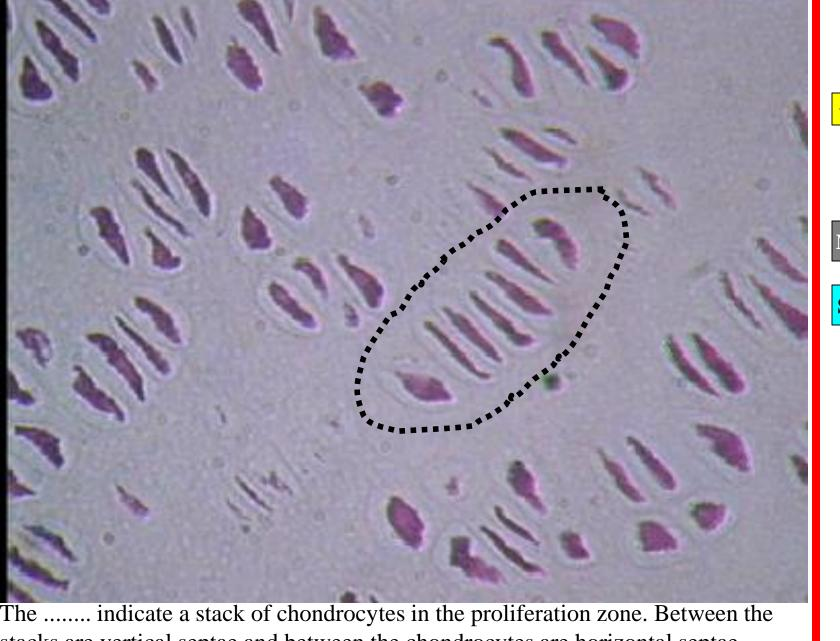

stacks are vertical septae and between the chondrocytes are horizontal septae.







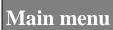

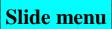





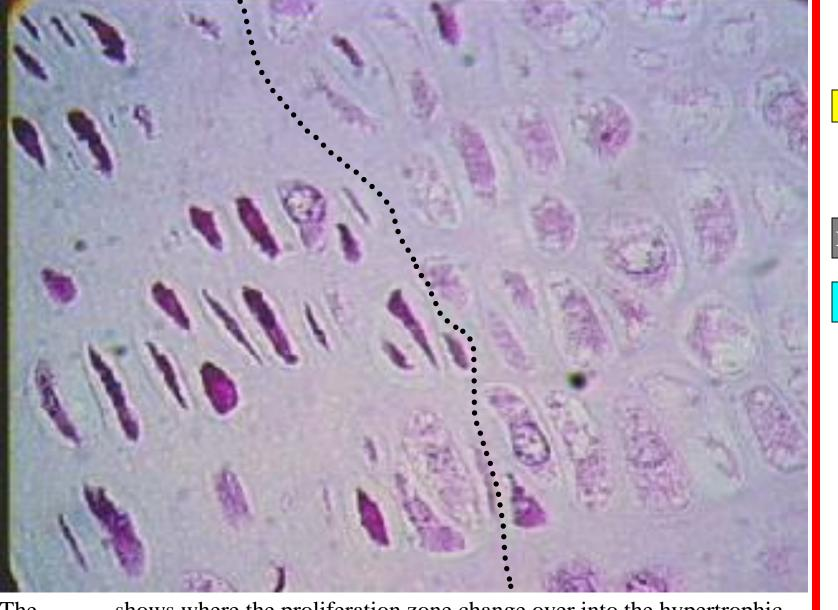

The ...... shows where the proliferation zone change over into the hypertrophic zone. In the hypertrophic zone the chondrocytes get progressively bigger.







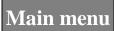

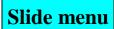





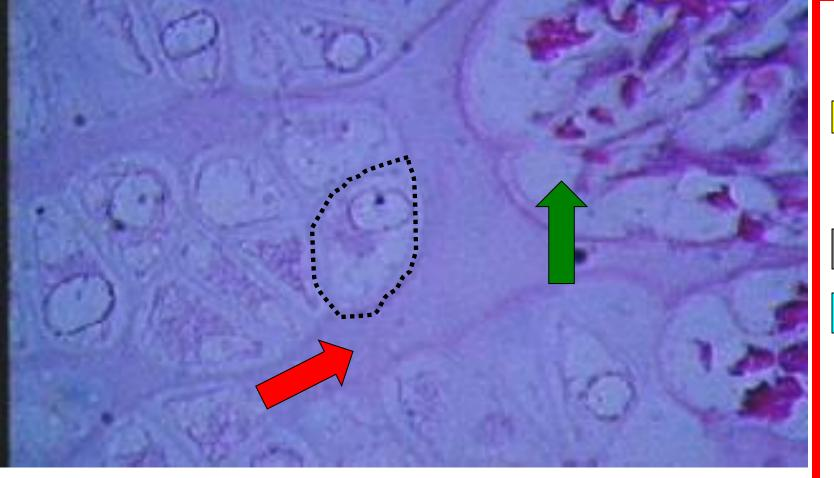

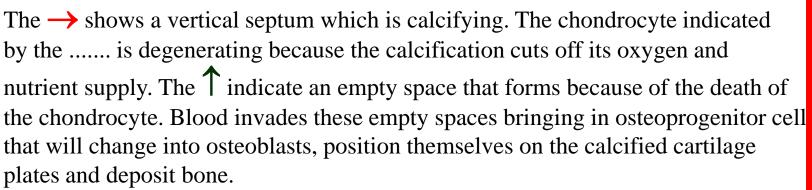



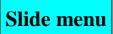





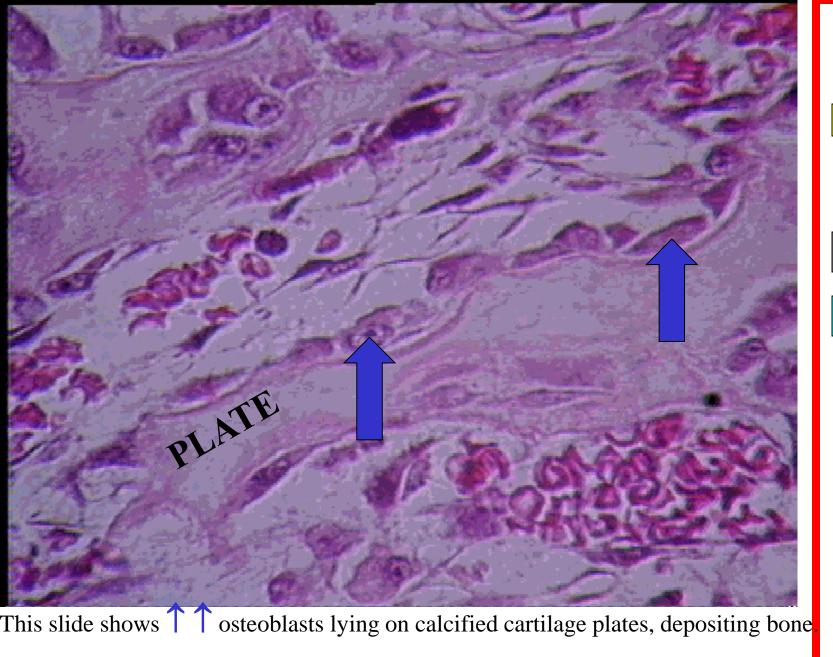









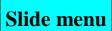





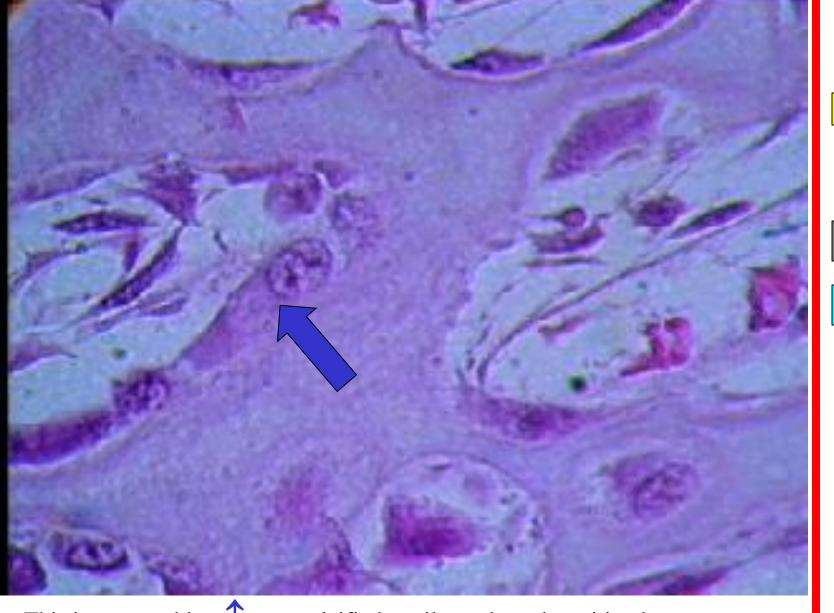

This is an osteoblast \( \barcap{\dagger} \) on a calcified cartilage plate, depositing bone.







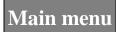







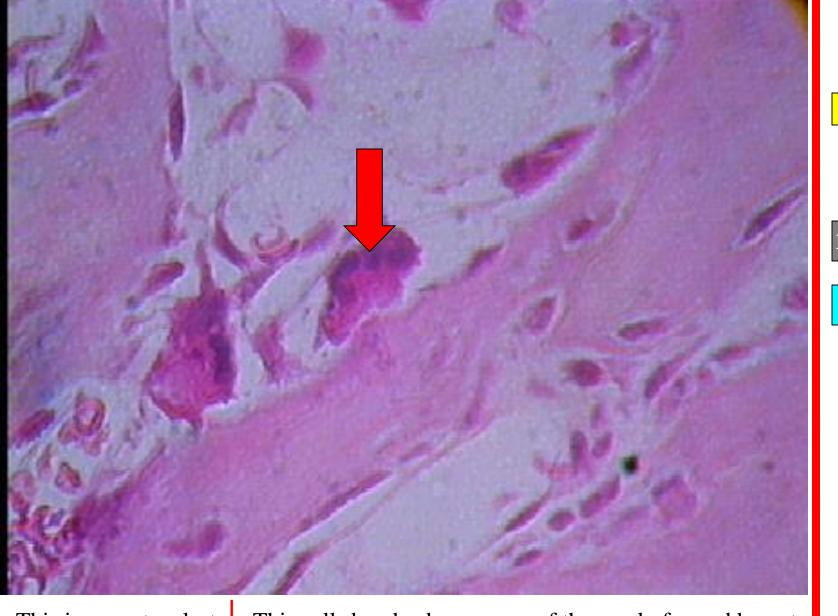

This is an osteoclast  $\checkmark$ . This cells breaks down some of the newly formed bone to make the marrow cavity.















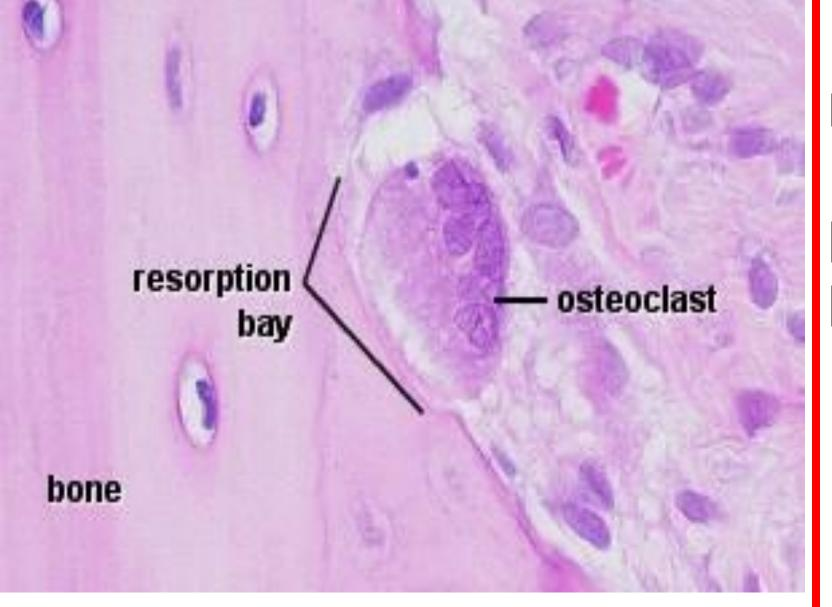

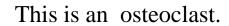









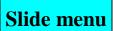





# Stages of Endochondral Ossification

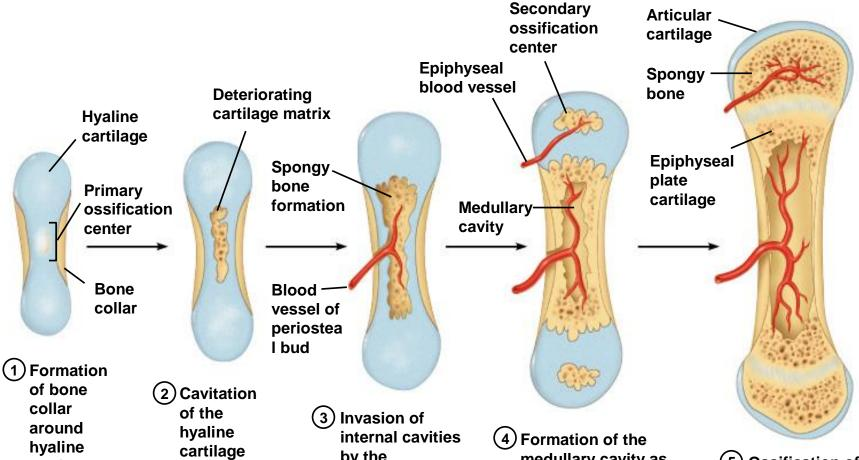

- cartilage model.
- within the cartilage model.
- by the periosteal bud and spongy bone formation.
- medullary cavity as ossification continues: appearance of secondary ossification centers in the epiphyses in preparation for stage 5.
- Ossification of the epiphyses; when completed, hyaline cartilage remains only in the epiphyseal plates and articular cartilages

# From the epiphyseal cartilage plate towards the diaphysis a number of zones can be identified: (Bone grows in length)



- Hyaline cartilage

#### - Proliferation zone

- Chondrocytes divide to form columns of cells that mature.

#### Hypertrophic cartilage zone

- Chondrocytes become larger, accumulate glycogen, resorb the surrounding matrix so that only thin septae of cartilage remain

#### - Calcification and degeneration zone

- The thin septae of cartilage become calcified.
- The calsified septae cut off the nutrient supply to the chondrocytes so subsequently they die.

#### - Ossification zone.

- Osteoclasts make openings in the bone collar through which blood vessels then invade the spaces left vacant by the chondrocytes that died.
- Osteoprogenitor cells come in with the blood and position themselves on the calcified cartilage septae, change into osteoblasts and start to deposit bone.
- When osteoblasts become trapped in bone they change to osteocytes.





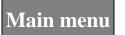

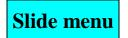





## Growth and remodeling of bone

- Long bones become **longer** because of growth at the **epiphyseal plates**
- They become wider because of bone formed by the periosteum
- The marrow cavity becomes bigger because of resorption by the osteoclasts
- -The architecture of bone is **not static.** Bone is constantly being destroyed and reformed in different regions simultaneously. It is a constantly reforming tissue (**bone remodelling**).
- **Bone remodeling** is a life long process where old bone is removed from the skeleton (a sub-process called bone resorption by osteoclasts) and new bone is added (a sub-process called bone formation by osteoblasts). These processes also control the reshaping or replacement of bone during growth and following injuries.





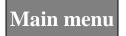

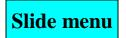





#### **Bone Fracture**

Is a medical condition where the bone is cracked or broken, while many fractures are the result of high force impact or stress it also can result from pathological conditions e.g. osteoporosis, cancer and osteogenesis imperfecta.

## **Fracture healing**

When bone is fractured a blood clot forms

Macrophages then remove the clot, remaining osteocytes and damaged bone matrix The periosteum and endosteum produce osteoprogenitor cells that form a cellular tissue in the fracture area

Trabeculae connect the two ends of the broken bone to form a callus **fibrocartilaginous callus** (soft callus) becomes hard (bony callus) Remodelling then takes place to restore the bone as it was

