

Cartilage

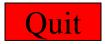

Cartilage

- A strong firm and pliable CT composed of cells that called chondrocytes and highly specialized extracellular matrix (ECM)
- An Avascular tissue Cartilage is a tissue of very low metabolic activity and cell turnover
- Cartilage receives its nutrients from blood vessels from a surrounding dense connective tissue, the **perichondrium**
- Nerves are **not** present in cartilage, but nerves and nerve ending are present in the **perichondrium**
- Contain large amount of glycosaminoglycans and water to permit diffusion of substances
- About 70% wt water for diffusion, binding and resilience
- There are 3 types:
 - Hyaline cartilage
 - Elastic cartilage
 - Fibrocartilage

The difference between the different cartilage types depend on the different properties of the **extracellular matrix**, and in particular on the amount and type of the **fibres** embedded in the matrix



Slide 1

Main menu

Slide menu





Hyaline cartilage

•From Greek hyalos means glassy, semi-transparent (translucent), that is both flexible

and resilient to mechanical forces

- •Homogeneous amorphous matrix
- •Bluish-white and translucent
- •The most widely distributed type of cartilage

Found:

- Rib cartilage (costal cartilage)articulating surfaces
- •nose
- larynx
- •Trachea, bronchi

•embryonic skeleton

The cartilage consists of

- 1. Cells
- 2. ECM a. fibres
 - **b.** ground substance

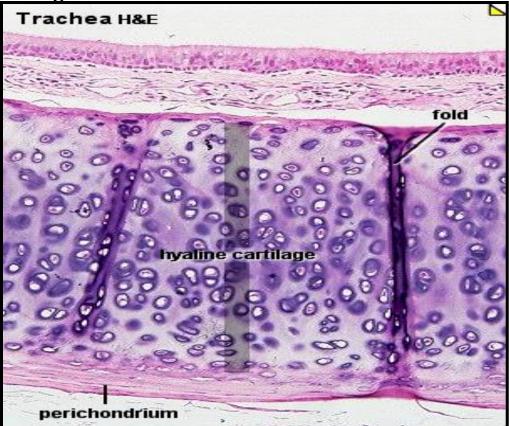

1.Cells

Chondrogenic cells

small spindle-shaped cells derived from mesenchymal cells

present in the inner cellular layer of the perichonderium

undergo division and differentiation to form chondroblasts and in some occasions to osteoprogenitor cells

Chondroblasts

differentiated from the chndrogenic cell of the perichonderium

Oval or spindle in shape with basophilic cytoplasm (protein synthesis)

High rER, Golgi apparatus and mitochondria

provide collagen and proteins

change to chondrocytes

Chondrocytes

surrounded by lacuna (small chambers) within the matrix, usually 1-3

sometimes more

round in shape with basophilic cytoplasm

young chondrocytes are active in protein synthesis but older chondrocytes become less active

numerous rER, large Golgi and secretory granules

2. Fibres

• Collagen fibres mainly type II

•Elastic fibres

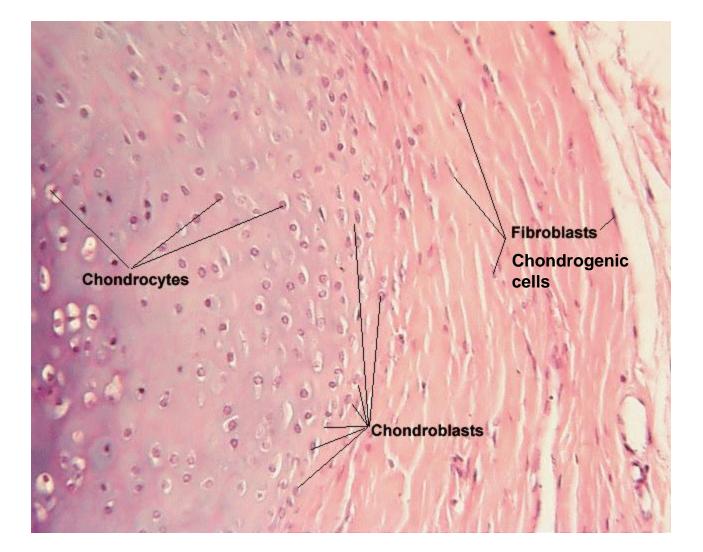

3. Matrix

Proteoglycans Aggi

The main components of hyaline cartilage (wet weight) are approximately:

- 1- Water 70-75%
- 2- Fibres Collagen (type II) 16%
- 3- Ground substance 10% -Proteoglycans

-glycosaminoglycans

- 4- Other glycoproteins 1.6%
- **5** Minerals 0.5%

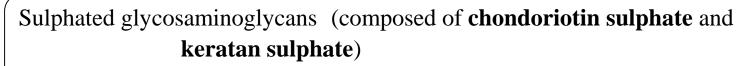

Non-sulphated glycosaminoglycans (Hyaluronic acid)

In cartilage the protein core of the proteoglycan molecule binds through a linking protein to hyaluronic acid to form a proteoglycan aggregate which binds to the fibres by electrostatic inter action to resist compression

•The highest concentration of proteoglycan around the chondrocyte lacunae (intense stain) called **territorial matrix**

•Low concentration far from cells **interterritorial matrix**

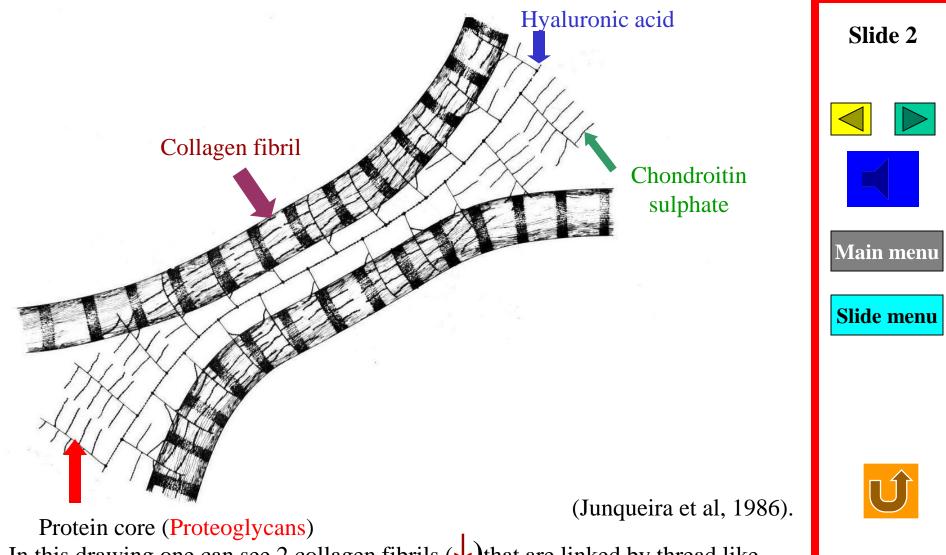

Quit

In this drawing one can see 2 collagen fibrils (\checkmark) that are linked by thread like structures in the matrix of the cartilage. In the center between the 2 collagen fibrils runs a hyaluronic acid (\checkmark) chain. Perpendicular from this chain, proteoglycans (\uparrow stretch towards the fibrils. Chondroitin sulphate (\uparrow) side chains stretch out perpendicular from the proteoglycans and bind to the collagen fibrils.

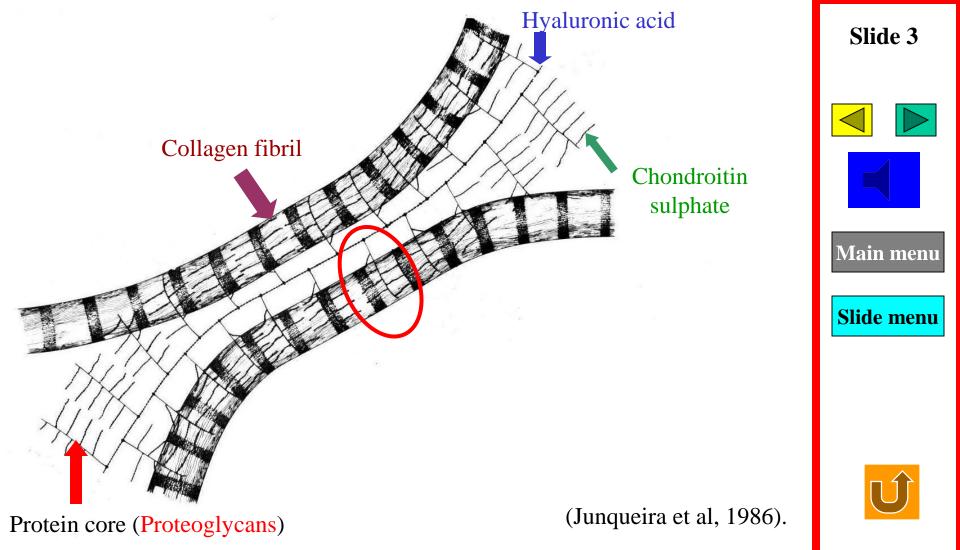

Quit

Let us take a closer look at how the collagen fibrils are bound together in the area marked by the red circle.

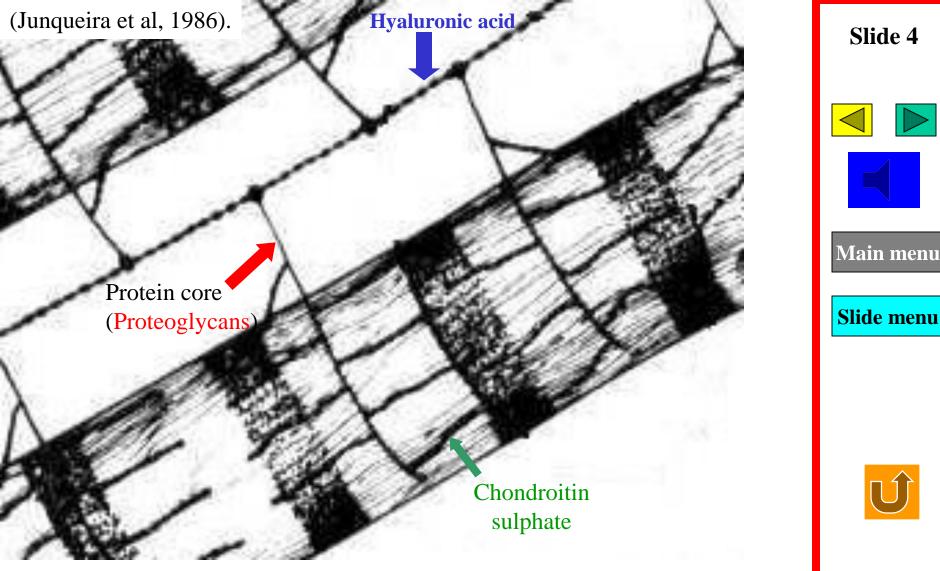

The hyaluronic acid chain lies between two collagen fibrils. From this chain proteoglycans stretch towards the collagen fibrils. On the collagen fibrils chondroitin sulfates link perpendicular to the proteoglycans. Lets take another look at how the linking system between the collagen fibrils is build up.



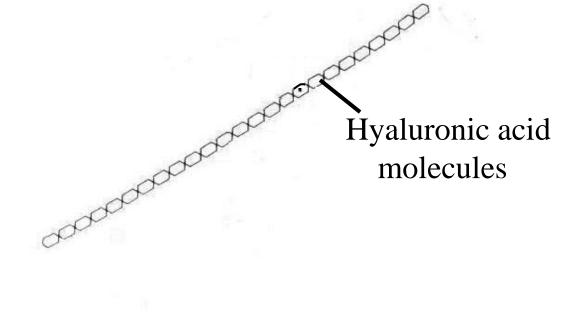



Slide menu



(Junqueira et al, 1986).

Hyaluronic acid molecules form a chain.



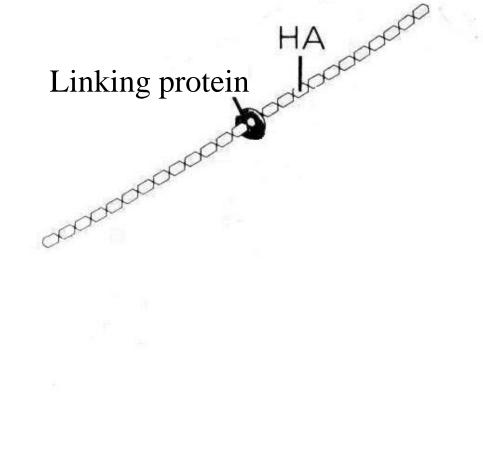

Slide 7

Ú

(Junqueira et al, 1986).

A linking protein then attaches to this chain.



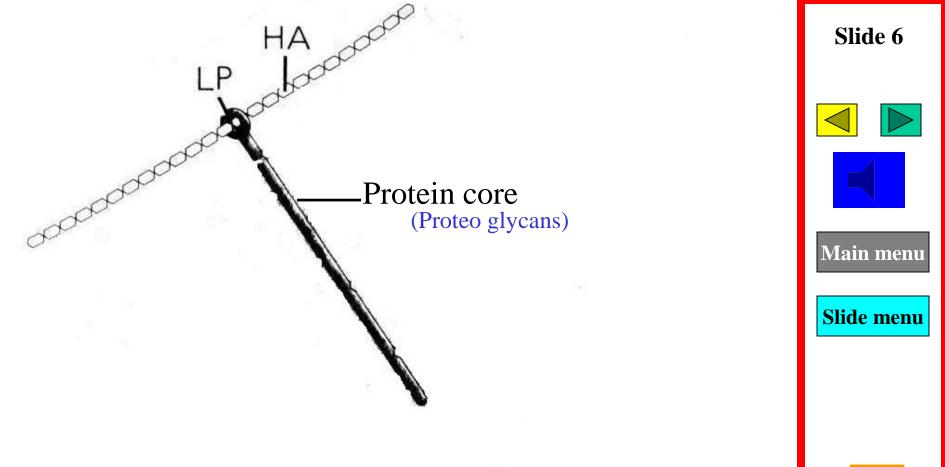

Ú

(Junqueira et al, 1986).

A protein core made up by proteoglycans then attaches to the protein link.



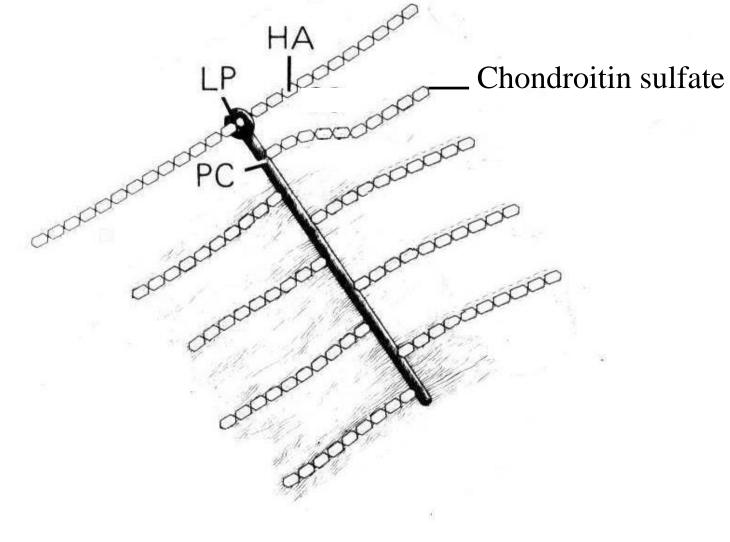

Main menu

Slide 8



(Junqueira et al, 1986).

From the protein core (PC) – chondroitin sulphate side chains stretch perpendicular.



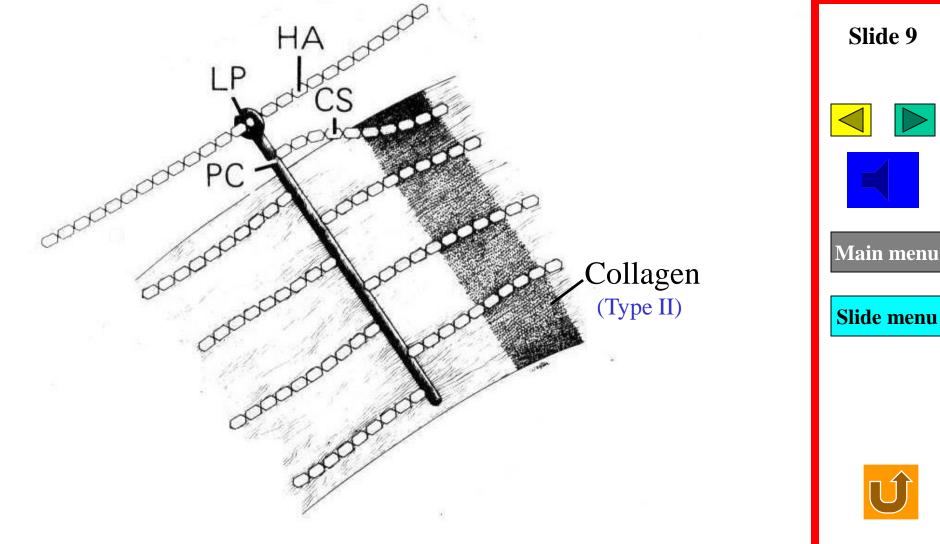

(Junqueira et al, 1986).

The chondroitin side chains (CS) bind electrostatically to the collagen fibrils.



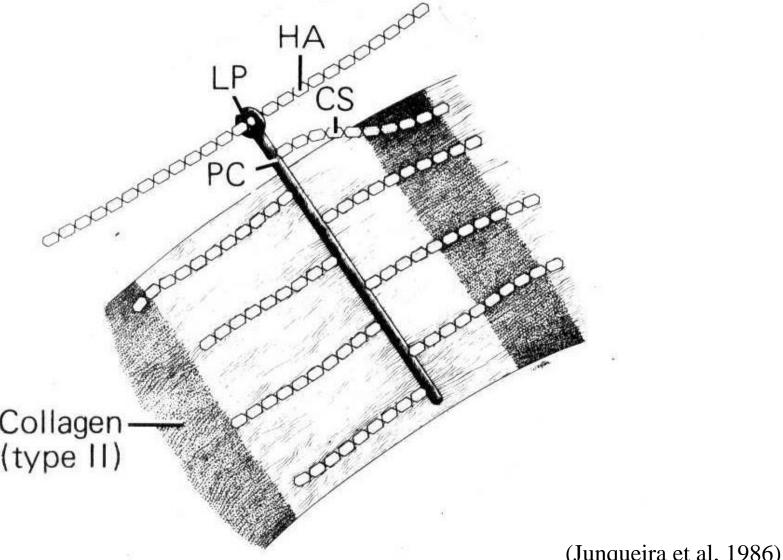



Slide 10



(Junqueira et al, 1986).

Let us now take a closer look at the chondroitin side chains (CS).



Perichondrium

- Dense CT firmly surround the cartilage resembling capsules that surround glands and many organs responsible for growth and maintenance
- Two layers (actively growing perichondrium)

 -outer fibrous rich in blood vessles and nerves
 -inner cellular (chondrogenic cells) differentiate to form chondroblasts

Chondrogenesis

 Like all connective tissue, cartilage is derived in the embryo from mesenchyme. Mesenchyme cells grow and differentiate into young cartilage cells or chondroblasts that are very active in secreting the surrounding matrix. The chondroblasts grow and develop in lacunae. These chondroblasts further differentiate into mature cartilage cells or chondrocytes.

*** The ability of cartilage to repair it self is **limited** particularly in adults. Mainly due to the activity of the perichondrium during the period of growth in young individuals

Cardiothoracic surgery // costal cartilage cut



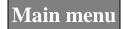

Slide menu





Slide 12

Two different types of chondrogenesis

•Appositional growth takes place in the perichondrium the fibroblasts (chondrogenic cells) of the perichondrium change to chondroblasts which later change to round chondrocytes (addition from outside)

•*Interstitial growth* (addition from **inside**) takes place around the **lacunae** providing new cells for growth (enlarging the cartilage), and in areas where **perichondrium** is **absent** like

- articular surfaces in joints
- or in areas with direct contact with bone e.g. nasal and costal cartilages
- in forming bones and epiphyseal plate

As a consequence of this mitotic activity, lacunae may possess two, four, eight daughter chondrocytes. These are known as **isogenous** or **nest cells**

Functions of hyaline cartilage

- •bone formation in fetal skeleton
- •epiphyseal bone growth
- •provide smooth articulation for joints

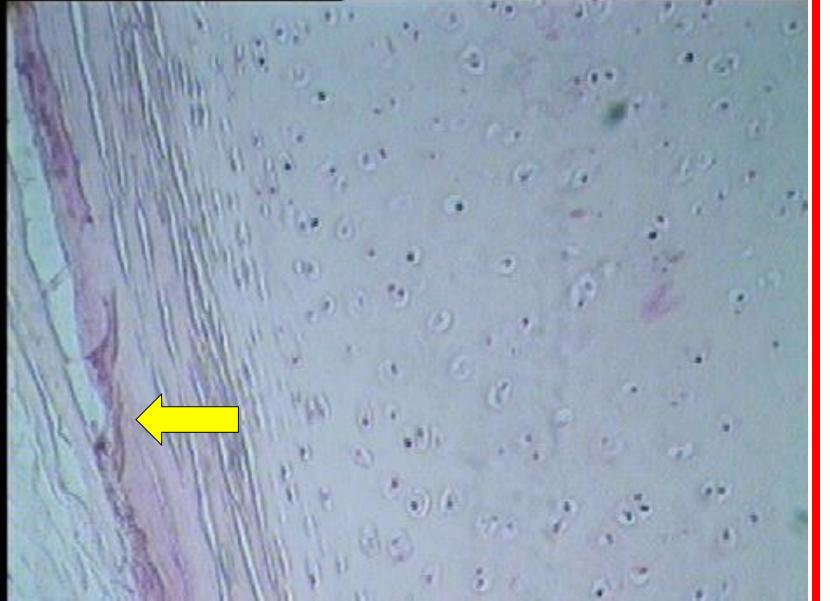

Main menu

Slide 13



This is hyaline cartilage. The \leftarrow indicates the perichondrium. In the perichondrium there are oval chondroblasts that will change to round chondrocytes because of appositional growth that takes place.



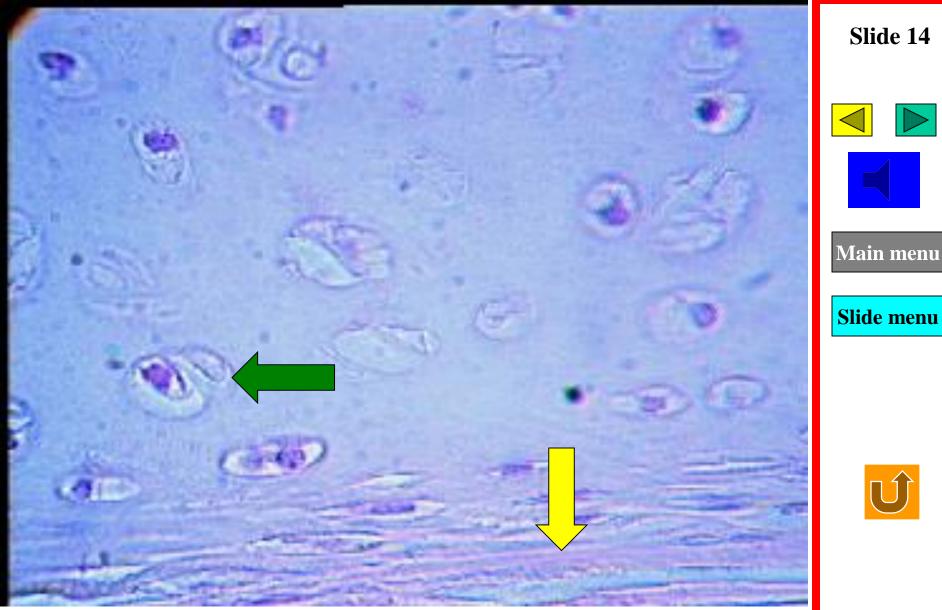

This is hyaline cartilage the \leftarrow indicates a lacuna with 2 chondrocytes in it. The \downarrow indicates the perichondrium.



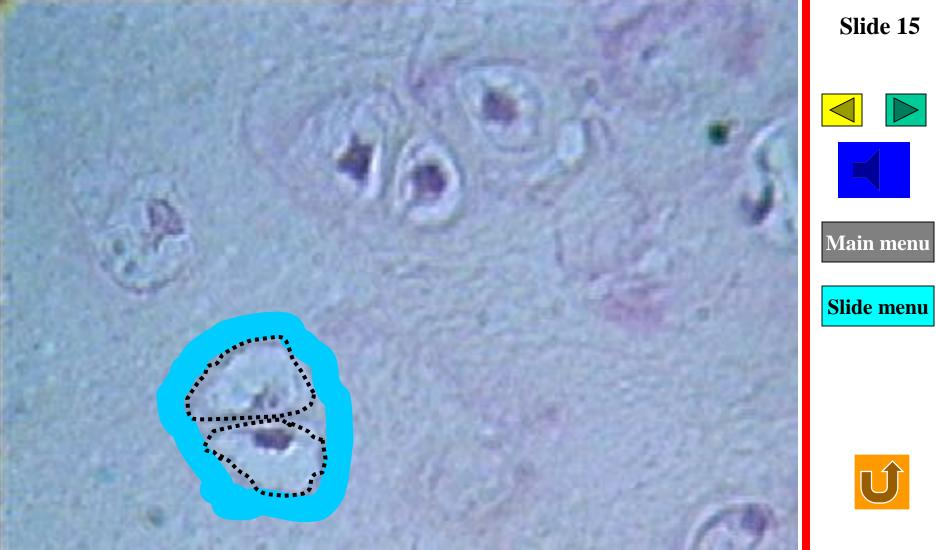

This is a high magnification of hyaline cartilage. The **blue** area around the lacuna is the **territorial matrix**. The indicates two chondrocytes that lie together in one lacuna.



Articular Cartilage

is a specialized form of **hyaline cartilage**. transforms the articulating ends of the bones into **lubricated**, **wear-proof**, slightly **compressible surfaces**, **no perichondrium** and is **partly vascularized**. divided into several zones:

1. *Tangential layer* (Superficial) small and flattened chondrocytes parallel to the surface with very fine collagen fibres

2. *Transitional zone* (intermediate) The chondrocytes are slightly larger and round and with oblique collagen fibres

3. Radial zone (deep) Fairly large chondrocytes, in columns, and parallel to it collagen fibres

4. Calcified cartilage layer (mineralized) It rests on the underlying bone and attached to the subchondral bone.

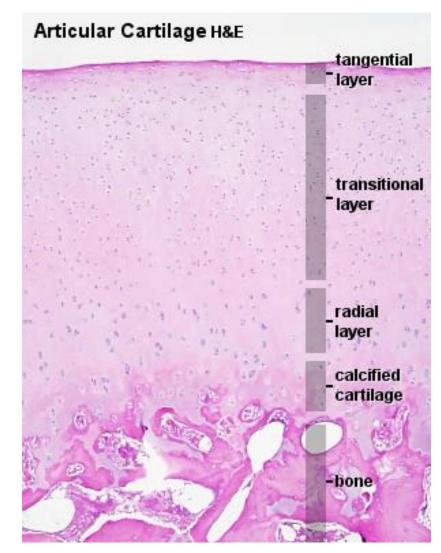

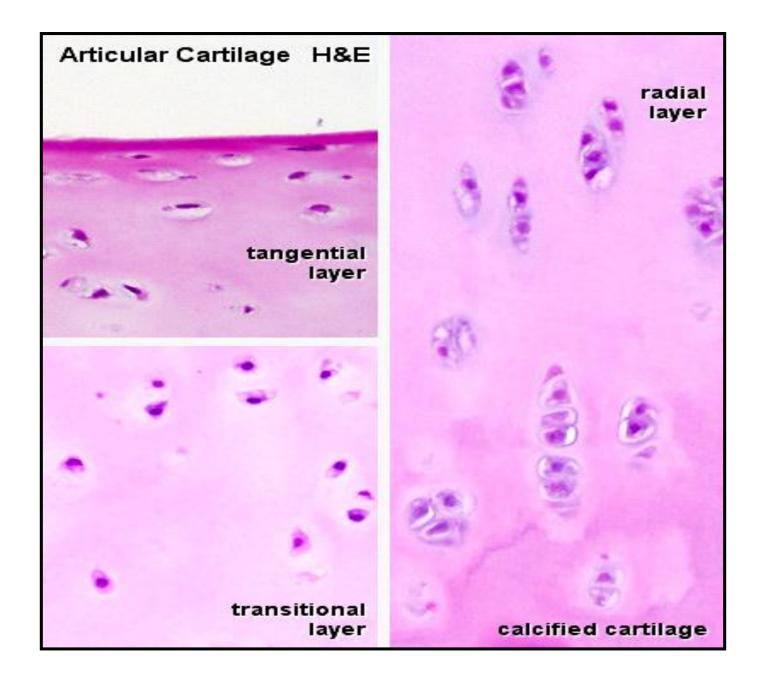

Slide 16

Elastic cartilage

-Similar to hyaline except that it contains many elastic fibres to provide elasticity and resiliency

-Yellow in colour (in fresh state due to elastin)

-Unlike hyaline cartilage its matrix usually does not calcify

-All location are surrounded by perichondrium

Found:

- external ear (pinna of ear or auricle)
- external auditory canal
- epiglottis
- Eustachian tube
- Larynx (corniculate and cuneiform cartilage)



Main menu

Slide menu





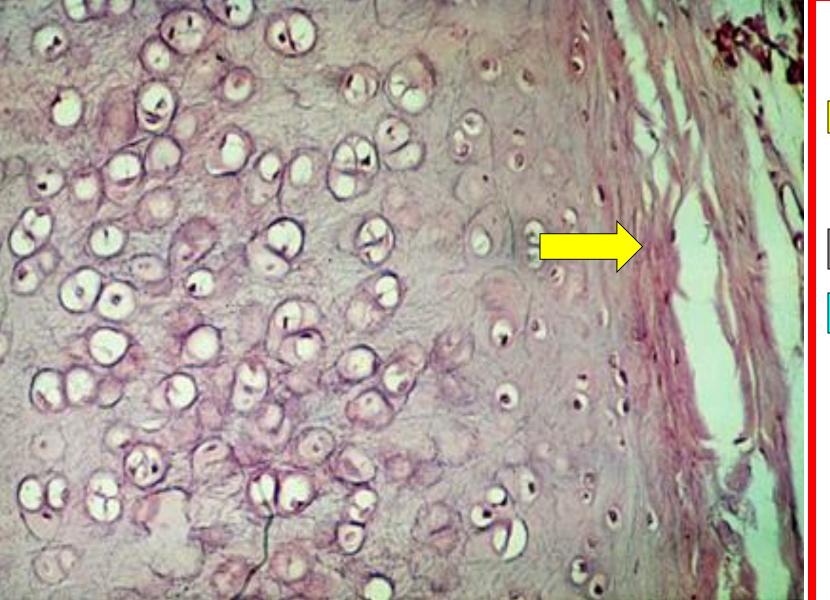

 Main menu

Slide 17

Slide menu



This is elastic cartilage. Like hyaline it has a \rightarrow perichondrium on the outside. The matrix of elastic cartilage contains a lot of visible elastic fibers. This cartilage also has lacunae with chondrocytes and teritorial matrix.



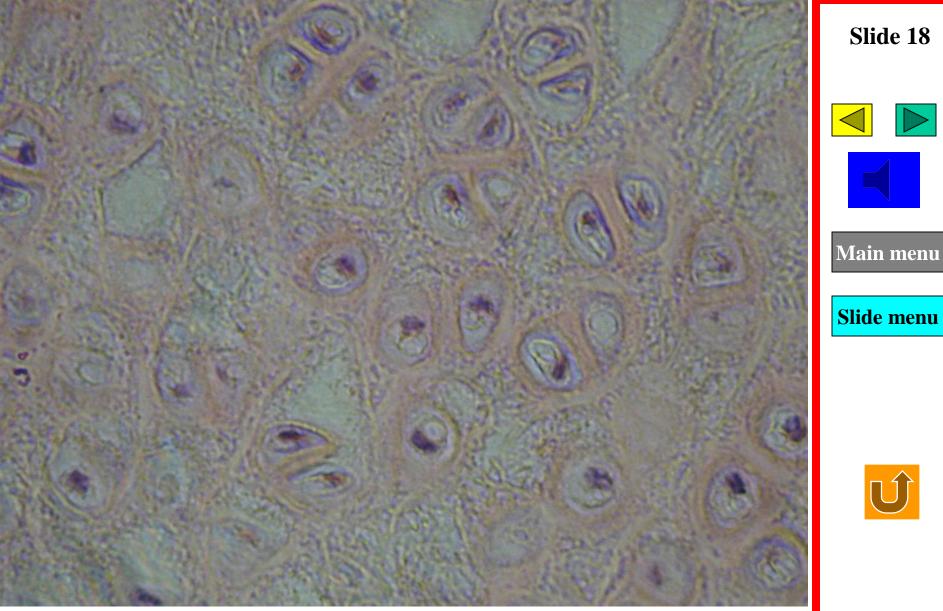

This is a high magnification of elastic cartilage. Notice the matrix containing fibers.



Two slides taken at the same magnification

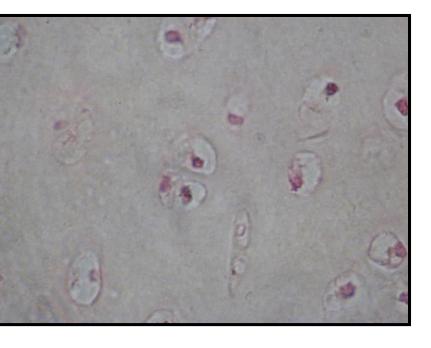

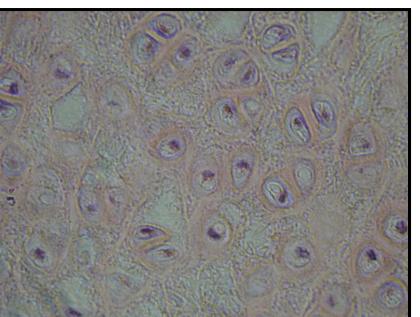

Hyaline cartilage

 \pm 14 chondrocytes are visible in this slide.



Ú



Elastic cartilage

 \pm 38 chondrocytes are visible in this slide.

In elastic cartilage the concentration of lacunae with chondrocytes is much higher than in hyaline cartilage.

Fibrocartilage

- Always associated with dense CT
- Many **collagen** fibres in the matrix with relatively **little** amorphous matrix (In contrast to other cartilage types, **collagen type I** is dominant in fibrous cartilage.)
- No perichondrium
- Chondrocytes tend to lie in rows
- Can withstand strong forces, resist compression and shear forces

Found:

- Intervertebral disk
- symphysis pubis
- articular disc of sternoclavicular and temporomandibular joints

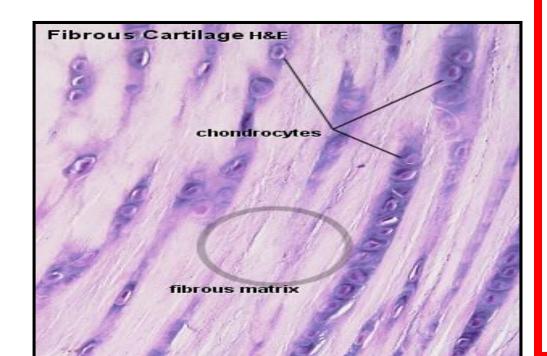





Main menu

Slide menu





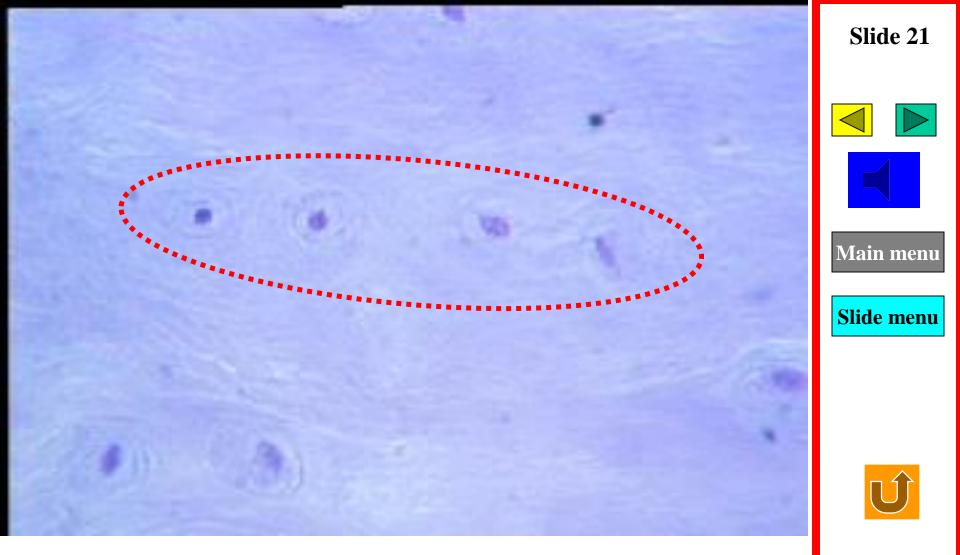

This is fibrocartilage. The matrix contains a lot of collagen fibers. The lacunae with chondrocytes are few and tend to lie in rows. The indicates a row of chondrocytes.



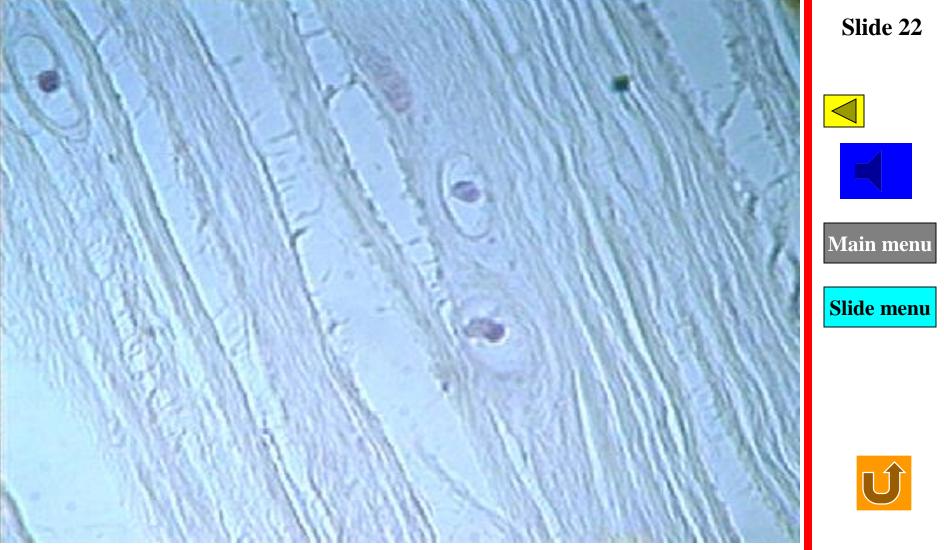

This is a high magnification of fibro cartilage. This type of cartilage does'n have a perichondrium. The matrix is highly packed with collagen fibers for strength.



Intervertebral disks

consist of fibrocartilage plates between the vertebrae and act as mechanical shock absorbers. In sections they are seen to be formed of two components:

-annulus fibrosus, which is the outer region consisting of orderly concentric arrangements of cells and matrix dominated by collagen type I and chondrocytes

-nucleus pulposus (large vacuolated cells, that are vestiges of the embryonic notochord).

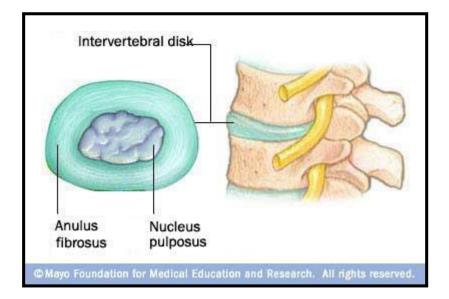

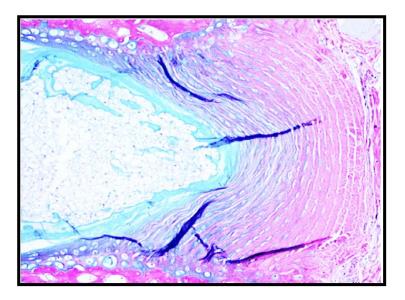

Articulations

- A. Synarthrosis an immoveable joint.
- Fibrous bones are held together by dense fibrous connective tissue
 e.g. Sutures and Gomphosis – a joint between the teeth and the bony sockets the periodontal ligament.

SYNARTHROTIC ARTICULATIONS OF THE SKULL

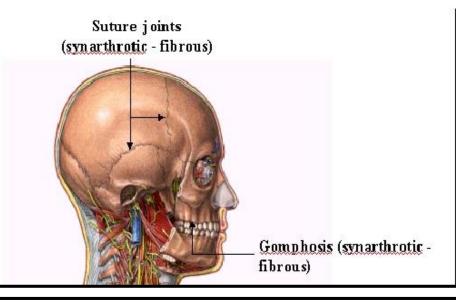

2. Cartilagenous (synchondrosis) – bones are held together immovably with cartilage, e.g. epiphyseal growth plate.

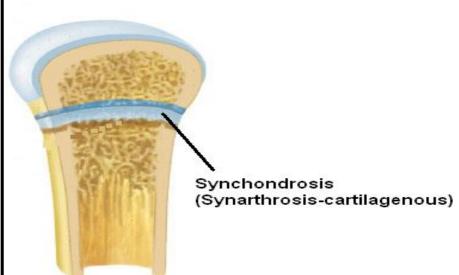

- B. Amphiarthrosis a slightly moveable joint.
- 1. Fibrous (syndesmosis) bones are held together by a fibrous ligament or sheet e.g. distal ends of the tibia and fibula together, interosseous membrane, holds the tibia and fibula, as well as, the radius and ulna together.

2. Cartilagenous – articulating bones are held together by a pad of fibrocartilage e.g. the symphysis and the intervertebral disks.

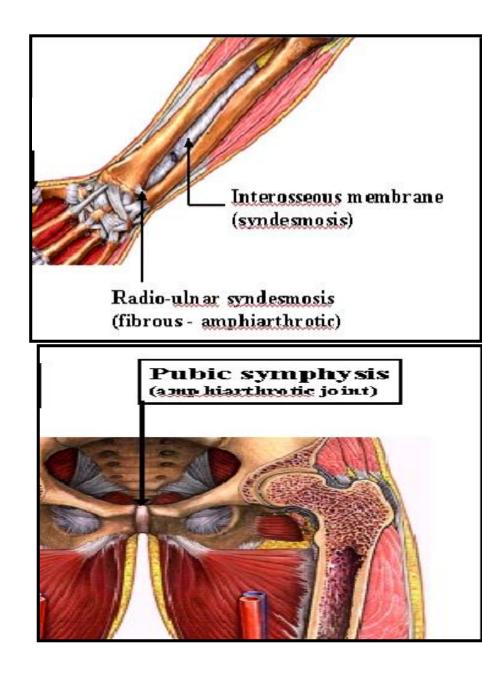

- C. Diarthrosis a freely moveable joint always showing a joint capsule lined with a synovial membrane. The synovial joints are further subdivided by the type of movement they allow:
- Monaxial movement in one plane (knee and elbow).
- 2. Biaxial movement in two planes (wrist)

3. Triaxial – movement in **three** planes (shoulder and hip)

ARTICULATIONS OF ANTEBRACHIUM, WRIST AND HAND - ANTERIOR VIEW

