#### **MUSCULOSKELETAL SYSTEM**

LAB 2 Anatomy

Dr. Aiman Qais Afar Surgical Anatomist

**College of Medicine / University of Mutah** 

1

Monday 7 March 2022

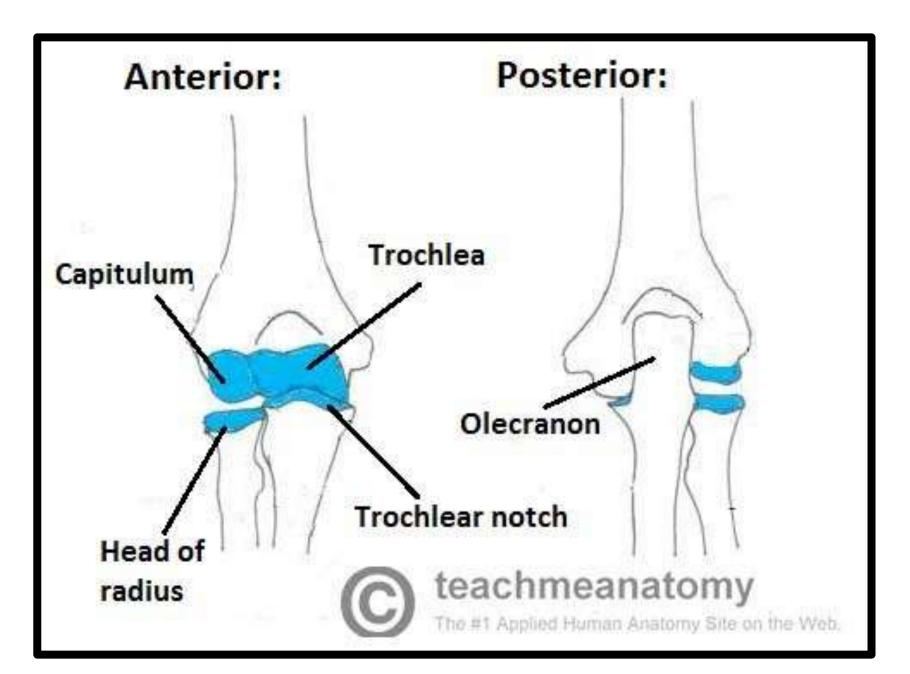

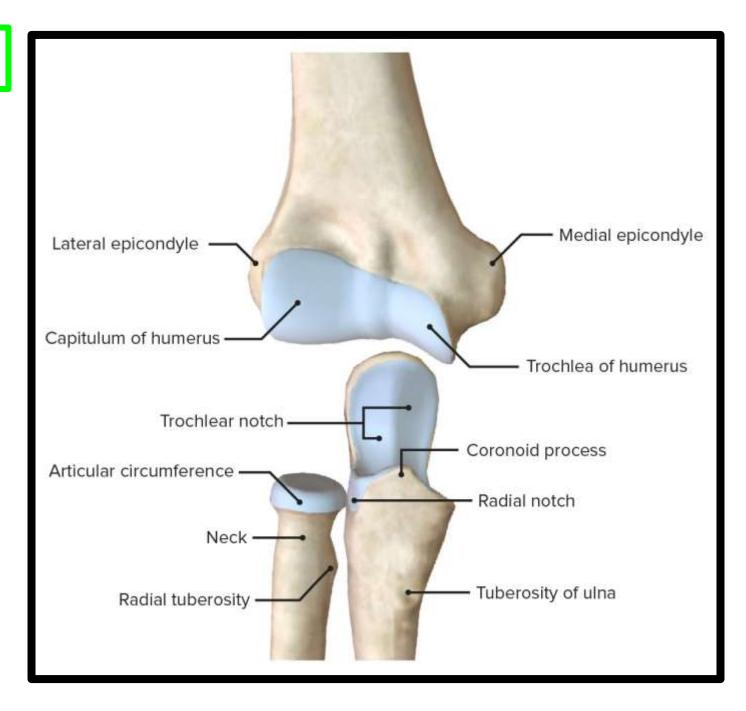

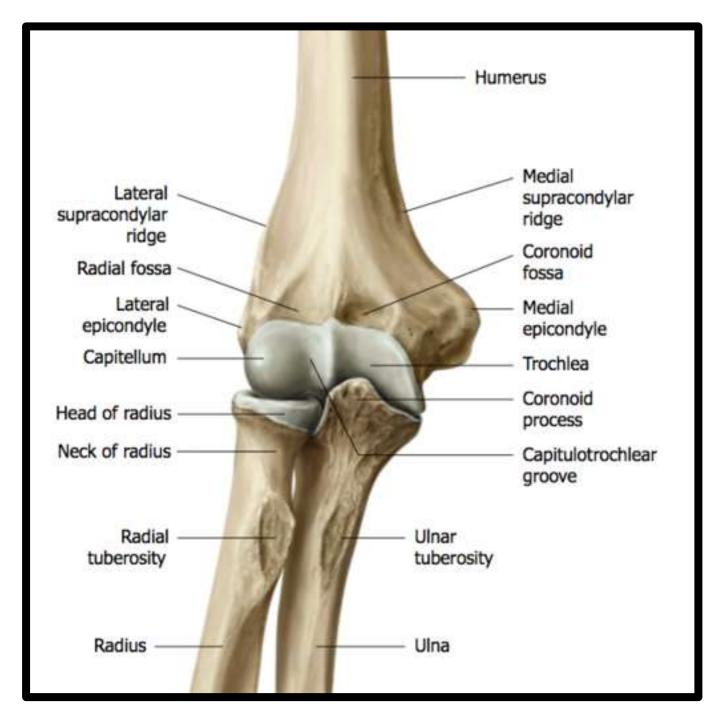

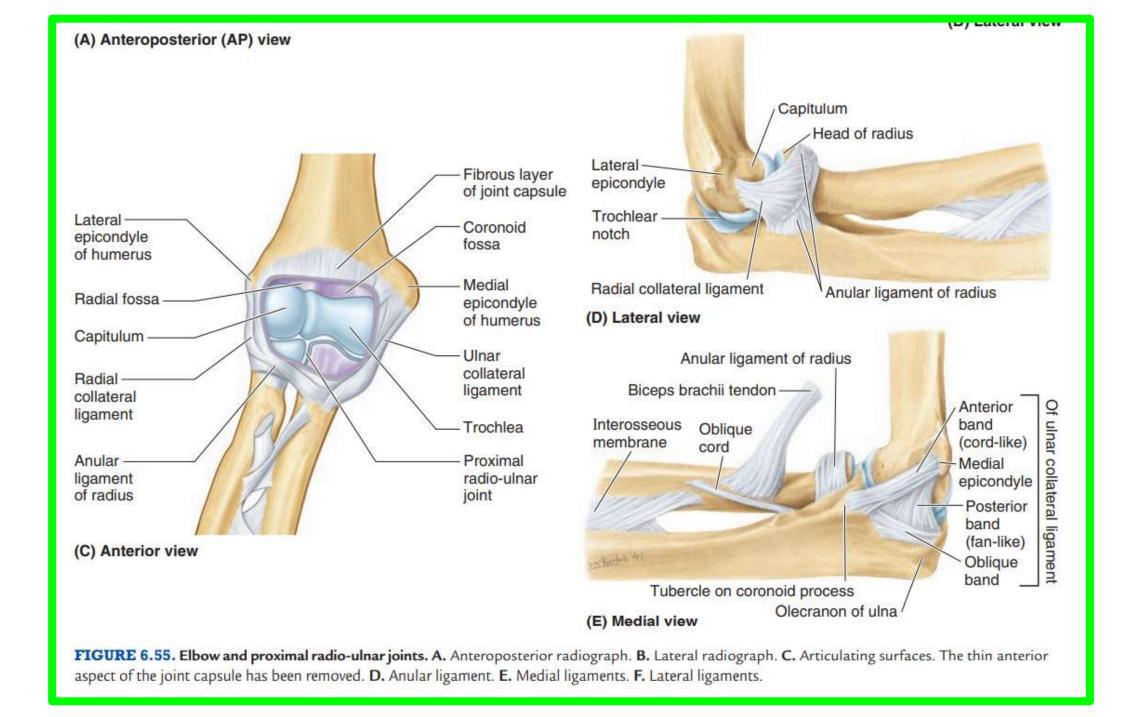

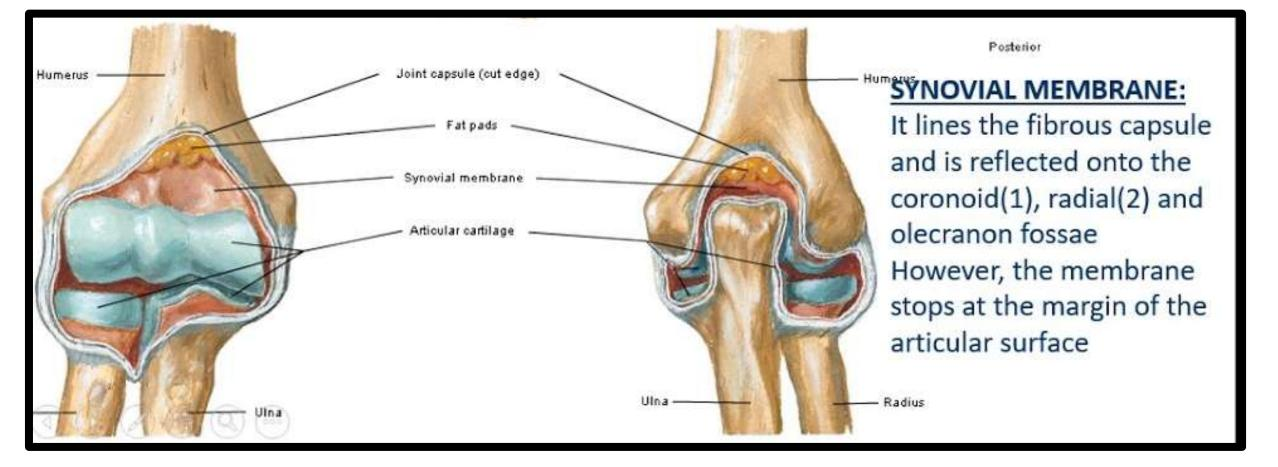

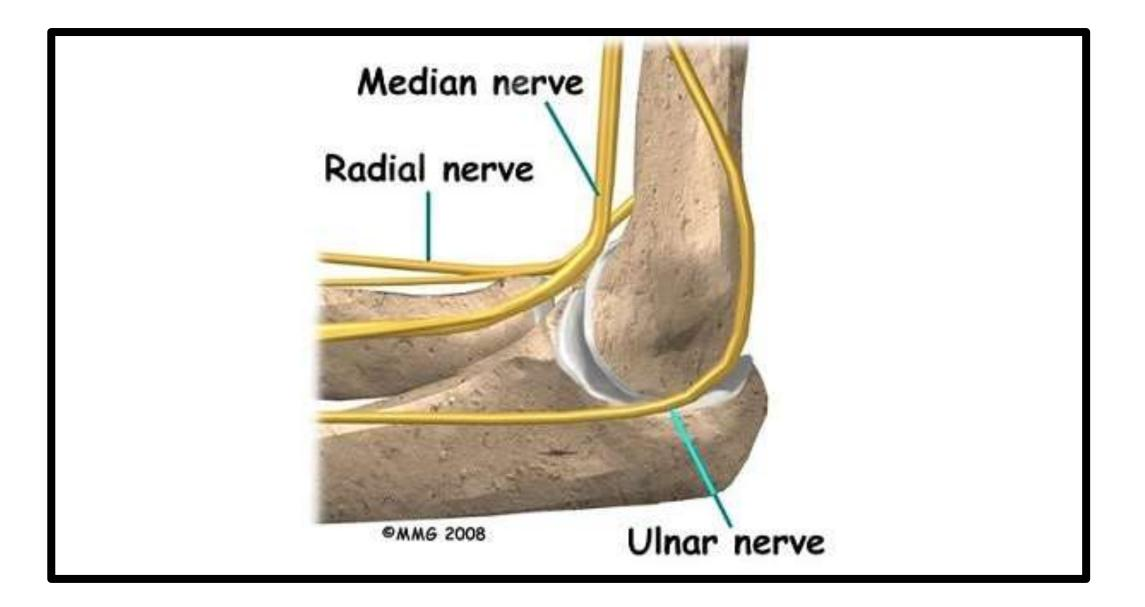

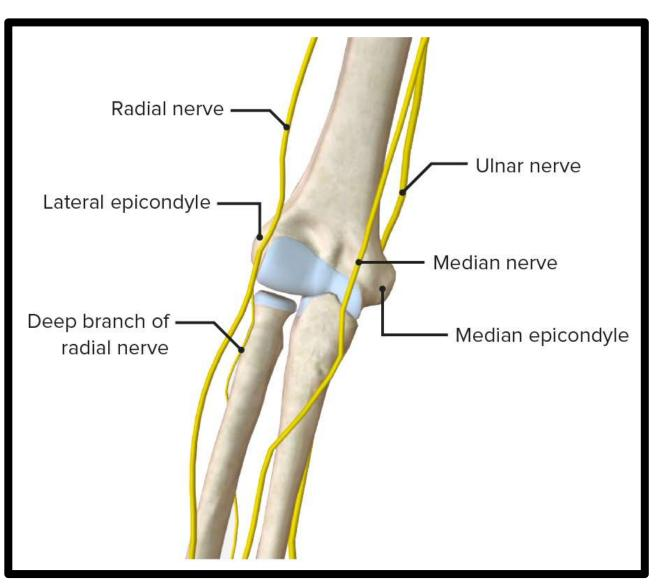

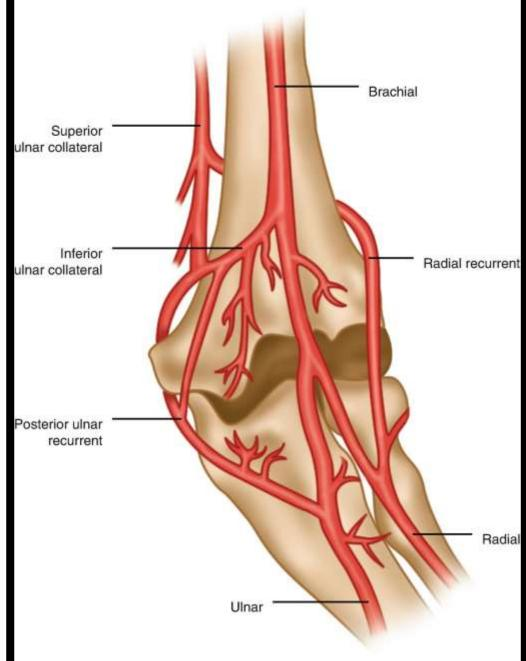

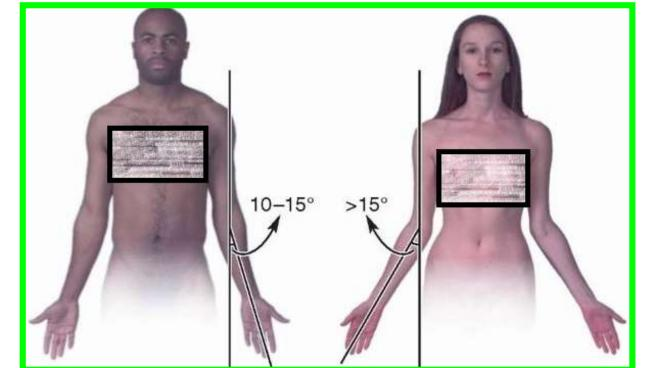

#### **Carrying angle of elbow joint**

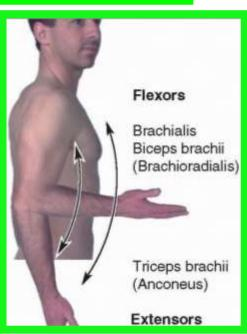

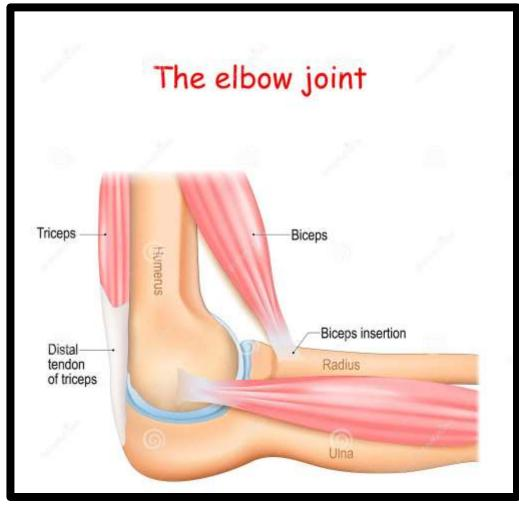

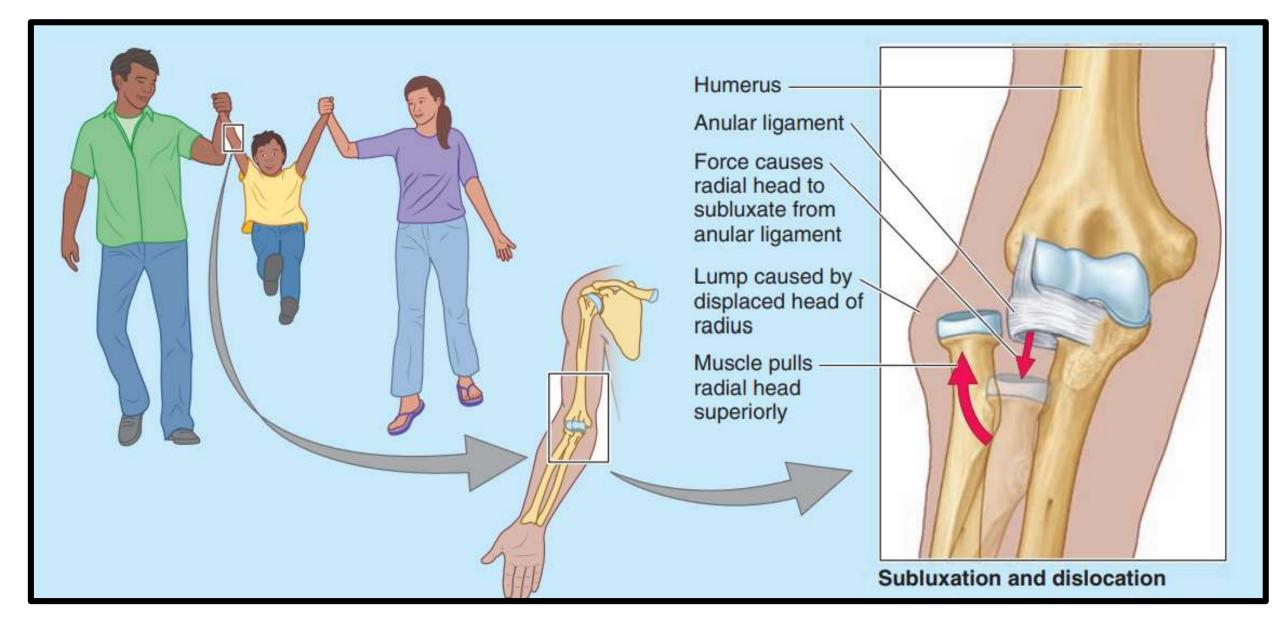

### **Proximal Radioulnar Joint**

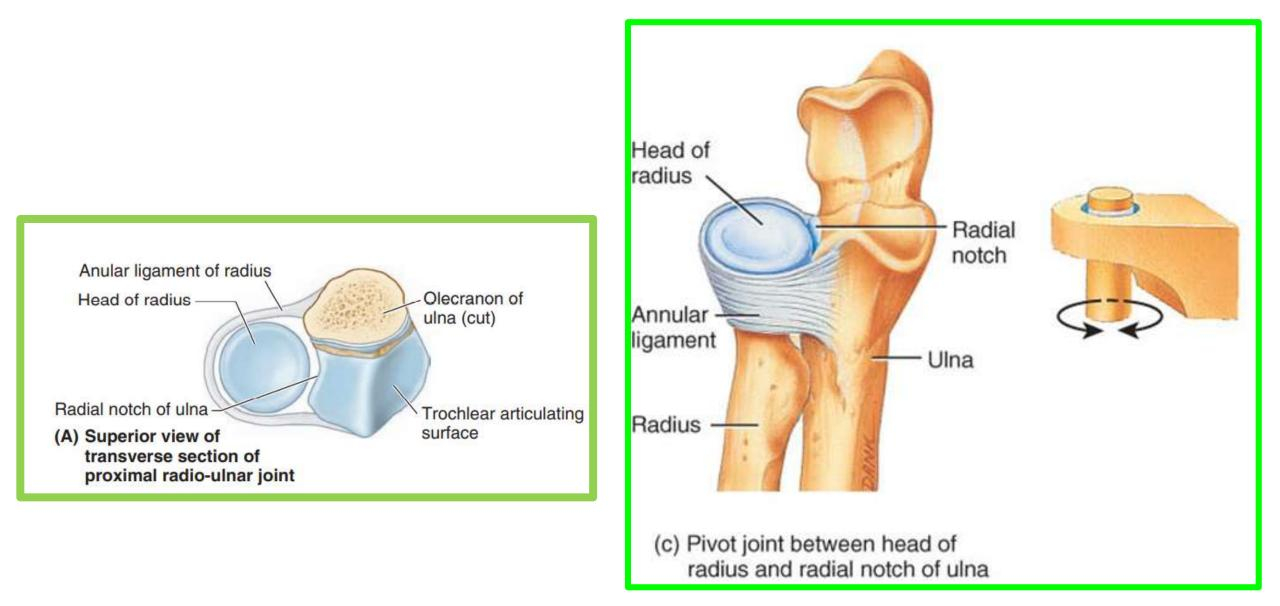

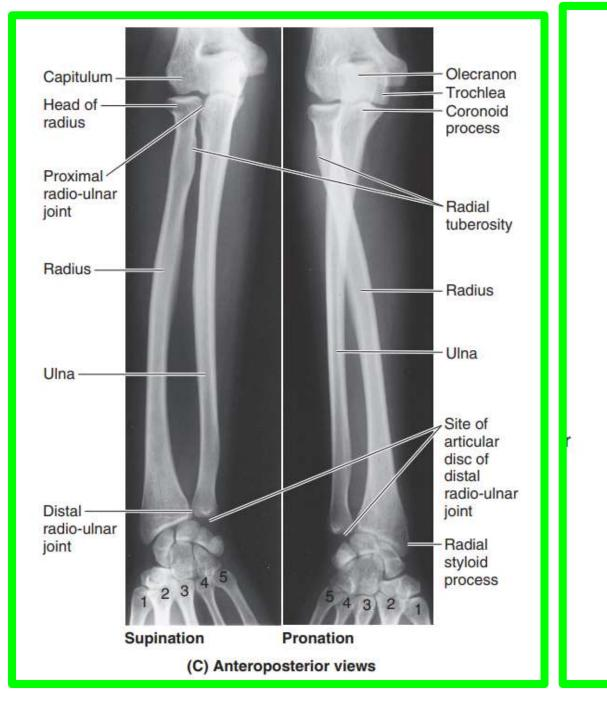

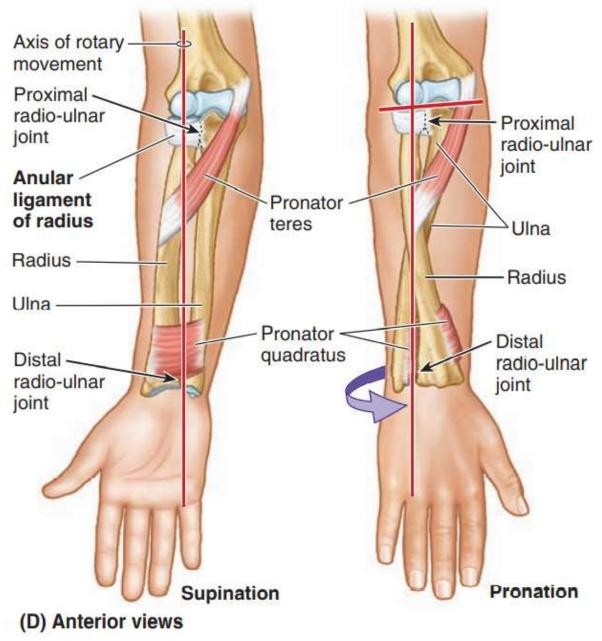

### **Distal Radioulnar Joint**

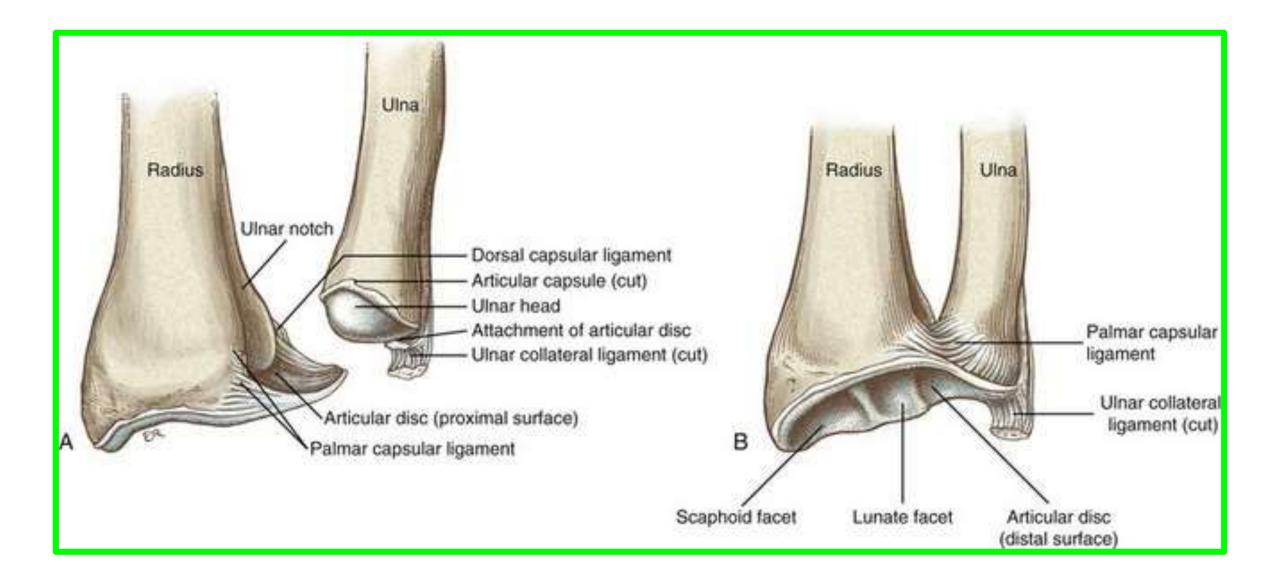

# **Distal Radioulnar Joint**

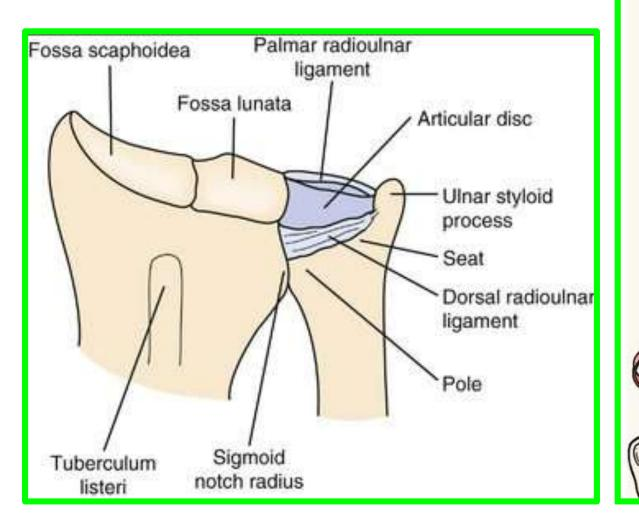

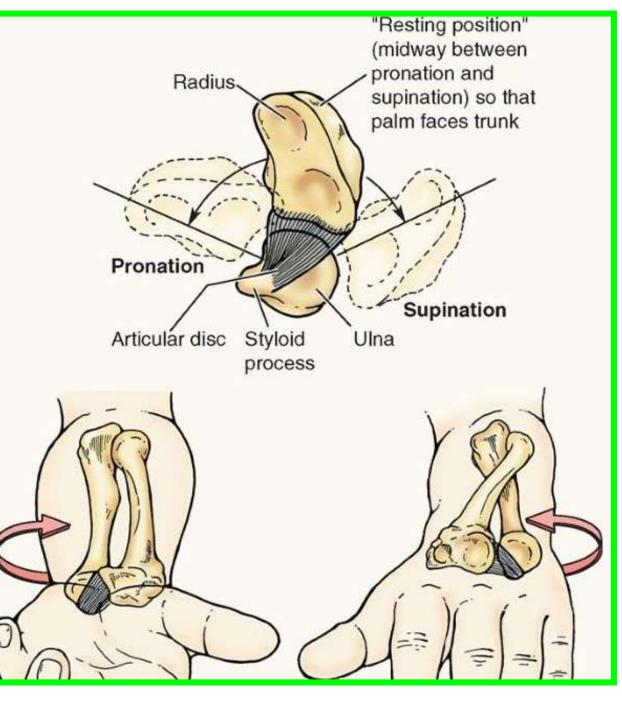

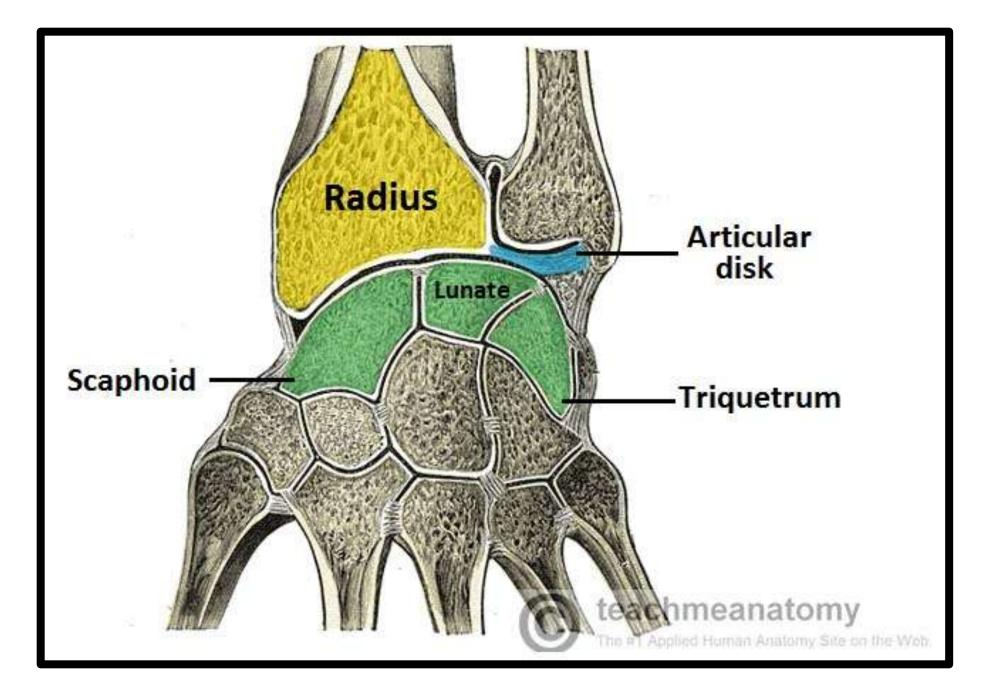

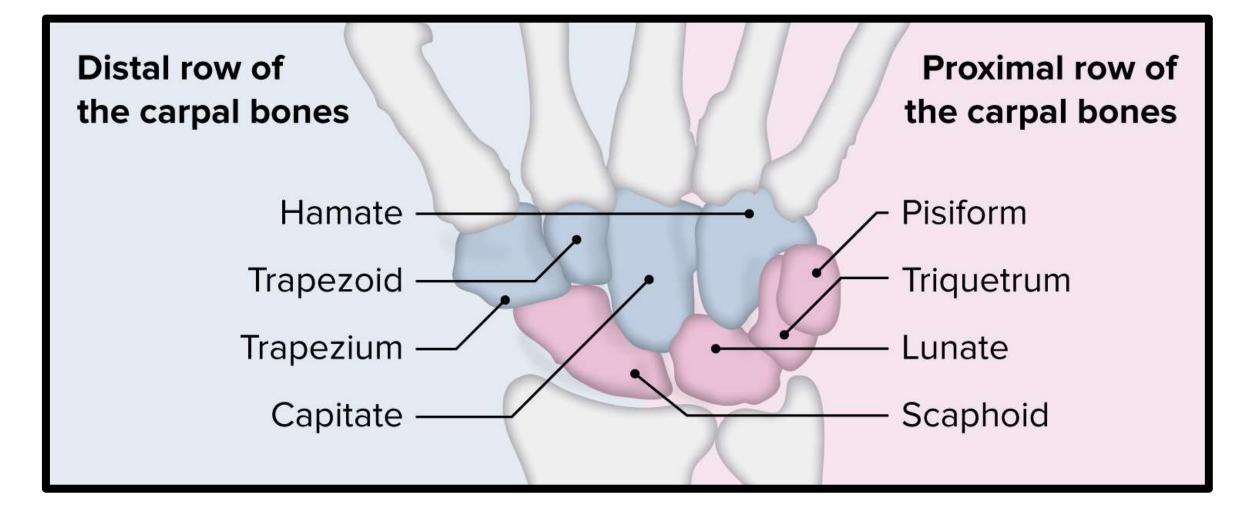

#### Palmar Radiocarpal Ligament

#### **Radial Collateral Ligament**

(Runs from the radius to the scaphoid and trapezium

#### Ulnar Collateral Ligament

(Runs from the ulna to the triquetrum and pisiform)

#### teachmeanatomy

The #1 Applied Human Anatomy Site on the Web.

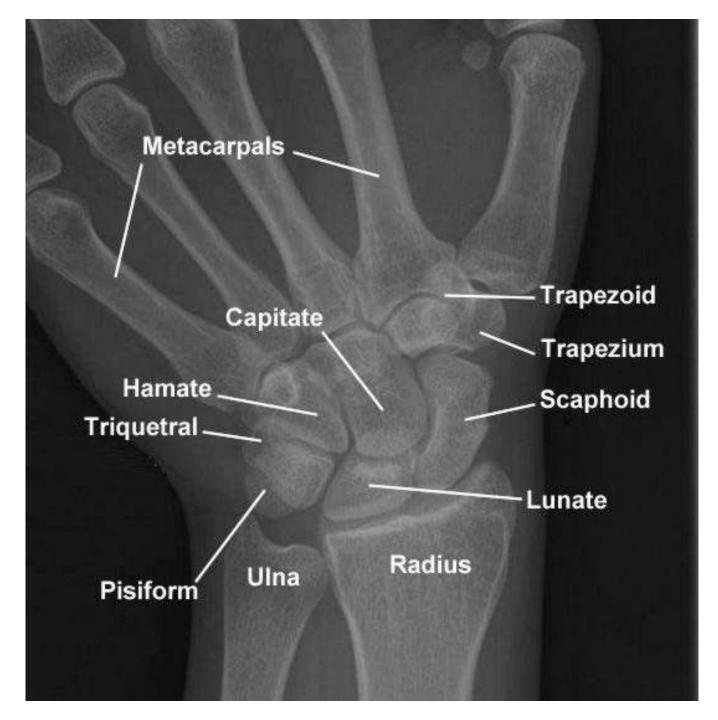

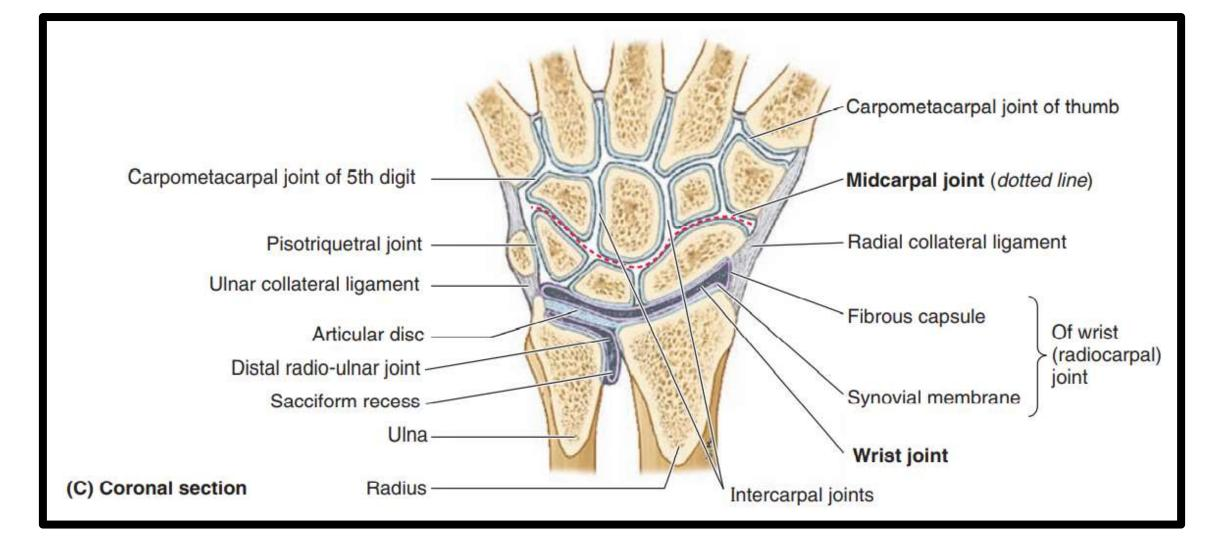

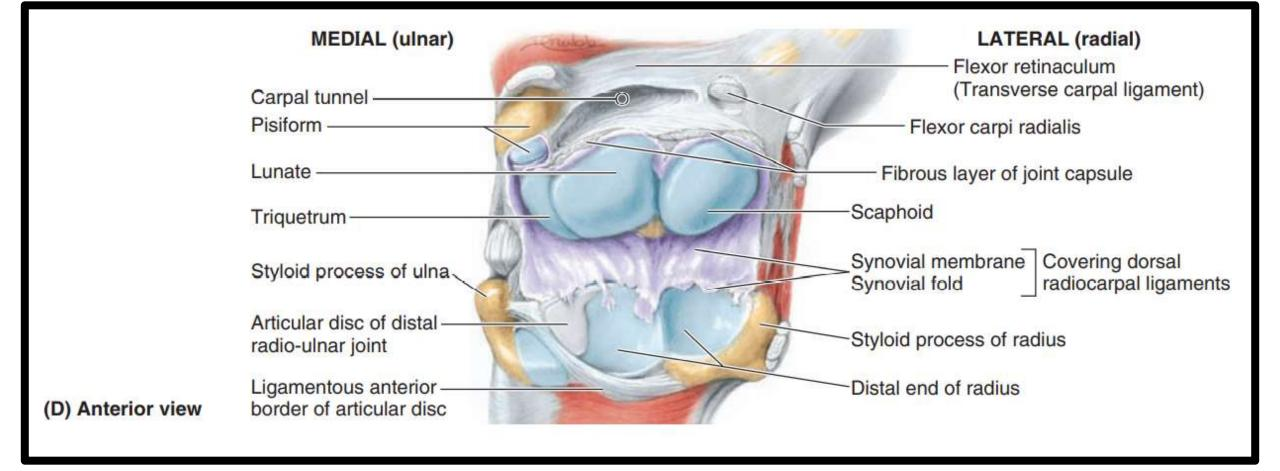

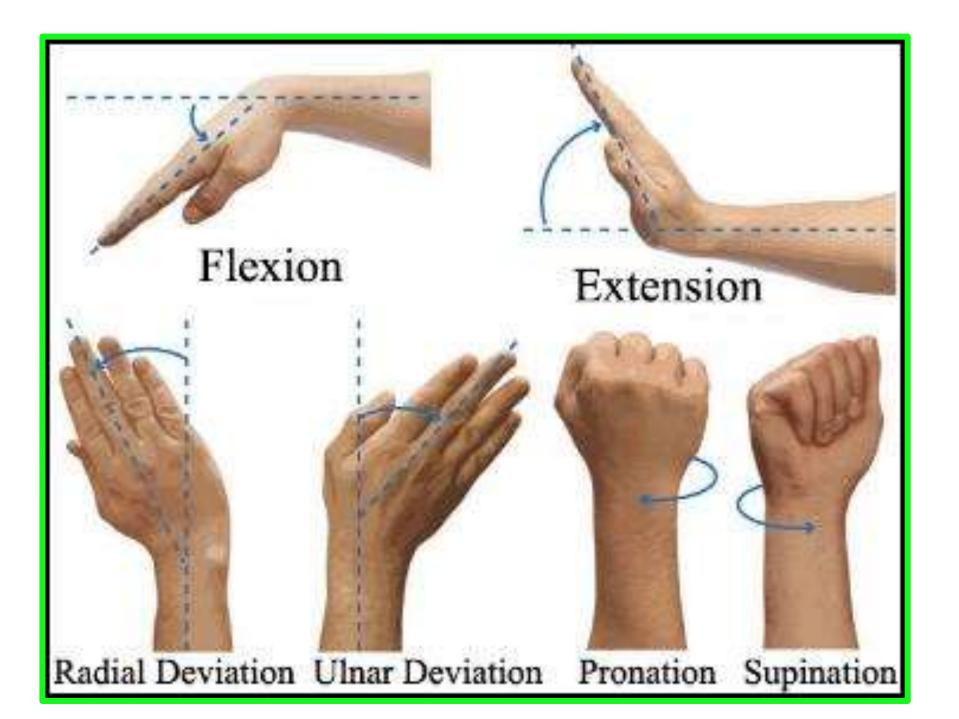

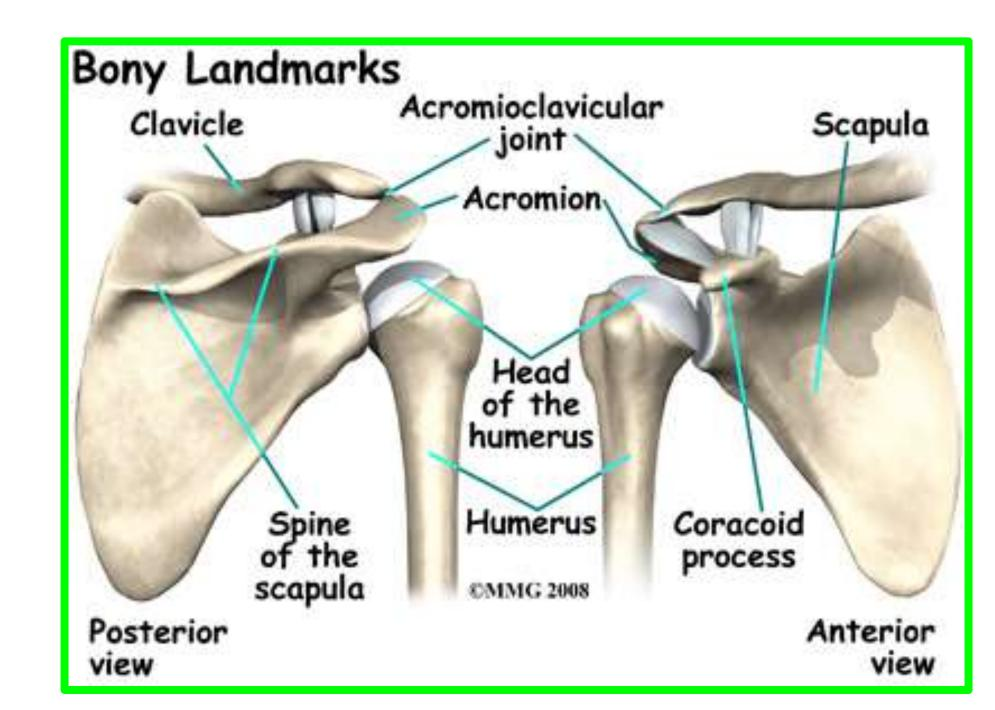

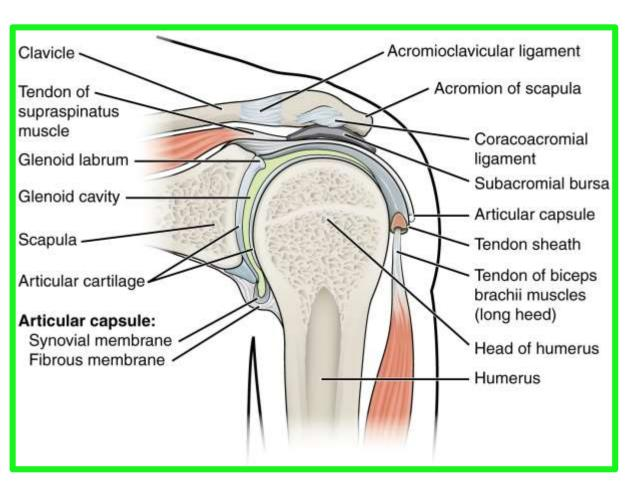

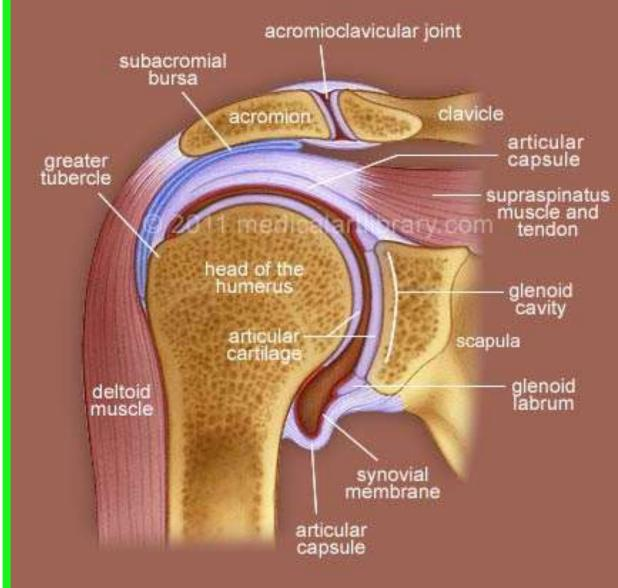

© 2011 medicalartlibrary.com

The transverse humeral ligament The coracohumeral ligament The glenohumeral ligaments The coracoacromial ligament









