## HISTOLOGY OF GASTROINTESTINAL TRACT

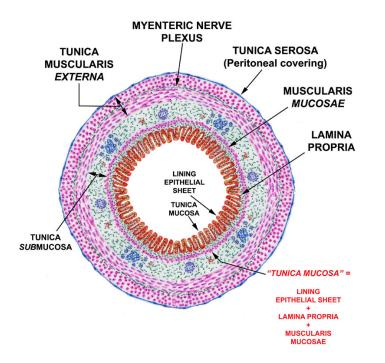

## Dr. AMAL ALBTOOSH

# Histology of the Digestive System

#### **Basic Histological Layers:**

- 1. Mucosa:
  - a. Epithelium
  - b. Lamina Propria
  - c. Muscularis Mucosae
- 2. Submucosa: Submucosal plexus "Plexus of Meissner"
- Muscularis: Myenteric plexus
  "Plexus of Auerbach
- 4. Serosa

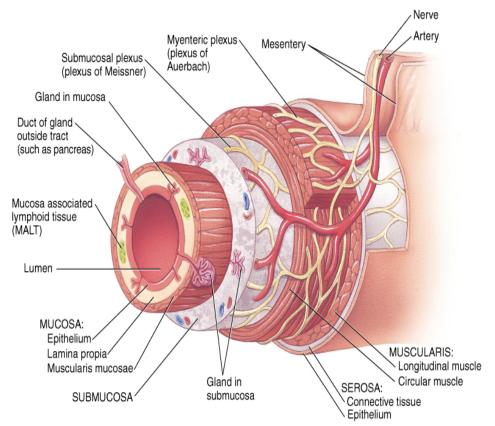

© John Wiley & Sons, Inc.

# Histology of the Mucosa

Organ	Epithelium
Mouth	Nonkeratinized Stratified Squamous
Pharynx	Nonkeratinized Stratified Squamous
Esophagus	Nonkeratinized Stratified Squamous
Stomach	Simple Columnar
Small Intestine	Simple Columnar
Large Intestine	Simple Columnar
Anus	Nonkeratinized Stratified Squamous

## Histology of the Mucosa

Organ	Folds of the epithelium
Esophagus	none
Stomach	L: Rugae, S: gastric pits
Small Intestine	L: Plicae circulares, Villi S: Crypts of Lieberkuhn, microvilli
Large Intestine	L: Haustra S: Intestinal glands

## Histology of the Submucosa

Organ	Specialized structures
Esophagus	Submucosal mucous glands
Stomach	None
Duodenum	Brunner's glands
lleum	Peyer's Patches
Large Intestine	None

## Histology of the Muscularis

Organ	Smooth muscle layers
Esophagus	2, circular and longitudinal
Stomach	3, oblique, circular, and longitudinal
Small Intestine	2, circular and longitudinal
Large Intestine	2, circular and longitudinal

## Histology of the Serosa

Organ	Serosa
Esophagus	Adventitia due to the fact that the esophagus is not in a cavity
Stomach	Visceral Peritoneum
Small Intestine	Visceral Peritoneum
Large Intestine	Visceral Peritoneum
Anus	Adventitia

#### Oesophagus

- Mucosa: Stratified squamous non keratinized epithelium
- Submucosa: contains Meissner's plexus and oesophageal glands
- Muscularis externa:

Upper one-third: skeletal fibres Middle one-third: mixed fibres Lower one-third: smooth fibres

• Adventitia: loose areolar connective tissue

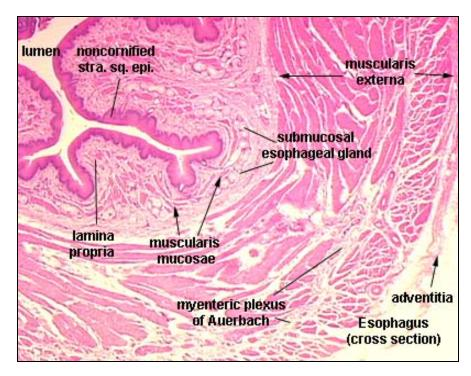

#### Oesophagus

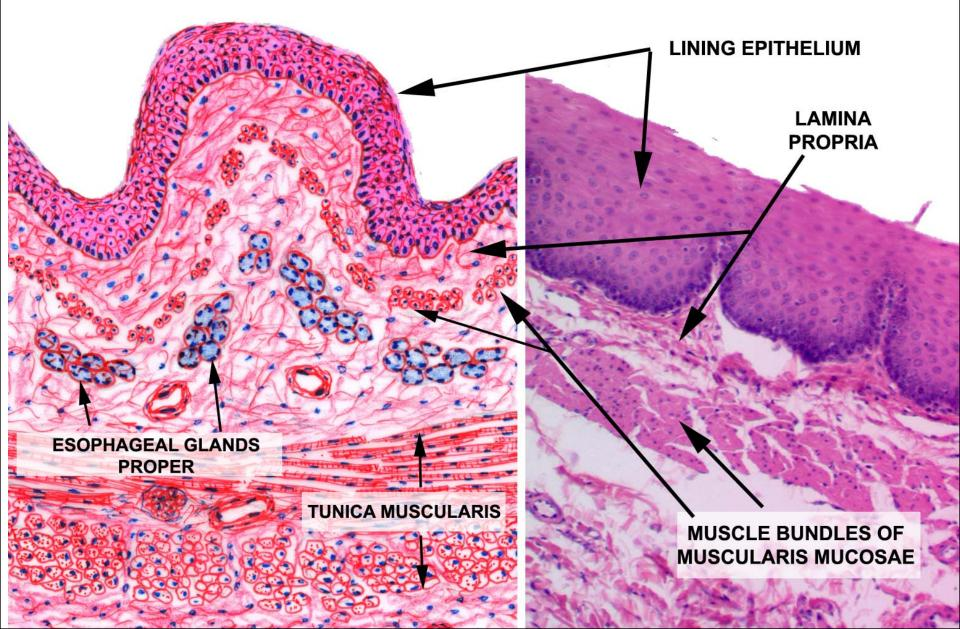

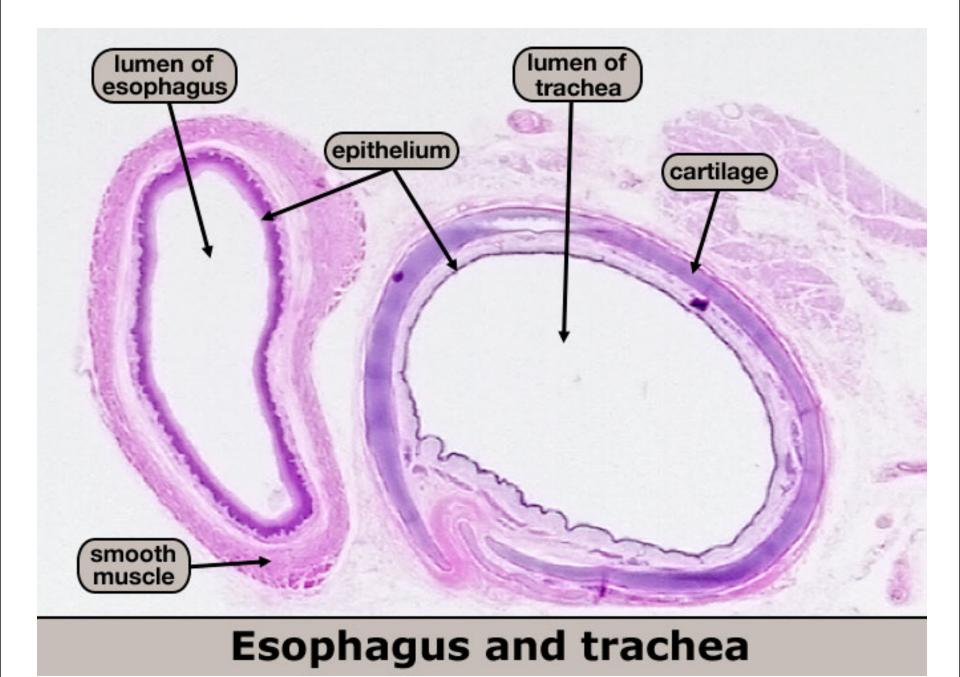

#### Stomach

- Mucosa: simple columnar epithelium and presence of gastric pits.
- Stomach is divided into three histological regions on the basis of nature of glands:
- ➤Cardiac region
- Fundic region (fundus & body)
- ➢Pyloric region

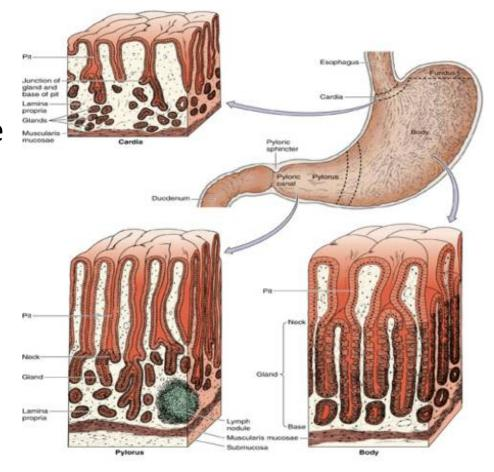

## Stomach (Cardiac Region)

- Mucosa: simple columnar with oval nuclei, mucous secreting cardiac glands in lamina propria.
- Submucosa: connective tissue.
- **Muscle layer:** inner circular, outer longitudinal.
- Serosa: simple squamous epithelium

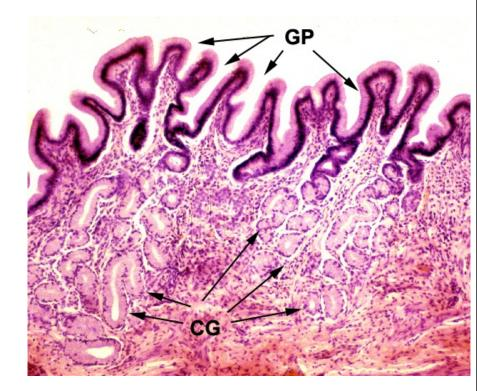

## Stomach (Fundic Region)

• **Mucosa:** simple columnar with oval nuclei, presence of gastric glands in lamina propria.

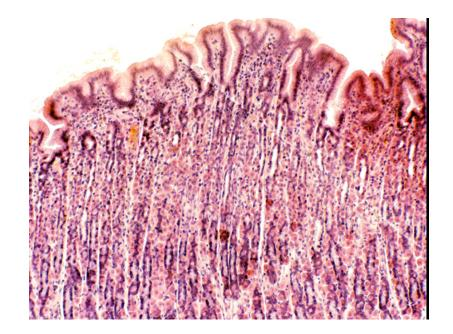

## Stomach (Fundic Region)

#### **Cells of fundic region:**

- Mucous neck cells
- Parietal (oxyntic) cells
- Chief (peptic/zymogen) cells
- Enteroendocrine cells
- Undifferentiated cells

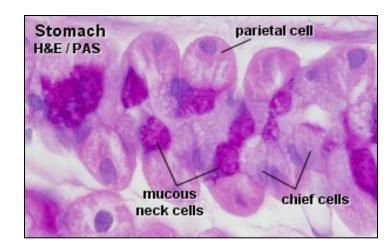

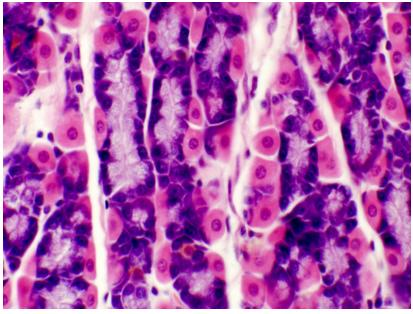

#### Cells of fundic region

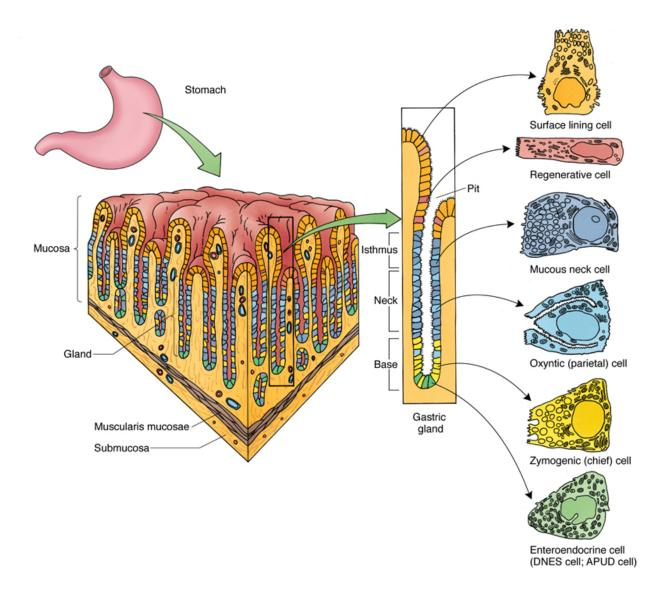

#### Cells of fundic region

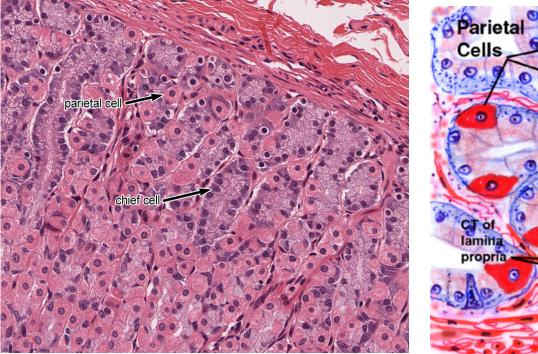

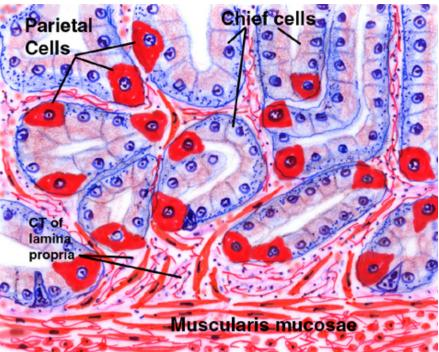

## Stomach (Fundic Region)

- Submucosa: contains blood vessels, lymphatics and Meissner's plexus.
- Muscularis Externa: an inner oblique (absent in pylorus), middle circular and outer longitudinal layer.
- Serosa: consist of surface layer of flattened mesothelial cells resting on a thin layer of loose connective tissue with blood vessels and lymphatics.

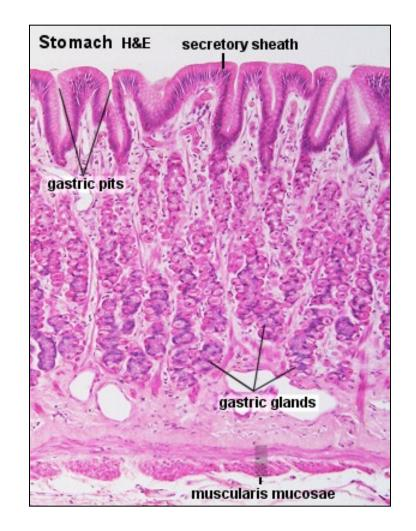

### Stomach (Pyloric Region)

- Mucosa: pyloric glands in lamina propria & deeper gastric pits extending half the thickness of mucosa.
- Muscularis Externa: inner circular (thickened to form pyloric sphincter) and outer longitudinal layer.
- Submucosa & Serosa: same as in fundic part.

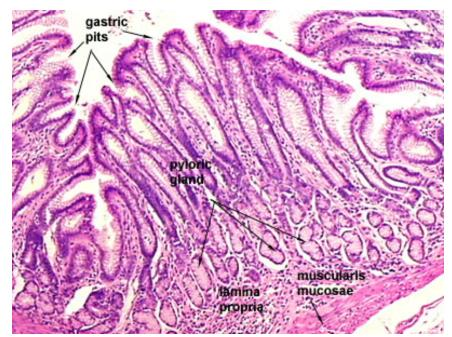

#### Stomach (Pyloric Region)

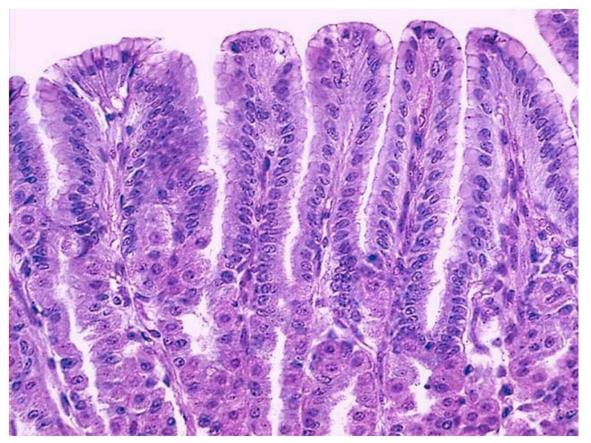

Copyright @ 2013 Wolters Kluwer Health | Lippincott Williams & Wilkins

#### **Pyloric Glands**

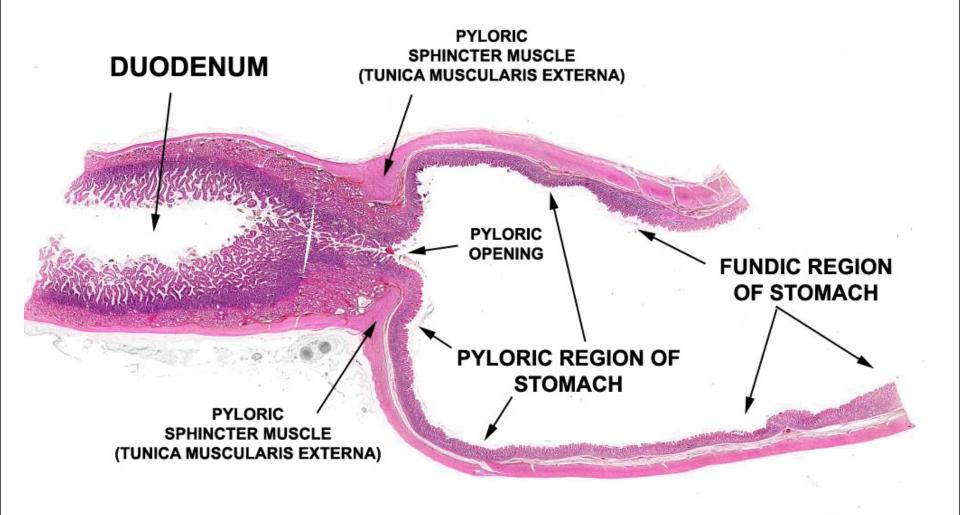

### **Small Intestine**

It is divided into duodenum, jejunum and ileum.

- Mucosa: characteristic features-
- ✓ Plicae circularis (valves of Kerkring)
- ✓Villi & Microvilli
- ✓ Goblet cells (few)
- ✓ Crypts of Lieberkuhn (intestinal glands)
- ✓ Glands are lined by columnar cells, goblet cells, Paneth cells & enteroendocrine cells

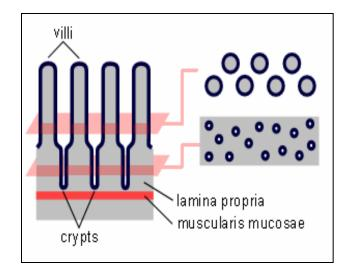

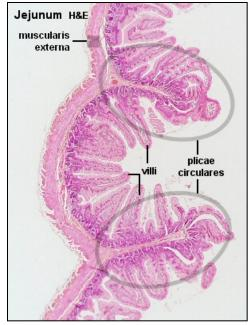

#### **Small Intestine**

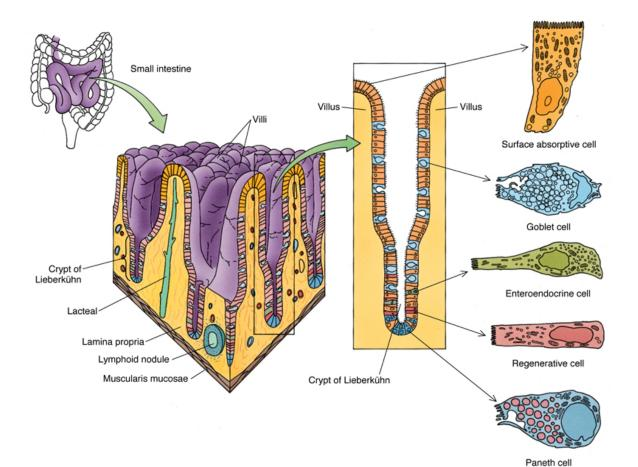

#### **Small Intestine**

- Submucosa: contains blood vessels, lymphatics and Meissner's plexus.
- Muscularis externa: Outer longitudinal and inner circular layers of smooth muscle.
- Serosa/Adventitia

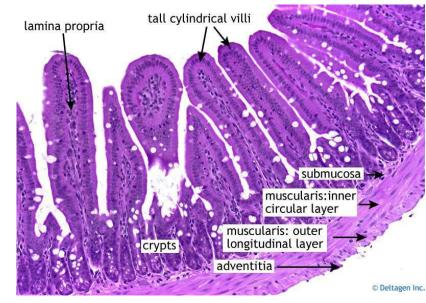

#### Duodenum

#### **Presence of Brunner's glands in submucosa**

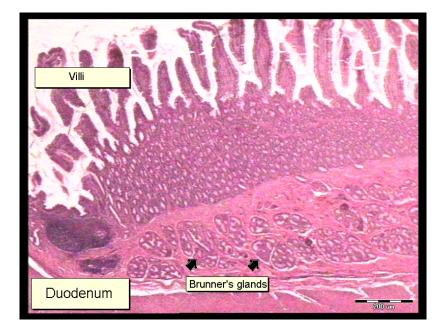

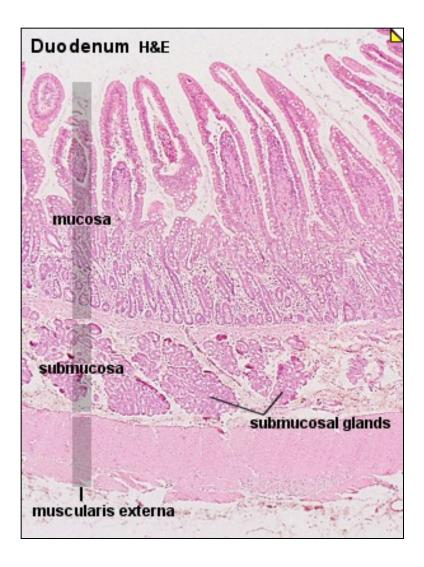

# High power view of the Duodenal Mucosa

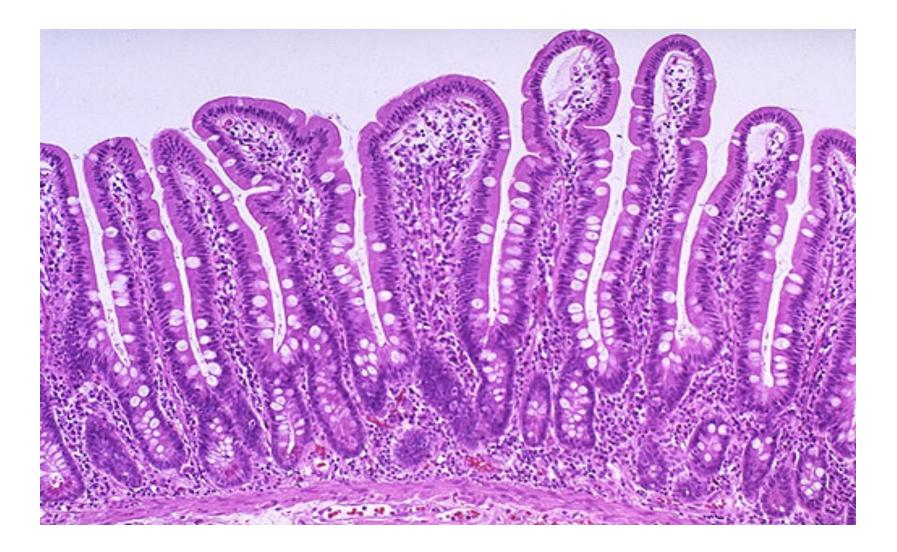

### Jejunum

- Villi are tongue shaped.
- Absence of Brunner's glands.

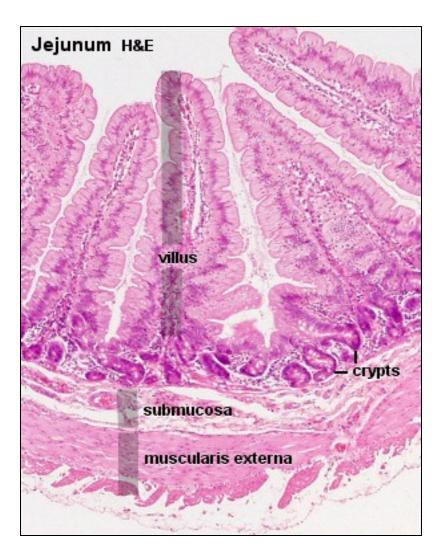

#### lleum

- Presence of lymphoid aggregations in lamina propria known as Peyer's patches.
- Villi are short & finger like.

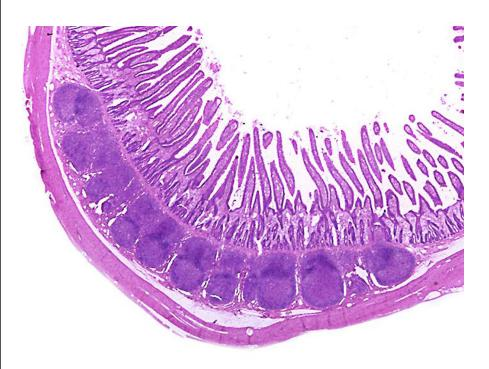

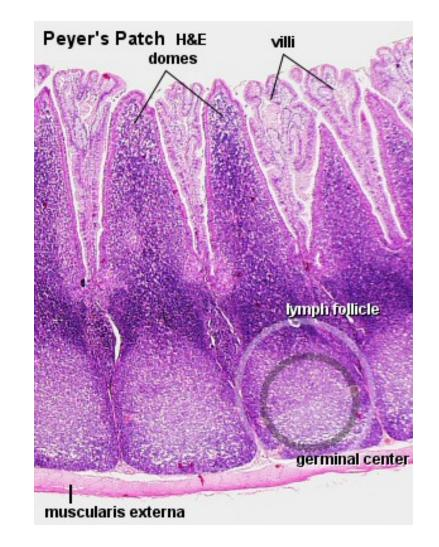

#### Large Intestine

- It consists of: appendix, colon, rectum and anal canal.
- Mucosa: Absence of Plicae circulares and villi

Presence of MicrovilliPresence of Crypts of LieberkuhnPresence of Goblet cells in large number

- Submucosa
- Muscularis externa:

Inner circular layer - thin compared to small intestine. Outer longitudinal layer- forms **Taenia coli**.

 Adventitia: Appendices epiploicae (peritoneum forms pouch like processes filled with fat)

## Magnified view of a villus

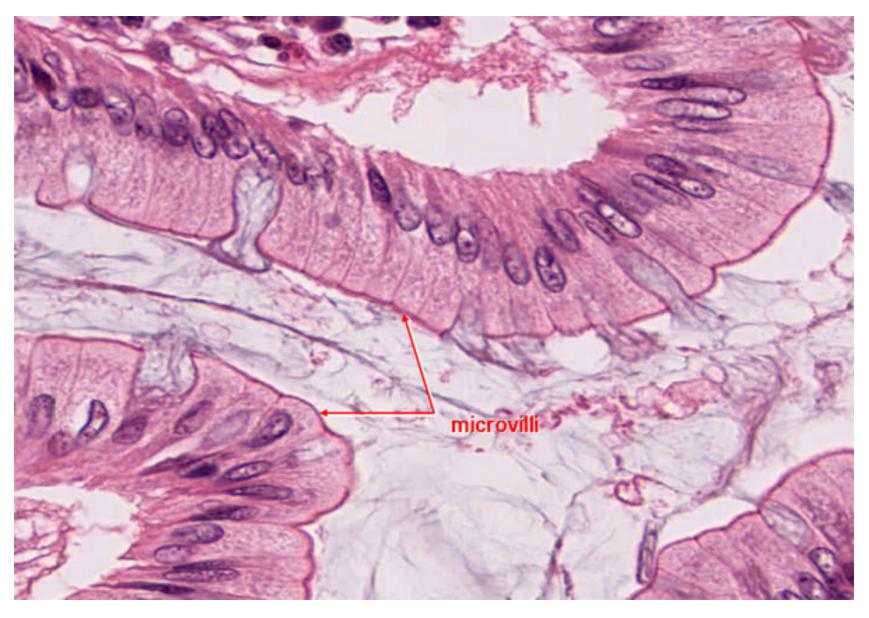

#### Large Intestine

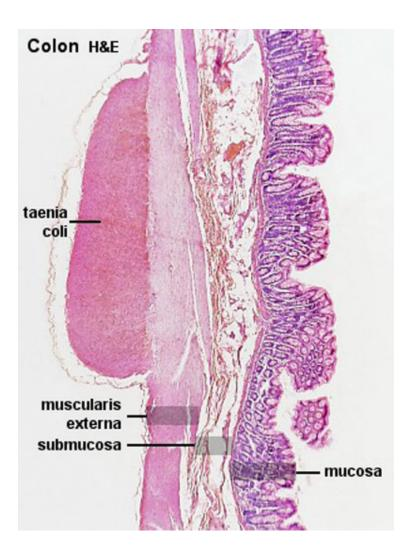

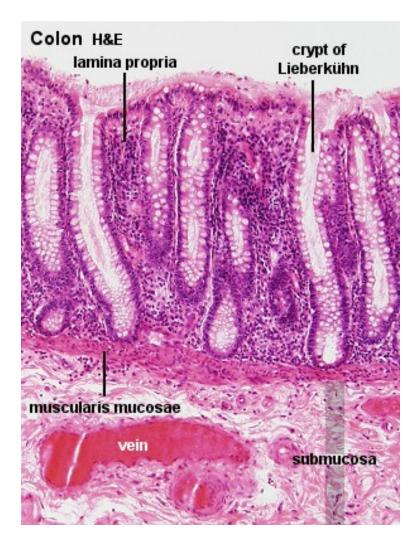

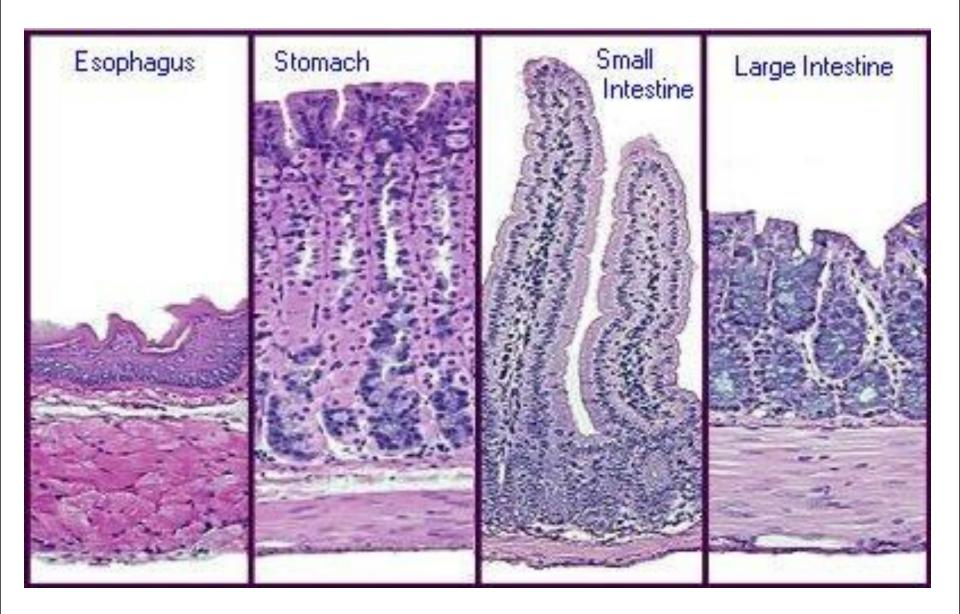

#### liver

- The liver, the largest gland in the body weighing as much as 1.5 kg, is composed of a single type of parenchymal cell, the hepatocyte.
- ✓ The central vein (CV) of the liver is lined by endothelial cells, that are continuous with those lining the liver sinusoid where these sinusoids open IOI into the central vein.
- ✓ Observe the bile duct IBDI and a branch of the portal vein IHVI in a relatively large portal area.

