Medium sized Mascular artery /Basilar artery

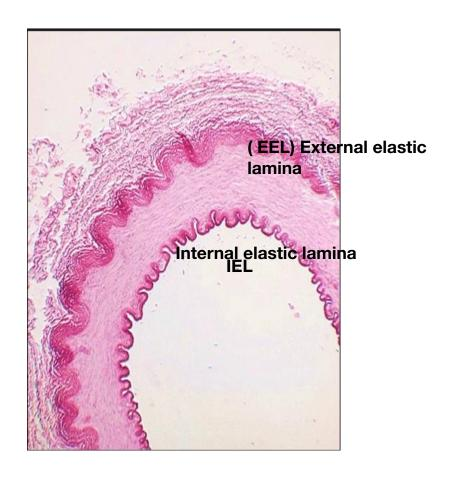

Thymus/ lymphoid organ / gland

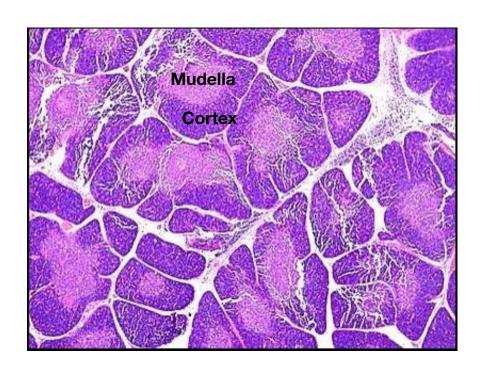

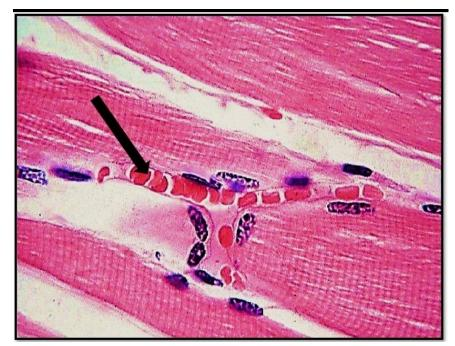

Capillary in skeletal muscle

MALT / mucousa associated lymphoid tissue/ ileum

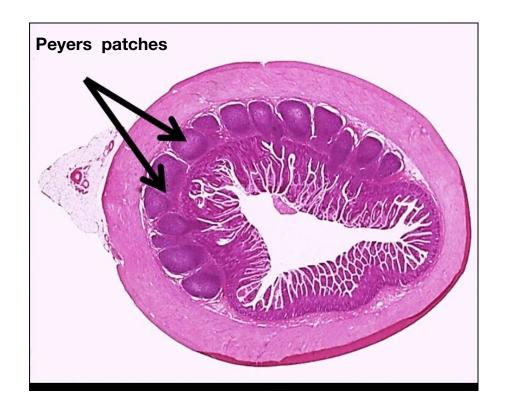

Splenic nodule

White pulp composed of lymphoid aggregates surrounded with red pulp

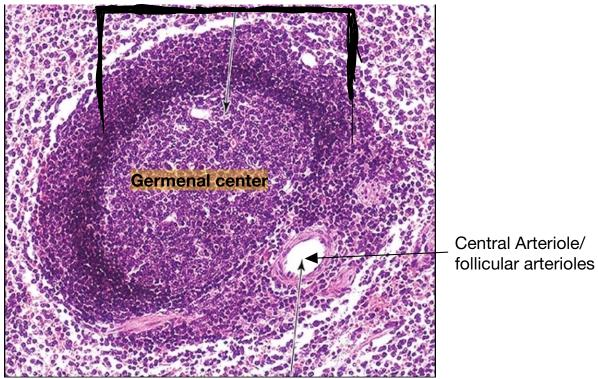

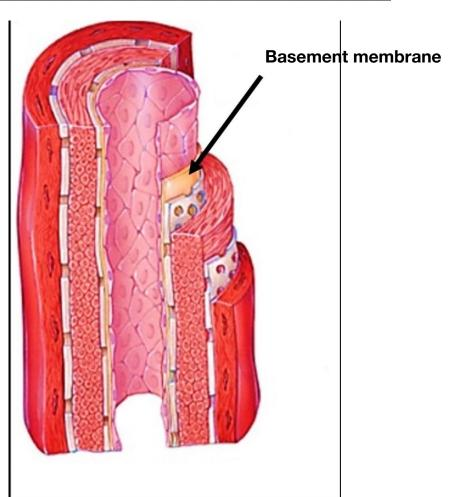



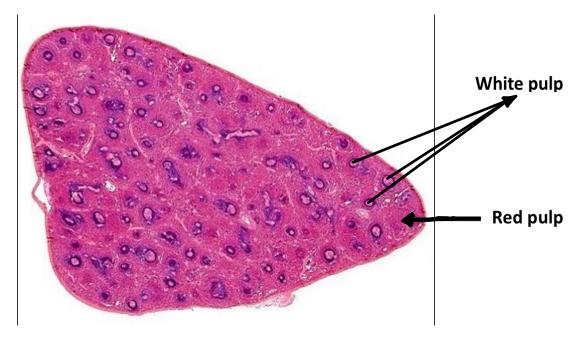

Spleen

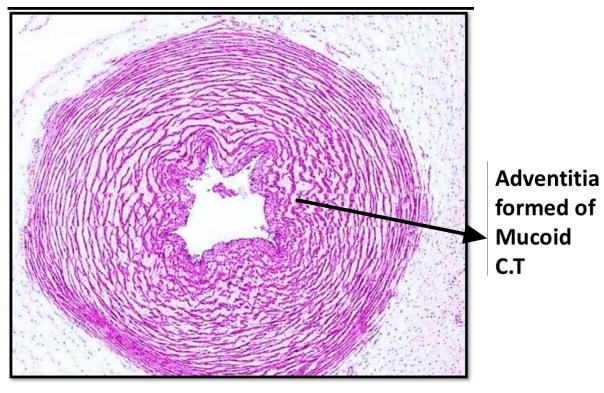

Umbilical cord /umbilical artery

The lining epithelium is cuboidal rather than the usual flat squamous

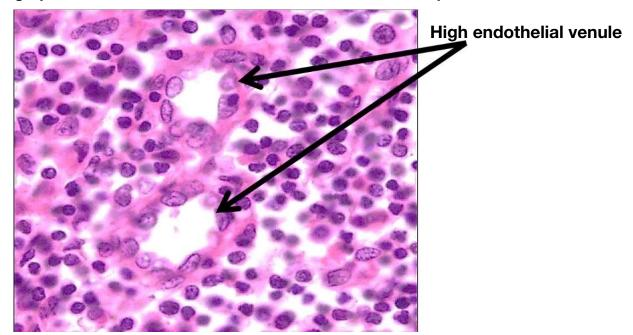

Small intestine/Villus / lacteal

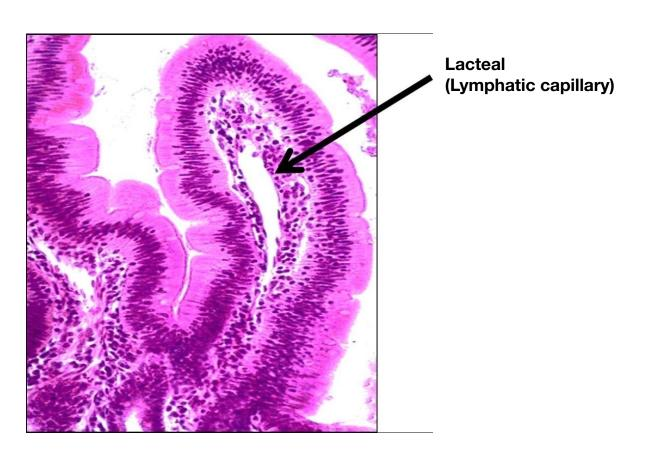

Aorta/ large Elastic arteries

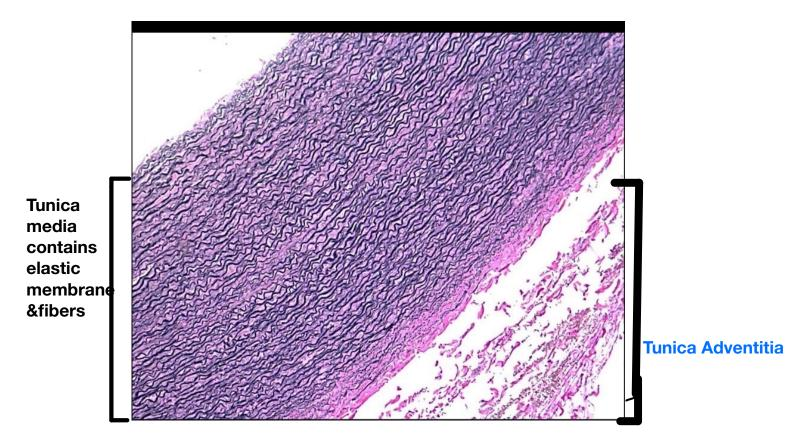

MALT / Appendix

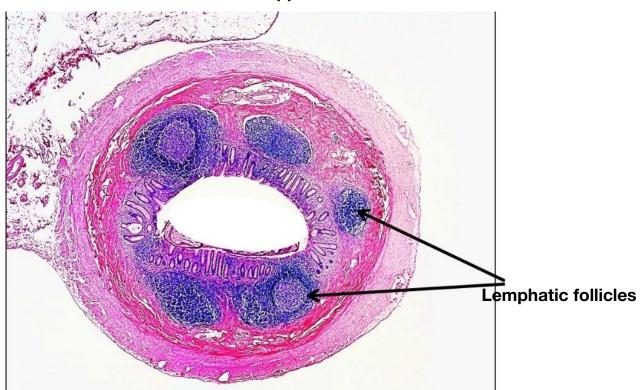

Medium sized artery and vein

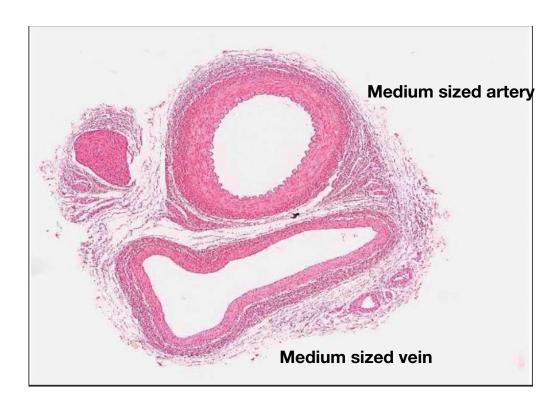

Arteriole / venule

