## PHARYNGEAL APPARATUS

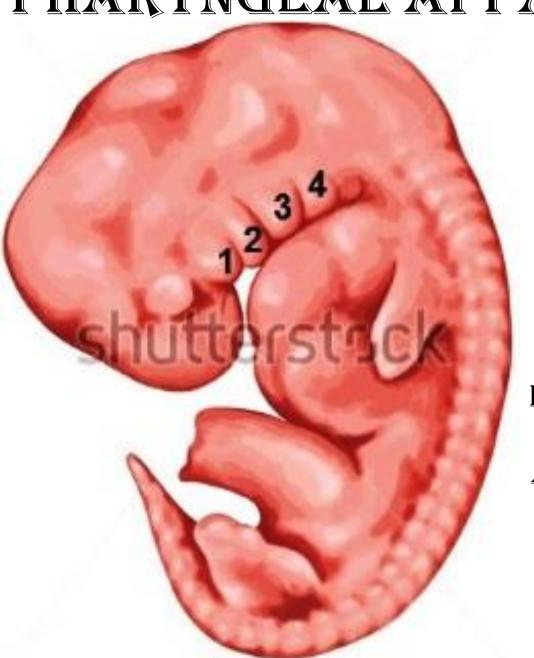

BY
DR ABULMAATY MOHAMED
ASSISTANT PROFESSOR
ANATOMY & EMBRYOLOGY
MUTAH UNIVERSITY

# REV.

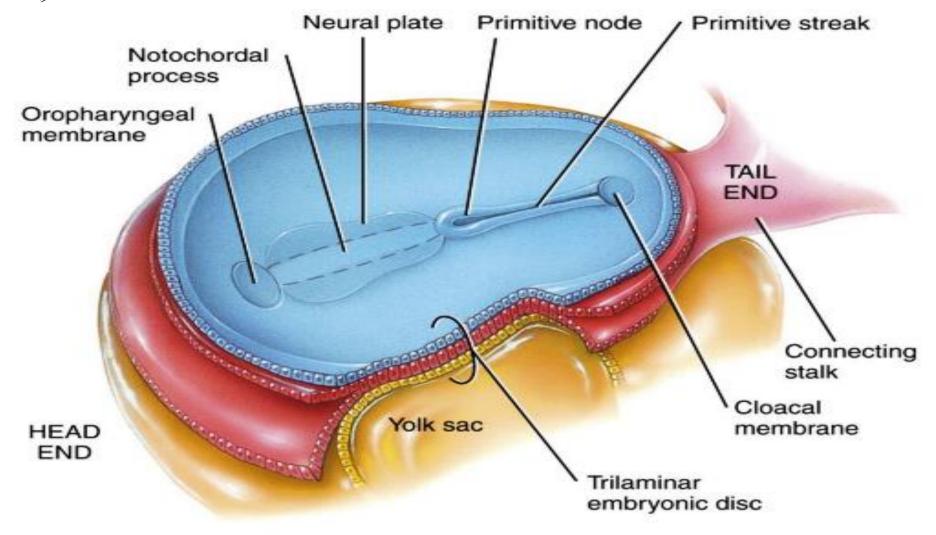

 (a) Dorsal and partial sectional views of trilaminar embryonic disc, about 16 days after fertilization

# REV.

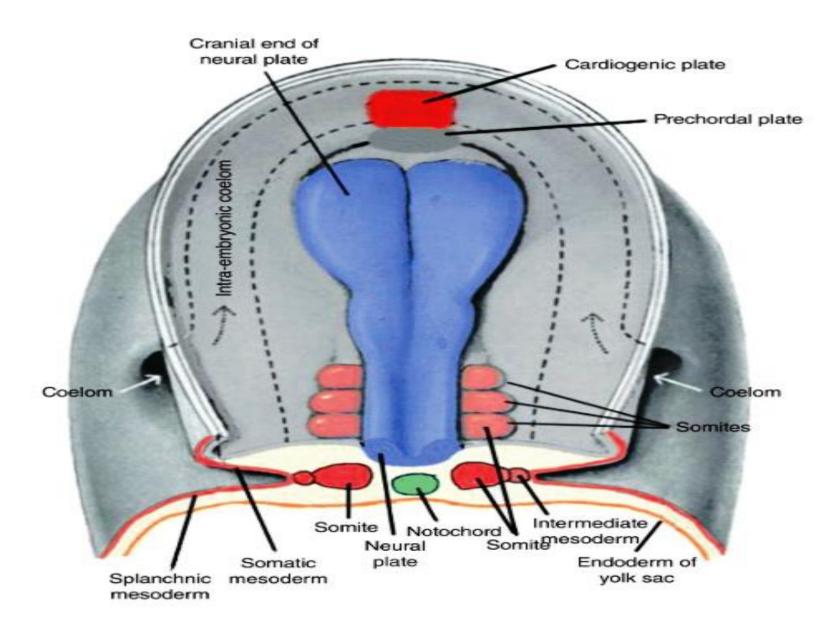

REV. Amniotic cavity **Amniotic** Notochord Neural tube cavity Neural plate(tube) Notochord Ectoderm -Ectoderm Oropharyngeal membrane (prechordal plate) Endoderm YS Heart Prechordal Endoderm plate YS Cardiogenic plate Amniotic cavity Notochord Amniotic cavity Oropharyngeal membrane Notochord Endoderm Endoderm Foregut Hindgut Midgut Hindgut Midgut Heart Endoderm Heart Yolk p.c. Yolk stalk stalk Stomodeum Cloacal YS Stomodeum membrane Septum Cloacal Ectodermal surface of transversum Septum ruptured oropharyngeal membrane membrane transversum

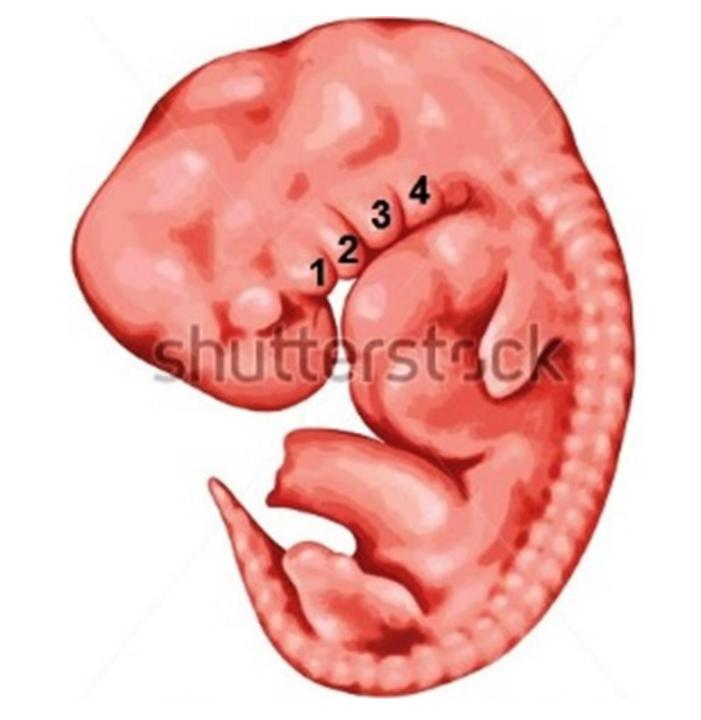

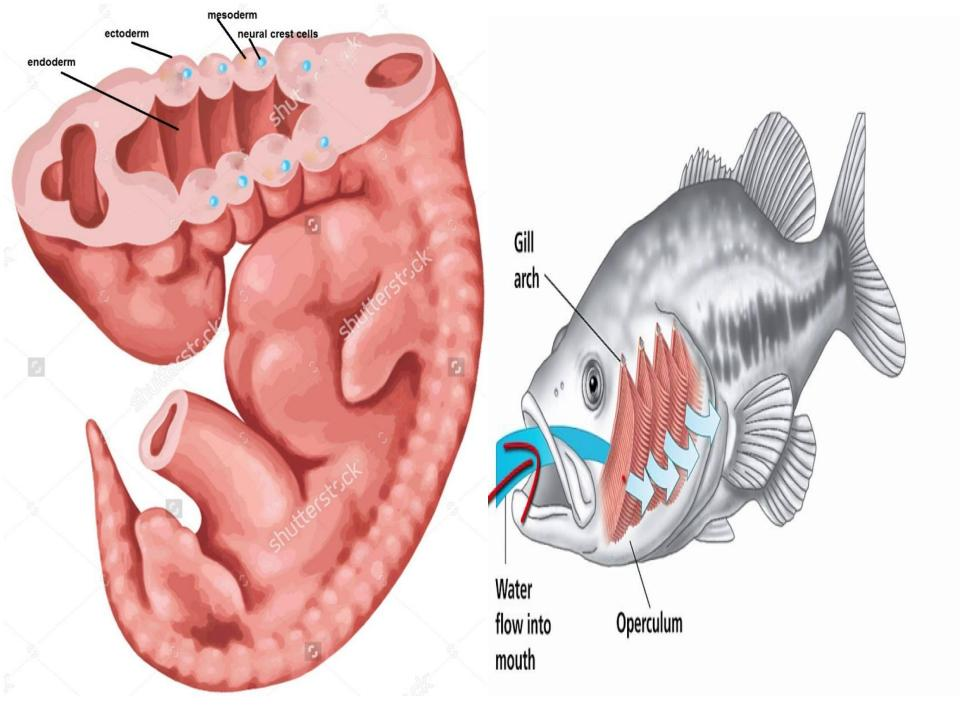

**Def.:** 6 pairs of cylindrical thickenings in side wall of primitive pharynx

#### **Formation:**

- thickening of the mesoderm
  in side wall of primitive pharynx
  at 6 sites
- neural crest cells migrate to
   the core of mesoderm of the arch

Structure: from inside to outside

- endoderm of primitive pharynx
- mesodermcore of neural crest cells
- ectoderm of side of neck

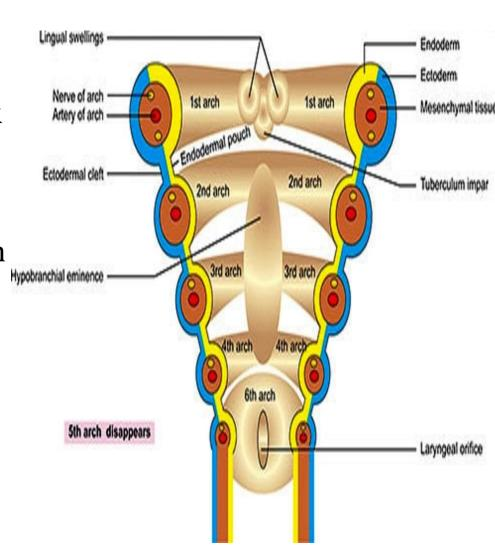

#### **Features:**

- They appear in craniocaudal order as the 1<sup>st</sup> arch is the most cranial and the 6<sup>th</sup> arch is the most caudal N.B.1<sup>st</sup> arch is called mandibular arch 2<sup>nd</sup> arch is called hyoid arch
- Internally They are separated from each by grooves called pharyngeal pouches that are lined by endoderm
- Externally they are separated from each other by grooves called pharyngeal clefts that are lined by ectoderm

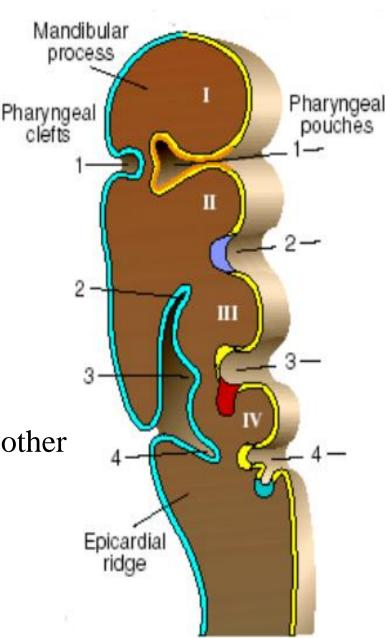

#### **Features:**

- 5th arch is rudimentary & disappear
   6th arch is not prominent
   1st arch is the most prominent
- The 2<sup>nd</sup> arch grow caudally over the other arches forming cervical sinus on side of neck

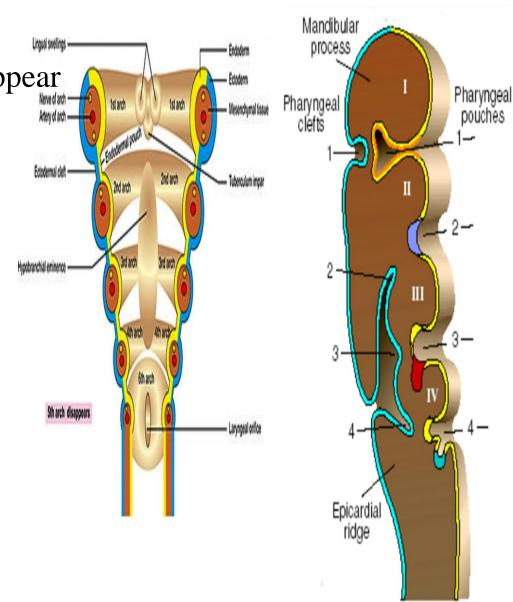

#### Fate:

- The neural crest cells: forms the skeletal component of neck & face
- The mesoderm:-

form the muscular component of neck & face

The Ectoderm:-

forms the skin of side of neck & face

N.B: muscular component of each arch has its own

- blood supply: one of aortic arches
- nerve // : cranial nerves1st supplied by mandibular of trigeminal n.

2nd // // facial n.

3rd // // glossopharyngeal n.

4th // superior laryngeal of vagus n.

6th // // recurrent laryngeal of vagus n.

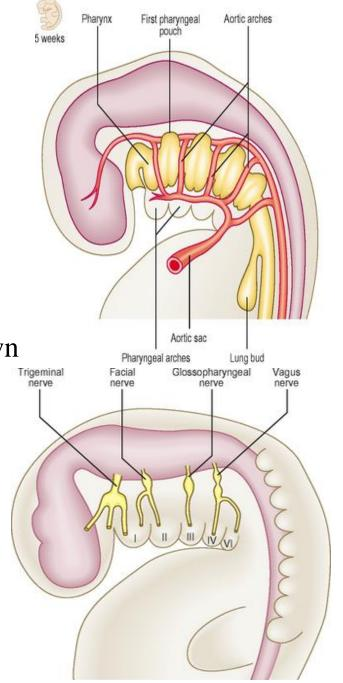

**Derivatives** 

1st pharyngeal arch:

skeletal component:

arise from (Meckel's cartilage)

incus, malleus

ant. lig. of malleus

sphenomandibular lig.

Mandible, maxilla, zygomatic bone, temporal bone

incus

muscular component

medial pterygoid, lateral pterygoid

masseter, temporalis

tensor palate & tympani

mylohyoid & ant. belly of digastric

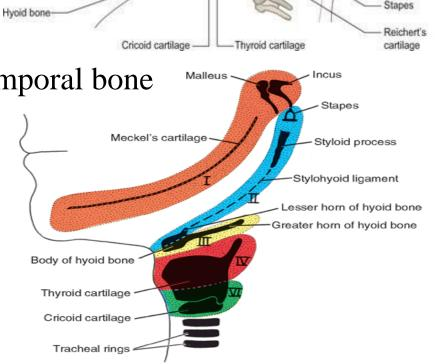

Arch 1 Arch 2 Arch 3

Arch 4

Fused occipital

sclerotomes

vertebra

#### **Derivatives**

2nd pharyngeal arch

skeletal component: Richert's cartilage

stapes

styloid process

stylohyoid lig

lesser horn & upper part of body of hyoid

## muscular component

occipito frontalis

muscle of face

stapedius

stylohyoid

post. belly of digastric

platysma

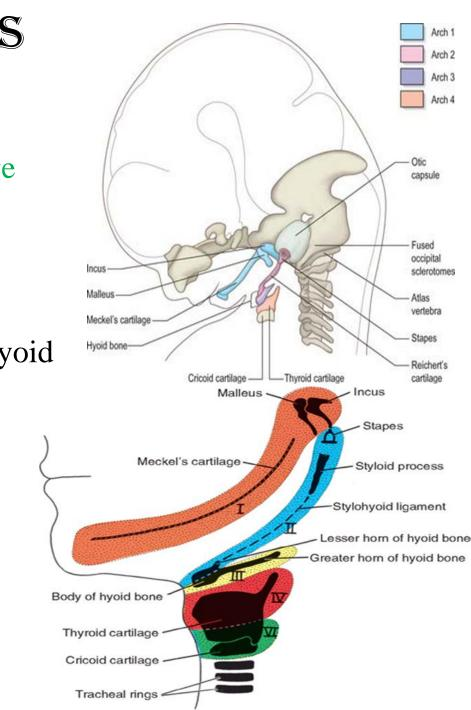

#### **Derivatives**

3rd pharyngeal arch

skeletal component:

greater horn & lower part of body of hyoid bone

muscular component :-stylopharyngeus

4<sup>th</sup> & 6<sup>th</sup> pharyngeal arch

skeletal component :- cartilage of larynx except epiglottis

muscular component of the 4th arch

cricothyroid muscle of larynx

constrictor muscles of pharynx

muscular components of 6th pharyngeal arch

All muscles of larynx except cricothyroid

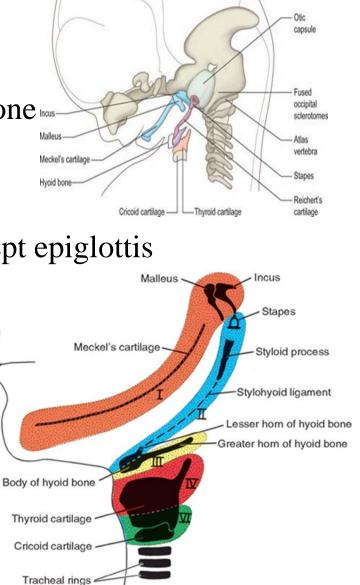

PHARYNGEAL CLEFTS

Grooves Arches

#### **Derivatives**

## 1st pharyngeal cleft

form external auditory canal Sinus Cervical Sinus

Outer layer of the tympanic membrane

remaining clefts:

lie in floor of cervical sinus & are roofed by caudal extension of 2nd pharyngeal arch the sinus is obliterated by opposition of roof & floor

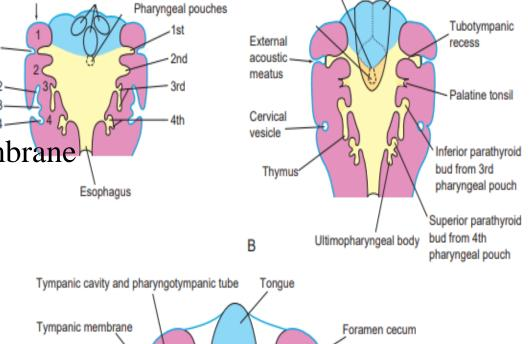

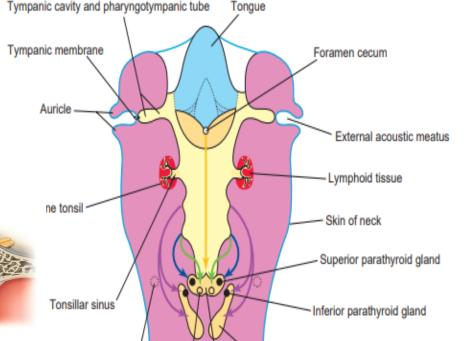

## PHARYNGEAL POUCHES

## **Derivatives**

## 1st pharyngeal pouch:

form tubotympanic recess that gives auditory tube

Inner layer of the Tympanic membrane

## 2nd pharyngeal pouch:

palatine tonsil:

endoderm proliferate

tympanic cavity &

Forming buds that canalize

Forming crypts that infiltrated

by lymphatic cells

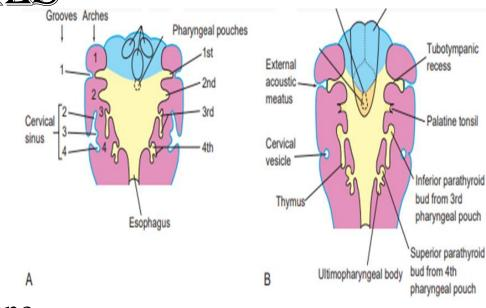

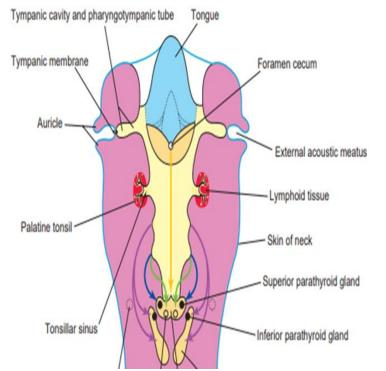

PHARYNGEAL POUCHES

## **Derivatives**

## 3rd pharyngeal pouch:

Endoderm proliferate to form thymus gland that migrate to thorax inferior parathyroid that migrate behind the thyroid gland

## 4th pharyngeal pouch:

Endoderm proliferate to form

## superior parathyroid

that migrate behind the thyroid gland

## caudal part of 4th pouch

## ultimo branchial body

that migrate to thyroid gland forming its parafollicular cells

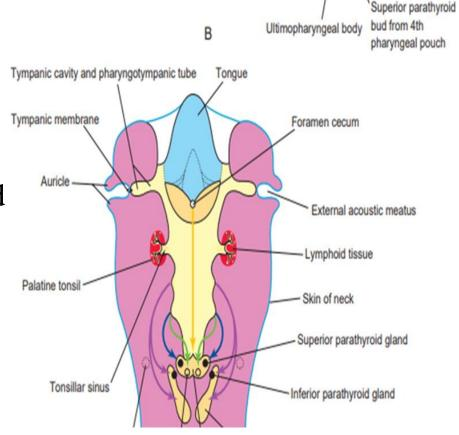

Tubotympanic

- Palatine tonsil

Inferior parathyroid bud from 3rd

pharyngeal pouch

Pharyngeal pouches

Esophagus

External

meatus

Cervical vesicle

Thymus

## CONGENITAL ANOMALIES

1-ectopic thymus or parathyroid:

due to arrest during migration

As thymus in the neck

Inferior parathyroid at bifurcation of CCA

## CONGENITAL ANOMALIES

#### 2-branchial fistulae:

#### external:

- failure of caudal growth of 2nd arch
- the remnants of cleft open on surface
- by narrow duct
- along ant. border of sternomastoid

#### internal:

- persistence of cervical sinus forming branchial cyst
- membrane () 2nd cleft & pouch degenerate branchial cyst open on pharynx by fistula
- above tonsil

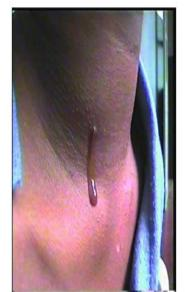

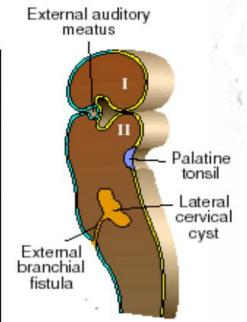

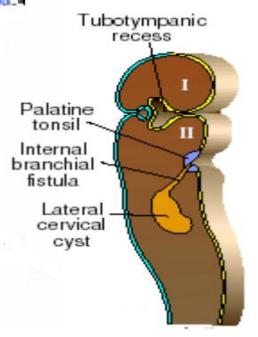



#