PERIPHERAL NERVOUS SYSTEM

EXTERNAL & MIDDLE Ear

Dr. Aiman Qais Afar Surgical Anatomist

College of Medicine / University of Mutah

Tuesday 14 March 2023

The Ear

The ear consists of the external ear; the middle ear, or tympanic cavity; and the internal ear, or labyrinth, which contains the organs of hearing and balance.

External Ear

It has an auricle and an external auditory meatus.

- **The auricle** has a characteristic shape and collects air vibrations.
- ❖ It consists of a thin plate of elastic cartilage covered by skin.
- **❖**It possesses both extrinsic and intrinsic muscles, which are supplied by the facial nerve.

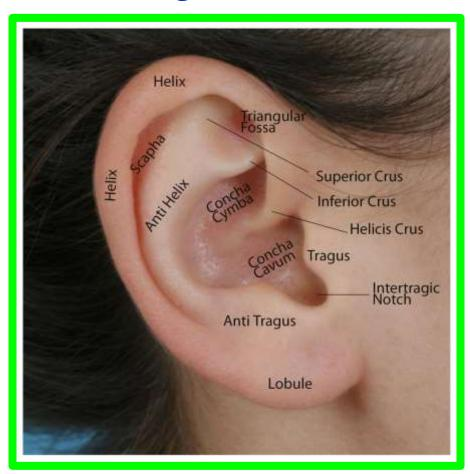

External Ear

- **❖The external auditory meatus** is a curved tube that leads from the auricle to the tympanic membrane
- *The framework of the outer third of the meatus is elastic cartilage, and the inner two thirds is bone, formed by the tympanic plate.

❖The meatus is lined by skin, and its outer third is provided with hairs and sebaceous and ceruminous glands.

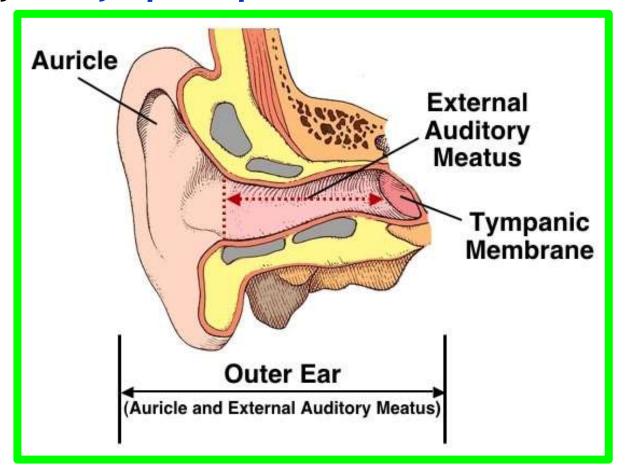

External Ear

- **❖**The latter are modified sweat glands that secrete a yellowish brown wax.
- **❖** The hairs and the wax provide a sticky barrier that prevents the entrance of foreign bodies.
- *The sensory nerve supply of the lining skin is derived from the auriculotemporal nerve and the auricular branch of the vagus nerve.
- *The lymph drainage is to the superficial parotid, mastoid, and superficial cervical lymph nodes.

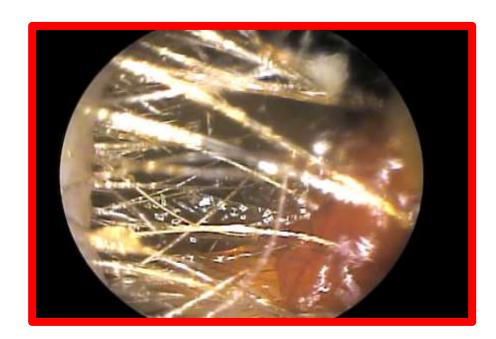

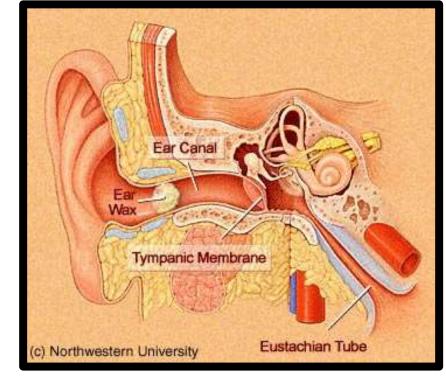

- ✓ Is an air-containing cavity in the petrous part of the temporal bone and is lined with mucous membrane.
- ✓ It contains the auditory ossicles, whose function is to transmit the vibrations of the tympanic membrane (eardrum) to the perilymph of the internal ear.

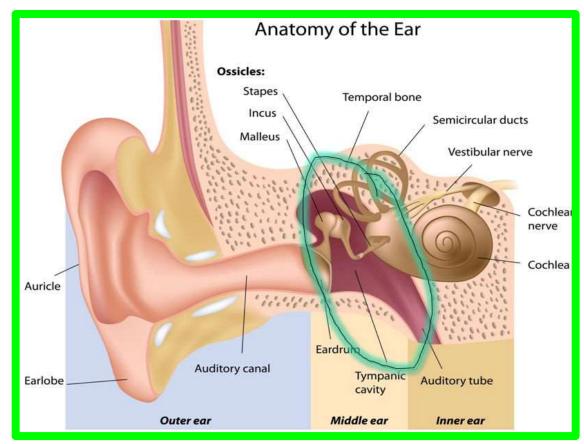

- ✓ It is a narrow, oblique, slitlike cavity whose long axis lies approximately parallel to the plane of the tympanic membrane.
- ✓ It communicates in front through the auditory tube with the nasopharynx and behind with the mastoid antrum.

It has a roof, floor, anterior wall, posterior wall, lateral wall, and medial wall.

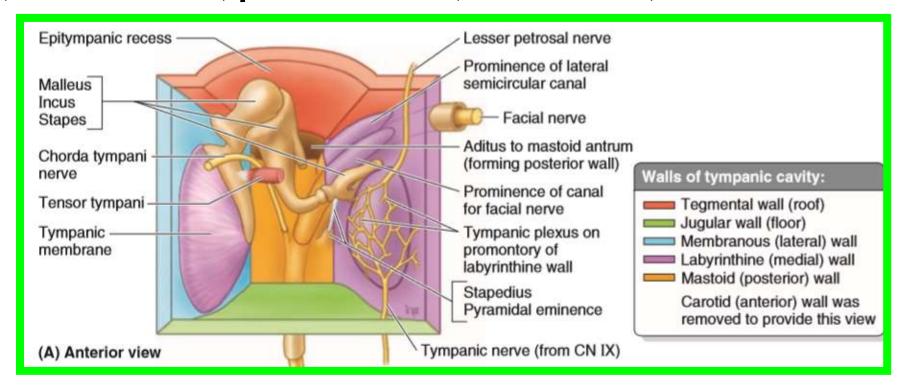

□ The roof formed by the tegmen tympani, which is part of the petrous temporal bone

It separates the tympanic cavity from the meninges and the temporal lobe of the brain in the middle cranial fossa.

☐ The floor is formed by a thin plate of bone, which may be partly replaced by fibrous tissue.

It separates the tympanic cavity from the superior bulb of the internal jugular

vein

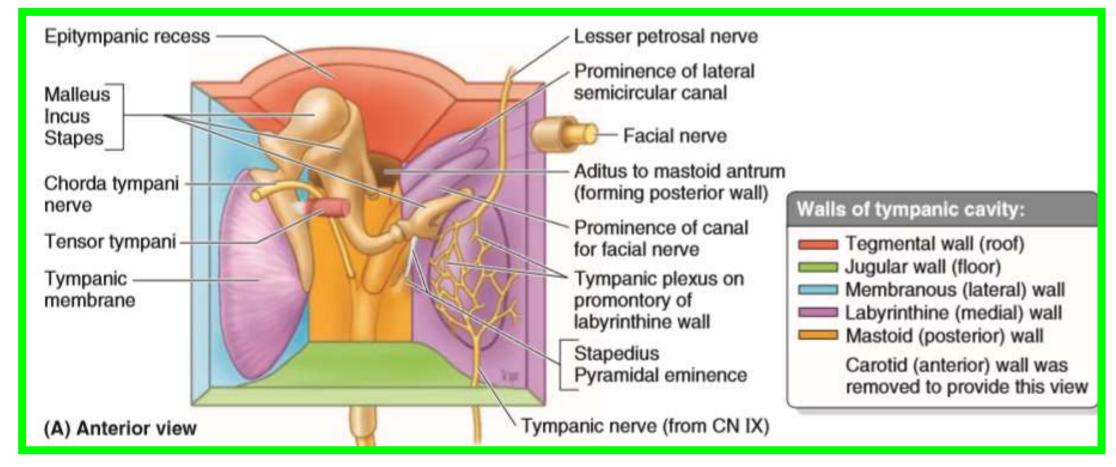

- ☐ The anterior wall is formed below by a thin plate of bone that separates the tympanic cavity from the internal carotid artery
- \checkmark At the upper part of the anterior wall are the openings into two canals.

- √ The lower and larger of these leads into the auditory tube,
- ✓ and the upper and smaller is the entrance into the canal for the tensor tympani muscle

Dr. Aiman AL Maathidy Tuesday 14 March 2023

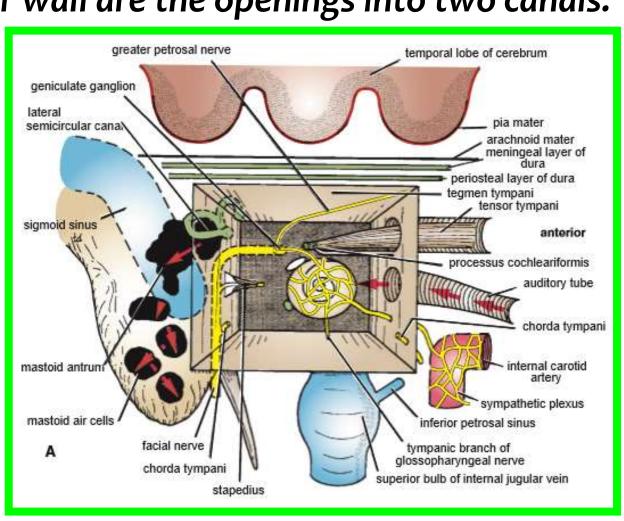

☐ The posterior wall has in its upper part a large, irregular opening, the aditus to the mastoid antrum

Below this is a small, hollow, conical projection, the pyramid, from whose apex emerges the tendon of the stapedius muscle

☐ The lateral wall is largely formed by the tympanic membrane

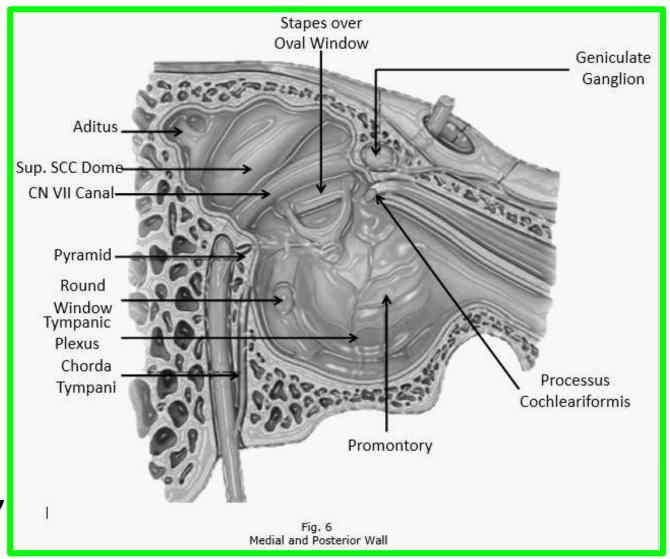

Tuesday 14 March 2023 Dr. Aiman AL Maathidy

The medial wall is formed by the lateral wall of the inner ear. Which shows a rounded projection, called the promontory, which results from the underlying first turn of the cochlea

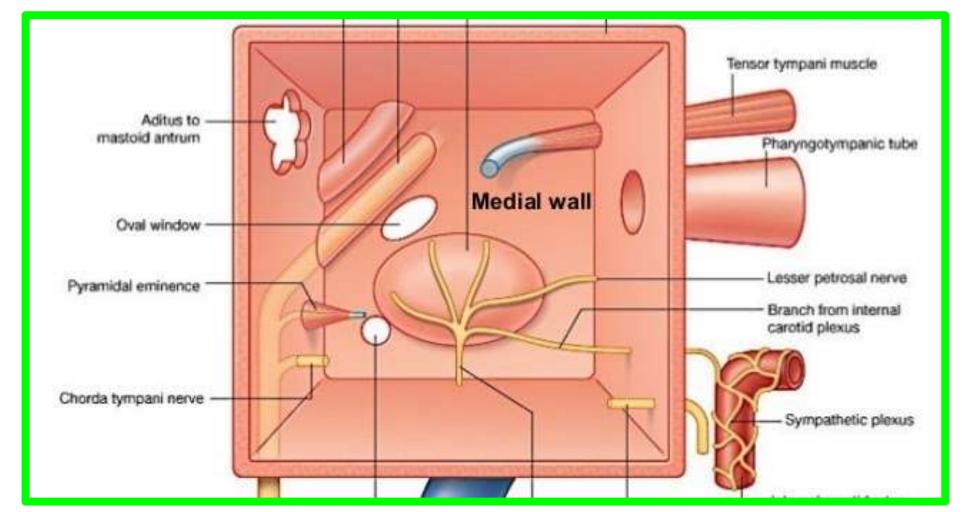

✓ Above and behind the promontory lies the fenestra vestibuli, which is oval shaped and closed by the base of the stapes.

✓ On the medial side of the window is the perilymph of the scala vestibuli of the internal ear.

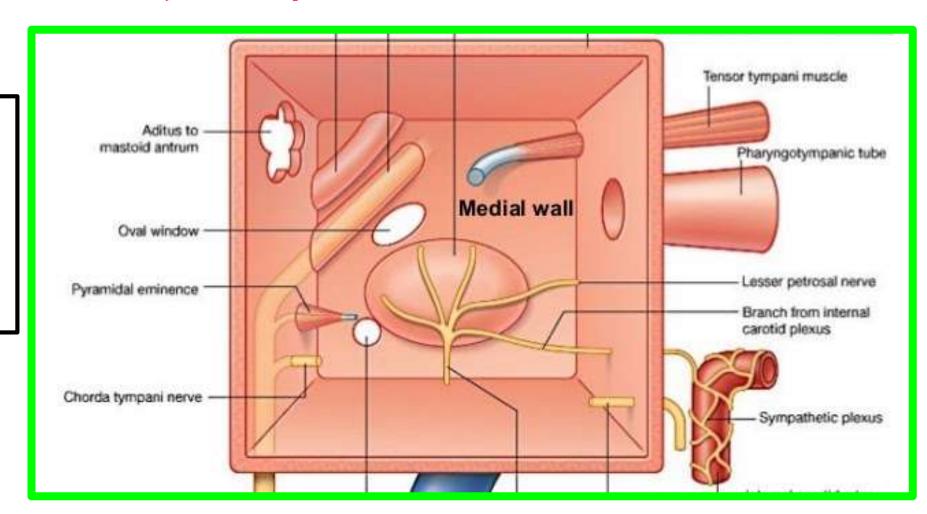

✓ Below the posterior end of the promontory lies the fenestra cochleae, which is round and closed by the secondary tympanic membrane.

✓On the medial side of this window is the perilymph of the blind end of the scala tympani

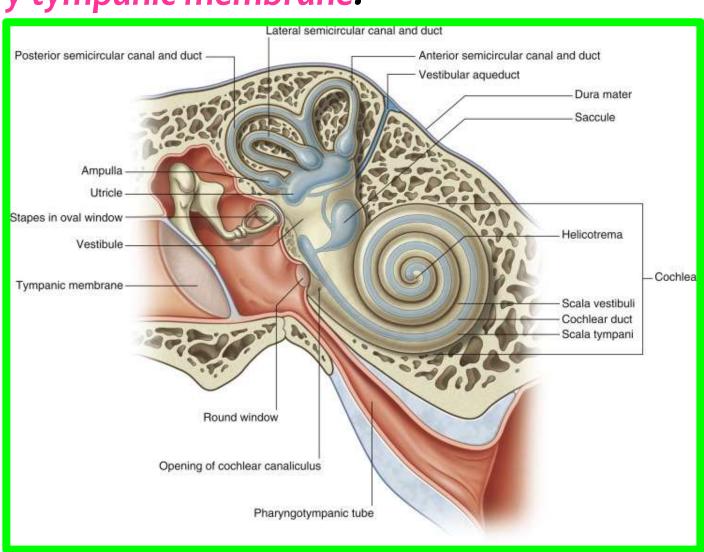

The bony shelf derived from the anterior wall extends backward on the medial wall above the promontory and above the fenestra vestibuli. It supports the tensor tympani muscle.

Its posterior end is curved upward and forms a pulley, the processus cochleariformis, around which the tendon of the tensor tympani bends laterally to reach its insertion on the handle of the malleus

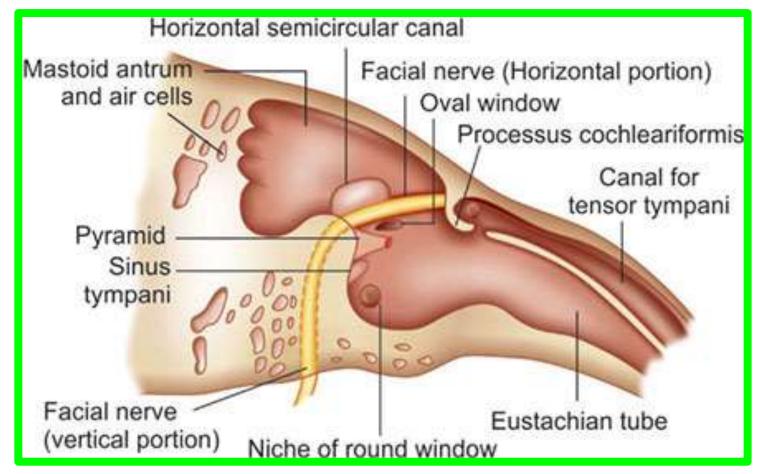

A rounded ridge runs horizontally backward above the promontory and the fenestra vestibuli and is known as the prominence of the facial nerve canal.

On reaching the posterior wall, it curves downward behind the pyramid

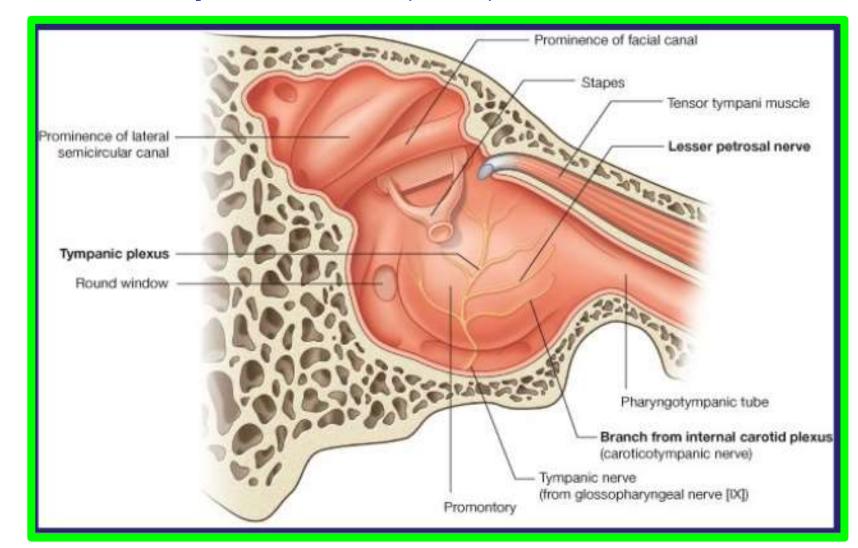

14
Dr. Aiman AL Maathidy
Tuesday 14 March 2023

- √ The tympanic membrane is a thin, fibrous membrane that is pearly gray.
- ✓ The membrane is obliquely placed, facing downward, forward, and laterally.
- ✓ It is concave laterally, and at the depth of the concavity is a small depression, the umbo, produced by the tip of the handle of the malleus.
- ✓ When the membrane is illuminated through an otoscope, the concavity produces a "cone of light," which radiates anteriorly and inferiorly from the umbo.

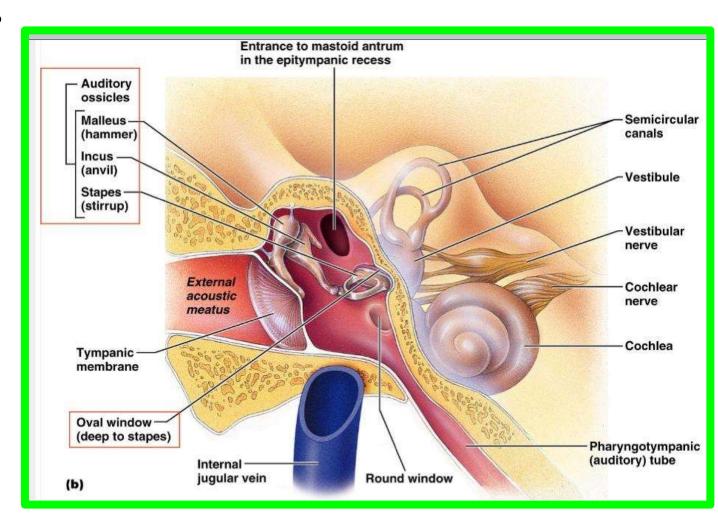

- \checkmark The tympanic membrane is circular and measures about 1 cm in diameter. The circumference is thickened and is slotted into a groove in the bone.
- ✓ The groove, or tympanic sulcus, is deficient superiorly, which forms a notch.

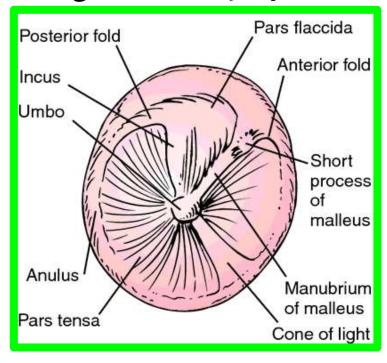

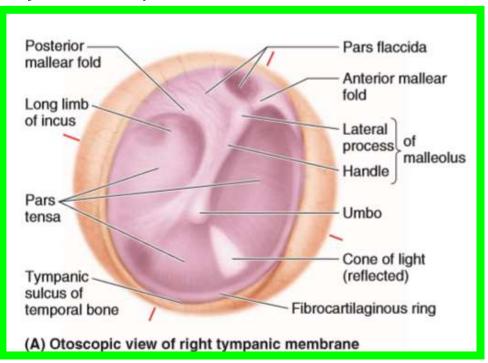

- ✓ From the sides of the notch, two bands, termed the anterior and posterior malleolar folds, pass to the lateral process of the malleus.
- √ The small triangular area on the tympanic membrane that is bounded by the folds is slack and is called the pars flaccida

- ✓ The remainder of the membrane is tense and is called the pars tensa.
- √ The handle of the malleus is bound down to the inner surface of the tympanic membrane by the mucous membrane.

√ The tympanic membrane is extremely sensitive to pain and is innervated on
its outer surface by the auriculotemporal nerve and the auricular branch of the

vagus.

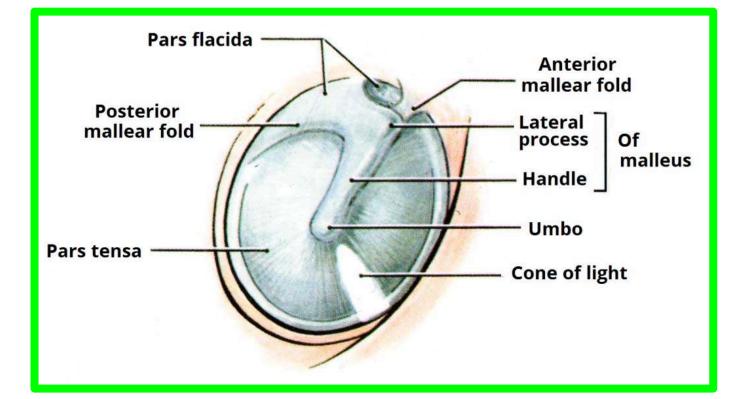

Tuesday 14 March 2023

The auditory ossicles (malleus, incus, and stapes) form a mobile chain of small bones across the tympanic cavity from the tympanic membrane to the oval window (L. fenestra vestibuli), an oval opening on the labyrinthine wall of the tympanic cavity leading to the vestibule of the bony labyrinth

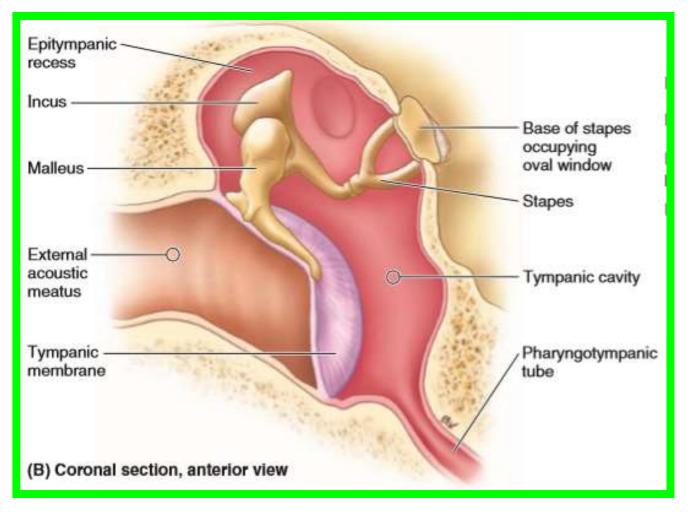

The ossicles are covered with the mucous membrane lining the tympanic cavity, but unlike other bones of the body, they are not directly covered with a layer of periosteum.

Tuesday 14 March 2023 Dr. Aiman AL Maathidy 18

The malleus (L. hammer) is attached to the tympanic membrane

Its rounded head lies superiorly in the epitympanic recess.

The neck lies against the flaccid part of the tympanic membrane, and the handle is embedded in the tense part of the tympanic membrane with its tip at the umbo.

The head of the malleus articulates with the incus; the tendon of the tensor tympani inserts into the handle of the malleus.

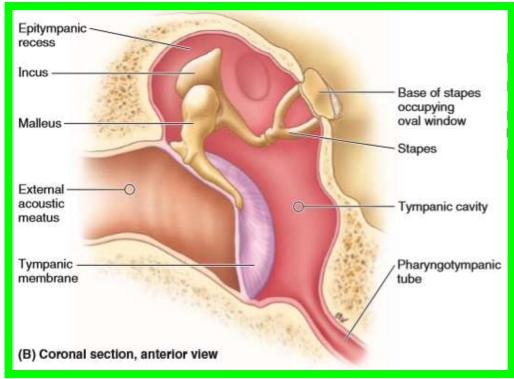

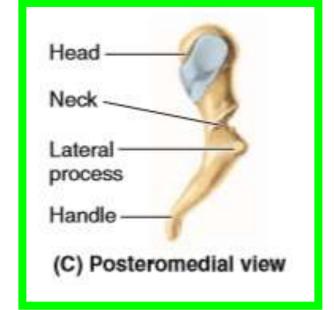

✓ The incus (L. anvil) links (articulates with) the malleus and the stapes

√ The body of the incus lies in the epitympanic recess where it articulates with the head of the malleus.

✓ The long limb lies parallel to the handle of the malleus, and its inferior end articulates with the stapes by way of the lenticular process.

√ The short limb is connected by a ligament to
the posterior wall of the tympanic cavity

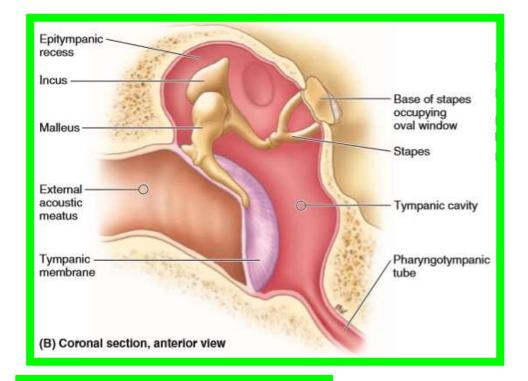

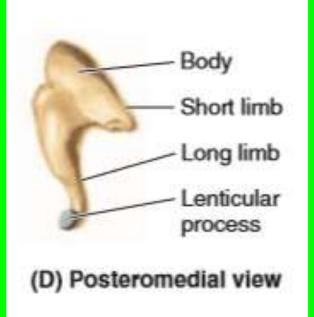

Tuesday 14 March 2023 Dr. Aiman AL Maathidy 20

The stapes (L. stirrup) is the smallest ossicle

The base (footplate) of the stapes is attached to the margins of the oval window on the labyrinthine wall.

The base is considerably smaller than the tympanic membrane; as a result, the vibratory force of the stapes is increased approximately 10 times over that of the tympanic membrane.

Consequently, the auditory ossicles increase the force but decrease the amplitude of the vibrations transmitted from the tympanic membrane.

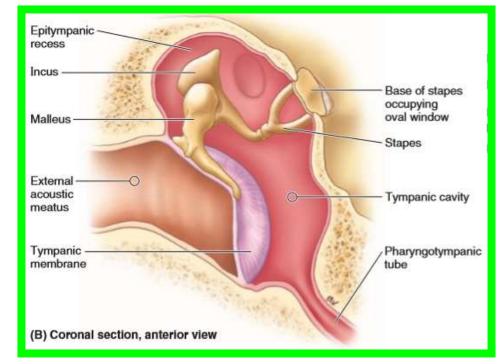

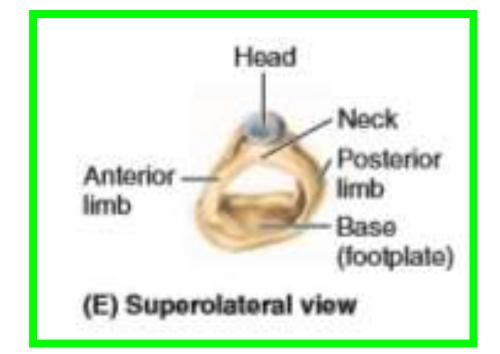

PHARYNGOTYMPANIC TUBE

- ❖The auditory tube connects the anterior wall of the tympanic cavity to the nasal pharynx
- ❖Its posterior third is bony, and its anterior two thirds is cartilaginous.
- **❖** As the tube descends, it passes over the upper border of the superior constrictor muscle
- ❖It serves to equalize air pressures in the tympanic cavity and the nasal pharynx.

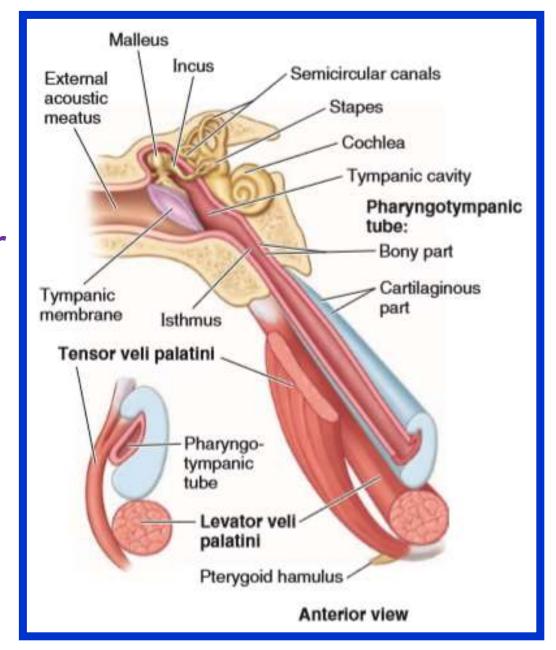

External Ear Injury

Bleeding within the auricle resulting from trauma may produce an *auricular hematoma*. A localized collection of blood forms between the perichondrium and the auricular cartilage, causing distortion of the contours of the auricle. As the hematoma enlarges, it compromises the blood supply to the cartilage. If untreated (e.g., by aspiration of blood), fibrosis (formation of fibrous tissue) develops in the overlying skin, forming a deformed auricle (e.g., the cauliflower or boxer's ear of some professional fighters).



Otitis externa is an inflammation of the external acoustic meatus. The infection often develops in swimmers who do not dry their meatus after swimming and/or use ear drops, but it may also be the result of a bacterial infection of the skin lining the meatus. The affected individual complains of itching and pain in the external ear. Pulling the auricle or applying pressure on the tragus increases the pain.

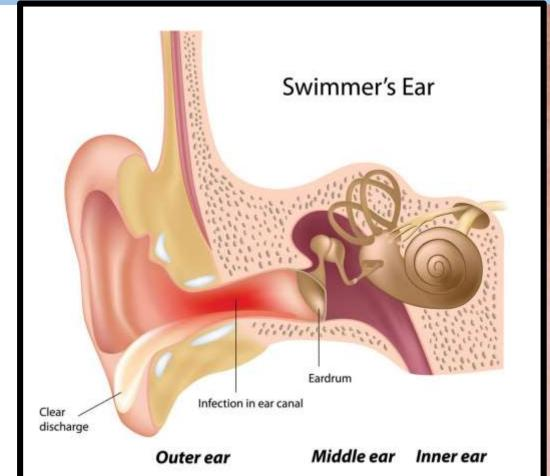

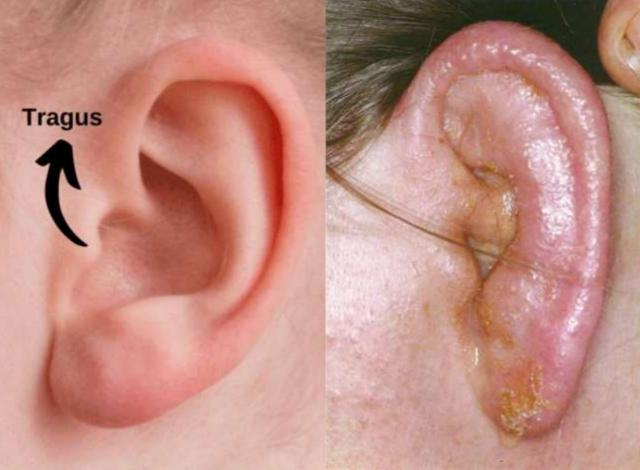

Otitis Media

An earache and a bulging red tympanic membrane may indicate pus or fluid in the middle ear, a sign of otitis media. Infection of the middle ear is often secondary to upper respiratory infections. Inflammation and swelling of the mucous membrane lining the tympanic cavity may cause partial or complete blockage of the pharyngotympanic tube. The tympanic membrane becomes red and bulges, and the person may complain of "ear popping." An amber-colored bloody fluid may be observed through the tympanic membrane. If untreated, otitis media may produce impaired hearing as the result of scarring of the auditory ossicles, limiting their ability to move in response to sound.





