

BY

DR ABULMAATY MOHAMED

ASSISTANT PROFESSOR

ANATOMY & EMBRYOLOGY

MUTAH UNIVERSITY

**Def.:** largest salivary gland (serous)

Sublingual gland —

#### parts:

main part: will be discussed.

accessory part: small detached

that lies lie in front the main part

**position:** lies in the gap bounded by

above: ext. auditory meatus

ant.: ramus of mandible & its muscles

post. :mastoid process & its muscles

medial: styloid process & its muscles

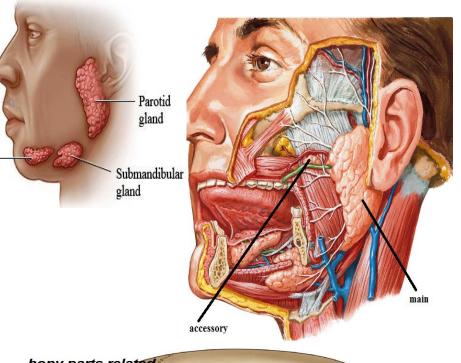

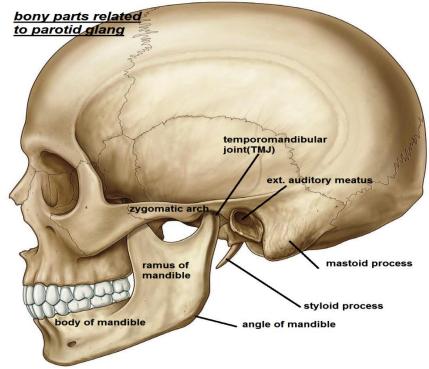

shape: inverted 3 sided pyramid with

2 ends: upper(base):concave

lower(apex):rounded

3 surfaces: lateral (superficial)

anteromedial (ant.)

posteromedial(deep)

3 borders: ant. :convex

post.

medial



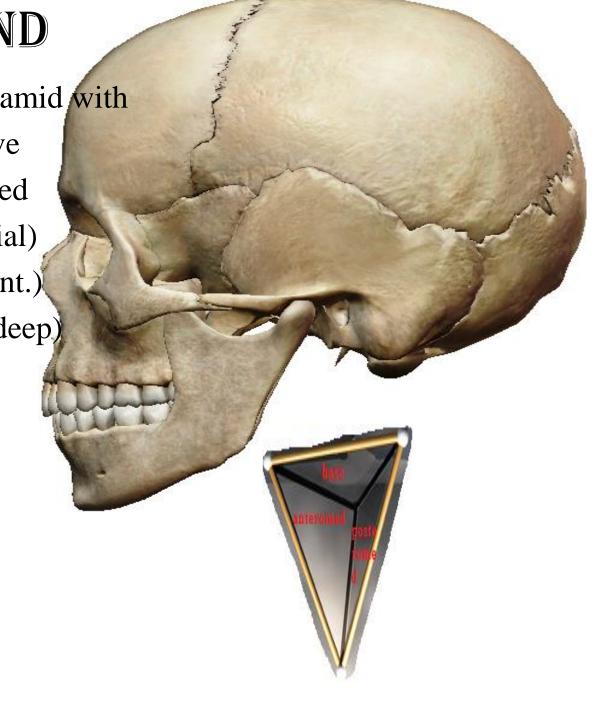

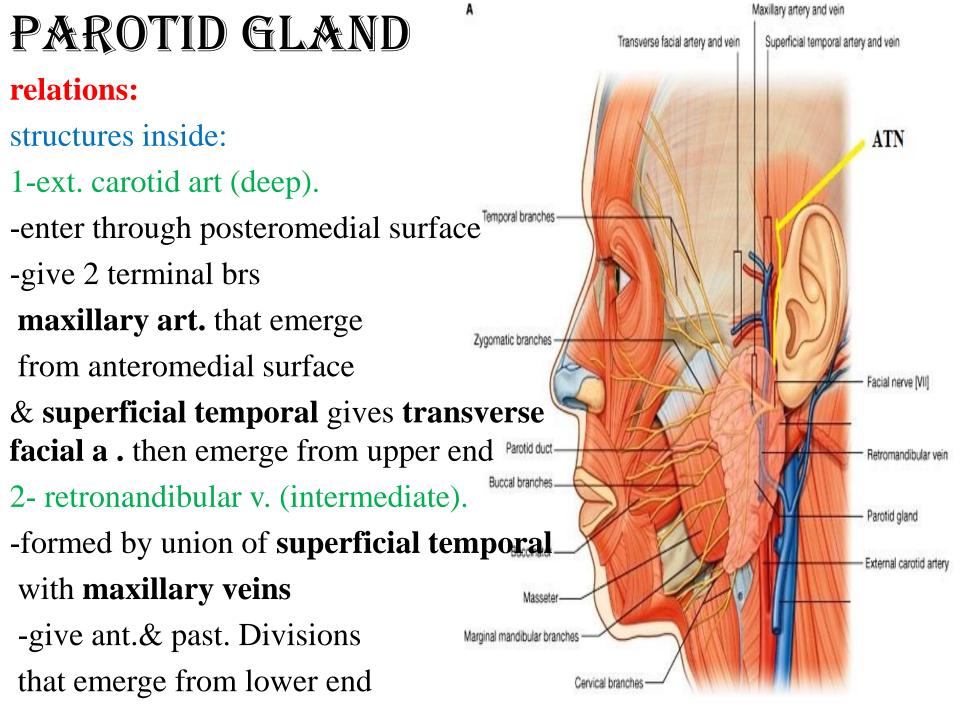

relations:

structures inside:

3- facial n. (superficial).

-enter through posteromedial surface

-end in 5 terminal brs

(temporal, zygomatic,

buccal, marginal mandibular,

cervical) That emerge from

anterior border but

(cervical br emerge from lower end)

4- auriculotemporal n.

pass through the upper end

5- deep parotid L.Ns

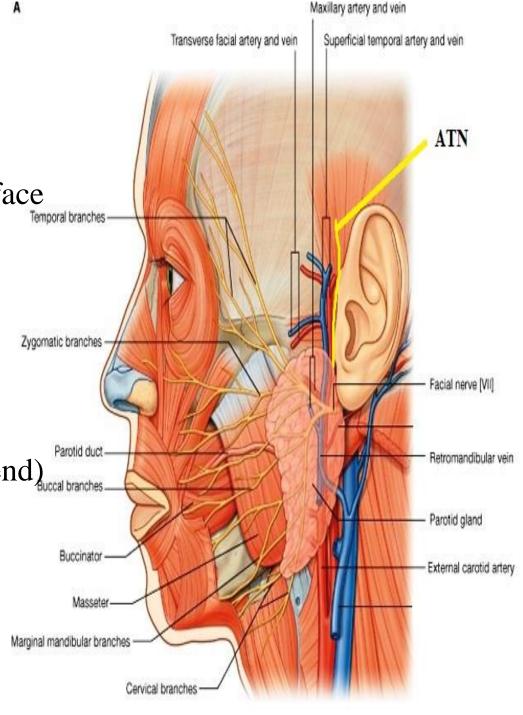

relations:

post. border: related to sternomastoid

ant. border: related to: masseter.

give passage to.

temporal, zygomatic branches of facial n.

- -transverse facial vessels
- -parotid duct
- -buccal, marginal mandibular of facial n.

upper end: related to: -ext. auditory meatus.

give passage to:

- -auriculotemporal n.
- -superficial temporal vessels (v.& art).

lower end: related to post. belly of digastric give passage to cervical branch of facial n.

-ant. & post. divisions of retro mandibular v.

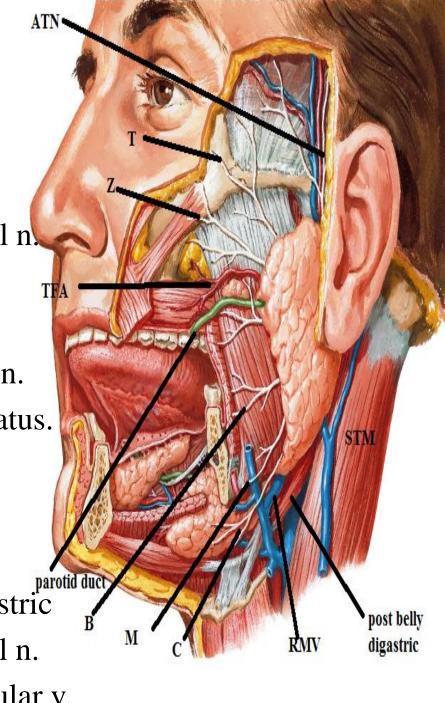

#### relations:

lateral surface:- related to

1-skin.

2-superficial fascia with:

-superficial parotid (preauricular) l.n.

-great auricular n.

-platysma.

medial border: related to pharynx

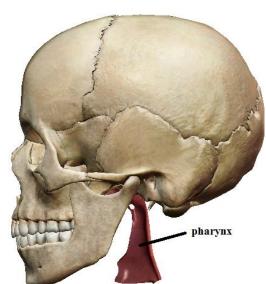

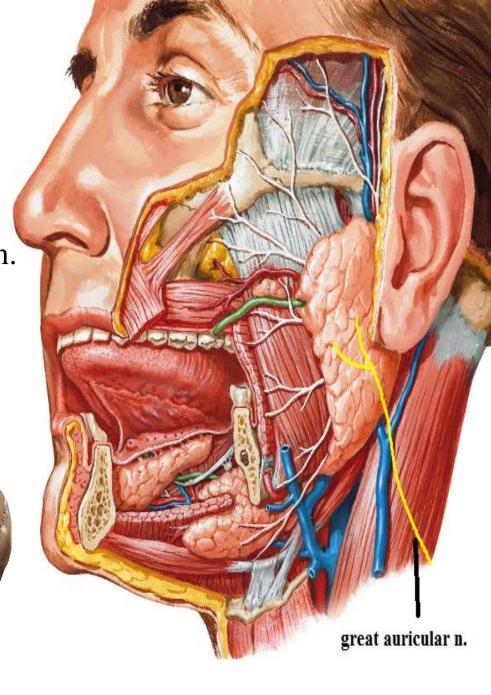

#### relations:

anteromedial surface:- related to

1-masseter. 2-ramus of mandible.

3-medial pterygoid

posteromedial surface: related to

1-mastoid process &

2-styloid process & the attached structures

3-styloid process separate the surface from

Carotid sheath with:-int. carotid art.

stylohyoid ramus (cut give passage to -maxillary vessels external carotid artery retromandibular -sternomastoid.-post belly of digastric. vein masseter posterior belly parotid gland of digastric submandibular sternocleidomastoid internal jugular vein--int jugular v. internal carotid artery-Last 4 nerves: external carotid artery gives passage to: -facial n. & -ext. carotid art.

styloid process

internal carotid artery

internal jugular vein

accessory nerve

medial pterygoid

#### parotid duct:

- -5 cm
- -emerge from middle of ant border.
- -pass forward:
- superficial to masseter
- () the 2 buccal brs of facial n.
- below accessory part of the gland
- & tr. facial art.
- -after crossing ant. border of masseter
- it curves medially piercing.
- buccal pad of fat. buccopharyngeal fascia.
- buccinator. buccal m.m
- -open in vestibule of mouth opposite upper 2nd molar.

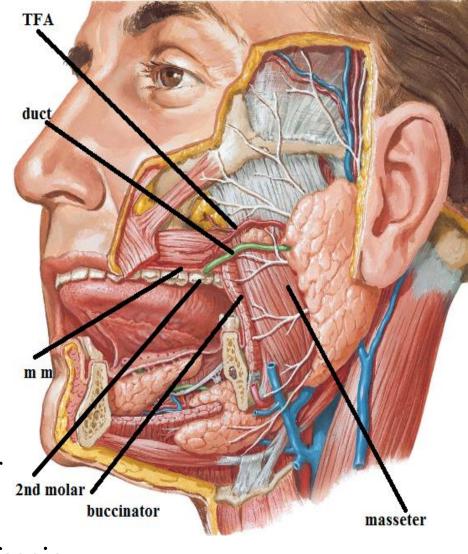

#### capsule:

Inner capsule:- condensed fibrous tissue

#### **Outer capsule**

derived from: investing fascia of Neck

#### layers:

#### superficial:

on superficial surface. It attach to zygomatic arch

deep: on deep surface. It attach to styloid process and post. border of mandible. The part of this layer that extends () the the styloid process & angle of is thickened forming stylomandibular lig.

## <u>Capsule</u>

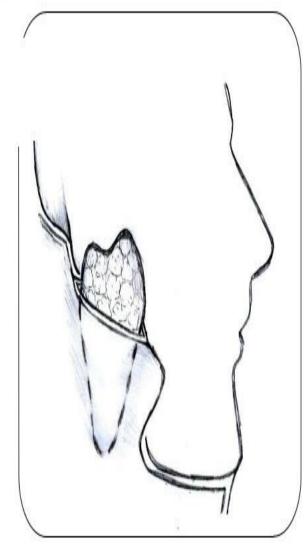

#### Surface anatomy:

main part: 4 points:

1-at head of mandible in front tragus.

2-center of mastoid.

3-point below & behind angle of mandible by 2 cm

4-center of masseter.

upper end: Line Concave upward between 1& 2.

post. border: Line between 2 & 3

lower end: 3

ant. border: line between 3,4 & 1

parotid duct:

middle 1/3 of line between

-tragus.

-point midway between ala of nose & angle of mouth.

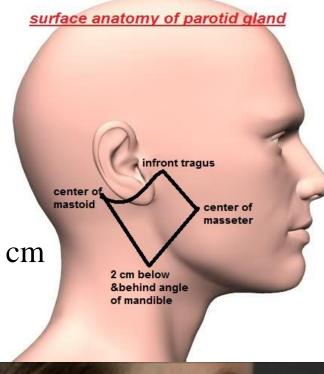

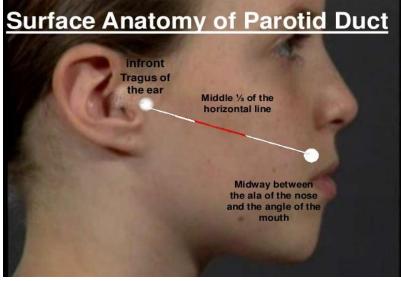

arterial Supply:

ext. carotid art.

venous drainage:

retromandibular v.

lymphatic drainage:

superficial& deep parotic L.Ns. deep cervical L.Ns

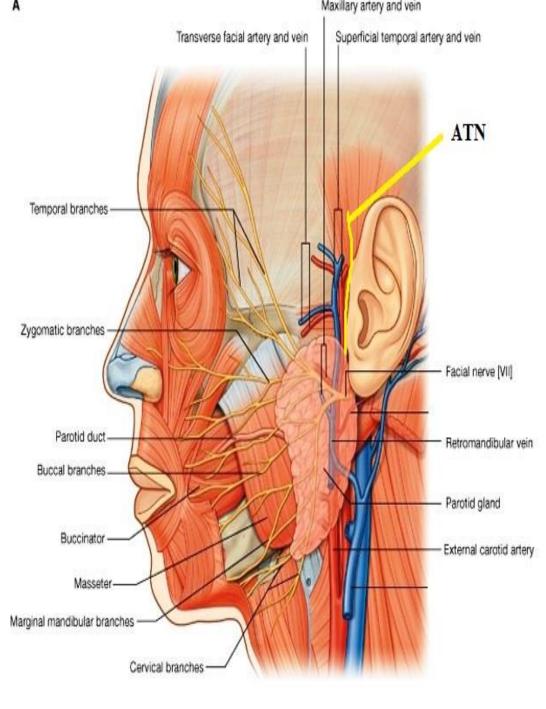

#### nerve supply:

branches from otic ganglion

these branches contain 3 types of fibers:

sensory: from auriculotemporal n.

sympathetic: from middle meningeal plexus Sympathetic around Middle meningeal plexus meningeal artery

parasym. (secretomotor, secretory):

from lesser petrosal n.

from tympanic br. of glossopharyngeal n.

from inferior salivary nucleus

these fibers pass from otic ganglion to parotid gland through auriculotemporal n.

N. B: the capsule of the gland is supplied by great auricular n.

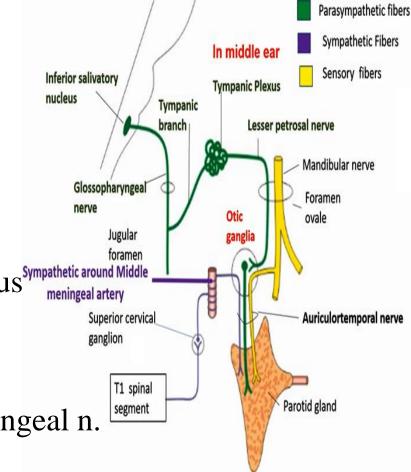

#### applied anatomy:

The parotid capsule is very tight, and so in inflammation of the gland (e.g mumps), the edema causes stretch of capsule leading to severe pain due to irritation of great auricular n. . The pain increases in eating due to increased salivation and movement of mandible.

The pain is referred to auricle due to similarity in nerve supply

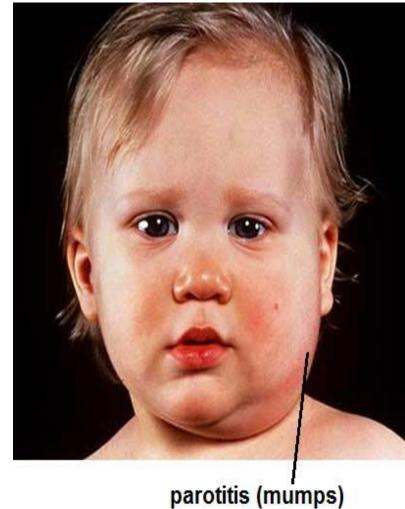

#