

FEMALE GENITAL SYSTEM, LECTURE3

BODY OF UTERUS

Dr. Bushra AlTarawneh, MD
Anatomical pathology
Mutah University
School of Medicine- Department of Microbiology &
Pathology
UGS lectures 2023

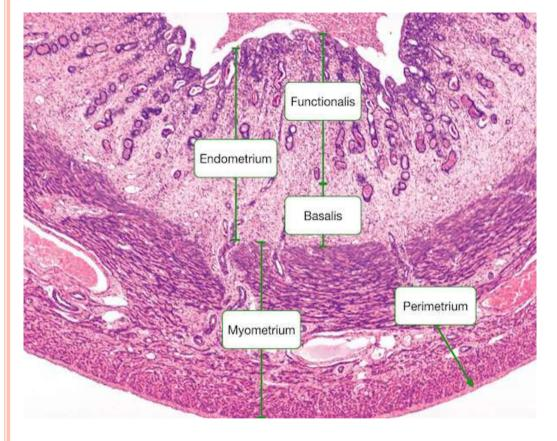

UTERUS

Uterine body (corpus) is composed of:

endometrium, consisting of glands & stroma.

+myometrium, made up of smooth muscle.

UTERINE PATHOLOGY - ENDOMETRITIS

- Inflammation of the endometrium.
- Pathogenesis: + Pelvic inflammatory disease (PID)
 - + miscarriage or delivery(retained products of conception)
 - + intrauterine device (IUCD).
- Presentation: fever, abdominal pain, menstrual abnormalities, infertility & ectopic pregnancy due to damage to the fallopian tubes.
- Tx: removal of cause, antibiotics.

Uterine Pathology - Adenomyosis

- The presence of endometrial tissue in myometrium.
- Nests of endometrial stroma, glands, or both <u>deep in</u> <u>myometrium</u> between muscle bundles.
- Result in thickened uterine wall & enlarged uterus due to reactive muscle hypertrophy.
- Presentation: menorrhagia, dysmenorrhea.
- Coexist with: endometriosis.

UTERINE PATHOLOGY - ENDOMETRIOSIS

- Endometrial glands & stroma in locations outside uterus.
- 10% of women in the reproductive years & ass with infertility.
- Multifocal & involves pelvic structures (1) ovaries,
 (2) uterine ligaments,(3) rectovaginal septum, (4)
 cul de sac
- Less frequently, involves distant areas of peritoneal cavity or periumbilical tissues.

Endometriosis - Pathogenesis

Four hypotheses:

- 1. Regurgitation theory, **favored**, \rightarrow menstrual backflow through the tubes \rightarrow implantation.
- 2. Benign vascular and lymphatic dissemination.
- 3. Metaplastic theory, endometrial differentiation of coelomic epithelium
- 4. The extrauterine stem/progenitor cell theory.

ENDOMETRIOSIS - PATHOGENESIS

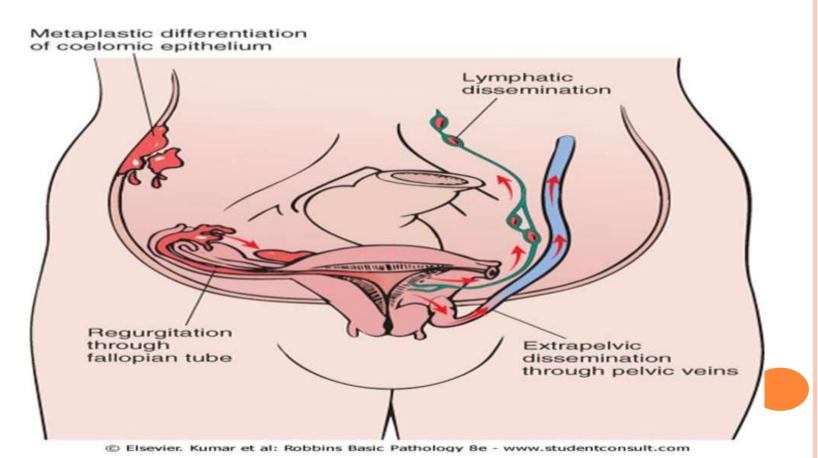

ENDOMETRIOSIS - CLINICAL

- Typically consists of functioning endometrium
 → undergoes cyclic bleeding → organization of blood
 → widespread fibrosis → adhesions among pelvic structures.
- Presentation: dysmenorrhea, pain on defecation, dyspareunia (painful intercourse) and dysuria (painful urination).

ENDOMETRIOSIS - GROSS

Ovarian endometriosis: ovary + a large endometriotic cyst with degenerated blood ("chocolate cyst").

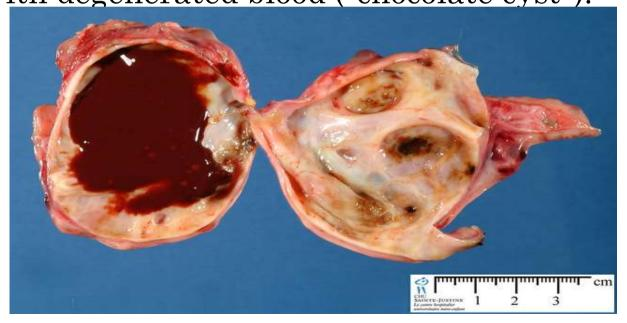

ENDOMETRIOSIS - MICROSCOPICALLY

Diagnosis; 2 of 3 features:

endometrial glands, endometrial stroma, or hemosiderin pigment.

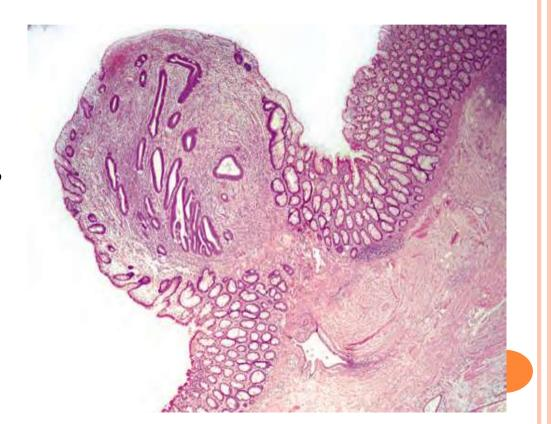

UTERINE PATHOLOGY - ENDOMETRIAL HYPERPLASIA

- Pathogenesis: prolonged or marked excess of estrogen relative to progestin → exaggerated proliferation.
- An important precursor of endometrial carcinoma.
- Two categories based on the <u>presence of cytologic atypia:</u>
- 1. Hyperplasia without atypia; low risk for progression to endometrial Ca.
- 2. Hyperplasia with atypia(endometrial intraepithelial neoplasia (EIN) higher risk for progression to endometrial Ca. → 20%.

UTERUS- HYPERPLASIA W/O ATYPIA

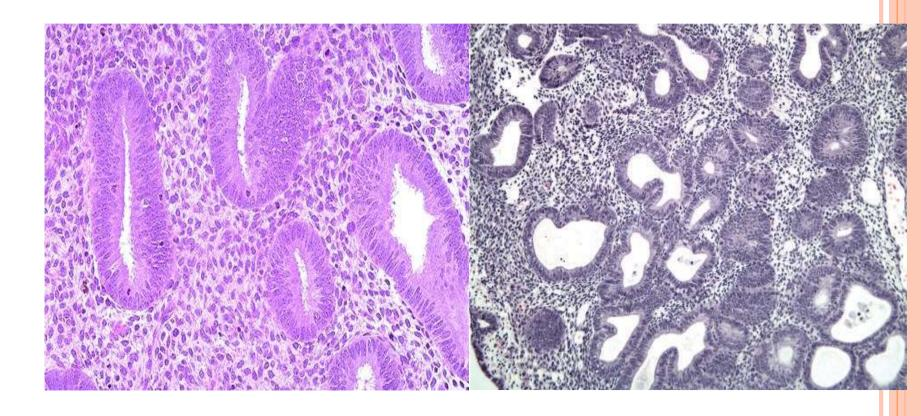

UTERUS- HYPERPLASIA WITH ATYPIA

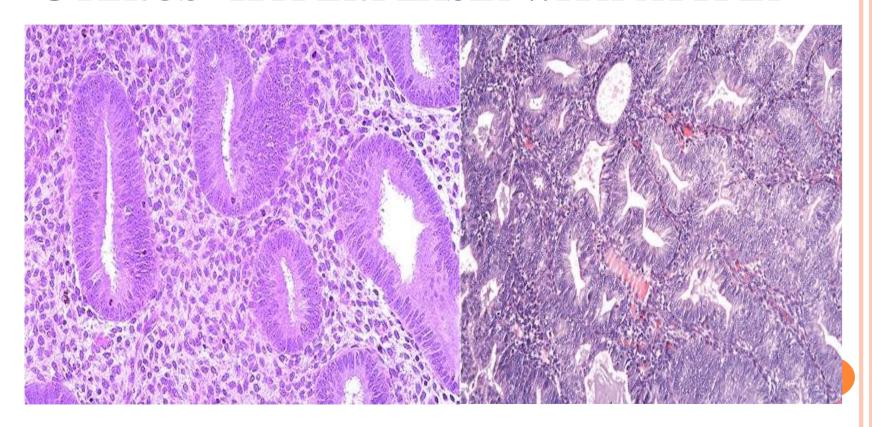

TUMORS OF THE ENDOMETRIUM

TUMORS OF ENDOMETRIUM- ENDOMETRIAL POLYPS

- Exophytic masses of variable size that project into the endometrial cavity.
- Endometrial dilated (cystically) glands, with small muscular arteries and fibrotic stroma.
- Present with abnormal uterine bleeding.

TUMORS OF ENDOMETRIUM- ENDOMETRIAL CARCINOMA

- The most frequent cancer occurring in the female genital tract.
- 50s & 60s
- Two main scenario:
- 1. Estrogen excess in the setting of endometrial hyperplasia in <u>perimenopausal</u> women → Endometrioid carcinomas.
- 2. Endometrial atrophy in older <u>postmenopausal</u> women → Serous carcinomas

TUMORS OF ENDOMETRIUM- ENDOMETRIOID CARCINOMAS

- 80% of cases of endometrial carcinomas.
- Designated endometrioid because of their histologic similarity to normal endometrial glands.
- Risk factors; (1) obesity, (2) diabetes, (3) hypertension, (4)infertility, & (5) exposure to unopposed estrogen.
- Genetic: Mutations in mismatch repair genes & PTEN tumor suppressor gene.

TUMORS OF ENDOMETRIUM- ENDOMETRIOID CARCINOMAS

- resemble normal endometrium (exophytic or infiltrative)
- Often infiltrate the myometrium & can enter vascular spaces (lymphovascular invasion).
- Graded 1-3, based on the degree of differentiation
- Stage: TNM, T: Tumor, N:lymph node, M: Metastases

TUMORS OF ENDOMETRIUM - ENDOMETRIOID CARCINOMA

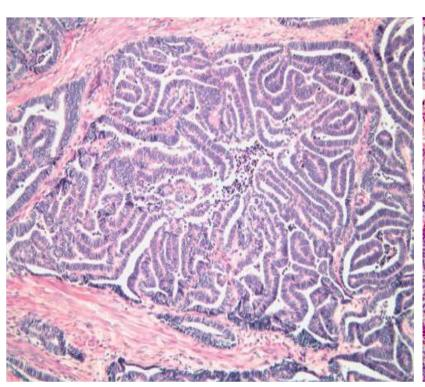

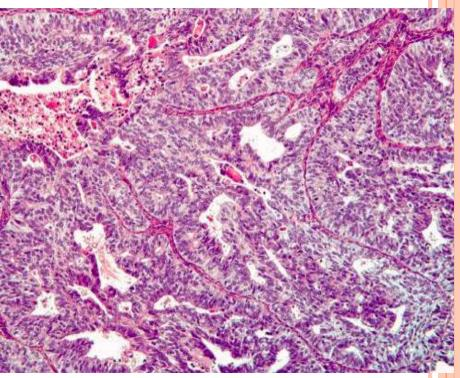

TUMORS OF ENDOMETRIUM - SEROUS CARCINOMA

- Less common but far more aggressive.
- Not associated with unopposed estrogen or hyperplasia.
- Genetic: mutations in the TP53 tumor suppressor gene.
- So, immunohistochemistry shows strong staining for p53.
- Microscopic: typically grow in small papillae with marked cytologic atypia.

TUMORS OF ENDOMETRIUM - SEROUS CARCINOMAS

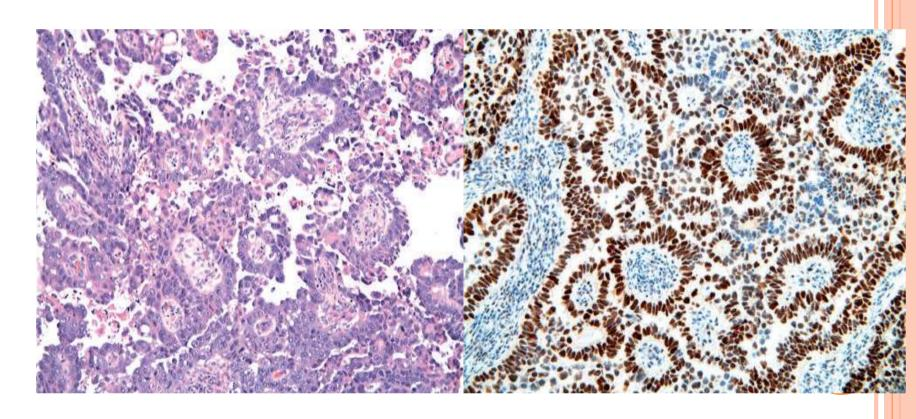

TUMORS OF ENDOMETRIUM – CLINICAL FEATURES

- Presentation: irregular or postmenopausal bleeding.
 With progression, the uterus enlarges.
- Endometrioid: slow to metastasize, but if untreated, eventually disseminates to regional nodes & distant sites.
- Serous: strongly dependent on staging but because of its aggressive behavior → often high-stage disease with a poor prognosis.

TUMORS OF THE MYOMERTIUM

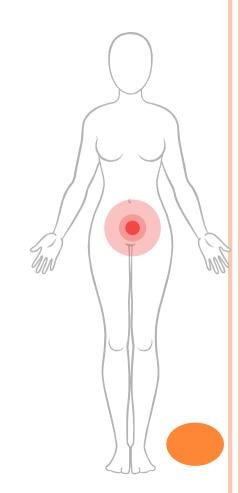

TUMORS OF MYOMERTIUM – LEIOMYOMAS (FIBROIDS)

- Benign tumors from the smooth muscle cells.
- The most common benign tumor in females, 30-50% of women of reproductive age.
- Estrogens stimulate the growth; shrink postmenopausally.
- Often asymptomatic, most frequent sign is menorrhagia.
- Rarely, if ever, transform into sarcomas, multiple lesions does not increase the risk of malignancy.

Tumors of Myomertium – Leiomyomas (fibroids)

Location: within the myometrium (intramural), beneath the endometrium (submucosal) or or the serosa (subserosal)

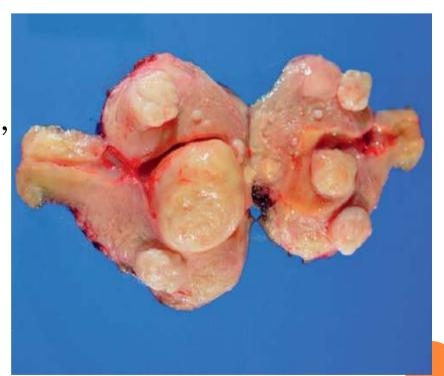

TUMORS OF MYOMERTIUM – LEIOMYOMAS (FIBROIDS)

Gross: typically sharply circumscribed, firm gray white masses with a characteristic whorled cut surface, often occur as multiple tumors.

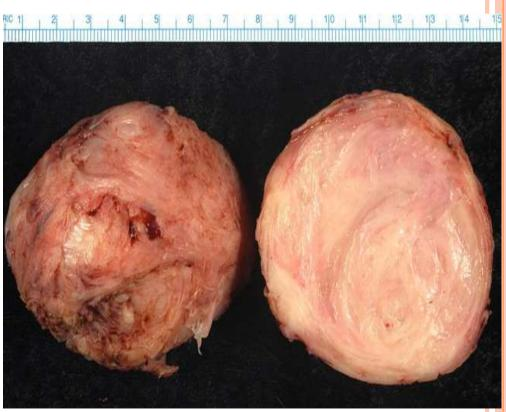

TUMORS OF MYOMERTIUM – LEIOMYOMAS (FIBROIDS)

Histologic examination, bundles of smooth muscle cells mimicking the appearance of normal myometrium

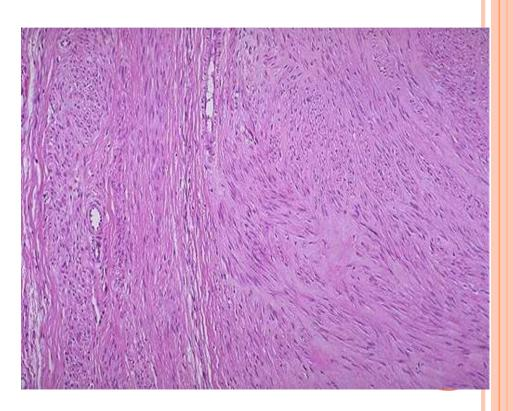

- Malignant counterpart of Leiomyoma.
- Always arise de novo (not from previous Leiomyoma)
- Solitary and mostly in postmenopausal women.
- Recurrent is common & many metastasize, typically lungs.

Gross: soft, hemorrhagic, necrotic masses.

Irregular borders.

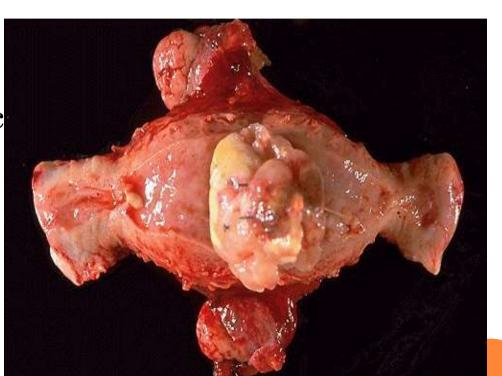

Microscopic:

Diagnostic features of leiomyosarcoma;

(1)tumor necrosis,

- (2)cytologic atypia, and
- (3) mitotic activity.

Assessment of all three is necessary to make a diagnosis.

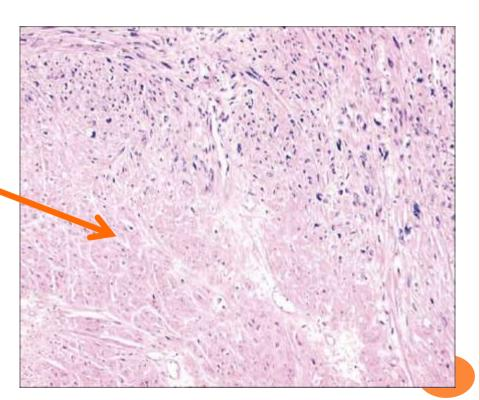

Microscopic:

Diagnostic features of leiomyosarcoma;

(1)tumor necrosis,

(2)cytologic atypia, and (3)mitotic activity.

Assessment of all three is necessary to make a diagnosis.

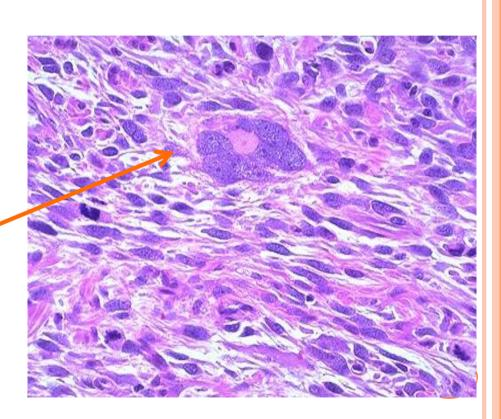

Microscopic:

Diagnostic features of leiomyosarcoma;

- (1)tumor necrosis,
- (2)cytologic atypia, and
- (3) mitotic activity.

Assessment of all three is necessary to make a diagnosis.

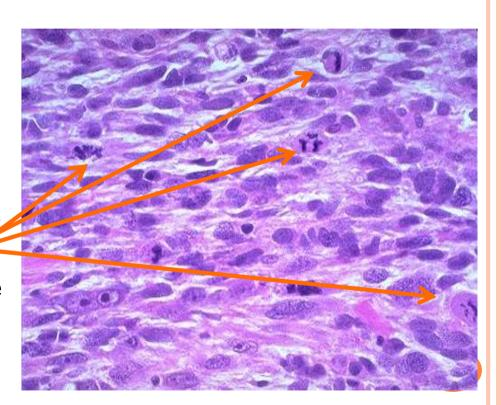

HANK YOU