





The female genital system composed of:

- 2 ovaries
- 2 Oviducts (fallopian tubes)
- Uterus
- Vagina
- External genitalia
- 2 mammary glands

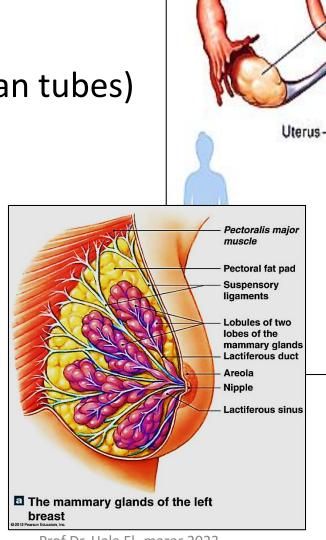

Oviducts

Ovaries

Endometrium

-Cervix

-Vagina

(lining of the

uterus)

Follicle

Function of the female genital system:

1- Produce Female hormones: ovaries → secrete estrogen & progesterone (endocrine function)

2- **Produce female gametes :** ovaries → [ova: oocytes]

(<u>exocrine function</u>)

3- **Support** & **protect** developing Embryo in the uterus

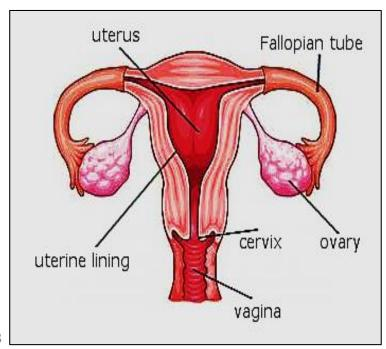

The ovary

Ovoid organ located in the pelvic cavity

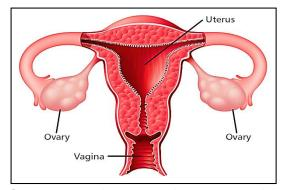

 Its outer surface is covered by a layer of simple cuboidal epithelium called germinal epithelium

The epithelium rests
 directly on CT <u>capsule of</u>
 <u>the ovary</u>: tunica albuginea

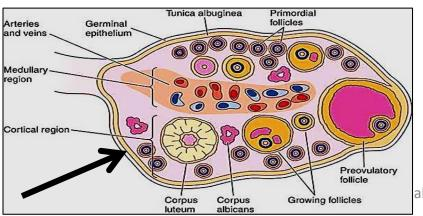

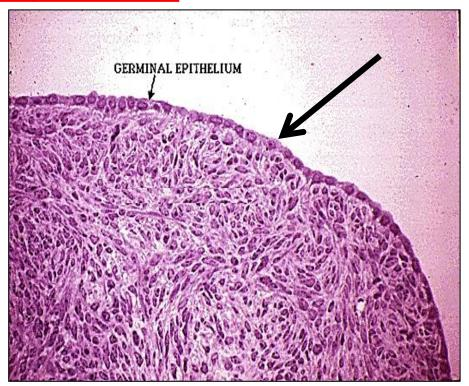

ala El- mazar 2023

The ovary

Is formed: cortex & medulla

• The cortex: contains <u>ovarian</u> <u>follicles</u> at various stages of development, separated by CT contains <u>spindle - shape stromal cells</u>

The medulla: highly vascular
 CT, lymphatic's, nerves

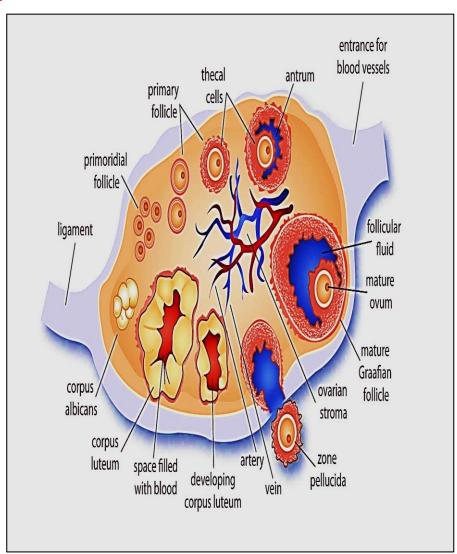

Ovarian follicles

Found <u>mainly</u> in the ovarian cortex

Their proliferation occurs at puberty & under the effect

of FSH

 Primitive germ cells called <u>oogonia</u> surrounded e <u>single layer of</u> <u>follicular cells</u>

 At puberty the ovaries contain about 400,000 follicles. However Only about 450 are liberated the rest become atretic

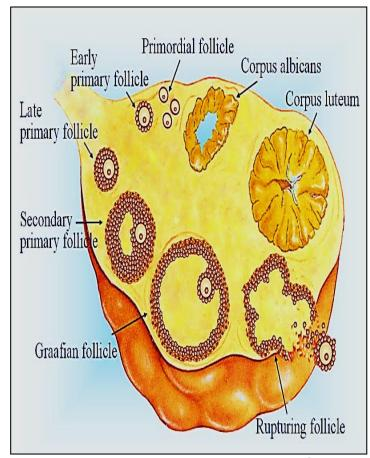

Types of ovarian follicles

1-Primordial follicles

- 2- Primary follicles:(uni or multi-laminar)
- 3- Secondary follicles: antral
- 4- Mature Graafian follicles
- 5- Atretic follicles

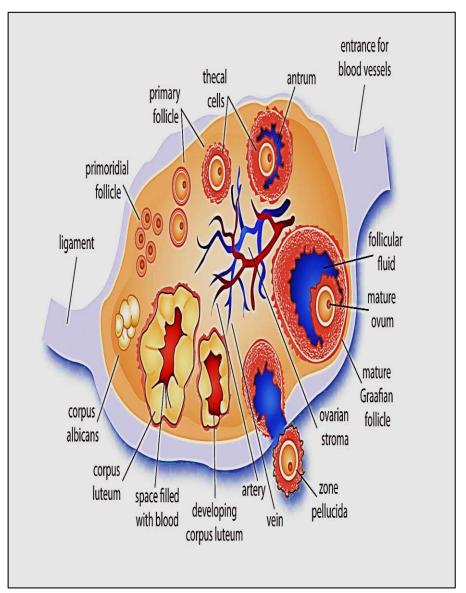

A- Oogenesis

Is the process of formation of female gamete, occurs

before birth

1- Proliferation:

➤ During fetal development (1st trimester), oogonia in the fetal ovary divide by mitosis to give rise to a large # of oogonia (7 millions/ 2 ovaries)

2- Growth: (2nd trimester)

- mitotic division stops producing any more oogonia
- The oogonia will enter the <u>prophase of 1st meiotic</u> division & stop → then called 1ry oocytes
- Primary oocytes will remain in <u>arrested development in</u> prophase of meiosis 1 until puberty

 By the beginning of 3rd trimester, most oogonia have completed their change into 1ry oocytes which become surrounded with follicular cells (Ovarian follicle: oocyte surrounded by one or more layer of epithelial cells)

B- Folliculogenesis (At puberty)

- Each month, FSH cause several <u>Primordial follicles</u> to mature.
- Throughout folliculogenesis from 1ry follicle → mature follicle, oocyte is arrested in the prophase of 1st meiotic division
- The primary oocytes resume meiosis I, just before ovulation. 1ry oocyte are diploid (2n)

primordial follicles

- Present in groups in peripheral cortex
- Formed during fetal life
- Each consists of 1ry oocyte enveloped by single layer of flat follicular cells

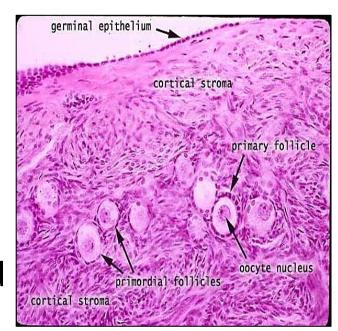

Oocyte (1ry oocyte):

- Spherical in shape
- nucleus large contains (diploid #)
 e prominent nucleolus.
- Organelles tend to gather close to nucleus

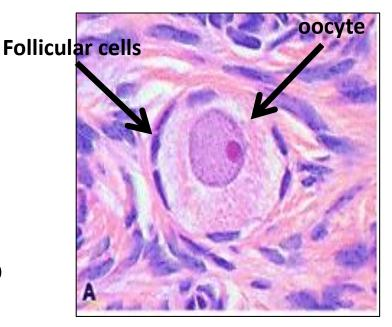

Facts about the growth of the ovarian follicles:

- With the release of FSH at puberty small group of primordial follicles each month begins a process of follicular growth
- This involves growth of <u>oocyte</u>, <u>proliferation & changes in follicular cells</u>, <u>proliferation & differentiation of stromal fibroblasts</u> around each follicle
- it not true that the entire process of maturation occurs within a single menstrual cycle. Once a primordial follicle is recruited for development almost a year is required before ovulation can occur

Primary follicle

The oocyte grows reaching a maximum diameter of about 120

μm

• Its nucleus enlarges &its mitochondria & rER 个



- The 1ry follicle are of 2 types uni- laminar & multi laminar
- Uni-laminar, single layer of cuboidal cells, develops from primordial follicle
- ➤ Multi- laminar develops from uni —laminar, by proliferation of follicular cells

- 1ry follicle growth is FSH Independent, local factors like epidermal growth factor stimulate its development
- The follicular cells are now called granulosa cells.
- Thick homogenous acidophilic layer, called zona pellucida formed between oocyte & the granulosa cells.

 Ovarian stromal cells arrange in concentric layers forming theca folliculi

Theca folliculi

Zona pellucida

Secondary (antral) follicles

 Granulosa cells start to secret fluid which begins to accumulate in spaces between the cells (FSH- dependant)

These fluid spaces <u>fuse</u> together to form a large cavity called

the antrum

The oocyte (1ry) enlarges & will be pushed to one side

- Theca folliculi will differentiate into:
- Theca interna (inner layer)
 Theca externa (outer layer)

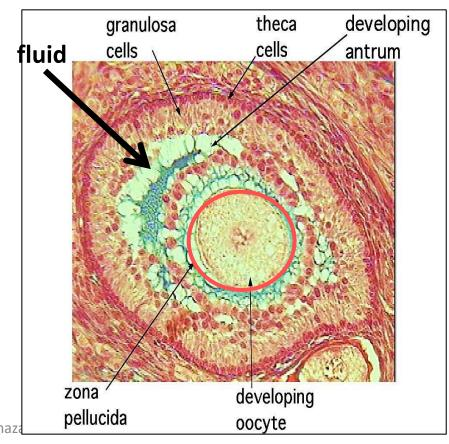

Graafine (Mature) follicle

The largest, bulges from the ovarian surface & consists of:

1- Oocyte:

it changes to 2ry oocyte with haploid # of chromosomes

just before ovulation

2- Zona pellucida:

A glycoprotein layer surrounds the oocyte

3- Corona radiata:

layer of granulosa cells surrounds the oocyte

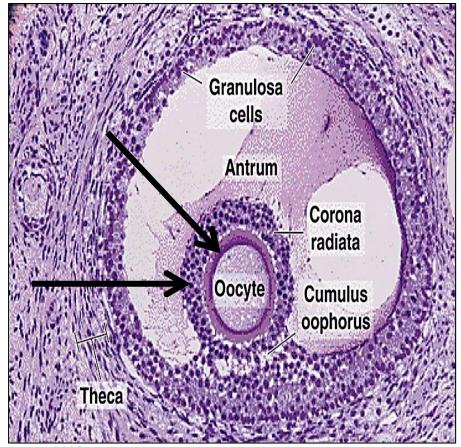

4- Cumulus oophorus:

A group of granulosa cells suspend the corona radiata + oocyte in follicular fluid

5- the granulosa cells inning the cavity called <u>membrana granulosa</u>

6- Theca interna:

Large polyhedral cells, secrete estrogen & androgen (steroid secreting cells)

7- Theca externa:

fibroblast- like layer.

Have no secretory function

There is no clear boundary between the 2 theca layers or the surrounding stroma

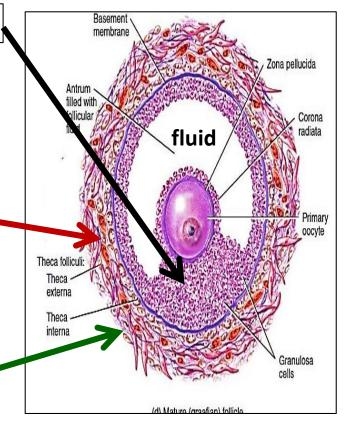

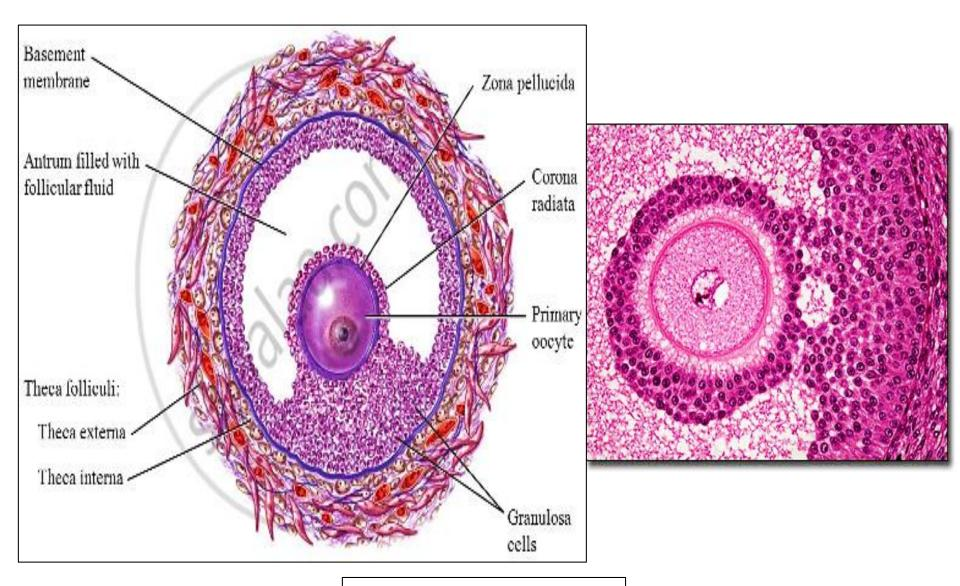

Mature Graffian Follicle

corona radiata cells penetrate the zona pellucida & make contact with microvilli of membrane of oocytes via gap junctions to provide oocyte with nourishment

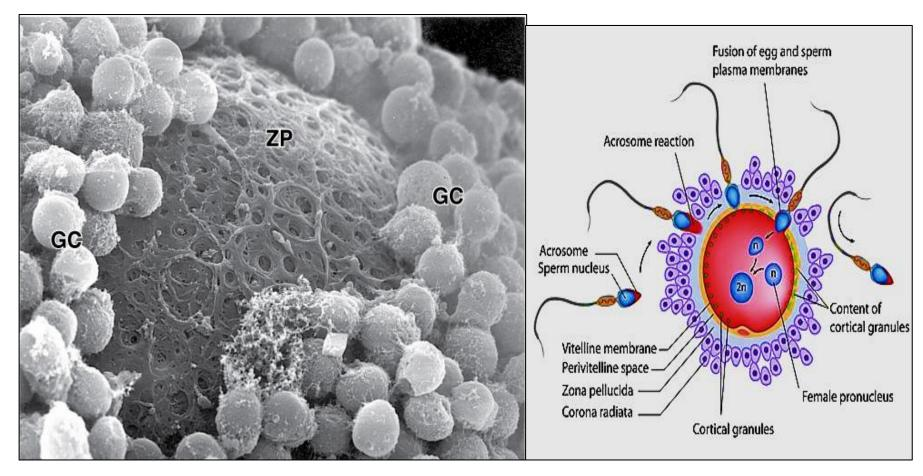

EM picture of zona pellucida

 Mature Graafian Follicle secretes <u>inhibin hormone</u> that shuts off FSH release

- Oocyte completes meiosis 1 just before ovulation
- 2^{ry} oocyte: is the stage at which ovulation occurs
- After ovulation, 2ry oocyte enter 2nd meiotic division (which will be completed only after fertilization)

 Polar bodies: When the cell divides, all the cytoplasm and organelles stay with one of the new cells, the other cell is just DNA, and is called a polar body and is discarded

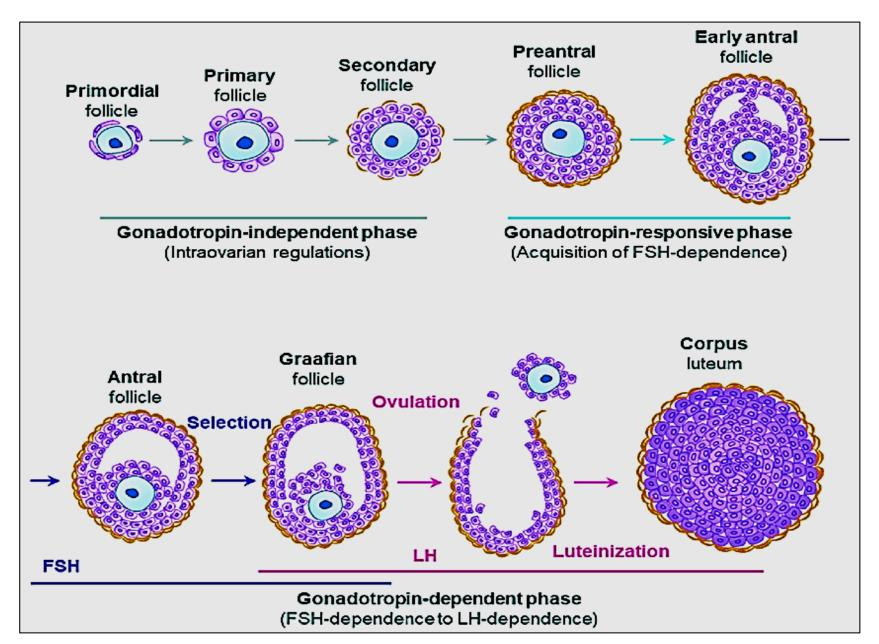

Atretic follicles

Every month about 20 1ry follicles
are activated, only one reach maturation
& the rest become degenerate (atresia)

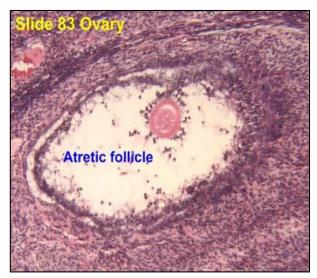

- Atresia occurs at any stage of follicular growth
- Characterized by death of oocyte & degeneration of surrounding cells. Macrophages invade the follicle to phagocytose it

 When large follicles (2ry & 3ry) degenerate → collagen scar in the ovary while the small one resorb completely

Fate of mature (Graafian) follicles (ovulation)

• High estrogen levels \rightarrow + ant. pituitary \rightarrow secretes a surge

of LH

 LH is the stimulus for ovulation (mid of menstrual cycle 14/28)

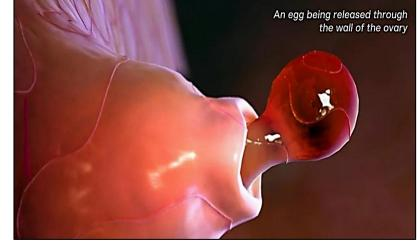

- The pressure of the liquor folliculi → causes a bulge in the follicle wall called stigma → which then rupture → liberation of oocyte in the peritoneal cavity
- The liberated oocyte is surrounded by zona pellucida, corona radiata & some cumulus oophorus cells

The oocyte is then picked up by fallopian tube

The oocyte remain viable for24 hours after that it degenerates

 The follicular fluid + some blood from the vascular theca expelled into the peritoneal cavity

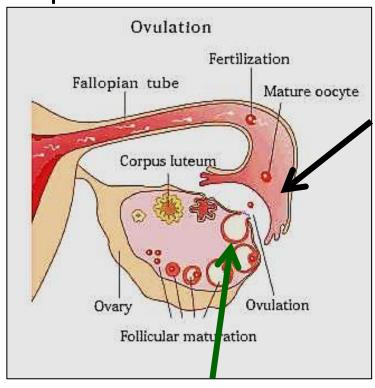

- The remaining granulosa + theca interna cells
 - → corpus luteum

The corpus luteum

- Temporary <u>endocrine gland</u>
- present in the ovarian cortex after rupture of the mature Graafian follicle
- The CL produces ↑levels of progesterone & moderate levels of estrogen

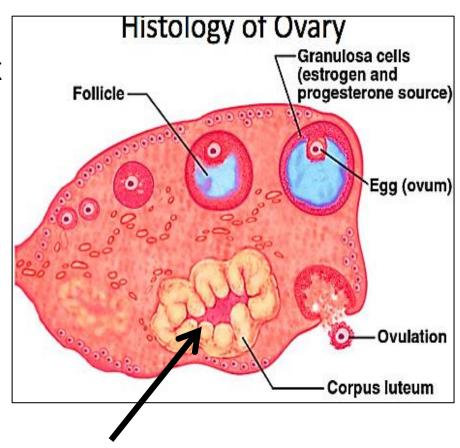

Formation & structure of CL:

After ovulation & under the effect of LH, the granulosa & theca interna cells from the corpus luteum

- The granulosa cells ↑ in size, & becomes more vascularized → granulosalutein cells
- ➤ These cells will secrete progesterone hormone (↑SER)
- The theca interna cells are smaller in size & deeply stained → theca lutein cells
- These cells will secretestrogen hormone (个SER)

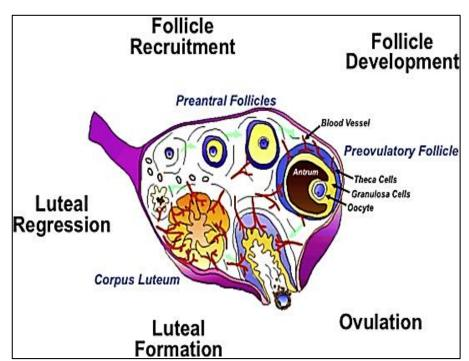

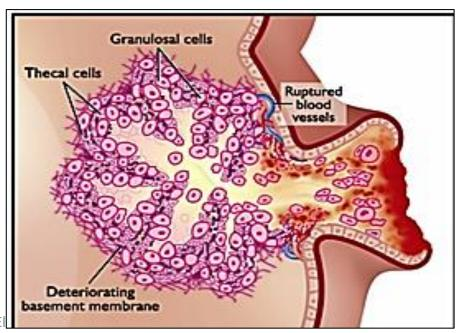

Fate of corpus luteum

- Depends on the possibility of pregnancy
- High levels of LH stimulate the corpus luteum to secrete
 progesterone for 10 -12 days
- In the absence of pregnancy →
 corpus luteum undergo apoptosis
 - → progesterone levels ↓
- → leads to menstruation & CL under go degeneraton then called corpus albicans

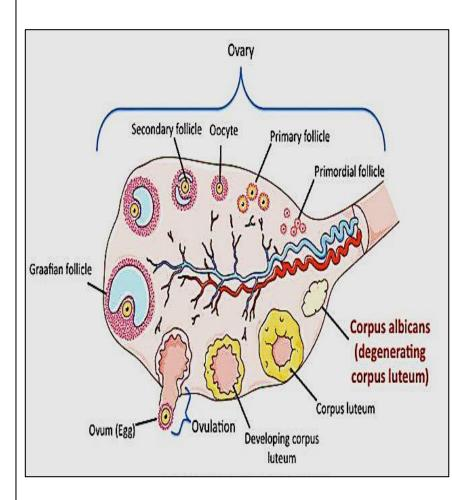

When the corpus luteum degenerates → ↓ estrogen & progesterone in blood → ↑ FSH secretion

 This stimulate the growth of another group of follicles & beginning of another cycle

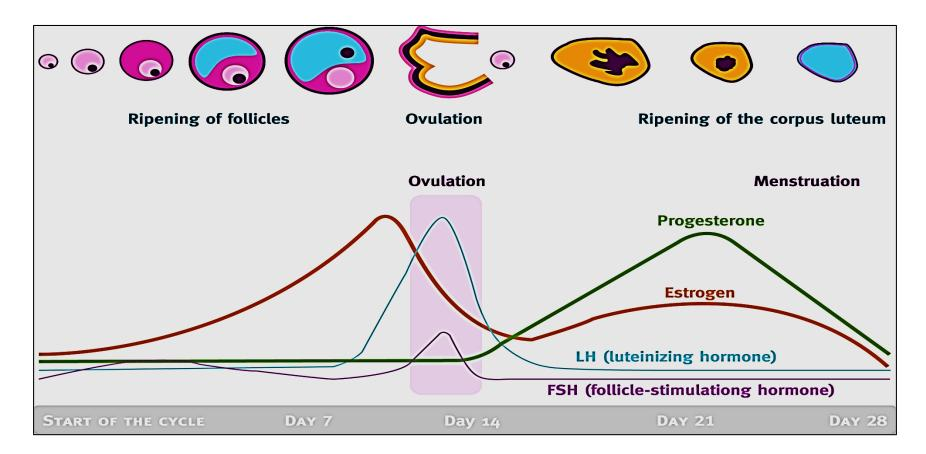

Corpus luteum of pregnancy



If pregnancy occurs → the trophoblast cells of the implanted embryo → produce human chorionic gonadotropin (HCG, similar in action to LH) → maintain corpus luteum & promotes its growth

CL will secrete progesterone & estrogen to maintain the <u>uterine</u>
 <u>mucosa</u> until the placenta become fully functioning.

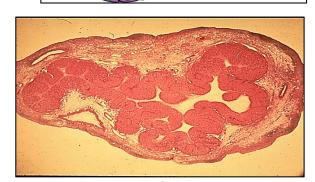

 This called corpus luteum of pregnancy & lasts for about 8 weeks gestation → degenerate → corpus albicans

Fallopian tubes (oviducts)

 muscular tubes, receive the ovulated oocyte and provide a site for fertilization

Composed of:

1- Interstitium which open into the uterus

2- Isthmus: narrow short segment

3- Ampulla expand segment where fertilization occur

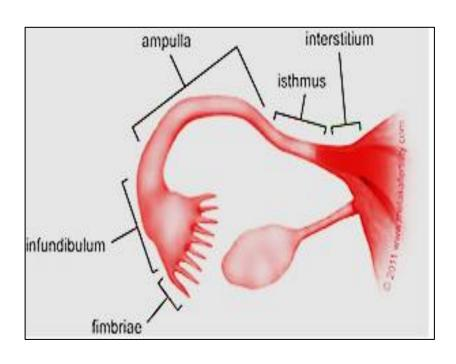

4- infundibulum contains fingerlike projections called fimbriae

The wall of the oviduct is formed of 3 layers

1- mucosa:

- Highly folded
- Simple columnar consists of :
 - ciliated & secretory (Peg cells)
 - Cilia beat toward the uterus

Peg cells: Its secretion is rich in nutrient & cytokines that lubricate the tube & aid in capacitation of spermatozoa

2- musculosa:

- IC & OL layers
- Their peristalsis play major role in pushing the ovum

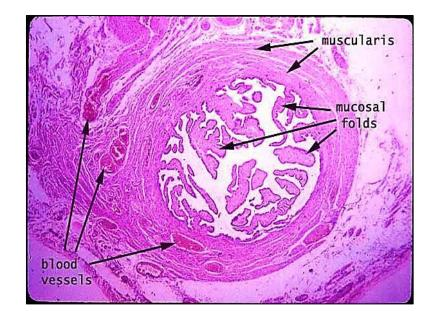

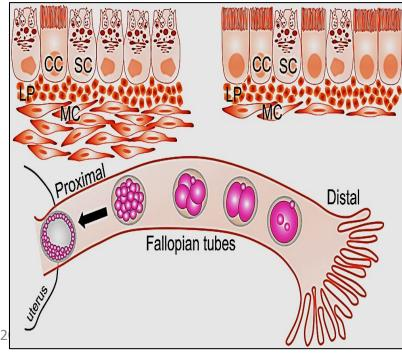

3- Serosa:

Prof Dr. Hala El- mazar 2

The uterus

Pear shaped organ

Fundus: dome shaped region

Body: Major portion of the uterus

 Cervix: cylindrical part extends from the internal os & ends at external os

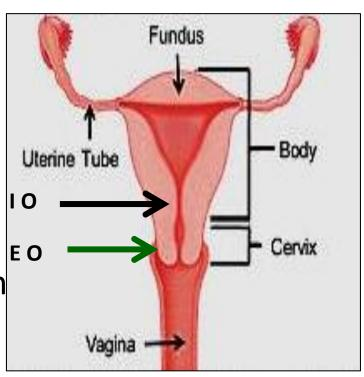

The uterine wall consists of 3

layers:

- Endometrium
- Myometrium
- Perimetrium

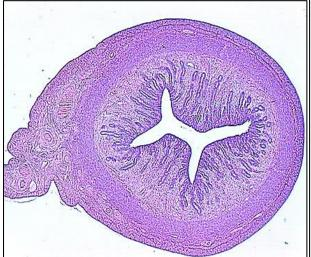

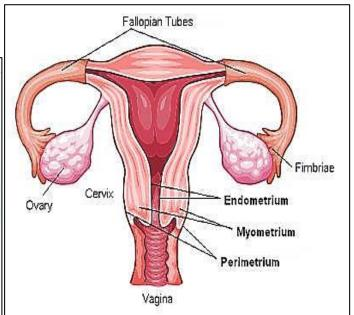

> Endometrium (mucosa)

Lined with simple columnar epithelium partially ciliated & contain simple tubular glands (endometrial glands)

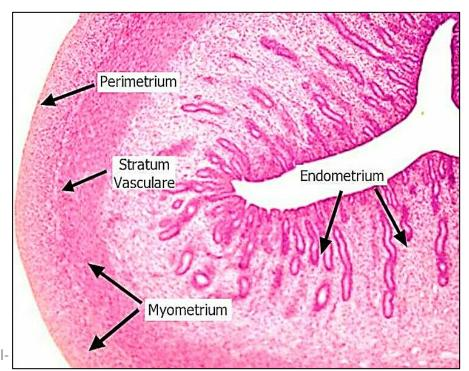

Prof Dr. Hala El-

Endometrium composed of 2 layers:

<u>Functional layer</u> superficial layer (spiral /coiled arteries) undergoes cyclic changes during menstruation (i.e. proliferative & secretory uterine phases)

<u>Basal layer</u>: deeper & adjacent to myometrium. It remains mostly unchanged during menstruation & consider as the reserve part (straight arteries)

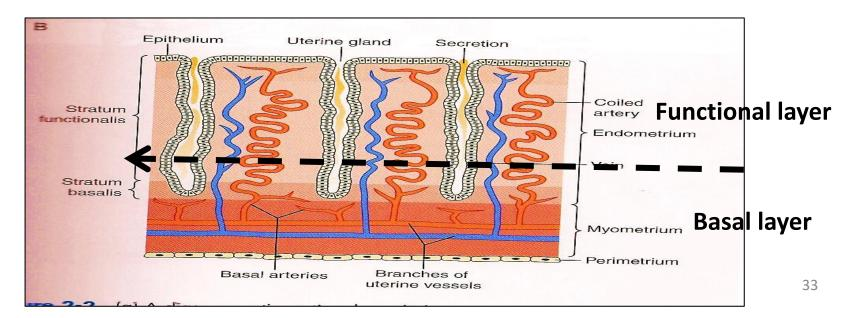

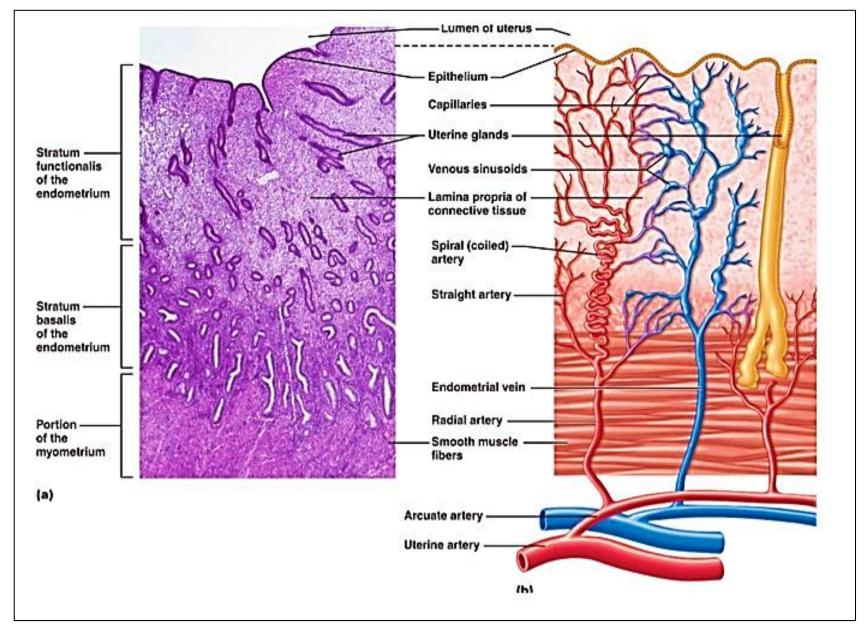

Blood supply of the wall of the uterus

Myometrium:

Is the thickest layer, Composed 3 layers of smooth muscles:

- outer longitudinal
- Middle thick, mesh like fibers, richly vascularized
- Inner circular
- Uterine muscles during pregnancy undergoes hyperplasia & hypertrophy
- Perimetrium: CT & peritoneal mesothelium

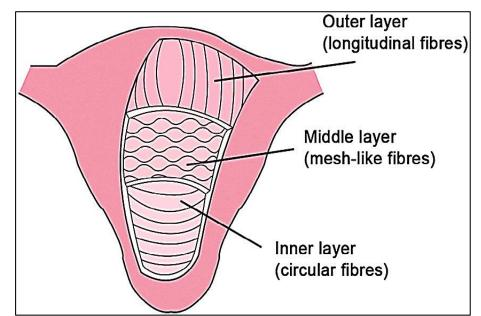

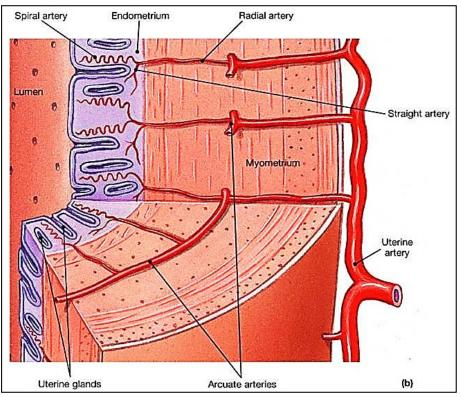

Prof Dr. Hala El-

Cervix of uterus

 Is the lower cylindrical part of the uterus (endocervix)

 Its mucosa lined with simple columnar mucus secreting epithelium & contain branched cervical glands

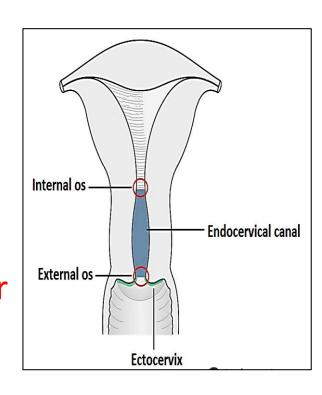

 external os: junction between cervix & vagina, lined e stratified squamous epithelium

Cervical glands

- 1- Branched mucus glands
- 2- Not significantly affected by Menstruation

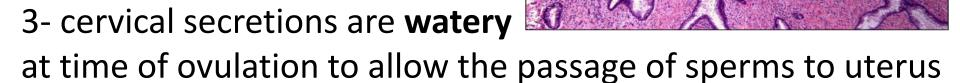

- 4- Proliferate during pregnancy& secrete **viscid mucus** to prevent passage of microorganisms
- 5- Cervical dilatation(ripening) before labor is due to intense collagenolysis, which promote its softening & normal labor

The vagina

It is a fibro-muscular canal

Wall consists of 3 layers: Mucosa, musculosa, adventitia

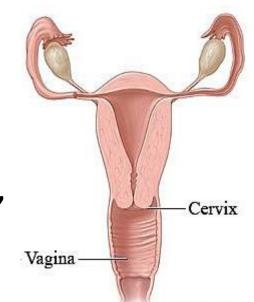

Epithelium: stratified squamous epith.

 The epith synthesize & accumulate 个 glycogen (estrogen effect)

- Normal bacteria in vaginal lumen
 - → glycogen → lactic acid
 - → acidic pH of vagina (protective barrier)

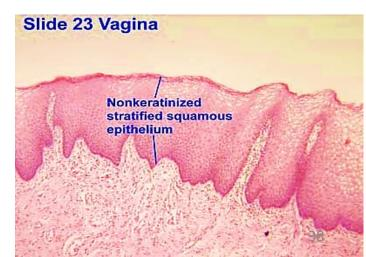

Musculosa: formed of IC & OL smooth ms. fibers

Adventitia: dense CT rich in elastic fibers

 The elasticity of the vagina is due to large number of elastic fibers in mucosa & adventitia

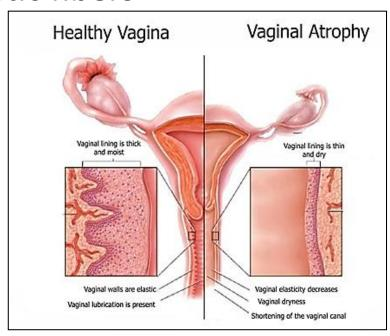

The mucus in vagina comes from cervical glands. The vagina contains <u>No glands</u>

The placenta

- Is disc shaped endocrine organ, forms during implantation
- It consists of 2 parts: maternal & fetal
- Function:

Is the site of exchange between the mother & fetus

- 1. Nutrition & respiration
- Removal of waste
- 3. Secretion of hormones

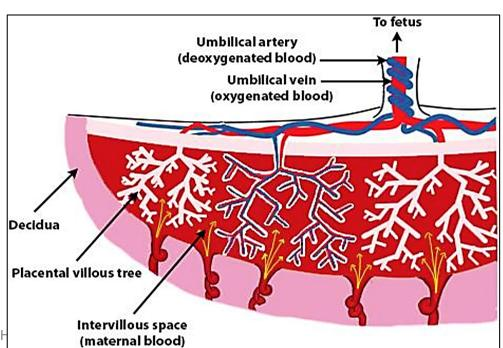

Prof Dr. H

A- maternal part (decidua basalis):

The decidua (**endometrium**) is divided into:

- Decidua basalis: between embryo
 & myometrium (most imp)
- Decidua capsularis: between embryo & lumen of uterus
- Decidua parietalis : endometrium

lining the rest of uterine cavity

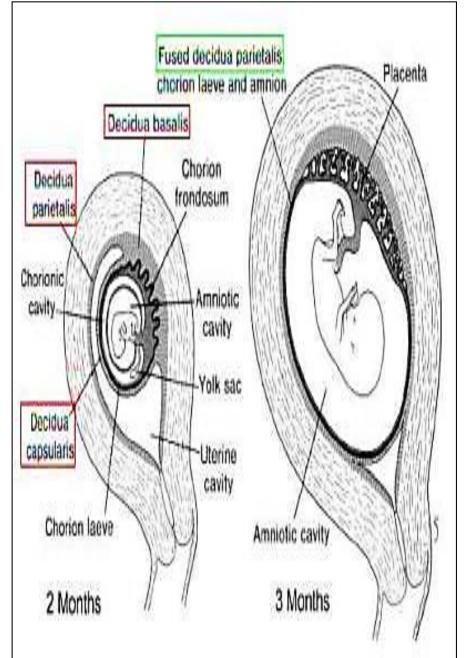

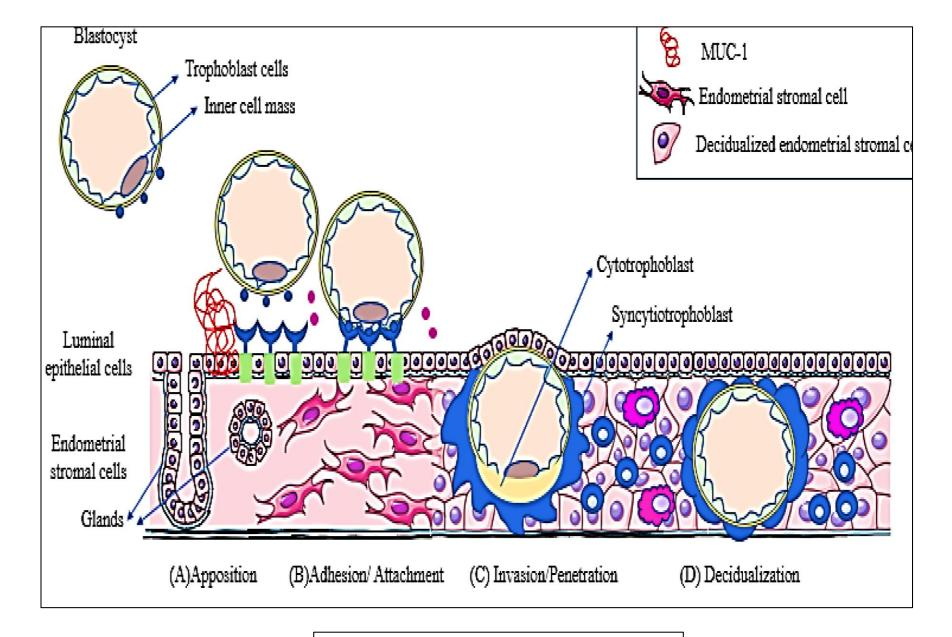

Implantation of blastocyst

B- fetal part(chorionic villi):

- Finger- like projections from the outer wall of blastocyst (Trophoblast) allow the embryo to invade the uterine wall
- By day 9 after fertilization the embryo is completely embedded in the endometrium
- The villi branch & embed in the decidua basalis
- The villi are separated by inter-villous spaces which contain maternal blood

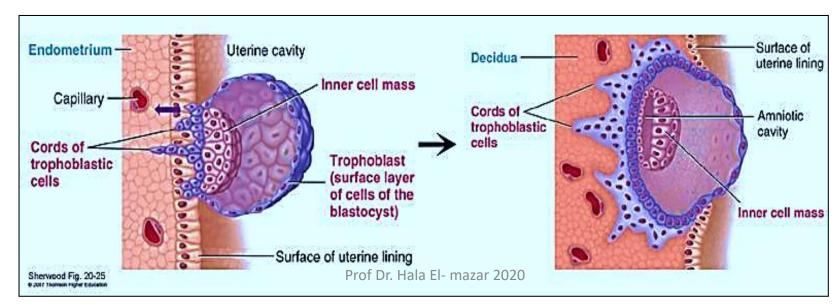

Each chorionic villus consists of:

1- Central core: contain fetal BV

2- Trophoblast: epithelial Covering formed of 2 layers:

 cytotrophoblast: inner layer (Arrow heads)

 Syncytiotrophoblast: outer layer

Fetal capillaries

Extra embryonic mesenchyme

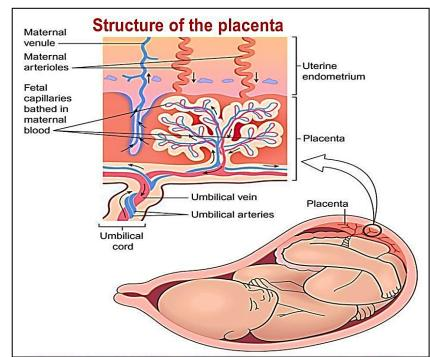

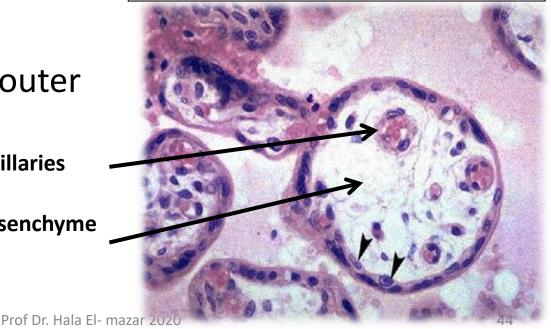

The placental barrier:

 Barrier that separate blood in the fetal circulation from blood in maternal circulation

- Is composed of:
- Endothelium of fetal capillaries
- Basal lamina of fetal capillary endothelium
- Basal lamina of cytotrophoblast
- 4. Cells of Cytotrophoblast
- 5. Cells of Syncytiotrophoblast

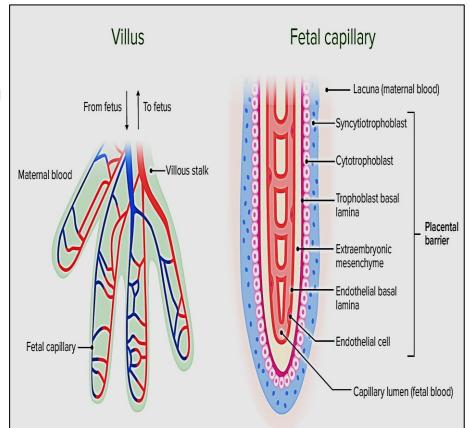

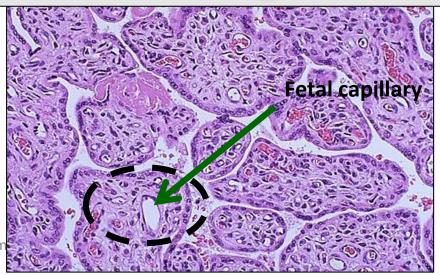

The mammary gland

An exocrine, compound tubulo-alveolar gland

 Each mammary gland consists of 15- 25 lobes separated by CT rich in fat cells

Each lobe has a main lactiferous duct that open

separately into nipple

breast structure differs to whether

- Resting (non-pregnant)
- Lactating

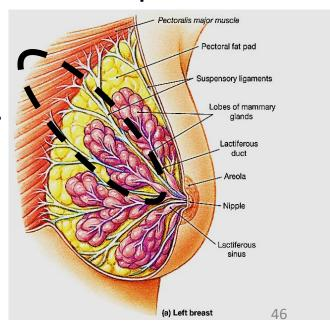

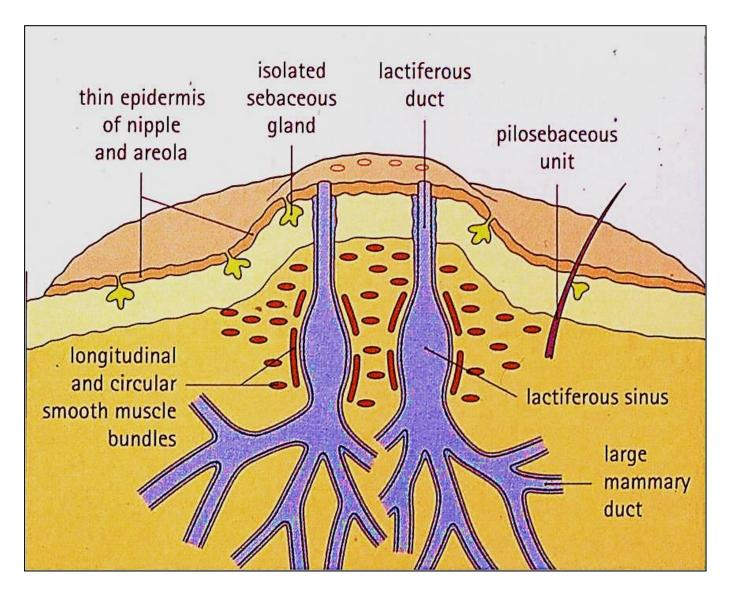

Lactiferous ducts

A- resting state:

- Each lobe consists of several branching ducts, embedded In abundant, thick loose CT
- No secretory units

B- lactating state:

- Stimulated by several hormones
- Lobules contain ducts & secretory acini separated by thin CT septa
- The acini lined by simple columnar cells surrounded by myoepithelia cells

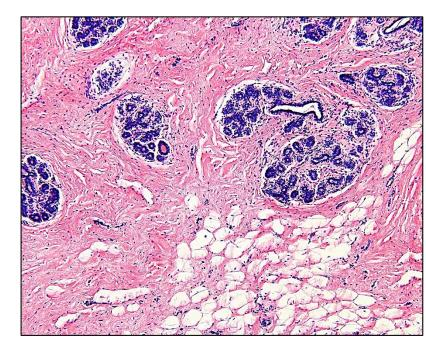

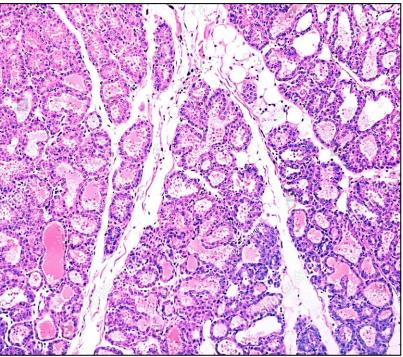

Thank you

