CVS ARCHIVE Uateen - Zah

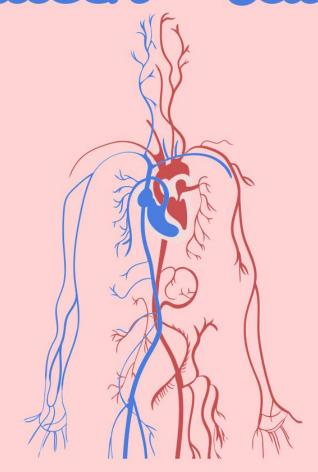

: Done by الفريق الأكاديمي

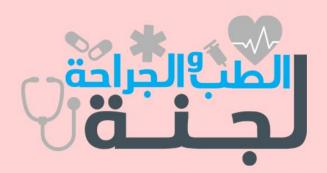

1- One of the following is not a modifiable risk factor Answer: male

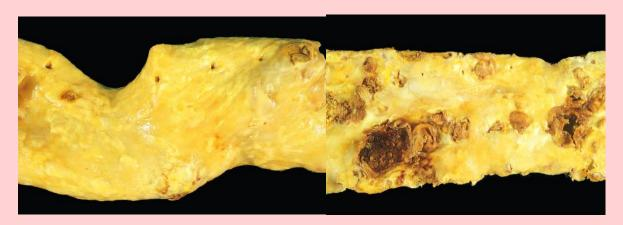

2- One is correct regarding to this picture?

Answer: disease associated with heavy myosin's B chain /hypertrophy cardiomyopathy

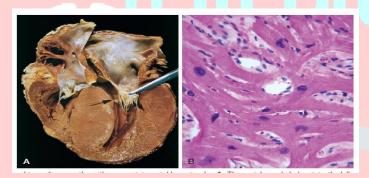

3-this picture represent which disease?

Answer: acute rheumatic heart fever

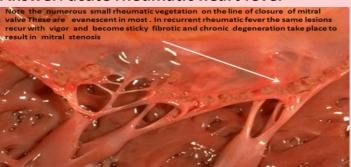

يسر لي ما استصعبته نفسي

4- This picture indicate?

Answer: myxoma

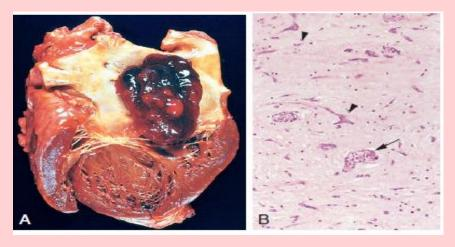

5- What period does this picture indicate?

Answer: Within 2-8 weeks



6- Which of the following is incorrect regarding this picture?

Answer: it happened to women older than 50 years old

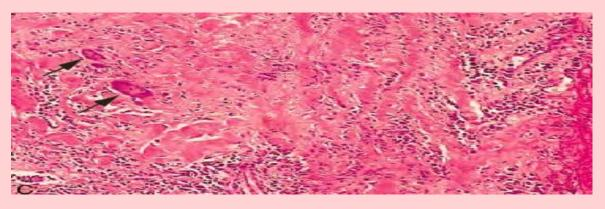

7- The histological picture indicate a disease which is?

Answer: Granulomatosis With Polyangiitis

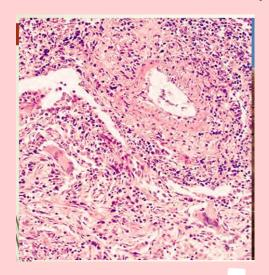

8- The histological picture indicate a disease which is?

Answer: LEUKOCYTOCLASTIC vasculitis

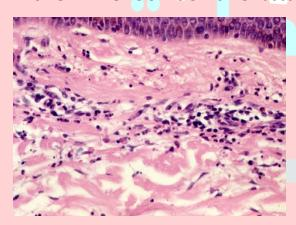

9- Which of the following is incorrect regarding this picture?

Answer: proliferation of smooth muscles





التفوق تجربة تستحق العناء



10 - which type of aortic dissection?

Answer: deBakey type 2



11-the arrow represent :

Answer: the cephalic vein

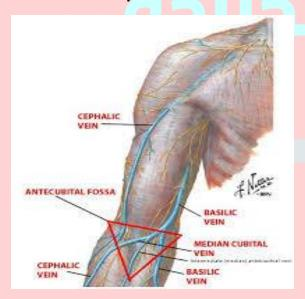

12- the arrow represent:

Answer: thyrocervical trunk

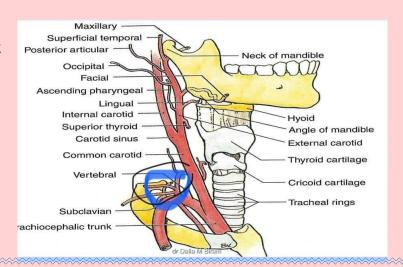

13- QT interval:

Answer: electrical ventrecular systole

14- PR interval:

Answer: shorten by AV nodal rythem

15- the arrow represent:

Answer: right coronary artery

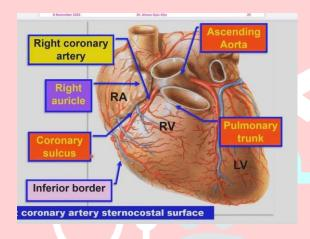

16- this arrow represent:

Answer: subscapular artery

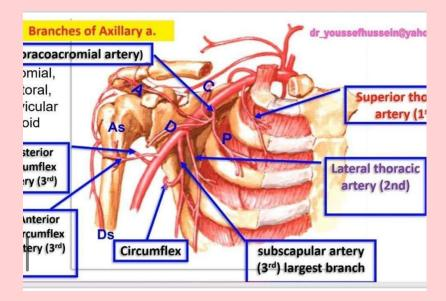

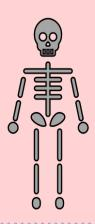



17- this arrow represents:

Answer: median nerve

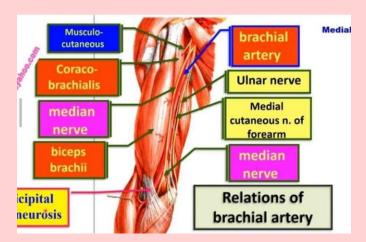

18- this arrow represent:

Answer radial artery

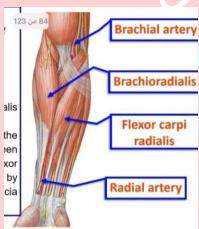



19- this arrow represent:

Answer: peroneal artery

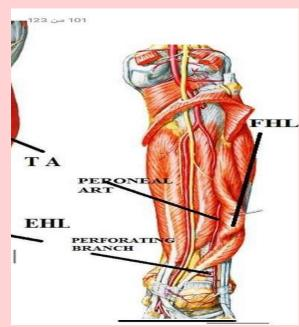

20- this arrow represent :

Answer: medial planter

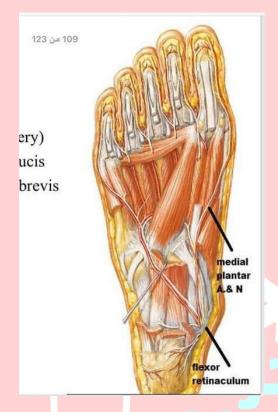



Answer: Gap junctions to prevent the cells from pulling apart

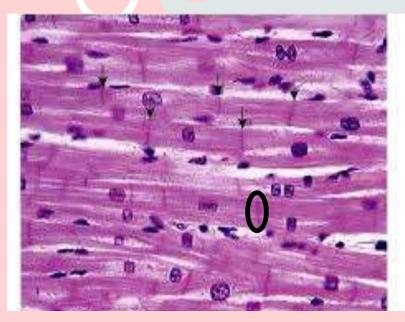

كن عالي الهمّة ,, ولا ترضى بغير القمّة

22- the arrow represent :

Answer: arteriole

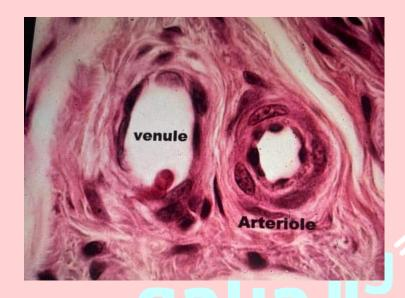

23-what type of blood vessels is in the picture:

Answer: radial artery

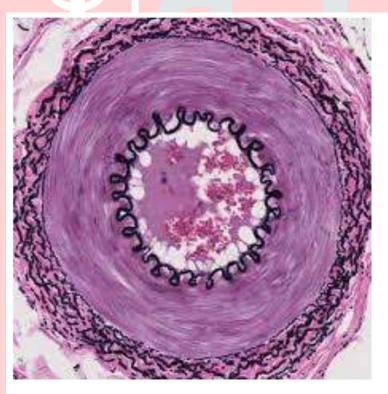

اللّهم إني أسألك خير المسألة ، و خير الدعاء و خير النجاح

24- the lead 1 located:

Answer: between the left arm and the right arm.

25- V6 located:

Answer: in the 5th intercostal space at the mid-axillary line

26-a patient suffer from atherosclerosis what are the possible changes to the pulse, diastolic and systolic pressures?

Answer: increase pulse and systolic pressures and decrease in diastolic pressure

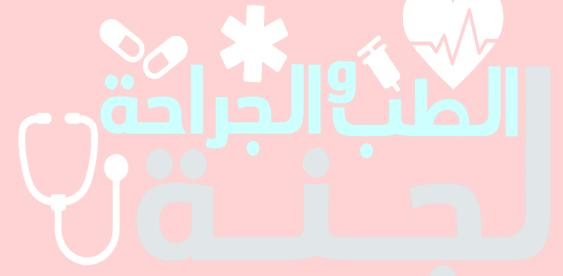

اللهُمَّ أَلهمنا علمًا نعرف به أوامرك ونجتنب به نواهيك، وارزقنا بلاغة فهم النبيين وفصاحة حفظ المرسلين وسرعة إلهام الملائكة المقربين وعلمنا أسرار حكمتك يا حيُّ يا قيوم

