PROJECTION FIBERS & BASAL NUCLEI

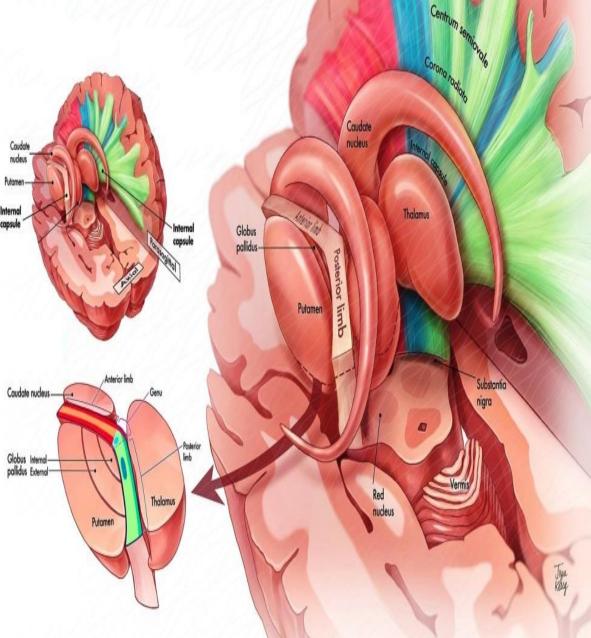

BÝ DR ABULMAATÝ MOHAMED ASSISTANT PROFESSOR ANATOMÝ & EMBRÝOLOGÝ MUTAH UNIVERSITÝ

Def.:-afferent(ascending) and efferent (descending) fibers to and from cerebral cortex

It includes

- -the projection fibers of hippocampal Caudate formation (Fornix)
- -the projection fibers of rest of cortex Putamen-(corona radiata & internal capsule)

Interna

capsule

1-corona radiata

- Fan shaped sheet
- Superiorly its fibers diverge anteroposteriorly and transversely to reach the cerebral cortex
- inferiorly its fibers converge to form internal capsule

Internal capsule

corona radiata

- **PROJECTION FIBERS**
- 1-corona radiata
- Descending fibers
- 1- cortico-spinal fibers
- to AHCs of spinal nerves
- <u>2- cortico-nuclear(bulbar) fibers:</u> to motor nuclei of cranial nerves
- <u>3-cortico-pontine fibers:</u>
- to pontine nuclei then continue as pontocerebellar fibers . They are 4 types
- frontoponine occipitoponine
- parietopontine temporopontine
- <u>4-cortico rubral fibers:</u>
- to red nucleus in midbrain

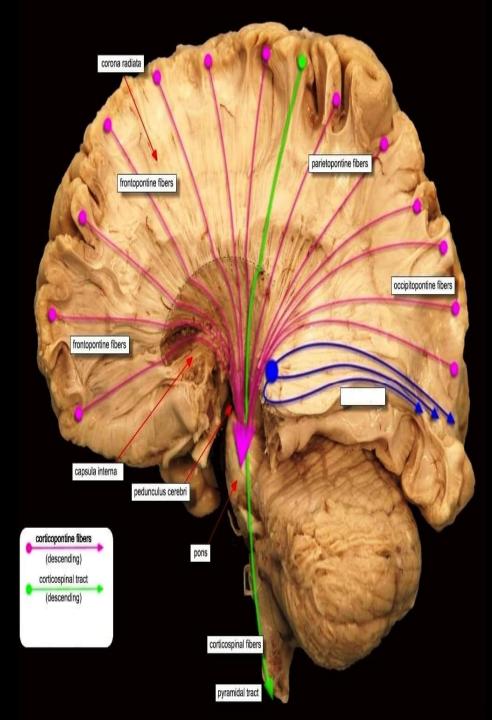

PROJECTION FIBERS 1-corona radiata

- Ascending fibers: All from thalamus so called thalamic radiations
- <u>1- ant. thalamic radiation:</u>
- from ant. & medial nuclei of thalamus to frontal lobe
- <u>2- superior thalamic radiation</u> : from VPL nucleus of thalamus to parietal lobe (sensory area 3,1,2) so called sensory radiation
- <u>3- post. Thalamic radiation</u>: from LGB to the occipital lobe (visual area) so called optic radiation
- <u>4-inferior thalamic radiation :</u> from MGB to the temporal lobe (auditory area) so called auditory radiation

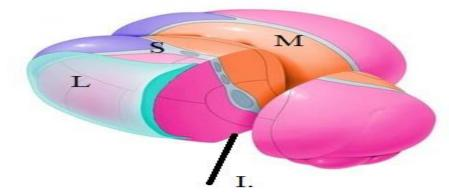

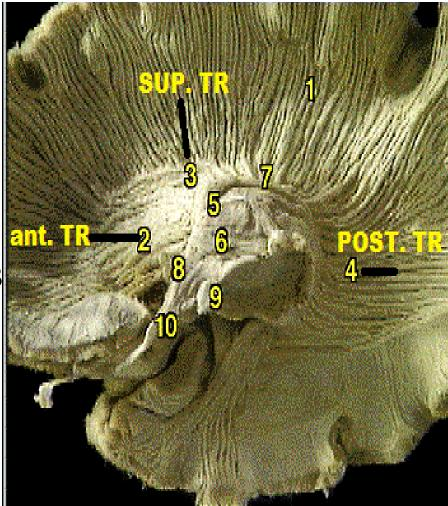

- 2-internal capsule
- Def. & site:
- It is the fibers of corona radiata after being collected on the medial side of lentiform nucleus , lateral to head of caudate and thalamus

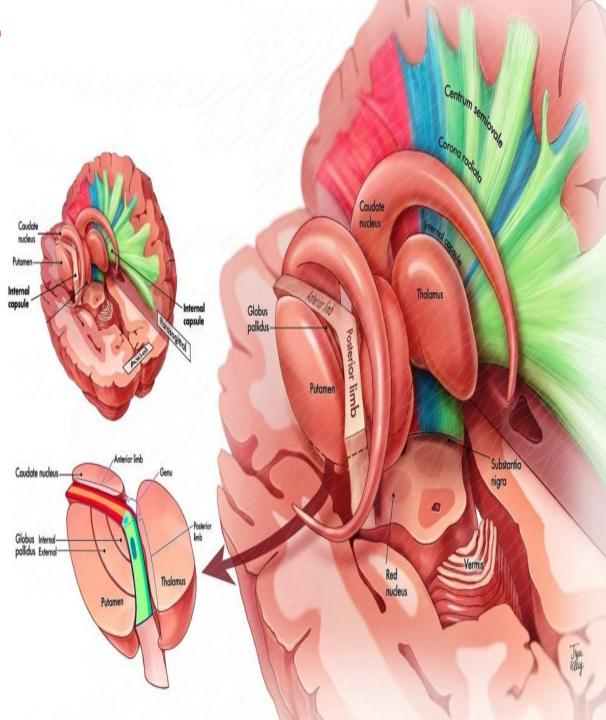

PROJECTION FIBERS 2-internal capsule

Shape & Parts & relations:

In transverse section: V shaped with its concavity directed laterally towards the lentiform nucleus. has

<u>1-short ant. limb:</u> between head of caudate (medially)&lentiform (laterally)

<u>2-long post.limb:</u> between thalamus (medially) &lentiform (laterally) so called thalamolenticular part

<u>3-genu (apex):</u> between head of caudate(ant.) ,thalamus(post.) &Lentiform nucleus (laterally)

4-retrolenticular part:

behind lentiform

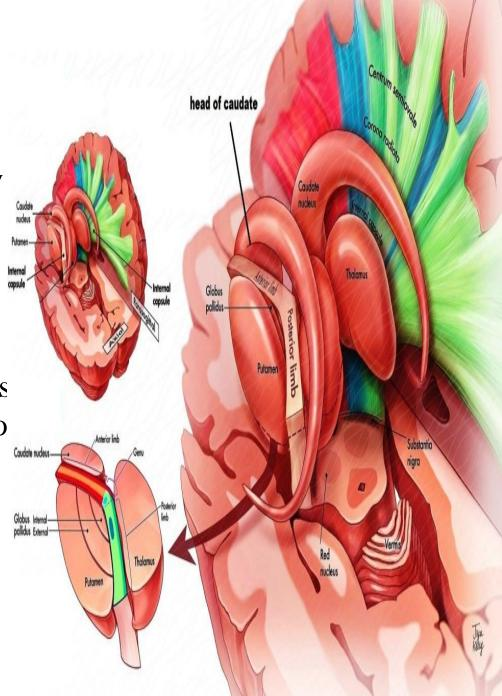

- 2-internal capsule
- Shape & Parts & relations:
- in coronal section:
- L shaped
- with post. limb & 5-sublenticular part which lies below post. end of lentiform N.
- continuity:
- superiorly:
- continuous with corona radiata *inferiorly:*
- continuous with crus cerebri

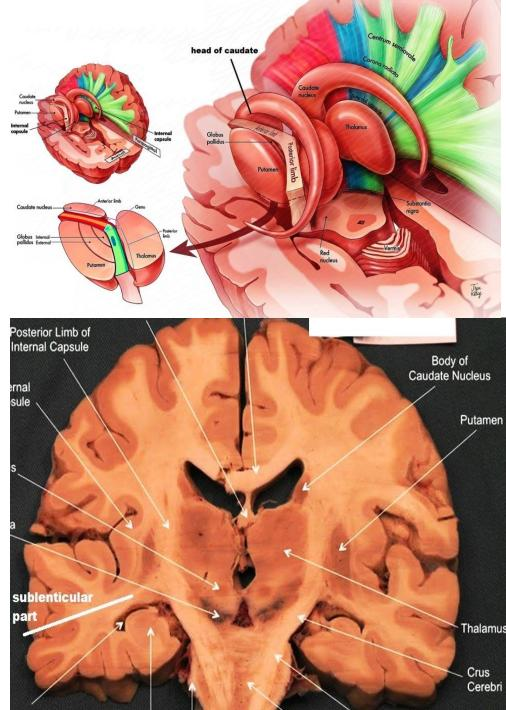

			converting and the second s
descending fibers	ascending fibers	part	Tercentron files
fronto pontine	ant. thalamic R	ant. limb	Capeula strate Capeula strate (desending)
cortico nuclear		genu	ant. TR 2 3 3 5 4 10 1 1 1 1 1 1 1 1 1 1 1 1 1
<i>-cortico spinal</i> -frontopontine -corticorubral	superior thalamic R	post. limb	Anterior limb Head of caudate nucleus Head of caudate nucleus Anterior thalamic radiation
Parieto pontine occipito pontine	Posterior (optic)radiation	retrolenticular part	Genu Corticobulbar tract Thalamus
temporo pontine	Inferior (auditory) radiation	sublenticular part	Superior thalamic radiation Corticospinal fibers to lower part of the body Auditory radiation geniculate body Lateral geniculate body Optic radiation



Def.:-Masses of grey matter situated inside white matter of each hemisphere near the basal (inferior) surface. They are

- 1-caudate nucleus
- 2-lentiform nucleus
- 3-amygdaloid nucleus: deep to uncus
- 4-claustrum

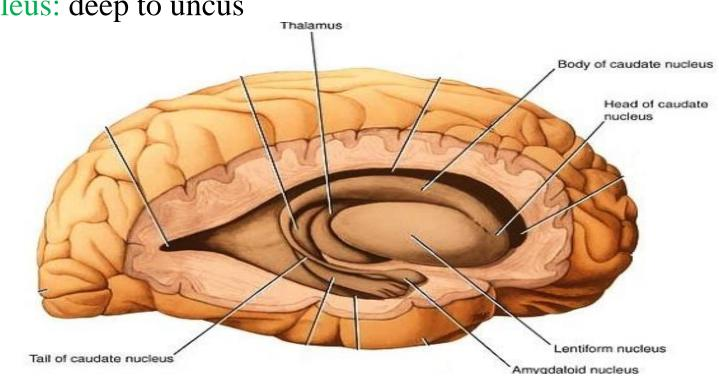

- Lentiform
- Shape
- biconvex lens,
- with ant. and pos. ends,
- convex lateral and medial surfaces
- Parts
- as seen in sections, it is two parts: putamen, globus pallidus
- 1-putamen:
- Larger-Lateral-darker(multiple small cells)-the afferent part
- 2-globus pallidus:
- Smaller-medial-paler-(fewer larger cells)-the efferent part

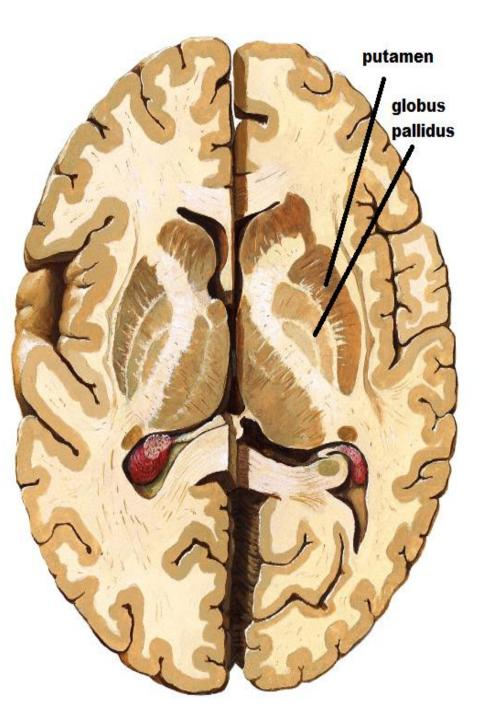

caudate

Shape

- tailed comma shaped nucleus,
- Parts:-formed of head, body & tail
- <u>1-head:</u> pear shape bulging ant. Part in front of thalamus
- <u>2-body:</u> narrow part that extends along the thalamus . Begins at the ant. end of thalamus & ends at post end of thalamus
- <u>3- tail:</u> the narrowest part of the caudate nucleus, extending forward from post. end of thalamus, to ends in the amygdaloid nucleus, opposite the uncus

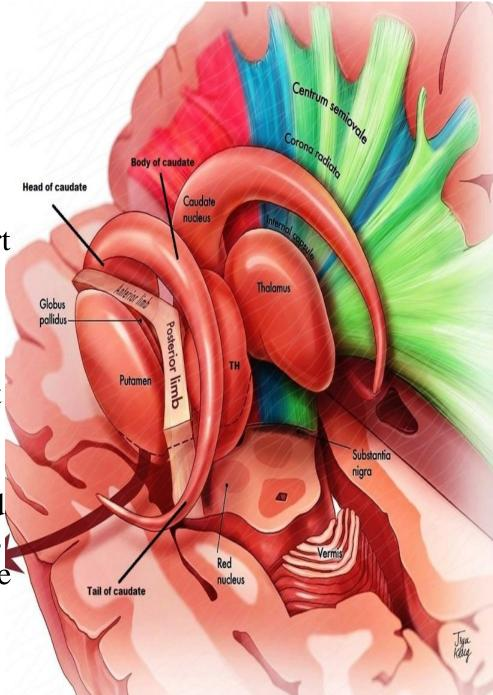

<u>N.B.</u>

Caudate enclose:

- 1- thalamus
- 2- int. capsule as the body is medial to internal capsule while the tail is lateral to it
- caudate is enclosed by: lateral ventricle

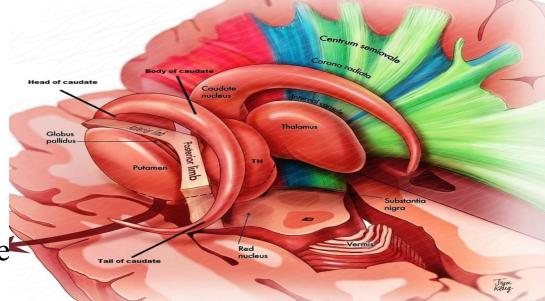

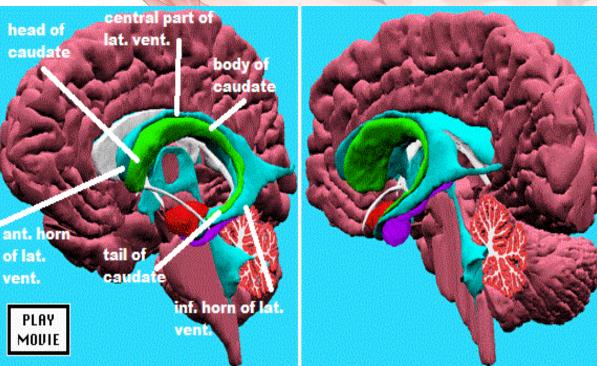

N.B.:-striatum

- it is caudate, lentiform & ant. limb of int. capsule
- -called striatum because head of caudate& ant. end of
- putamen of lentiform are connected together by grey striations across & below ant. limb of internal capsule.

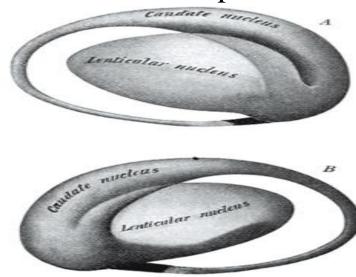

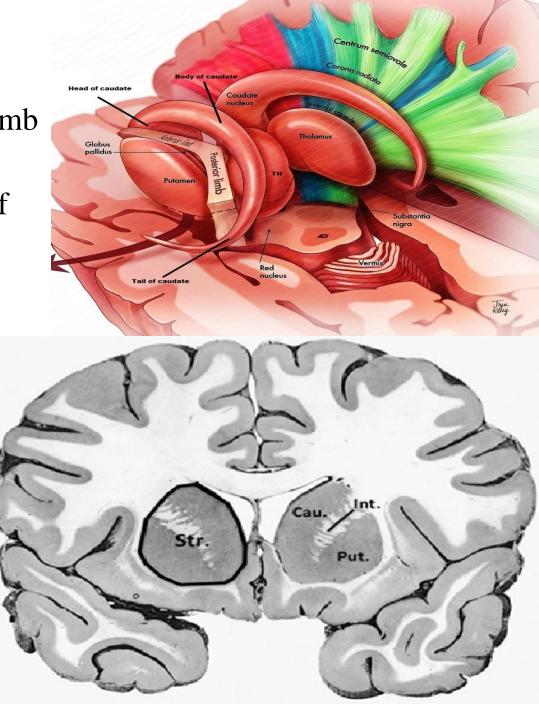

BASAL NUCLEI Relations of lentiform

- Medially : highly convex surface
- -int. capsule that separate it from
- head of caudate(anteriorly&
- -thalamus (posteriorly) laterally:
- in order from medial to lateral
- external capsule
- claustrum
- extreme capsule
- insula.

ant. end : -striatum post. end :-optic radiation in retrolenticular part of int. capsule

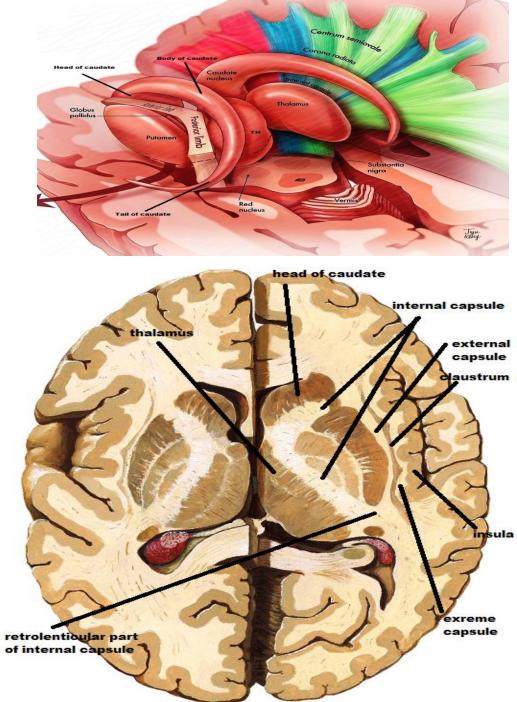

Relations of lentiform inferiorly:

- -ant. commissure: form groove on the inferior surface of lentiform nucleus
- ant. perforated substance:pierced by striate arteries.
- -amygdaloid

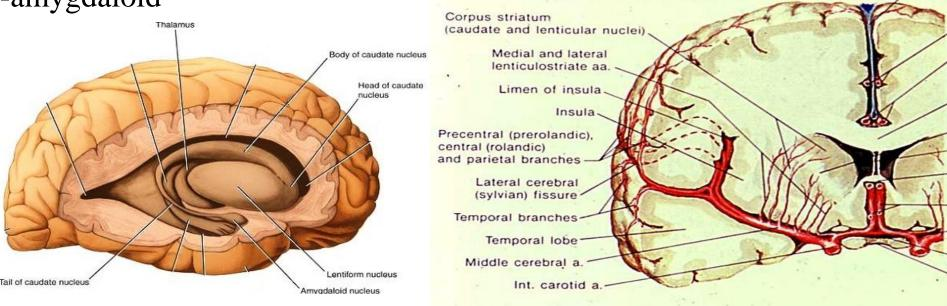

Caudate

Amygdala

Putamen

Anterior /

Internal capsule

Falx c

Relations of lentiform inferiorly:

sublenticular part of int. capsule that separate the lentiform fromstria terminalis

-tail of caudate

- inferior horn of lateral ventricle

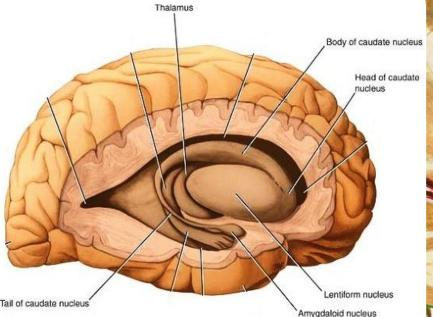

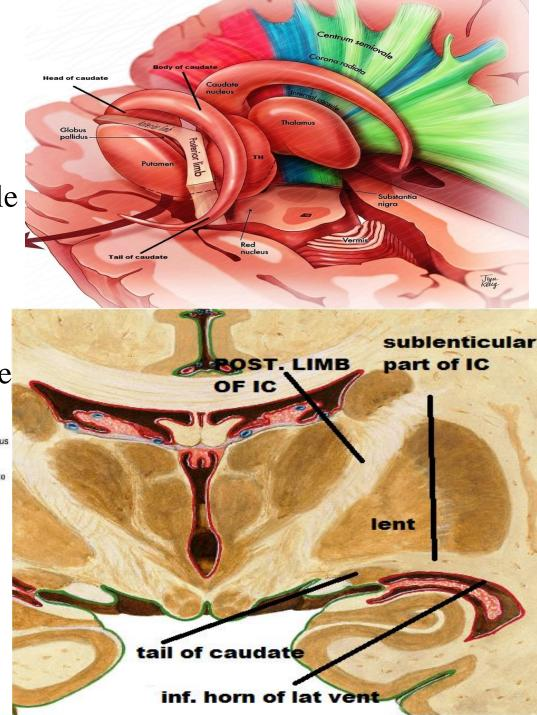

- Relations of caudate head
- seen in ant. coronal section with the following relations:
- forms lateral wall of ant. horn of lateral ventricle
- -forms medial boundary of ant. limb of int. capsule -partly connected with : Pu ant. end of putamen forming striatum

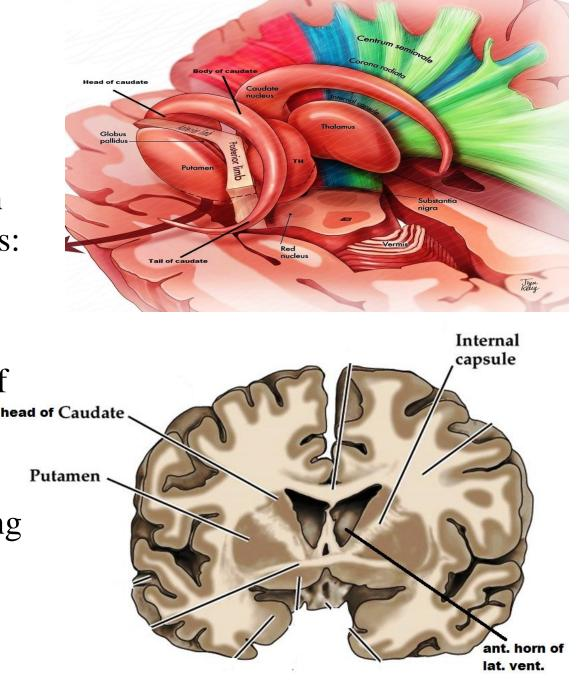

BASAL NUCLEI Relations of caudate body

- seen in middle coronal section with the following relations:
- -it lies superolateral to thalamus separated from it by groove that contain stria terminalis & thalamostriate v.
- -forms the most lateral structure in floor of central part of lateral ventricle

tail

form part of the roof of inferior horn of the lateral ventricle

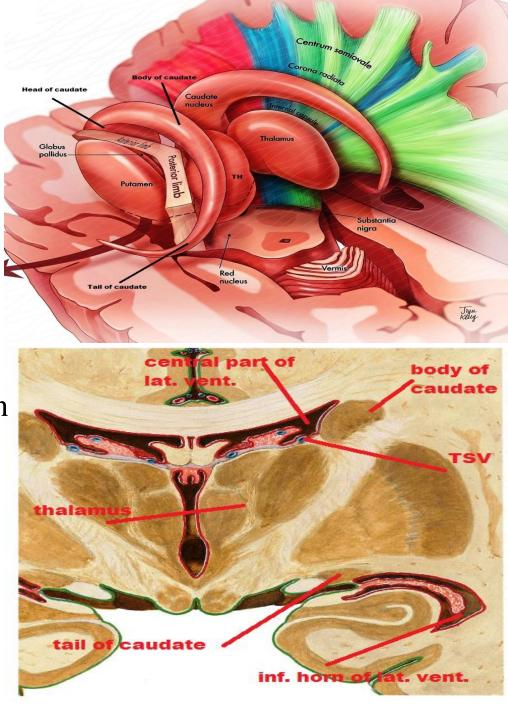

Claustrum

- Site: thin plate of grey matter () lentiform nucleus & insula
- Shape & relations:
- -medial surface is smooth & is separated from putamen of lentiform by external capsule
- -lateral surface is irregular and is separated from insula by extreme capsule

retrolentioular part of internal capsule



