endocrine module

anatomy lab

pituitary gland

Copyright © The McGraw-Hill Companies, Inc. Permission required for reproduction or display.

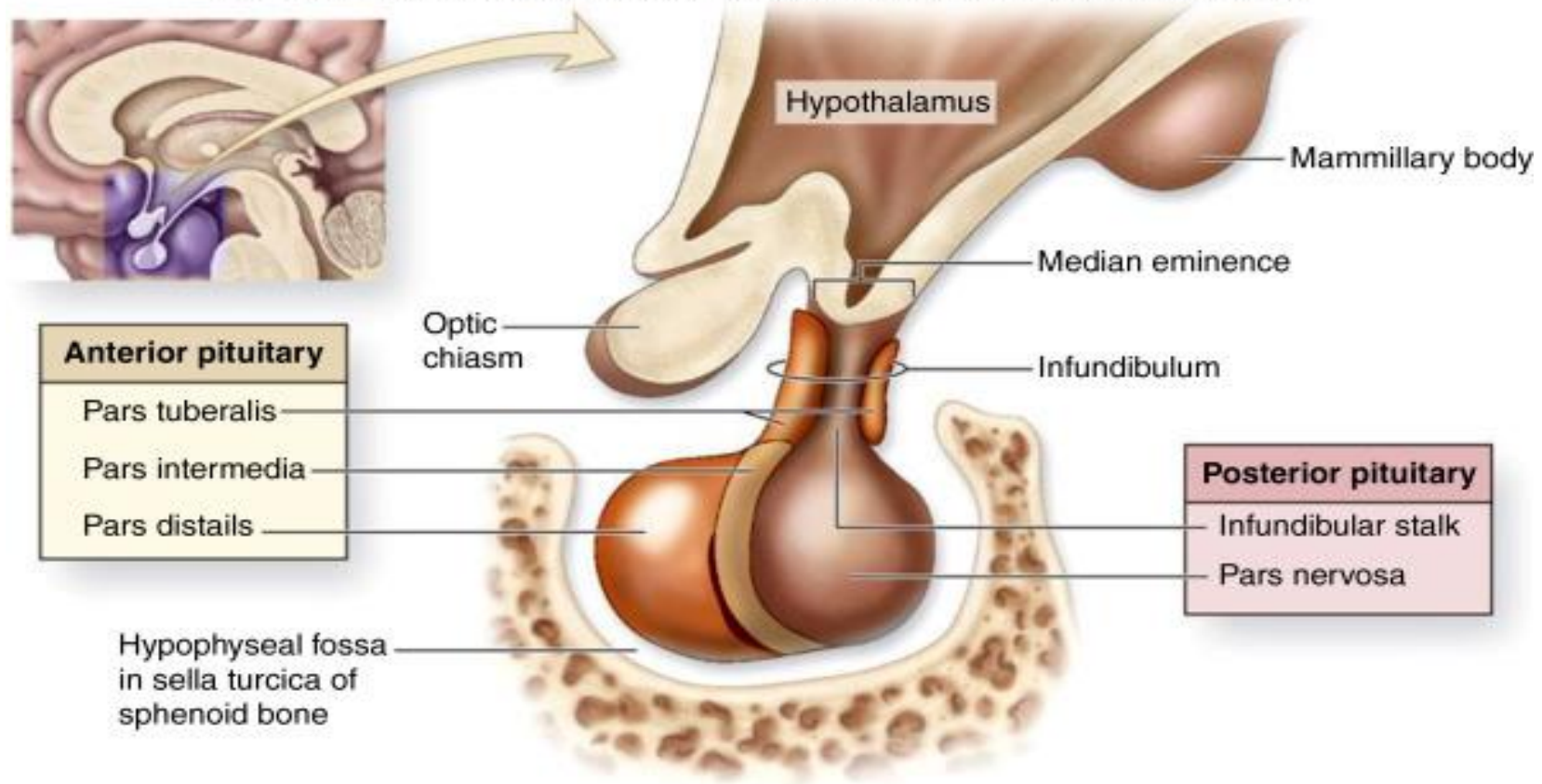

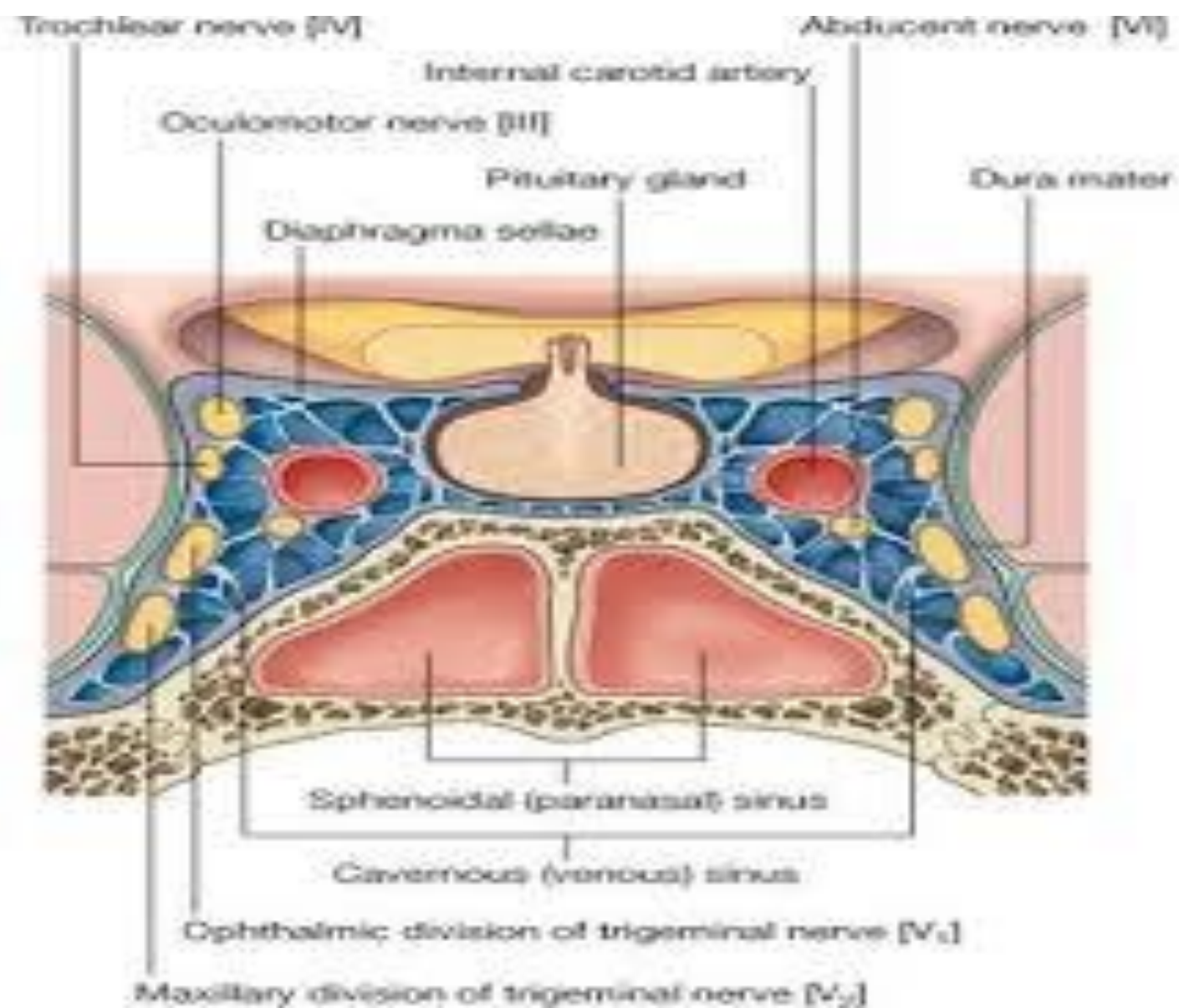

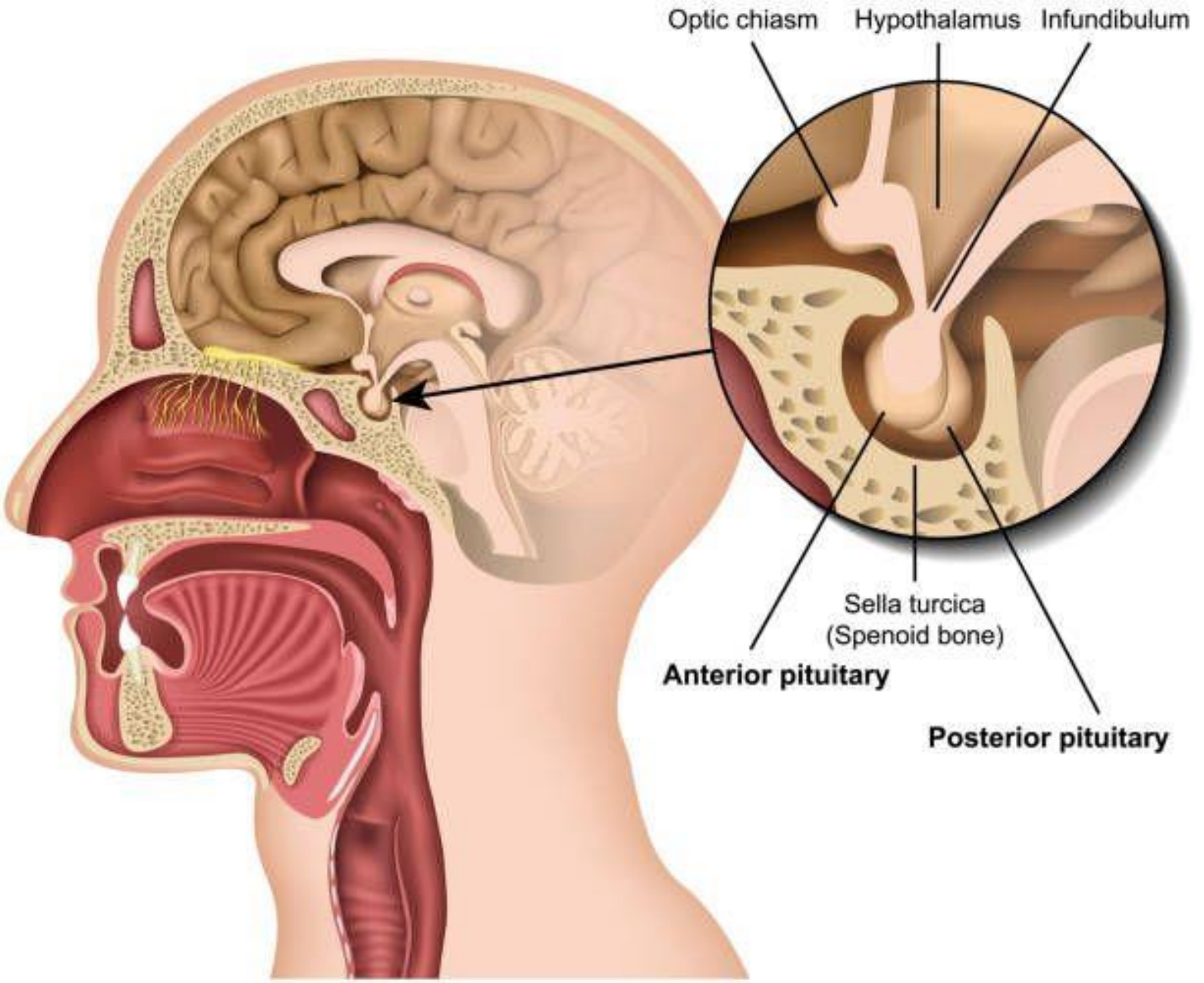

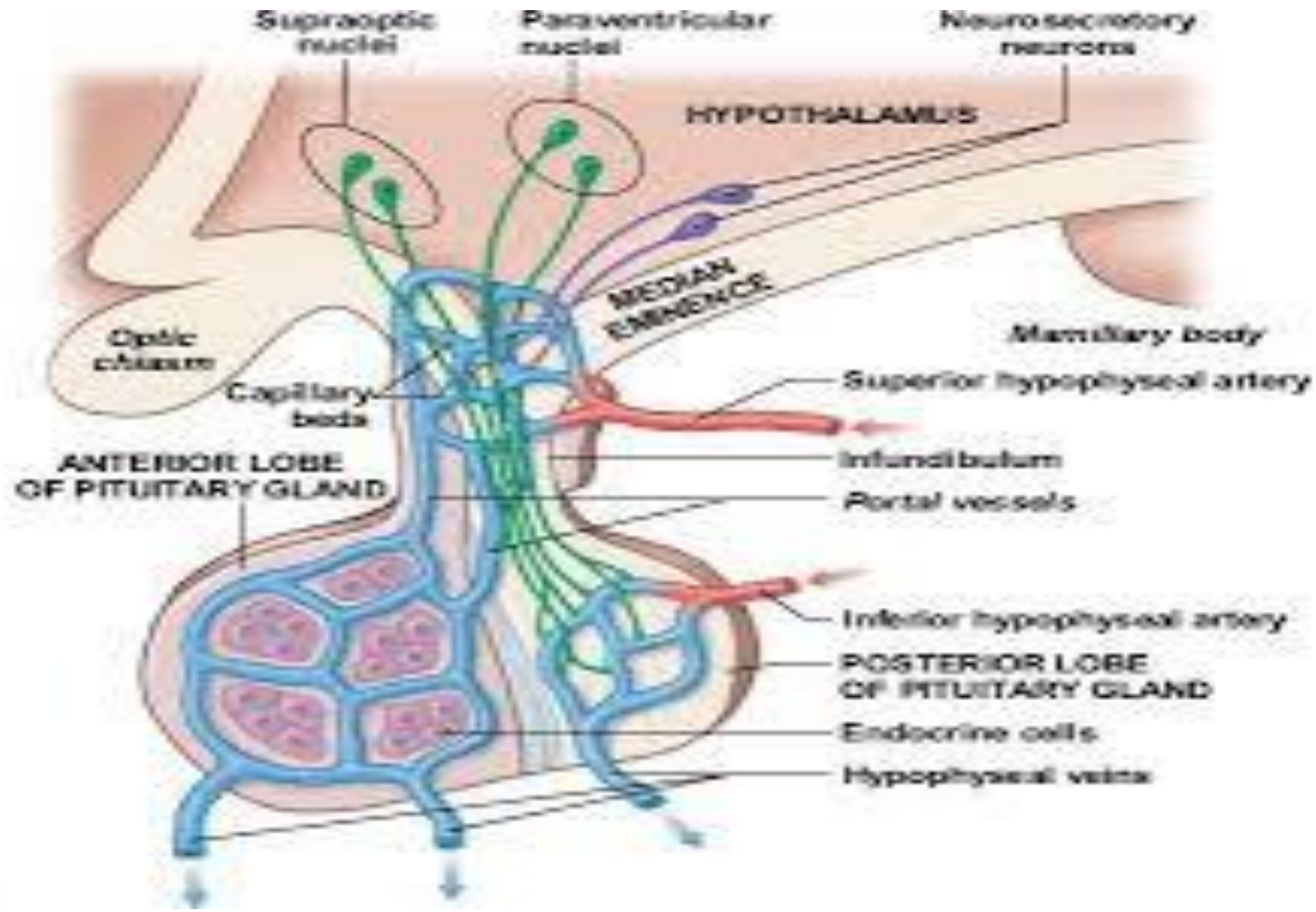

Thyroid gland





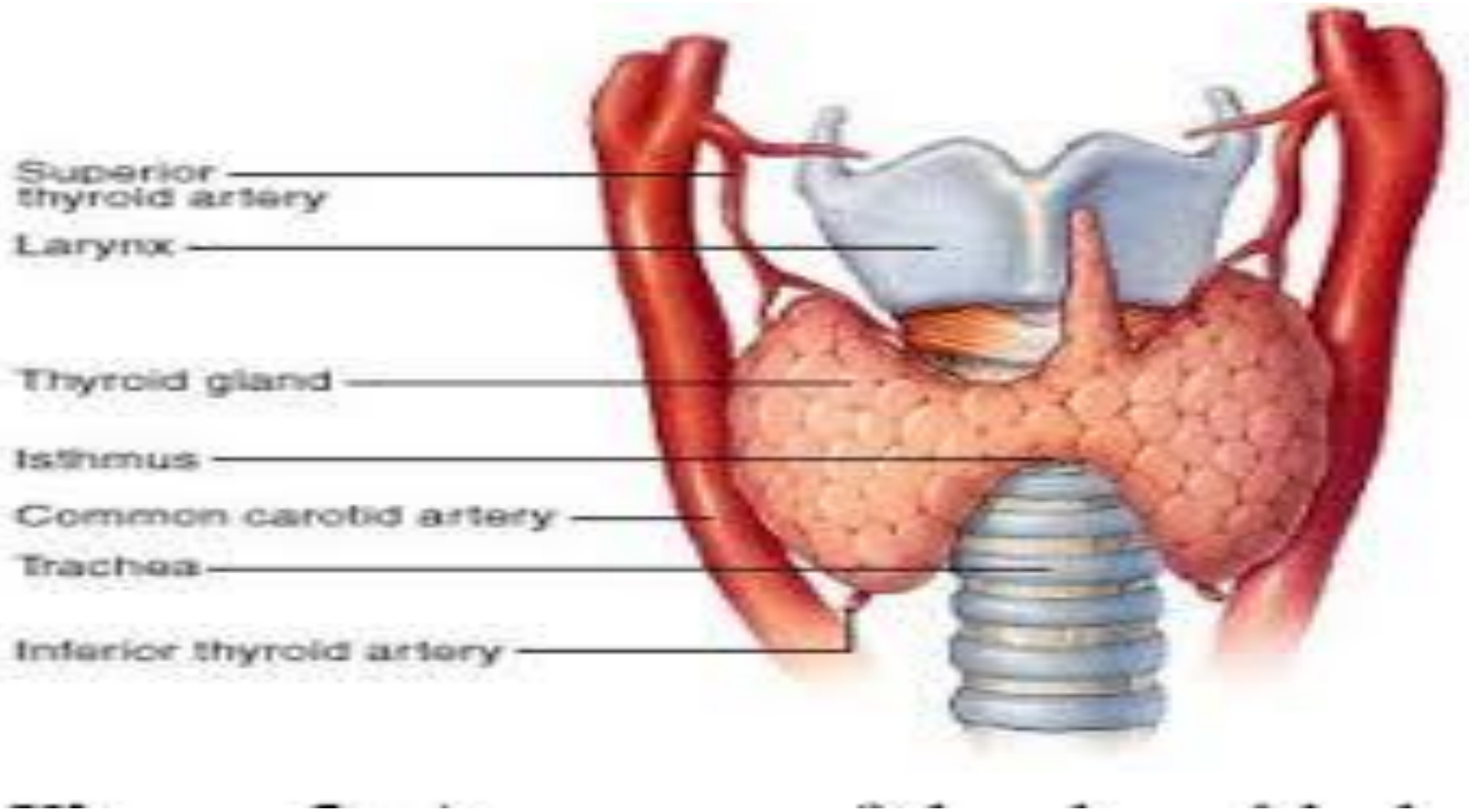

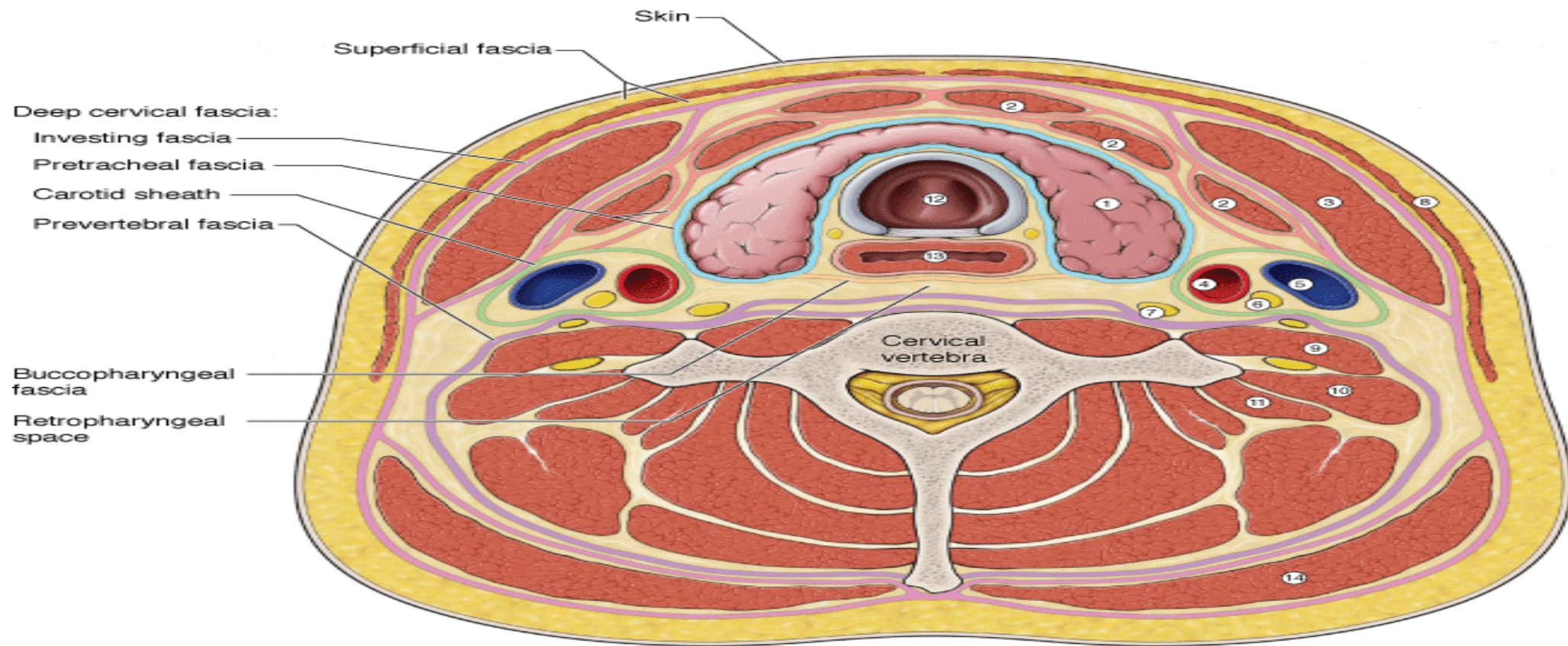

KEY

- | | |
|---------------------------|----------------------|
| 1. Thyroid gland | 8. Platysma m. |
| 2. Infrahyoid mm. | 9. Ant. scalene m. |
| 3. Sternocleidomastoid m. | 10. Mid. scalene m. |
| 4. Common carotid a. | 11. Post. scalene m. |
| 5. Internal jugular v. | 12. Trachea |
| 6. Vagus n. | 13. Esophagus |
| 7. Sympathetic trunk | 14. Trapezius m. |



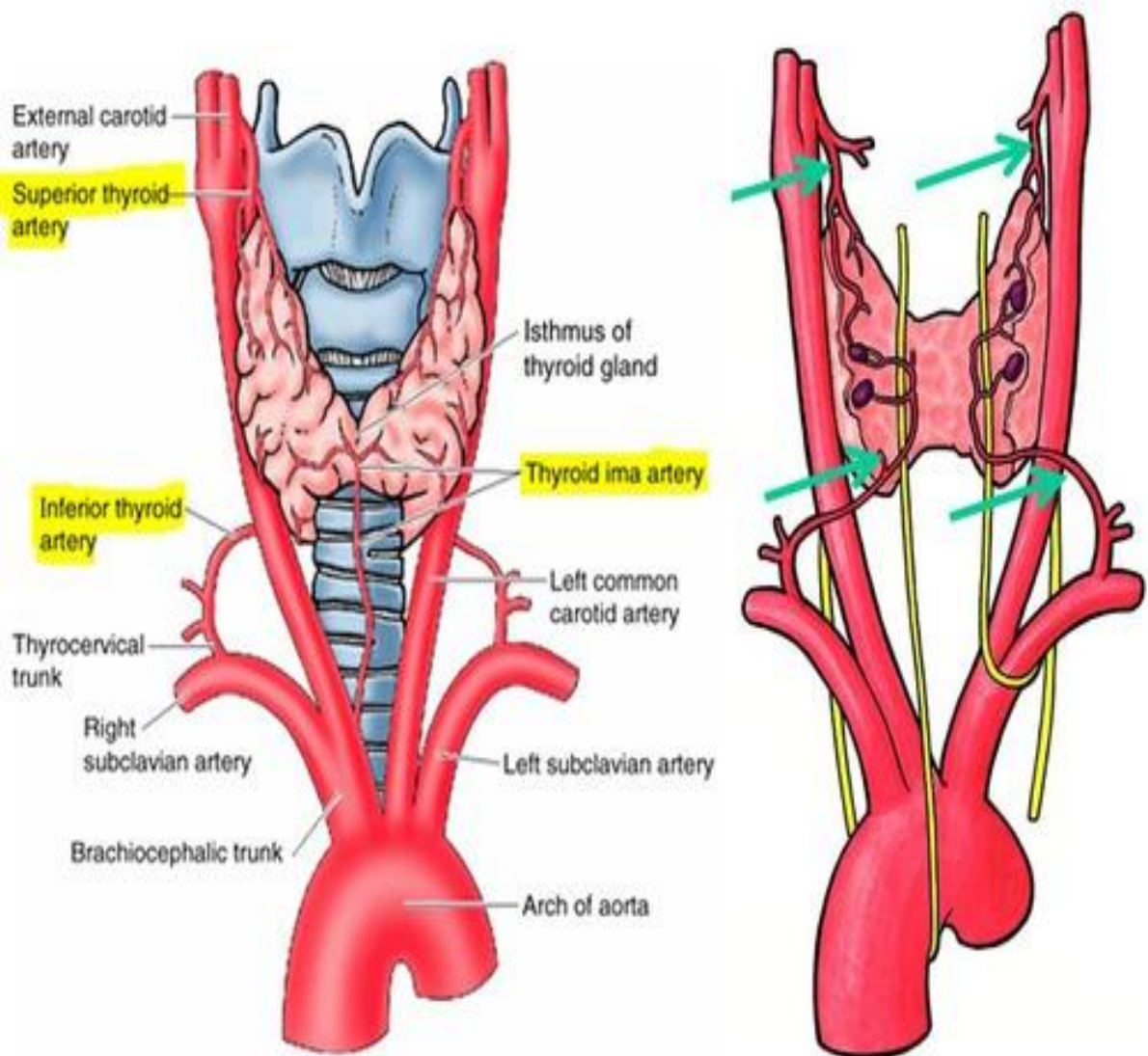

Anterior view

Posterior view



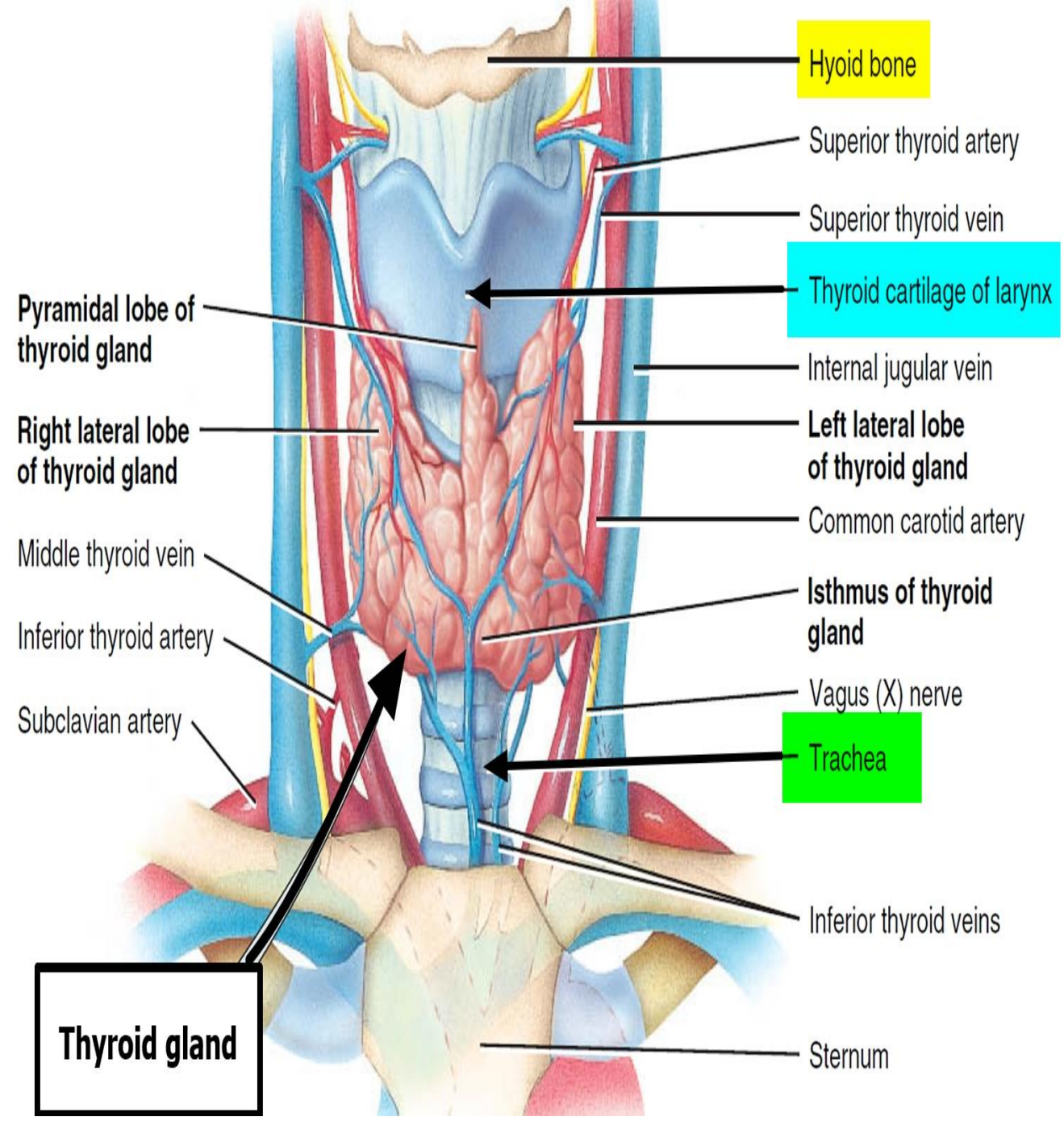

Thyroid gland

parathyroid gland

Pharynx

Posterior aspect of thyroid gland

Esophagus

Trachea

Parathyroid glands

Inferior thyroid artery



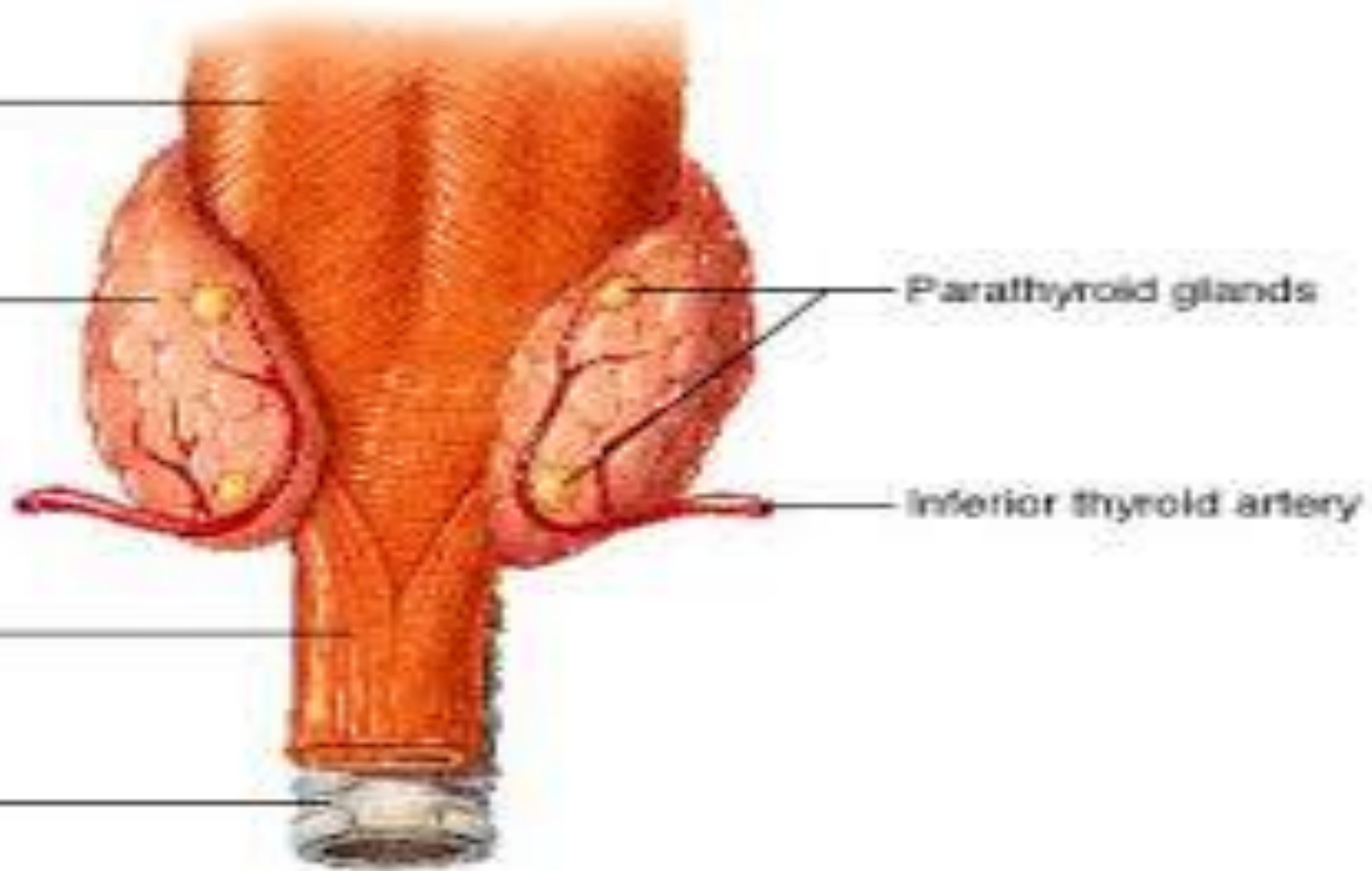

Suprarenal gland





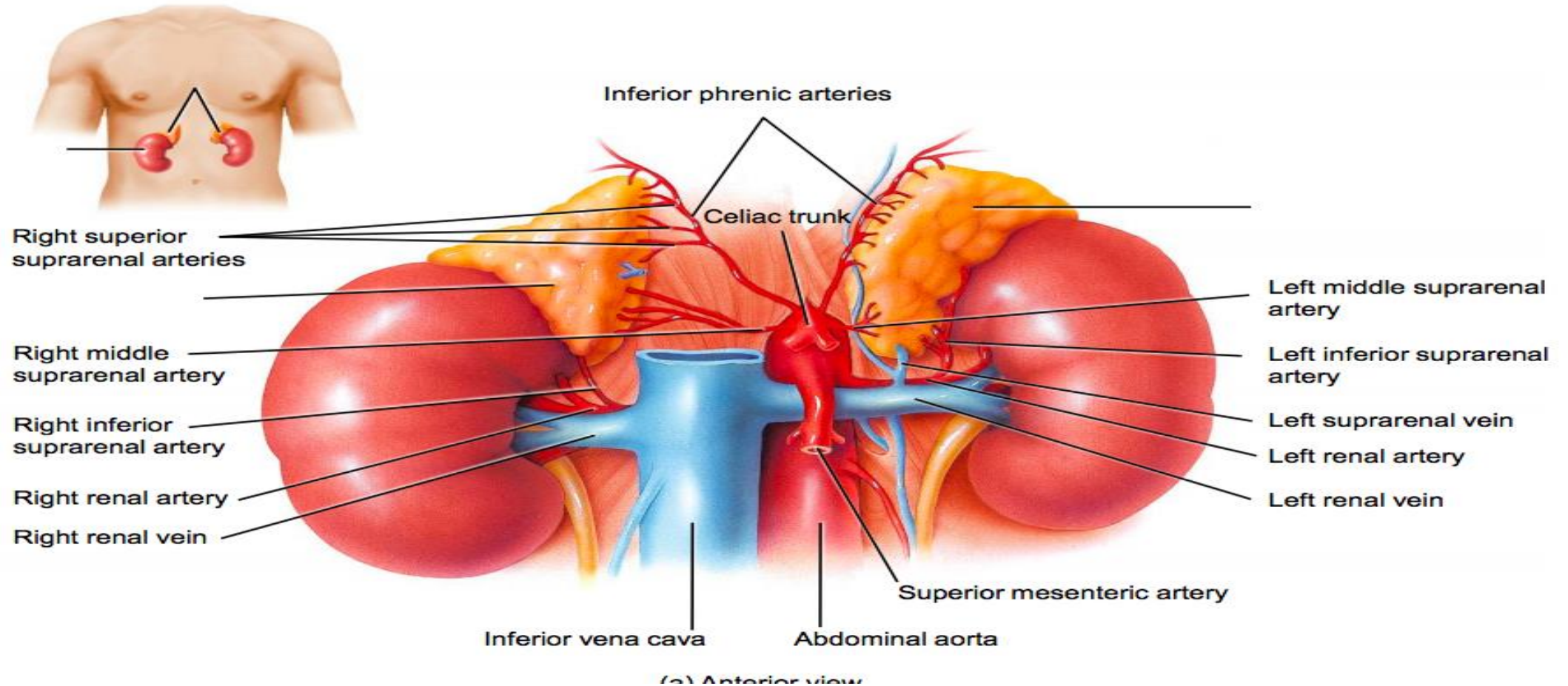

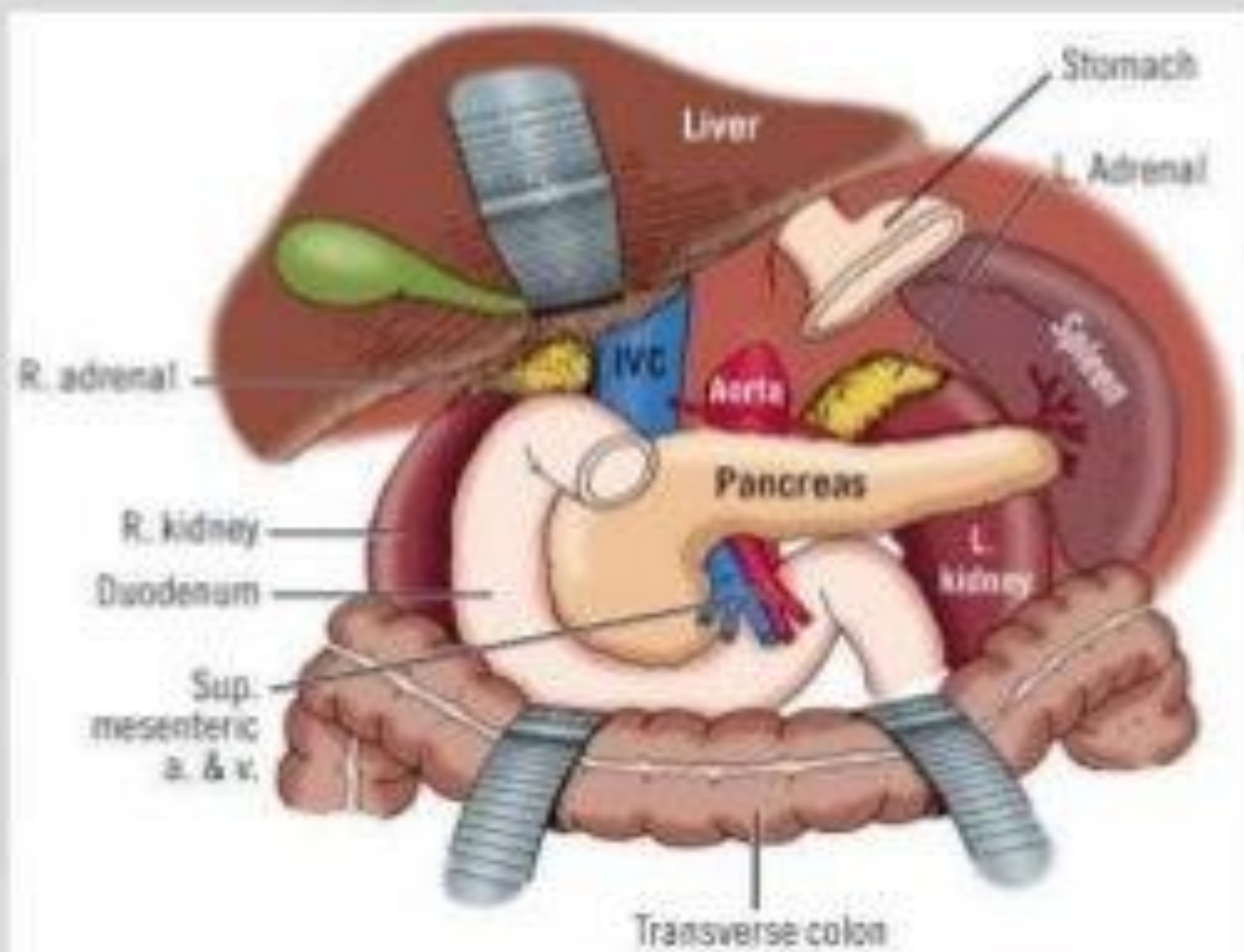

Copyright ©2006 by The McGraw-Hill Companies, Inc.
All rights reserved.

