# PHARYNGEAL APPARATUS 2

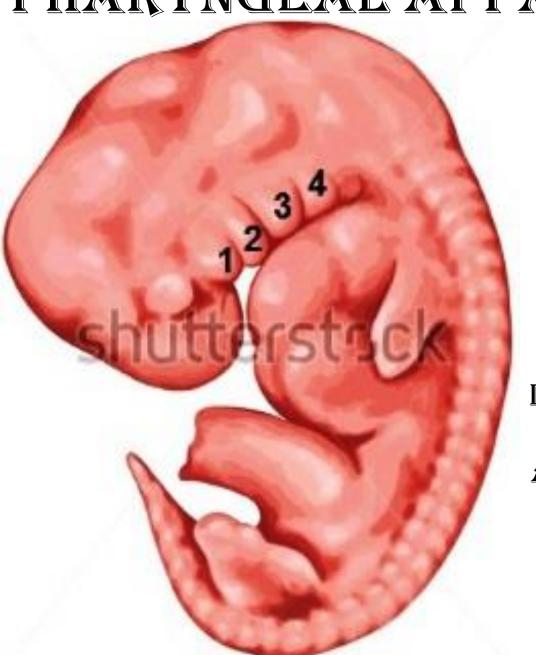

BY
DR ABULMAATY MOHAMED
ASSISTANT PROFESSOR
ANATOMY & EMBRYOLOGY
MUTAH UNIVERSITY

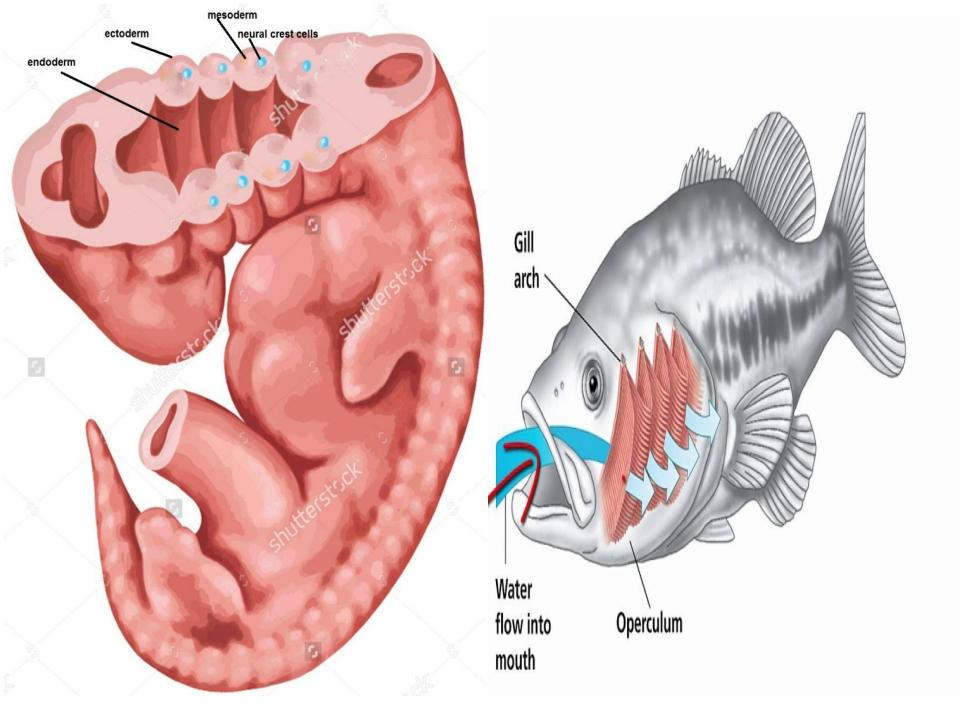

PHARYNGEAL CLEFTS

#### **Derivatives**

#### 1st pharyngeal cleft

form external auditory canal Sinus Cervical

Outer layer of the tympanic membrane

remaining clefts:

lie in floor of cervical sinus & are roofed by caudal extension of 2nd pharyngeal arch(platysma) the sinus is obliterated by

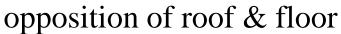

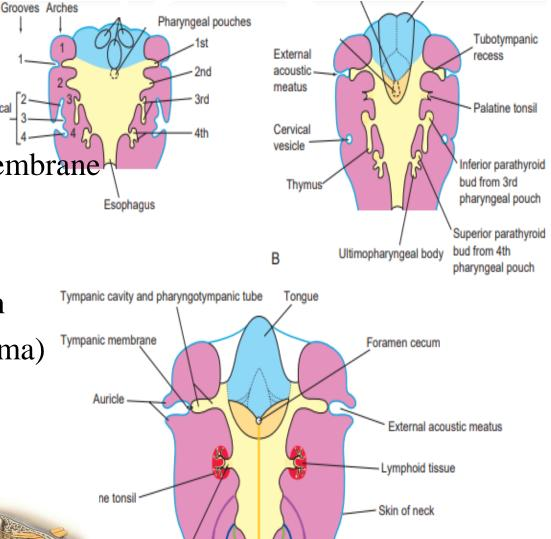

Tonsillar sinus

Superior parathyroid gland

Inferior parathyroid gland

# PHARYNGEAL POUCHES

#### **Derivatives**

# 1st pharyngeal pouch:

form tubotympanic recess that gives auditory tube

tympanic cavity &

Inner layer of the Tympanic membrane

# 2nd pharyngeal pouch:

palatine tonsil:

endoderm proliferate

Forming buds that canalize

Forming crypts that infiltrated

by lymphatic cells

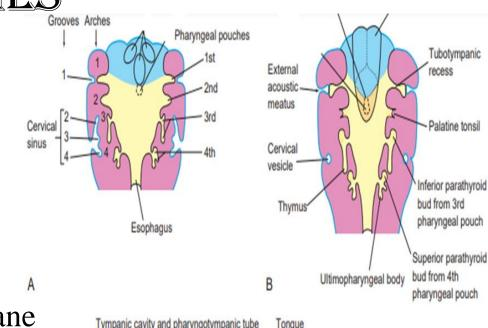

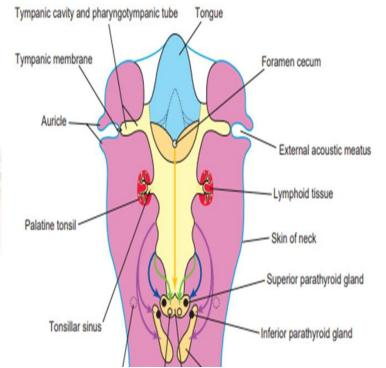

PHARYNGEAL POUCHES

#### **Derivatives**

# 3rd pharyngeal pouch:

Endoderm proliferate to form thymus gland that migrate to thorax inferior parathyroid that migrate behind the thyroid gland

### 4th pharyngeal pouch:

Endoderm proliferate to form

#### superior parathyroid

that migrate behind the thyroid gland

# caudal part of 4th pouch

#### ultimo branchial body

that migrate to thyroid gland forming its parafollicular cells

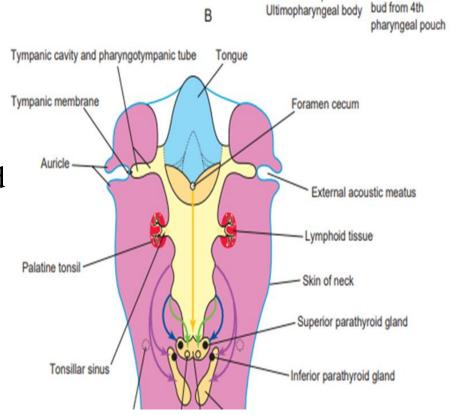

Tubotympanic

- Palatine tonsil

Inferior parathyroid bud from 3rd

pharyngeal pouch

Superior parathyroid

Pharyngeal pouches

Esophagus

External

meatus

Cervical vesicle

Thymus

# CONGENITAL ANOMALIES

1-ectopic thymus or parathyroid:

due to arrest during migration

As thymus in the neck

Inferior parathyroid at bifurcation of CCA

# CONGENITAL ANOMALIES

#### 2-branchial fistulae:

#### external:

- failure of caudal growth of 2nd arch
- the remnants of cleft open on surface by narrow duct
- along ant. border of sternomastoid

#### internal:

- persistence of cervical sinus forming branchial cyst
- membrane () 2nd cleft & pouch degenerate branchial cyst open on pharynx by fistula above tonsil

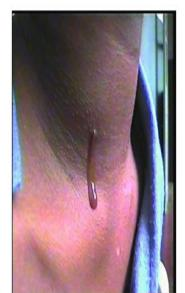

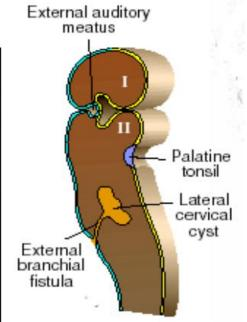

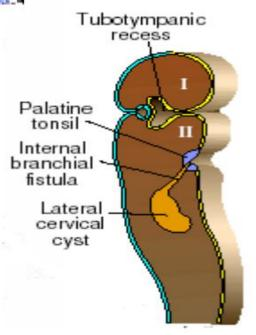



#