Modified CT

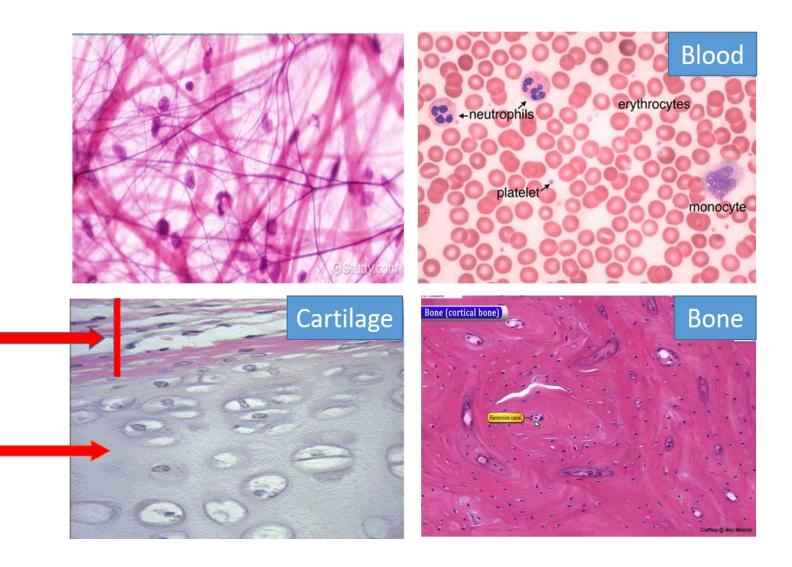

Common characteristics of CT:

Several types of cells with different function, 1. widely-separated by extracellular matrix.

in number

different type with different function.

- 2. **Extracellular matrix: abundant non-living extracellular matrix**, which separates the living cells = (fibers +ground substance)
- Variable degrees of vascularity: some types of 3. connective tissue have a rich supply of blood vessels, other is poorly-vascularized e.g. dense CT and cartilage is avascular.
- **Origin**: all types of connective tissues arise 4. from **mesoderm**

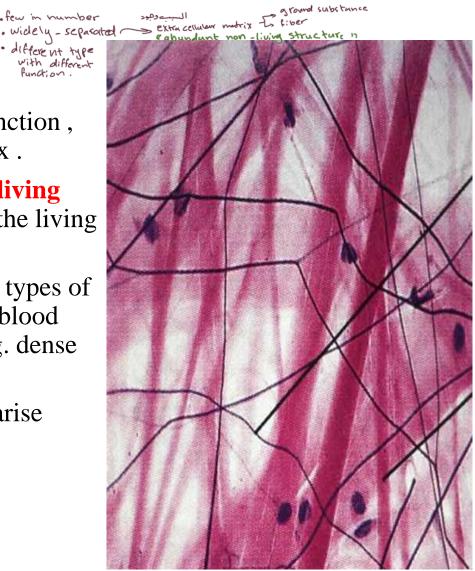

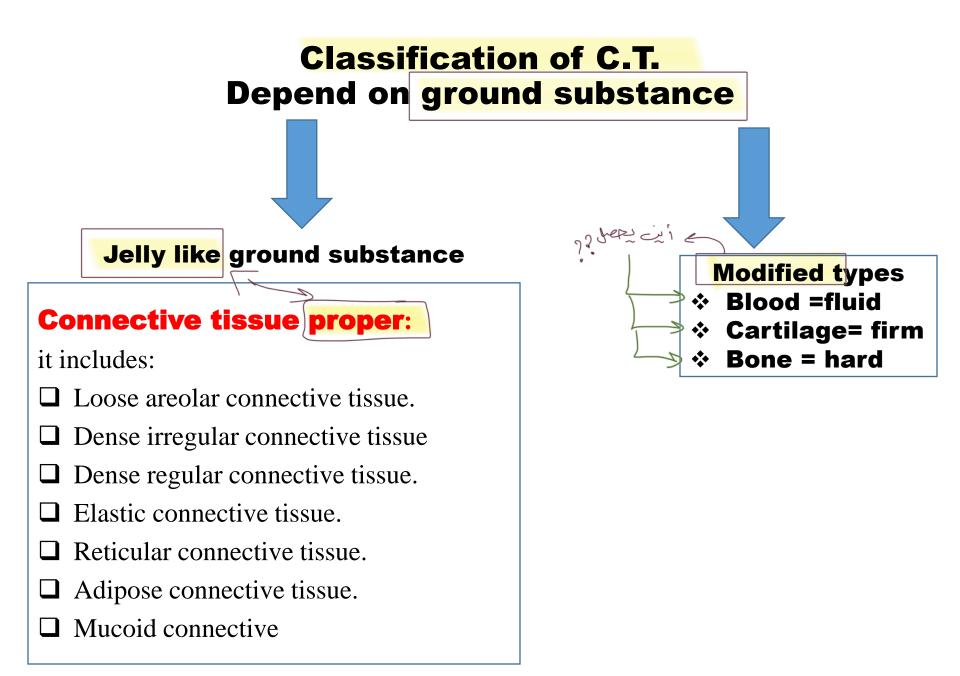

Supporting connective tissue

Cartilage and bone are modified CT in which ground substance is hardened to provide support for soft tissue

Cartilage and bone form the skeleton of the body

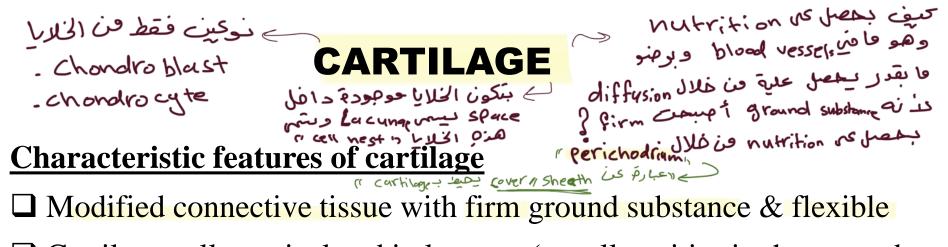

- Cartilage cells are isolated in lacunae (small cavities in the ground substance contain cells)
- **U**Extracellular matrix (ground substance +fibers)
- **Avascular** (nutrients diffuse through matrix from surrounding CT or from synovial fluid in joint cavities)
- Cartilage is usually covered by **perichondrium** which is rich in outer fibers Layer inner cellular Layer blood blood vessels
- □ Cartilage has **No lymphatic or nerves**

Ensheaths the cartilage
 Present in most of the hyaline , elastic
 Present in most of the hyaline , elastic
 Cartilage , absent in fibrocartilage
 Cartilage , absent in fibrocartilage
 Fibro-cellular membrane that consists of two layers :

PERICHONDRIUM

Outer fibrous layer houses the blood vessels that nourish chondrocytes

Inner vascular & cellular layer
(chondrogenic layer) this layer contains
Chondroblasts which are capable of
forming new cartilage

Function :

- 1. It is responsible for nourishment of chondrocytes
- 2. It is responsible for growth gincreas growth

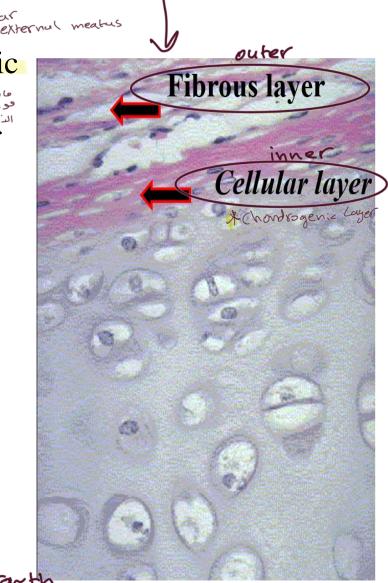

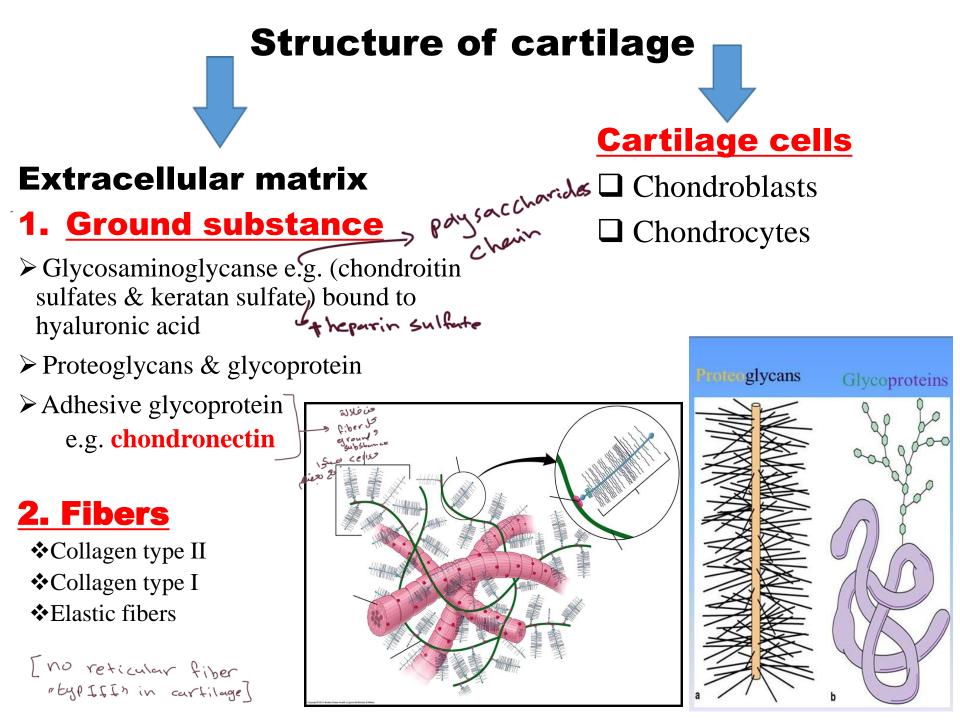

Extracellular MATRIX

- It is responsible for firmness & flexibility of cartilage
- Produced by cartilage cells
- Basophilic --> heparin sulfat
 Water 60-70 % -> Pressure
 Glycosaminoglycans (chondroitin sulfates & keratan sulfate) bound to hyaluronic acid
- Proteoglycans & glycoprotein
- Adhesive glycoprotein e.g. chondronectin
- Territorial matrix I' dense ground substant around Lacuna !!

Ground substance

surrounds lacuna (space in which chondrocyte present)

- >Interterritorial matrix
- Between the lacunae

Fibers ≻Collagen type II ≻Collagen type I ≻Elastic fibers

Cells of cartilage 1. CHONDRØBLAST

Origin: cellular layer of perichondrium " chondrogenic layer "

Site: Lines border between perichondrium and matrix of the carrivage ...

Function:

Synthetically active, produce ground substance and fibers = Synthesize type II collagen, proteoglycans and chondronectin. (after producing it sit gets stuck in it to become chondrocyte

Progenitor of chondrocytes when reside in a space called the lacuna ----- chondrocytes

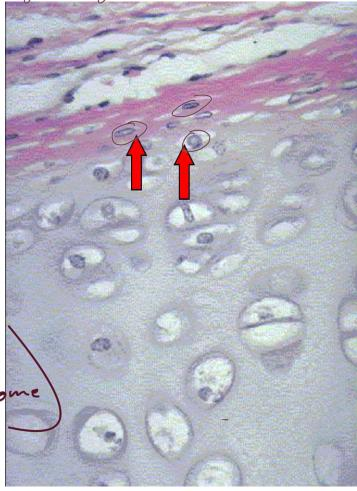

> highly active cell

2. CHONDROCYTE

Mature cartilage cell

Origin : From chondroblast

Site: Reside in a space called the lacuna form isogenous cell group called (Cell nest) - bacuna contains more than one chondro cyte

Function : Maintain the extracellular matrix

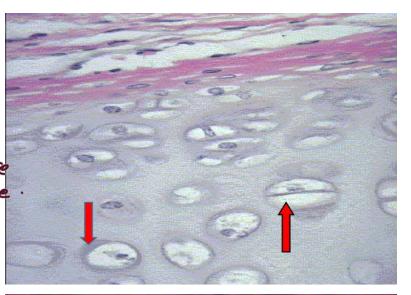

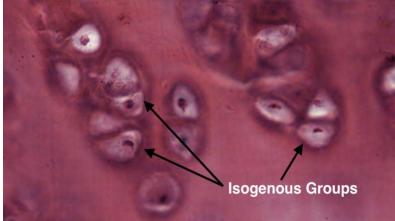

TYPES OF CARTILAGE

Hyaline cartilageElastic cartilageWhite fibrocartilage

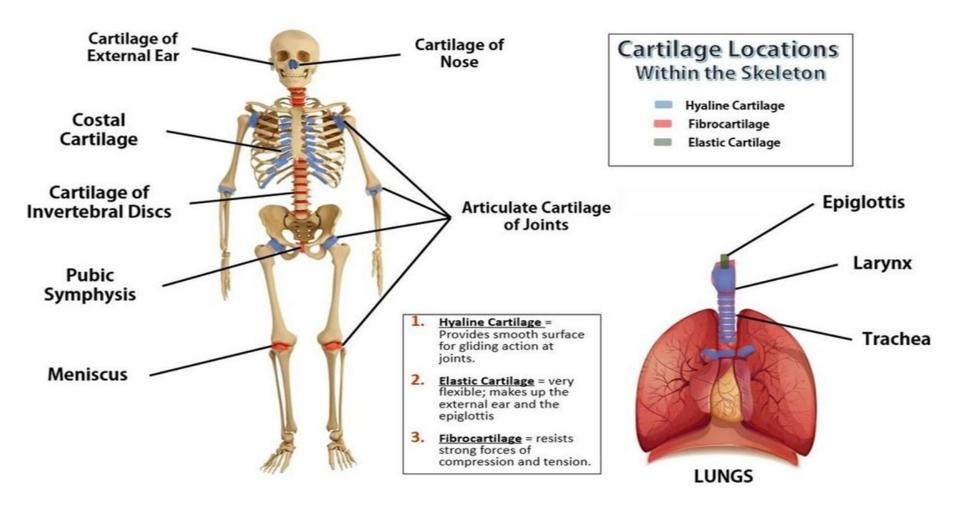

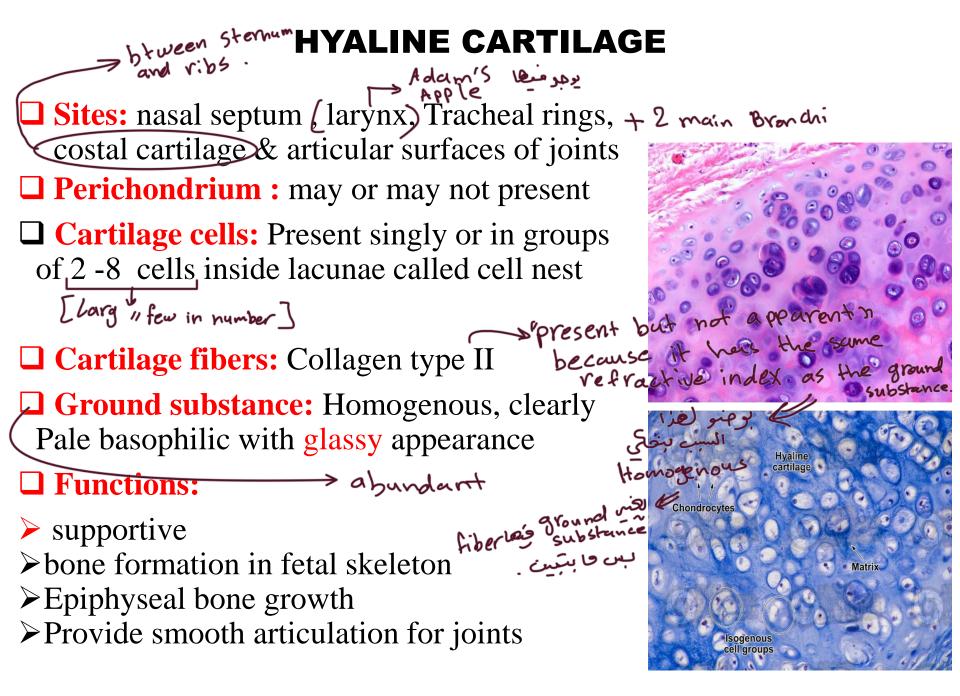

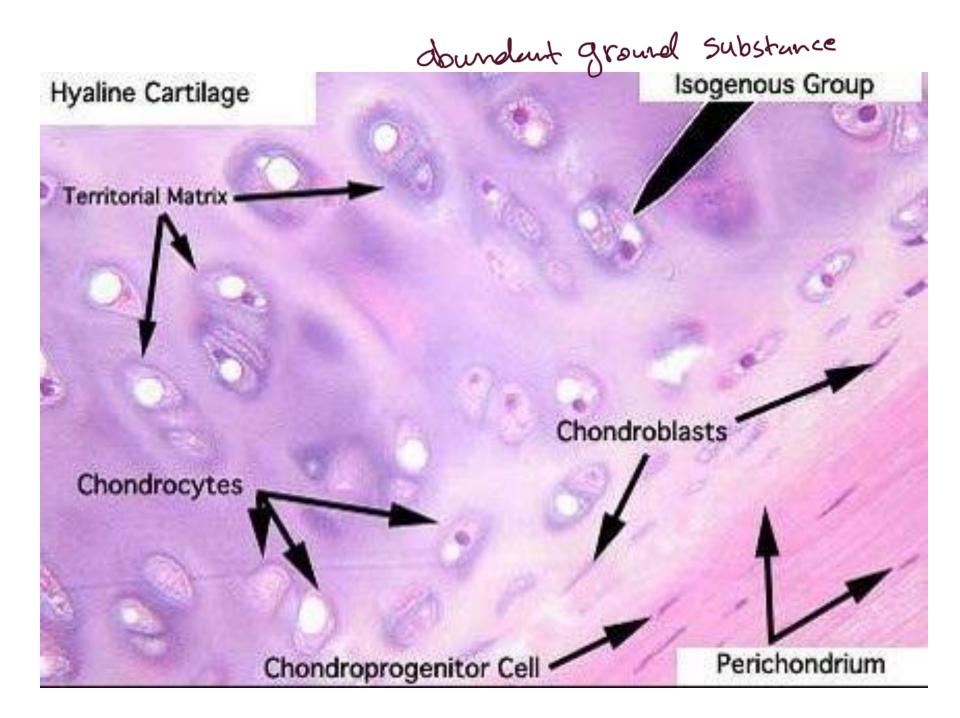

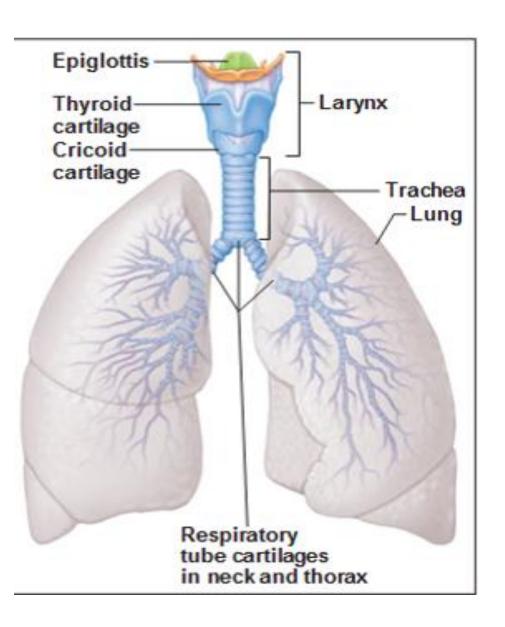

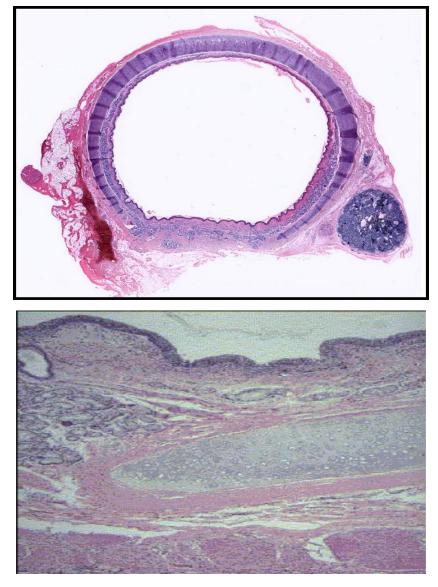

ELASTIC CARTILAGE

Sites: Auricle, ext. auditory meatus, auditory tube, epiglottis **Perichondrium :** always present **Cartilage cells:** small, more numerous, packed more closely in groups of 1-3 cells inside lacunae **Ground substance:** (little) **Cartilage fibers**:Rich in elastic fibers + collagen type ID □ Elastic fibers stain with orcein & VVG // H&E **Functions:** supportive with

resilience ، « حرورنا م

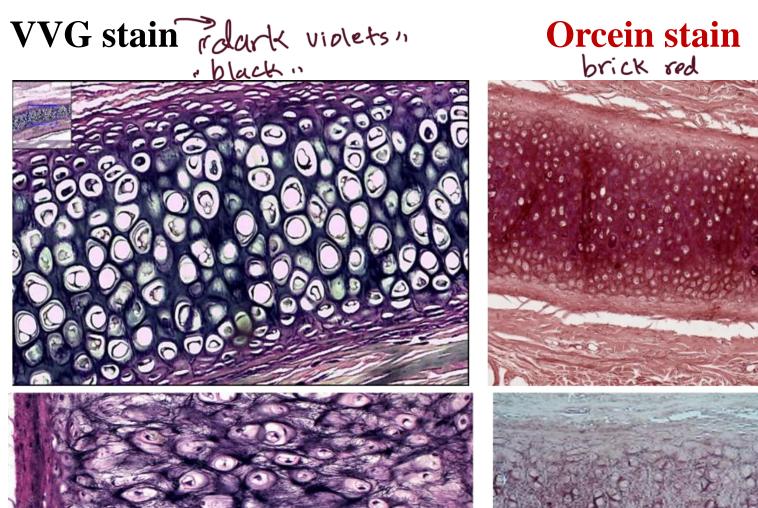

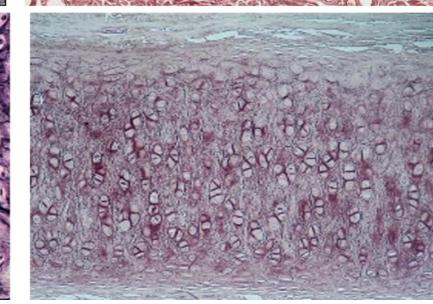

White FIBROCARTILAGE " Collagen type I .

- Sites: intervertebral discs, pubic symphysis, sternoclavicular joint, articular disc of Tempromandibular joint.
- **Perichondrium :** Never covered
- Cartilage cells: fewer, smaller, scattered singly or in rows
 1-2 cells inside lacunae
- Ground substance: <u>little</u>
- □ Cartilage fibers: mainly collagen type I & few collagen II
- **Functions:** supportive with tensile strength

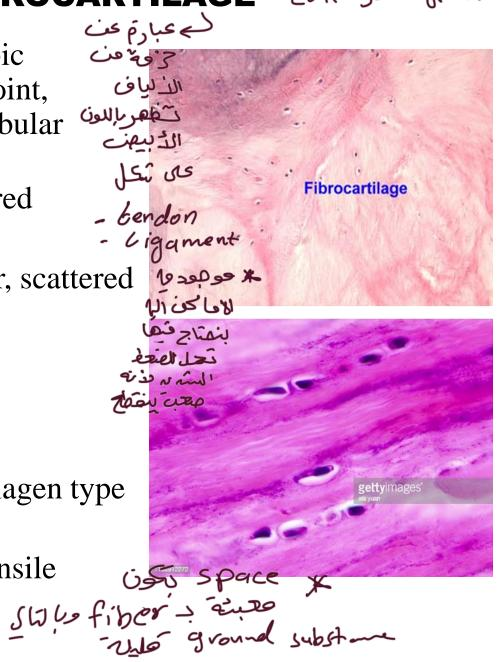

Fibrous Cartiler rounded nucl cell can't be chardra cyte" compressed chandblast cu2 there's a space surronding , acuncio White fibrous T Tissue flattered nucli cell: f. bobles compressed fibrocyt fibers

Intervertebral disc 8⁻⁻

consist of fibrocartilage plates between the vertebrae and act as mechanical shock absorbers.

In sections they are seen to be formed of two components:

Concentric arrangements of cells and matrix dominated by type I collagen = white fibrocartilage **nucleus pulposus** (large vacuolated cells)

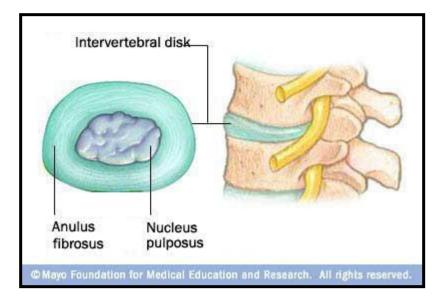

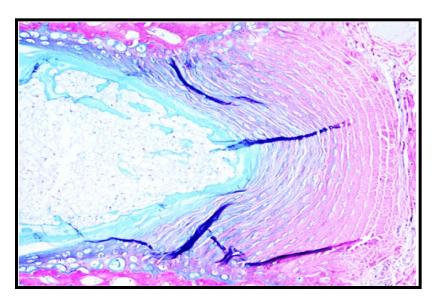

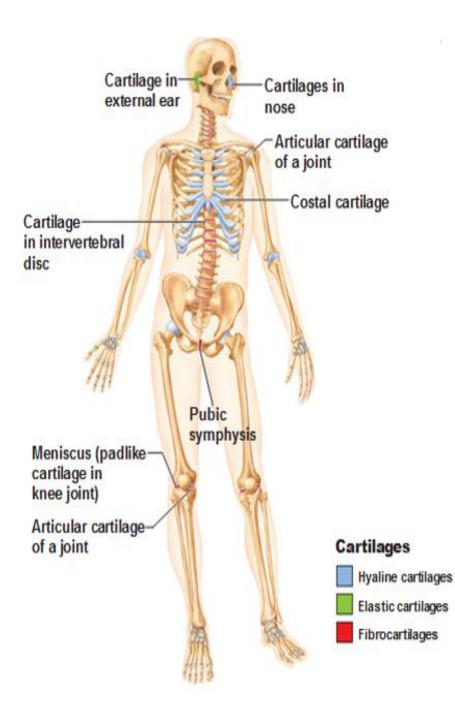

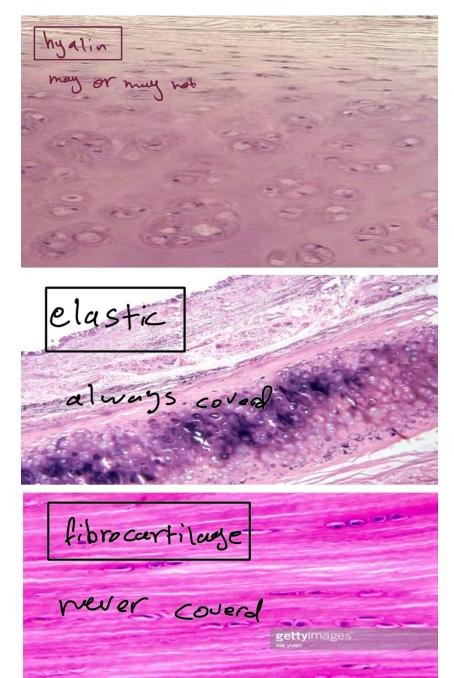

CARTILAGE GROWTH

Appositional -> [Periphral growth pprolifization

Addition of new cartilage over the surface of existing cartilage.

Dinterstitial -> increasing the number d Newly formed cartilage grows by multiplication of cells throughout its substance.

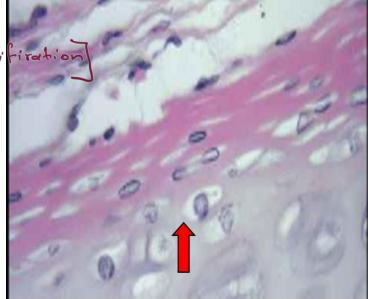

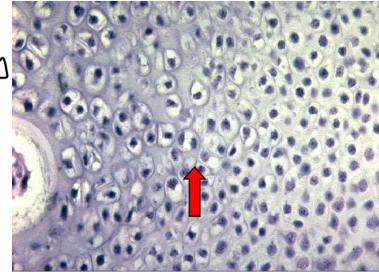

	Нуанпе	Elastic	white fibrocartilage
Perichondrium	Covered with perichondrium except inside joint cavity	Always covered with perichondrium	Never covered with perichondrium
Nutrition	From perichondrium Inside joint cavity from synovial fluid	From perichondrium	From synovial fluid
Extracellular matrix	 Bluish grey color in fresh state Pale basophilic with glassy appearance No apparent fibers because they have the same refractive index as the ground substances Collagen type II 	Yellowish color in fresh state Large number of elastic fibers & collagen II Stained by orcein & VVG	White in fresh state Bundle of collagen I + collagen II
Characters	Smooth & firm	Very flexible can bear mechanical stress	Great strength with flexibility and rigidity
Chondrocytes	 Widely scattered Cell nest 1-8 / lacunae 	Numerous 1-3 / lacunae	Few in row between collagen bundles 1-2 / lacunae
Sites	 Skeleton of embryo Epiphyseal plate in growing bone Nose , larynx , trachea Costal cartilage Articular surface of joint 	 Ear pinna External auditory canal n Epiglottis 	 Intervertebral disc Symphysis pubis Temporomandibular joint

BONE

Functions of Bone:

- Allows body to move by giving attachment to different body muscles
- Supports soft tissues
- Protects vital organs (cranium, thoracic cavity)
- Contains bone marrow ----- Blood formation
- Metabolic function : Reservoir of Ca++, PO4 to maintain constant concentrations in body fluids

Bone covering

Periosteum:

cover the external surface of bone, formed of two layers

Outer fibrous

This layer support the bone & gives attachment to the tendon of muscles, at these site collagen fibers are more thickened forming sharpey's fibers that penetrate deep into the bone substance to fix periosteum and prevent its separation

□Inner vascular & cellular formed of osteogenic cells

(osteoprogenitor & osteoblasts) and blood vessels important for Nutrition of bone & supply of osteoblasts

Endosteum:

lines the bone marrow cavity formed **only of cellular** layer of osteogenic cells & blood vessels

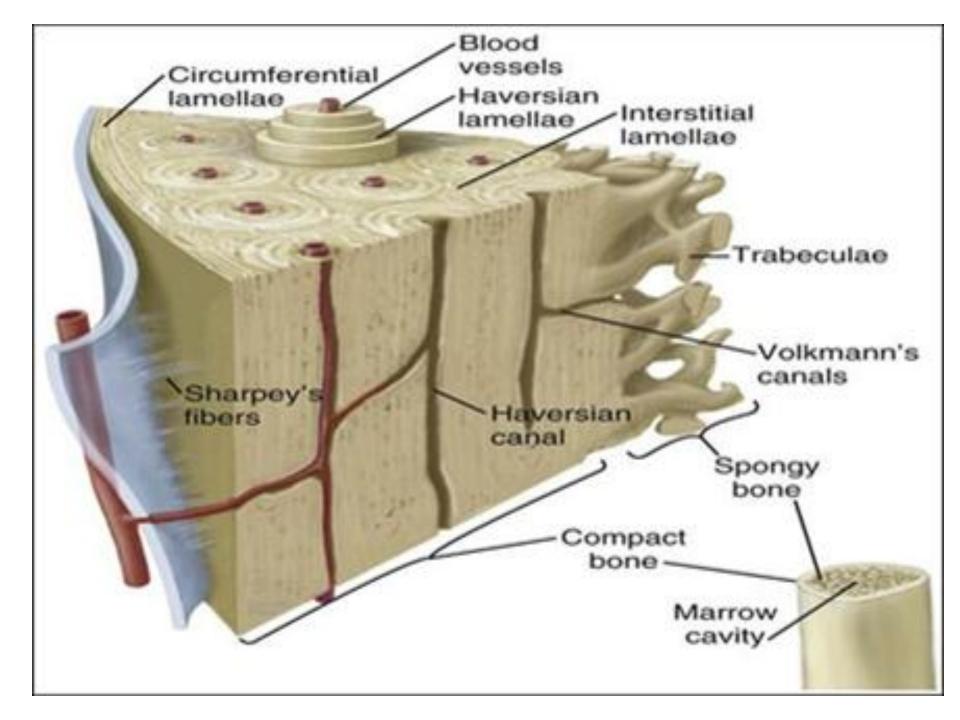

Bone Components

- Bone is composed of cells lying in extracellular calcified matrix
- **Bone matrix:** composed of :
- **♦ Water** :25% of bone weight permits ion exchanges
- Organic components = 30% of bone weight include :
- Ground substance formed of :
- proteoglycans bound to hyaluronic acid
- Adhesive glycoproteins e.g. osteocalcin & osteonectin
- Matrix fibers
- type I collagen fibers
- Collagen forms osteoids: strands of spiral fibers that form matrix
- Inorganic components: 45% of bone weight

Calcified material in the form of calcium phosphates (Calcium hydroxyapatite) & calcium carbonates (calcium salts are responsible for the hardens of bone)

□ <u>Bone cells (4</u>)

1. Osteoprogenitor cells (mother cells of bone)

Origin : arise from UMCs in the connective tissue present where bone formation is initiated

Site :

- > present in cellular layer of periosteum
- ➢ Endosteum
- Lining Haversian canals

Function

Proliferate and differentiate to osteoblasts

2.Osteoblasts = bone-forming cells

Origin : Osteoprogenitor cells

Site : Lines border between Periosteum and matrix

Function :

- Synthesize organic components of matrix (collagen fibers type I, proteoglycans, glycoproteins.)
- Secretion of alkaline phosphatase enzyme essential for deposit of Ca++, PO4.

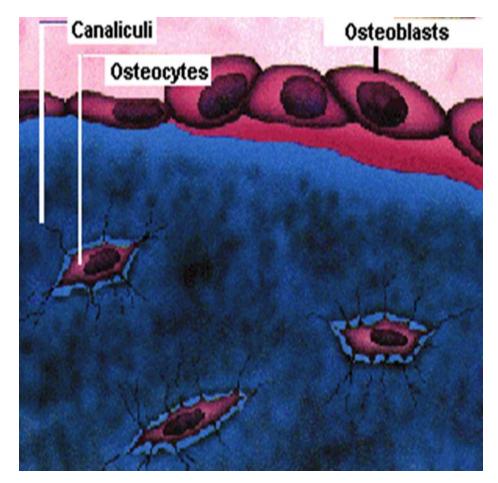

3.Osteocytes = called **unit bone cells Origin : Osteoblasts**

Site : Mature bone cells that sit in lacunae

- Osteocyte with cytoplasmic extensions in the canaliculi
- Gap junctions between osteocytes provide nutrition
 Function : Maintain bony matrix, long living cells

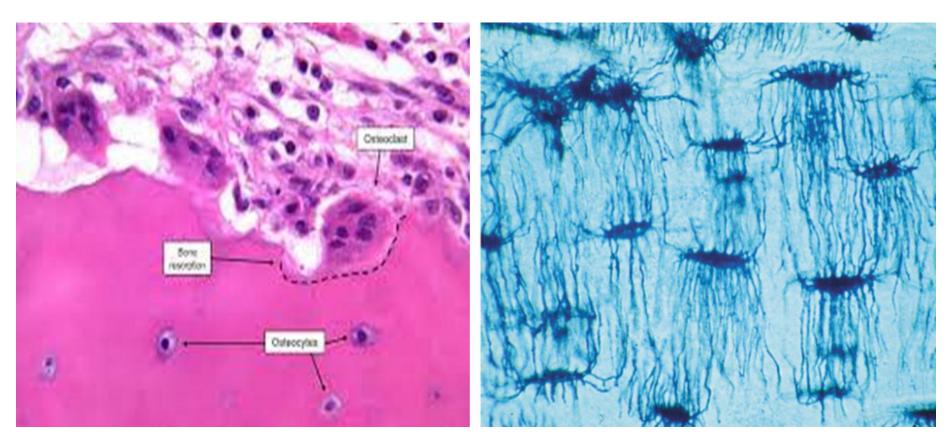

4.Osteoclasts = bone macrophages = bone-eating cells

Origin : Derived from monocytes of the blood engulf bony material
Site : Large, multinucliated cells lying in Howship's lacunae
Function : Secrete enzymes that digest matrix = bone resorption & removal of inorganic & organic matrix

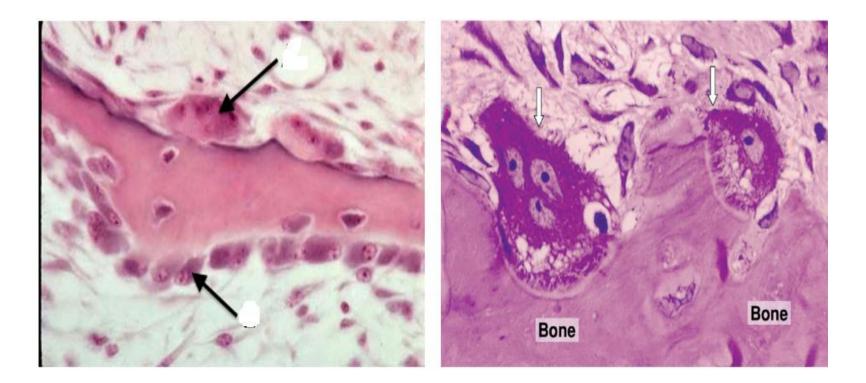

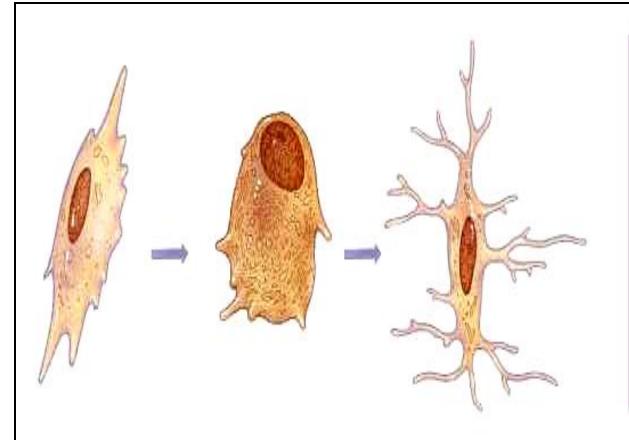

Osteogenic cell (develops into an osteoblast) Osteoblast (forms bone tissue) Osteocyte (maintains bone tissue) Osteoclast (functions in resorption, the destruction of bone matrix)

Ruffled border

O John Wiley & Sons, Inc.

Cell	Origin	Function
1. Osteoprogenitor cells Mother cells of bone	From UMC in the CT	Proliferate & differentiate to osteoblast
2. Osteoblast Bone forming cells	From osteoprogenitor cells	Secretion of organic component of bone matrix Secretion of alkaline phosphatase essential for Calcium salts deposition
3. Osteocytes Unit bone cells	From osteoblast after being entrapped by calcified matrix	Maintenance of the bone matrix
4. Osteoclast Bone macrophages Bone eating cells	From blood momocytes	Bone resorption = removal of the inorganic & organic bone matrix

Methods of histological study of bone

There are **two methods** :

1. Unstained ground bone

In which the bone is grinned by special bone – grinding machine to produce very thin slices of bone the bone is mounted on glass slide , covered with a glass coverslip then examined directly by LM

2. Stained decalcified sections :

The calcium salts are removed from bone using strong acid solution e.g. nitric acid or chelating agent e.g. EDTA thus the bone became soft and is embedded sectioned & stained as usual with routine H&E stain

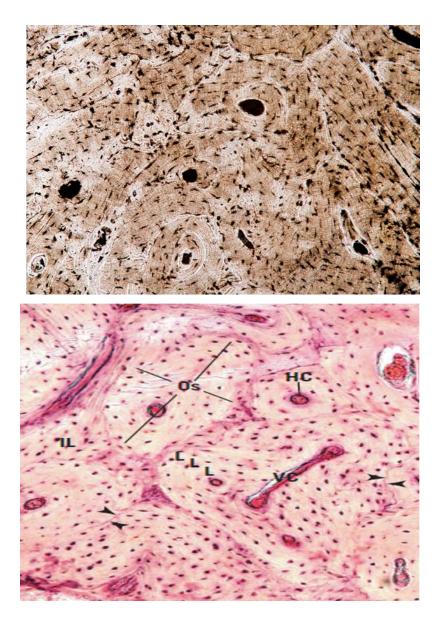

Types of bones

1. Primary bone = woven bone = Immature weak bone

- Deposited during prenatal development & bone repair
- It is temporary and replaced later on by secondary bone

Characters

- 1. Low calcium
- 2. Irregular collagen
- 3. Abundant irregular osteocytes

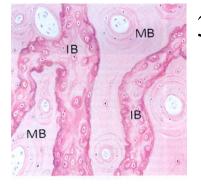

2. secondary bone

= Mature

strong bone that replaces primary bone

Characters

- 1. High calcium content so it is stronger
- 2. Regular collagen form lamellae
- 3. Less abundant osteocytes regularly arranged along the lamellae

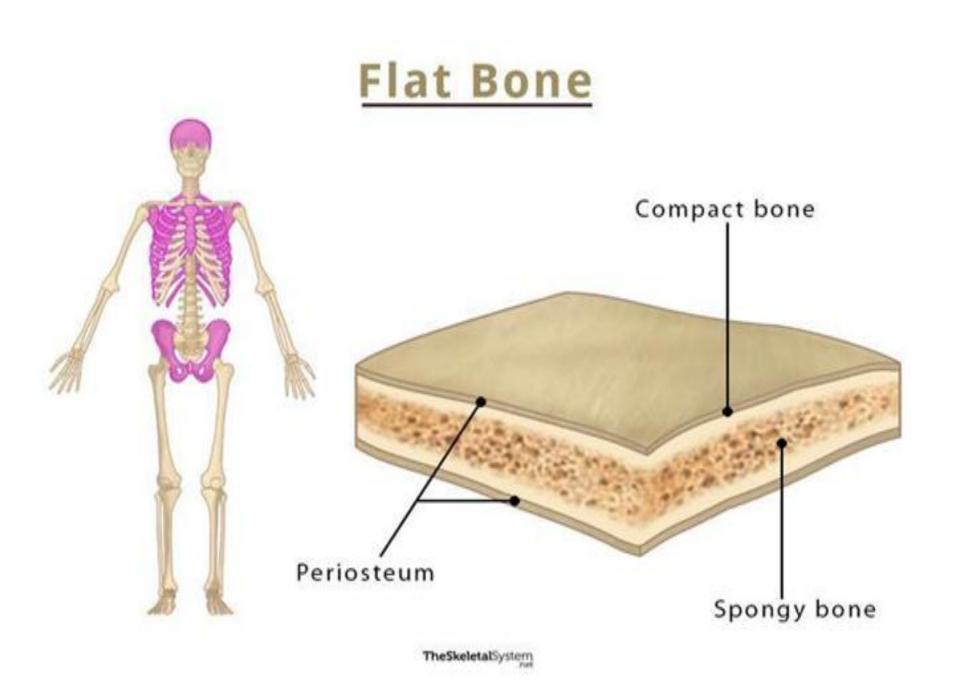

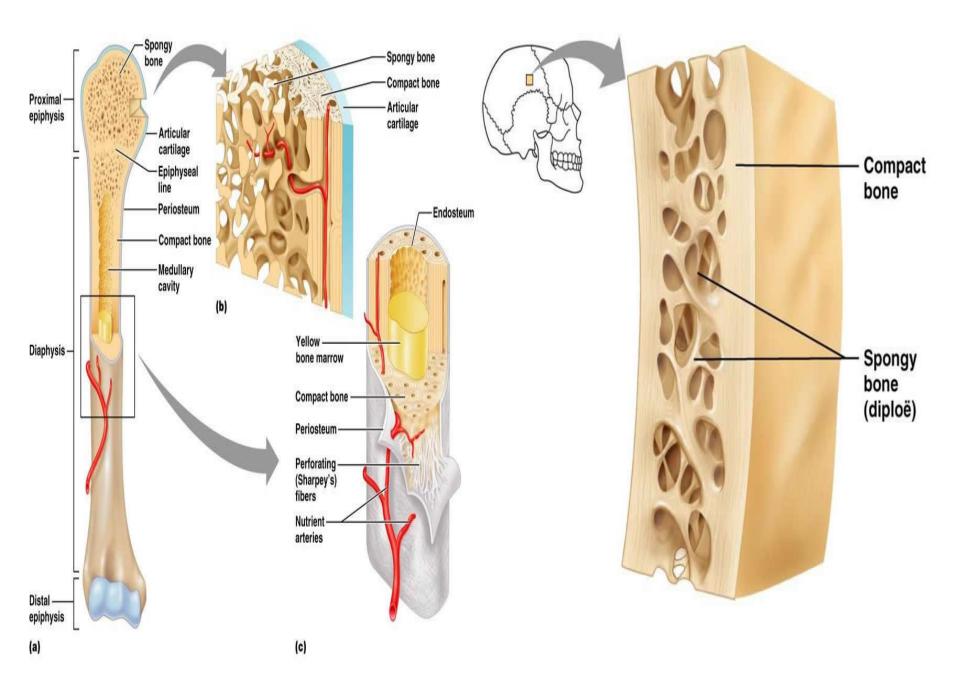

- Articular cartilage: covers epiphysis
- Epiphysis: ends of bone
- Epiphyseal plate: growth plate
- Metaphysis: epiphysis and diaphysis
- Diaphysis: shaft of long bone
- **Periosteum:** bone covering **Sharpey's fibers:** periosteum attaches to underlying bone
- **Endosteum:** thin layer lining the medullary cavity
- Medullary cavity: Hollow chamber in bone
- red marrow produces blood cells
- yellow marrow is adipose

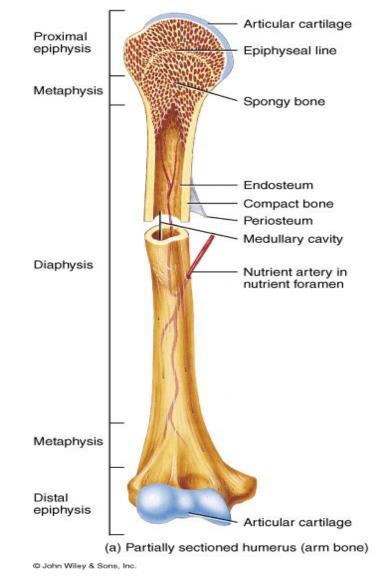

Mature bone

Compact bone

- ➢ Is also called dense bone = Lamellar bone =Ivory bone
- ≻<u>Found in:</u>
- metaphysis & diaphysis of long bone
- Outer & inner tables of flat bone
- Compact bone is composed of closely packed osteons.
- An osteon is also called a Haversian system.
- Haversian system or osteon is a Structural and functional unit of the compact Bone

□ Spongy bone

- ▶ is also referred to as cancellous (trabecular) bone, It is non-lamellar bone or bundle bone
- ► Found in :
- Epiphysis of long bone
- Diploe of flat bone
- The mineralized tissue is seen as plates and bars.
- ➤Trabeculae are the bars seen in the spongy bone.
- Multiple marrow spaces are also present.

Histology of Compact Bone

=dense bone = Lamellar bone = Ivory bone

<u>Site</u>: it is found in :

- 1. Diaphysis (shaft) of long bones e.g. humerus & femur
- 2. Outer & inner tables of flat bone e.g. skull
- Has a single centrally located bone marrow cavity

Covering :

- **Periosteum.** The outer surface of the bones is covered by a double-layered coat.
- **The outer fibrous** layer of periosteum is dense connective tissue.
- Support osteogenic layer
- Function : Nutrition , supply osteoblast for bone formation (repair- Growth he bone
- ✤ Gives attachment to tendons of muscle
- At these site collagen fibers penetrate deep into the bone forming sharpey' s fibers fix periosteum to inside of the bone
- **The inner cellular** is a loose CT containing osteoprogenitor cells.
- **Endosteum :** lines the internal surface of bone formed of osteogenic cells & blood vessels
- The same function as the cellular layer of periosteum

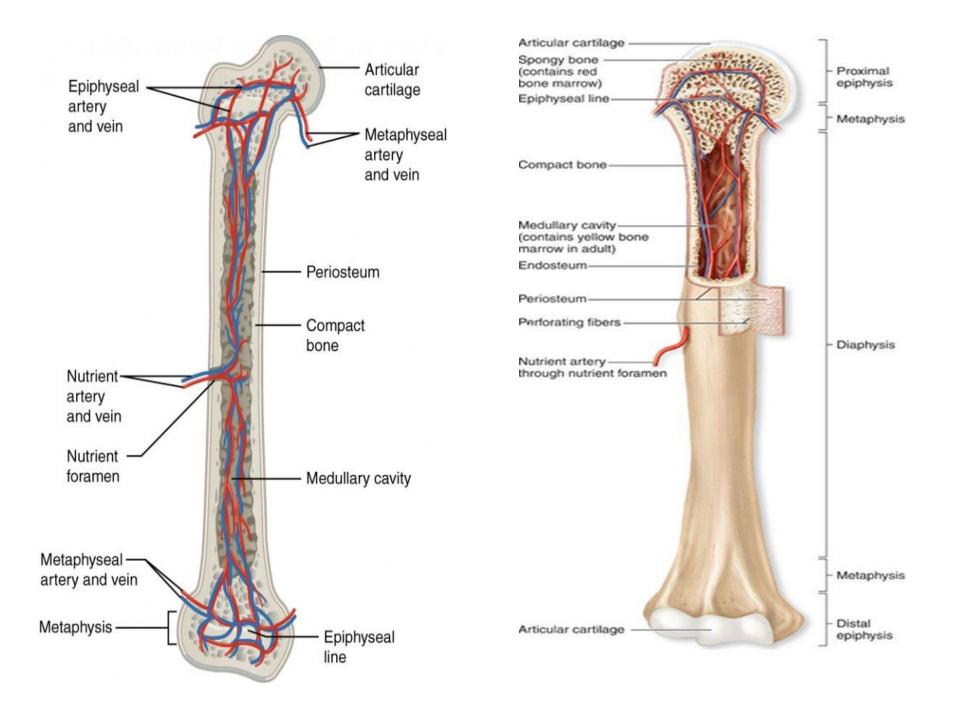

Copyright © The McGraw-Hill Companies, Inc. Permission required for reproduction or display.

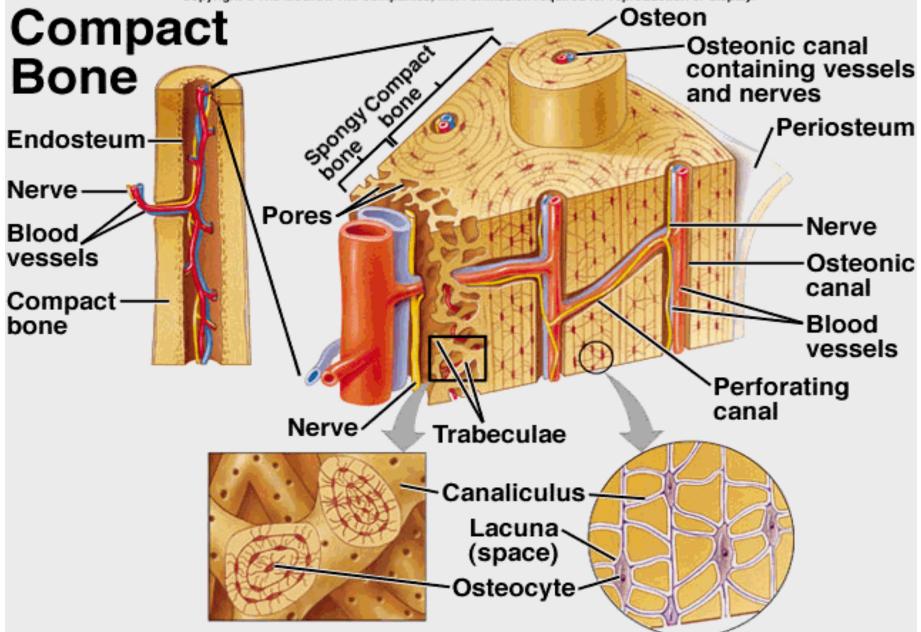

Bone tissue: it is called bone lamellae

- \succ It is regular in compact bone
- > Formed of type I collagen fibers and osteocytes in lacunae
- Osteocytes communicate together through bony canaliculi to maintain nutrition

In compact bone :

- 1. External (outer) circumferential lamella
- 2. Internal (inner) circumferential lamella
- 3. Haversion system (osteon)
- 4. Interstitial lamella

Filling the spaces between Haversian system

Represent the that left behind during the process of continuous renewal of bone

OSTEONS =Haversian system

Definition :

- Solution System) is the whole complex of concentric lamellae of the bone surrounding a canal containing blood vessels, nerves, and loose connective tissue is called a Haversian system, or osteon.
- Haversian canals communicate with marrow cavity, periosteum, other canals through Volkmann's canals
- ➤ In each lamella, type I collagen fibers are parallel to each other.
- ➤ Lacunae containing osteocytes are found between , and occasionally within, the lamellae.
- One bone marrow cavity in young age contain active bone marrow (Red BM)
- ➢ In adult contain yellow inactive bone marrow

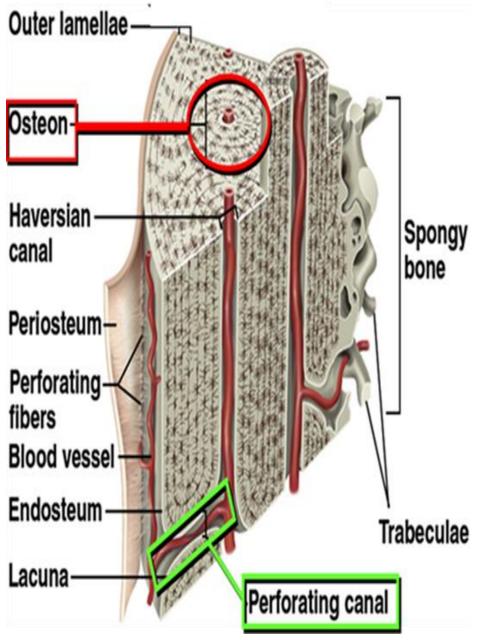

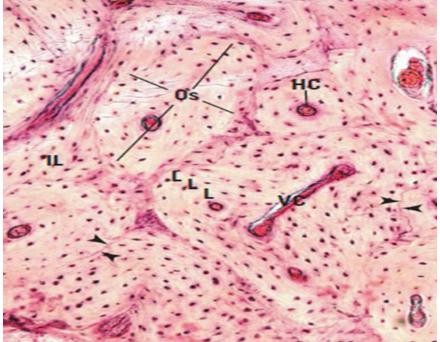

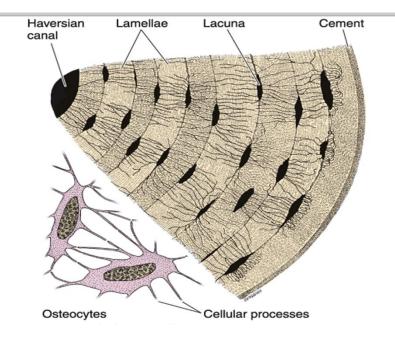

OSTEONS

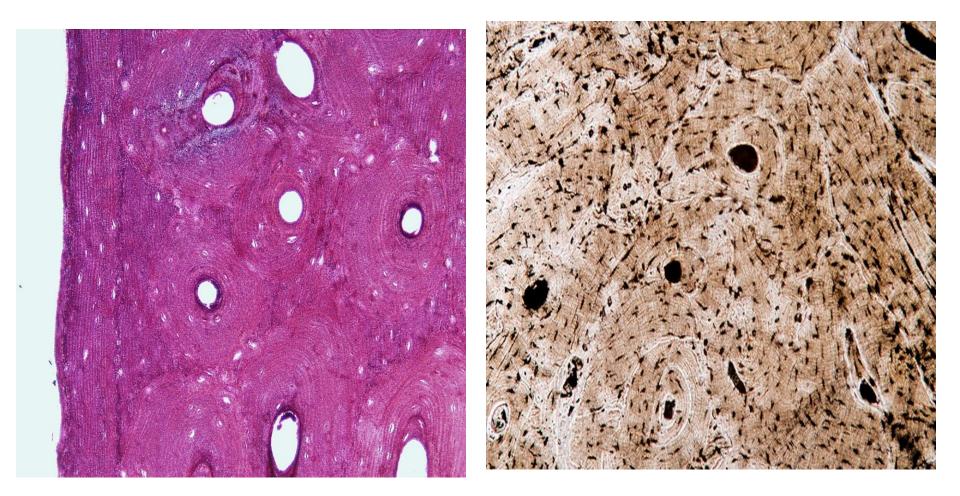

Cancellous bone = Spongy bone=trabecular bone

It contains many bone marrow cavities giving the bone a spongy appearance

Site : Flat bone , Epiphysis of long bone

Bone covering :

- 1. Periosteum
- 2. Endosteum

Bone tissue : Formed of two main components

1. Bone trabeculae

➢irregular & anastomosing bone lamellae with scattered osteocytes in lacunae

➢Poorly developed Haversian system

2. Bone marrow cavities :

Multiple irregular BM cavities contain active red bone marrow

Compact bone

Cancellous bone

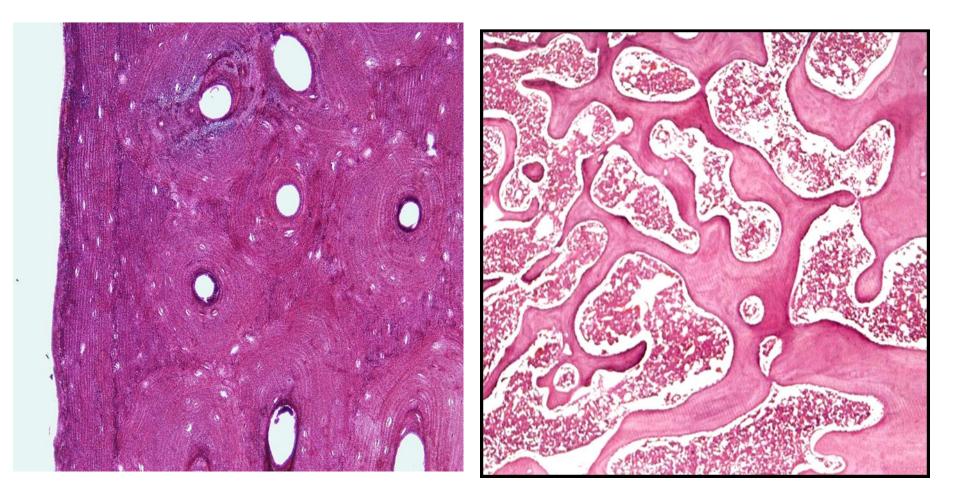

	Compact bone	Cancellous bone
Naked eye appearance	Dense with no hole	Spongy with many hole
Sites	Shaft of long bones Outer & inner tables of flat bones	Flat bone Epiphysis of long bone
Periosteum	Present	Present
Endosteum	Lines central single marrow cavity	Lines multiple marrow cavities
Marrow cavity	Central single	Multiple cavities
Bone lamellae	Regular , parallel form Haversian system , circumferential and interstial lamellae	Irregular , incomplete lamellae Form bone trabeculae
Haversian system	Mature, well developed	Immature, primitive Haversian
Matrix	Well organized collagen	Irregular collagen
Nutrition	Bone nutrient vessels , periosteal vessels . Volkman canal , Haversian canals, canaliculi of all osteocytes	Bone nutrient vessels , periosteal vessels, multiple marrow cavities, bone canaliculi

Bone

Cartilage

Characters	Hard , inflexible	Firm & flexible
Covering	Periosteum & endosteum	Perichondrium Except White fibrocartilage & articular surface of hyaline
Matrix	Rich in Ca ++ , less hydrated 25% water	Well hydrated 60-70 % water
CT fibers	Collagen I well organized into lamellae	Collagen II Elastic fibers Collagen I in WFC
Cells	4 Types Osteocytes single inside lacunae communicating by processes	2 Types Chondrocytes single or in group inside lacune forming cell nest
Vascularity	Vascular	Avascular

BONE FORMATION

The process of bone formation is called **ossification Formation of Bone in an Embryo**

Bone may develop (directly) from mesenchyme

Replacement of cartilage (indirectly).

Postnatal :

Growth of bones until adulthood

Remodeling of bone

Repair of fractures

BONE FORMATION

Formation of Bone in an Embryo

begins at the 6th week of embryo development and continues up to age of 25 weeks

<u>two patterns</u>

Intramembranous ossification

Flat bones of the skull, mandible & clavicle are formed in this way

Endochondral ossification

cartilage formation and ossification occurs during the sixth week of embryonic development

- The replacement of cartilage by bone
- Most bones of the body are formed in this way including long bones



Intramembranous bones forming

Endochondral bones forming

Intramembranous Ossification

- □ In the mesenchymal connective tissue membrane
- Mesenchyme cells differentiate into osteoblasts an ossification center appears.
 Osteogenic islands.
- □ Osteoblasts secrete bone matrix within the fibrous membrane
- □ Osteoblasts surround themselves with bone matrix, forming osteocytes = Osteoblasts mature into osteocytes
- = It is **osteoid stage.**
- Osteoid becomes mineralized through crystallization of Ca++ salts using enzyme alkaline phosphatase and is called primary ossification center(OC). It is ossification stage and formation of spicules.
- □ Blood vessels begin to grow spicules that meet and fuse together.
- **Woven Bone (primary spongy bone).**
- Osteoclasts erode the primary bone matrix . It is remodeling or Secondary bone formation.

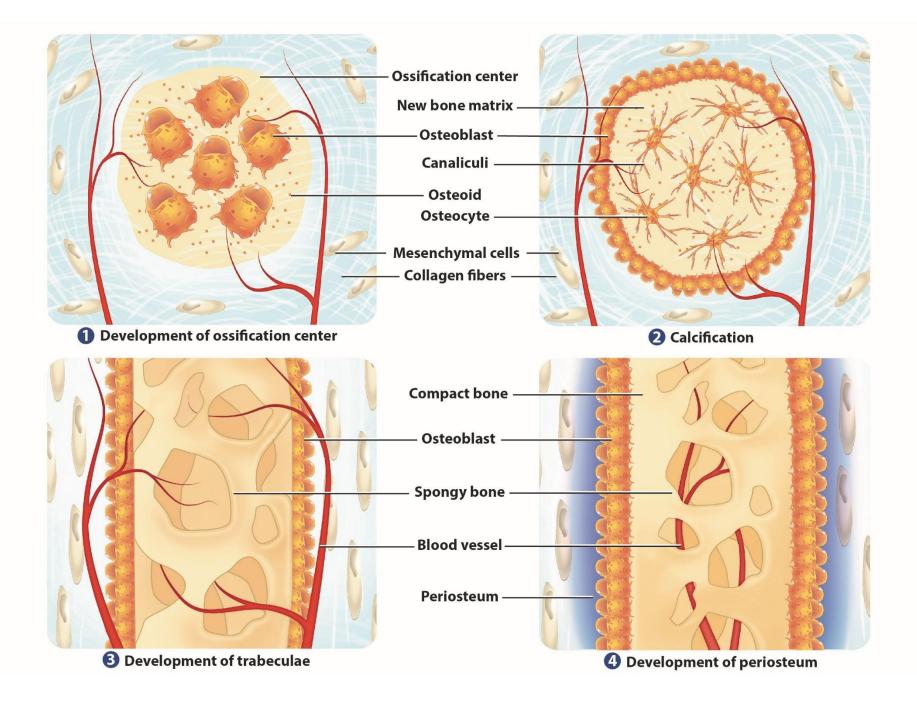

Endochondral (indirect) Ossification

- Bone develops from pre-existing model of hyaline cartilage
- Formation of primary ossification center (OC) and marrow cavity in shaft of model
- Cartilage model stem cells give rise to osteoblasts
- The periosteal bone collar (perichondral ossification) bony collar developed by osteoblasts
- Proliferation, hypertrophy, calcification of the cartilage (chondrocytes swell and die) = bone laid down and marrow cavity created
- Formation of primary marrow cavity and Periosteal bud- small cluster of blood vessels
- Secondary ossification centers and secondary marrow cavities are formed in the ends of the bone
- ➢ primary and secondary marrow cavities united
- Cartilage remains as articular cartilage and epiphyseal (growth) plates
- growth plates provide for increase in length of bone during childhood and adolescence

Stages of Endochondral Ossification

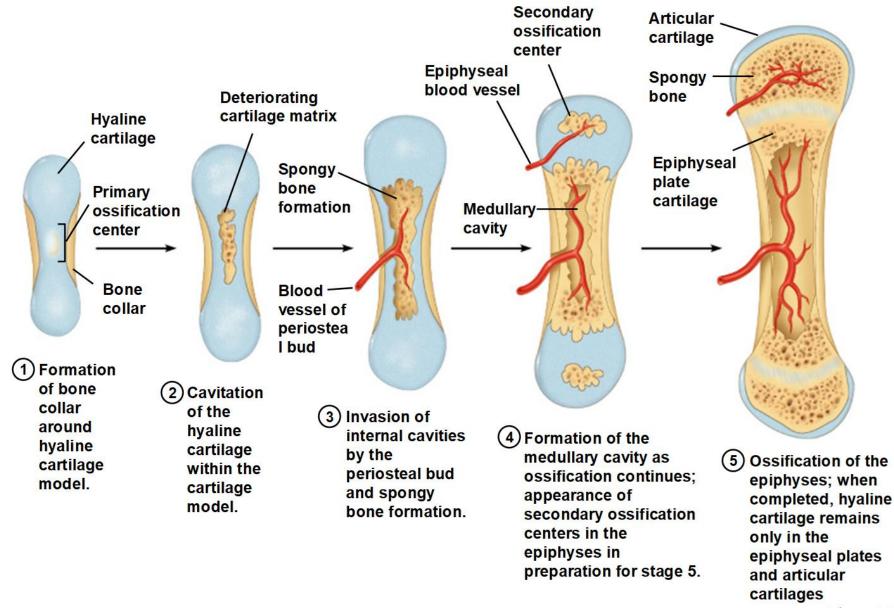

Bone Growth

bone growth during childhood and adolescence

□ Bones increase in length = **interstitial growth** of epiphyseal plate

sprowth plates provide for increase in length of bone during childhood and adolescence

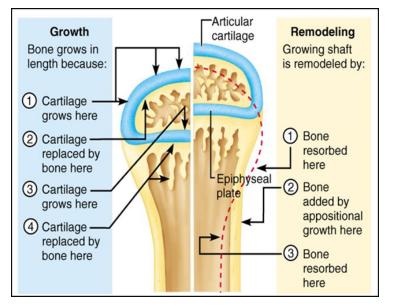

□ Bones increase in width = **appositional growth**

osteoblasts lay down matrix in layers on outer surface and osteoclasts dissolve bone on inner surface

Structure of the epiphyseal plate

- Zone of reserve cells (resting cartilage): A thin layer of small,
- randomly oriented chondrocytes adjacent to the bony trabeculae on the articular side of the growth plate.
- Zone of proliferation: Chrondrocytes are stacked in prominent rows, mitotic figures and the cartilage matrix becomes more basophilic
 Zone of maturation: No mitoses; gradual cellular enlargement.
 Zone of hypertrophy:
- Chrondrocytes and their lacunae increase in size.
- **3. Zone of calcification:** Deposition of minerals in the matrix surrounding the enlarged lacunae causing cell death.
- **4. Zone of ossification:** Osteoblasts deposit bone matrix on the exposed plates of calcified cartilage.
- Zone of resorption: Osteoclasts absorb the oldest bone spicules.

Organization of Cartilage within Epiphyseal Plate of Growing Long Bone

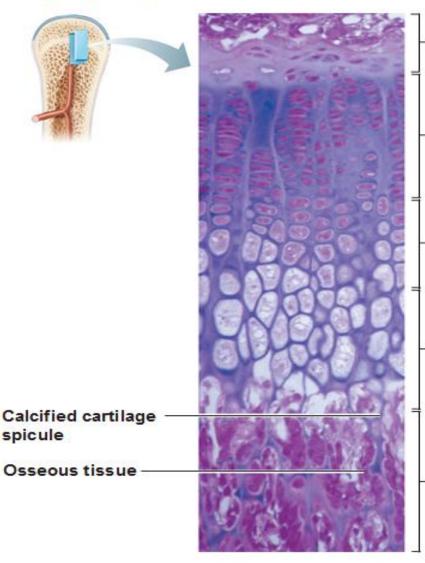

-Resting zone - small, inactive cartilage cells

(1) Proliferation zone

Chondroblasts quickly divide and push the epiphysis away from the diaphysis, lengthening the bone.

Hypertrophic zone

Older chondrocytes enlarge and signal the surrounding matrix to calcify.

(3) Calcification zone

Matrix becomes calcified; chondrocytes die, leaving behind trabeculae-shaped calcified cartilage. THIS IS NOT YET BONE!

④ Ossification zone

Osteoclasts digest the calcified cartilage, and osteoblasts replace it with actual bone tissue in the shape of the calcified cartilage – resulting in bone trabeculae.

APPOSITIONAL BONE GROWTH

- Growing bones widen as they lengthen
- Appositional growth growth of a bone by addition of bone tissue to its surface
- Bone is resorbed at endosteal surface and added at periosteal surface
 - Osteoblasts add bone tissue to the external surface of the diaphysis
 - Osteoclasts remove bone from the internal surface of the diaphysis

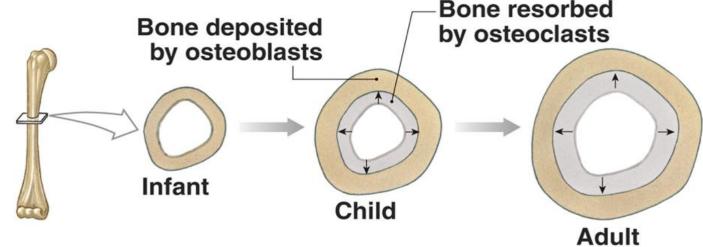

BONE REMODELING Remodeling is secondary bone formation

bone continually renews itself

- never metabolically at rest
- enables Ca++ to be pulled from bone when blood levels are low
- osteoclasts are responsible for matrix destruction
- produce lysosomal enzymes and acids
- Osteoclasts erode the primary bone matrix, blood vessels, nerves and lymphatics invade the cavity and osteogenic cells develop in osteoblasts and osteocytes, which create concentric lamellae and osteons.

Remodeling helps reshape growing bones to adapt to changing loads.

- ➢ spongy bone replaced every 3 4 years
- ≻ compact bone every 10 years

Fractures

Any bone break.

- Closed reduction bone ends coaxed back into place by manipulation
- Open reduction by surgery secured together with pins or wires
- blood clot will form around break
 ------ fracture hematoma
- inflammatory process begins
- blood capillaries grow into clot
- phagocytes and osteoclasts
- -----remove damaged tissue
- procallus forms and is invaded by osteoprogenitor cells and fibroblasts

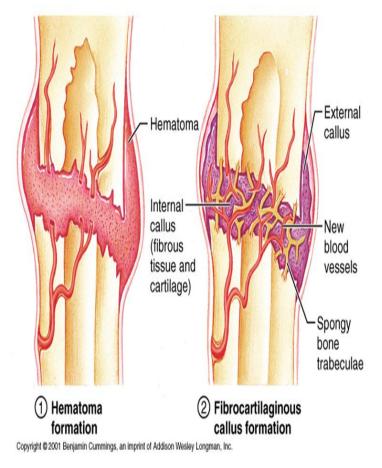

- collagen and fibrocartilage turns
- procallus to fibrocartilagenous(soft callus)
- broken ends of bone are bridged by callus (spongy bone)
- ➤ bony (hard) callus is formed callus is resorbed by osteoclasts and compact bone replaces spongy bone.
- Remodeling : the shaft is reconstructed to resemble original unbroken bone.

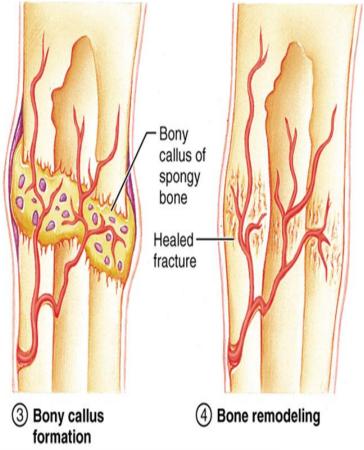

Copyright @ 2001 Benjamin Cummings, an imprint of Addison Wesley Longman, Inc.

Types of Bone Tissue (Classification)

According to its architecture:



Spongy (cancellous)Compact (dense)

According to its fine structure:

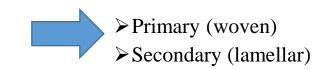

According to its histogenesis:



IntramembranousEndochondral