

By

DR. HEBA HASSAN

Structure of C.T.

- a Connective tissue cells (less.)
- b Intercellular substance (Matrix) (More).

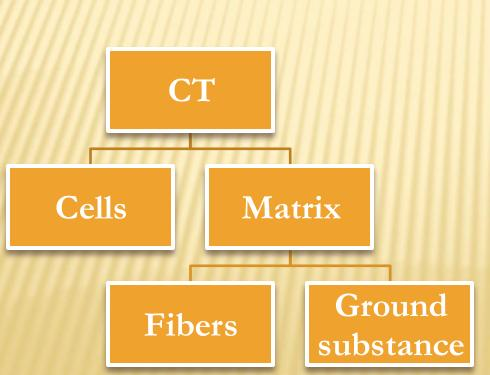

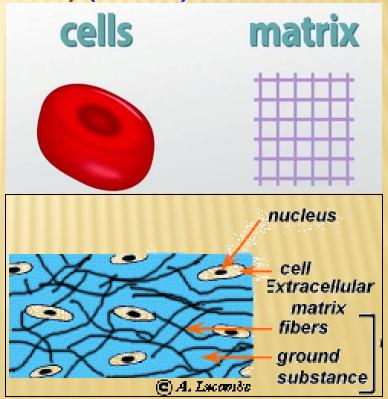

CONNECTIVE TISSUE CELLS

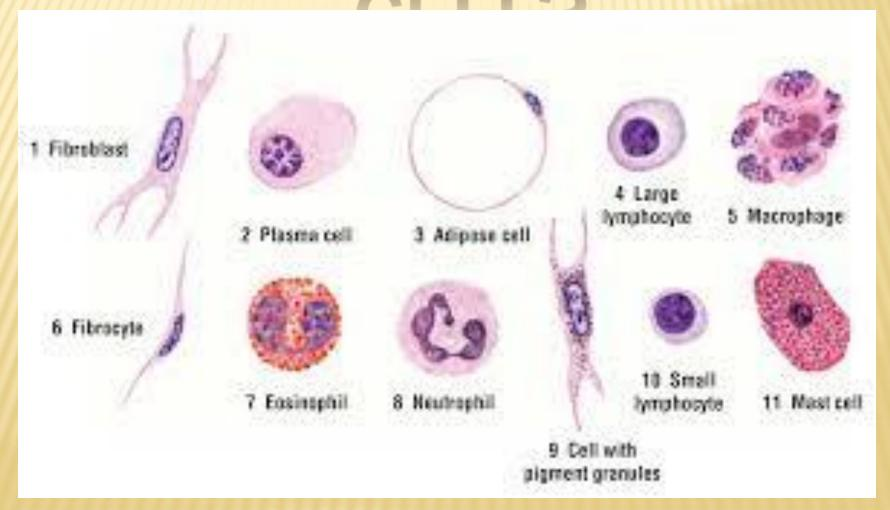

EM of Fibroblast and collagen fibers

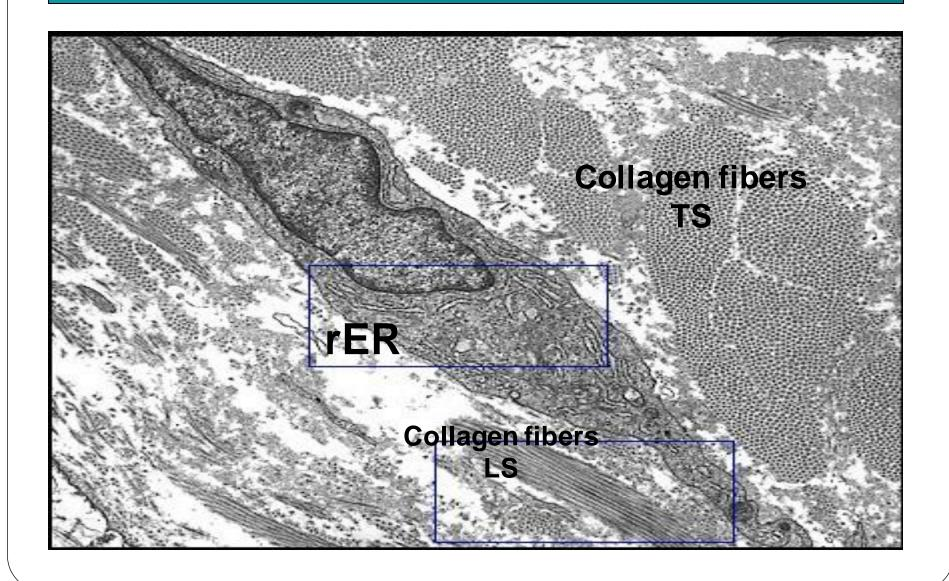

EM PICTURE OF MACROPHAGE

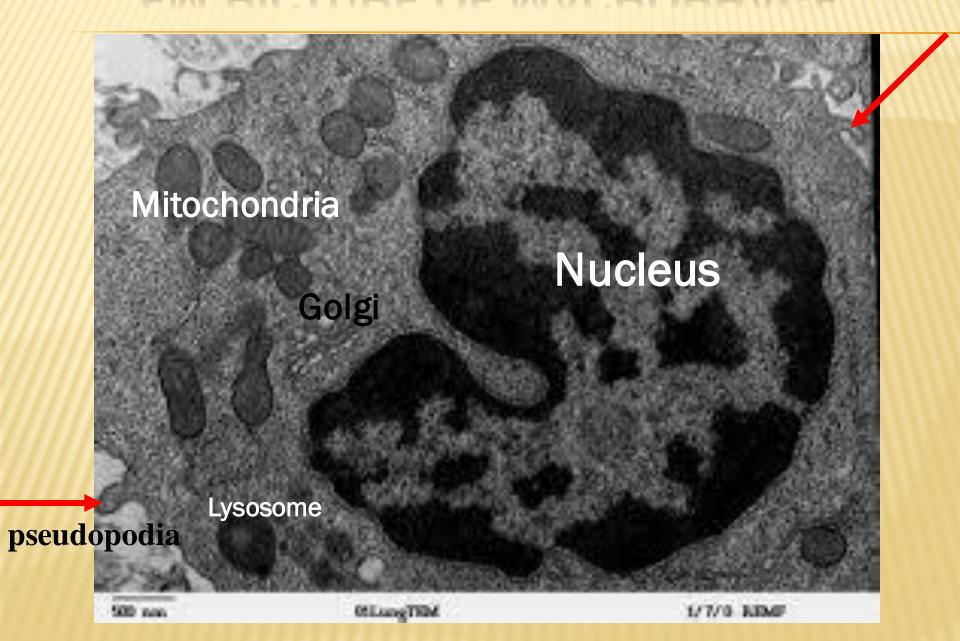

Macrophage)M.E)

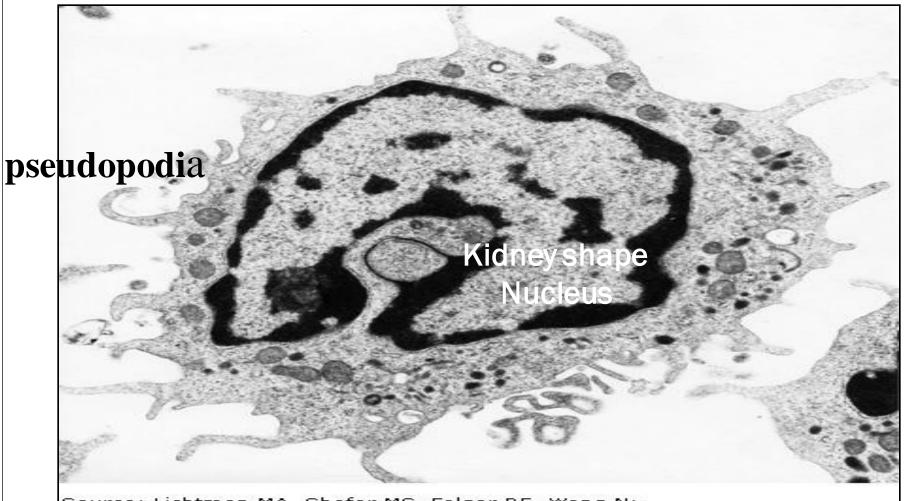

Source: Lichtman MA, Shafer MS, Felgar RE, Wang N:

Lichtman's Atlas of Hematology: http://www.accessmedicine.com

Copyright © The McGraw-Hill Companies, Inc. All rights reserved.

MAST CELL STAINED WITH TOLUIDINE BLUE

The granules are metachromatic stained red with toluidine blue

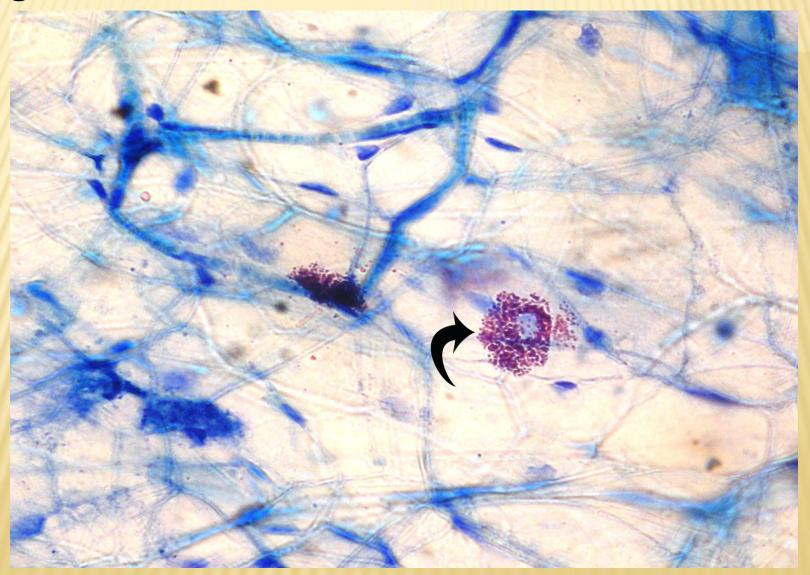

EM PICTURE OF MAST CELL

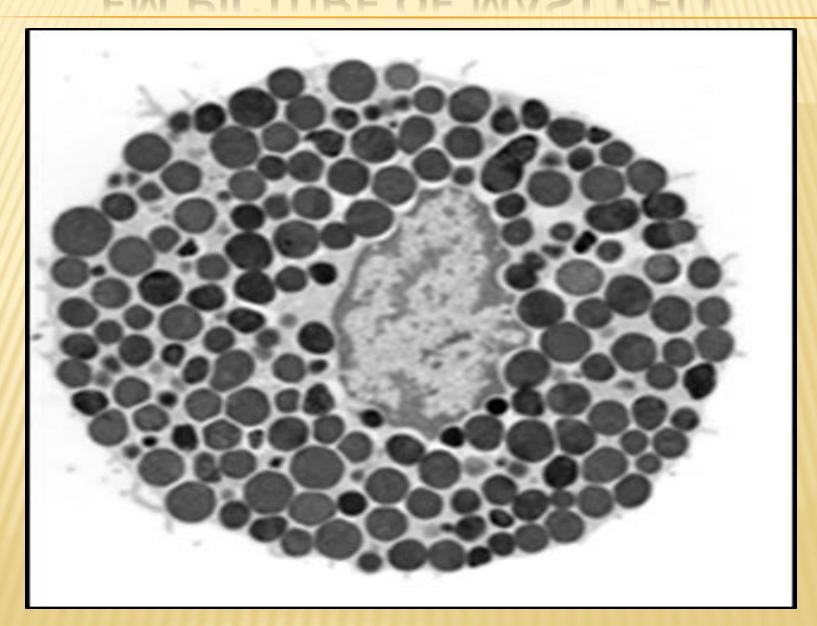

Plasma cell (Negative Golgi image)

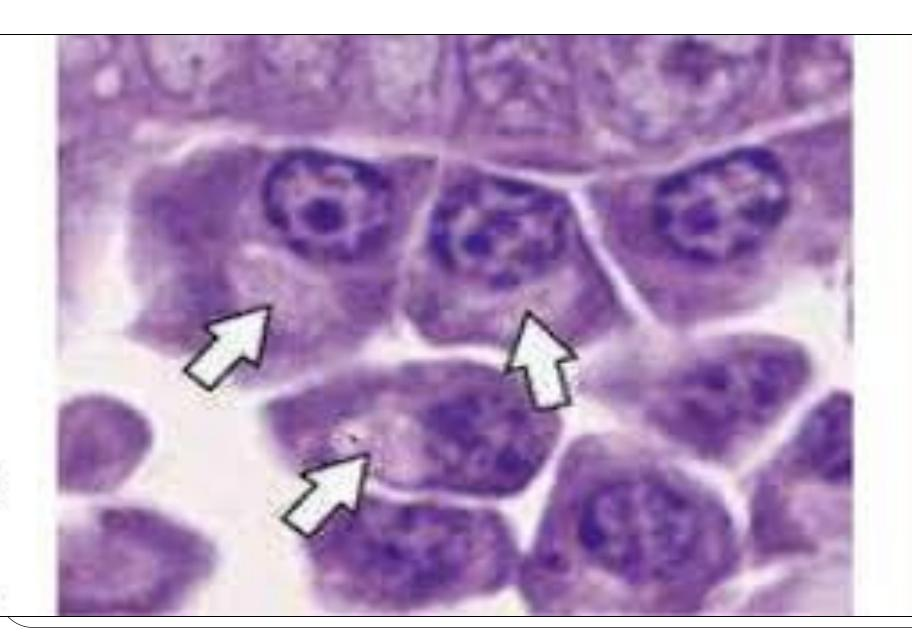

EM PICTURE OF PLASMA CELL

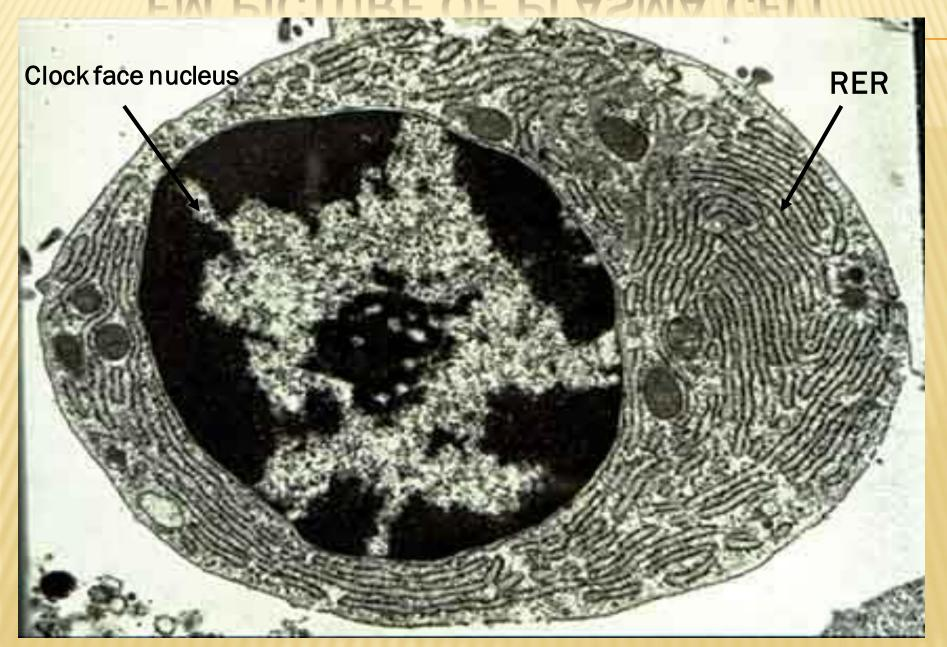

CLASSIFICATION OF C.T.

C.T. proper

-Loose C.T.

-Dense C.T

Specialized C.T.

- -Adipose
- Reticular
- Mucous
- Hemopoietic tissue

Supporting C.T.

- Bone
- Cartilage

LOOSE C.T

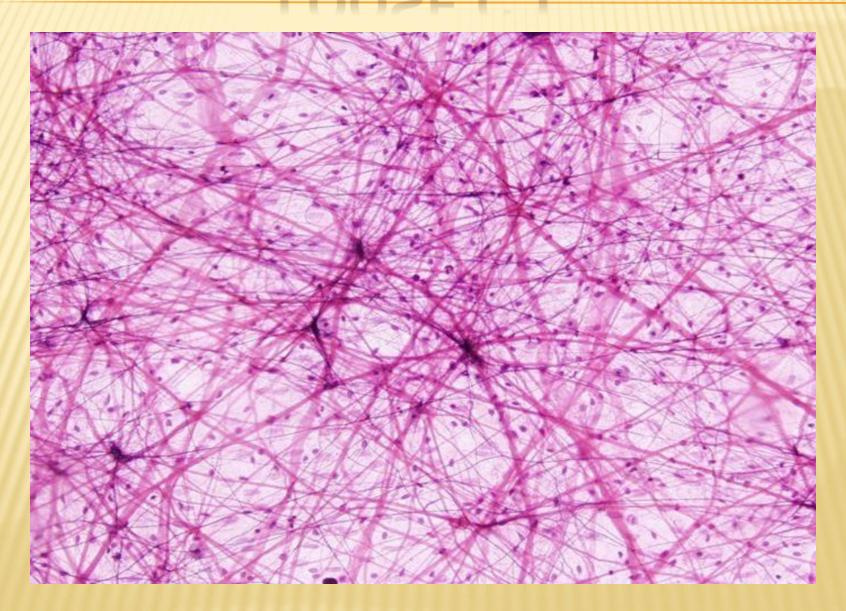

DENSE REGULAR C.T

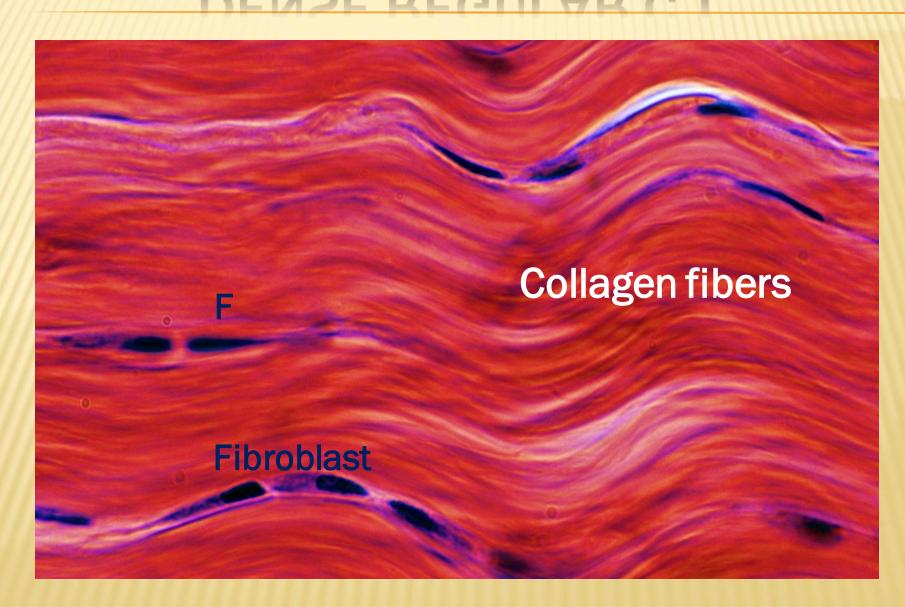

DENSE IRREGULAR C.T

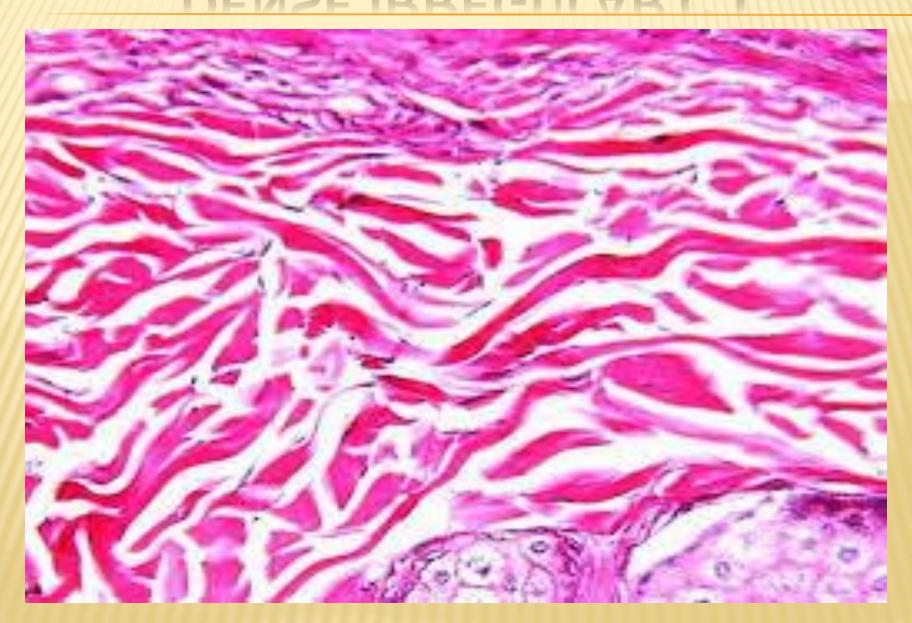

ELASTIC C.T

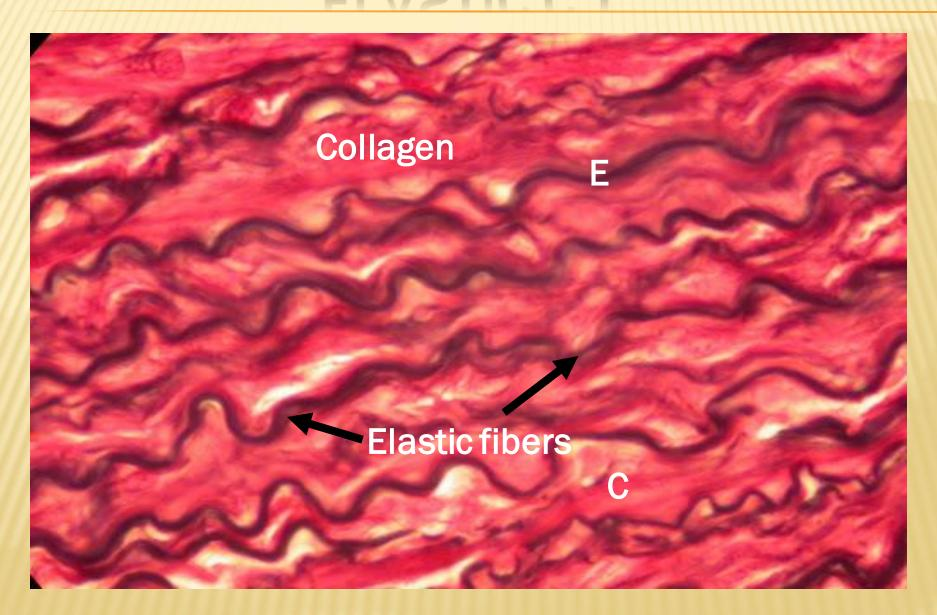

RETICULAR C.T (STAINED BLACK WITH SILVER STAIN)

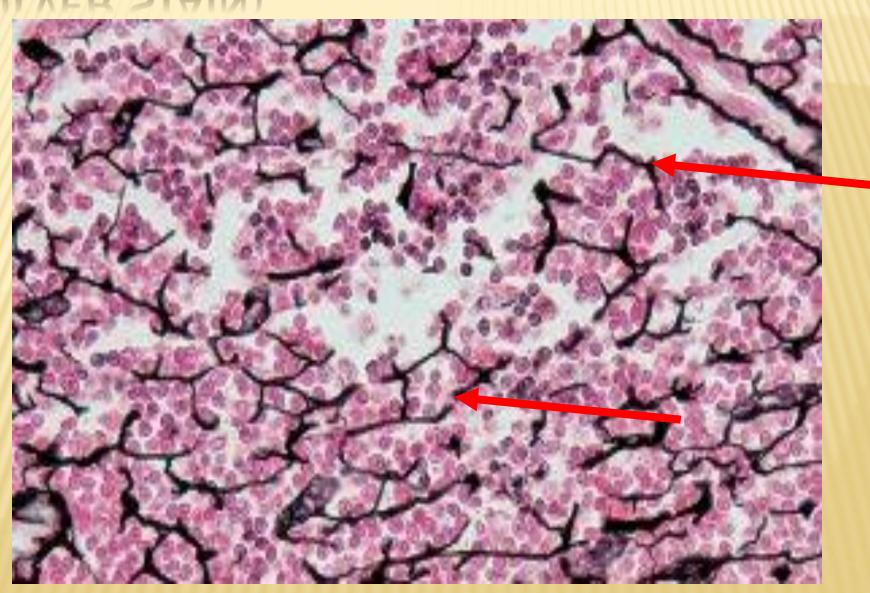

UMBILICAL CORD (MUCOID C.T)

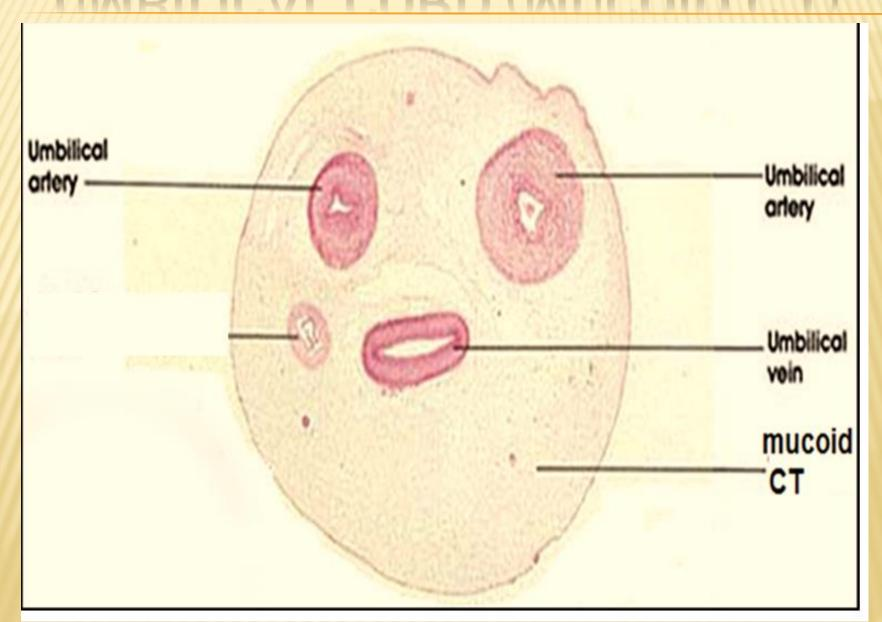

UNILOCULAR ADIPOSE TISSUE:

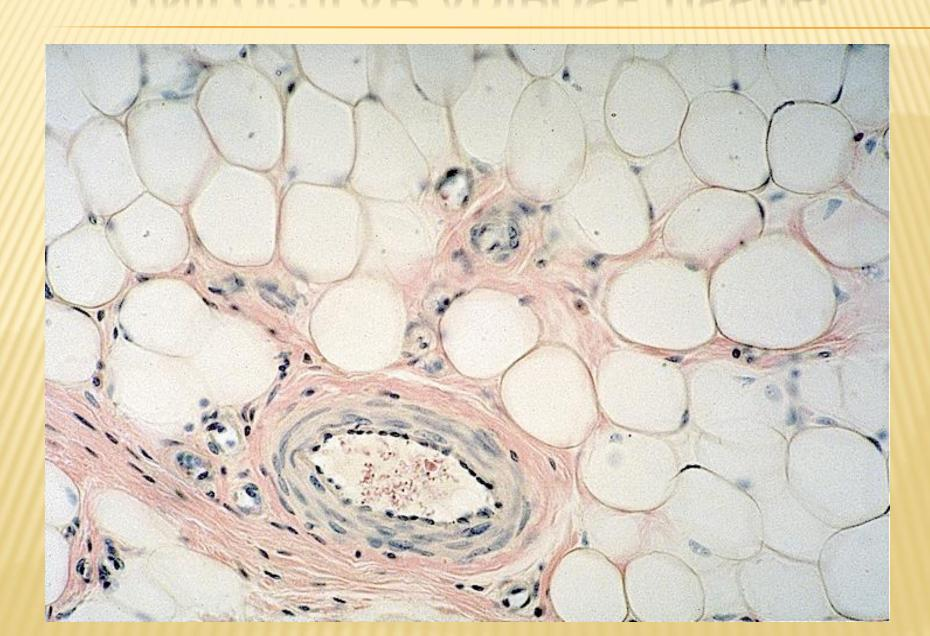

MULTILOCULAR (BROWN) ADIPOSE TISSUE

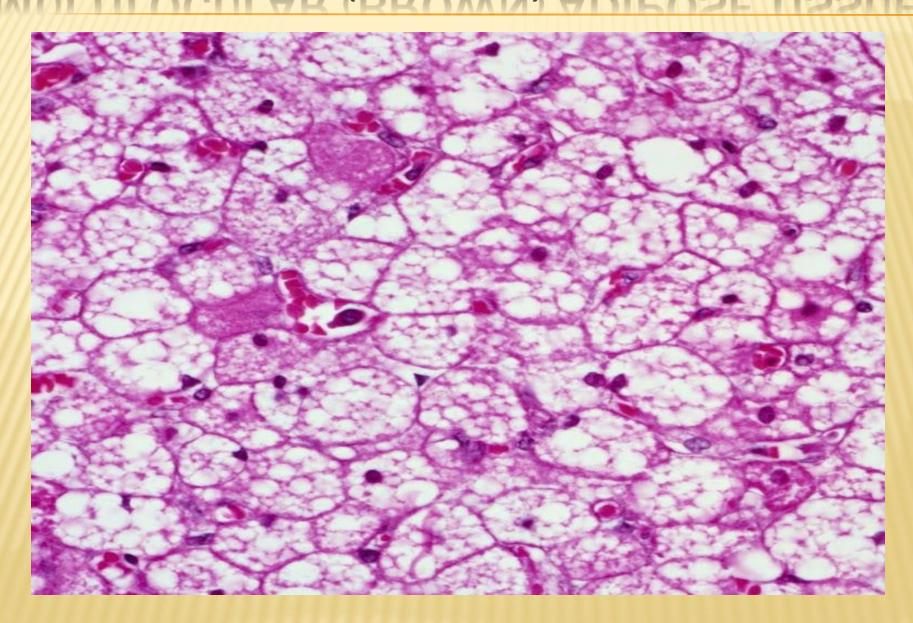

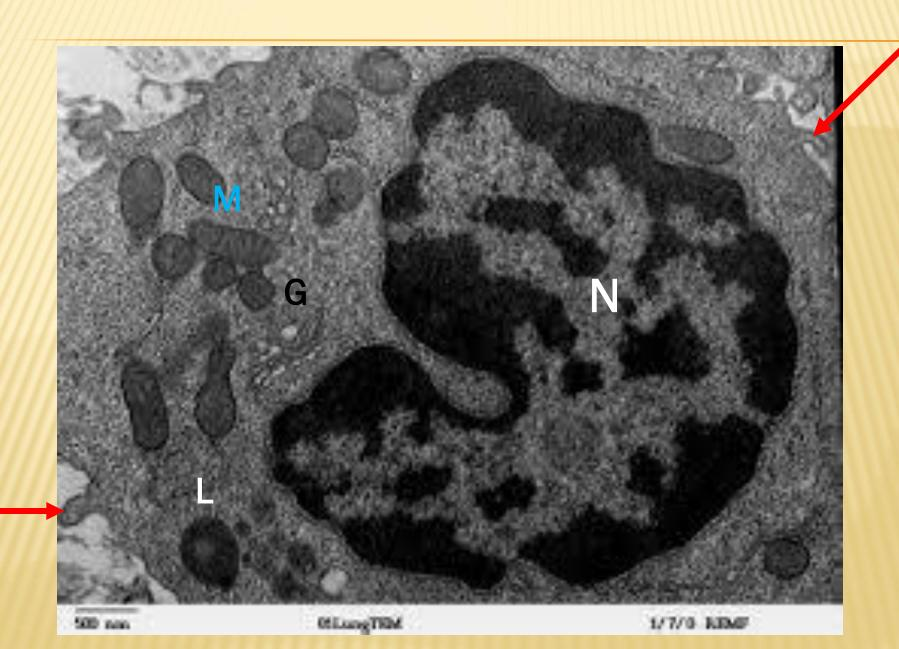

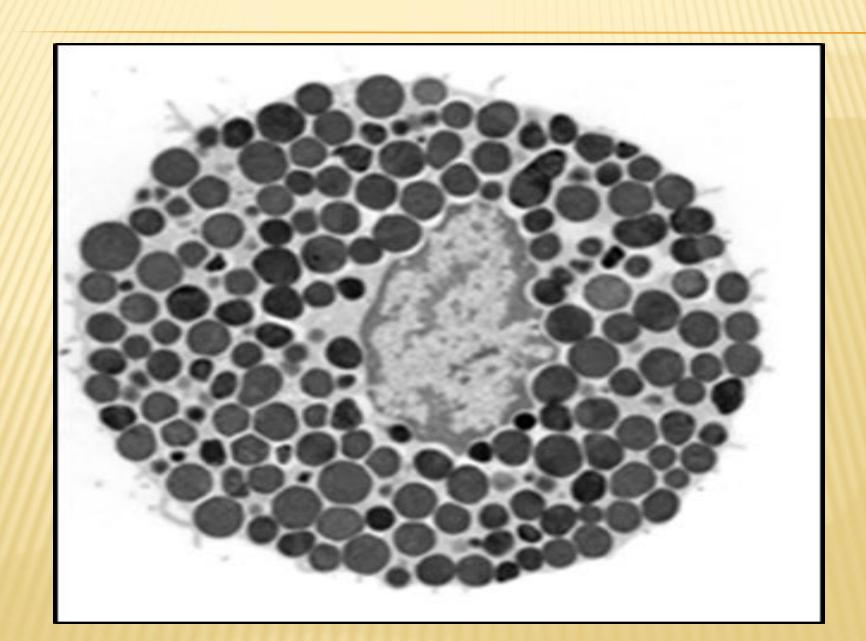

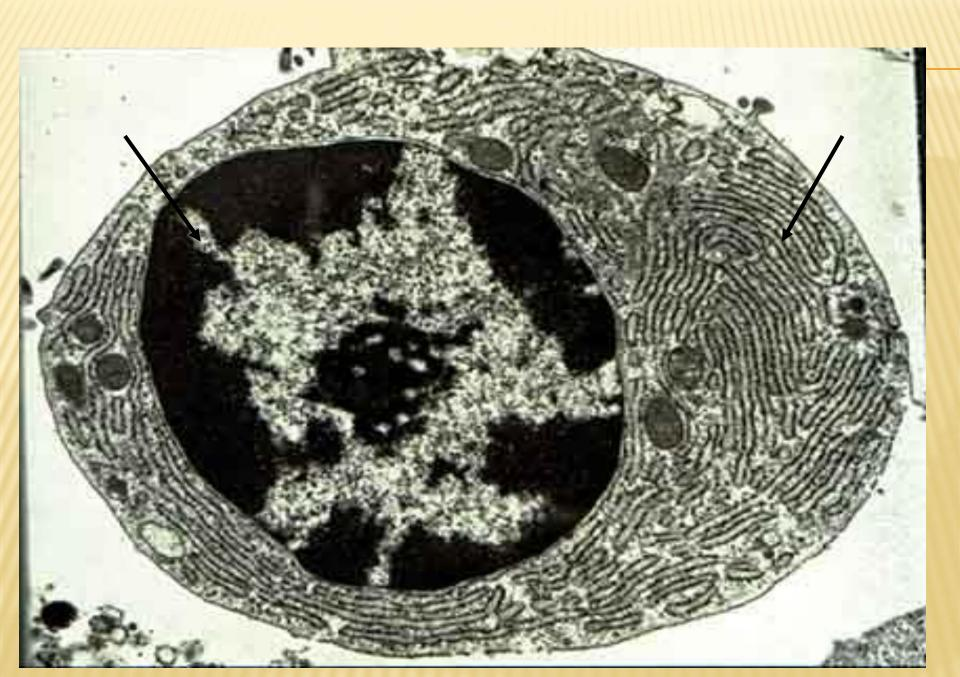

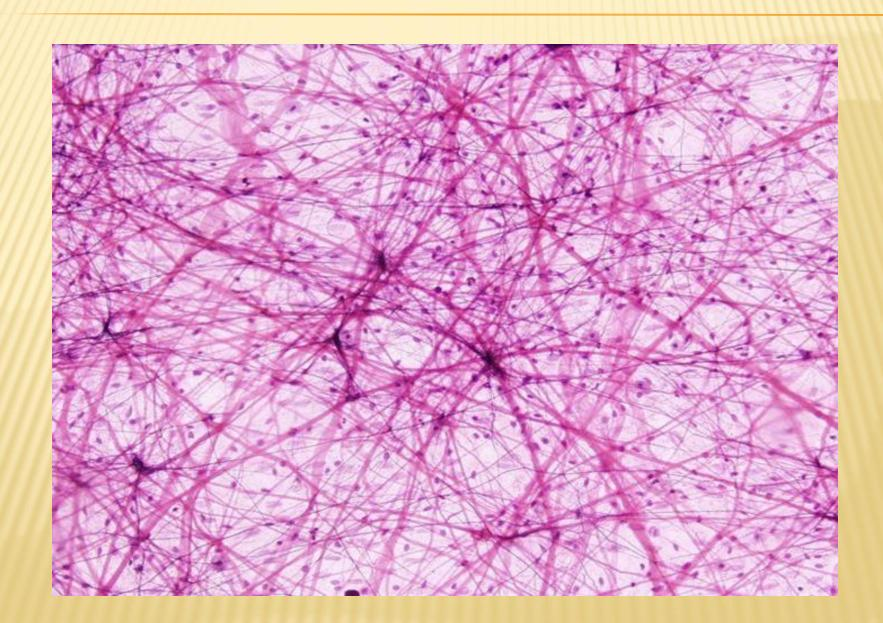



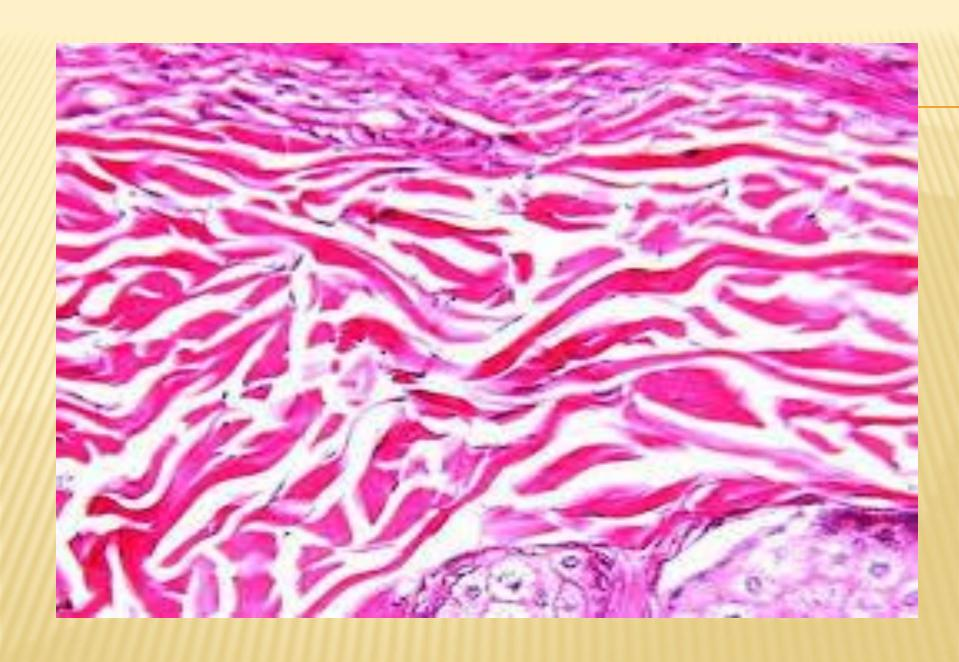



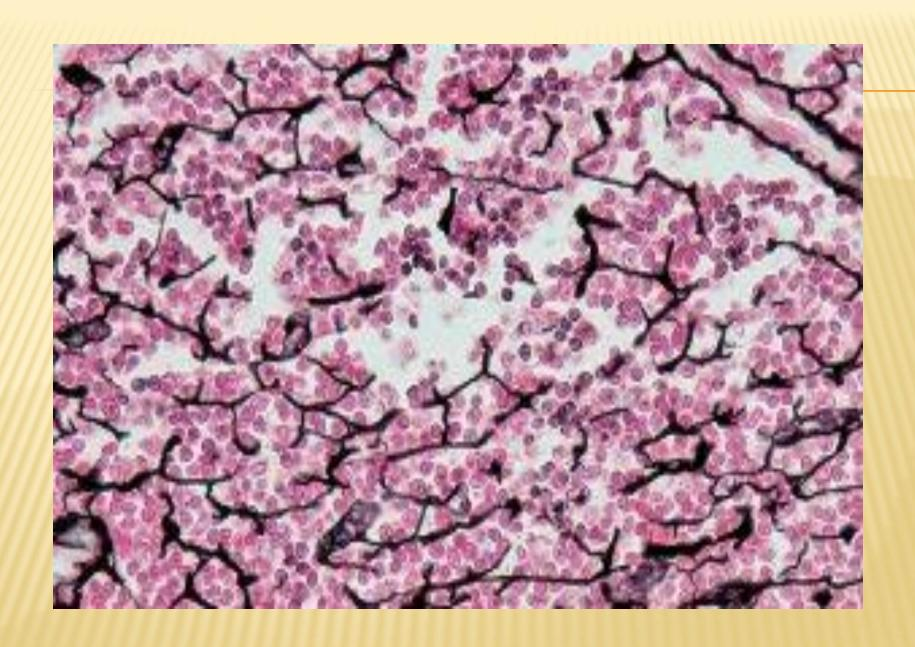

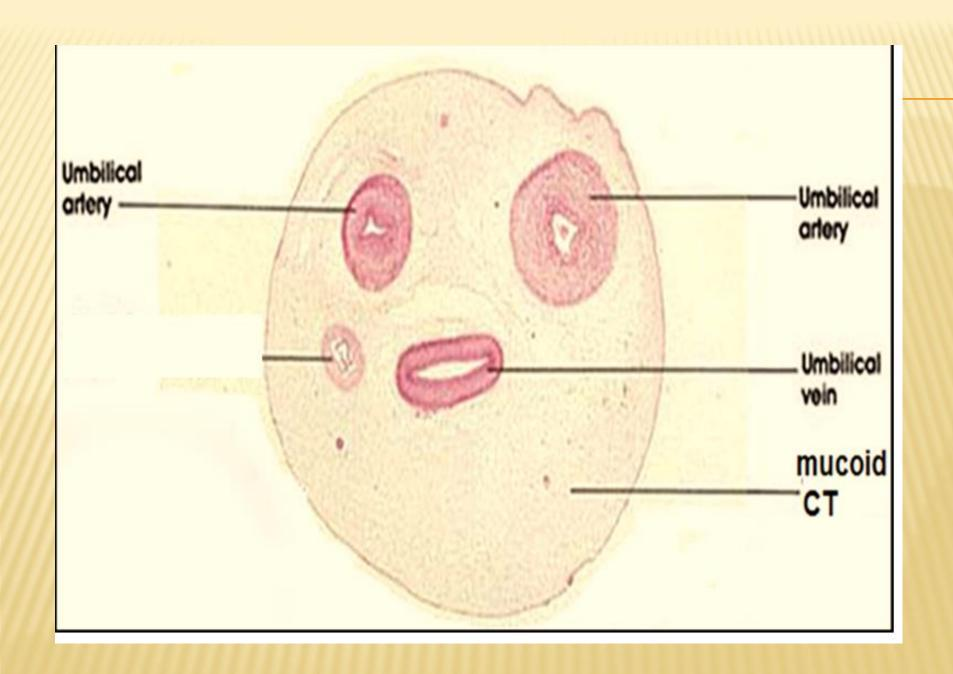

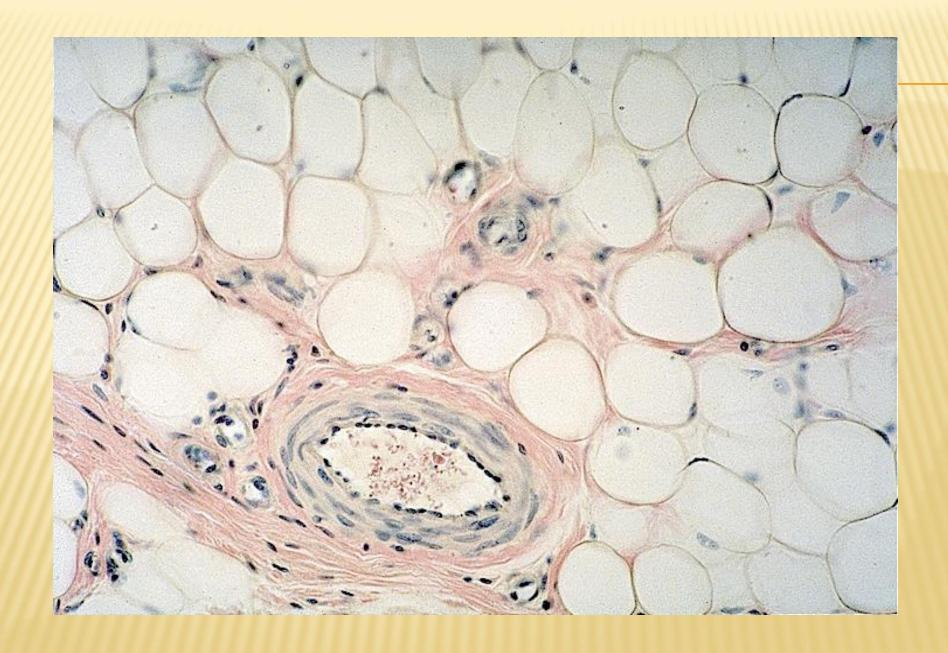

THANK YOU