BLOOD (Lab)

▶ DR. Heba Hassan

Blood Cells (RBCS) Leishman stain

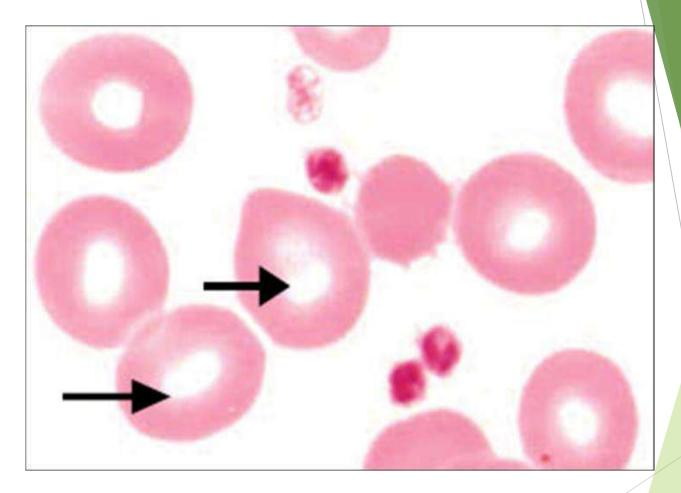

RBCs that display rounded biconcave discs.

Reticulocyte (brilliant cresyl blue)

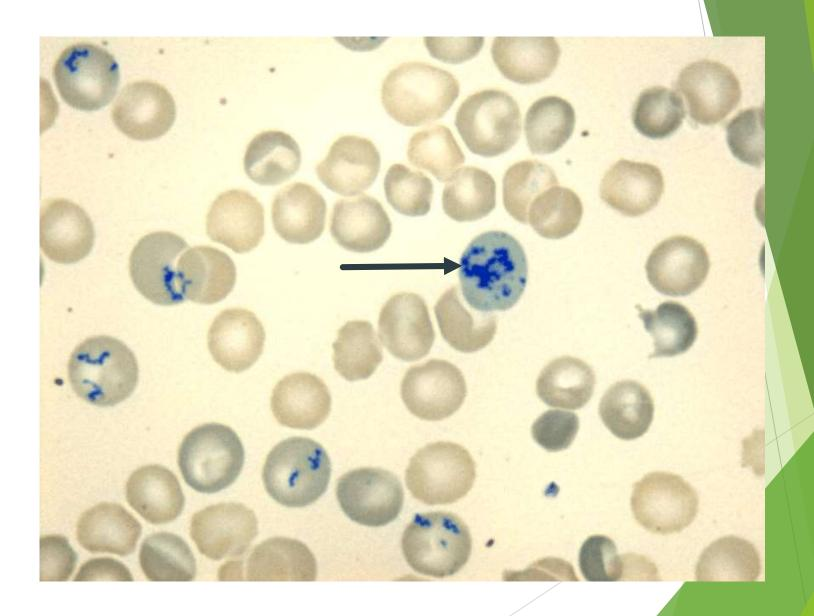

Neutrophils with segmented nucleus (N) and neutrophilic granules. Leishman stain

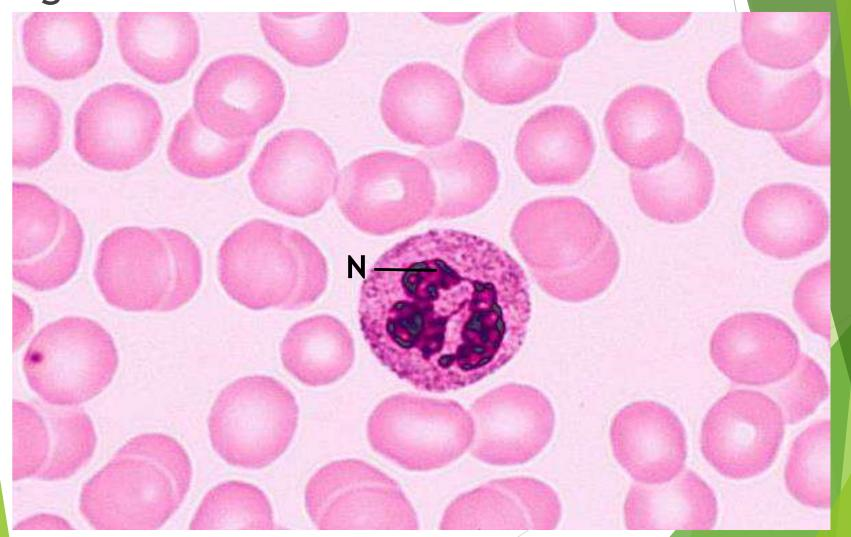

Eosinophils with horse-shoe shaped

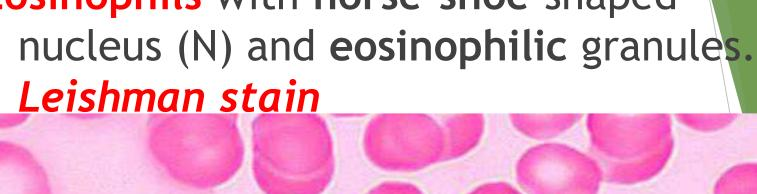

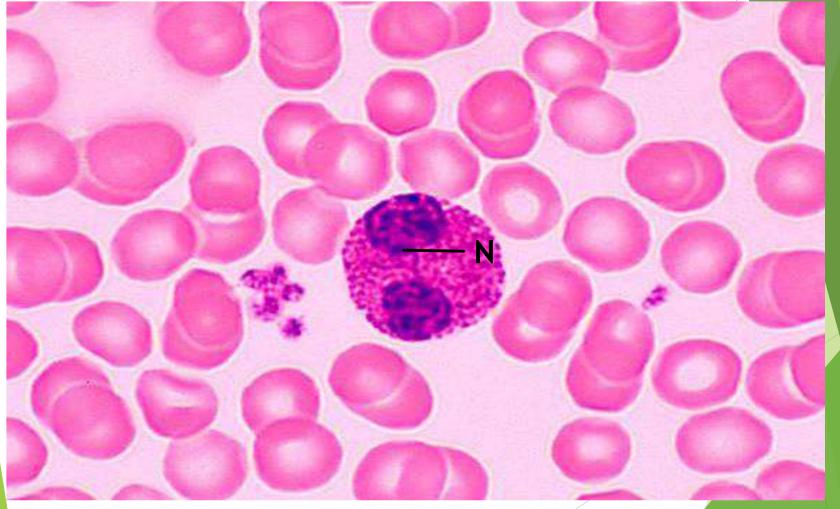

E.M: Eosinophils with bilobed nucleus (Nu) Large elongated specific granules with central crystalline dense core (Gr)

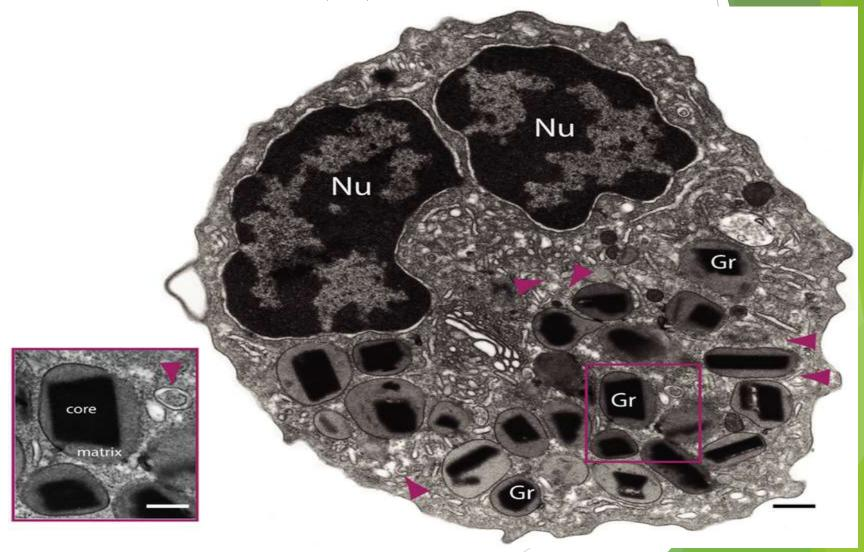

Basophils with U or S shaped nucleus and basophilic granules. Leishman stain

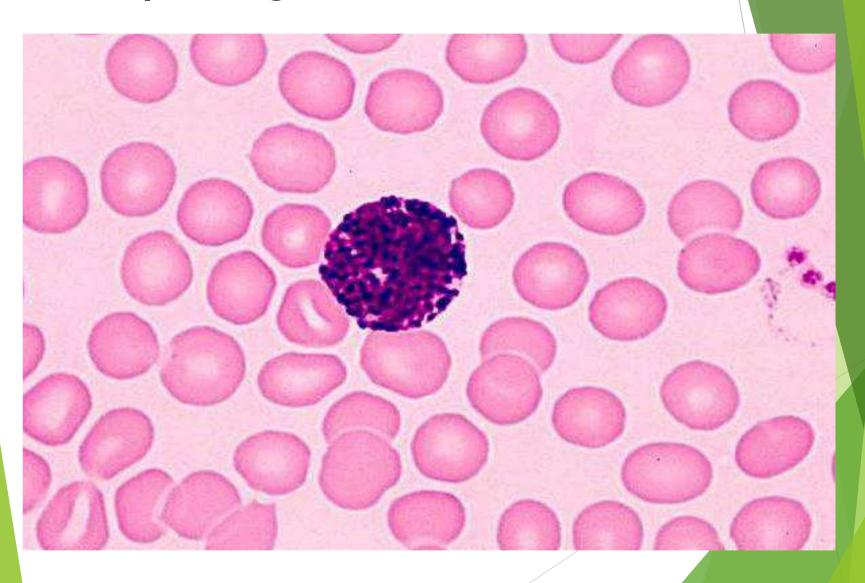

Lymphocytes: with large nucleus and basophilic thin rim of cytoplasm. Leishman stain

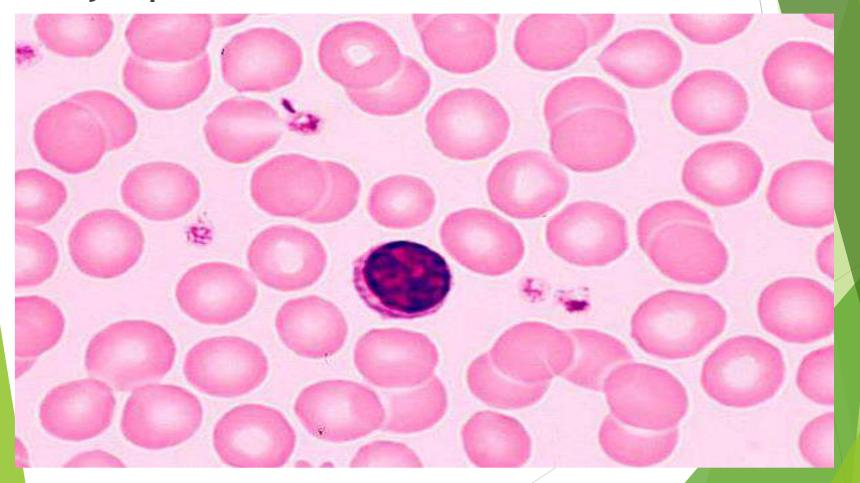

Monocytes: with kidney-shaped eccentric nucleus and pale basophilic cytoplasm. *Leishman stain*

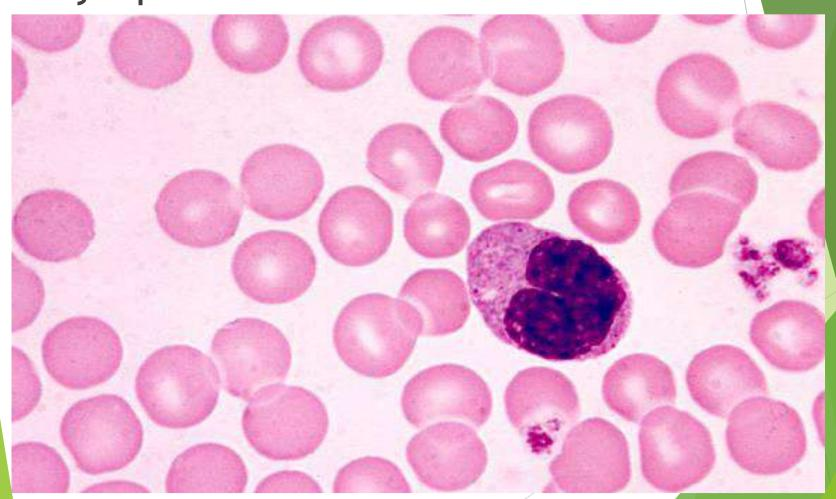

Platelets

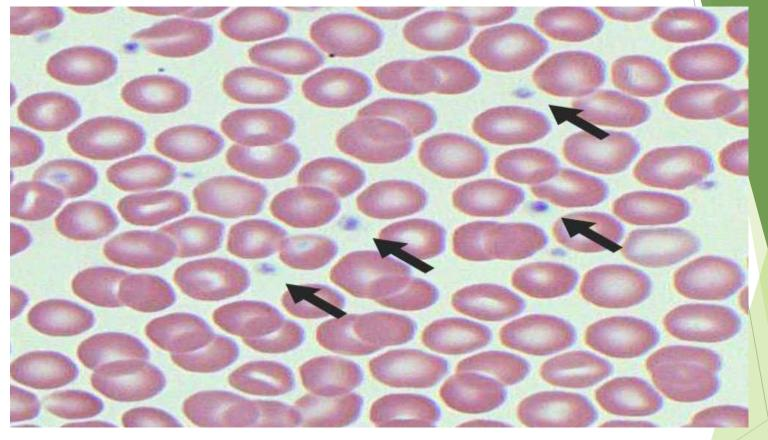

Fragments of cytoplasm

Platelets (EM)

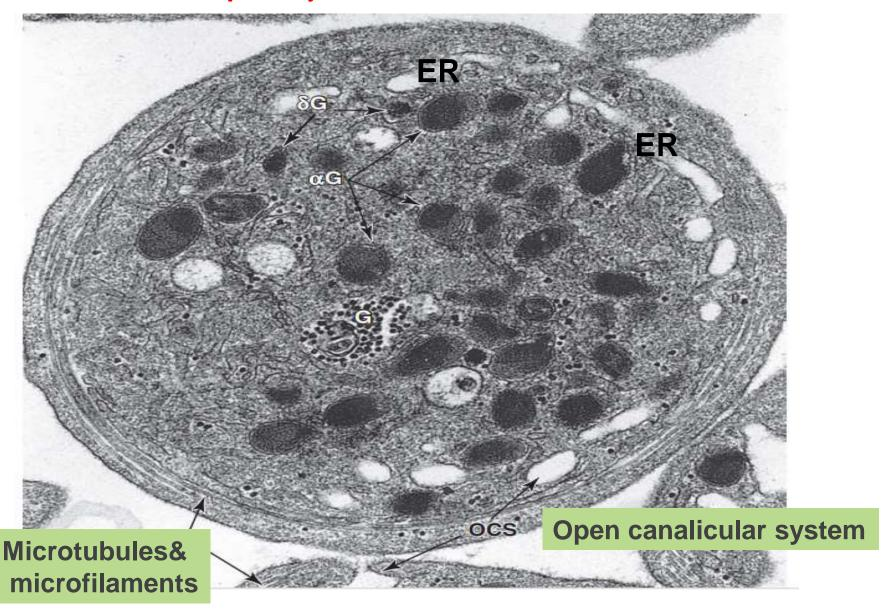

GOOD LUCK THANK YOU