Anomalies and cystic diseases of the kidney



Dr. Omar Hamdan

Gastrointestinal and liver pathologist Mutah University School of Medicine-Pathology Department Undergraduate Lectures 2024

Introduction

of individuals have urinary tract malformations, although many 10% • are asymptomatic

of congenital urogenital anomalies are secondary to an 15% underlying chromosomal disorder

In children, 20% of chronic renal failure is due to renal dysplasia or • hypoplasia

In adults, 10% of chronic renal failure is due to adult polycystic kidney • disease

Agenesis

Complete absence of renal tissue; unilateral or bilateral

Bilateral agenesis: incompatible with life; associated with large adrenal • glands; leads to Potter (oligohydramnios) sequence; possible causes include maternal insulin dependent diabetes mellitus and male sex of fetus but usually no specific etiology

Unilateral agenesis: not fatal

Duplication of ureters

Usually asymptomatic; may be associated with obstruction

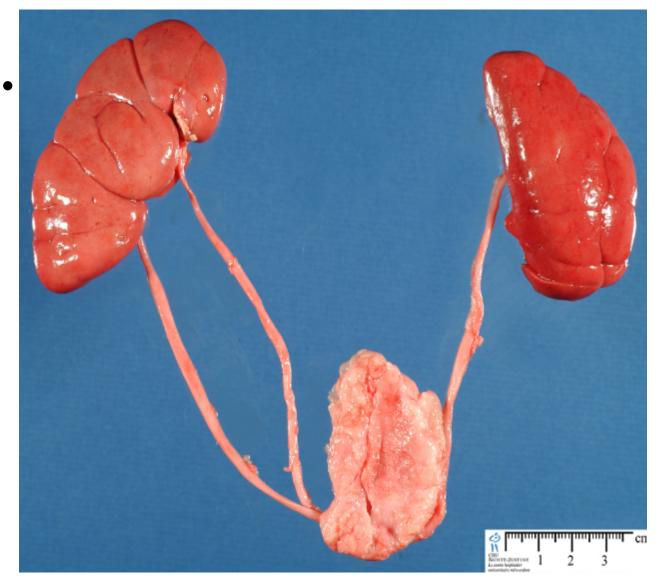

Ectopic (displaced) kidneys

Usually at pelvic brim, may have kinking of ureters

Horseshoe kidney

Most common congenital kidney • anomaly

are fused at lower pole 90% •

Associated with obstruction, anomalous superior vena cava

Complete fusion of the kidneys produces a formless mass in the pelvis (pancake kidney)

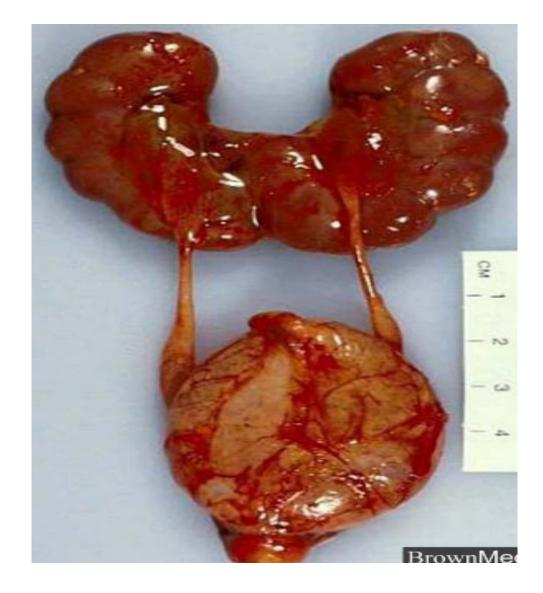

Hypoplasia

Rare; failure of kidney to develop to normal size without scarring •

Usually unilateral with a reduced number of nephrons and pyramids (6 • or less) but otherwise normal architecture

Associated with PAX2 mutations

Oligomeganephronia: type of hypoplasia with small kidney but • hypertrophied nephrons due to compensatory hypertrophy caused by reduced number of nephrons

Autosomal dominant polycystic kidney disease

Autosomal dominant renal cystic disorder due to mutations in genes coding for polycystin 1 (*PKD1*, chromosome 16p, most common) and polycystin 2 (*PDK2*, chromosome 4q)

Also associated with TSC2 / PKD1 contiguous gene syndrome

Usually inherited; new mutations without a family history occur in • approximately 10%

```
births 1,000 / 2 - 1
```

```
M = F
```

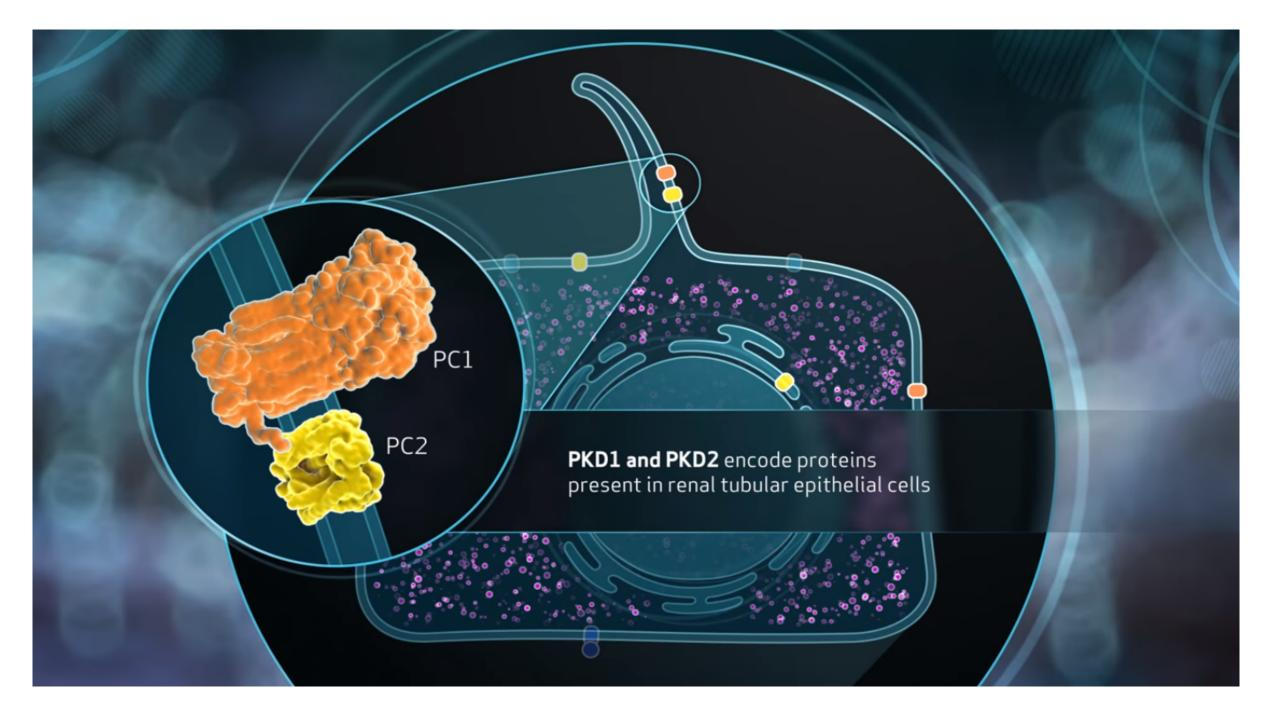

Polycystin 1 (PC1)

• Transmembrane protein

PC1

Primary cilium

- Located on primary cilia and cell membranes of renal tubular epithelial cells
- Mutation accounts for -85% of ADPKD cases -

Polycystin 2 (PC2)

• A cation channel

Primary cilium

- Located on primary cilia, cell membranes, and endoplasmic reticula of renal tubular epithelial cells
- Mutation accounts for -15% of ADPKD cases -

PC2

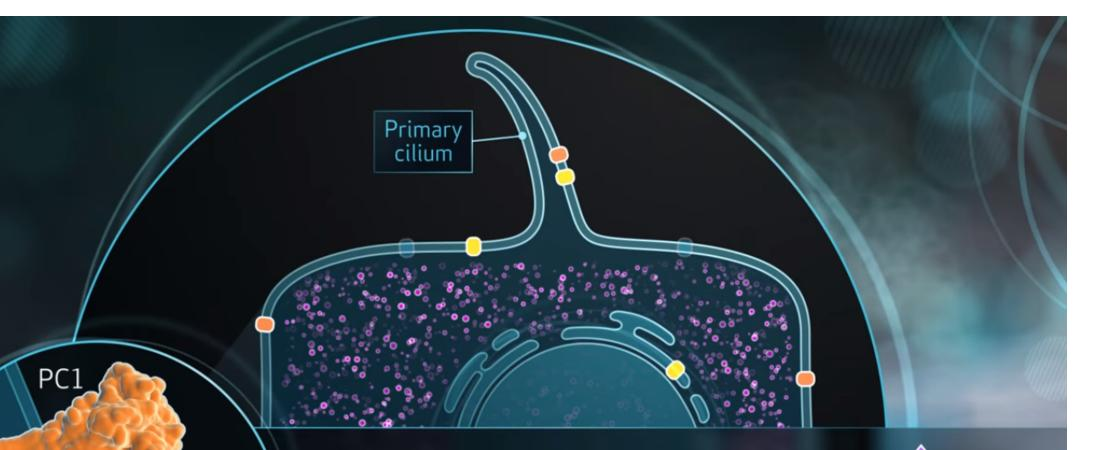

Defect in PC1 or PC2

Ca²⁺

PC2

- Can disrupt calcium homeostasis resulting in decreased intracellular calcium and increased cAMP
- Can lead to impaired regulation of pathways

cAMP

Pathophysiology

The exact mechanism of cyst formation is not yet understood

Cysts form in all regions of the nephron, enlarging and expanding • .throughout life

Normal renal function is maintained until mid adulthood in most .patients

Clinical features

.Third most common cause of end stage renal disease

Associated with Von Meyenburg Complexes in liver; hepatic cysts (40% • - 88%); berry aneurysms (10% - 30%); mitral valve prolapse (20%); cysts in pancreas, lung, spleen, pineal gland and seminal vesicles; .aortic aneurysms; hepatic fibrosis and intestinal diverticula

die from infection, 40% from hypertension and heart disease and 25% • .15% from berry aneurysms or stroke

Healthy nephrons compensate for damaged nephrons in the early stages of ADPKD

Nephrons

Abnormal

eGFR

N mal



Prognostic factors

Poor prognostic factors: sickle cell trait, male sex, early disease onset, • .early hypertension onset and proteinuria

.Treatment: Laparoscopic nephrectomy, transplant

The progression of ADPKD can be difficult to track because kidney function alone is not an effective indicator of disease advancement

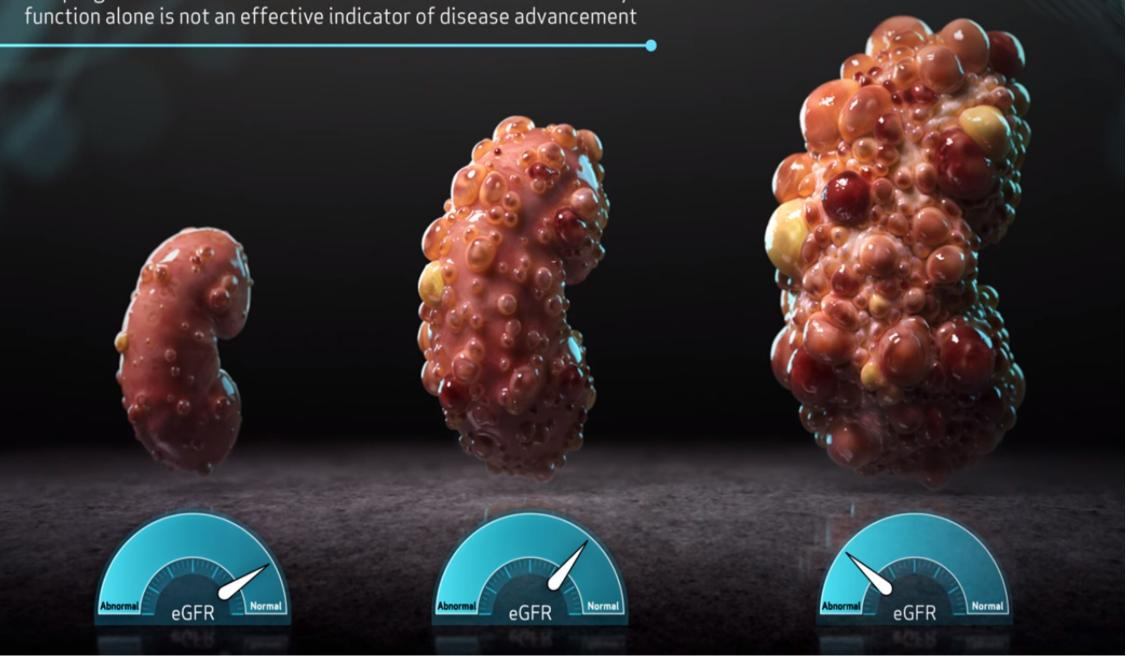

Vasopressin (AVP or ADH)

 A powerful modulator of cystogenesis via binding on vasopressin-V₂ receptors and stimulation of cyclic AMP production

cAMP

Elevated in ADPKD

Vasopressin

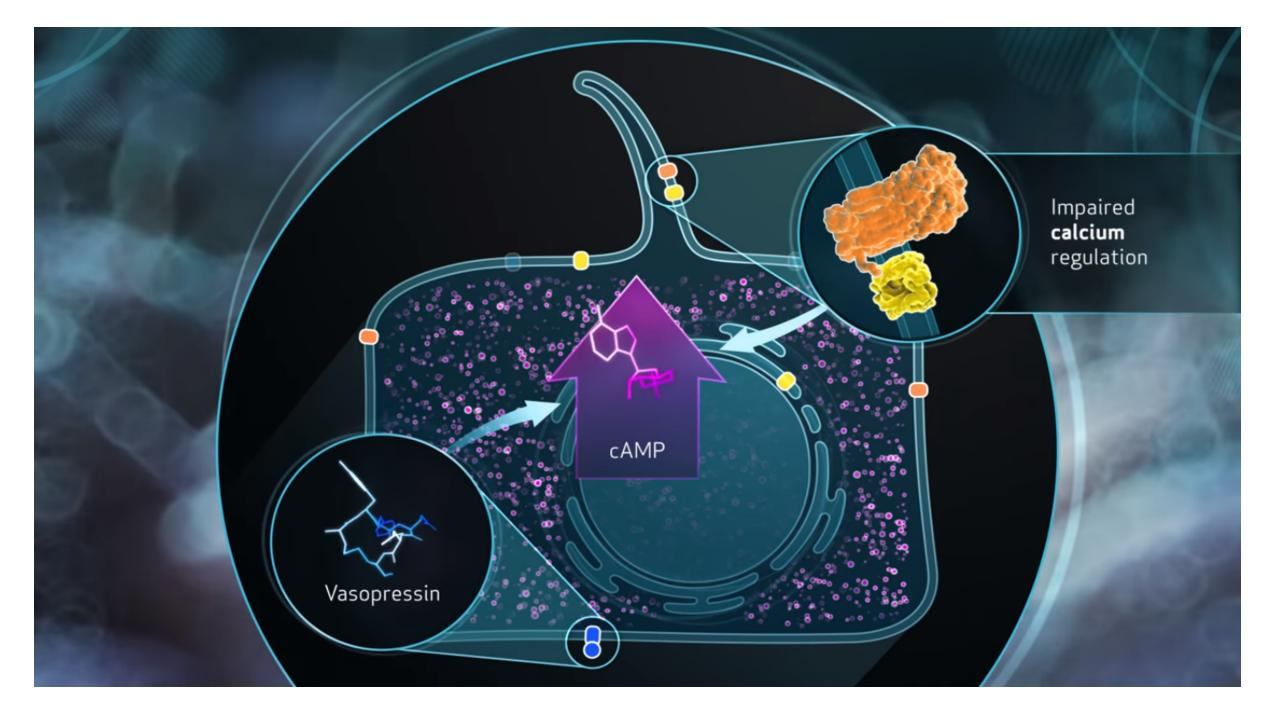

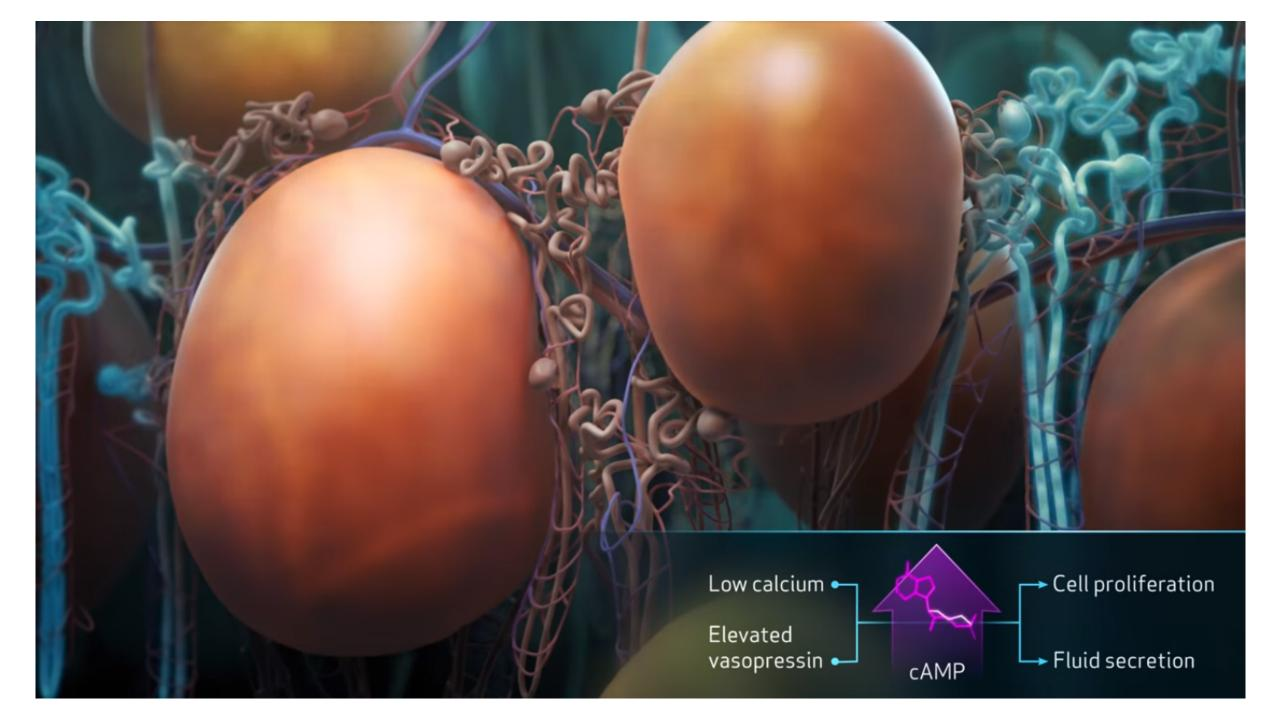

Main mechanisms leading to cyst formation and expansion in ADPKD: Fluid secretion Cell proliferation cAMP* *cAMP = Cyclic AMP

Gross description

Markedly enlarged kidneys (up to • 8 kg) composed of sub-capsular cysts up to 4 cm

Cysts contain clear to brown fluid •

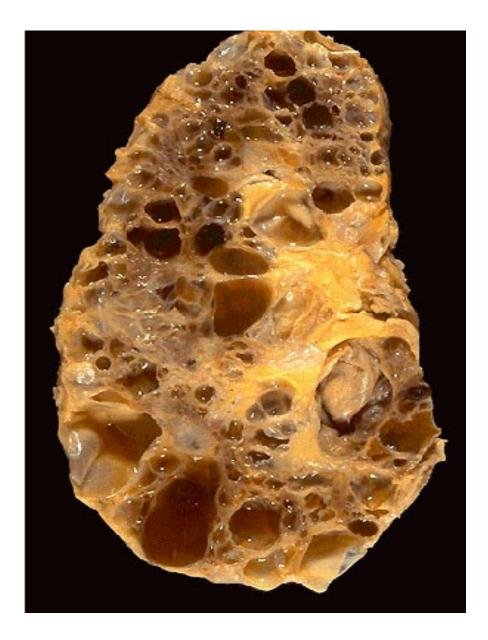

Microscopic (histologic) description

Cysts are lined by cuboidal or flattened epithelium, may have papillary • .projections or polyps

Functional nephrons exist between cysts with areas of global sclerosis, • .tubular atrophy, interstitial fibrosis and chronic inflammation

.Infants may show primarily cystic dilatation of Bowman's space

.have renal adenomas 20%

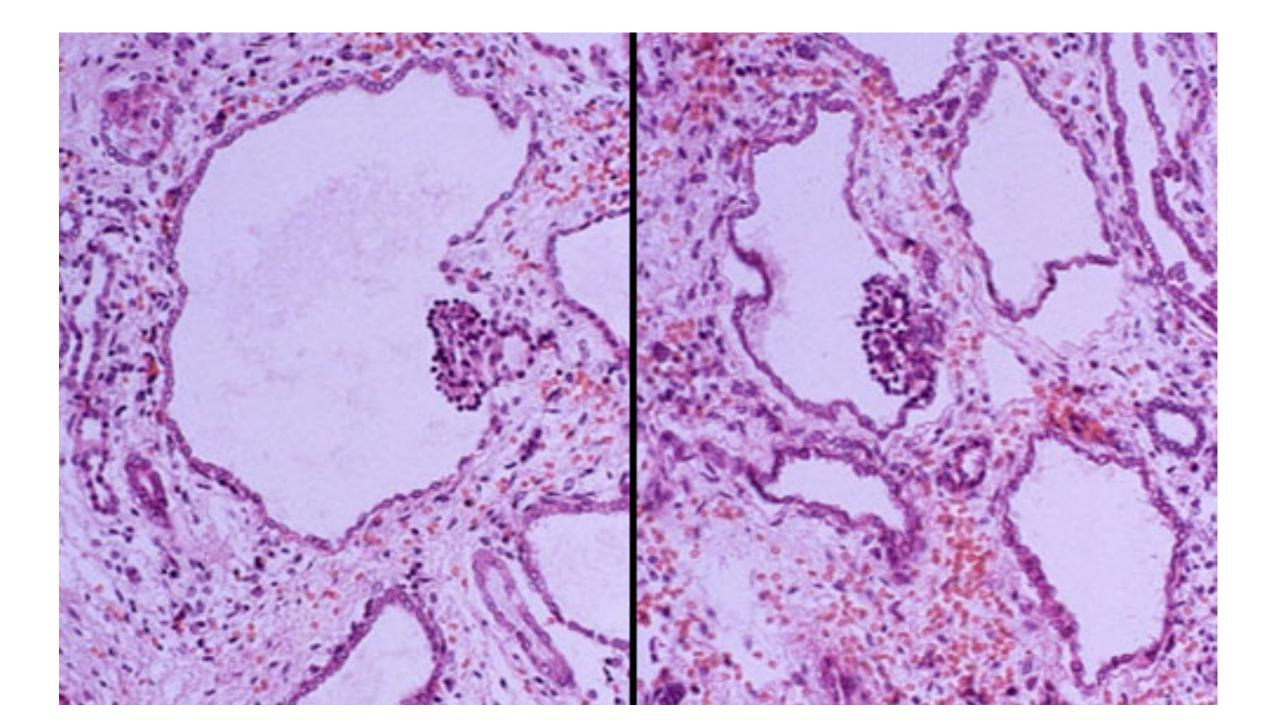

Autosomal recessive polycystic kidney disease

.Usually presenting with bilateral renal cystic disease at birth

.per 20,000 live births 1

Patients present prior to or at birth with frequent complications due to limited • urine output including oligohydramnios, Potter sequence, joint deformities and .pulmonary hypoplasia

.Early mortality is most common, usually due to pulmonary complications •

Perinatal mortality 30 - 50%; 5 year survival is 80 - 95% if survive first month of • .life

In surviving cases with pulmonary hypoplasia, kidneys must be removed to • .allow for growth of lungs

Pulmonary hypoplasia

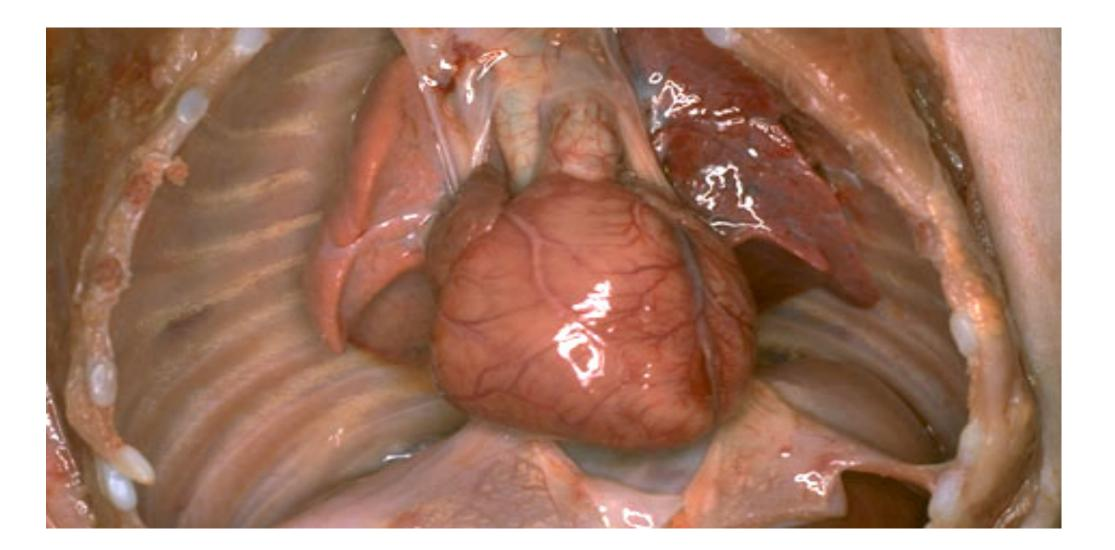

Usually no cysts other than kidney and liver but liver is always affected • (every portal triad, every case) with herring duct cysts (ductal plate .malformation) and congenital hepatic fibrosis

Patients later develop hypertension, renal insufficiency, portal .hypertension with splenomegaly or cholangitis

May also include older patients presenting with hepatosplenomegaly, • .hypersplenism, variceal bleeding and cholangitis

Gross description

.Markedly enlarged kidneys with smooth surface .Small cysts in cortex and medulla (collecting ducts) .Dilated channels are perpendicular to cortical surface

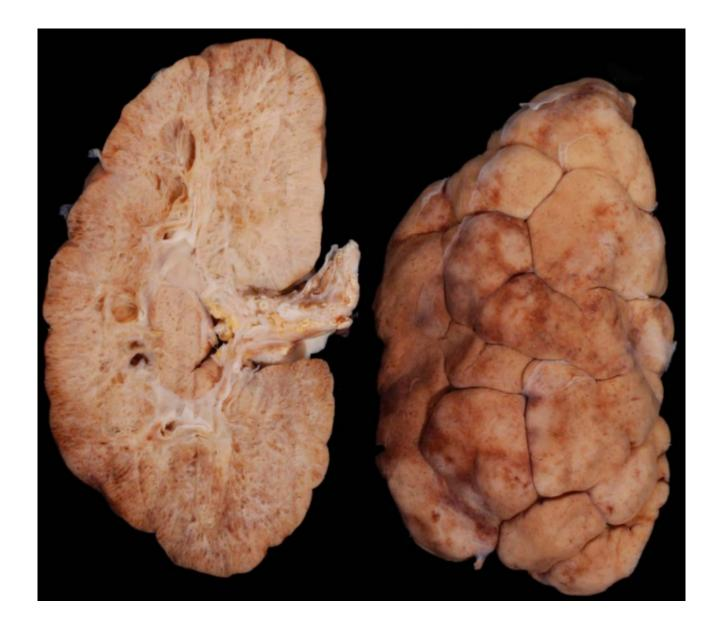

Microscopic (histologic) description

Radially arranged, elongated cysts that form as dilations of all .collecting tubules with fluid accumulation

.Cysts lined by cuboidal or flattened cells from collecting tubules Normal nephrons without cystic change / interstitial fibrosis are .present in between the cysts

.The liver shows portal fibrosis with complex bile ductular profiles •

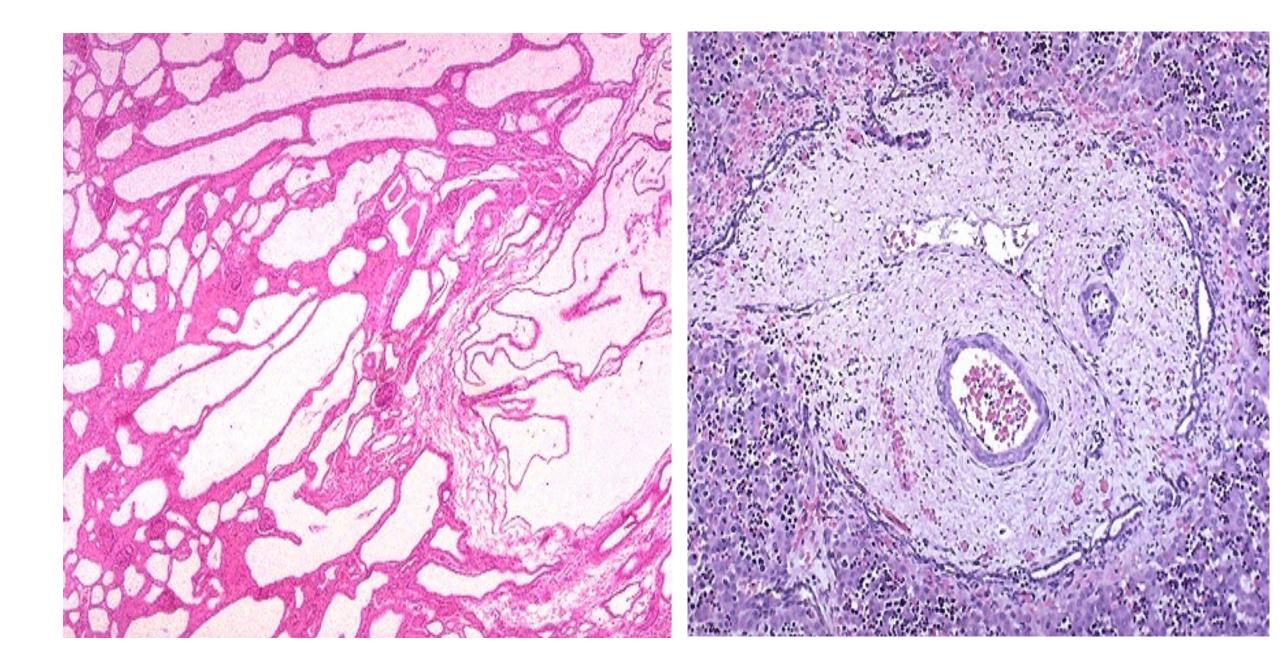

Molecular / cytogenetics description

Mutations in PKHD1 gene (Polycystic Kidney and Hepatic Disease 1, produces fibrocystin / polyductin) at 6p12, expressed in kidney, .pancreas and liver

Acquired cystic kidney disease

Three or more cysts per kidney in patients on longstanding hemo- or peritoneal dialysis for end stage renal disease (unrelated to underlying renal .pathology)

Occurs in 10% - 20% of patients within the first three years of dialysis, 50%
.within the first five years and 90% after ten years

.Also occurs in patients with long term uremia prior to dialysis

.Males > females during first ten years of dialysis

.Not restricted to adults; occurs in children and young adults on dialysis •

.Increased (7 – 50x) risk of renal cell carcinoma (7% at 10 years), but death is rare

Gross description

Moderately enlarged kidneys (usually < 800 g) with cortical and .medullary cysts containing clear fluid .replacement of kidney with cysts 40% <

Microscopic (histologic) description

Cysts lined by flattened or cuboidal epithelium that may show focal • .pseudo-papillae with nuclear enlargement and loss of polarity

.Cysts may contain oxalate crystals

Surrounding parenchyma shows global glomerulosclerosis, interstitial • .fibrosis and tubular atrophy

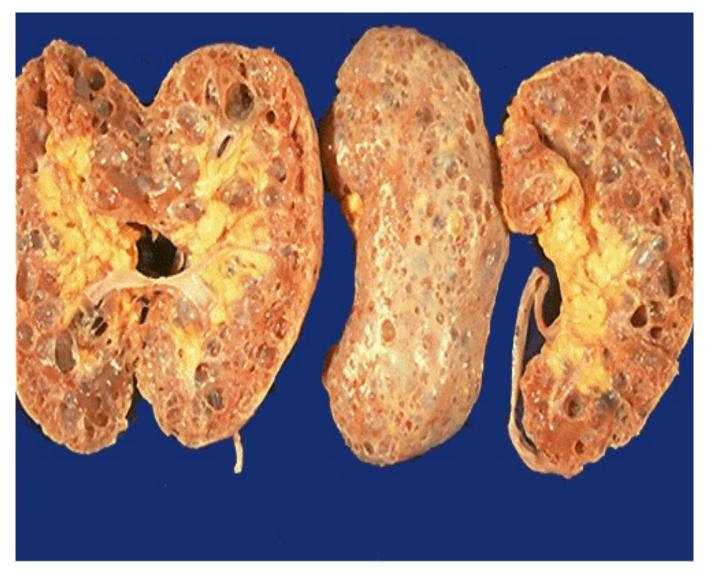

These adult kidneys are about normal in size but have a few scattered **small cysts**, none of which is over 2 cm in size. This is cystic change associated with chronic renal dialysis.

Medullary sponge kidney

Sporadic cystic disease characterized by bilateral cystic dilations of
medullary collecting ducts; normal cortex

Epidemiology

.per 5000 births; no gender preference; not familial 1

Associated with hemihypertrophy of body (25% of cases), Marfan's, .Caroli's and Ehlers-Danlos syndrome

- .Usually presents in adulthood
- .Patients are usually asymptomatic with normal renal function
- Calcifications on X-ray, stones, hematuria and infection at age 30+ .years
- .Does not progress to end stage renal disease
- .Diagnosed with intravenous pyelography

Gross description

Normal sized kidneys with multiple, small cysts in medullary pyramids
and papillae, giving medulla a sponge-like appearance
Most often bilateral

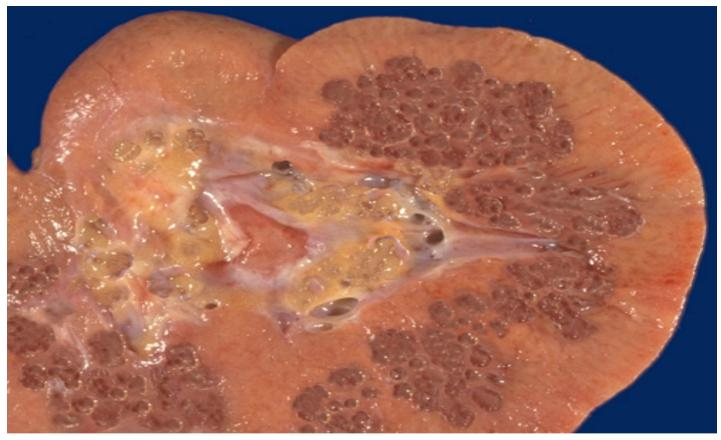

Note the **0.1 to 0.5 cm cysts** involving the inner medullary and papillary regions in this kidney. Note that the cortex appears normal. This is medullary sponge kidney (MSK), which is congenital, but most often occurs sporadically without a defined inheritance pattern. It is often bilateral, but incidental and found only on radiologic imaging studies, with an incidence of 0.5 to 1% in adults. MSK may become symptomatic in young adults, with onset of recurrent hematuria and/or urinary tract infection as a consequence of formation of calculi, which develop in 60% of cases. Renal failure is unlikely to occur, but may result from severe pyelonephritis.

Microscopic (histologic) description

- .Medullary cysts lined by cuboidal epithelium or urothelium
- .May have concretions adherent to cyst wall
- Often severe inflammation and scarring in interstitium, with tubular .atrophy near papillary tips

Management

.Cranberry juice to maintain urinary acidity .Nephrectomy is NOT recommended

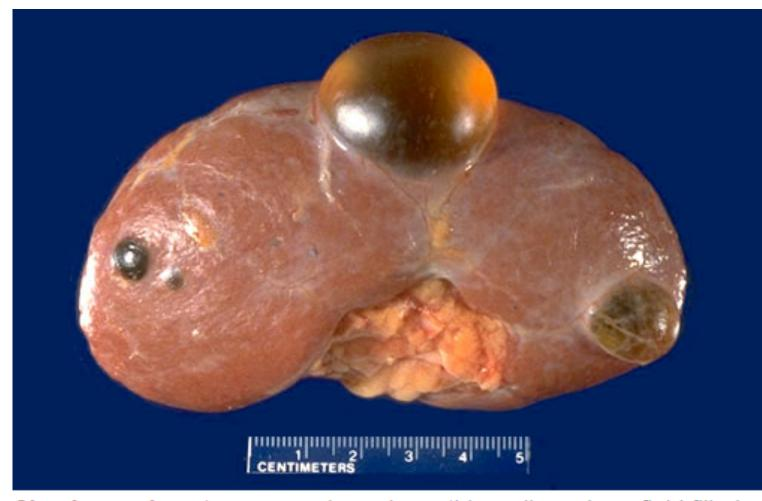

Simple renal cysts, as seen here, have thin walls and are fluid filled. They can be multiple, but they are never as numerous as with polycystic change, and they do not predispose to chronic renal failure or to neoplasia. Such simple cysts become more common as persons become older.

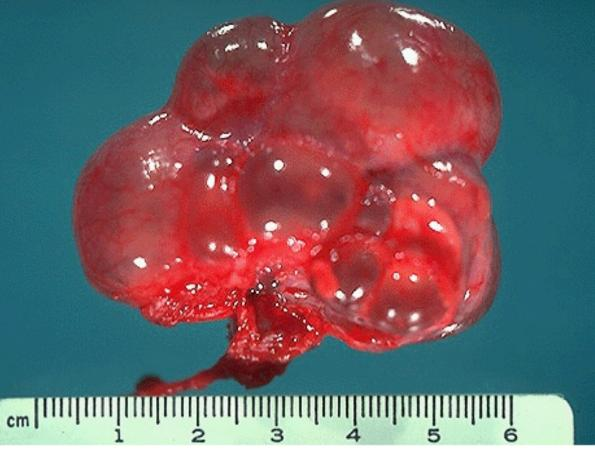

This is a multicystic dysplastic kidney. This condition must be distinguished from ARPKD because it occurs only sporadically and not with a defined inheritance pattern, though it is more common than ARPKD. The cysts of multicystic renal dysplasia are larger and more variably sized than those of ARPKD. Often, multicystic renal dysplasia is unilateral. If bilateral, it is often asymmetric. If bilateral, oligohydramnios and its complications can ensue, just as with ARPKD.

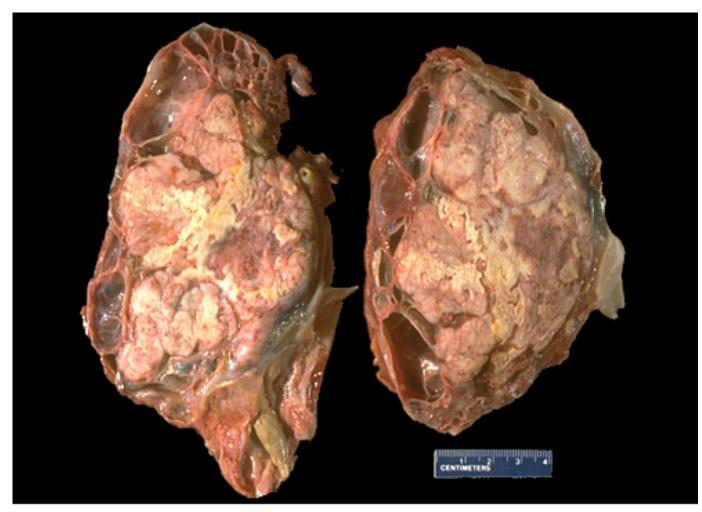

Cystic change resulting from long-term renal dialysis may rarely give rise to renal cell carcinoma. A large irregular tan variegated **mass** is seen here on sectioning of a kidney that has large **cysts** arranged around the mass.