UGT Module Lab 2 2023-2024

Mathhar Ahmad Abu Morad M.A.Sc.

Department of Microbiology and Pathology

Faculty of Medicine

Mu'tah University

Chlamydia

- 1. Staining
- 2. Culture
- 3. Non-culture tests
 - ➤ Nucleic Acid Amplification Tests (NAATs)
 - ➤ Non-Nucleic Acid Amplification Tests (Non-NAATs)

1- Staining

- > Interpretation of results
 - -Positive leukocyte estrase indicative of urethritis
 - -Four or more PMNs per 1000X field with no gram negative diplococci indicates NGU

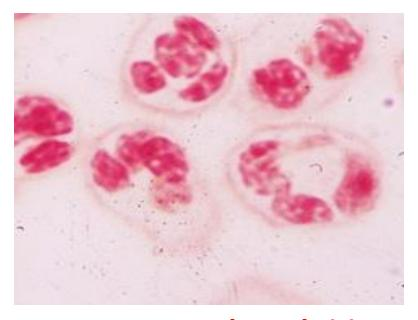

Non-gonococcal urethritis

Staining methods

- Gram-negative but Gram stain is not used for identification.
- Giemsa stain is often used. EB is purple while RB is blue.

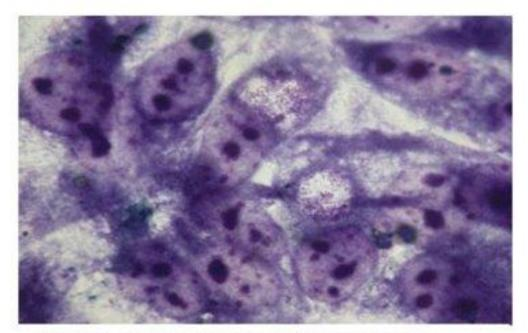

To be seen each cell are two inclusions with elementary bodies. (Giemsa stain)

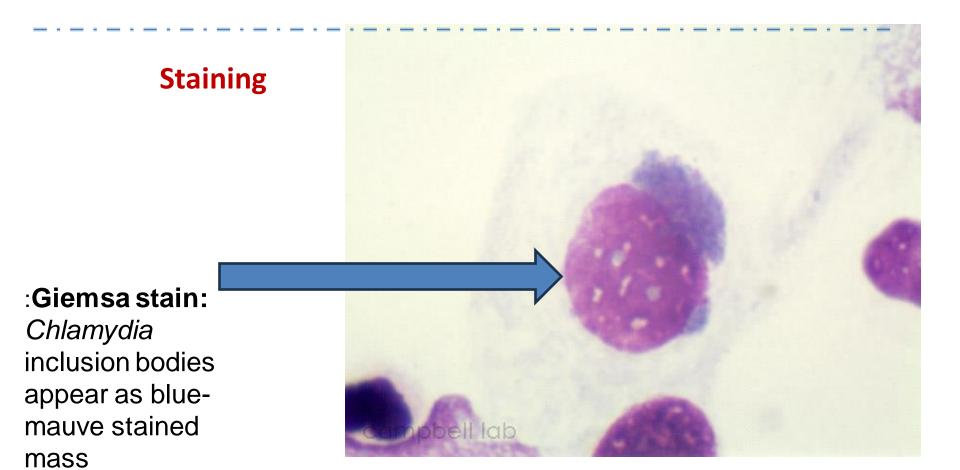

2- Culture

- Variable sensitivity (50%-80%) & High specificity
- Not suitable for widespread screening
- The McCoy cell line originally derived from human synovial fluid in 1955, has been later found useful for cultivation of Chlamydia trachomatis.

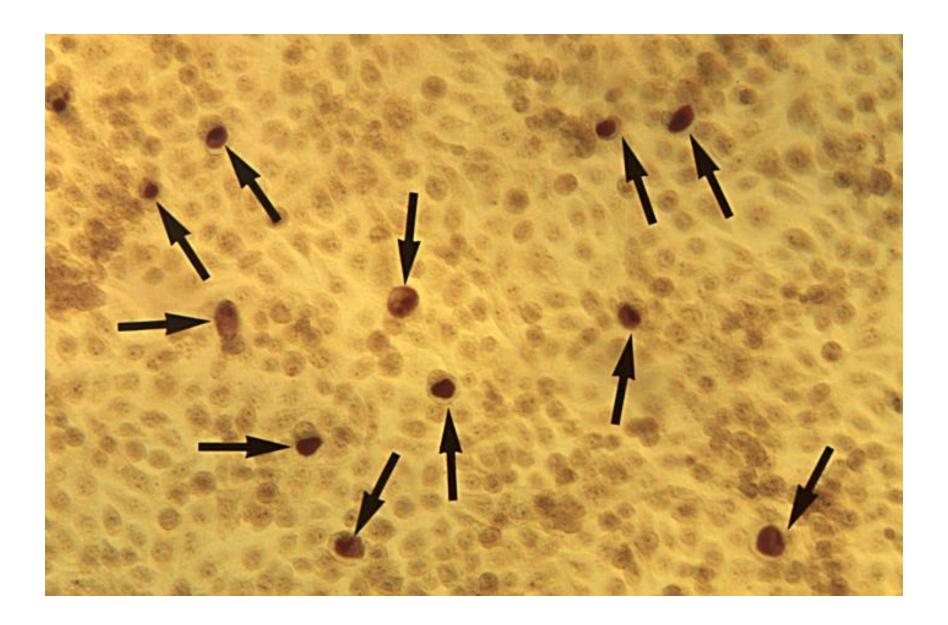

New Tests: Nucleic Acid Amplification Tests (NAATs)

- Most sensitive chlamydia tests: amplify nucleic acid sequences specific to C. trachomatis
- Do not require viable organisms
- Either swab (vaginal, endocervical, urethral) or urine specimens are FDA-cleared for use
- Can detect GC and CT in single specimen
- Now widely available

Non-NAATs

Direct fluorescent antibody (DFA)

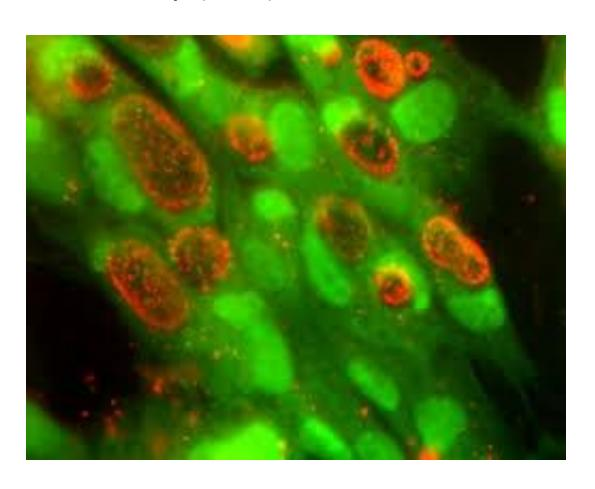

Non-NAATs

Enzyme immunoassay (EIA)

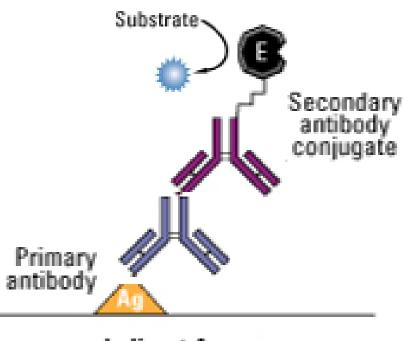

Indirect Assay

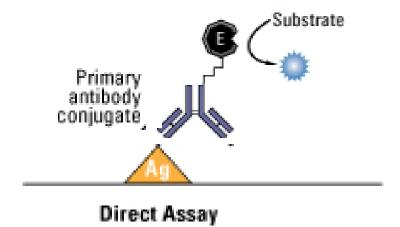

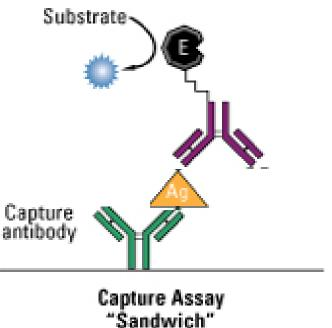

Gonorrhea

Microscopic features:

Neisseria gonorrhoeae is a Gram-negative cocci, 0.6 to 1.0 µm in diameter, usually seen in pairs with adjacent flattened sides.

The organism is frequently found as **intracellular** coffee bean-shaped **diplococci** in **polymorphonuclear leukocytes** of the gonorrhea pustular exudate.

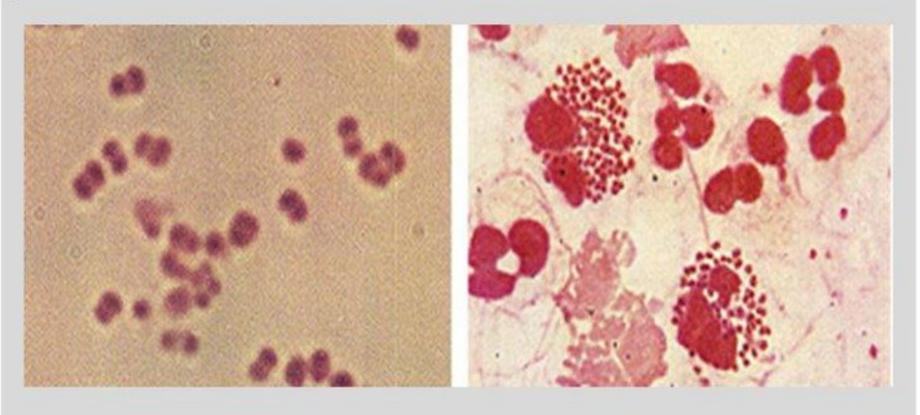

1- Staining

- ➤ 40-96 % of Nongonococcal Urethritis (NGU) are due to *C. trachomatis*
- > Other 10-20% caused by *Uroplasma urealyticum* and *T. vaginalis*
- > Interpretation of results
 - -Positive leukocyte estrase indicative of urethritis.
 - -PMNs per 1000X field with gram negative diplococci indicates gonococcal infection

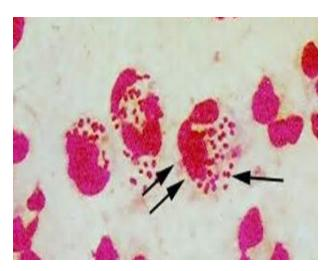

Gonorrheal urethritis

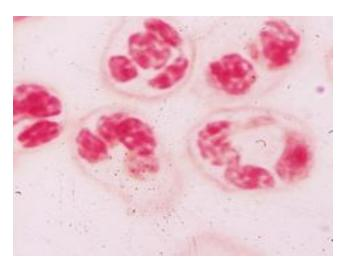

non-gonococcal urethritis

2. Culture

In men

the best specimen is urethral exudates or urethral scrapings (obtained with a loop or special swab).

In women

- Cervical, urethral, or vaginal swabs
- Swabs may be streaked directly onto culture medium or transmitted to the laboratory in a suitable transport medium if the delay is not more than 4 hours.
- The most common medium is Martin-Lewis agar, an enriched selective chocolate agar.

Oxidase test positive

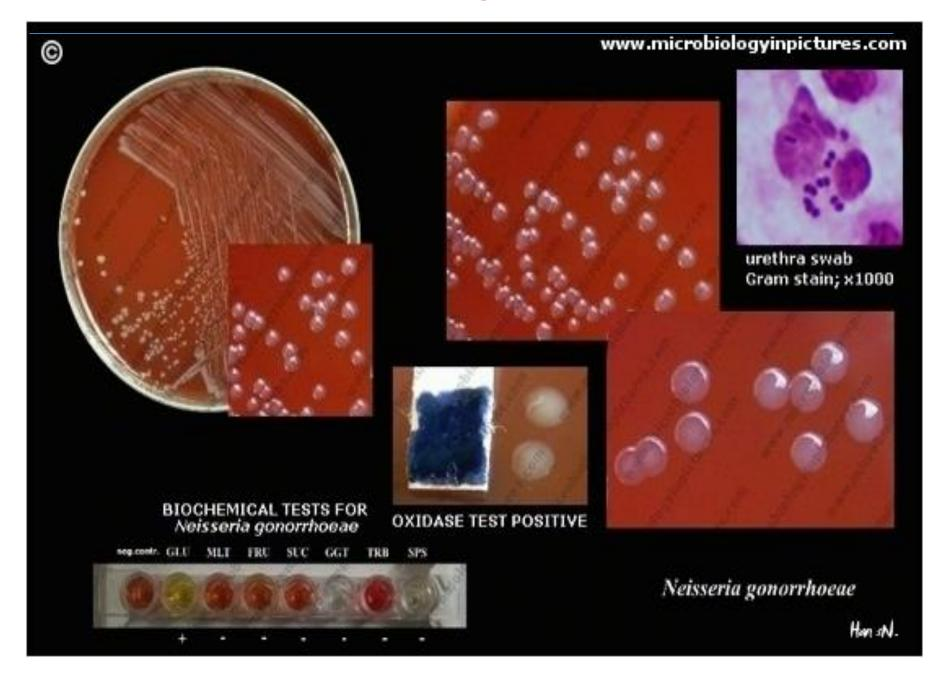

3. Direct detection

DNA amplification methods that detecting gonococci in clinical specimens without culture

Patients

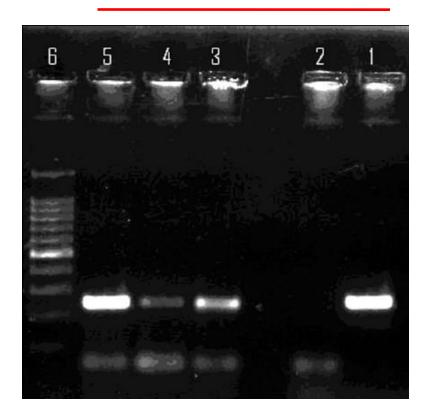

Syphilis

Syphilis

Methods of laboratory diagnosis of syphilis:

Treponemal tests (Direct detection of spirochetes):

 Darkfield microscopy - Specimen obtained from lesion is evaluated using darkfield microscopy for characteristic corkscrew

morphology.

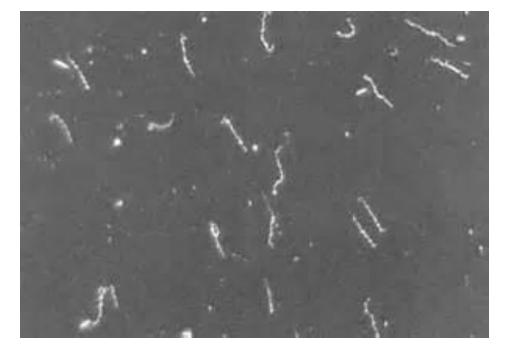

Specific fluorescent Antibody Testing: direct or indirect methods

Results of direct fluorescence tests

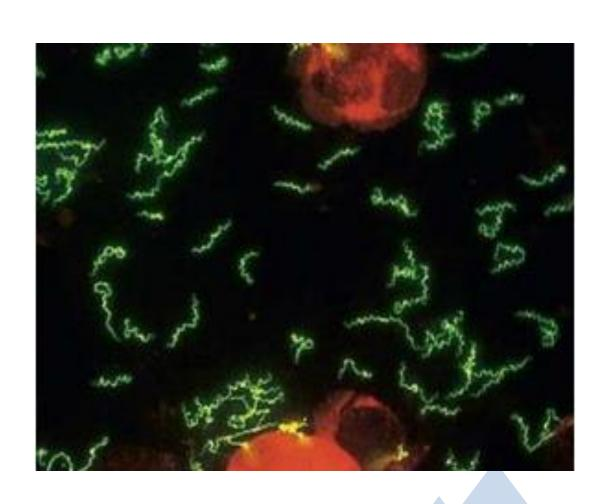

Syphilis

Methods of laboratory diagnosis of syphilis:

2. Nontreponemal tests Indirect detection of spirochetes:

- A. Venereal Disease Research Laboratory (VDRL)
- B. Rapid plasma reagin (RPR)

Principle

Treponemal infection

Desrruction of cells

Release of lipid materials from the damaged host cells called lipoidal material cells as well as lipoprotein-like materials released from the treponemes

Production of antibody against this lipoidal materials

VDRL and RPR

↓

This antibody called reagin Ab

 \downarrow

In VDRL: The basis of the test is that the reagin antibody produced by a patient with syphilis reacts with a lipoid reagent extracted from the ox heart (cardiolipin antigen).

The agglutination is seen under microscope.



In the RPR test: the same as VDRL, but in that test, the antibody is bounded to several other molecules, including a carbon particle to allow visualization of the reaction without the need of a microscope.

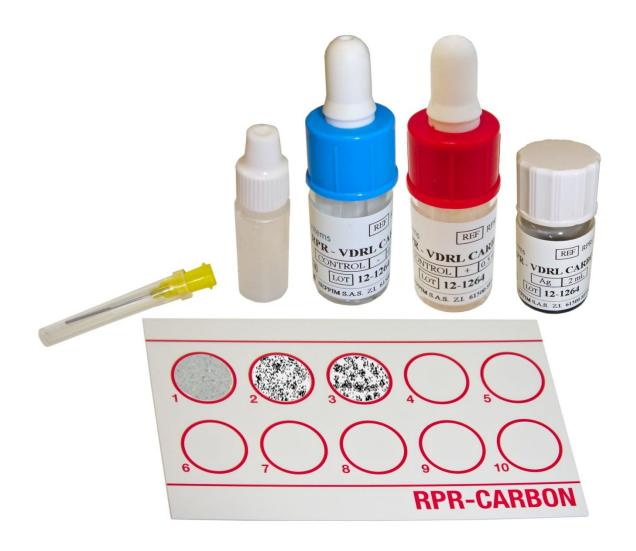



Syphilis stages and possible test results

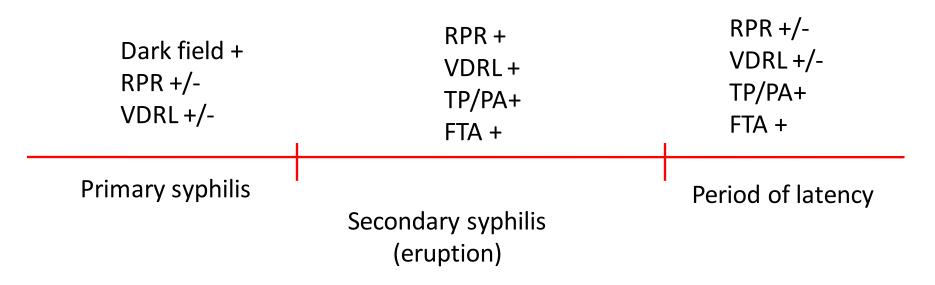

fluorescent treponemal antibody-absorbed (FTA-ABS)

T pallidum particle agglutination (TP-PA)