Hemodynamic Disorders, Thromboembolism, and Shock

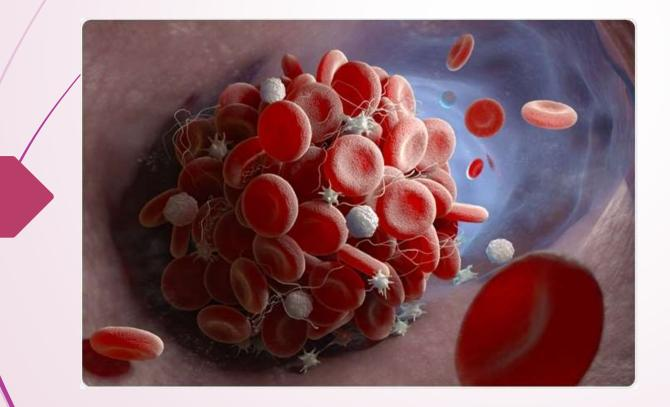

Eman Krieshan ,M.D. 10-11-2024.

Composition of blood

- 1. plasma protein (Fluid and electrolyte).
- 2. RBC.
- 3. Clotting pathway.

So any disturbances in these processes lead to pathological conditions: e.g

- 1. Defect in Fluid and electrolyte balance(EDEMA)
- 2. Damage to blood vessels or defective clot formation (HEMORRHAGE)
- 3. Disturbance in clotting pathway led to either :
- Hemorrhage.
- thromboembolism

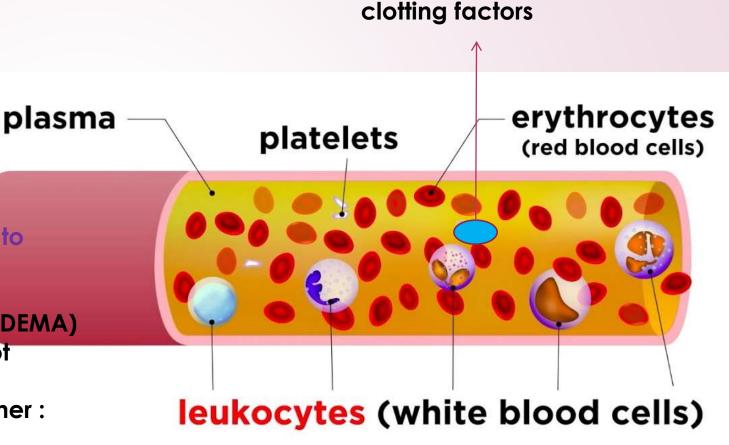

So clinically we have:

- <u>1. fluid and electrolytes disturbance :</u>
- increased volume : HYPEREMIA AND CONGESTION
- abnormal distribution : EDEMA
- Decreased volume:
- * INFARCTION.
- */Shock
- <u>2. Inadequate hemostasis :</u>
- HEMORRHAGE
- THROMBOSIS and EMBOLISM
- <u>3. disturbance in RBC:</u>
- extravasation from vessels: HEMORRHAGE.

1. HYPEREMIA AND CONGESTION

- Hyperemia and congestion both refer to an increase in blood volume within a tissue.
- Hyperemia is an <u>active process</u> resulting from arteriolar dilation and increased blood inflow, as occurs at sites of inflammation or in exercising skeletal muscle.

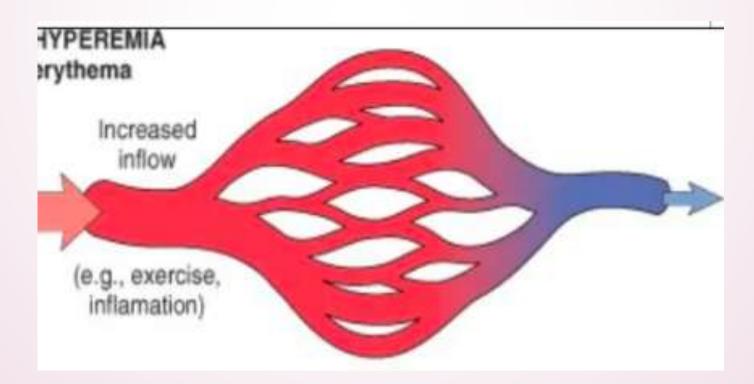

- Congestion is a passive process resulting from impaired outflow of venous blood from a tissue.
- It can occur systemically, as in cardiac failure, or locally as a consequence of an isolated venous obstruction.

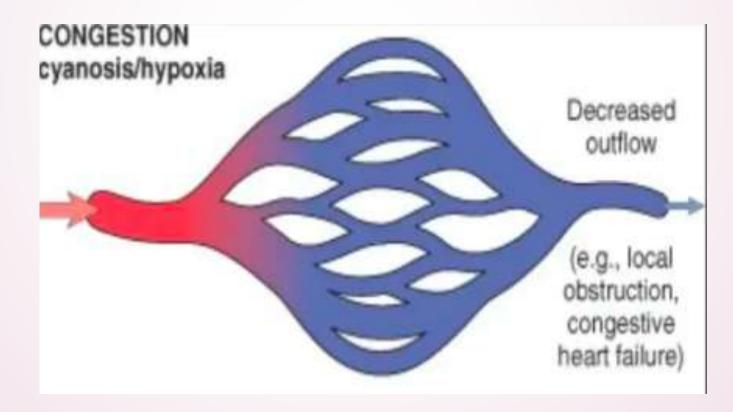



Hyperemic tissues are <u>redder</u> than normal because of engorgement with <u>oxygenated</u> blood

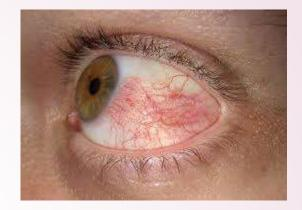

Congested tissues have an abnormal <u>blue-red</u> <u>color (cyanosis)</u> that stems from the accumulation of <u>deoxygenated</u> hemoglobin in the affected area.

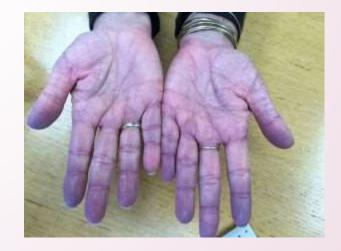

I.LUNG CONGESTION.

Cut surfaces of hyperemic or congested tissues feel wet and typically ooze blood

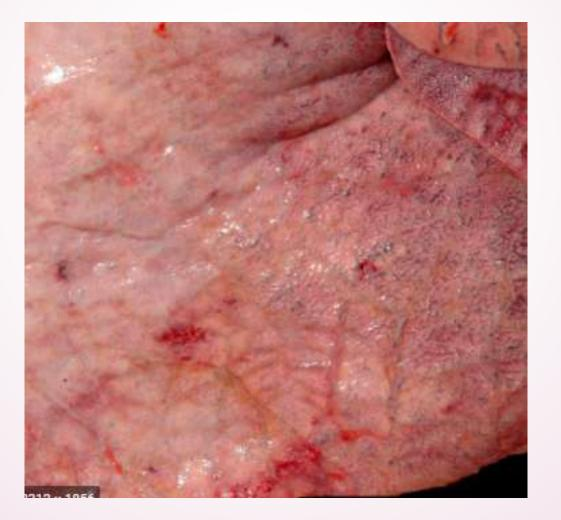

Microscopic examination:

acute pulmonary congestion is marked by blood-engorged alveolar capillaries and variable degrees of alveolar septal edema and intraalveolar hemorrhage.

<u>chronic pulmonary congestion</u>, the septa become thickened and fibrotic, and the alveolar spaces contain numerous macrophages laden with hemosiderin ("heart failure cells") derived from phagocytosed red cells.

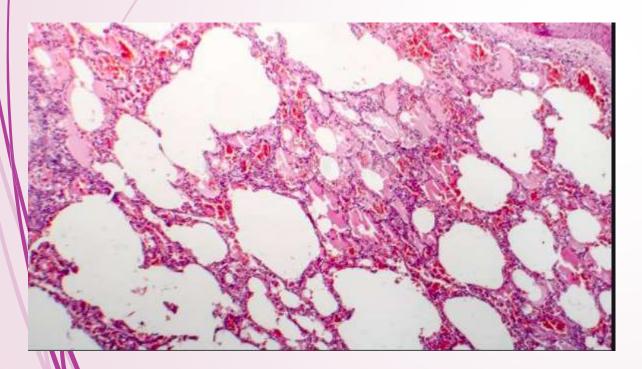

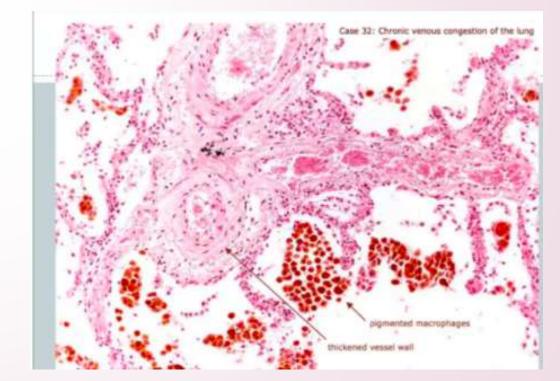

II.HEPATIC CONGESTION.

central areas are red and slightly depressed compared with the surrounding tan viable parenchyma, creating "nutmeg liver"

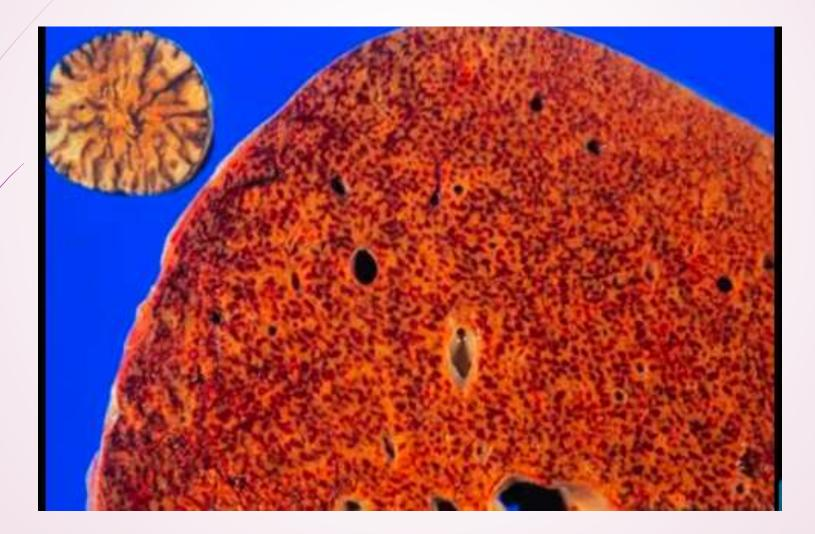

centrally located hepatocytes are prone to necrosis more than the periportal hepatocytes which is better oxygenated because of their proximity to hepatic arterioles

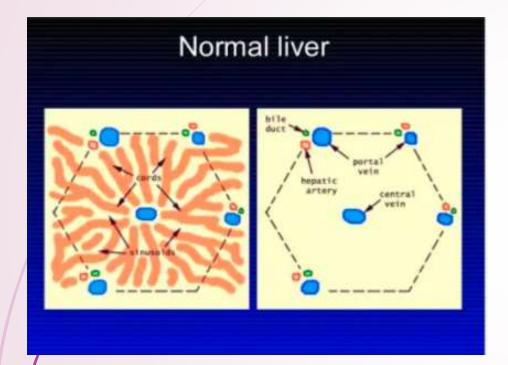

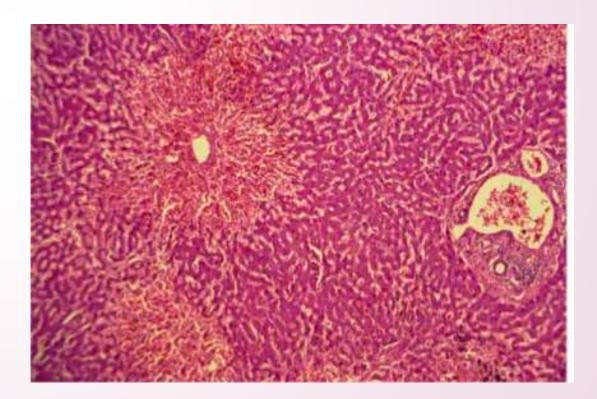

Microscopic findings include :

centrilobular hepatocyte necrosis. Hemorrhage. hemosiderin-laden macrophages

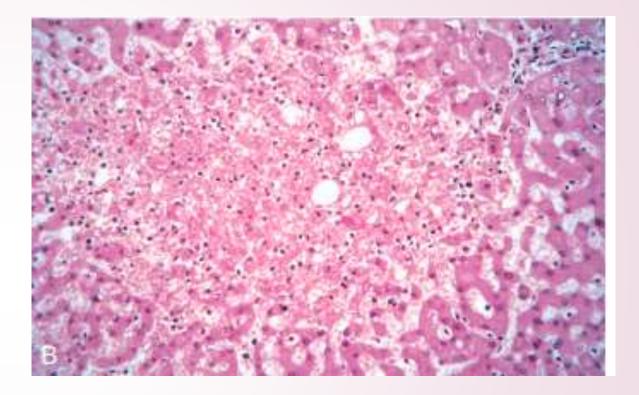

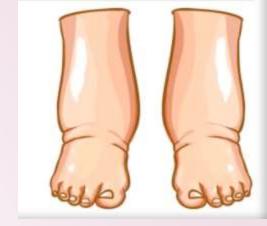



- Is an accumulation of interstitial fluid within <u>tissues</u> and <u>subcutaneously</u>.
- Extravascular fluid can also collect in <u>body cavities</u> and such accumulations are often referred to collectively as effusions.
- Examples include:
- effusions in the pleural cavity (hydrothorax).
- the pericardial cavity (hydropericardium).
- the peritoneal cavity (hydroperitoneum, or ascites).
- Anasarca is severe, generalized edema marked by profound swelling of subcutaneous tissues and accumulation of fluid in body cavities.

Anasarca is a medical condition that leads to general swelling of the whole body

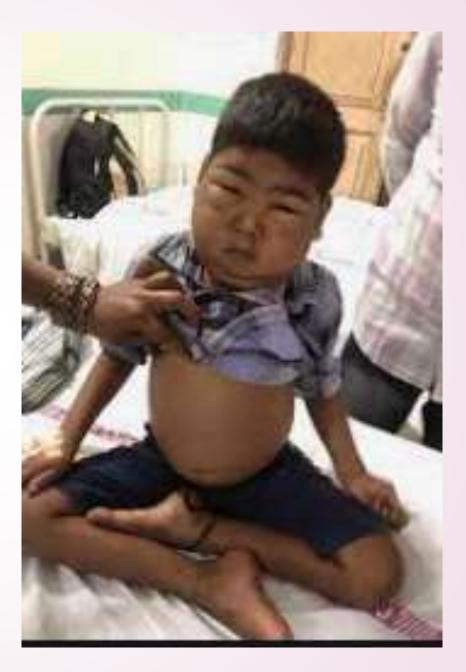

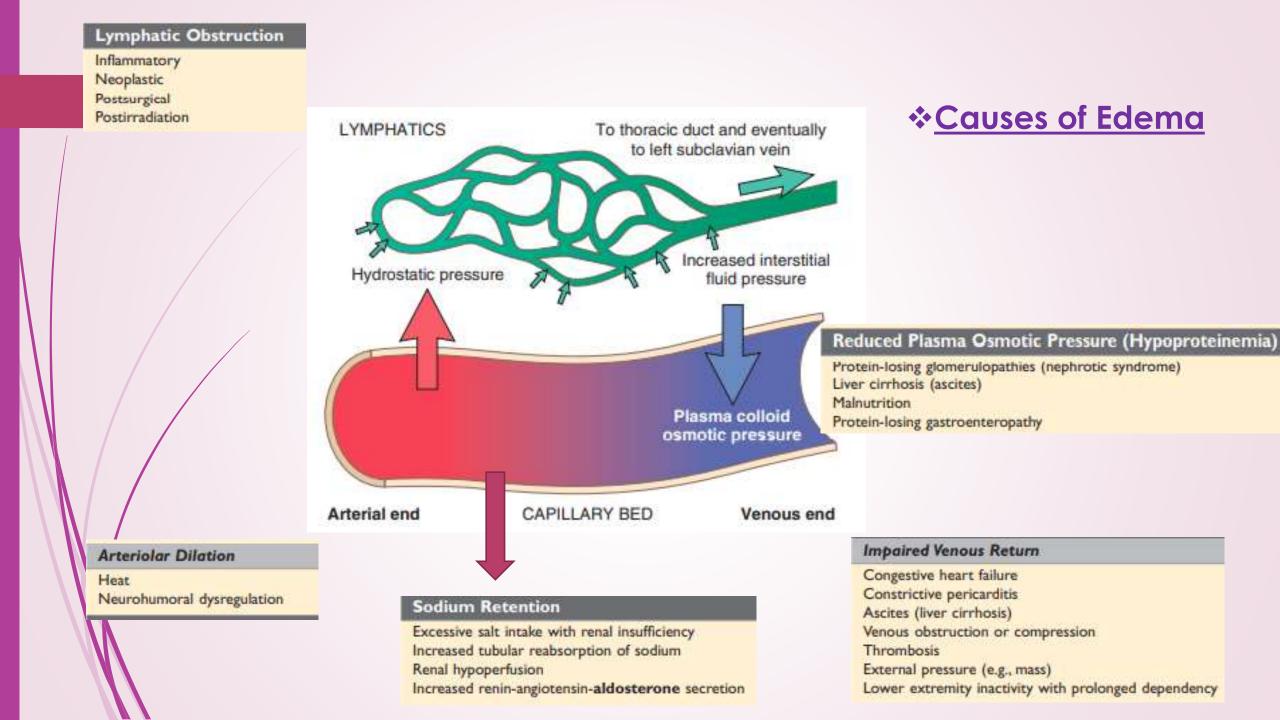

Table 4.1 Causes of Edema

Increased Hydrostatic Pressure

Impaired Venous Return

Congestive heart failure Constrictive pericarditis Ascites (liver cirrhosis) Venous obstruction or compression Thrombosis External pressure (e.g., mass) Lower extremity inactivity with prolonged dependency

Arteriolar Dilation

Heat Neurohumoral dysregulation

Reduced Plasma Osmotic Pressure (Hypoproteinemia)

Protein-losing glomerulopathies (nephrotic syndrome) Liver cirrhosis (ascites) Malnutrition Protein-losing gastroenteropathy

Lymphatic Obstruction

Inflammatory Neoplastic Postsurgical Postirradiation

Sodium Retention

Excessive salt intake with renal insufficiency Increased tubular reabsorption of sodium Renal hypoperfusion Increased renin-angiotensin-aldosterone secretion

Inflammation

Acute inflammation Chronic inflammation Angiogenesis

Mechanisms of edema

<u>1. Increased Hydrostatic Pressure:</u>

- Increases in hydrostatic pressure are mainly caused by disorders that impair venous return, either :
- Localized: e.g deep venous thrombosis.
 - Generalized increases in venous pressure: e.g congestive heart failure.

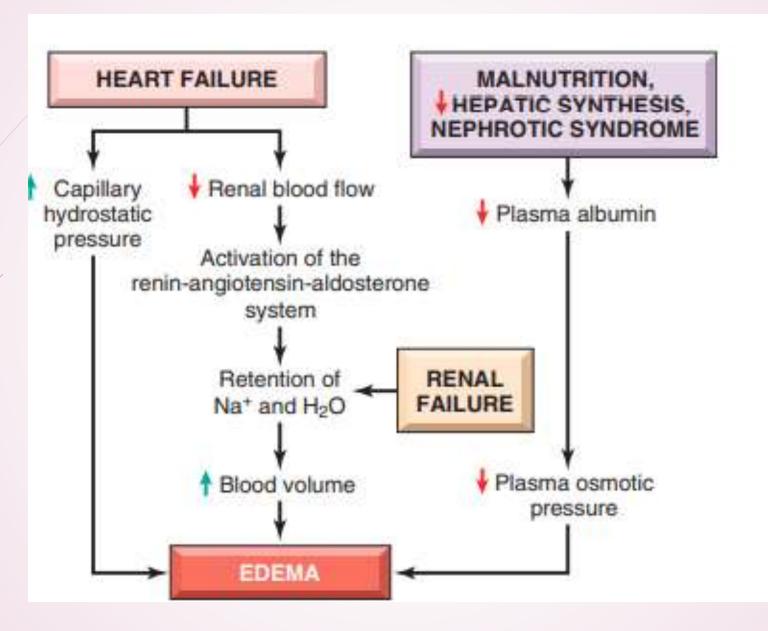

2. Reduced Plasma Osmotic Pressure

- Reduction of plasma albumin concentrations leads to decreased colloid osmotic pressure of the blood and loss of fluid from the circulation.
 - albumin accounts for almost half of the total plasma protein.
- common causes of reduced plasma osmotic pressure:
- Iost from the circulation: e.g Nephrotic syndrome
- synthesis of inadequate amounts: e.g severe liver disease (e.g., cirrhosis) and protein malnutrition.

3. Lymphatic Obstruction

- Edema may result from lymphatic obstruction that compromises resorption of fluid from interstitial space.
- results from a localized obstruction caused by an inflammatory or neoplastic condition.

Infiltration and obstruction of superficial lymphatics by breast cancer may cause edema of the overlying skin; the characteristic finely pitted appearance of the skin of the affected breast is called peau d'orange (orange peel).



the parasitic infection filariasis can cause massive edema of the lower extremity and external genitalia (socalled "elephantiasis.

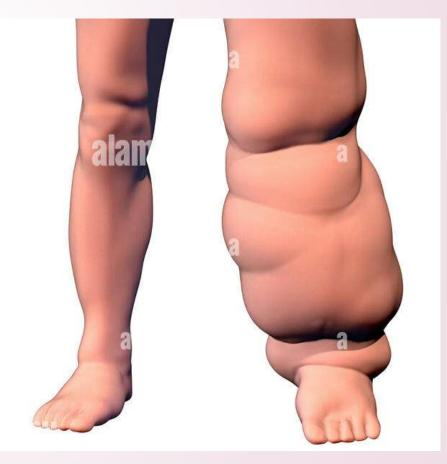

4. Sodium and Water Retention

- Excessive retention of salt lead to edema by increasing hydrostatic pressure (because of expansion of the intravascular volume) and reducing plasma osmotic pressure.
- Excessive salt and water retention are seen in a wide variety of diseases that compromise renal function, including poststreptococcal glomerulonephritis and acute renal failure.

- Subcutaneous edema :
 - can be diffuse but usually accumulates preferentially in the legs with standing and the sacrum with recumbency, a relationship termed <u>dependent edema.</u>
- Finger pressure over edematous subcutaneous tissue displaces the interstitial fluid, leaving a finger-shaped depression; this appearance is <u>called pitting edema.</u>
- <u>Under microscope</u>: skin shows clearing and separation of the extracellular matrix

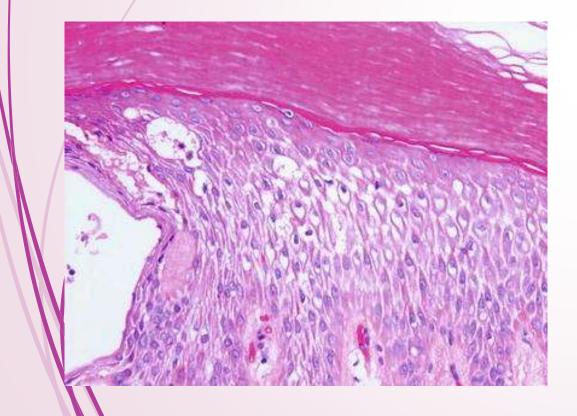

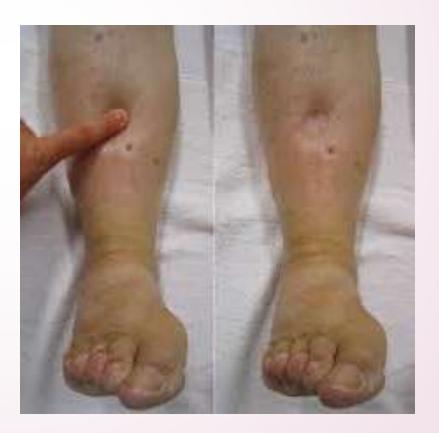

Edema is easily recognized on gross inspection;

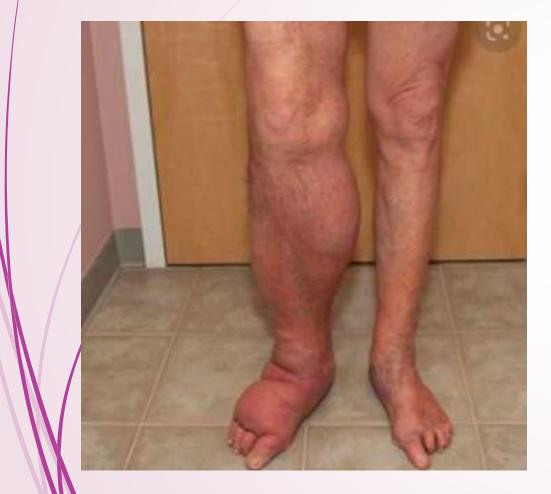

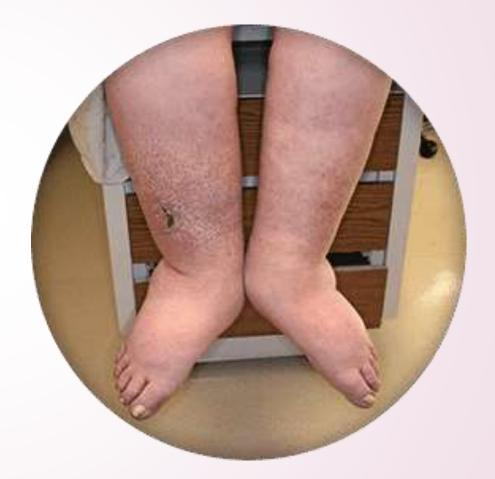

Edema resulting from renal dysfunction or nephrotic syndrome often manifests first in loose connective tissues (e.g., the eyelids, causing periorbital edema).

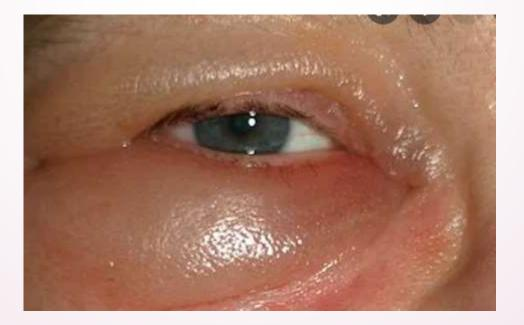

Clinical Features

Subcutaneous edema :

- is important to recognize primarily because it signals potential underlying cardiac or renal disease.
- when significant, it also can impair wound healing and the clearance of infections.
- Pulmonary edema:
- It can cause death by interfering with normal ventilatory function; besides impeding oxygen diffusion, alveolar edema fluid also creates a favorable environment for infections..

✤ Brain edema:

Is life threatening; if the swelling is severe, the brain can herniate (extrude) through the foramen magnum pressure, the brain stem vascular supply can be compressed, leading to death due to injury to the medullary centers controlling respiration and other vital functions.

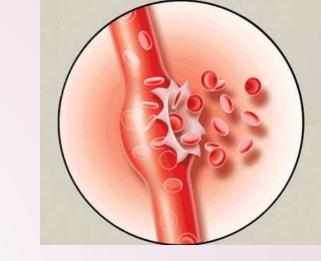

II. HEMORRHAGE

- extravasation of blood from vessels, is most often the result of damage to blood vessels or defective clot formation.
- Trauma, atherosclerosis, or inflammatory or neoplastic erosion of a vessel wall also may lead to hemorrhage,

hemorrhagic diatheses:

- Hemorrhage may be manifested by different appearances and clinical consequences.
- Hemorrhage may be external or accumulate within a tissue as a hematoma,
- May ranges in significance from trivial (e.g., a bruise) to fatal (e.g., a massive retroperitoneal hematoma resulting from rupture of a dissecting aortic aneurysm.
- Extensive hemorrhages can occasionally result in jaundice from the massive breakdown of red cells and hemoglobin.

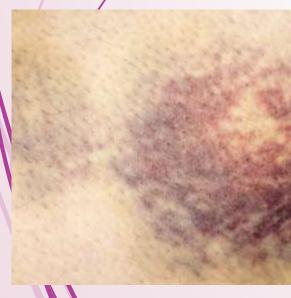

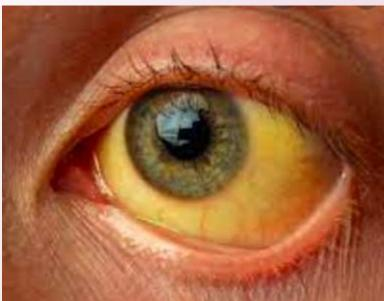

Subcutaneous bleeding my present as

<u>1. Petechiae :</u>

- are minute (1 to 2 mm in diameter) hemorrhages into skin, mucous membranes, or serosal surfaces
- Causes
- Iow platelet counts (thrombocytopenia).
- defective platelet function.
- Ioss of vascular wall support, as in vitamin C deficiency.

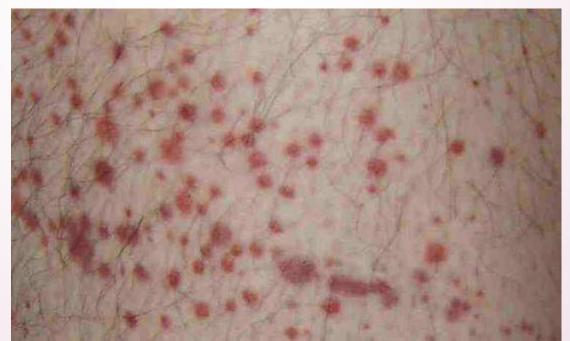

<u>2. Purpura</u>

- are slightly larger (3 to 5 mm) hemorrhages.
- Purpura can result from the same disorders that cause petechiae, as well as:
- trauma.
- vascular inflammation (vasculitis).
- increased vascular fragility.

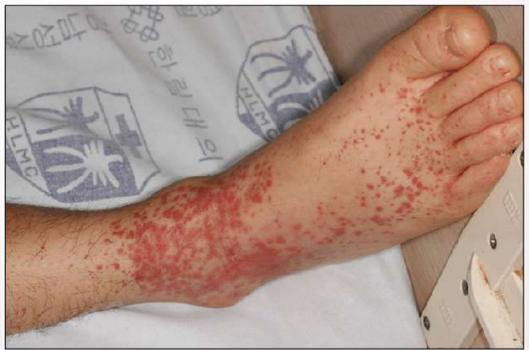

<u>3.Ecchymoses:</u>

- are larger (1 to 2 cm) subcutaneous hematomas (also called bruises).
- Extravasated red cells are phagocytosed and degraded by macrophages; the characteristic color changes of a bruise result from the enzymatic conversion of hemoglobin (red-blue color) to bilirubin (bluegreen color) and eventually hemosiderin (golden-brown)

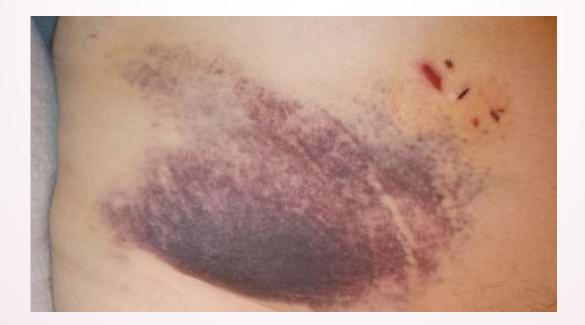

- The clinical significance of any particular hemorrhage depends on:
 - the volume of blood that is lost.
 - the rate of bleeding.

 \checkmark