**FOOT 1**

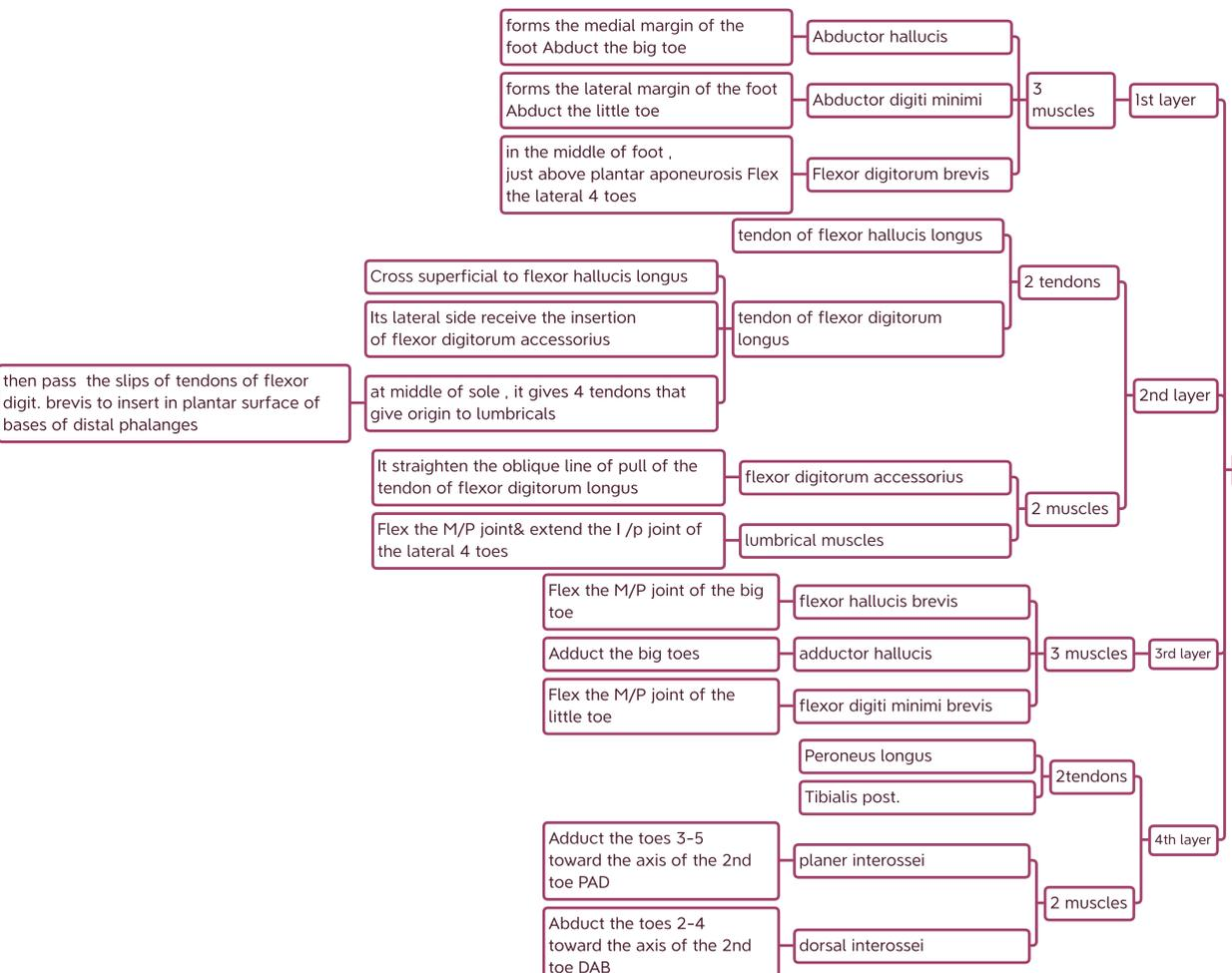

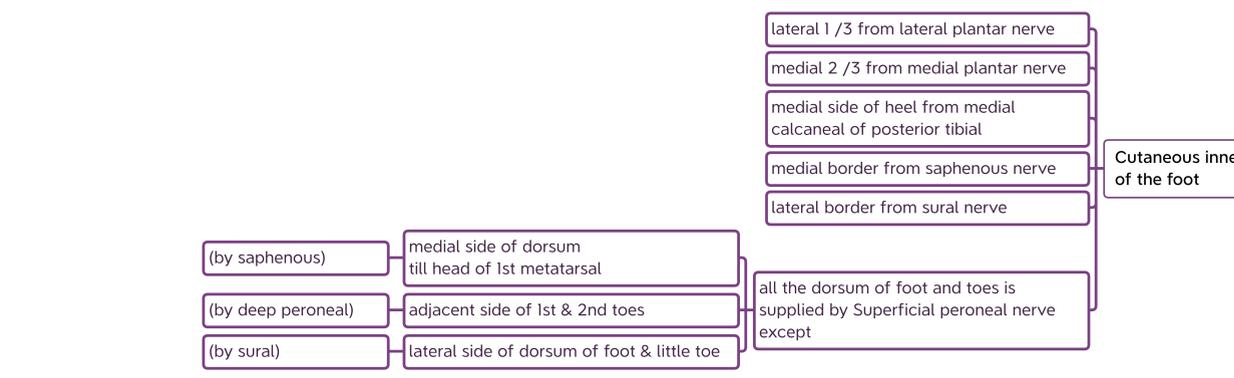

then pass the slips of tendons of flexor digit. brevis to insert in plantar surface of bases of distal phalanges

**Deep fascia of the sole**



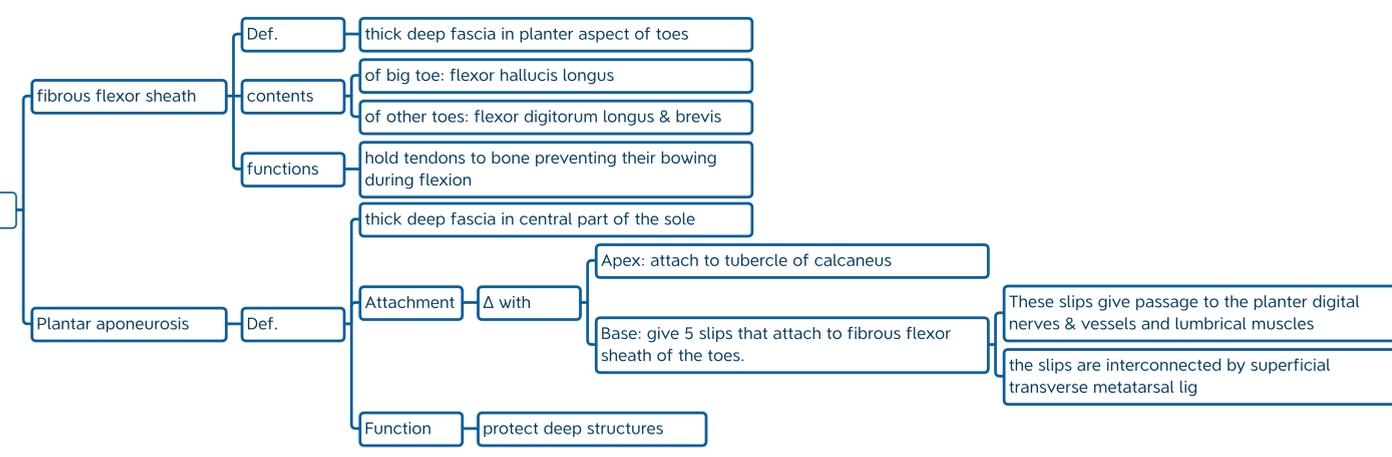

**NERVES OF THE SOLE**



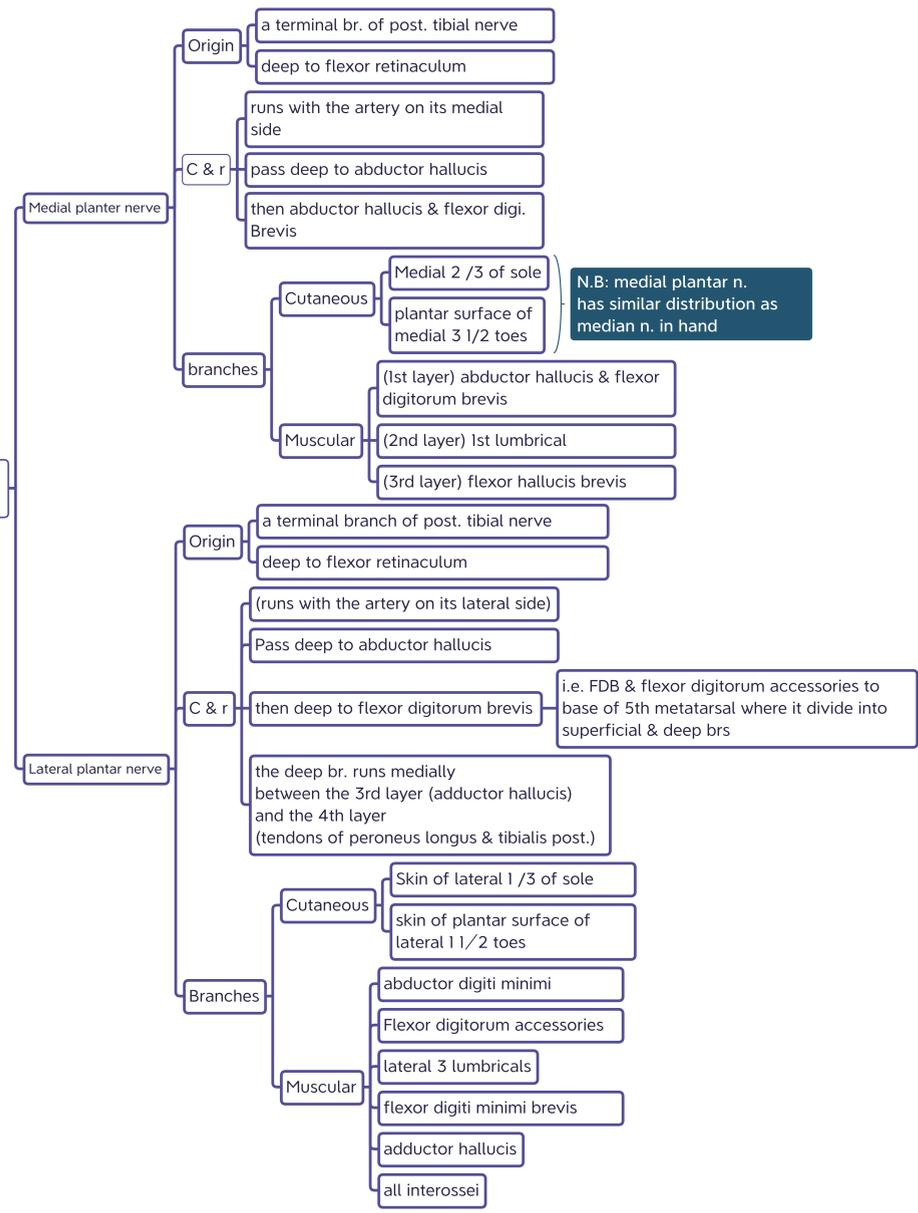

N.B: medial plantar n. has similar distribution as median n. in hand