# Greater Omentum and Abdominal Viscera







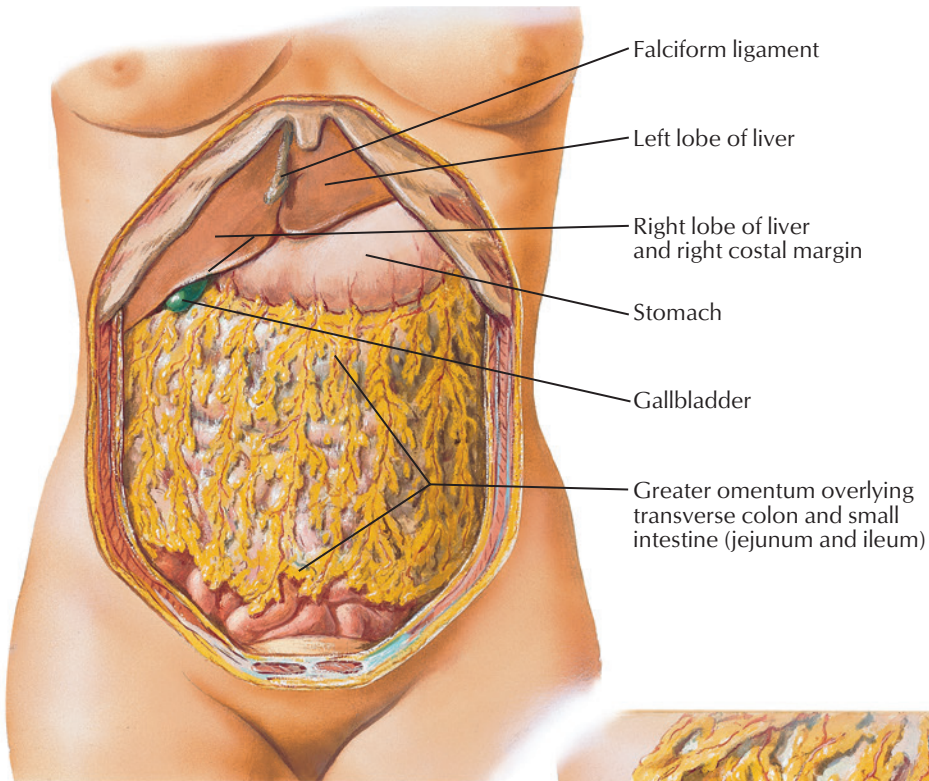

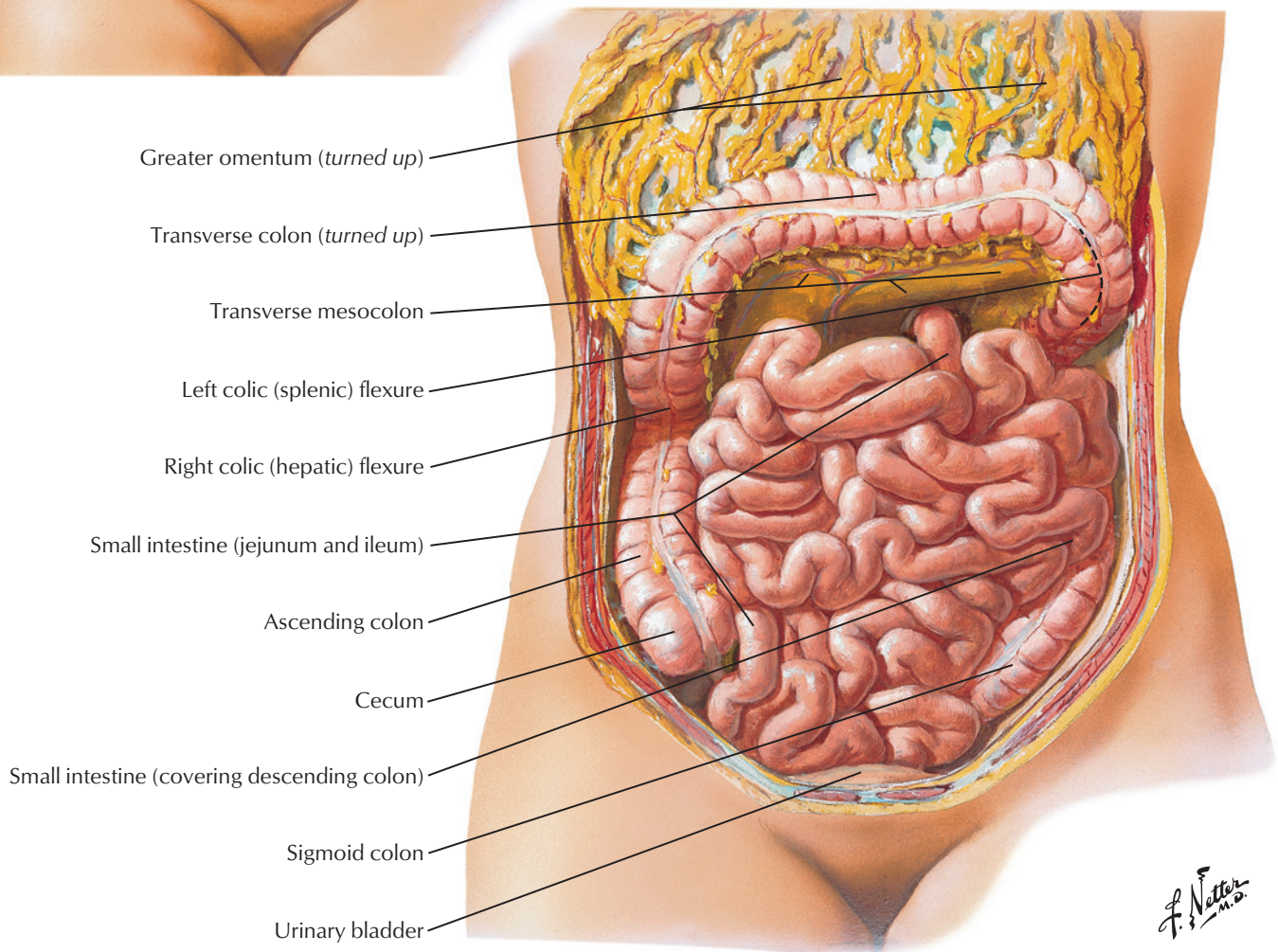

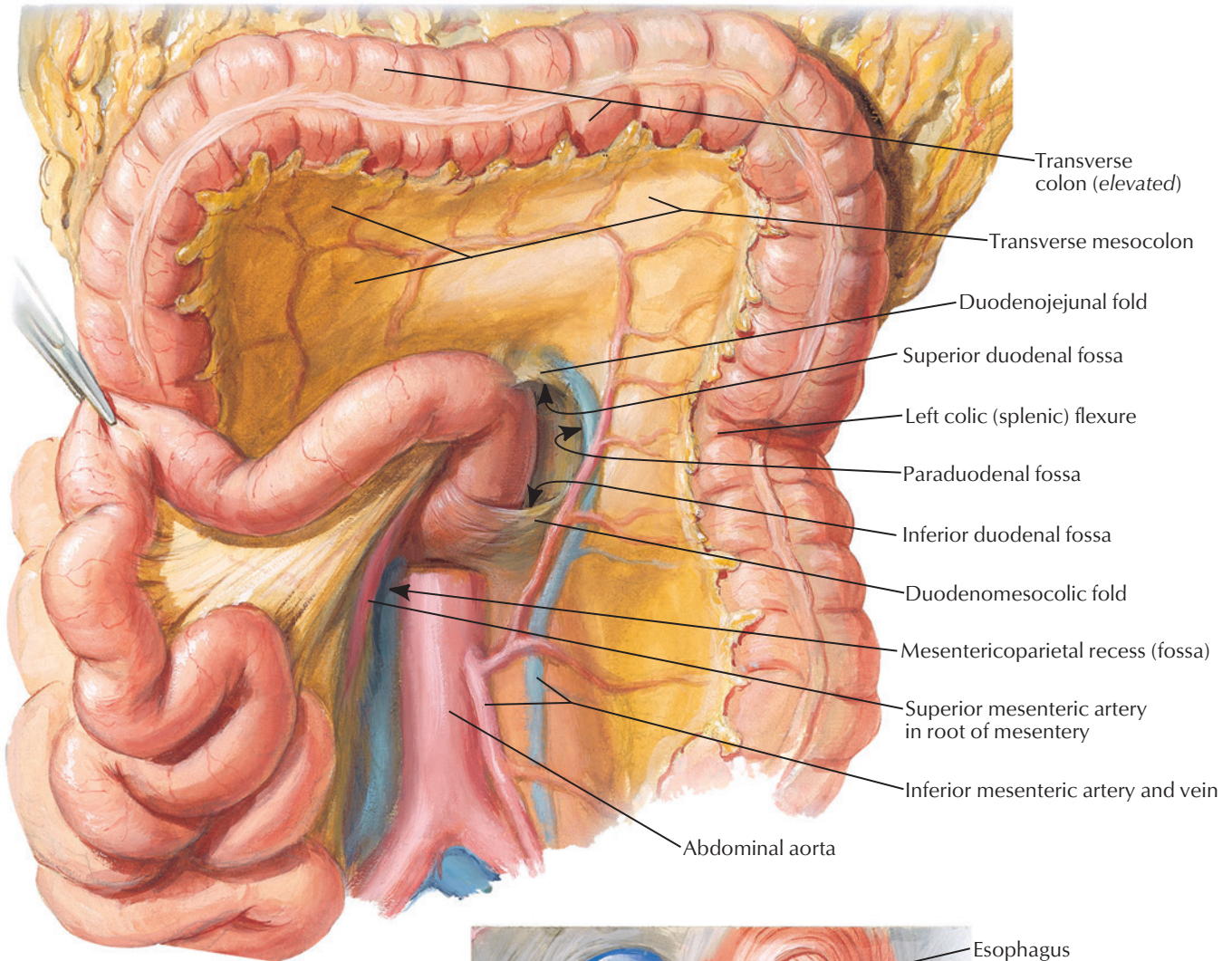

**Exposure of suspensory muscle of duodenum (ligament of Treitz)**

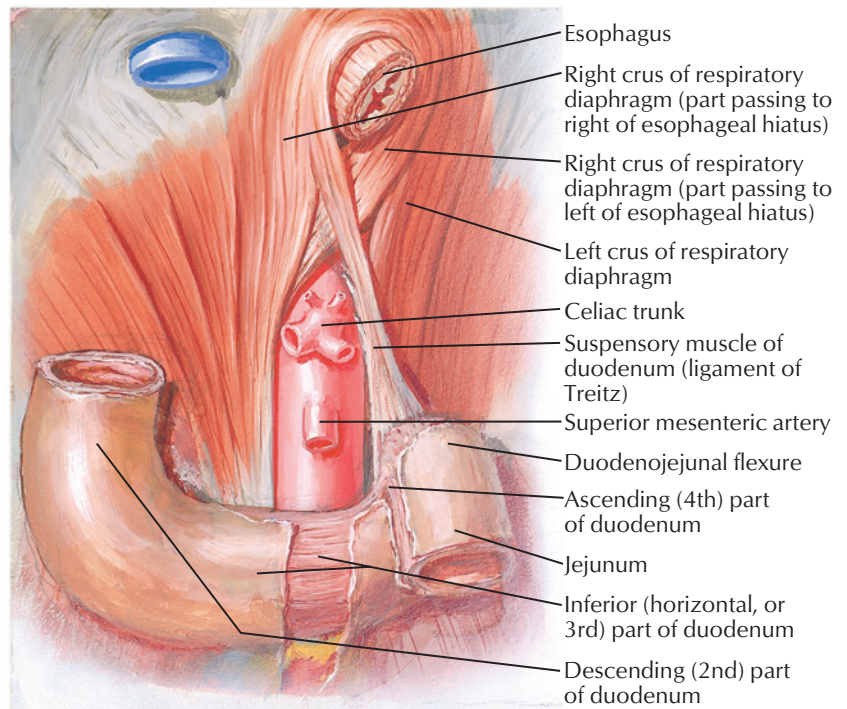

*F. Netter M.D.*



# Mesenteric Relations of Intestines (continued)

See also [Plate 295](#)



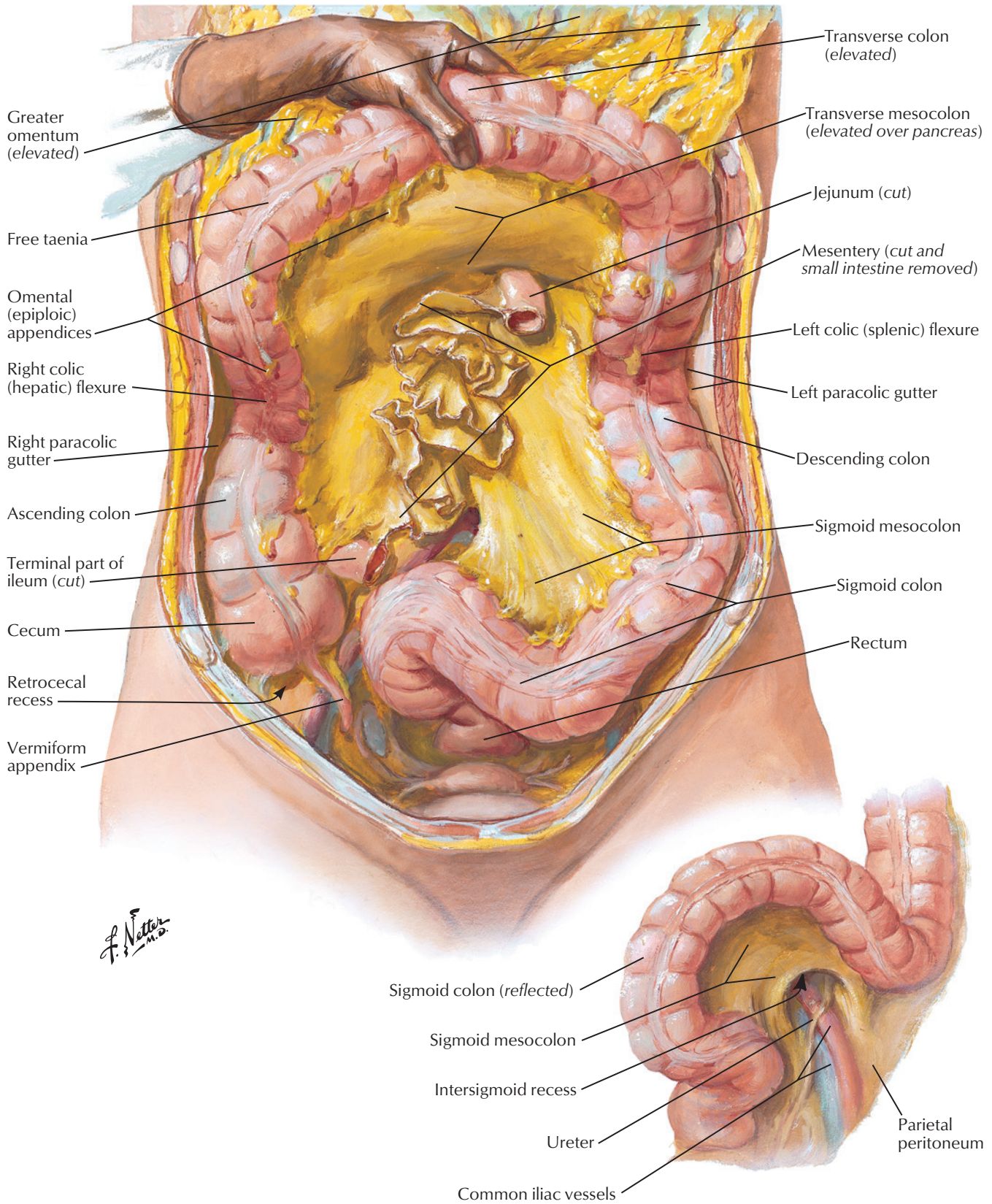

# Omental Bursa: Cross Section

See also [Plate 276](#)







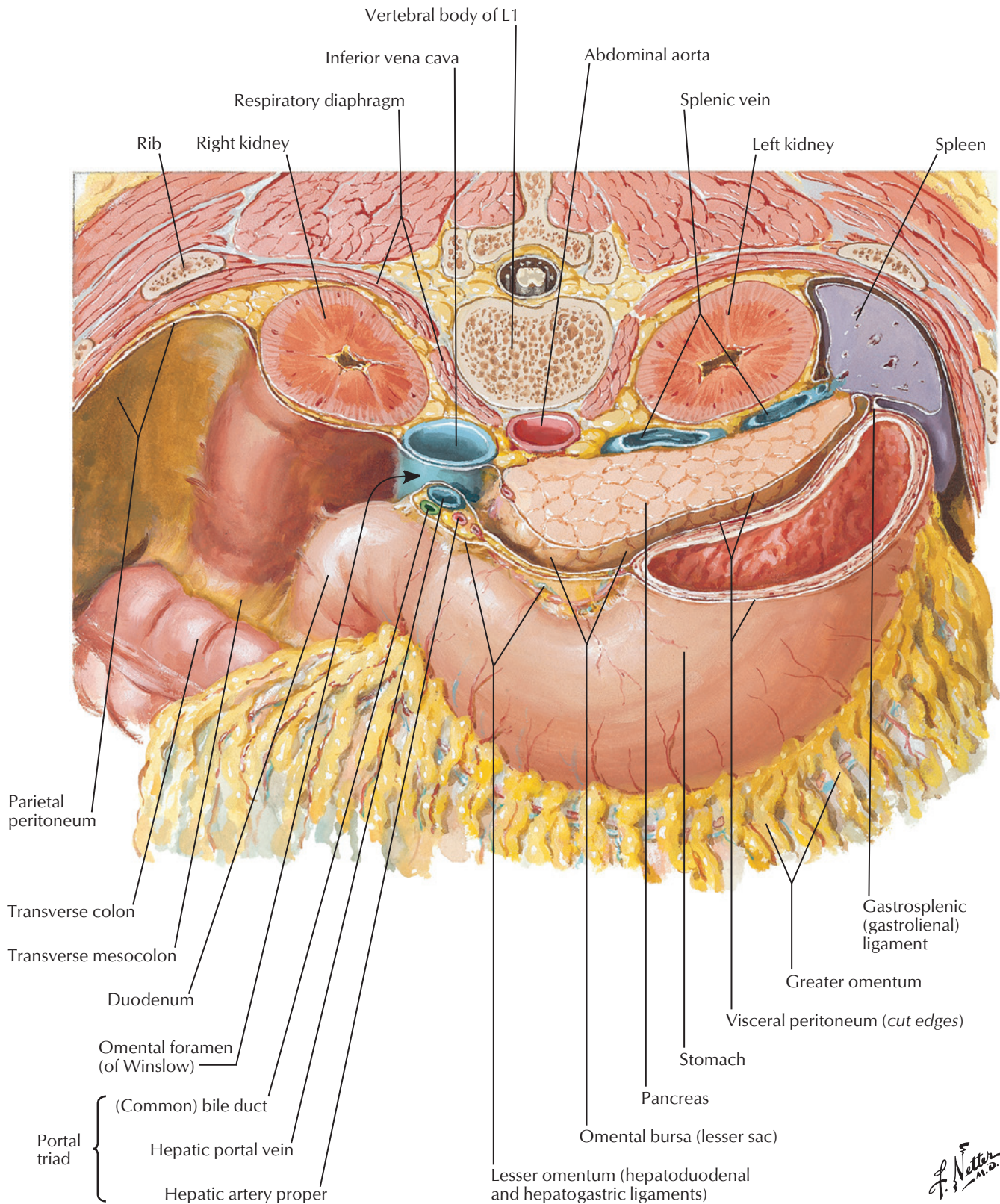

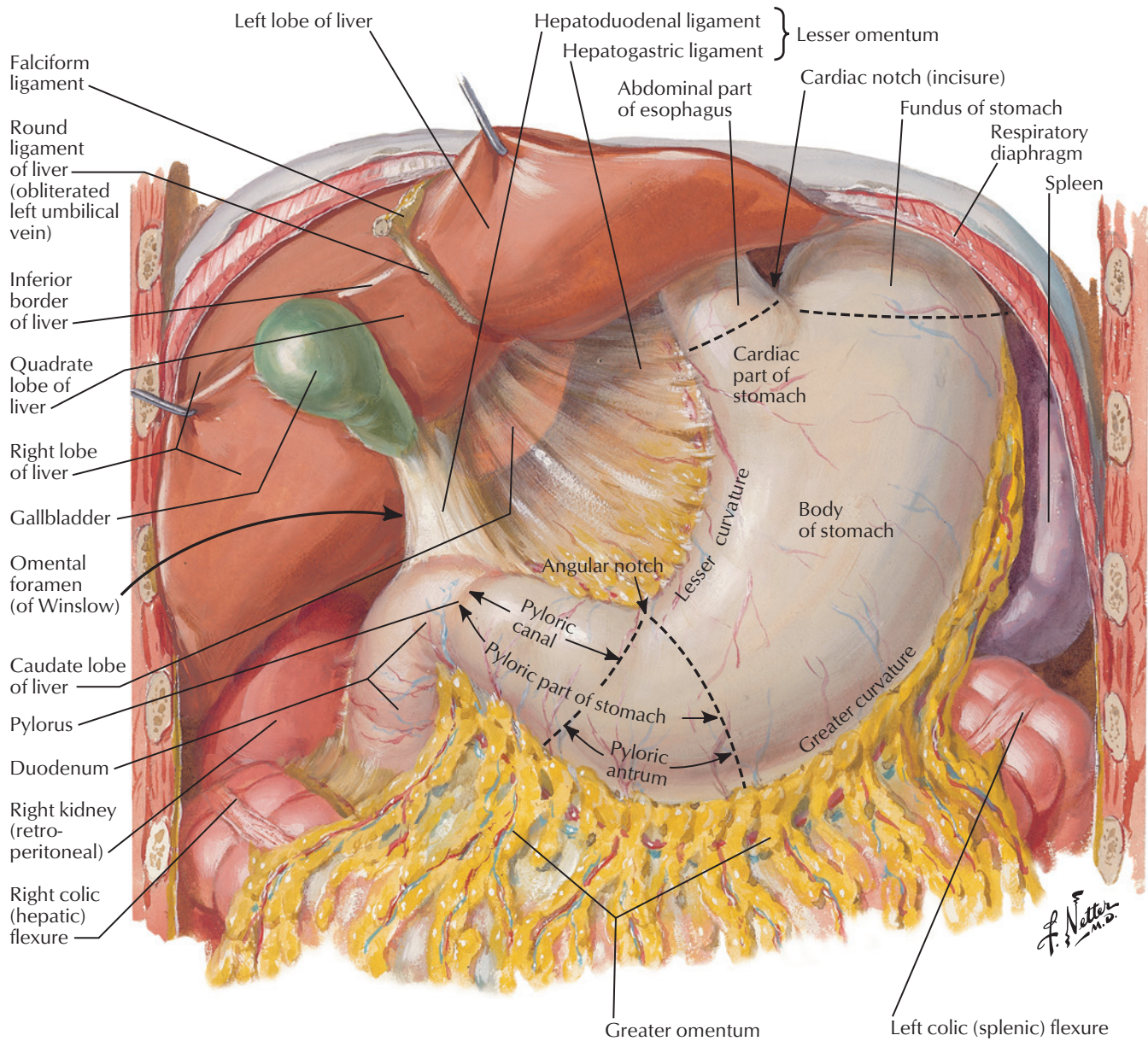

**Transverse gray-scale ultrasound image of midabdomen**





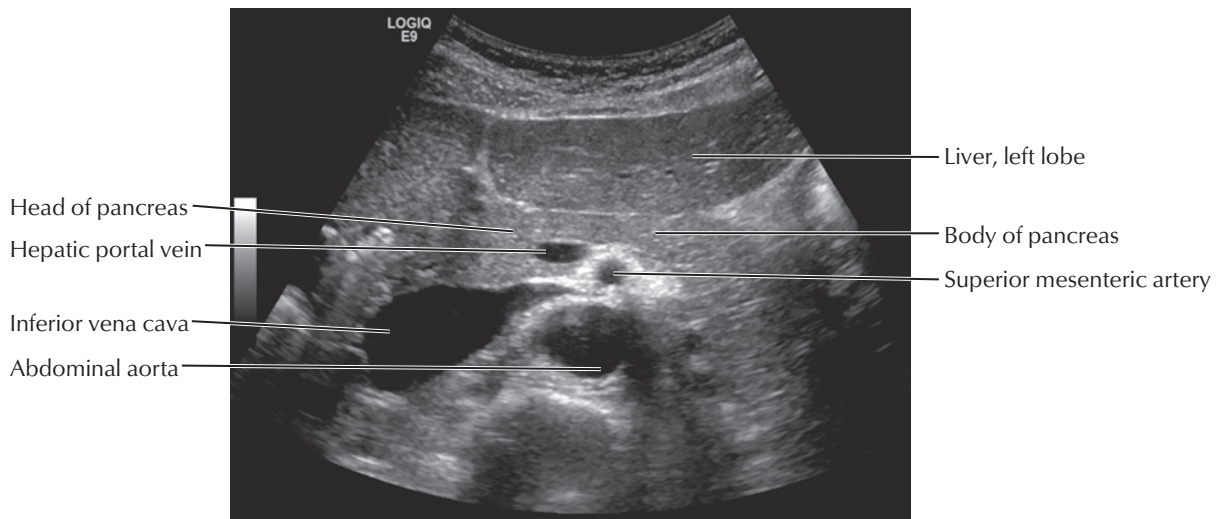

# Duodenum in Situ

See also [Plate 275](#)

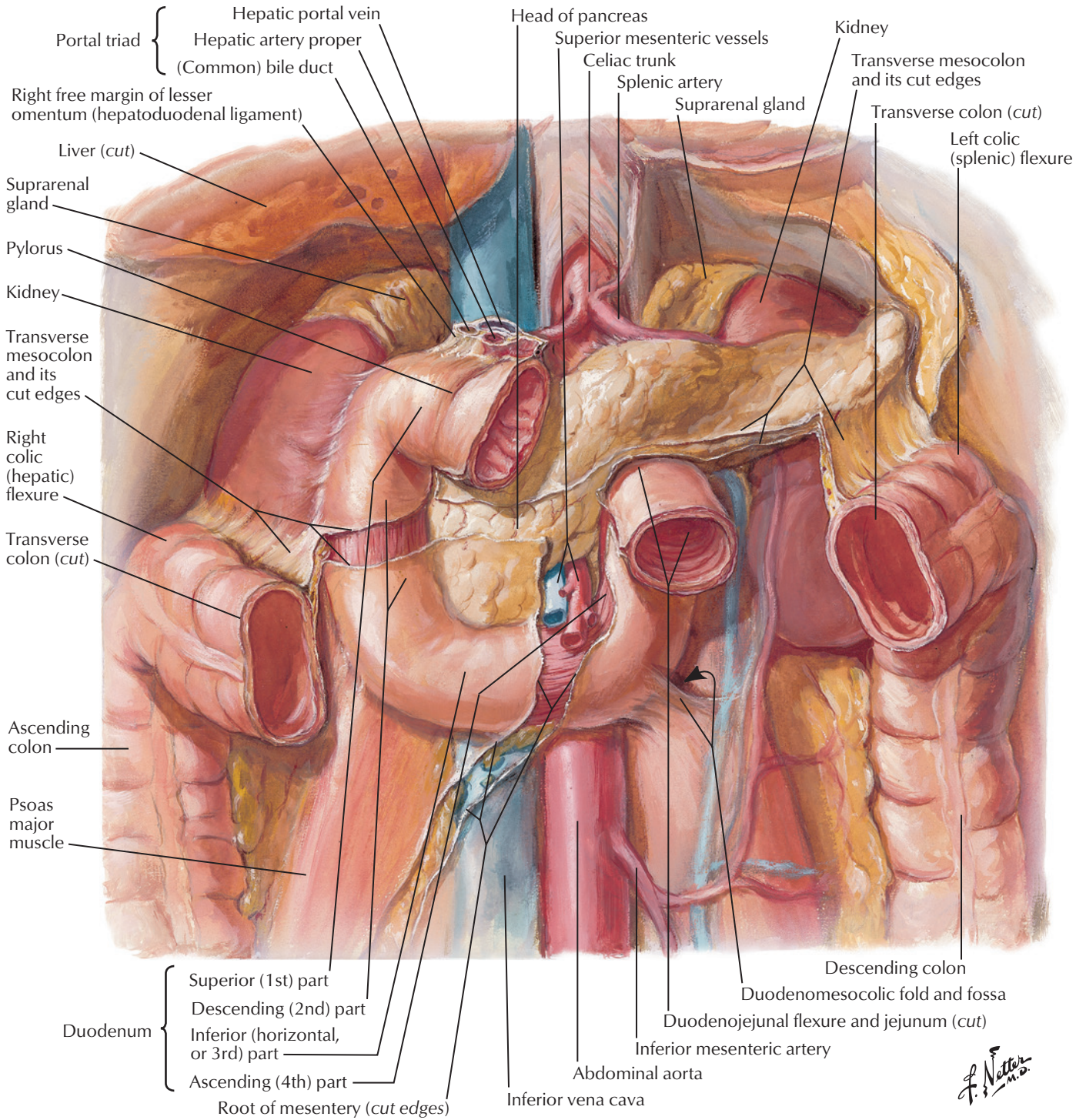

F. Netter M.D.

**Gray-scale ultrasound image of right kidney, sagittal view**



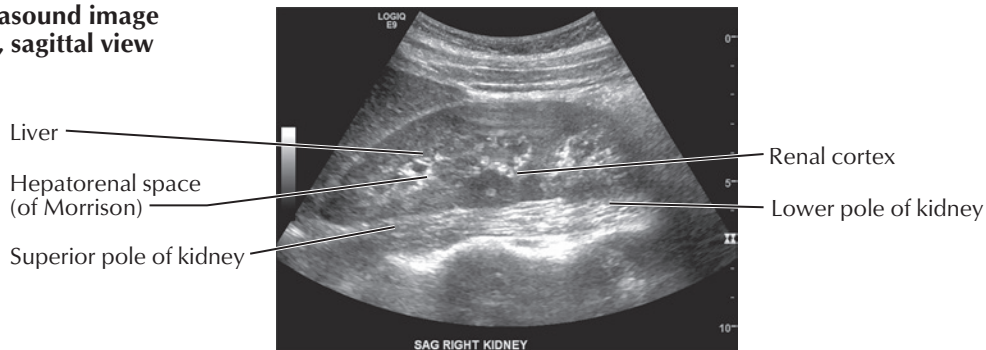

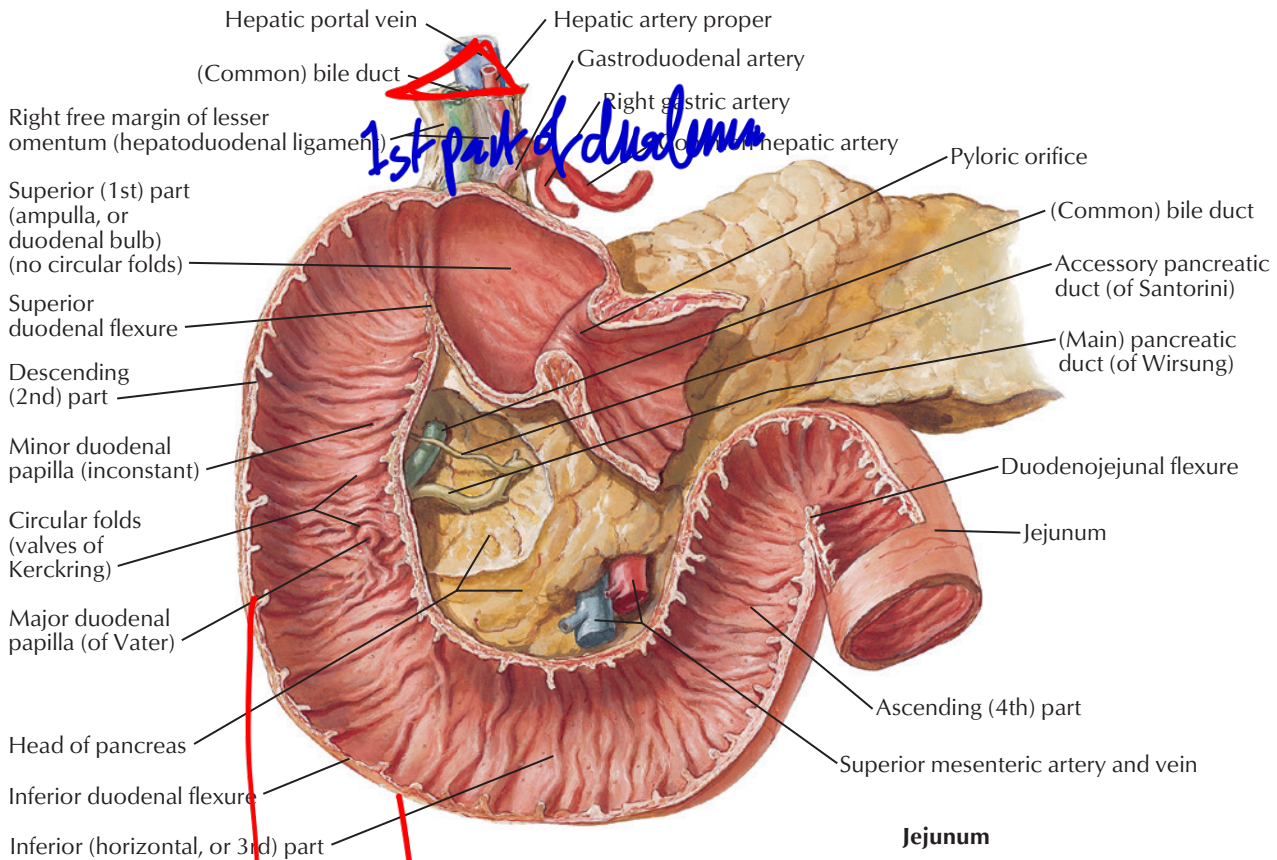

### Jejunum



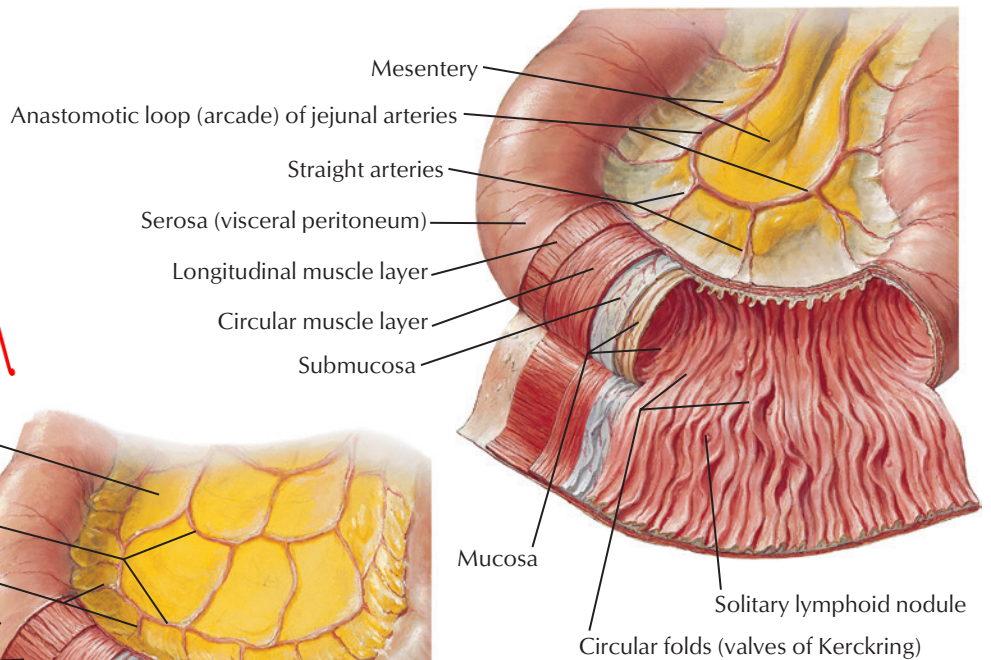

### Ileum



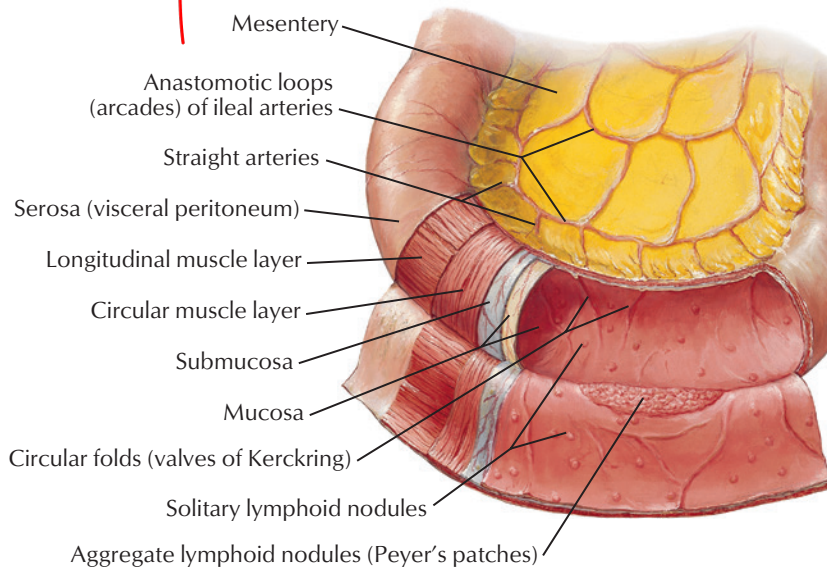

*F. Netter M.D.*

# Ileocecal Region

See also [Plates 294, 295](#)



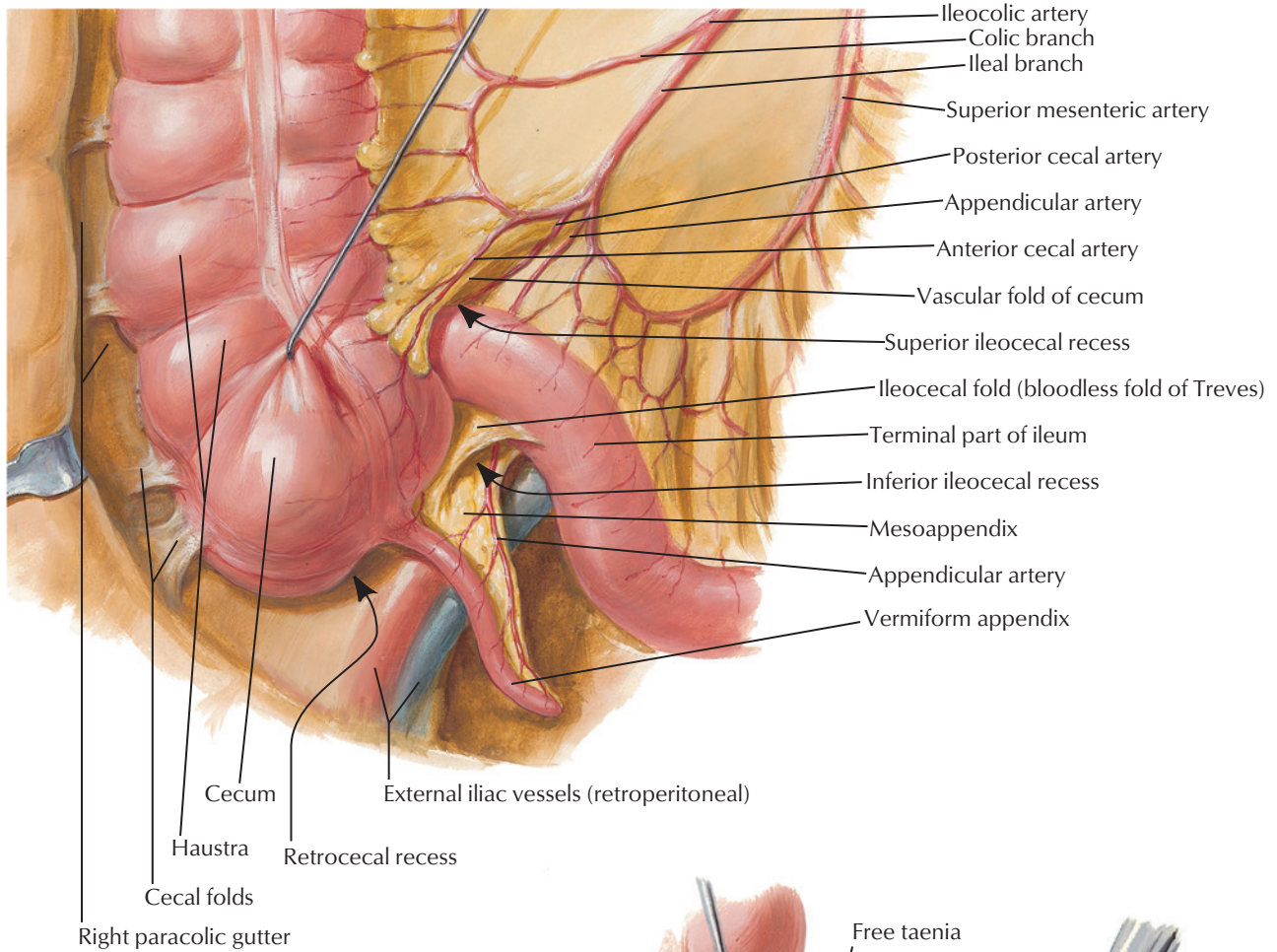

F. Netter M.D.



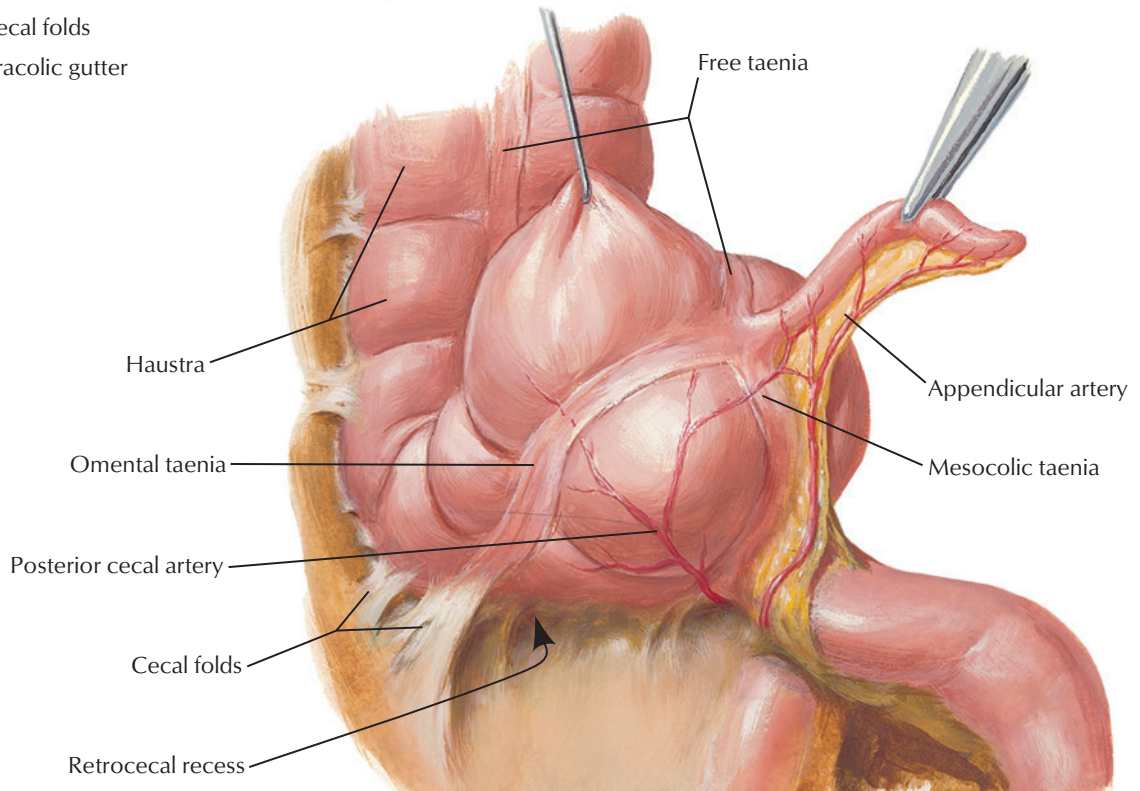

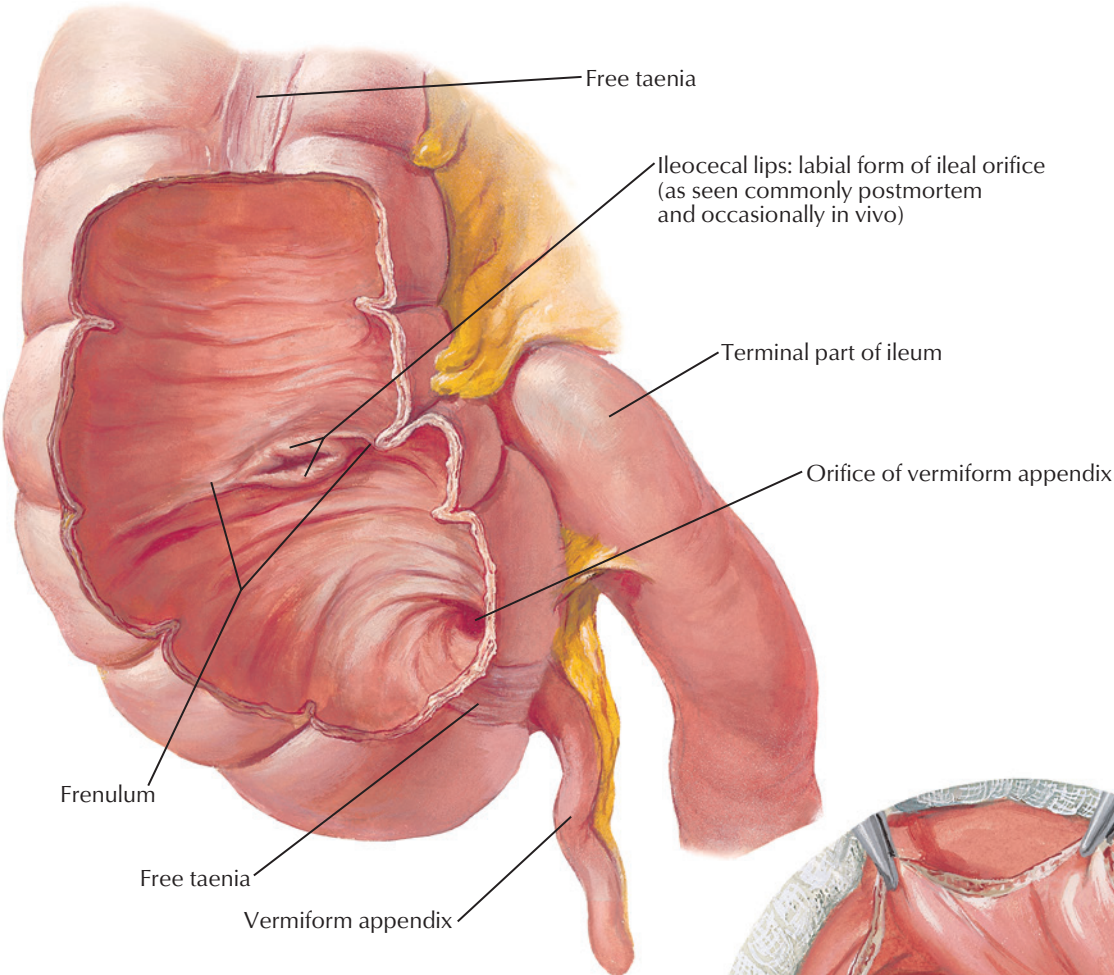

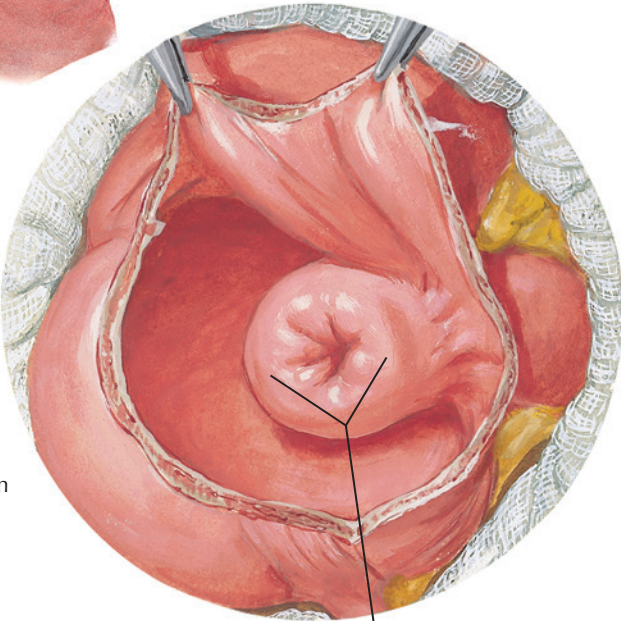

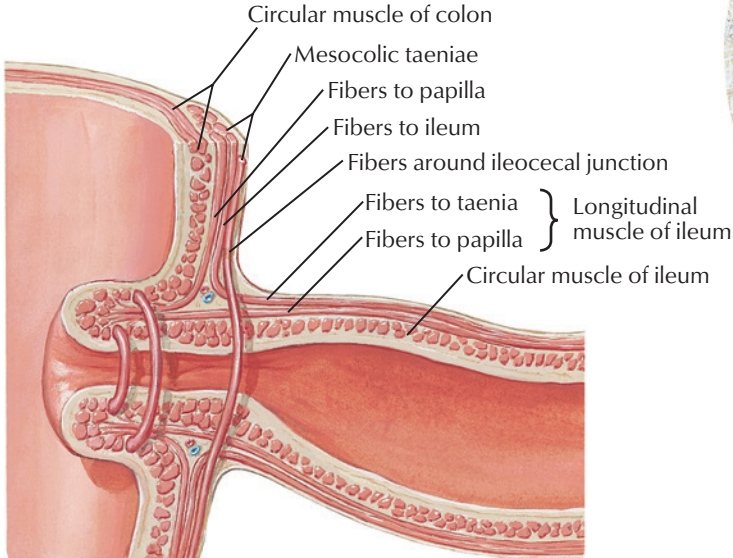

Schema of muscle fibers at ileal orifice

*F. Netter M.D.*



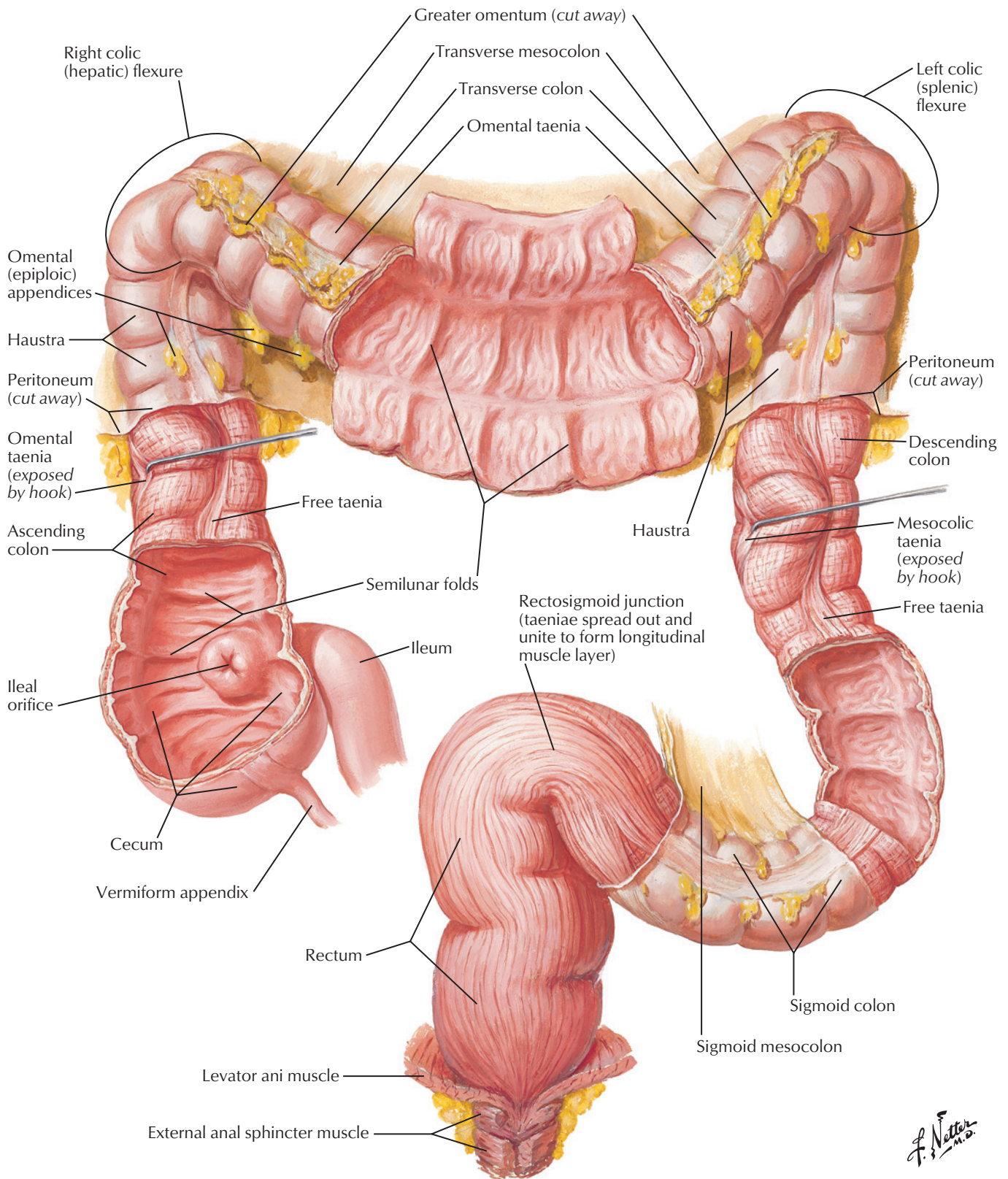

*F. Netter M.D.*

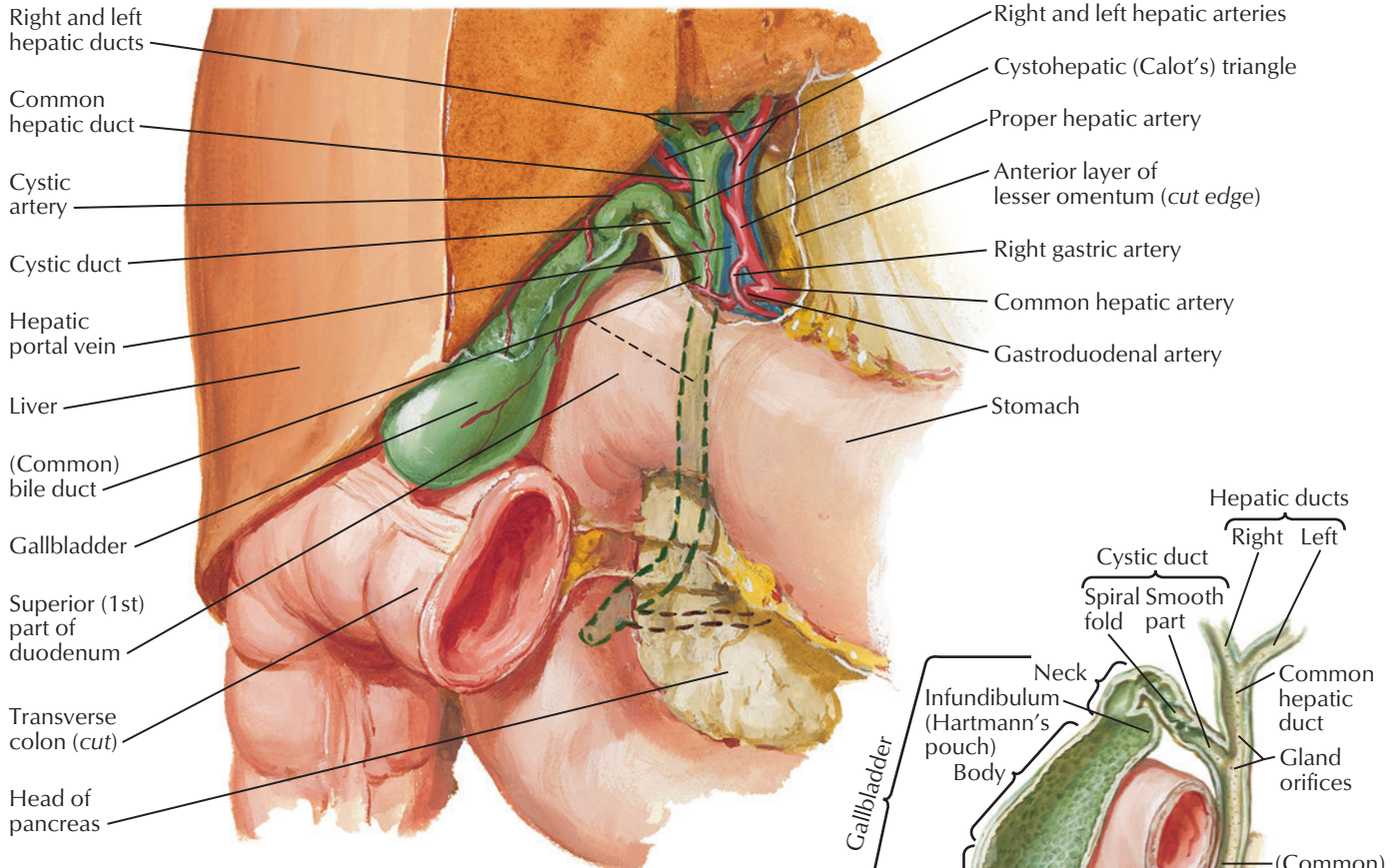

*F. Netter M.D.*



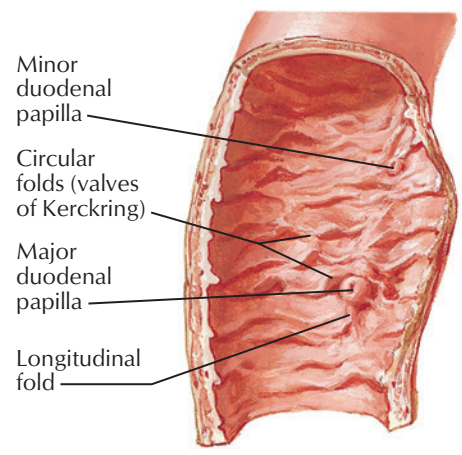

Interior of descending (2nd) part of duodenum



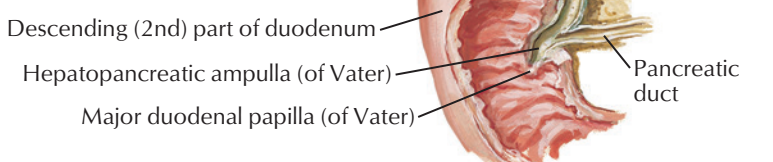

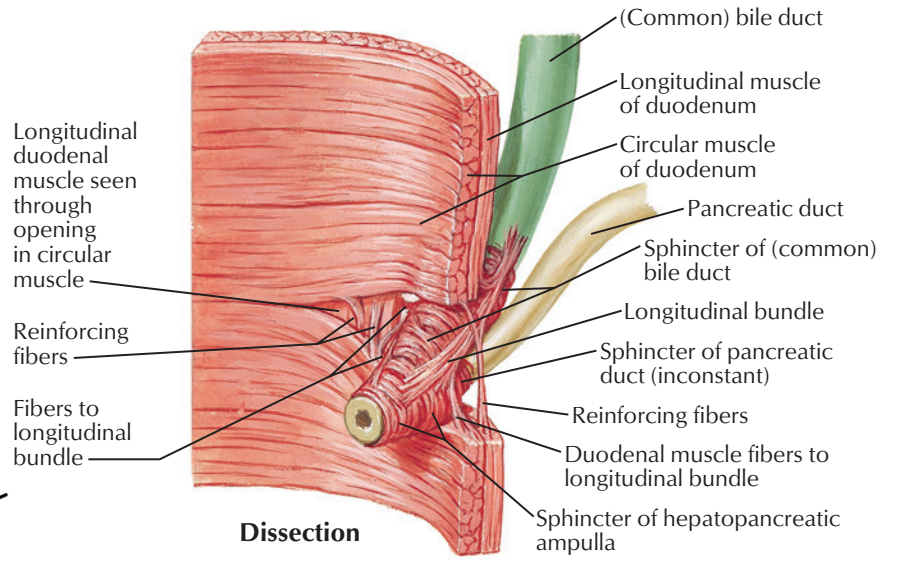

Dissection

*(2.5) cm*





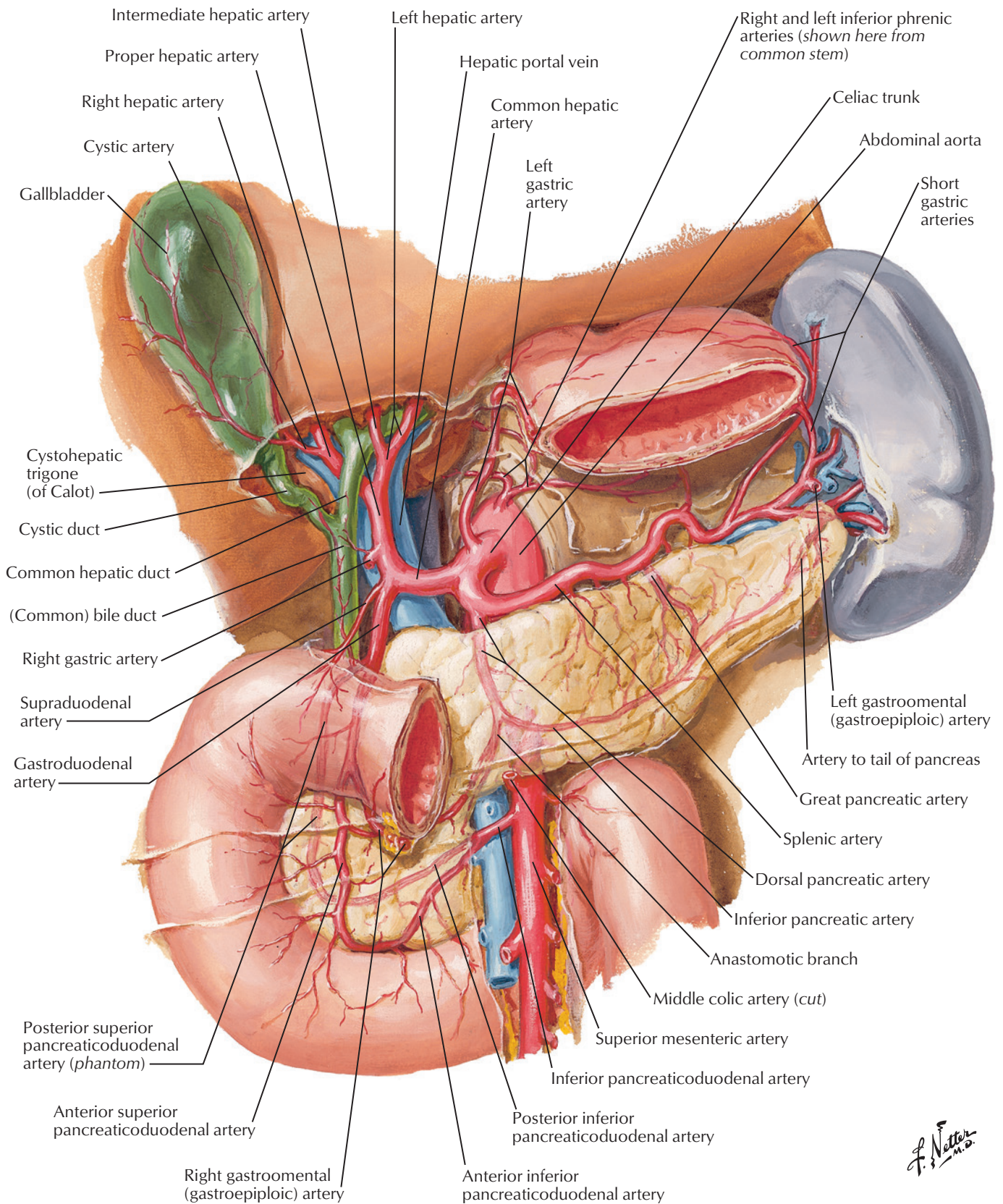

*F. Netter M.D.*