

# RS- Anatomy

---

Archive

Lecture 3

Medical card .

Name \_\_\_\_\_

Date of b

Gender \_\_\_\_\_

Address \_\_\_\_\_

Date of call \_\_\_\_\_

Collected By :

Ahmad Qawasmi



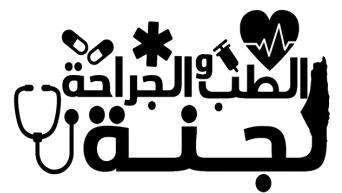

Q1: maxillary sinus opens into..

- A: spheno-etmoidal recess
- B: inferior-meatus
- C: middle meatus
- D: bulla ethmoidalis

ANS: C

Q2: Sphenoethmoidal recess is part of which bone

- A sphenoid bone
- B ethmoid bone
- C frontal bone
- D inferior concha

ANS: B

Q3: bulla ethmoidalis is occupied by

- A maxillary air sinus
- B frontal air sinus
- C nasolacrimal duct
- D middle ethmoidal air sinus

ANS: D

Q4: paranasal sinus doesn't drainage in upright position

- A frontal sinus
- B Maxillary sinus
- C sphenoidal sinus

ANS: B



Q5: what are true about superior concha:

- A it is bony projection from sphenoid
- B bony projection from ethmoid
- C mucous structure

Ans:B

Q6: the external nose supplied by :

- A) ophthalmic artery only
- B) maxillary artery only
- C) external & internal carotid arteries
- D)facial artery

Ans:c

