Systematic approach of EKG interpretation Ecce (myscordum) من لعكم (myscordum) المعام الأسارة العميمة من لعكم المعالية العماري المعامية المعامة المعامية المعامة الم EČG

DR. Arwa Rawashdeh

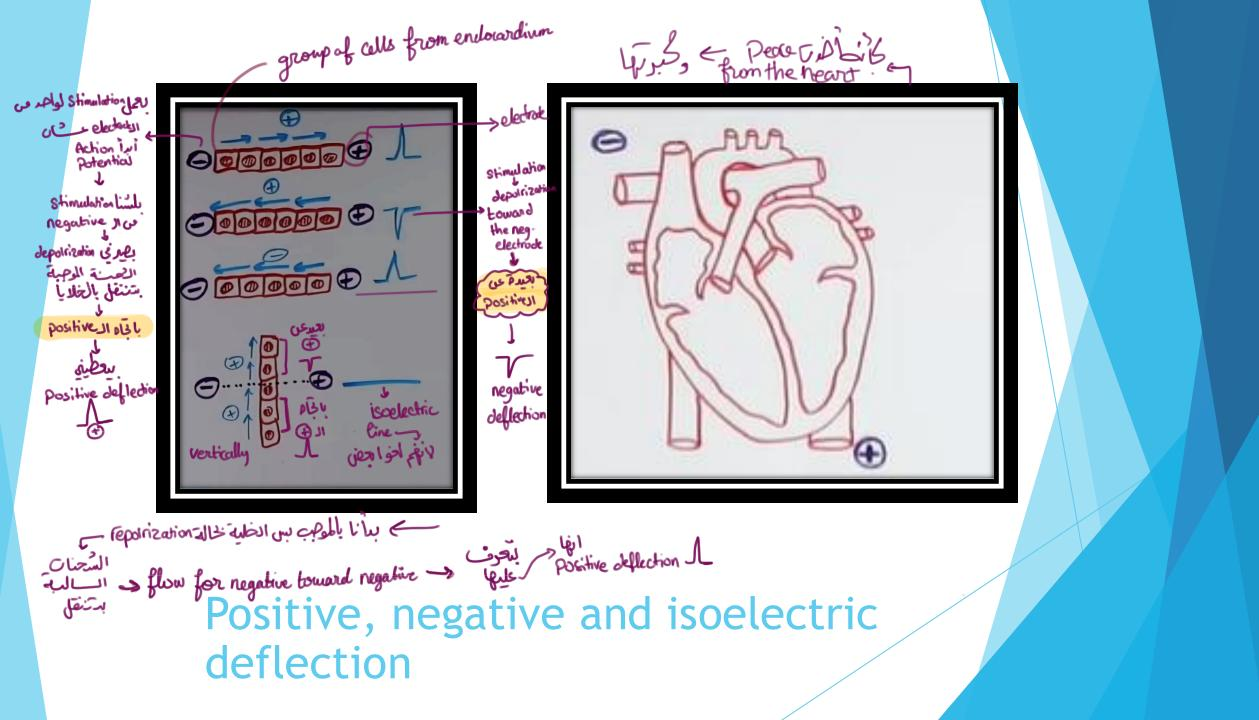

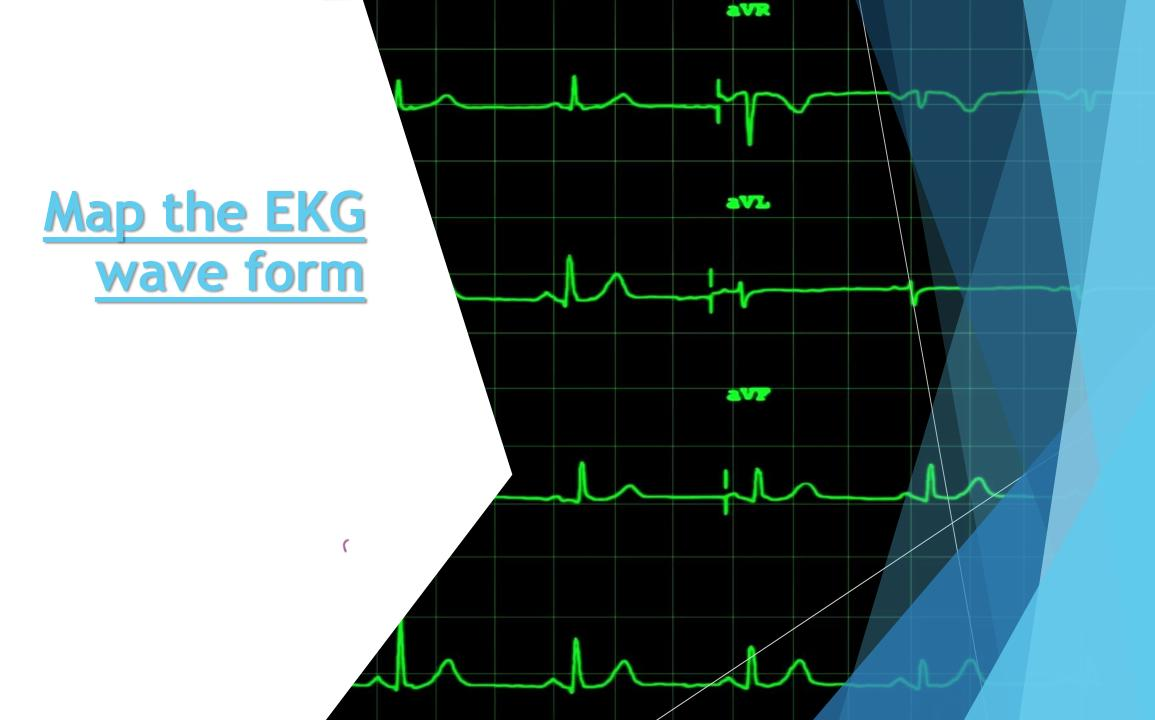

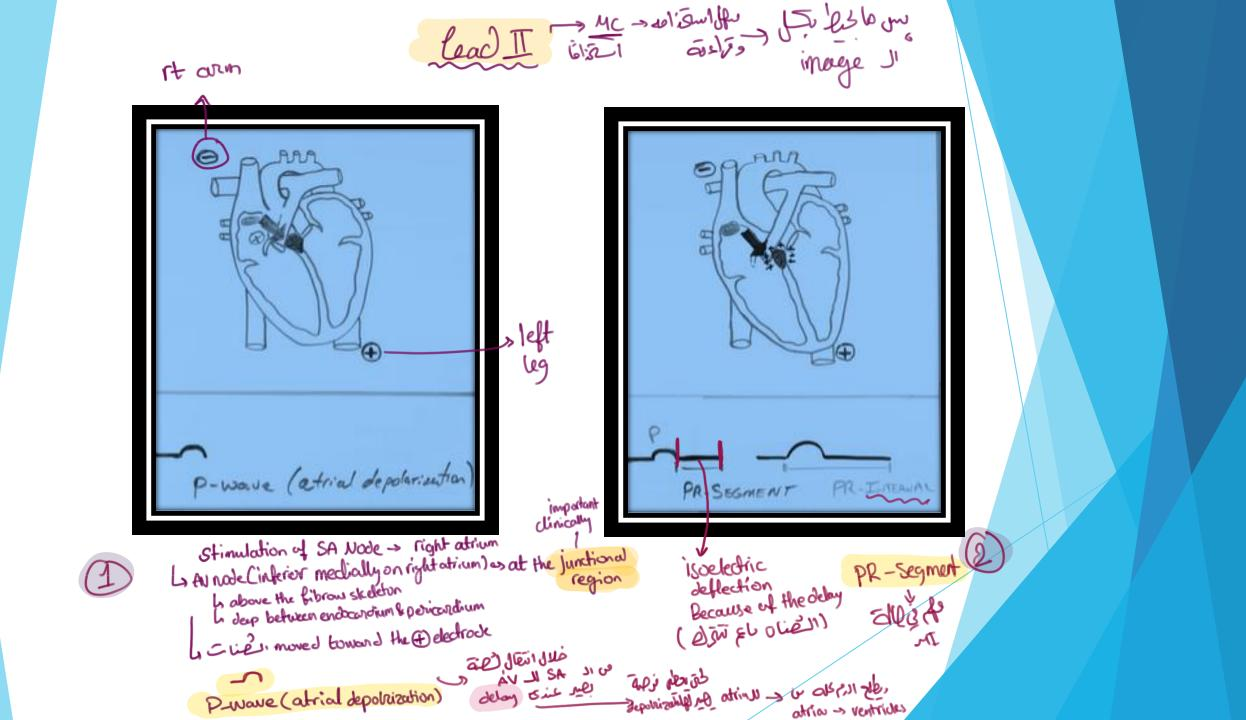

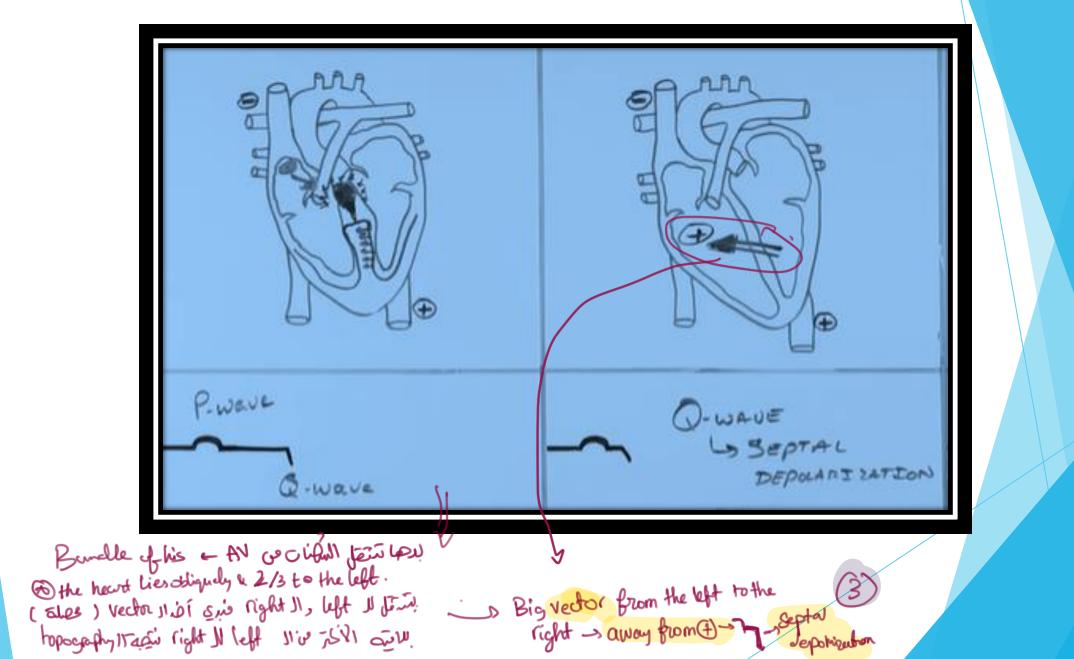

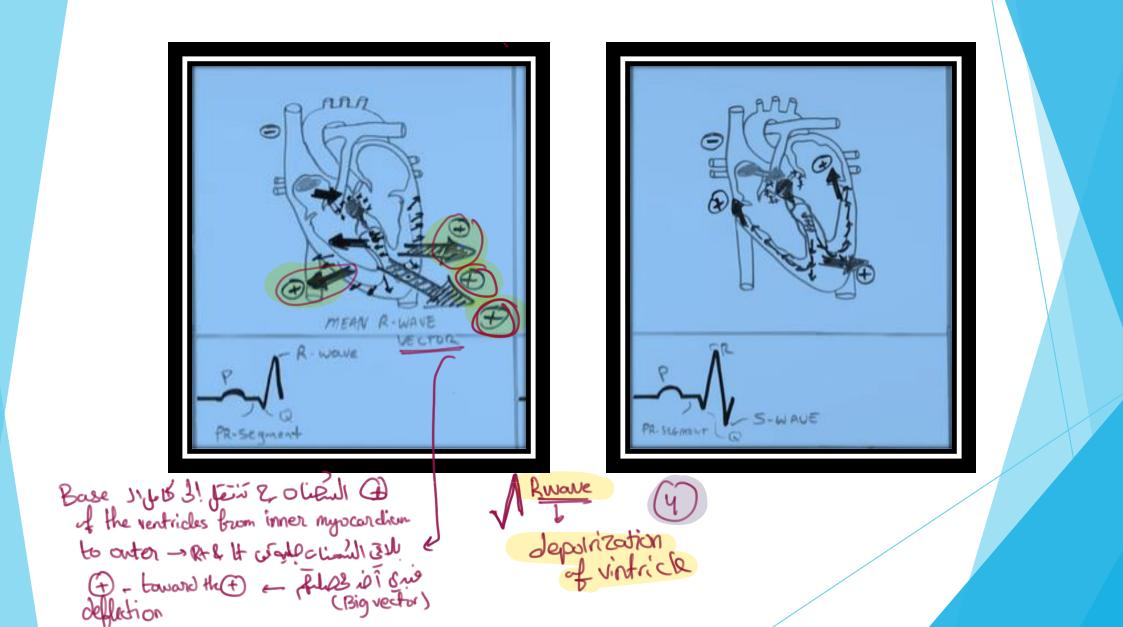

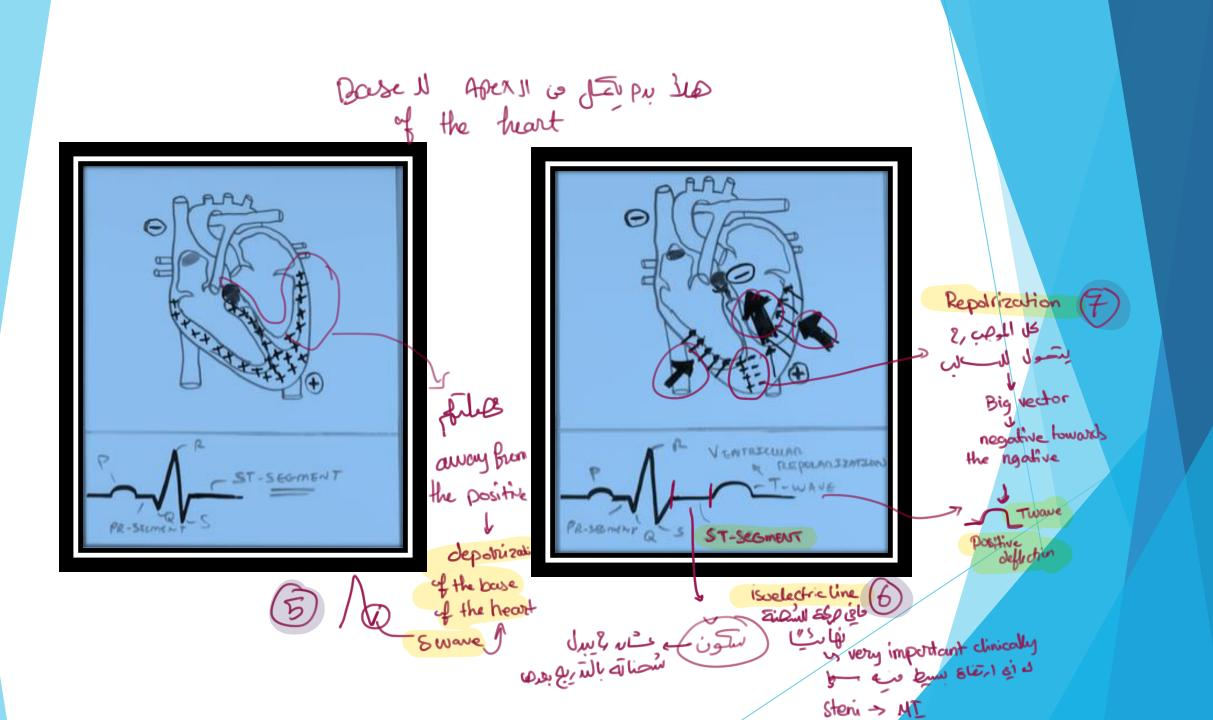

Lead I, II, III

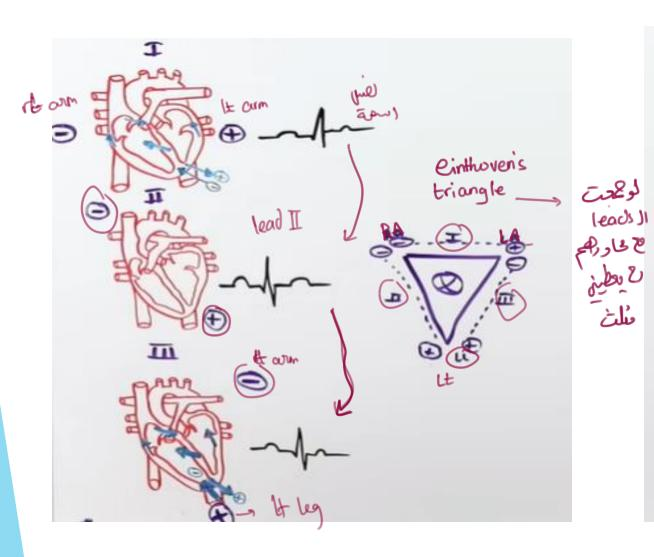

اج أ سوف جزء العكر الى خير محان الاحم الحاق في ح



Augmented unipolar leads

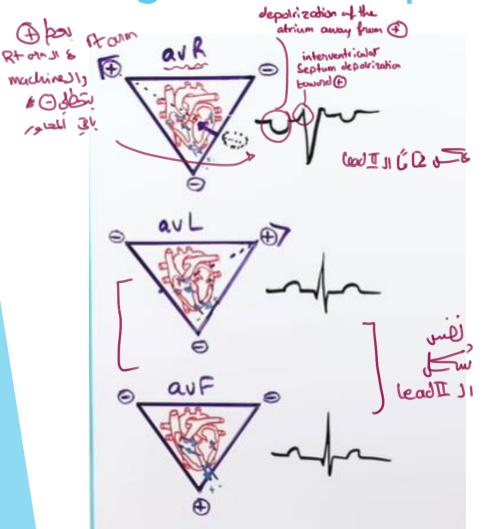



> unipolar leads by put on chest -> to see every part of the heart رق Precordial leads الحاجد ما حصلت good images be R.WAVE T - + vo -1 -VL Armpit S-WAVE + V. - VL medaxillory 15 J Ð VY √ _> clauicular V3 14, 25, 16 V. - V3 lead I, AVL inferior lateral want of ventricles Lead II, III, AVF

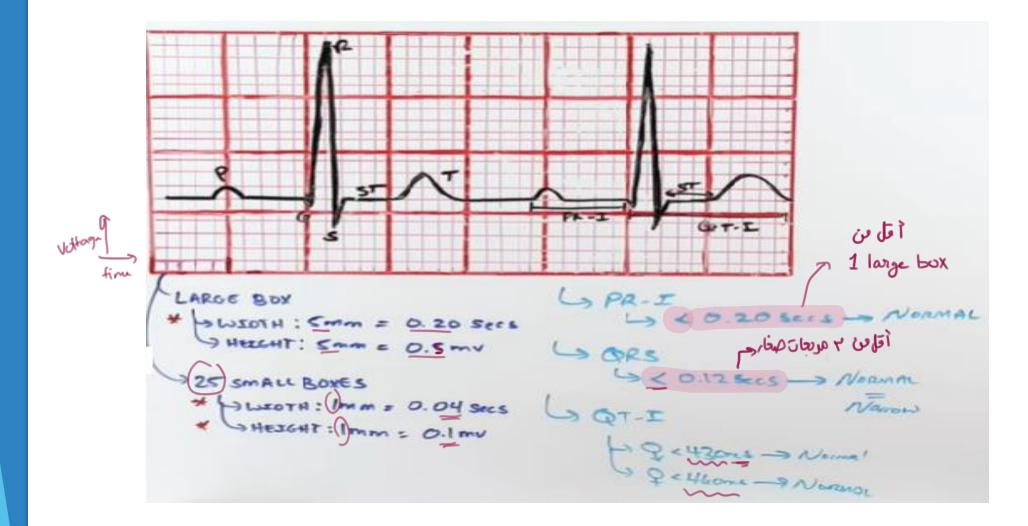

Leads

II, III, aVF	inferior
I, aVL, V5, V6	lateral
V1, V2	anterior
V3, V4	septal



