

روح

<u>CVS</u>

Lab

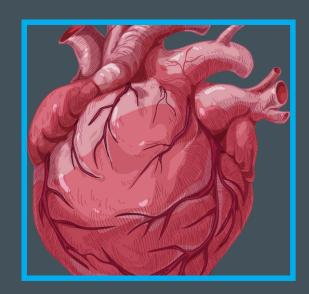

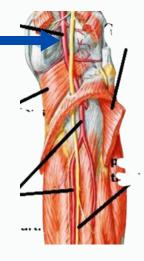

A-popletial artery

B- femoral artery

C- posterior tibial

Answer: a

2-What is the labelled structure

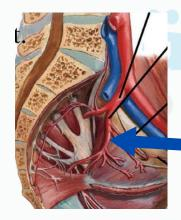

A-popletial artery

B- femoral artery

C- posterior tibial

Answer: a

3-What is the labelled structure

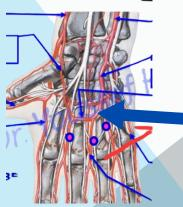

A.Superficial palmar arch

B.deep palmar arch

Answer: A

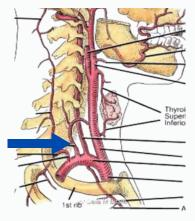

A. Inferior thyroid artery

b. Thyrocervical trunk

Answer: b

5-What is the labelled structure

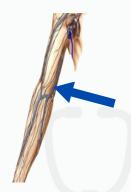

A. Cephalic

b. Median cupital

c. Basilic

Answer: c

6-What is the labelled structure

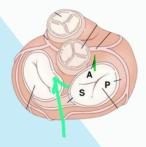

A. Anterior cusp of the mitral valve

b. Anterior cusp of the tricuspid valve

C. Posterior cusp of the mitral valve

Answer: A

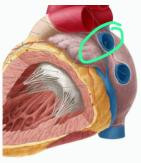

- A. Right pulmonary vein
- b. Right pulmonary artery
- C. Left pulmonary vein
- d. Left pulmonary artery

Answer: c

8-What is the labelled structure

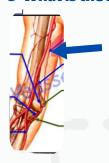

A.Superior ulnar collateral artery

B.Inferior ulnar collateral artery

C.Posterior branch of inferior ulnar collateral artery

D.Posterior ulnar recurrent artery

Answer: a

9-What is the labelled structure

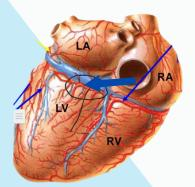

A.right coronary artery

B. left coronary artery

C.circumflex artery

Answer: a

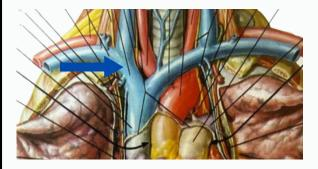

A.subclavian vein
B. Internal thoracic vein
C.right brachiocephalic vein

Answer: C

11-What is the labelled structure

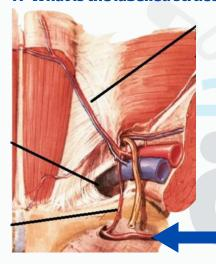

A.obterator artery
B. Inferior epigastric artery

Answer: a

12-What is the pointed structure

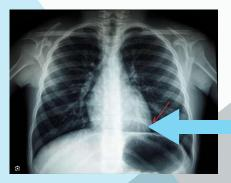

Apex of the heart

HISTO

13- choose the true statement regarding this pic



adventitia have vaso vasorum

14-this vessel is

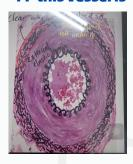

A-radial artery b- aortic artery

Answer: A

15- choose the true statement regarding this pic



A-Diad at Z line

Incorrect

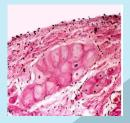

- 1)contain glycogen
- 2)in group
- 3)low myofibrals
- 4) no T tubules
- 5)Smaller than cardiomyocytes

16- choose the true statement regarding this pic

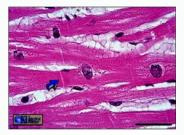

Has multiple large mitochondria

PATHO

17- choose the true statement regarding this pic

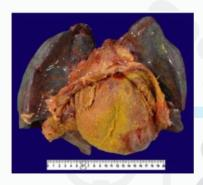

A.arthritis

B. Carditis

C.arrhythmia, murmurs

D.fever

C. Erythema Marginatum

D. Chorae

Answer: c

18- one of the following not associated with hic condition

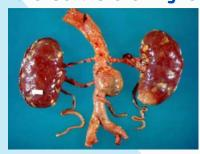

1)loss elastin

2)loss collagen

3)mutation in TP53

4)systemic hypertension

5)atherosclerosis

Answer: 3

19- stain using to diagnose?

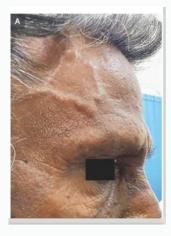

- 1)elastin stain
- 2)Masson
- 3)Gimsa

Answer: A

20- Cause of this condition

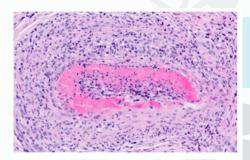

- 1)c-ANCA
- 2) immune complex deposition
- 3)granuloma formation
- 4)the most common paraneoplastic vasculitiss

Answer: B

21- Correct sentence about this picture



- 1) proceeded in histology with colony of pathogens
- 2)anti endothelial cell antibodies
- 3)vascultits of child hood affect small to medium arteries
- 4)antibiotic can correct cardiac manfisation

Answer: B

22- choose the wrong answer

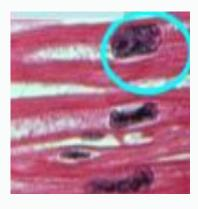

- 1) left ventricular hypertrophy
- 2)atrial enlargement
- 3) right ventricular hypertrophy
- 4)hypertension
- 5)normal heart size

Answer: 5

23-Time for this biopsy (from the time of insult)?

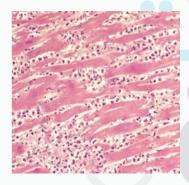

- 1)1-3 days, post mortum
- 2)7-10 days, post mortum
- 3)10-14 days , post mortum
- 4) more than one month

Answer: A

24-correct

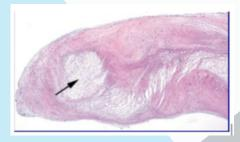

- 1)abnormal collagen type V
- 2)deposition of glycosaminoglycan
- 3)thin fibrosa
- 4)associated with down syndrome

Answer: 2

25- What correct about this pathology that is the earliest part of atheromatous plaque formation?

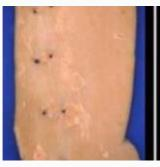

A.Dense histolytic infiltrate with dense core lipid

B.Thick Fibrous cap

c.fibrin and platelets

Answer: A

26-The estimated ejection fraction is?

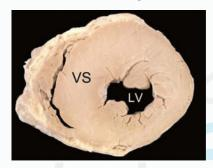

A.100%

B.80%

C.40%

D.20%

E.10%

Answer: B



27- Correct about Person with a blood pressure of 130/73?

Pulse pressure is 57*

28-Position of sphygmomanometer

- 1) at level of the heart, brachial artery
- 2) at level of the heart, Radial artery
- 3) at level of the heart, femoral artery
- 29-What is the cause of Korotkoff sounds?
- 1)produce due to contraction of heart
- 2)produce due to turbulence of blood
- 3)closure of A-V valve
- 4)closure semilunar valve

Answer: 2

30- Correct about measurement of arterial pressure?

- 1) sphygmomanometer less accurate than palpatory
- 2) Korotkoff sounds due to laminar flow
- 3)low sound give me the diastolic pressure
- 4) systolic pressure due to first sound
- 5)more inflated some time , give me false low pressure

Answer: 4

31- About R wave, correct sentence?

- 1) ventricular systole
- 2)duration = 0.04
- 3) ventricular repolarization

Answer:

32-Correct about PR interval?

- 1) two waves
- 2)end of p wave to beginning of QRS
- 3) duration from 0.12 0.20 second
- 4)prolonged in tachycardia
- 5)It is a straight line

Answer: 3

33-About ECG, one is correct?

- 1)aVL is unipolar
- 2)lead two records the potential difference between left leg and left arm
- 3) V2 between V1 and V3
- 4)V6 mid axillary line
- 5) Lead 1 measures the potential at righ arm

Answer: A

34.Incorrect about p wave?

A.It amblitude is 1 m.v

B.Its duration is 0.1sec

C.Inverted in nodal ryhtm

D.Atrial depolarization

E.Positive wave

Answer: A