Inguinoscrotal condition

Dr. Anas Albattikhi

Differential diagnosis

- ▶ Emergencies and non Emergencies conditions involving the inguinal region and scrotum are common and can be caused by a plethora of different causes.



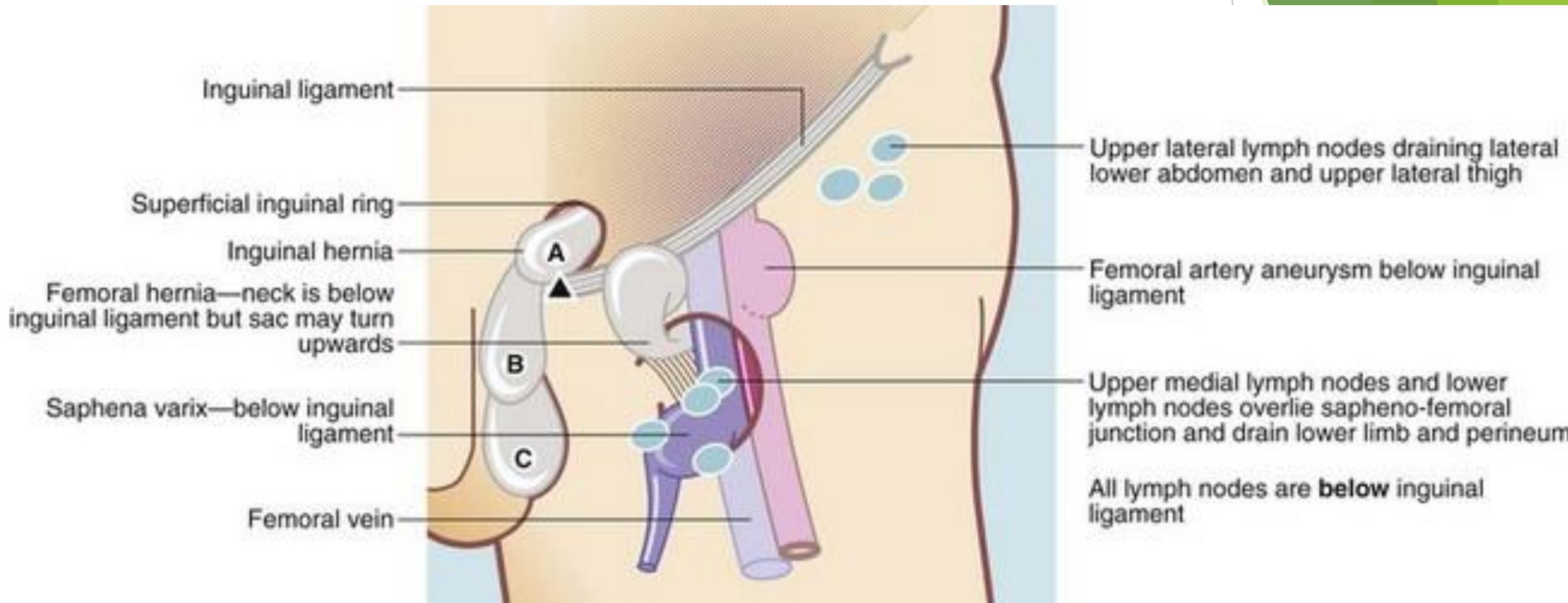

Hernias

- ▶ **inguinal hernias** , direct and indirect.
- ▶ **Femoral hernias.**





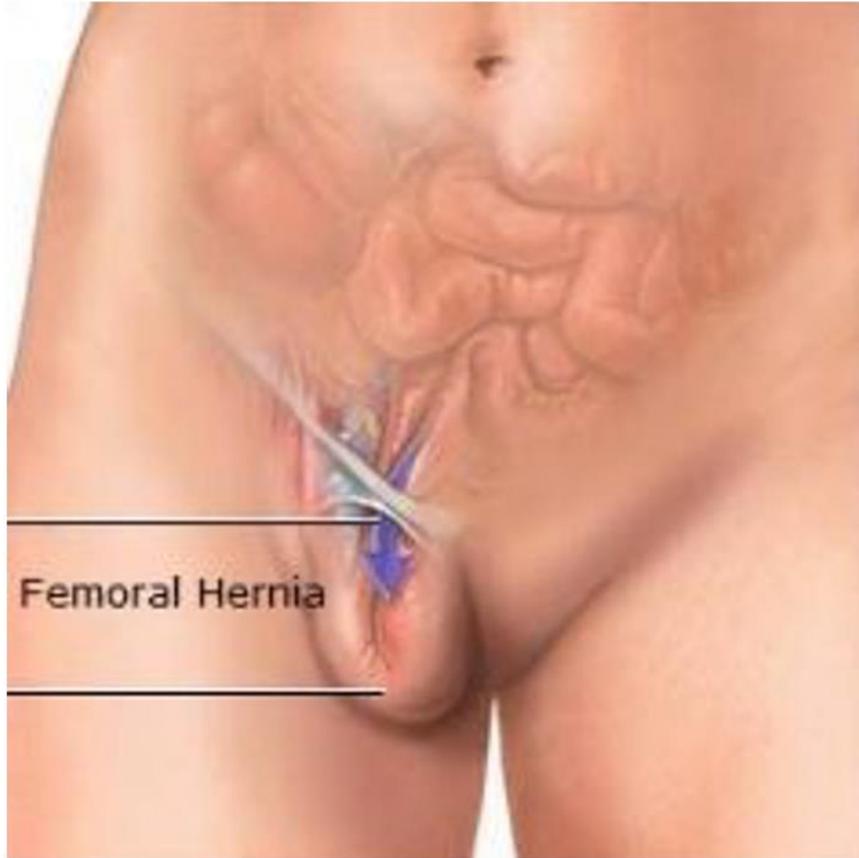

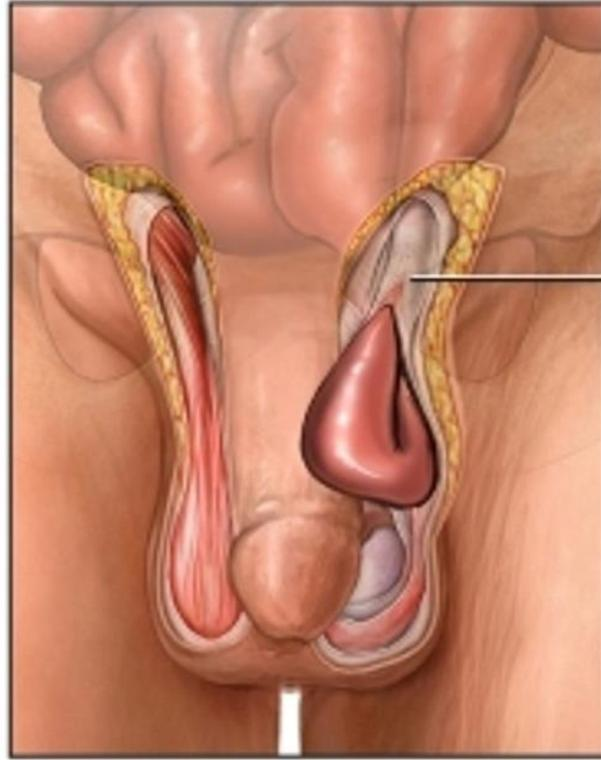

Small intestine

Inguinal canal



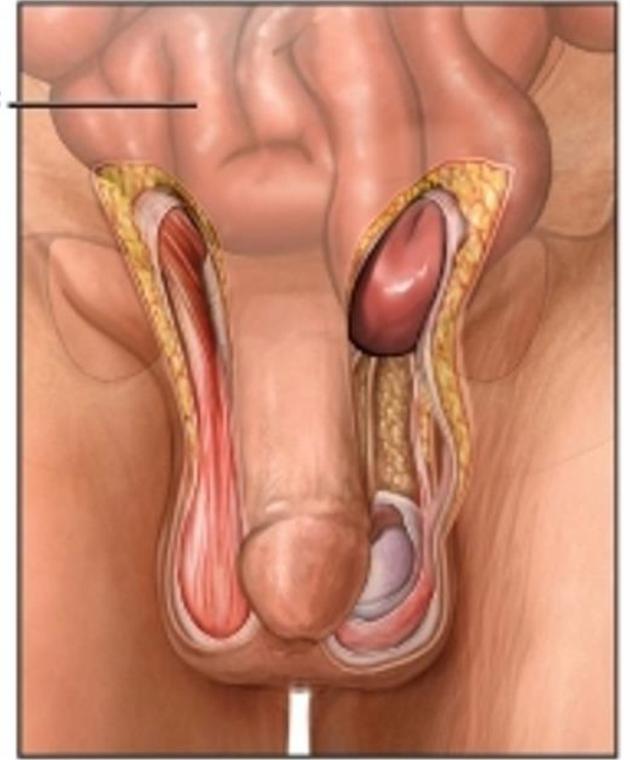

<https://www.laparoscopyhospital.com/femoral-hernia.html>

Copyright © Nucleus Medical Media, Inc.



▶ Hematocele and
Hydrocele

Normal



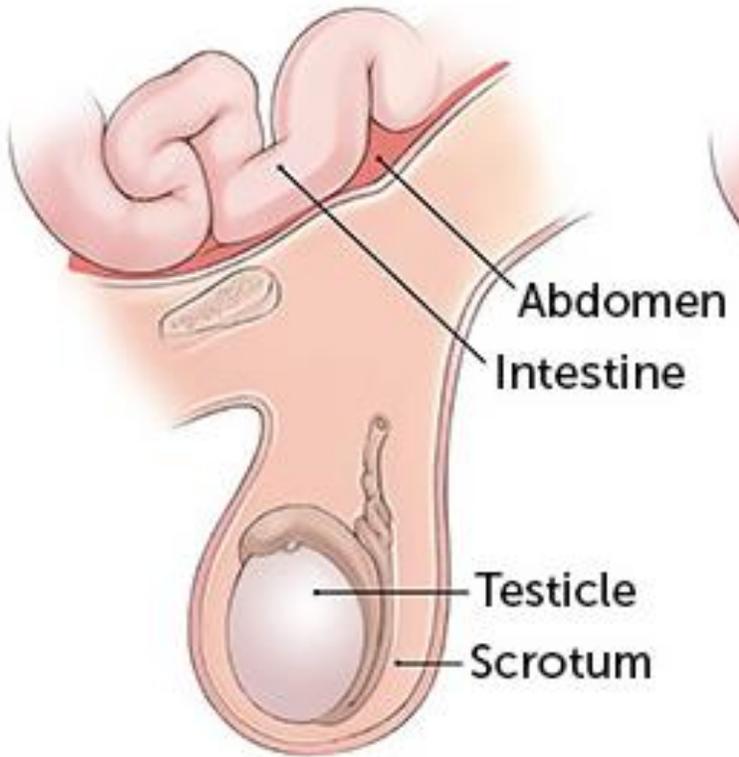

Non-Communicating Hydrocele

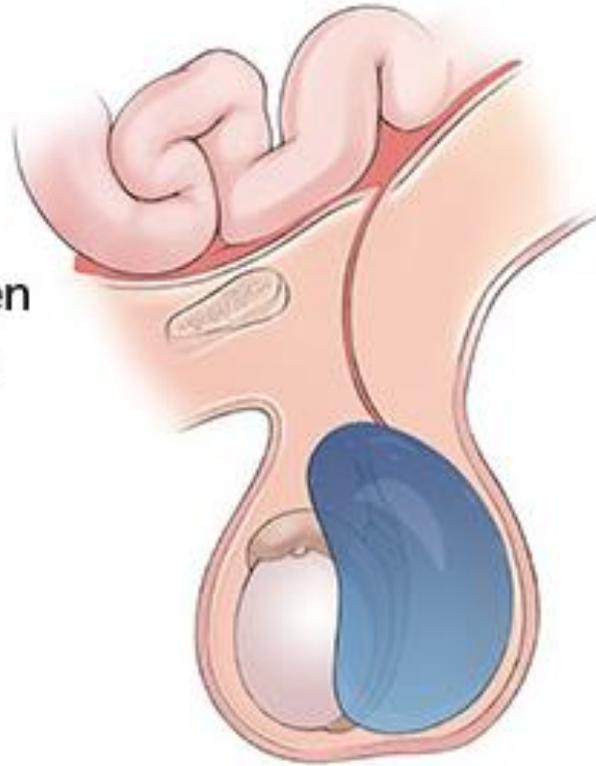

Communicating Hydrocele



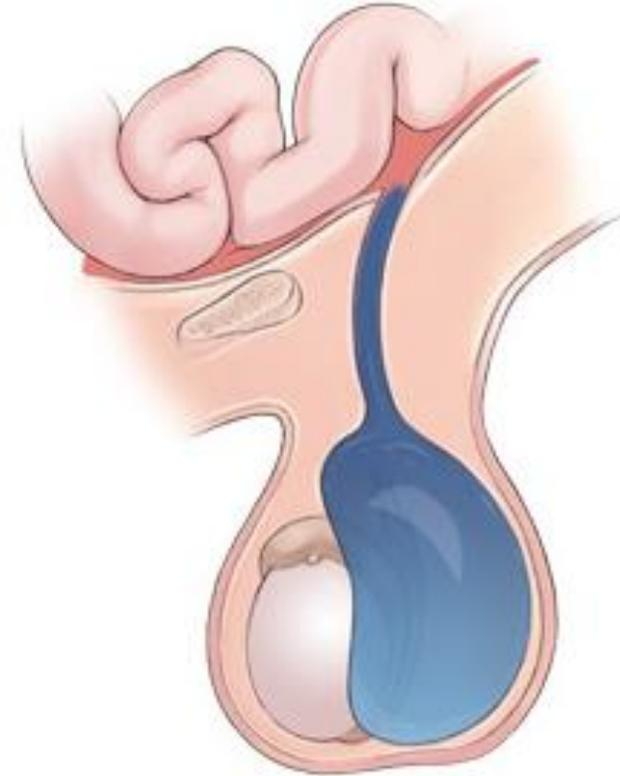

Patent processus vaginalis

'Can get above it'
- narrow cord palpated
above swelling



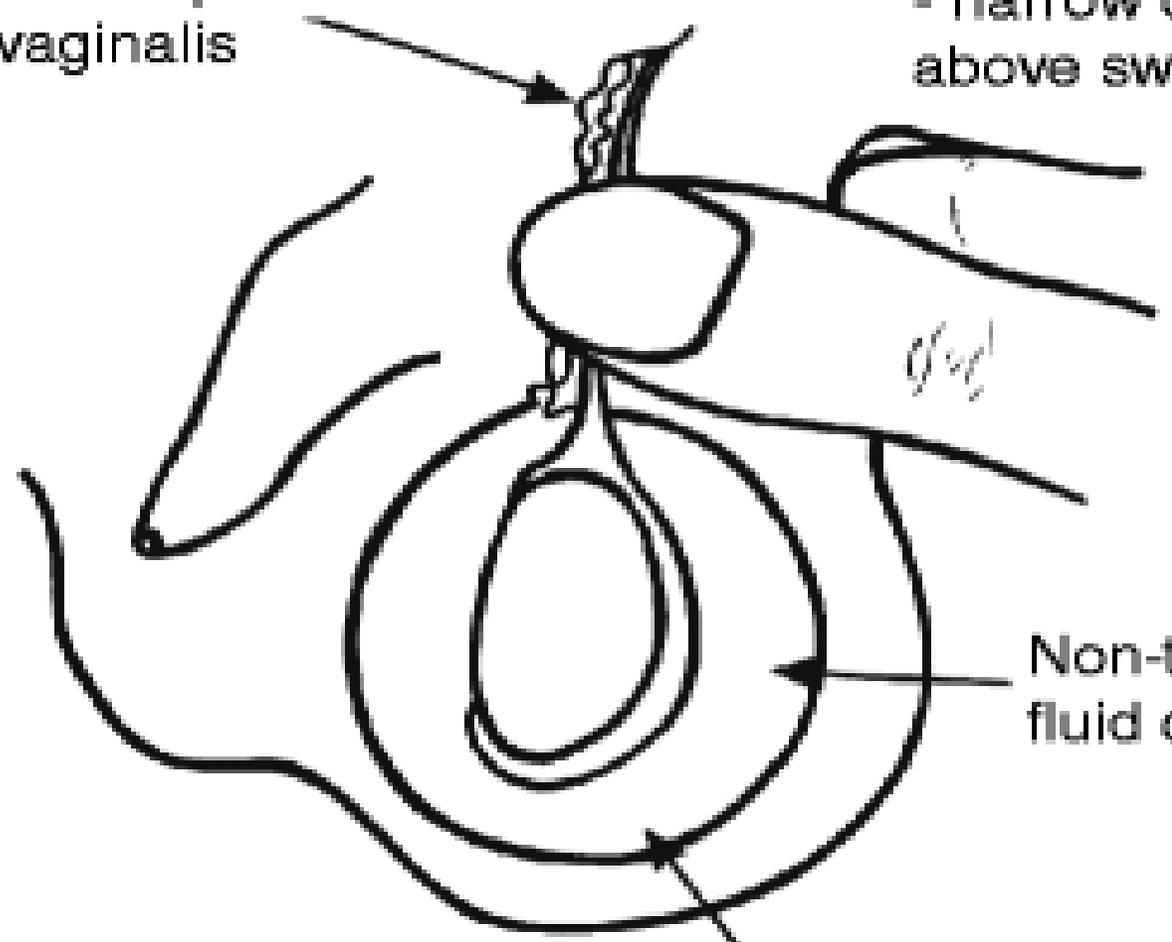

Non-tender
fluid collection

Brilliantly
transilluminates

Hematocele



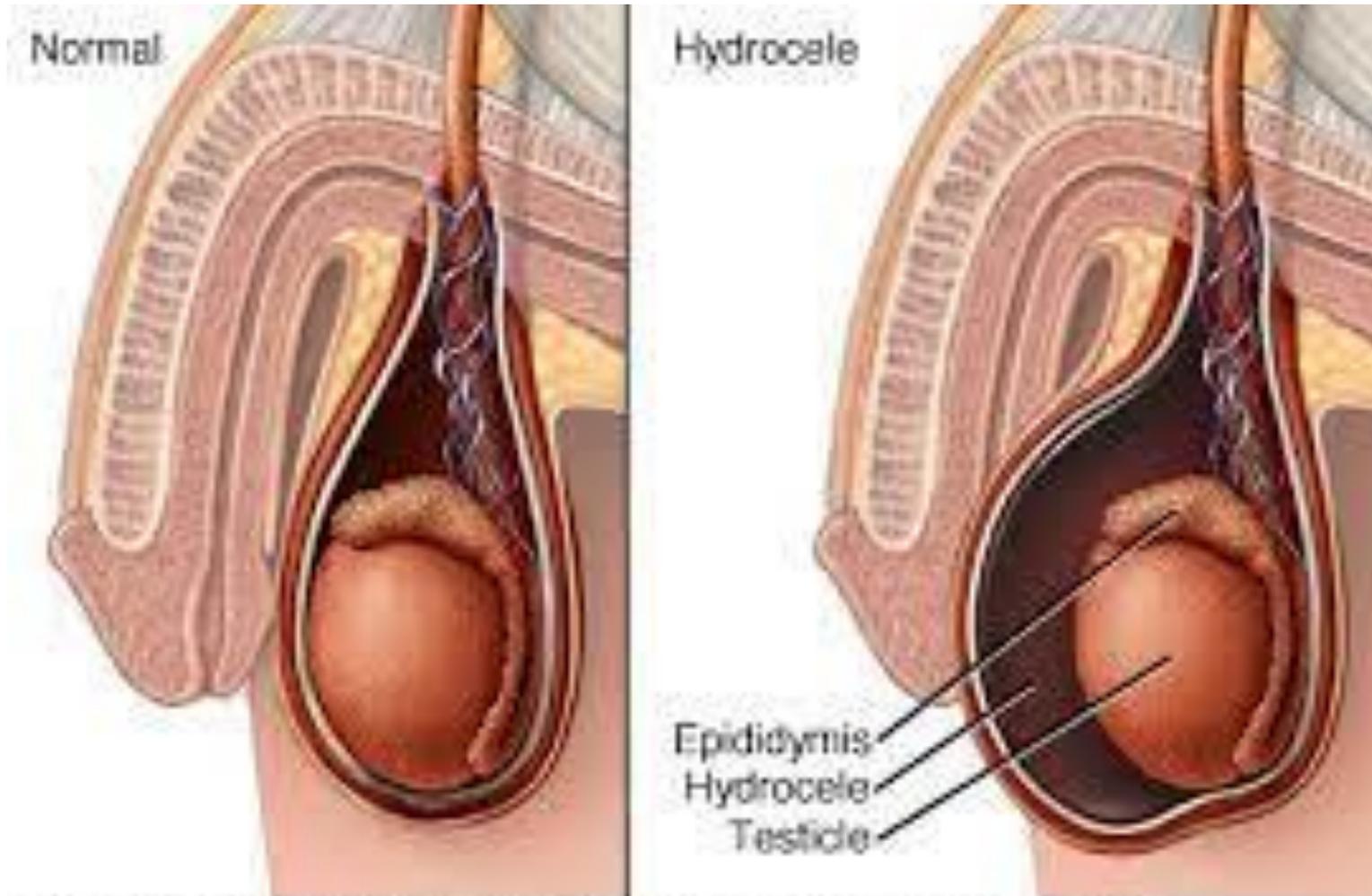

A spermatocele epididymal cyst is a painless, fluid-filled cyst of the epididymis. It can be palpated as distinct from the testis and mass.

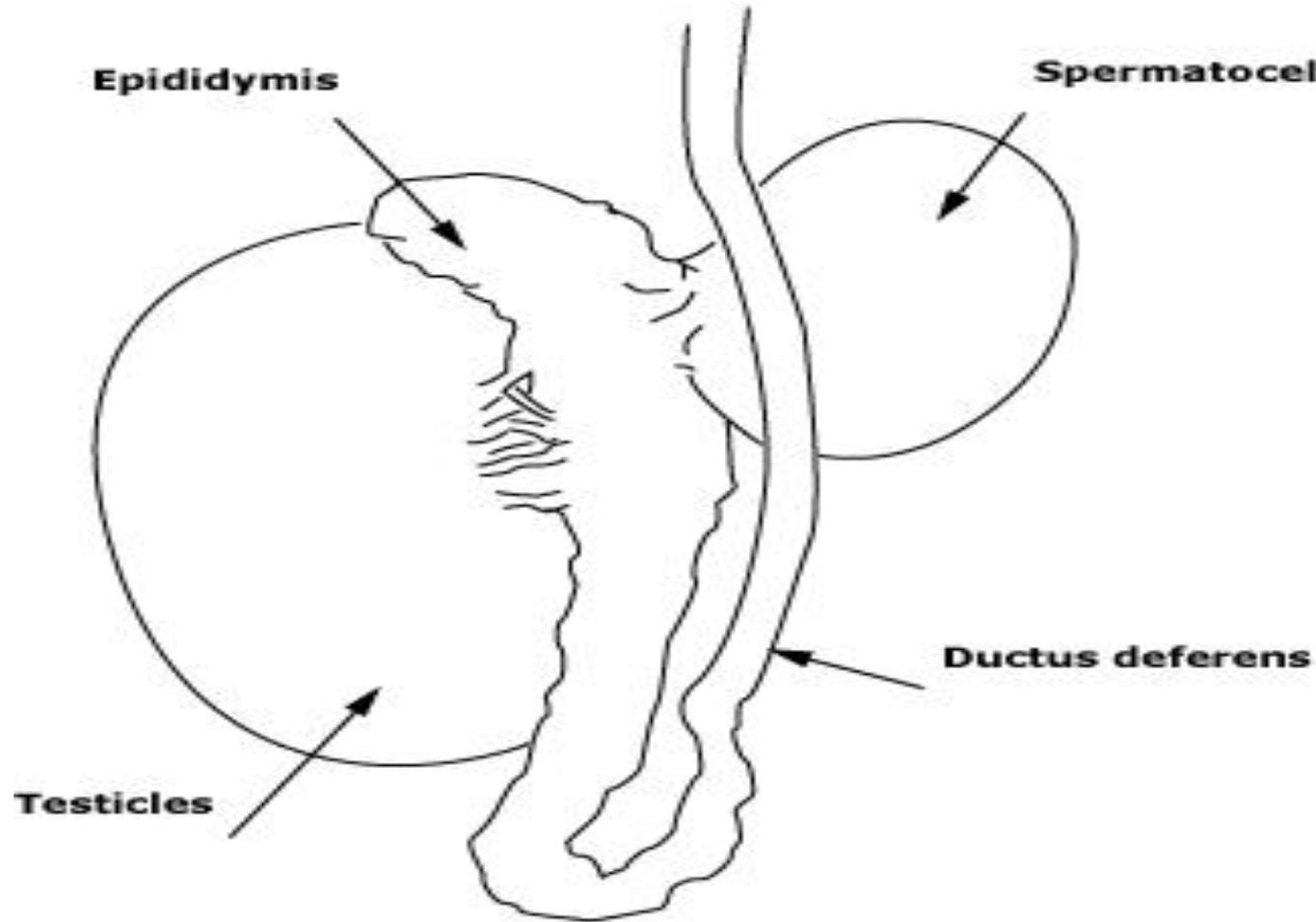

Vascular problem varicocele



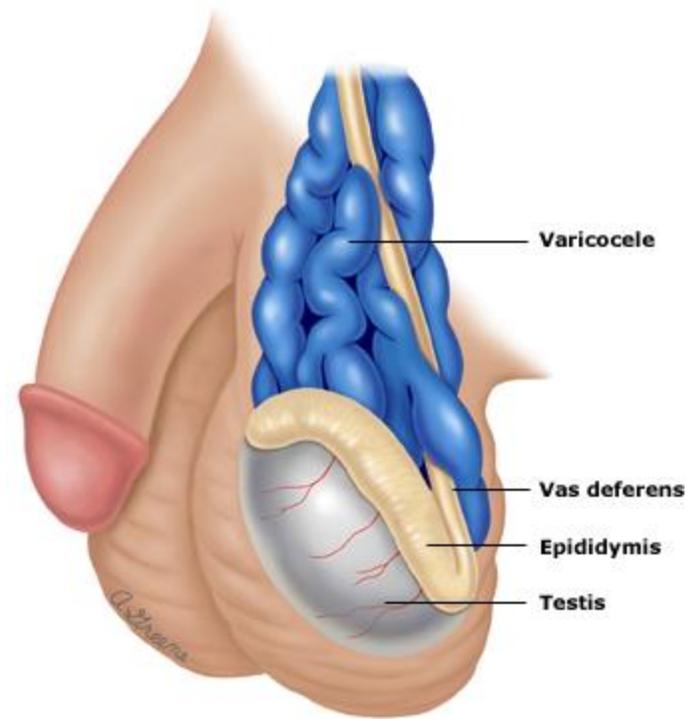

Vascular problem

Saphena varix



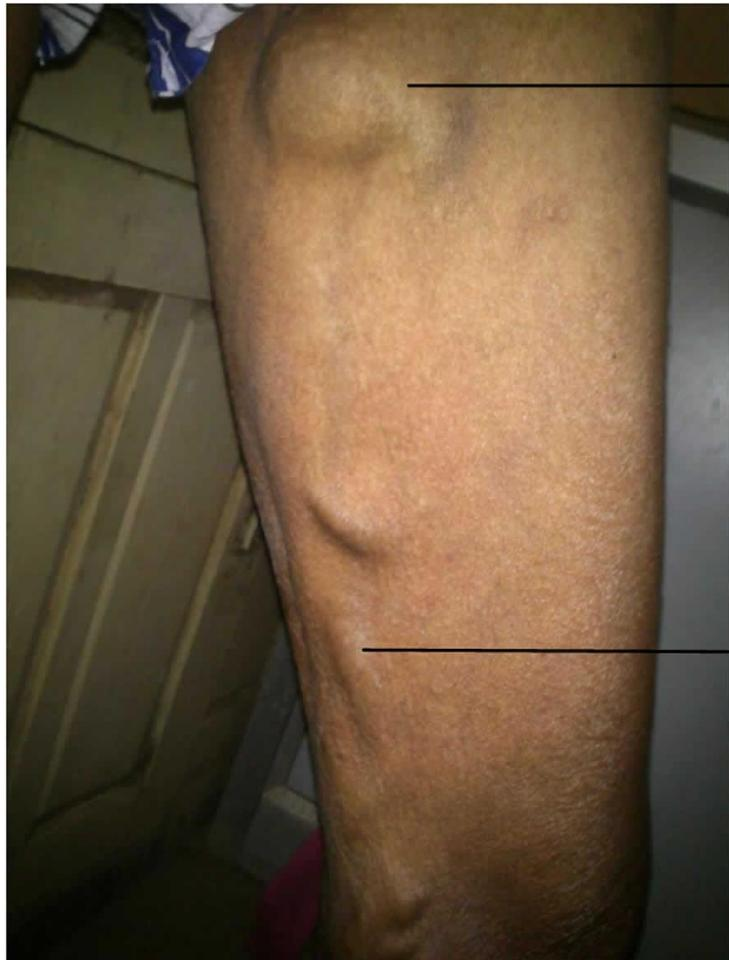

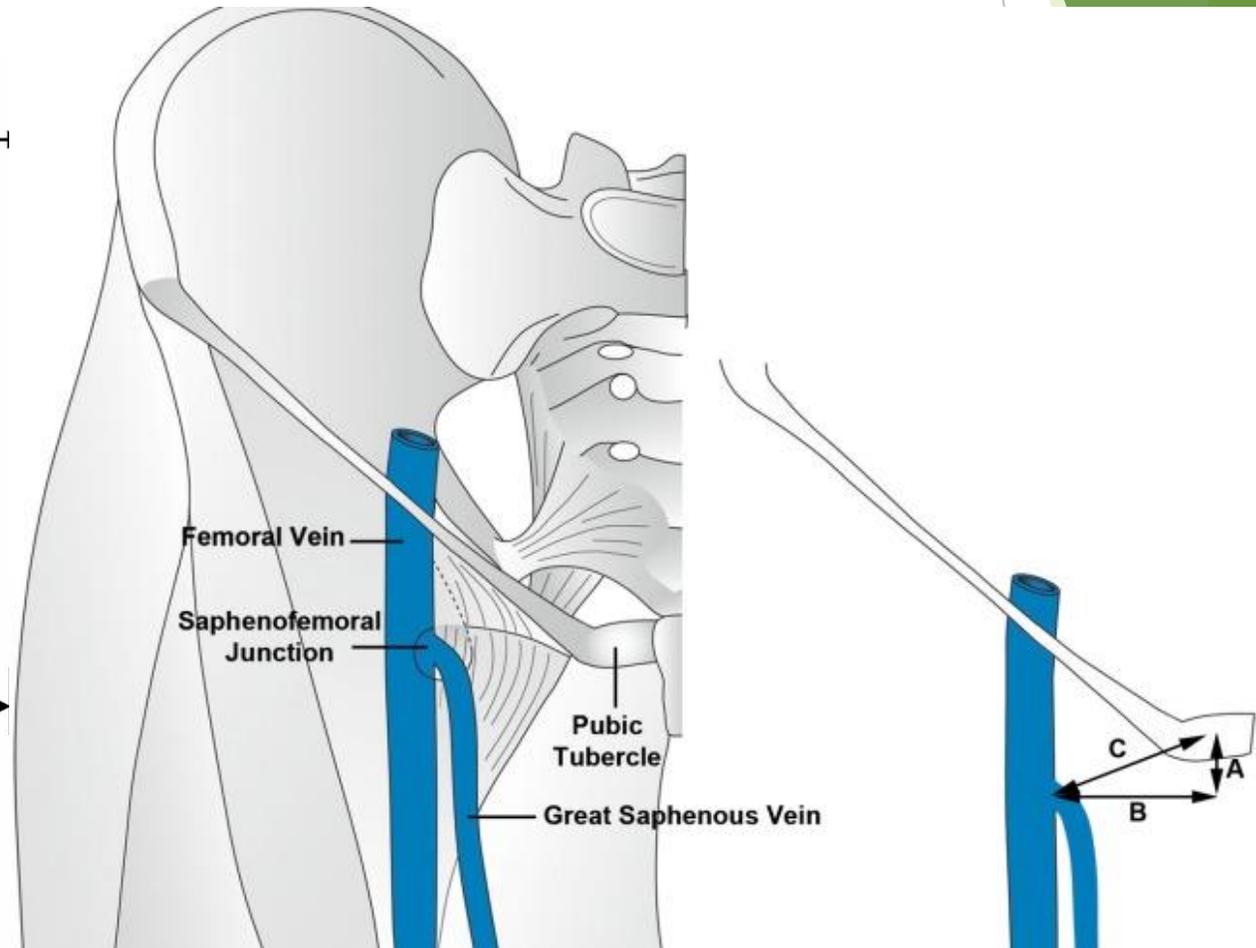

Femoral artery aneurysm



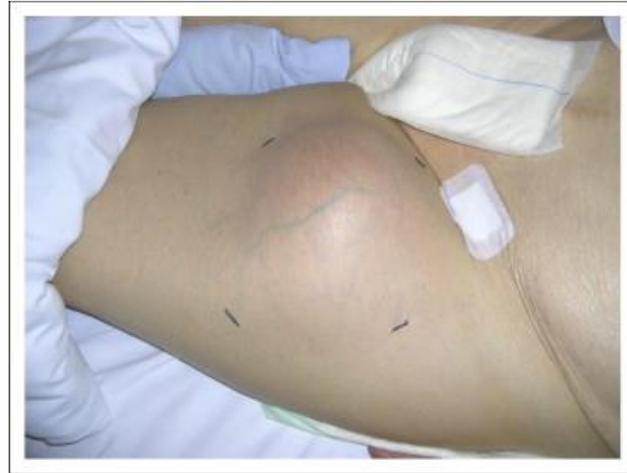

Iliopsoas hematoma



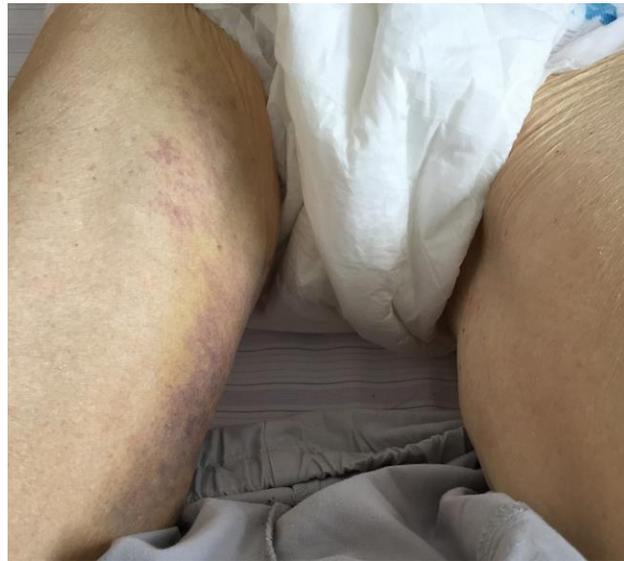

Tumor testicular cancer



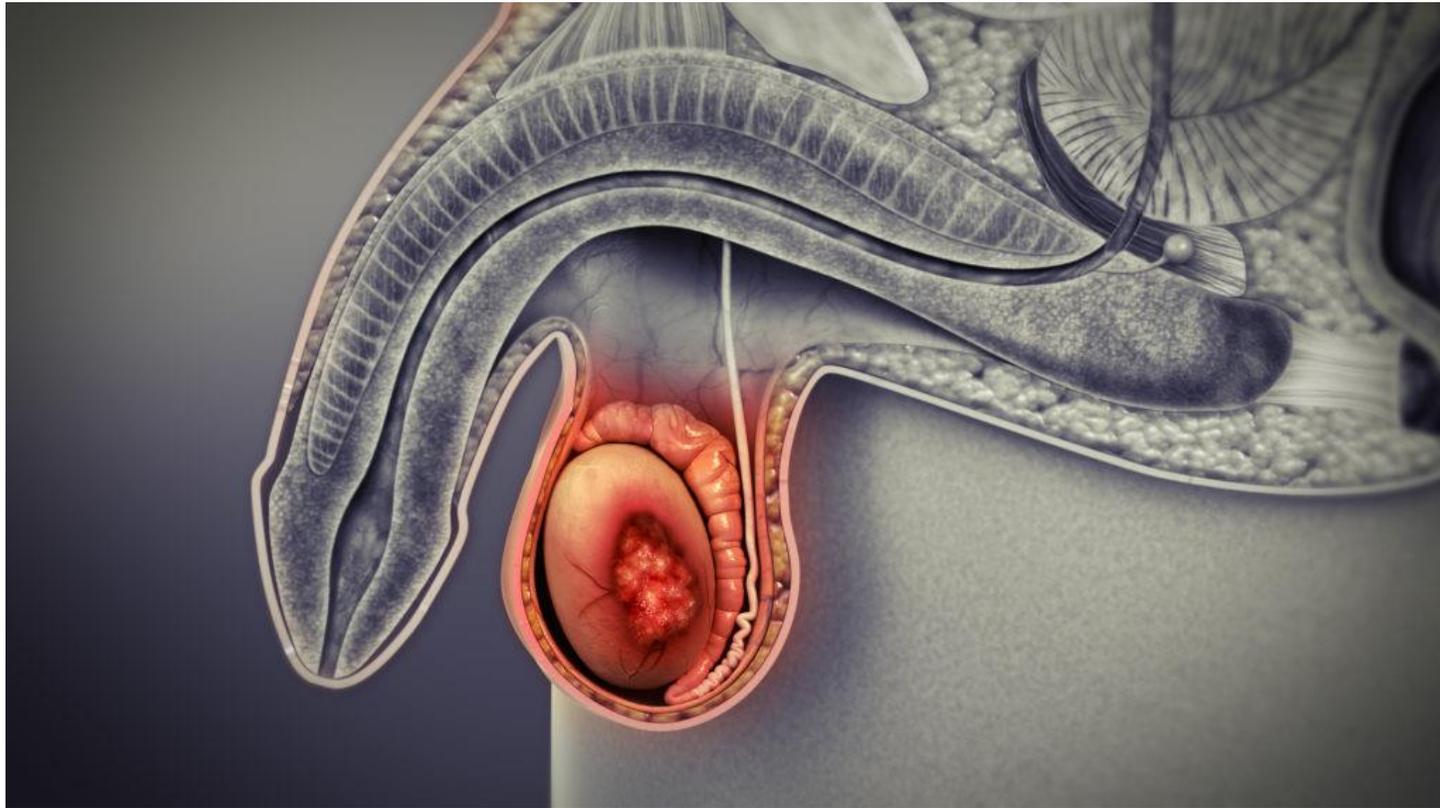

Lymph node metastasis



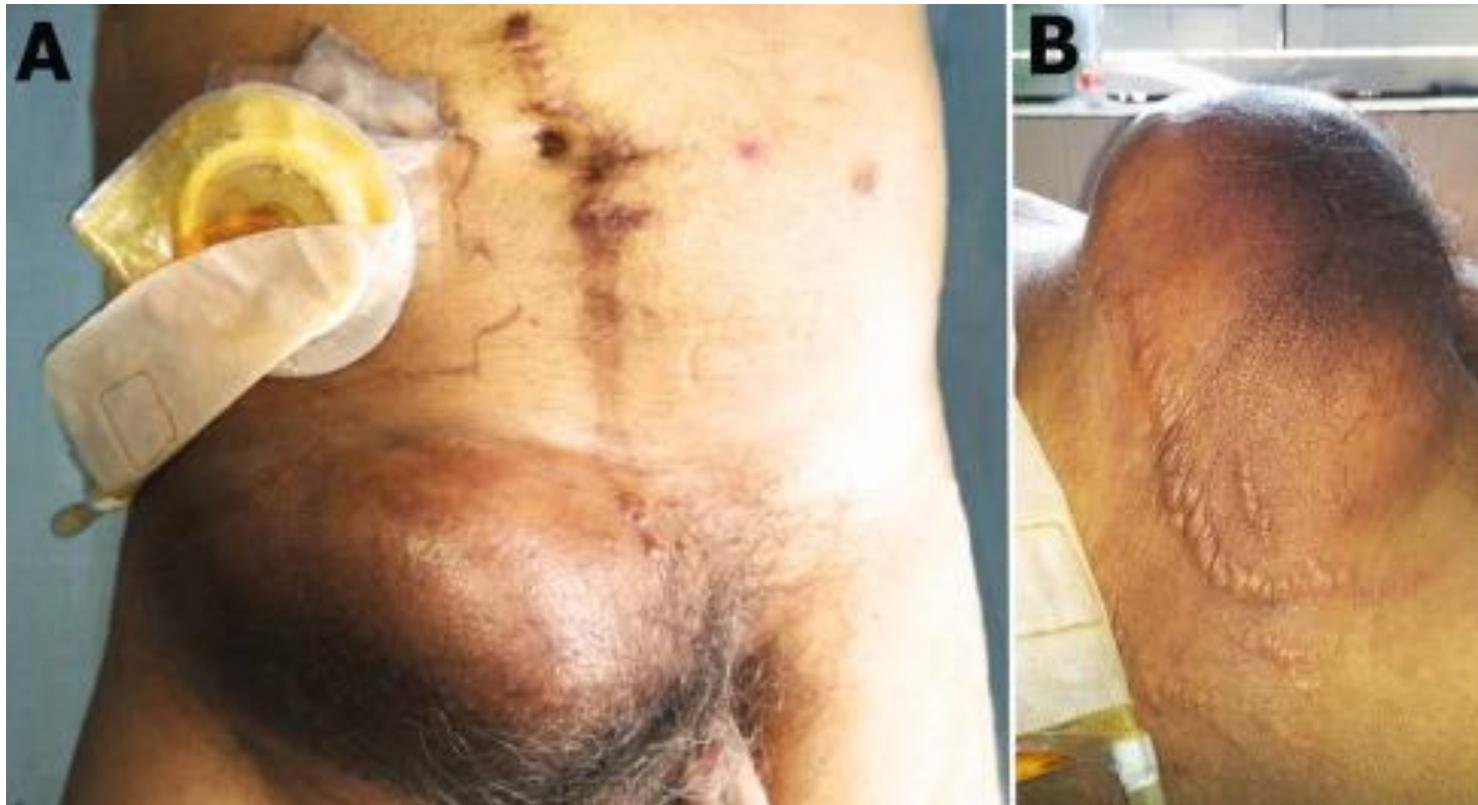

Tumor benign



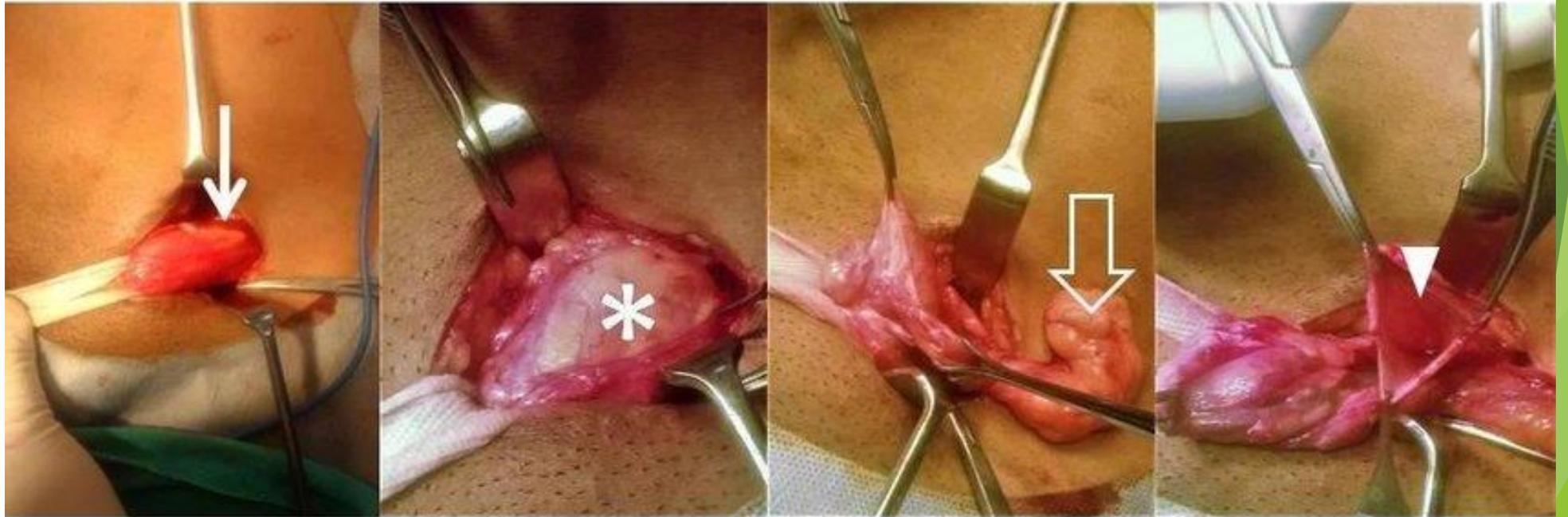

3a

3b

3c

3d

Undescended Testis



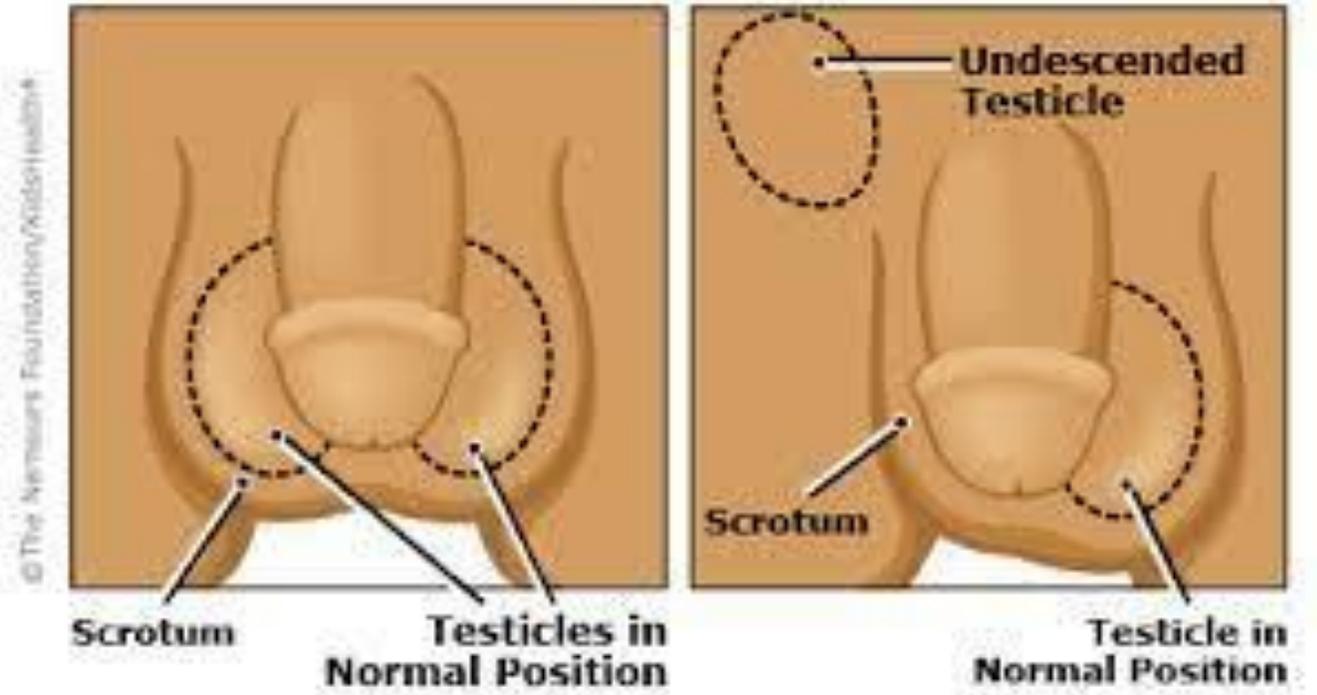

Fournier's gangrene

