Macleod final exam Wateen

DONE BY:



- 1) Not a complication of obesity? Pes planus?
- 2) what is true ?
 Brilliantly translucent ?

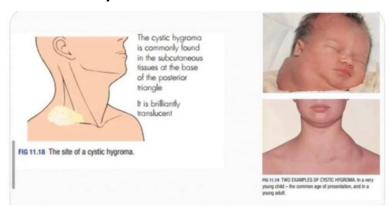

- 3) Pyoderma gangrenuosum, caused by?? حلیته Post streptococcal infection
- 4) Caused by acid fast bacteria

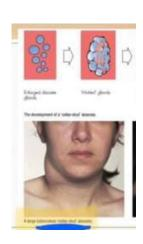

5) All of these are causes of huge splenomegaly Except: chronic myeloid leukemia myelofibrosis sickle cell anemia anemia anemia

thalassemia

- 6) False about carotid body tumor??? Mass fluctuate
- 7) Assess hyperinflated lungs in which position??? Knee-chest position Fowler position
- 8) Breast triple assessment mass !!! Clinical assessment , mammogram (اشي اله دخل بالتصوير) , Tissue biopsy
- 9) False about colorectal cancer!!
 Weight loss
 Bright red bloody stool
 Dark tarry stool
 Severe abdominal pain ?



10) هون بده الزاوية الnormal

11) False about arterial cloudication!!!Edema is present

- 12) Wrong about occlusive dvt?? High risk of pulmonary embolism
- 13) Increased TVF??? Pneumonia
- 14) All causes of hepatomegaly except:
- a. Chronic myeloid leukemia (CML)
- b. Right heart failure
- c. Secondary metastatic cancer
- d. End stage liver cirrhosis? 🗸

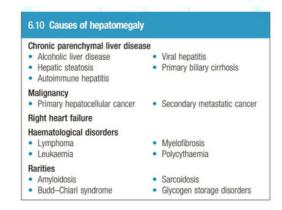

15) wrong about barrel chest? acute subcostal angle

16) في سؤال liver span decreased in ؟؟؟ Pleural effusion:!!!

Scauses of finger clubbing except (17 COPD

18) Differences between carotid artery and jugular venous pulsation ?

Varies with respiration

19) Murphy sign 20) rovsing sign 21) spleen? Notch < CRP an vital signs :: 22) first to DO? Secure your self 23) In shockable Rhythm when adrenaline is given??? After 2nd shock 24) signs of cardiac arrest , EXCEPT? Miosis 25) P in PQRST scale in history stands for ? a. Provocation 🗸 b. Pattern ما بعرف وين انذكرت بس هاى الاجابة حسب غوغل

- 26) A 28 years male who was nervous cause and will run a marathon, his temp was 39 degree and had sweating, He reach 18 mile and fall suddenly for 30 sec then woke up normally with no underlying effect ??!
- a. Ventricular tachycardia
- b. Ventricular bradycardia
- c. Orthostatic hypotension
- 27) Collapsing pulse.. Aortic regurgitation