

## Athar

## Pathology Mid

Done By:

rahaf mohammed hadeel albtoush

Designed By:

Raneem Dmour

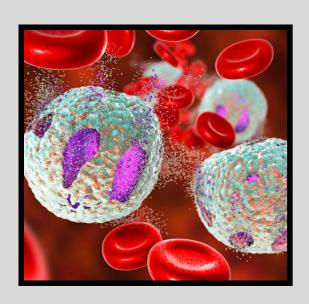

- 1) Most abundant type of inflammatory cells seen in liquefactive necrosis:
- a. Neutrophils
- b. Lymphocytes
- c. Eosinophils
- d. Monocytes

Answer: a

- 2. which the following is not correct about fibrinoid necrosis:
- a. morden of pathology
- b. deposition of fibrin-like material within blood vessel walls.
- c. It often occurs in immune-related diseases.
- d. Fibrinoid necrosis can lead to disruption of blood vessel integrity, potentially causing hemorrhage or tissue ischemia.

Answer: a

- 3. what is the definition of pathogenesis?
- A) the process by which a disease develops and progresses within the body, including the biological mechanisms that lead to the appearance of symptoms and physiological changes caused by the pathogen.
- B) the ability of an organism to resist or defend against harmful microorganisms or toxins.
- C) The study of microorganisms, which are tiny living organisms like bacteria, viruses, fungi

Answer: a

- 4. from these which the most important role in the Extrinsic pathway?
- a) Caspaces8
- b) Caspaces9
- c) Caspaces10
- d) Caspaces12

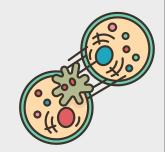

5. In the well-sutured skin wounds, strength may recover	
a) 70%-80%	
b) 20%-50%	
c) 19%-34%	
d)100%	
	Answer: a
6. All about the Myocardial Infarction are true except?	
o. All about the myodardia infarction are true except.	
a) Death: 20-30 minutes	
b) EM: 2-3 hr	
c) LM: 4-8hr	
d) Gross: 12-24hr	
	Answer: C
7. Gronuloma includes all the following except?	
a) Rheumatoid arthritis	
b) Crohns disease	
c) Acute staphylococcal infection	
d) TB	
	Answer: C
8. Most common form of necrosis?	
a) coogulativo	
a) coagulative b) Liquefactive	
c) Fat	
	Answer: a
	, and the contract of the cont
9. example about the Pathological hypertrophy	
	(5:)
hypertension in cardiomyopathy	200
	2NJ

10. All of the following is related to anatomic pathology except?

- a) Molecular pathology
- b) Neuro pathology
- c) Dermato pathology
- d) Forensic pathology

Answer: a

11. the most important action when you take a biopsy?

- a) H&E stain
- b) Special stain
- c) Molecular weight

(مش أكيد) Answer: C

12. An 8 year old boy cuts his hand on a piece of glass. Tow days later there is an open sore surrounded by swelling. His forearm is tender with red streaks extending towards the axilla. What is the most likely diagnosis?

- a) Inflammatory lymphadenopathy
- b) Reactive lymphadenopathy
- c) Lymphangitis
- d) Lymphadenitis

Answer: C

13Cachexia: it's a pathologic state characterized by weight loss, muscle Satrophy, and anorexia. So what is the responsible for this situation

**Answer: TNF** 

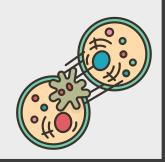

14. Not of proapoptotic proteins? A-Bak **B-Bax** C-BCL-2 Answer: C 15. First step in healing is? A-inflammation **B-ECM** deposition C- blood clot formation **D-** remodeling E- formation of granulation tissue Answer: C 16. What changes happen in Uterus during pregnancy? A-hypertrophy only **B-Hypertrophy and Hyperplasia C-hyperplasia only D**- apoptosis Answer: b