

RS- Anatomy

Archive

Lecture 1

Medical card .

Name _____

Date of b

Gender _____

Address _____

Date of call _____

Collected By :

Ahmad Adnan

Ahmad Qawasmi



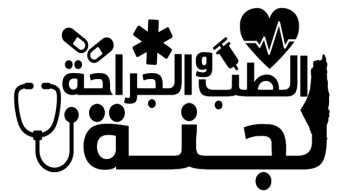

Q1: angle of Louis (sternal angle) is located at :

- A intervertebral discs between 4 and 5 vertebra
- B intervertebral discs between 5 and 6 vertebra
- C intervertebral discs between 3 and 4 vertebra
- D directly at 4 vertebra

ANS: A

Q2: one of the following are true regarding intercostal nerves:

- A between internal and external intercostal muscles
- B lies inferior to the intercostal artery
- C Superior to the intercostal vein

ANS: B

Q3: Which muscle of the following extends from the rib tubercle behind to the costochondral junction in front:

- A subcostals muscle
- B internal intercostal muscle
- C innermost intercostal
- D external intercostal muscle

ANS: D