

RS- Anatomy

Archive

Lecture 2

Medical card .

Name _____

Date of b

Gender _____

Address _____

Date of call _____

Collected By :

Ahmad Adnan

Ahmad Qawasmi



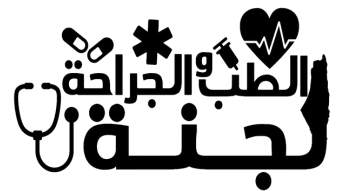

Q1: first posterior intercostal vein drains into

- A: Brachiocephalic vein
- B: superior intercostal vein
- C: azygos vein
- D: accessory hemiazygos

ANS: A

Q2: the 3rd posterior intercostal artery arise from

- A internal thoracic artery
- B highest intercostal artery
- C ascending cervical
- D superior intercostal artery

ANS : B+D

Q3: All of the following is true regarding internal thoracic artery except:

- A descends vertically lateral to the sternum
- B Superficial epigastric artery is terminal branch
- C ends in the 6th intercostal space
- D superior epigastric is terminal branch

ANS: B