Mini-osce archive

Rouh-Group D

Forensic medicine and toxcology

Done by Boshra Al-omoush
Abdelraheem alawneh



Identification;

I-X-ray for FEMALE, one is true:

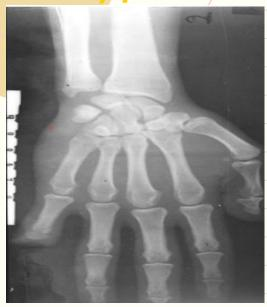

A)above 21
B)she can not married,under 18
C)she can not vote
D)can not estimate her age
E)Age of execution,If she makes
Any crime needs execution

Ansewer:E

2-Use it in identification for?

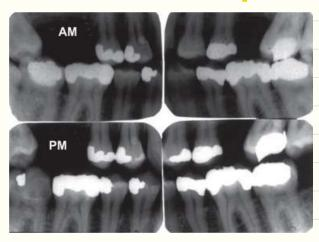

A)positive person identification
B)age of person
C)sex of person

Ansewer:A

3-Method used in identification:

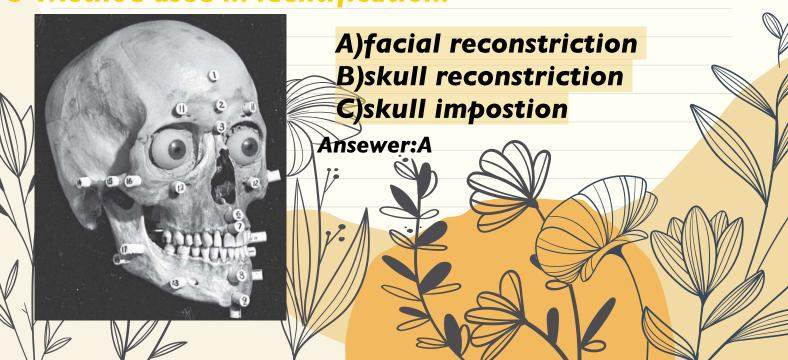

Child abuse;

4-Child with this truma coming to you after 5 days, Telling authorities is:

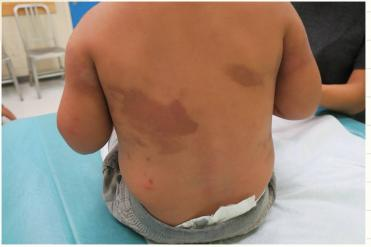

A)elective
B)forbidd
C)depends on medical state
Of child
D)Mandatory

Ansewer:D

Asphyxia&Drowning;

5-One is true about this sign:

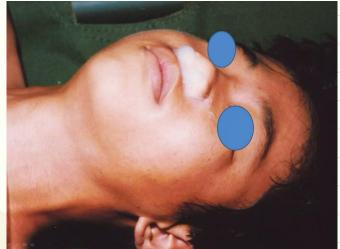

A)probably sign of drowning B)once wipe it, will not appear C)it has odour D)its due forcful deep inhalation under water

Ansewer:D

6-one is false regarding sign:

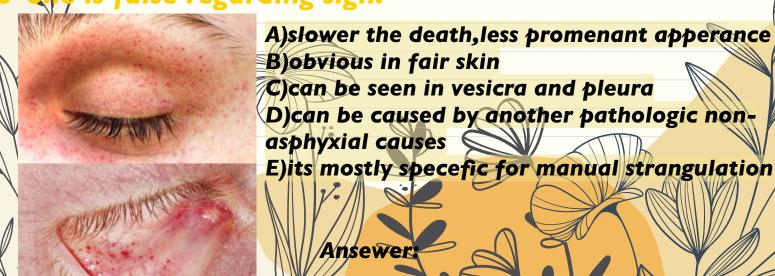

7-this finding seen with other sign mentioned(petechial hemorrhage), mechanism of these signs?

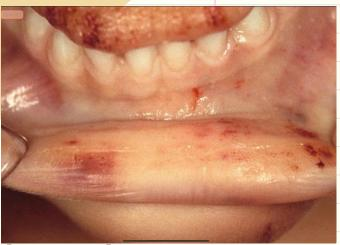

A)compression
B)cut
C)non of the above

Ansewer:A

8-True about the type of asphyxis:

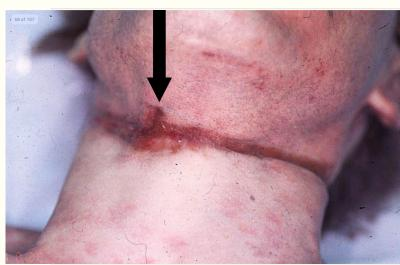

Ansewer:

A)hyoid bone fracture is common with hanging B)ligature mark seen in n strangulation as homeidal manner

C)damage and contused to underlying tissue
D)commonly seen in manual strangulation

Wounds;

9-mechanism?

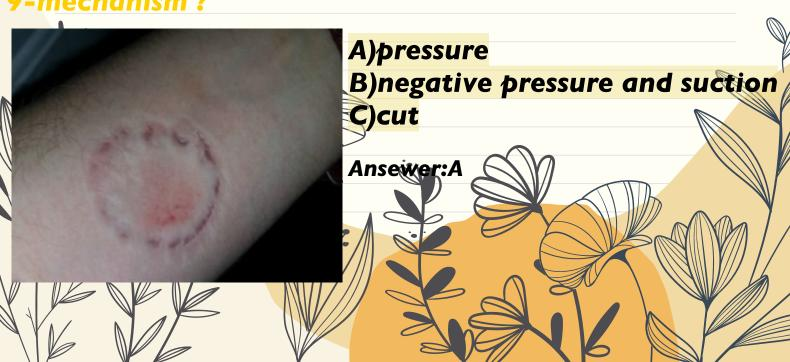

9-Type of the wound?

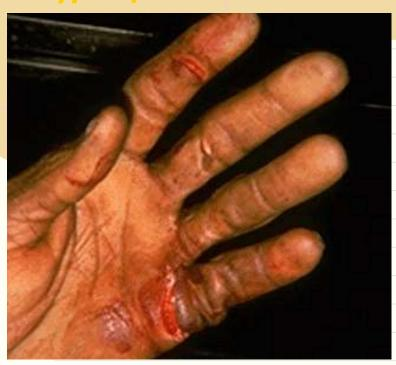

A)defensive wound B)offensive wound C)fabricated wound

Ansewer:A

10-What the correct to be included in PRIMARY REPORT:

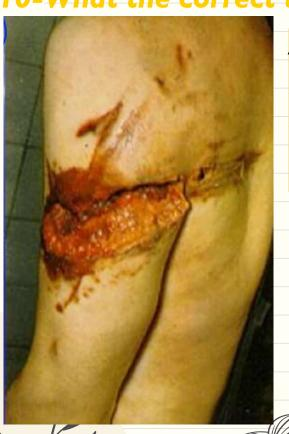

A)incubatory time above 21 days B)Dangerous wound C)two seprated wounds D)intermediary wound E)happened from left to right

حسب جواب الدكتورة مع انه مش مقنعAnsewer:E

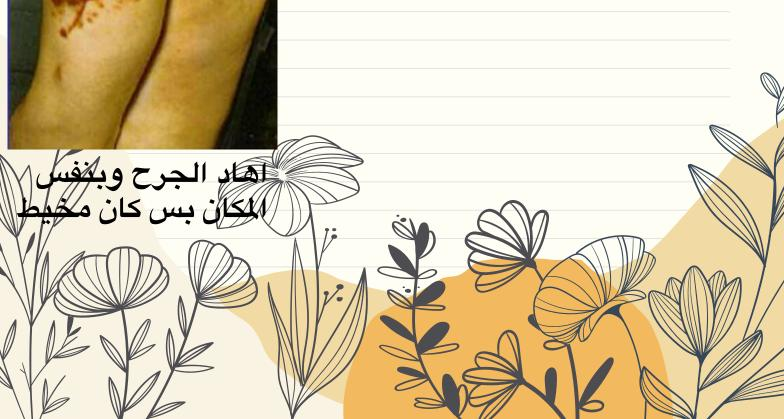

II-it caused by:

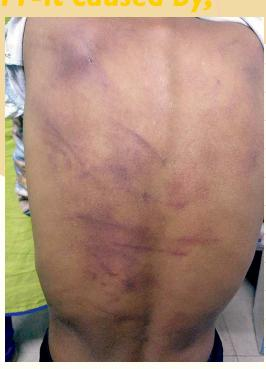

A)elongated blunt object B)sharp force C)puncture blunt object

Ansewer:A

12-Type of wound:

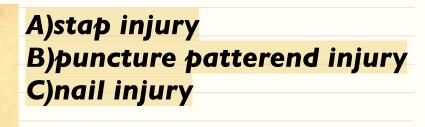

Ansewer:B

Corrosive; 13-Child ingested caustic agent and came after 5 days, managemnt?

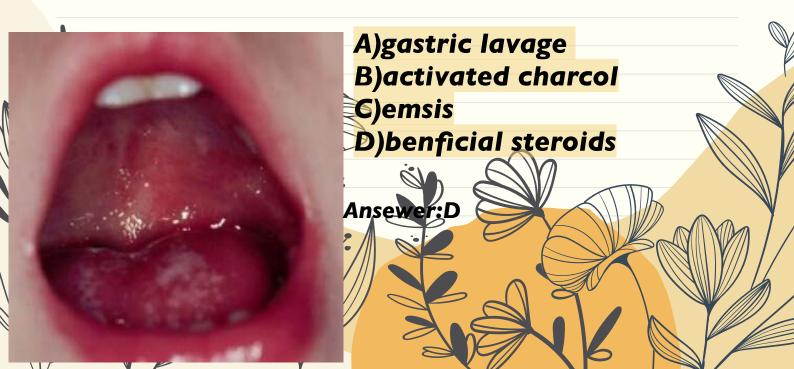

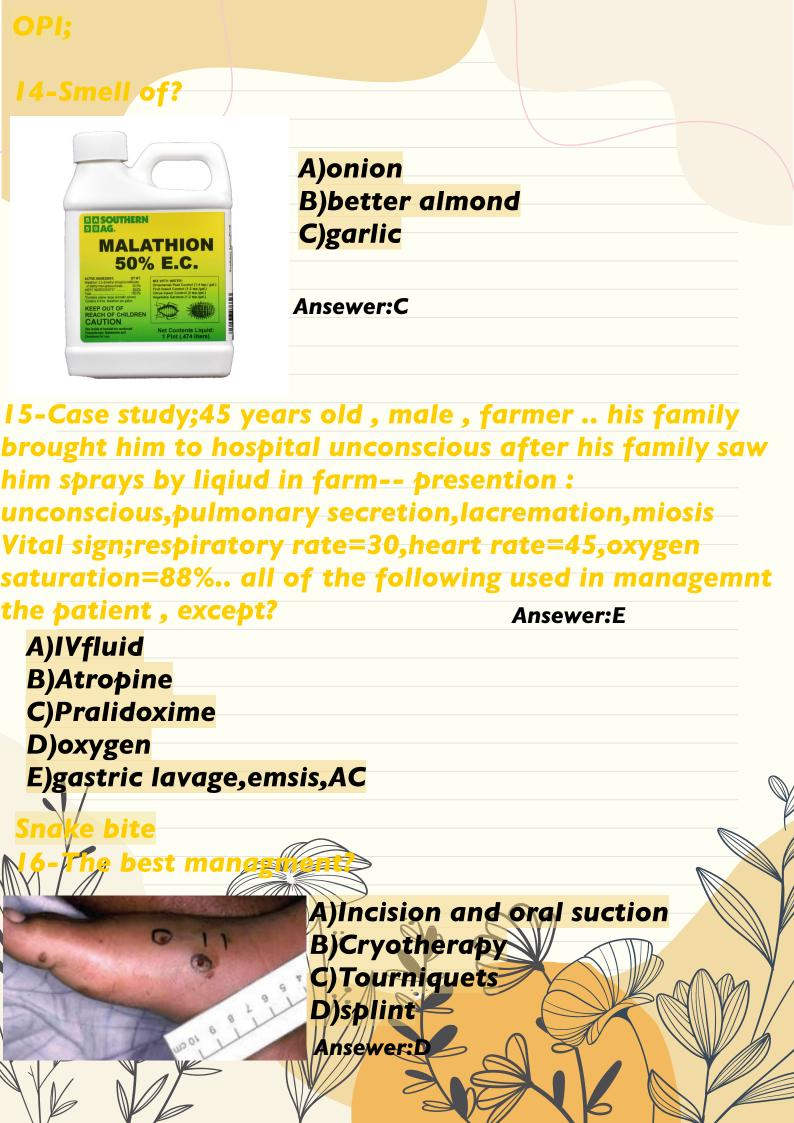

General toxicology and treatment

17- 26 years old female ingested her father's pills (antiplatelet drug) in large doses and came to hospital after 6 hours, the best managment:

A)forced alkaline diuress

B)emsis

C)hemodialysis

D)activated charcol

E)gastric lavage

Ansewer:A

Abortion;

18-Jalap planet used in:



A)purgative in abortion B)theraputic abortion C)poisoning

Ansewer:A

Death certifcate;

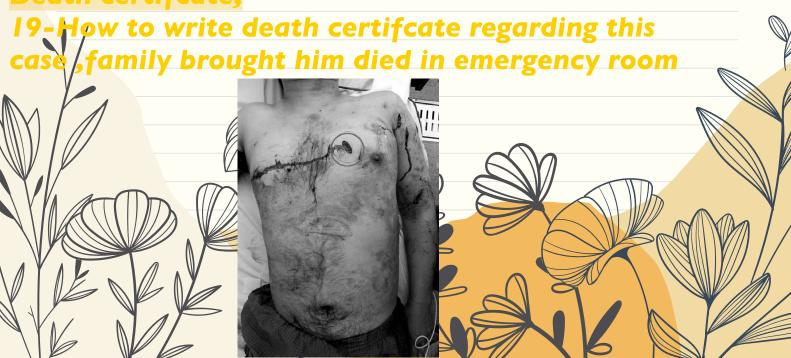

A)emergency doctor writes its due to hemorrhagic shock

B)forensic doctor writes its the manner of death is circulatory failure

C)emergency doctor writes it quickly due to aggrasive behavior of family

D)emergency doctor referes the case to forensic medicine and writes its due circulatory failure E)forensic doctor by external examination writes its due circulatory failure due to hemorrhagic shock due to stapping

Ansewer:

Paracetamol;

20-the method used in:

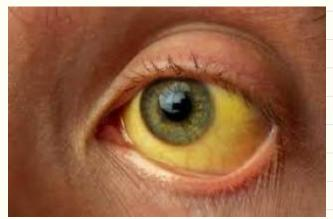

A)NAC
B)gastric lavage
C)hemodilysis
D)emsis
Ansewer:A

Death and Postmortem changes

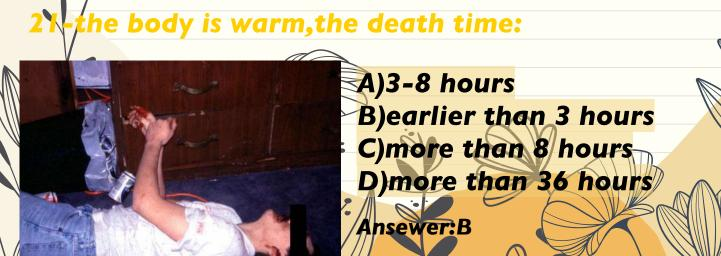

22- happened in;

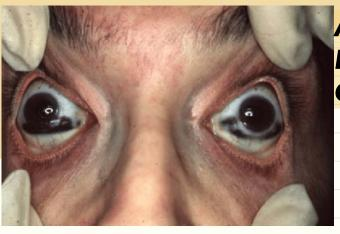

A)early PM,its called tache noir B)petechial hemorrhage C)late PM

Ansewer:A

Co poisoing

23-In cold december night,5 family members came to hospital with weak muscle, headache after they uses kerosene heaters...what is correct?

A)its due influnza
B)antidote is oxygen
C)food posioning

Ansewer:B

24-one sentence is TRUE:

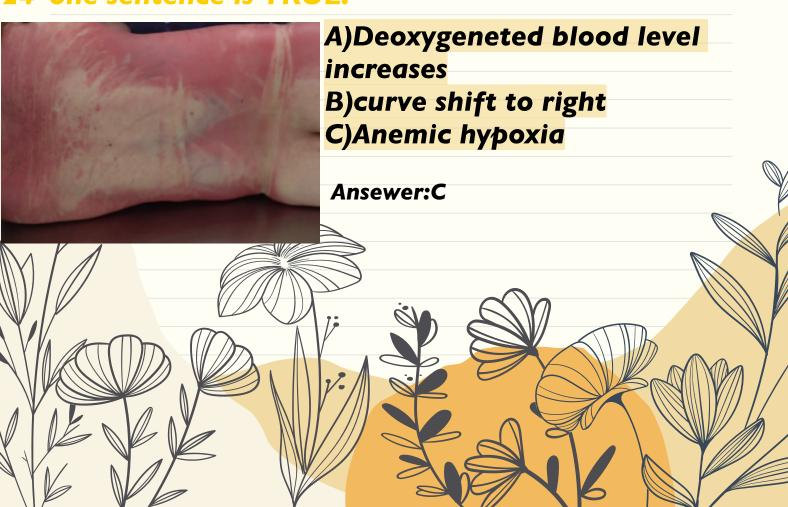

Firearm injury;

25-one is TRUE regarding fire mark

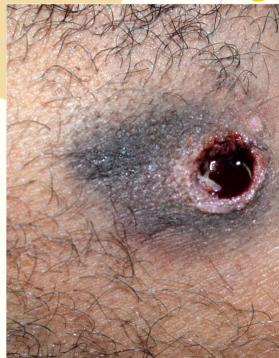

A)Direction of firing B)all firing mark can be wiped

Ansewer:A

26-one is true:

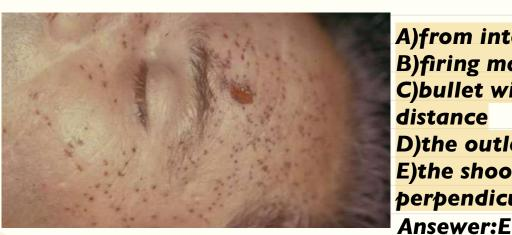

A)from intermediate distance
B)firing mark can be removed easily
C)bullet wipe can be seen from this
distance
D)the outlet is mostly regular
E)the shooting is mostly
perpendicular

27-Firing arm in temporal bone

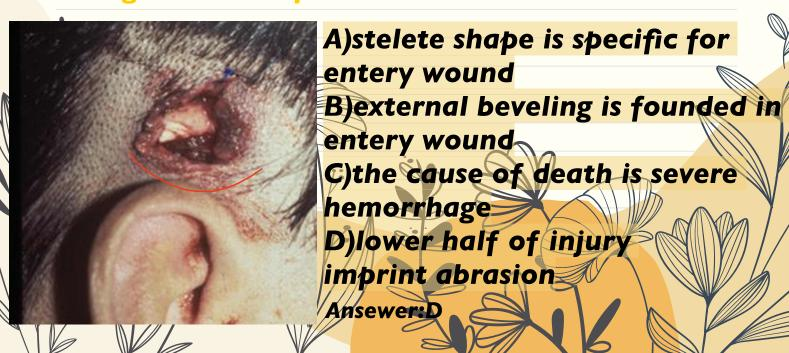

Animal poisioning; 28-The toxin here is:

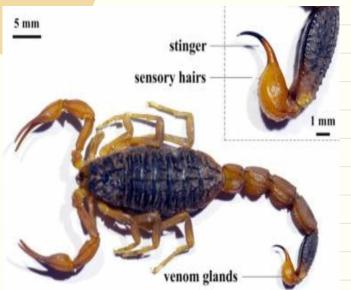

A)desending paralytic B)neurotoxic C)vasulotoxic

Ansewer:B

Methanol;

29-mechanism of action of alcohol in methanol

A)enhance methanol metabolite
B)decrese methanol metabolite
C)increase absorption of methanol

Ansewer:B





I - The best method in GI decontamination?

- A)emsis
- **B)AC****
- C)Gastric lavage
- D)Gut dialysis

2-Histiuation mark is?

- A)cut wound**
- B)fabricated wound
- C)defensive wound

3-unreliable historians?

- A)victum suicide **
- B)mental retardation
- C)all poisioned patient
- D)children
- E)relatives

4-mechanism of action of NAC?

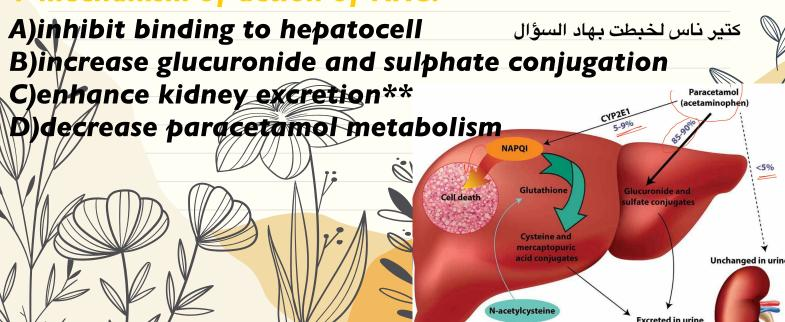

(non-toxic)

5-Emphysma aquosum is?

A)sure sign of drowning**
B)probably sign of drowning
C)not a sign of drowning

6-goose skin is?

A)drowining B)immersion**

7-all of the following are charcterstic for non-

A)no splash marks B)sharply demarceted C)variable burn depths**

8-true about paraetamol Hepatotoxic

9-false statement:

Patients always correctly name of the drug they



Primary report

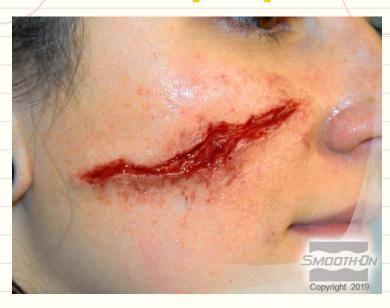

كانت صورة قريبة من هاي وجوابها جرح قطعي مع خدش كان وعلى الوجه وباقي التفاصيل

