

# pathology

---

## Archive

## Lecture 5

Medical card

Name \_\_\_\_\_

Date of b \_\_\_\_\_

Gender \_\_\_\_\_

Address \_\_\_\_\_

Date of call \_\_\_\_\_

Corrected By :

**عبدالعزیز علی**

Designed By :

Raneem Dmour



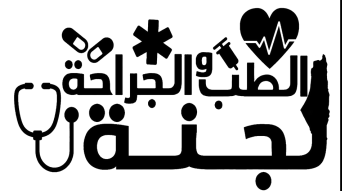

1. An 8 year old boy cuts his hand on a piece of glass. Two days later there is an open sore surrounded by swelling. His forearm is tender with red streaks extending towards the axilla. What is the most likely diagnosis?

- a) Inflammatory lymphadenopathy
- b) Reactive lymphadenopathy
- c) Lymphangitis
- d) Lymphadenitis

Ans:c

2) All of the following is steps of acute inflammation except:

- a) recognition
- b) recruitment
- c) edema
- d) termination

الطب والجراحة

Ans:c

3) All of the following is chronic disorders except:

- a) arthritis
- b) asthma
- c) atherosclerosis
- d) pulmonary fibrosis
- e) septic shock

Ans:e

4) All of true about exudate except:

- A) high protein level
- B) low protein level
- C) Great ratio of LDH
- D) High specific gravity

Ans:b