Pediatric Group 3 Mini OSCE

- 1.<mark>Hematology</mark>
- a) What is the sign shown?
- b) MCV?
- c) hematocrit level?

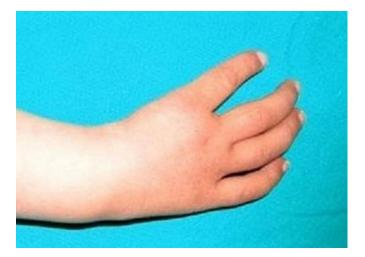

2.<mark>Development</mark>

- a) What is the skill shown?
- b) Age of development:
- c)fine motor skill:
- d) a game that she can play:

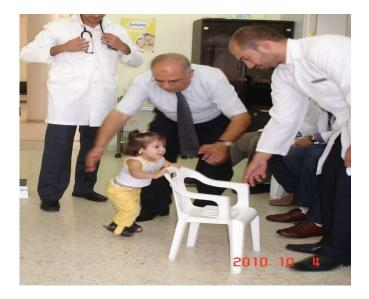

- 3.<mark>devolopment</mark>
- a) development age:
- b) what is shape she can copy?
- c) 3 social skills:
- d) to what number she can count?



4.Endocrine

patient with this sign and very low vit D, write 4 findings you can see on Physical exam

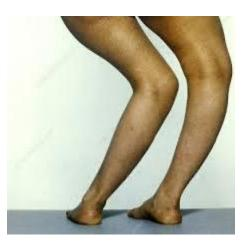

5. Chromosomal Anomalies

a) write two dysmorphic features:

b) what is anomaly they will have?

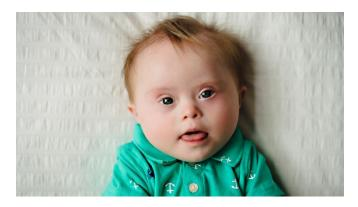

6.<mark>Neonate</mark>

35week gestational age infant admitted for sepsis and jaundice his mother blood group be negative and he is b positive, coombs test is positive



a) According to the criteria of exchange transfusion at which level of bilirubin should we exchange?

- b) Mention a serious neurological complication?
- c) Mention two long term complication?

Lecture: Malabsorption



Malabsorption

What is your diagnosis ? • Acrodermatitis enteropathica

*What's the Most likely nutrient to be deficient?

 \circ Zinc

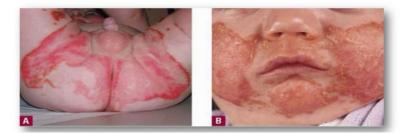

8. Hematology

hx of abdominal mass

- a) what's the finding shown?
- b) diagnosis?

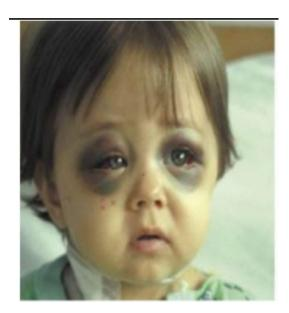

9. <mark>Neonate</mark>

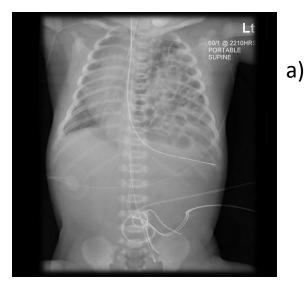

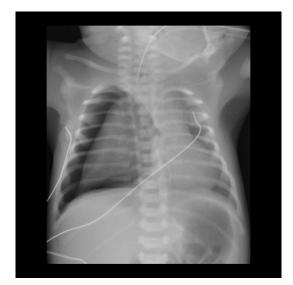

diagnosis for each one?

b) what is the immediate management for each?

10. Nephrology

dipstick test pic in a UTI case for a hyperactive baby that weight 8.3kg

a) two findings that can be seen:

b) fluid maintenance for him:



11.Immunization

A 12 months male baby has itchy rash

a) can he take any vaccine and when?

b) two complications?

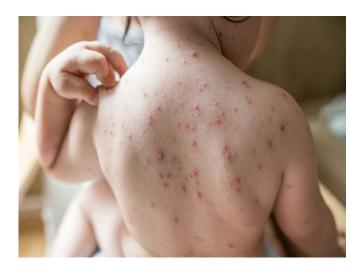

12. <mark>GI</mark>:

RUQ pain with vomiting, diarrhea

And elevated in alkaline phosphatase

a) diagnosis:

b) blood test:

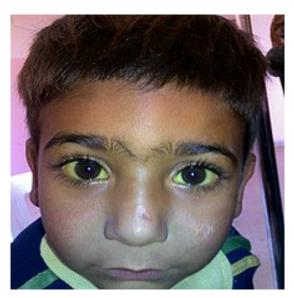

13. respiratory: 12 years old patientwith wheezing, cough and high fever39c

a) Diagnosis:

b) Organism:

c) Tx:

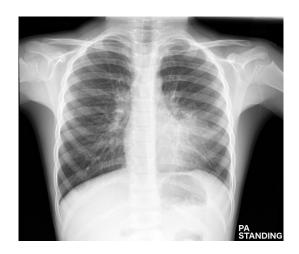

OSCE

1) case discussion: 8 months old patient presented with grunting and nasal canula.

a)Sign of respiratory distress , Management:

b) If the child x-ray was normal what is your diagnosis

And treatment?

c) Indication for ICU

d) If they called you to the ICU what physical examination should you do for him ?

2) Taking a history

9 months old patient presented with abnormal movement