### Right orbit: frontal view

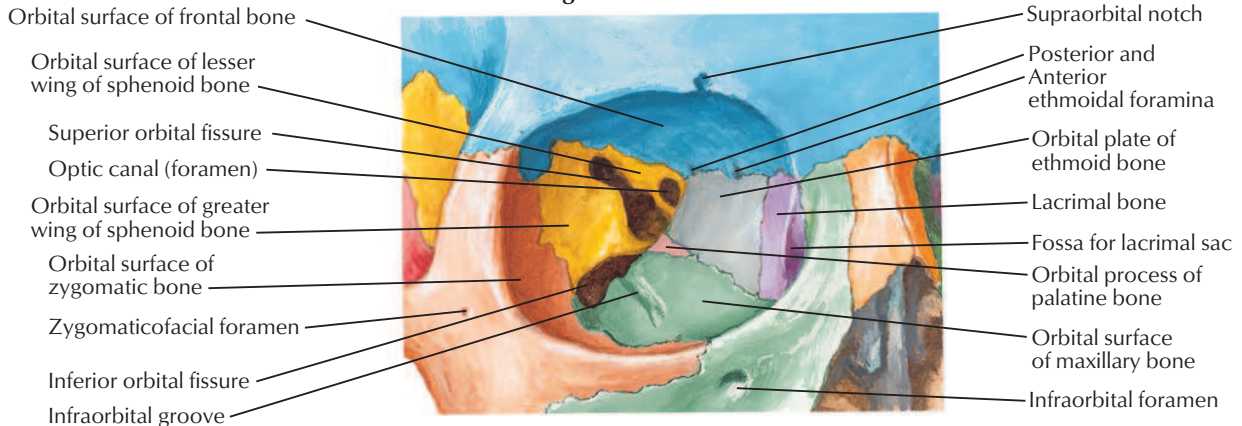

# Skull: Lateral View

See also [Plates 14, 15, 22](#)

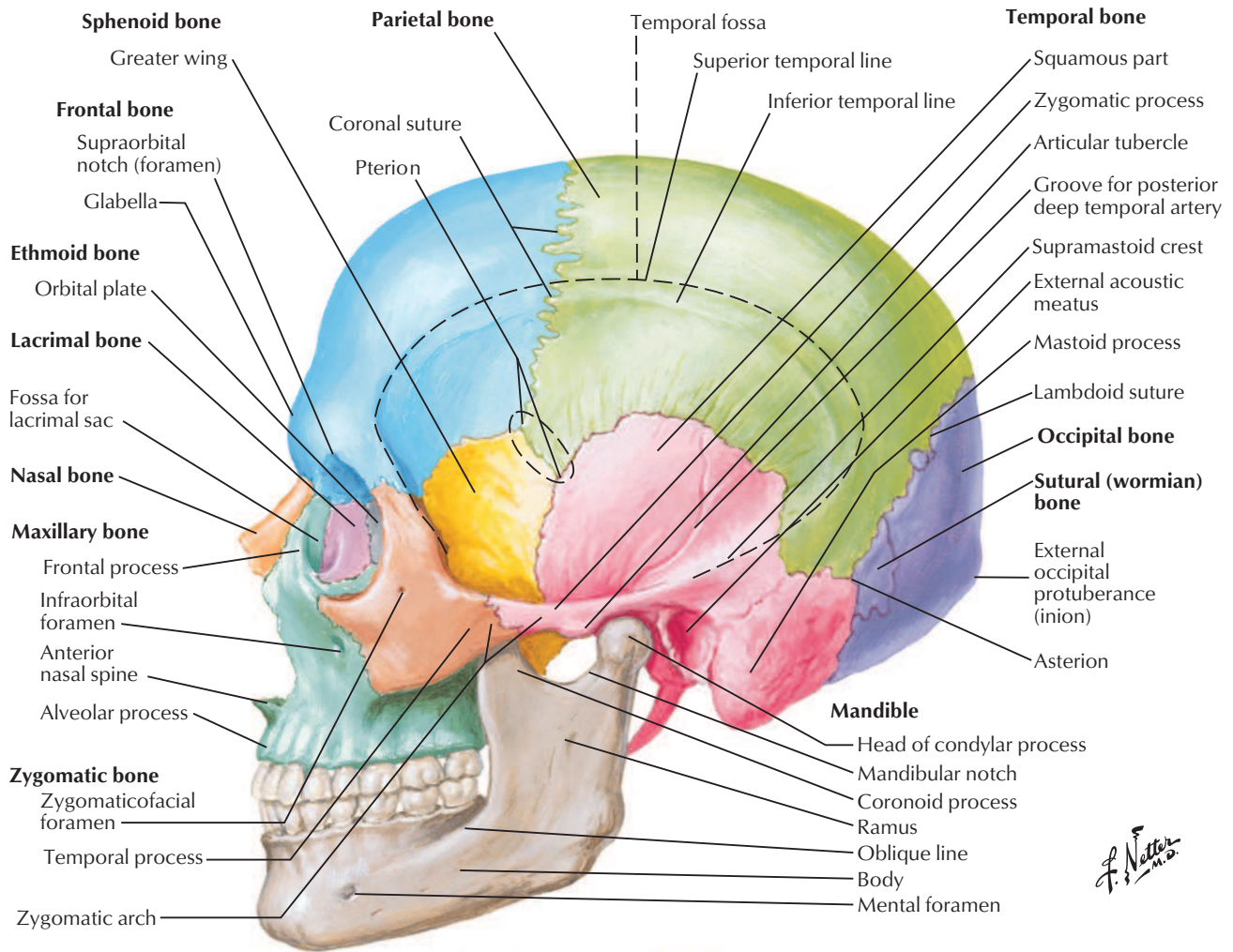

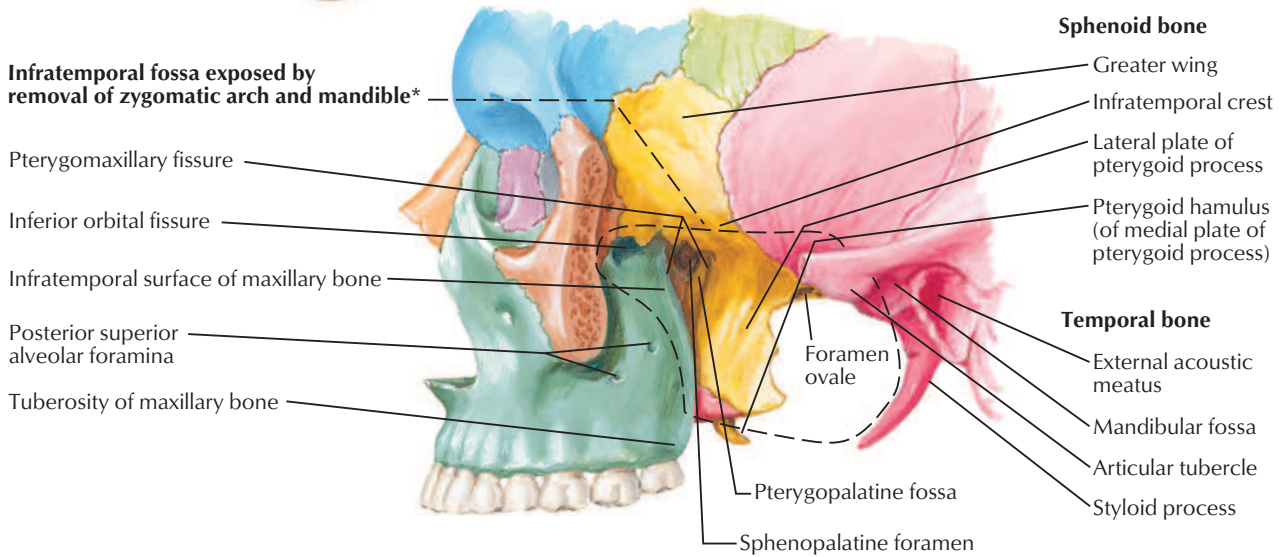

\*Superficially, mastoid process forms posterior boundary.

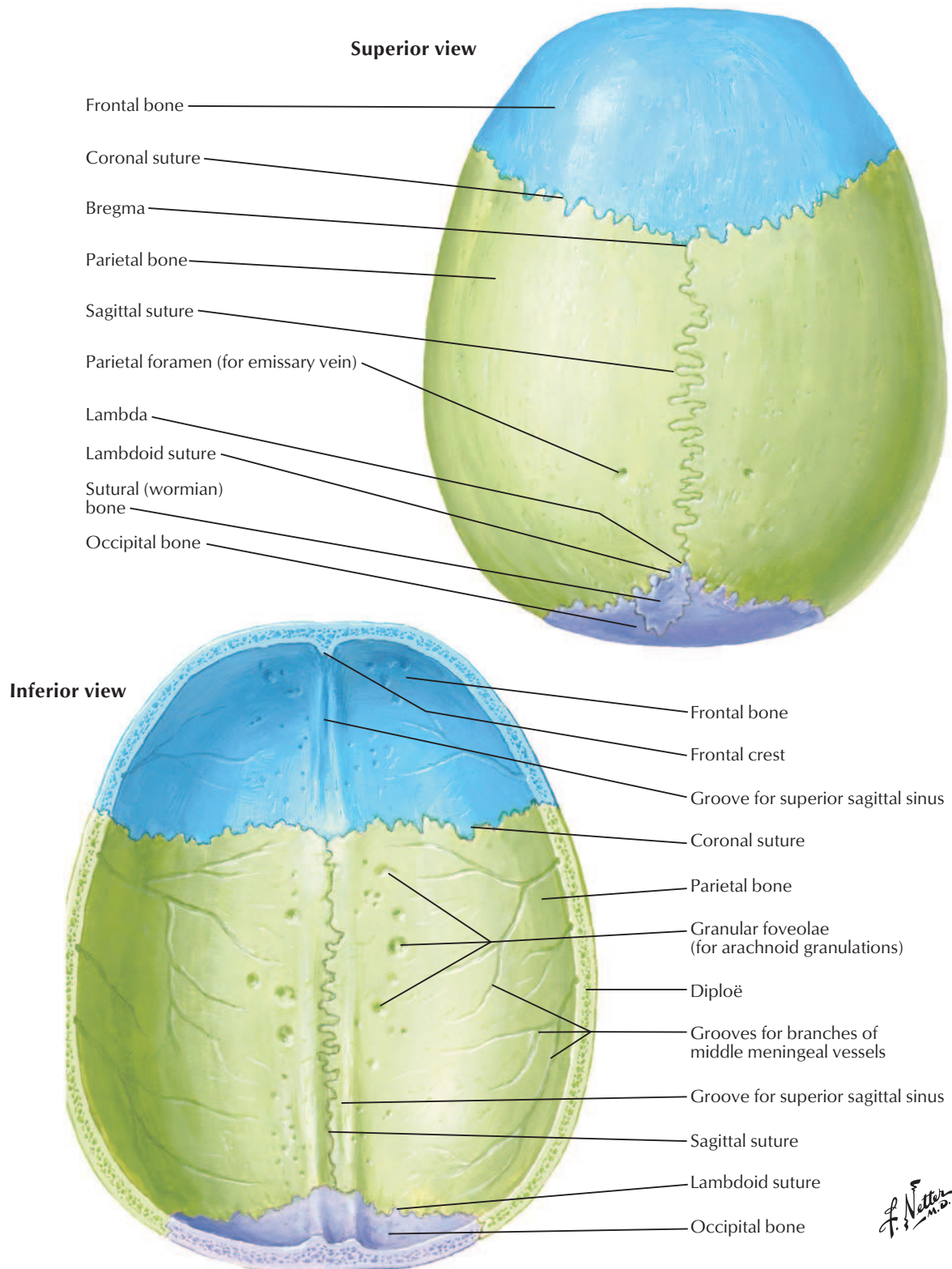

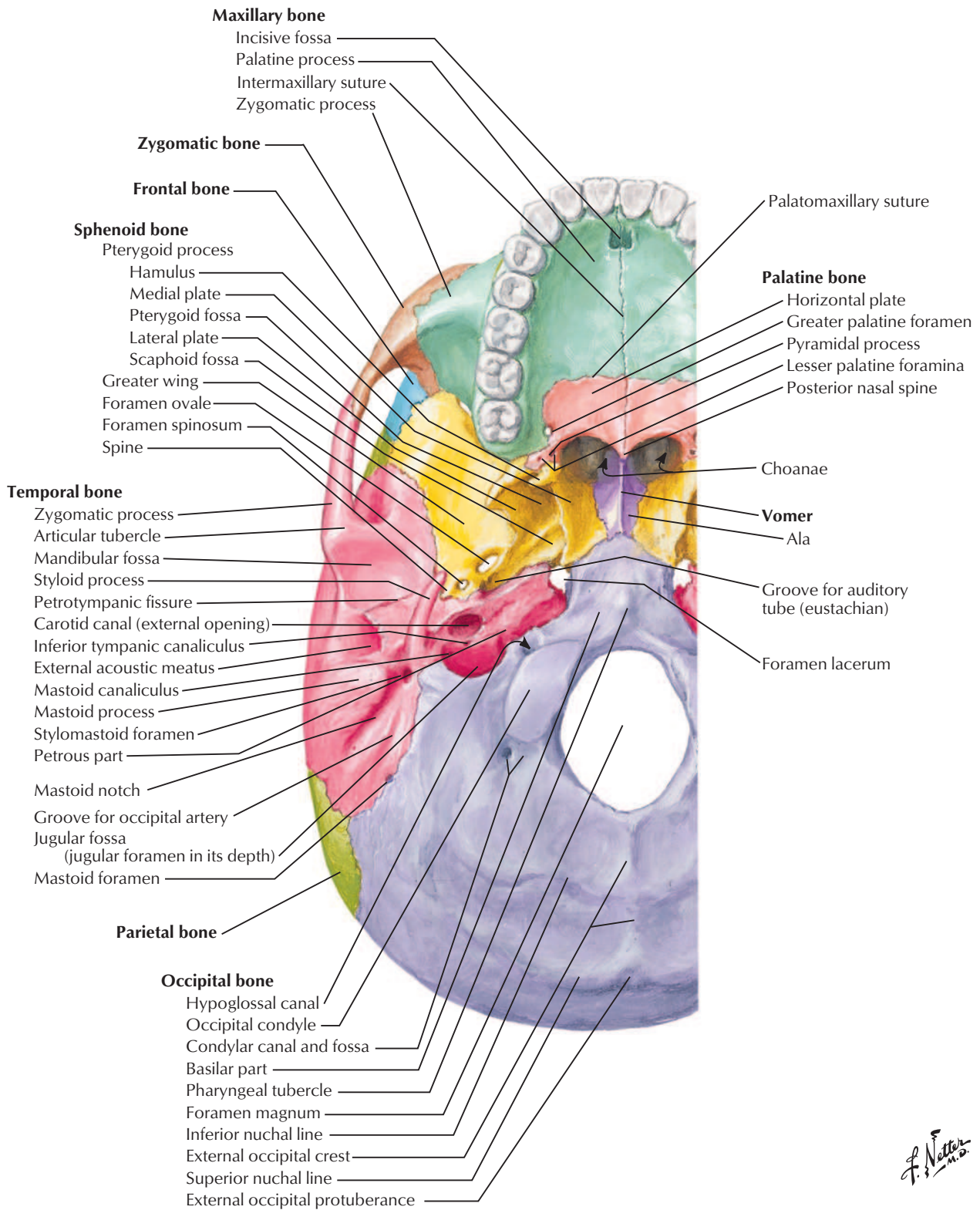

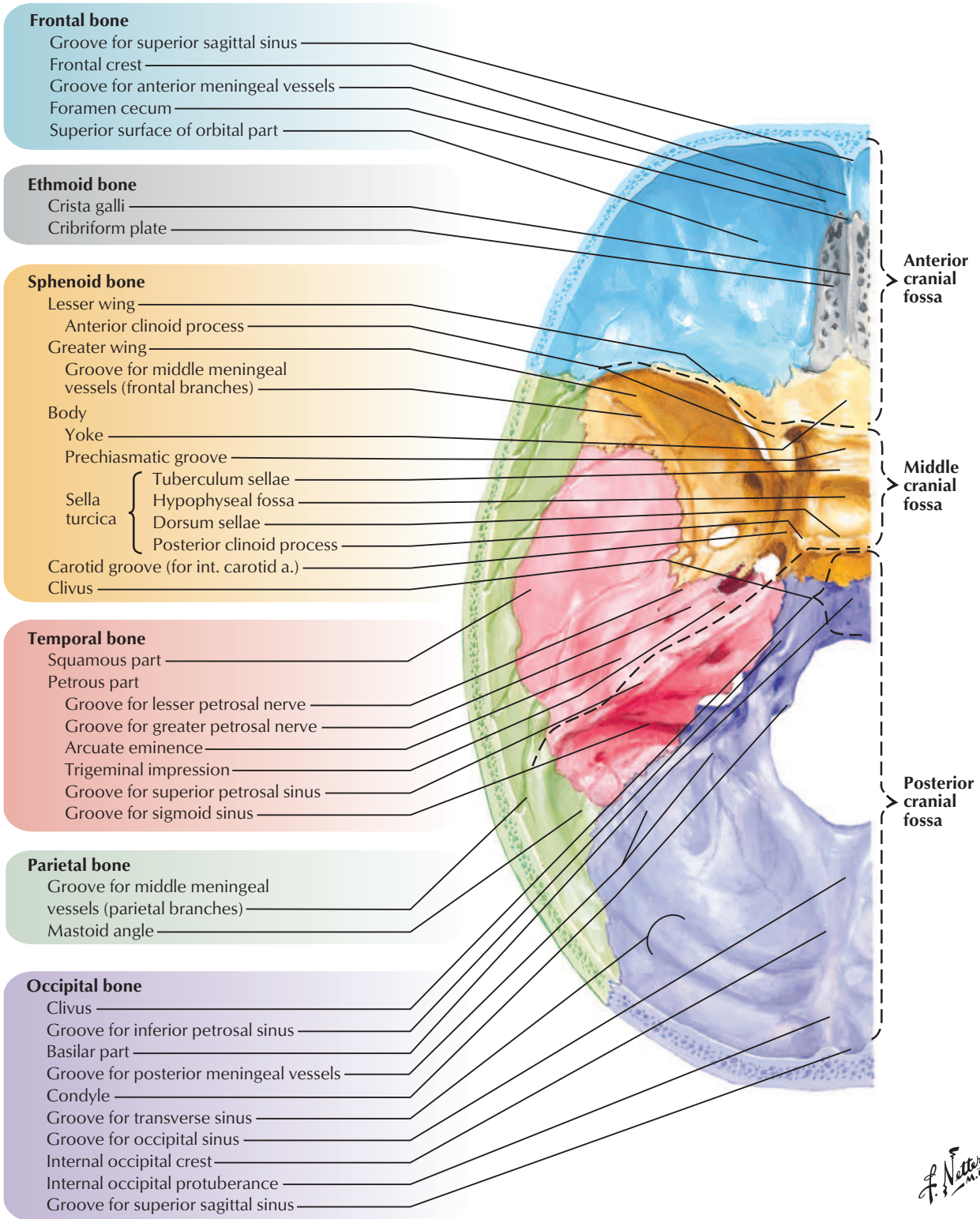

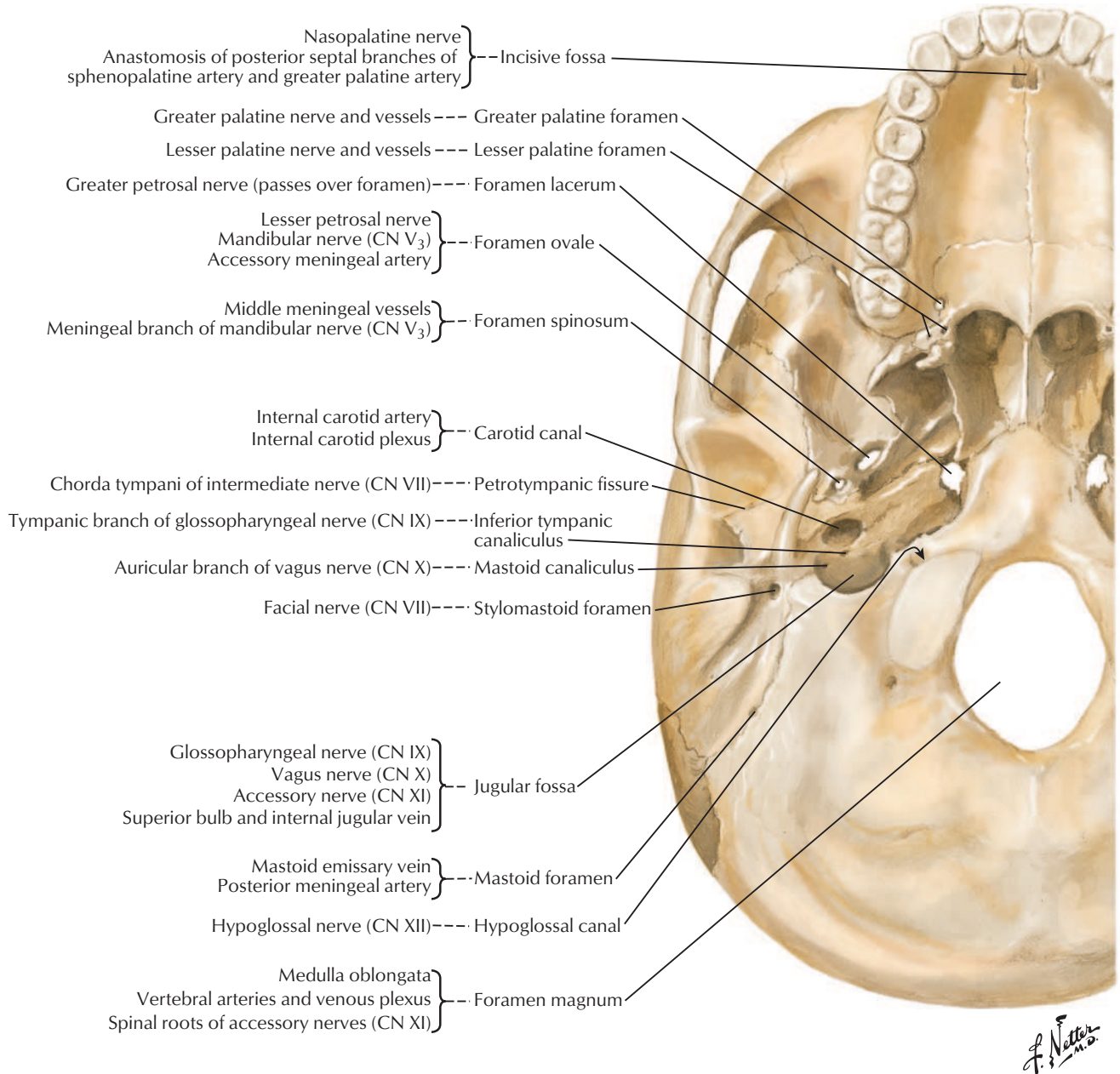

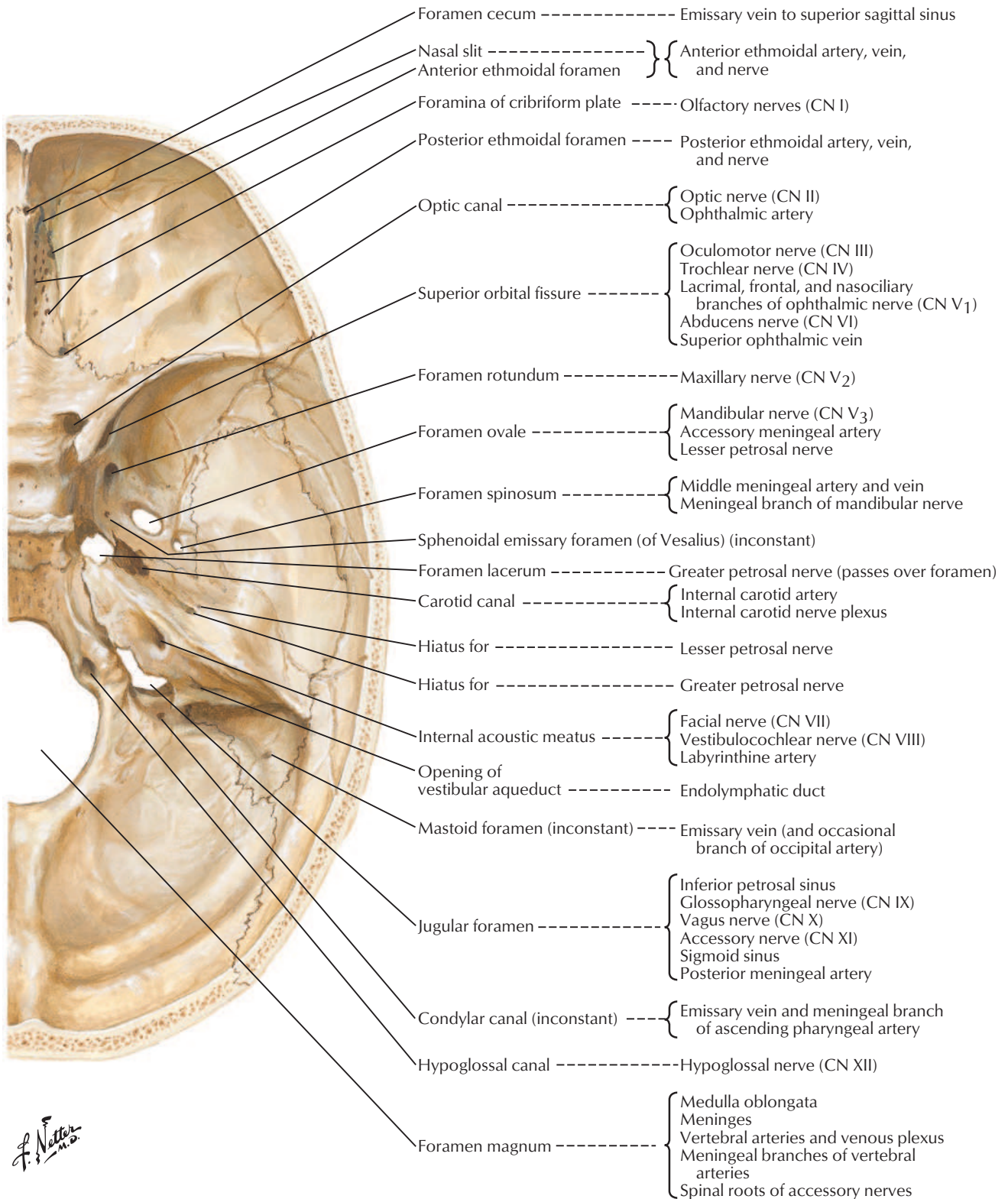

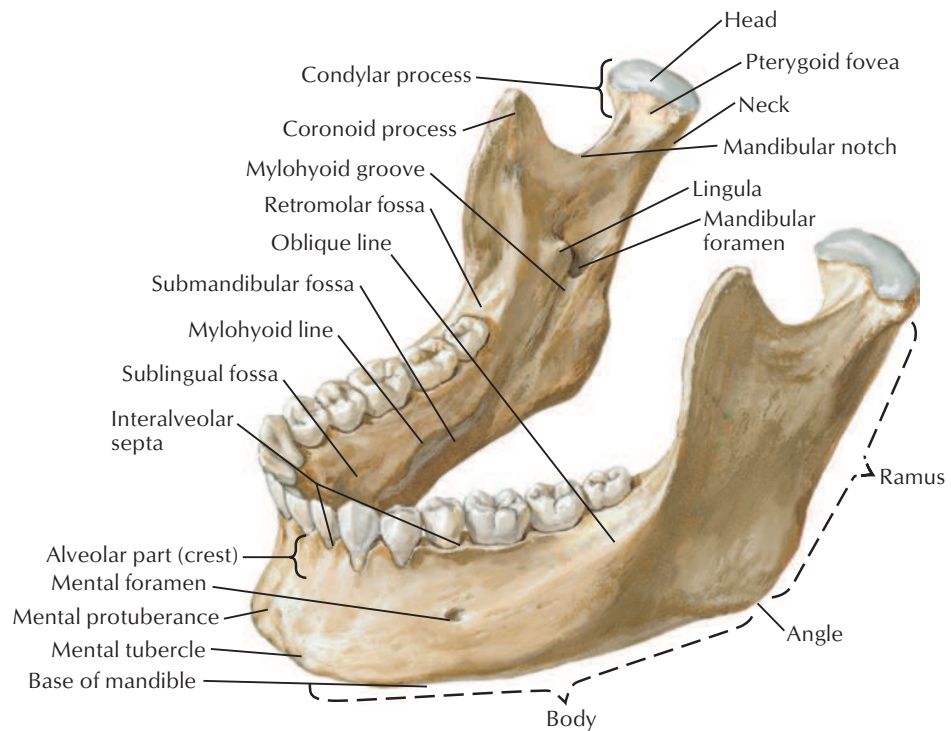

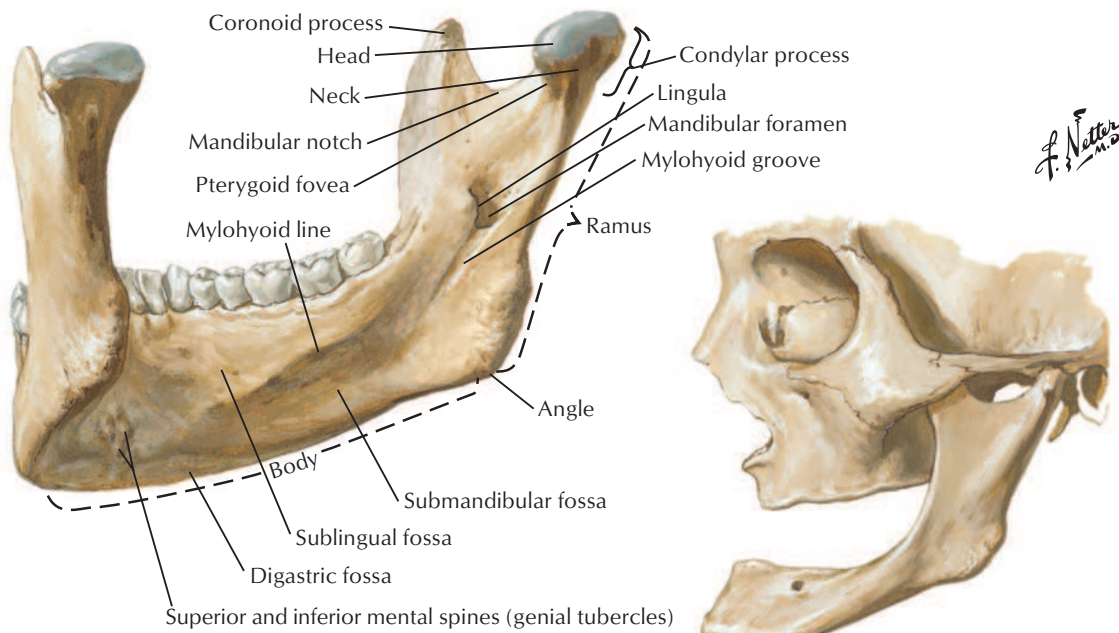

**Mandible of aged person (edentulous)**