

MSS - Anatomy

Archive

Lecture 6

Face 2

Done by :

Aya Ayman



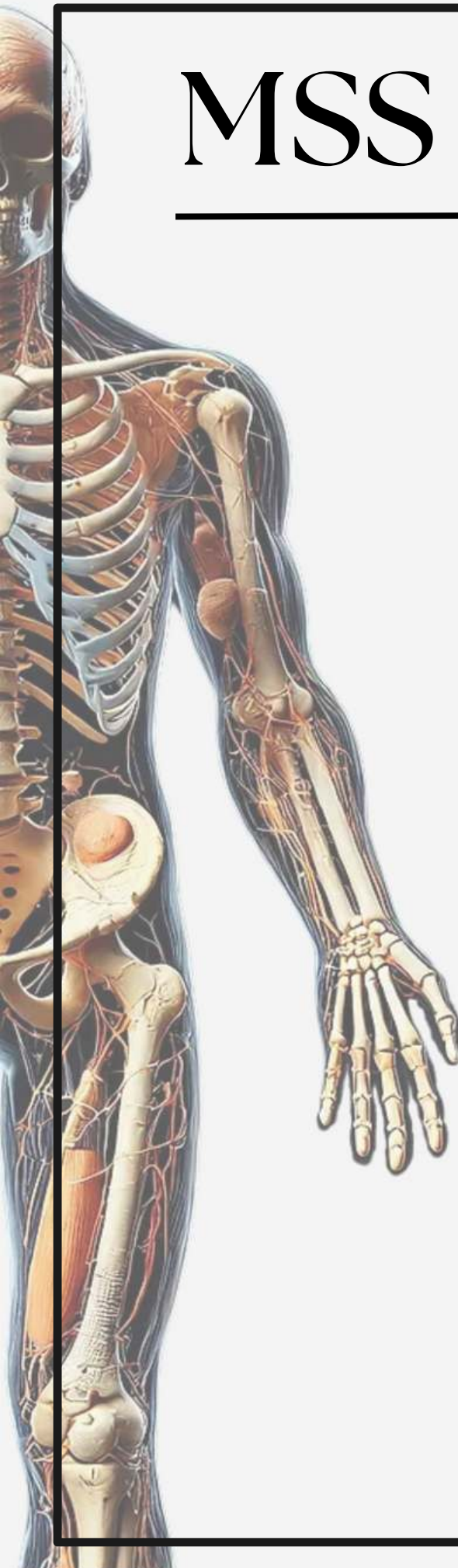

Anatomy - lecture (6)

17. One of the following nerve doesn't supply the upper eyelid :

- A - Supratrochlear.
- B- Supraorbital.
- C- Infratrochlear.
- D- Infraorbital.

Answer: D