Anterior view



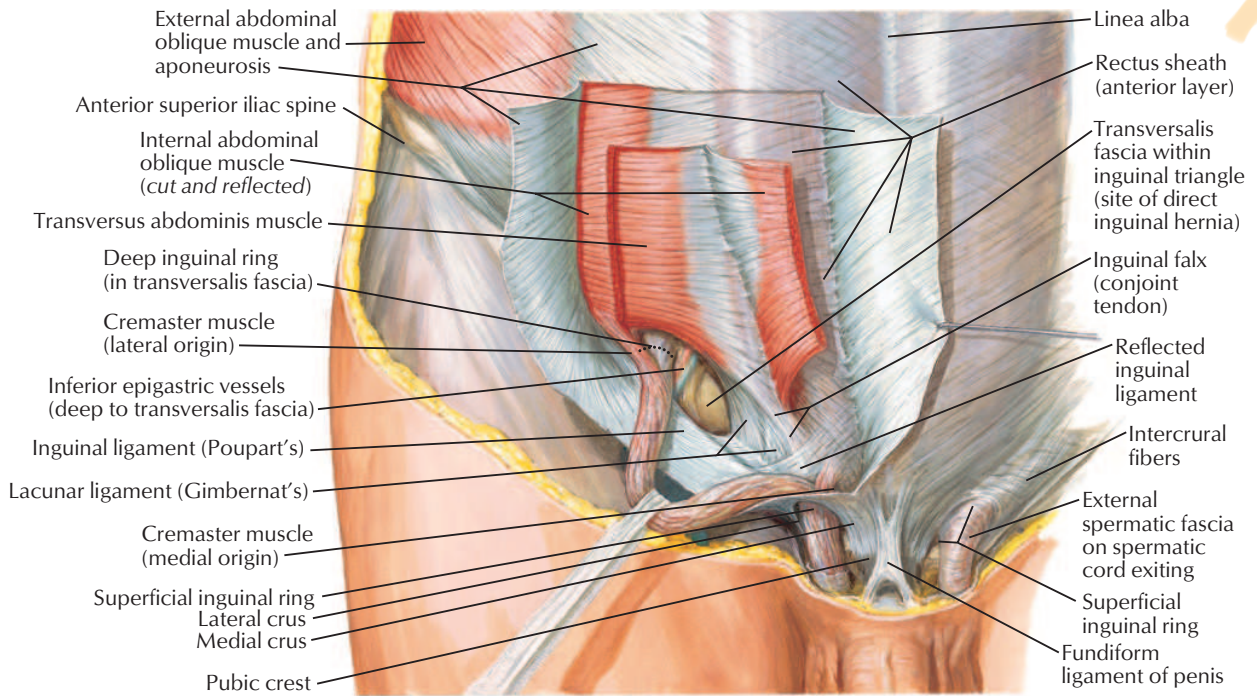

F. Netter M.D.

Posterior (internal) view



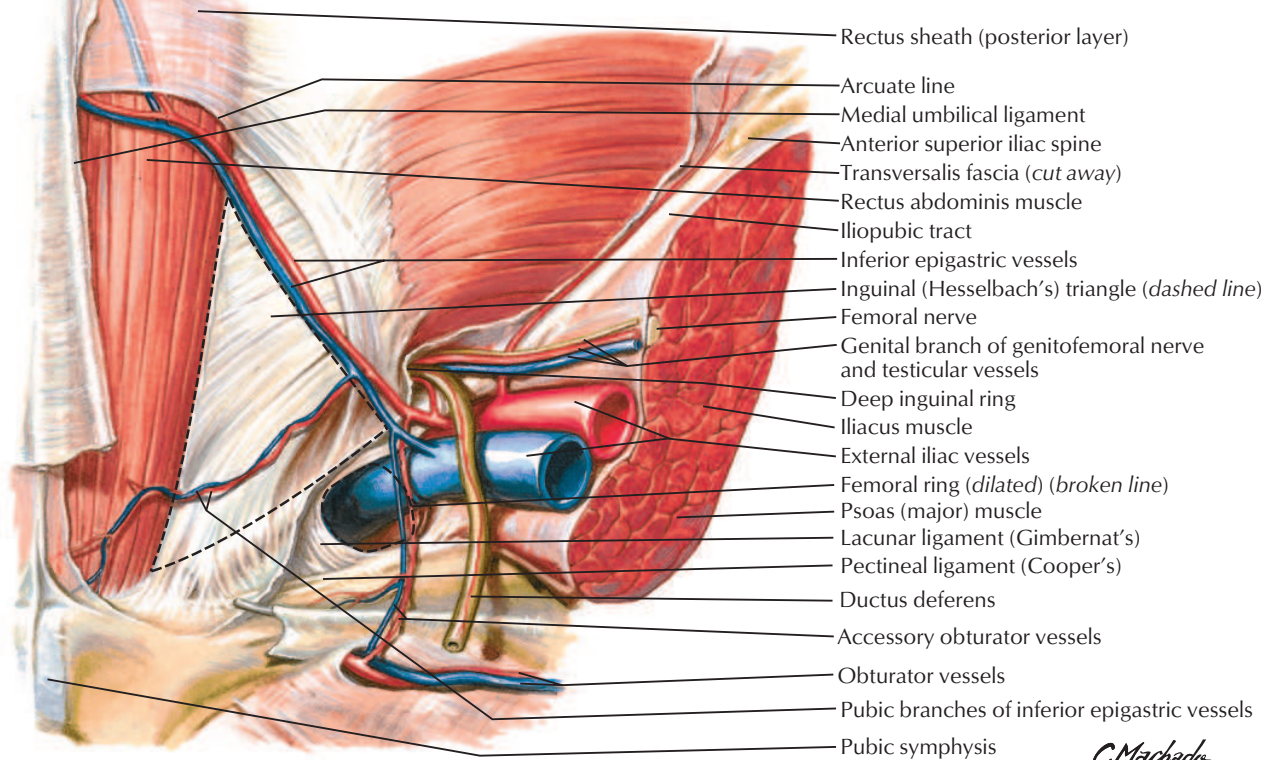

C. Machado M.D.

Hesselbach's triangle by Carlos Machado after Frank Netter



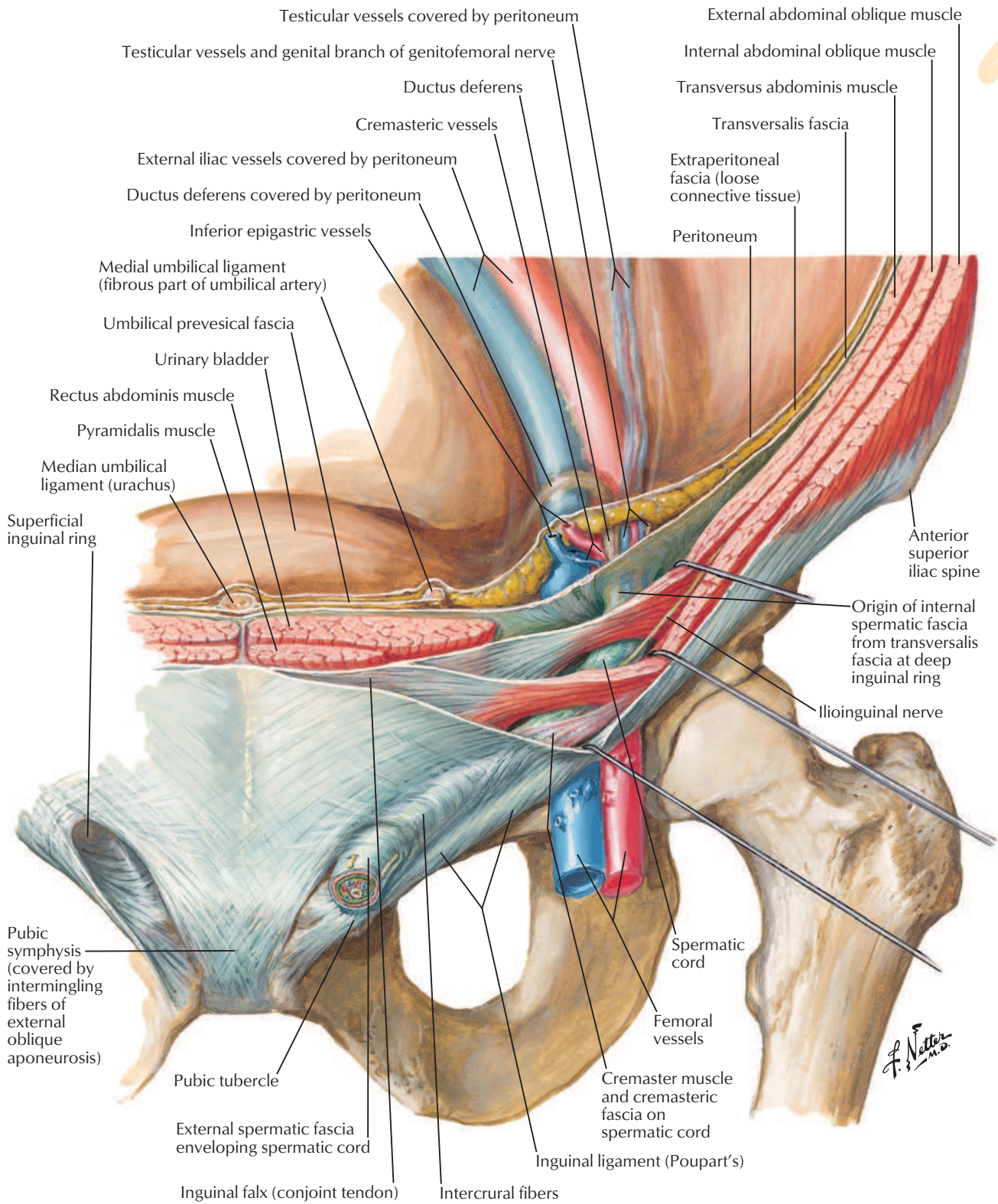

Femoral Sheath and Inguinal Canal

See also [Plates 253, 254, 256](#)

