

# CNS-Anatomy

---

Archive

Lecture 2

**The Spinal Cord  
External & Internal  
Features**

1. Parasympathetic gray column is confined to spinal cord segments?
- Third cervical to first thoracic
  - Second cervical to first lumbar
  - Ninth thoracic to first lumbar
  - Second to fourth sacral
  - Second to fourth lumbar

ANSWER: D

2. The end of the spinal cord is?
- Cylindrical in shape
  - Triangular in shape
  - Tapering in shape
  - Pyriform in shape
  - Oval in shape

ANSWER: C

3. At adult, the spinal cord ends at?
- L1/L2
  - L2/L3
  - L3/L4
  - L4/L5
  - Tip of the coccyx

ANSWER: A

4. The spinal cord begins? Select one:

- As a continuation of the upper end of medulla oblongata
- As a continuation of the lower end of medulla oblongata
- As a continuation of the pons
- As a continuation of the midbrain
- As a continuation of the medulla oblongata

ANSWER: B

5. Choice the wrong answer :

Answer : Spinal cord occupied the whole length of vertebral column

6. The lumbar segments lie opposite to:

- A. C1- C7
- B. T4- T6
- C. T10- T11
- D. T12- L1
- E. L2- L4

Answer: C



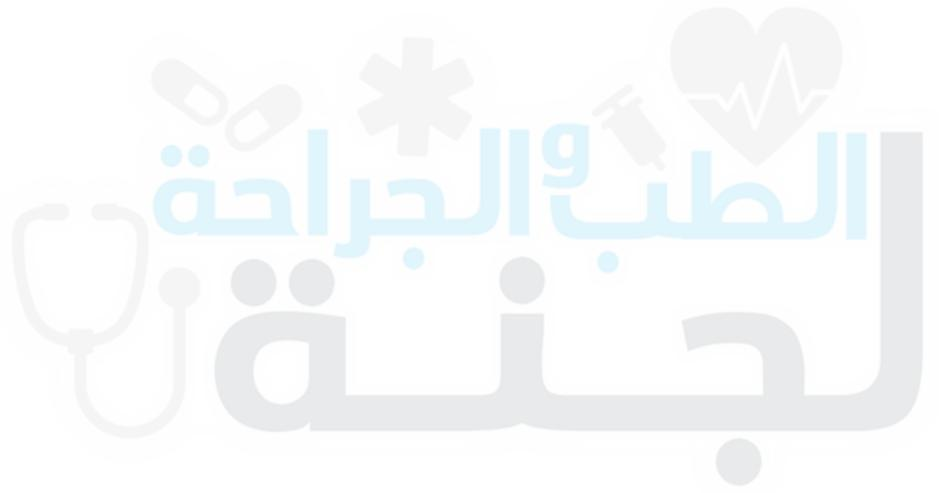

Medical card .  
Name \_\_\_\_\_ Surname \_\_\_\_\_  
Gender \_\_\_\_\_ Date of birth \_\_\_\_\_  
Address \_\_\_\_\_  
Date of call \_\_\_\_\_  
Sign \_\_\_\_\_