Coronal CT



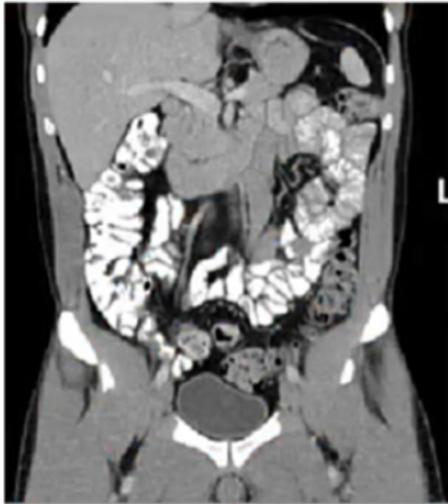

Abdomen front view



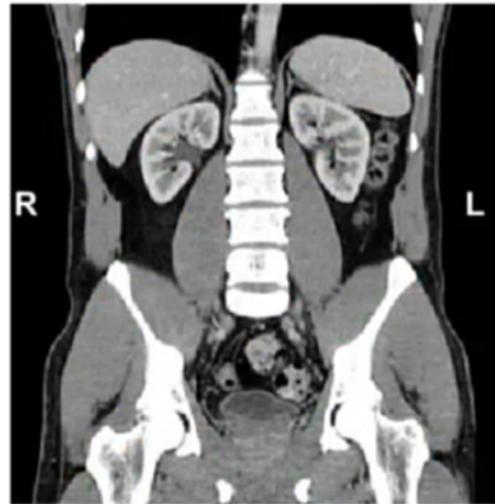

Abdomen rear view



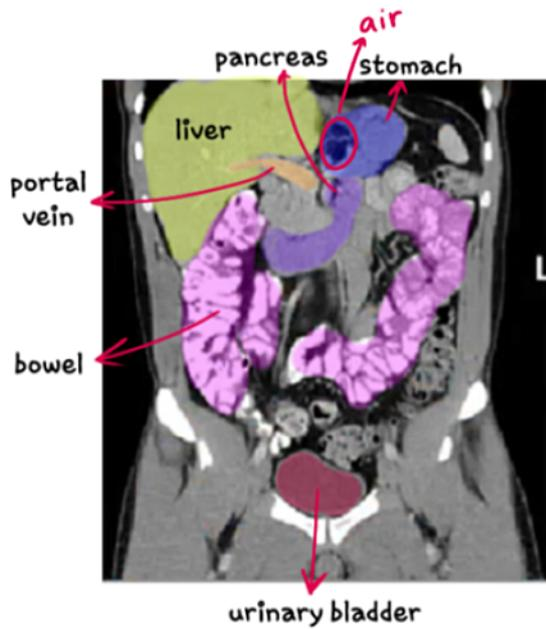

stomach & bowel have air so we can recognize them

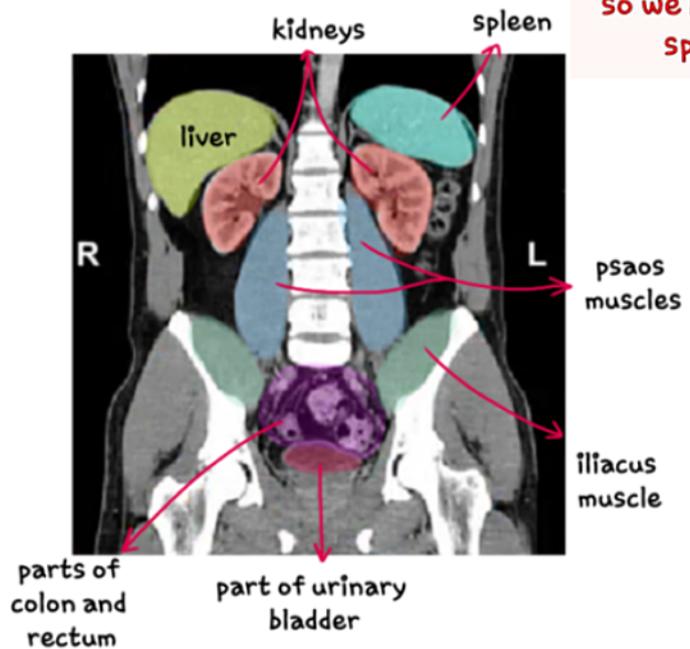

there is no air so we know its spleen

لاحظ كيف شوي شوي منزل
على مستوى ال abdomen

Axial CT

①



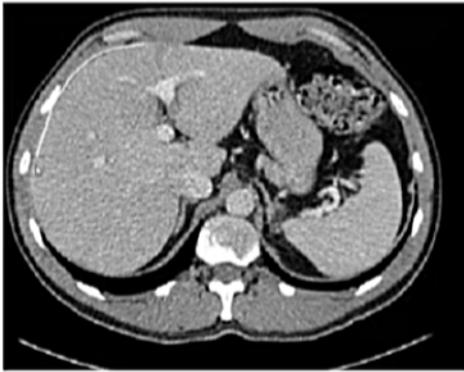

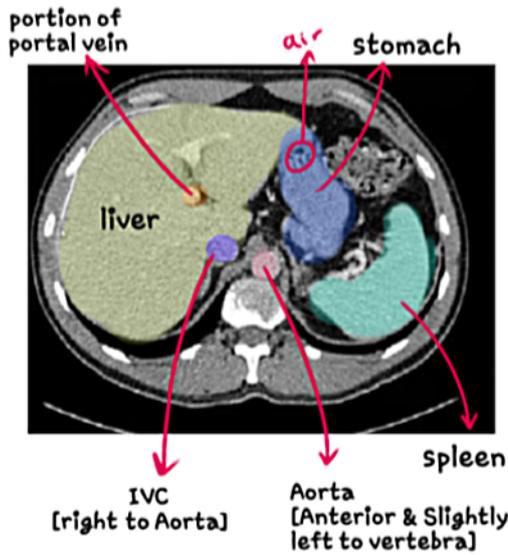

②



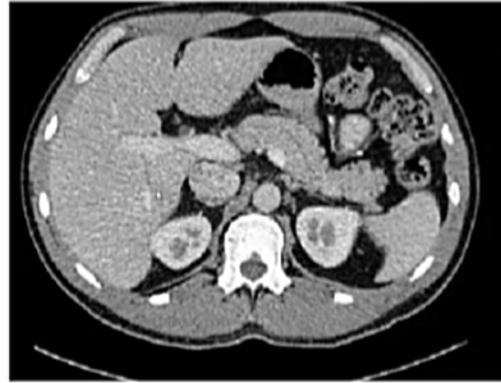

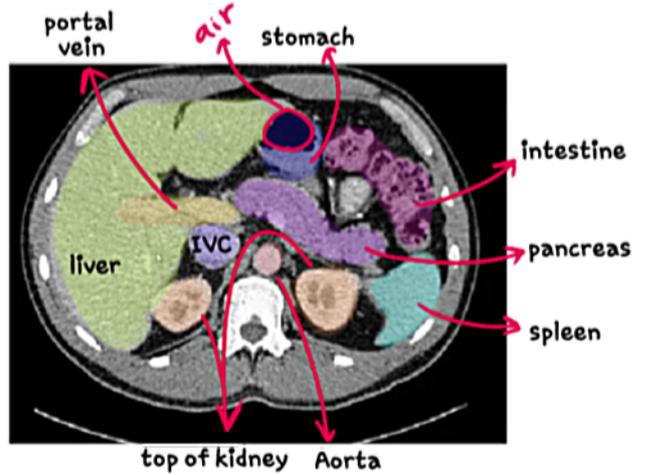

③



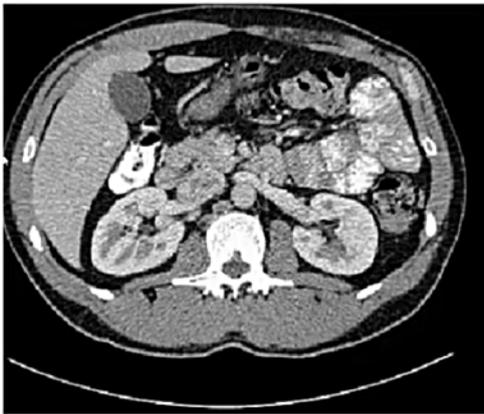

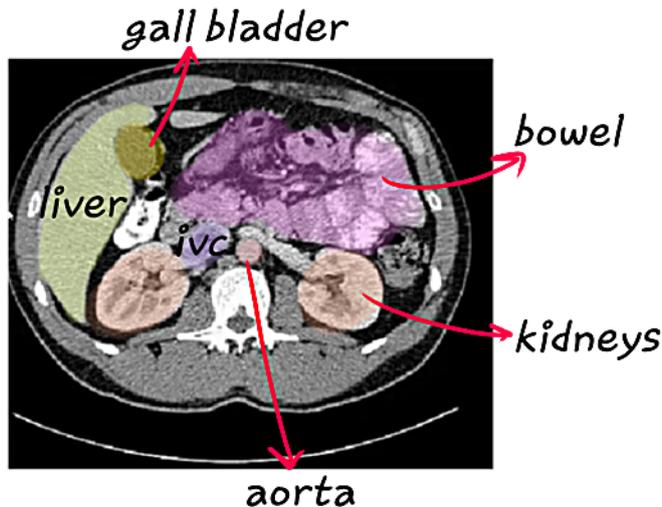

④

