# COELIAC TRUNK



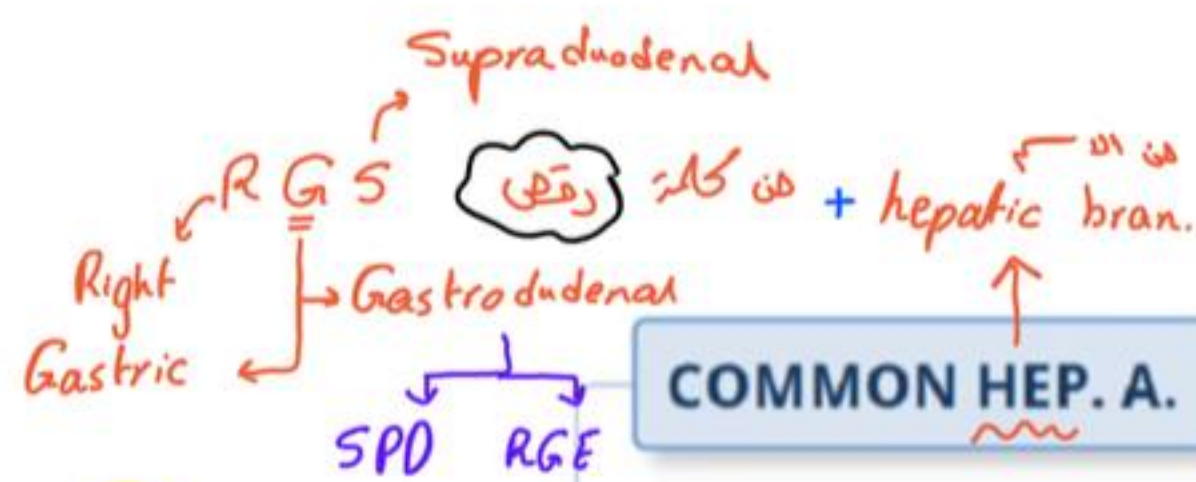

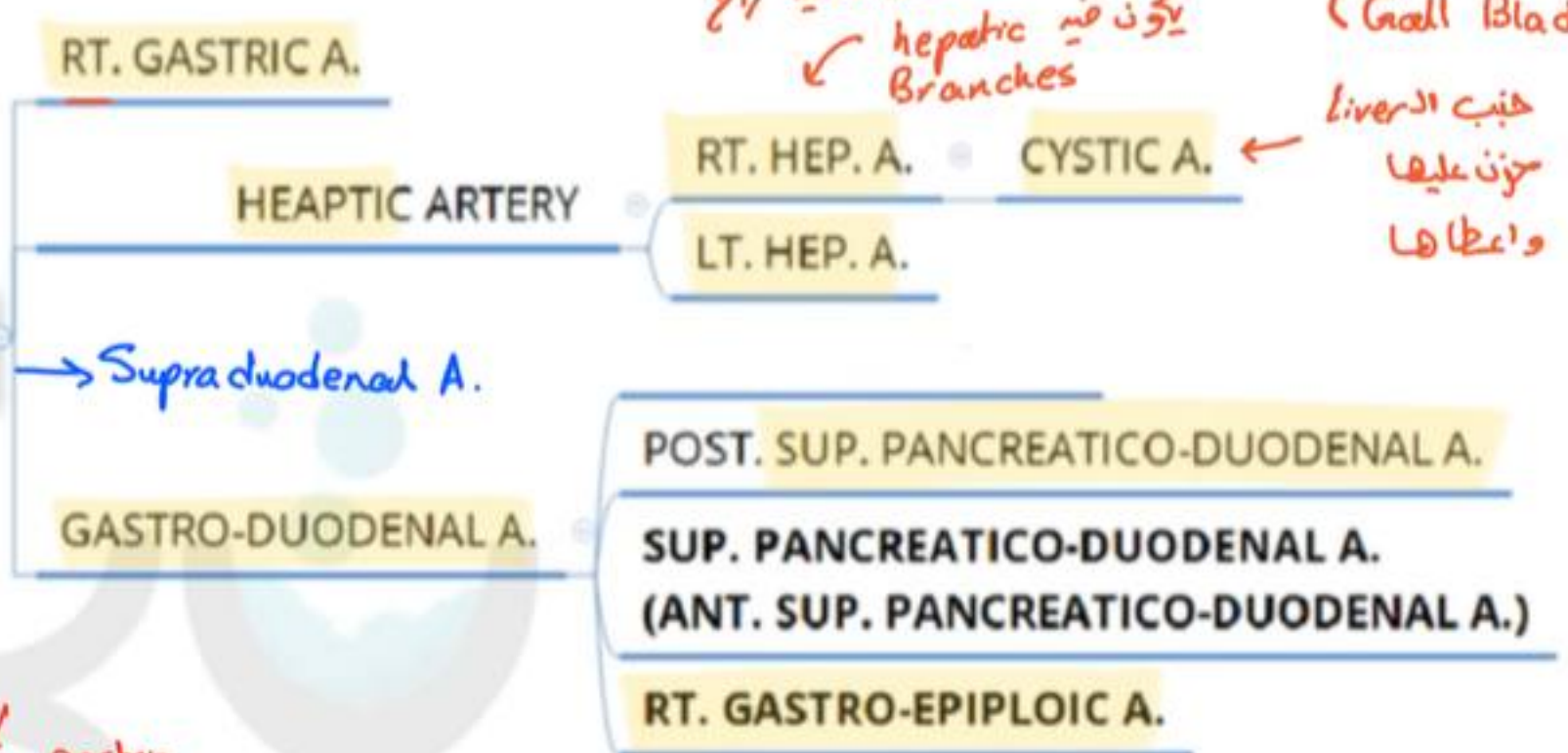

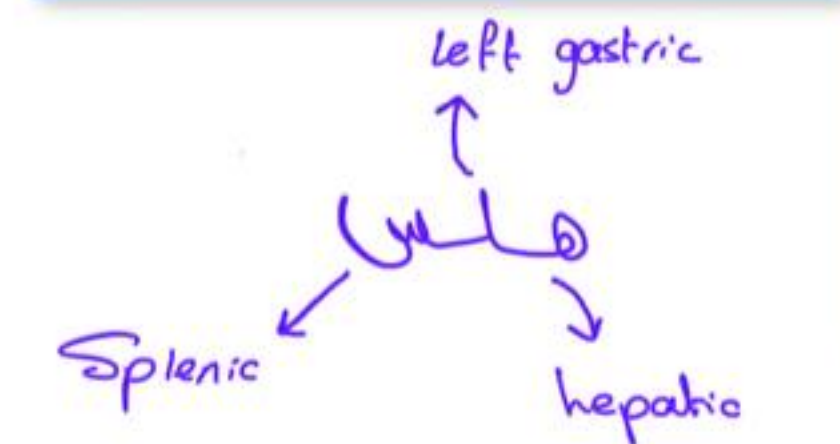

## LT. GAST. A.

left gastric  
stomach  
curve  
Smallest

الوحيد الي يكون  
Direct  
stom ch

## SPLENIC

- PANCREATIC BRANCHES
- LT. GASTRO-EPIPLOIC A.
- SHORT GASTRIC A.

بمستوى عليه العائل يظير

اسم طويل يعني  
Great curvature

Let's use GPS

\* هو Tortuous (متوج)  
هنا GPS (التذكير)  
Splenic Branches  
هنا اسم







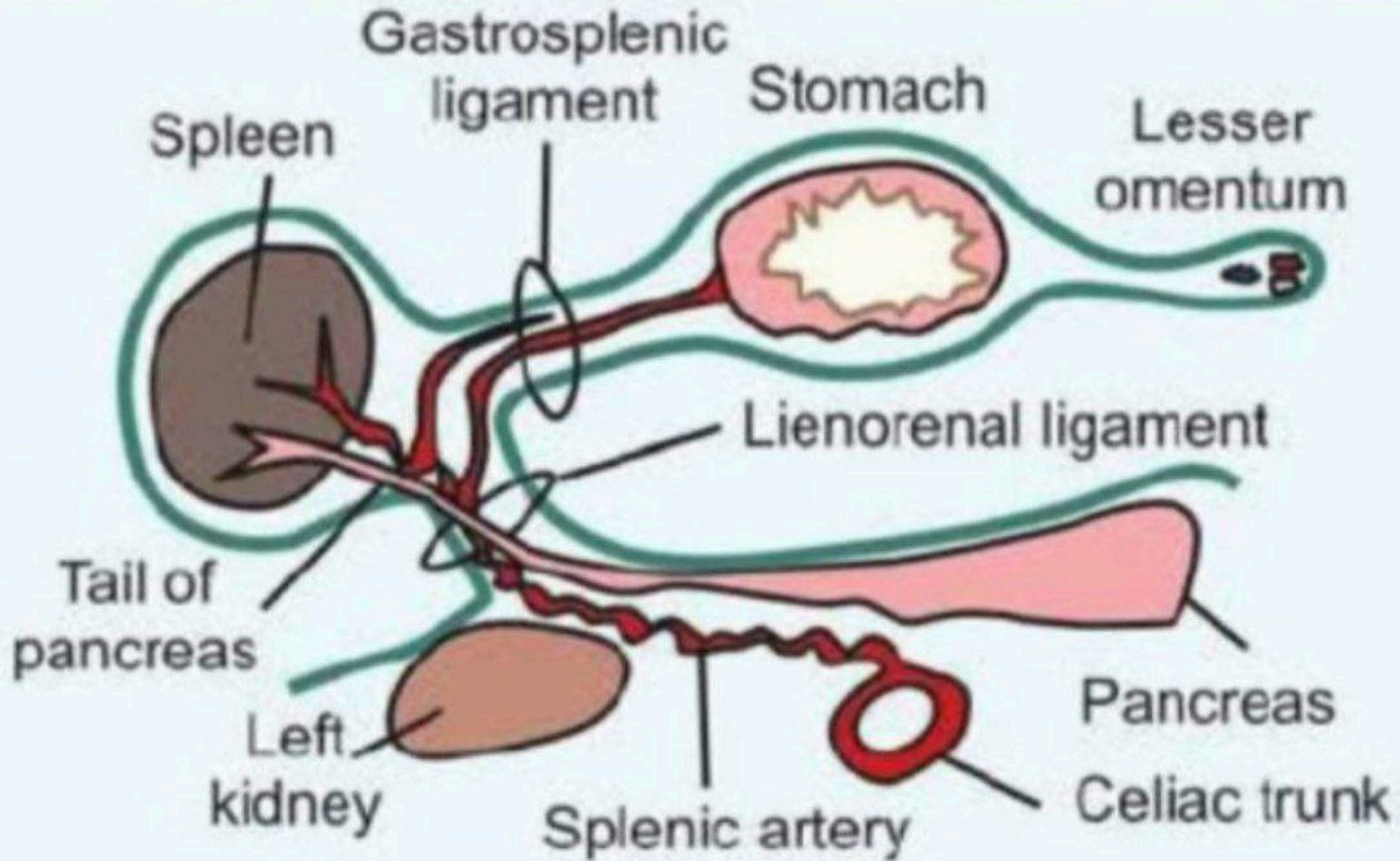

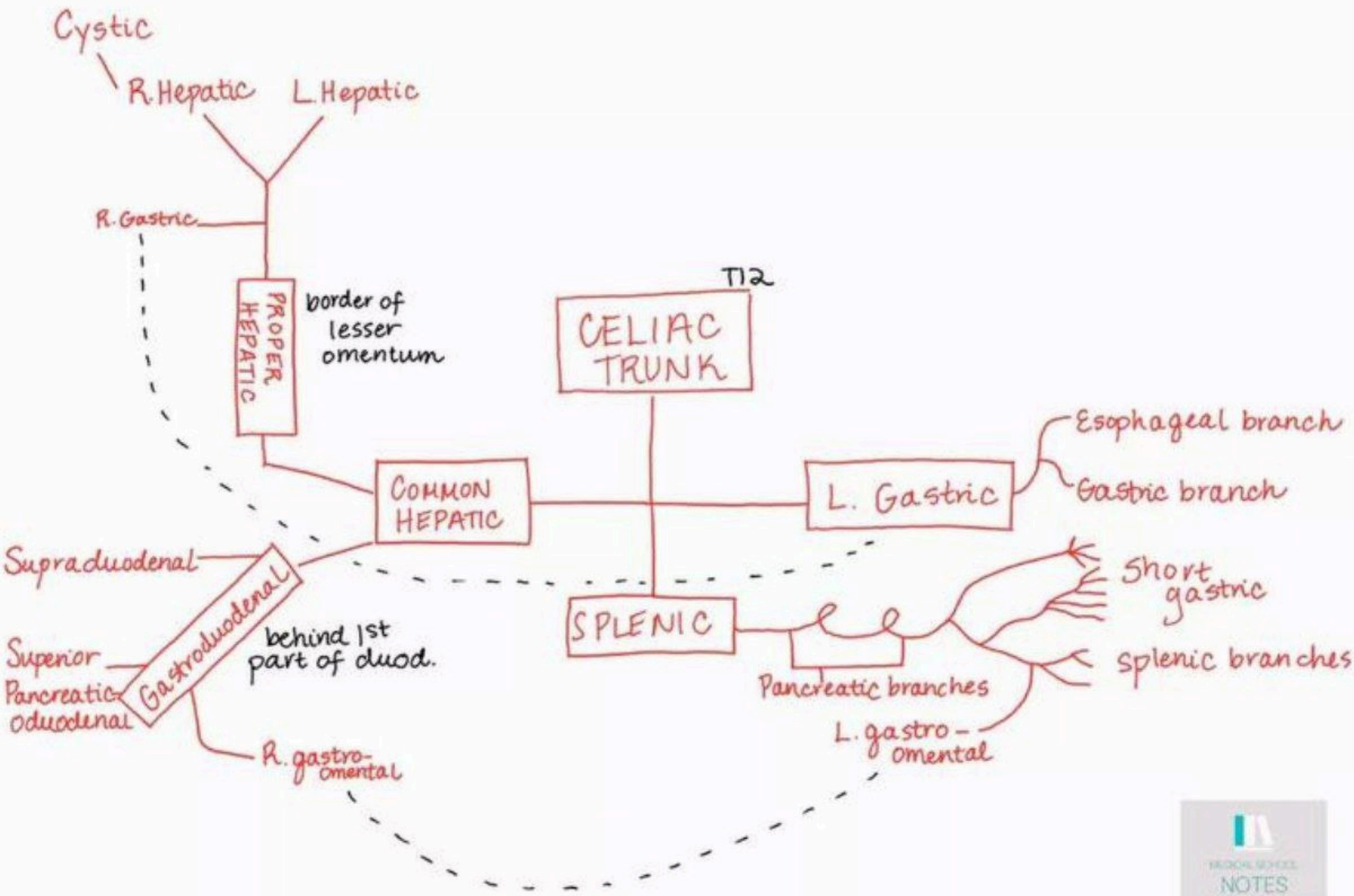

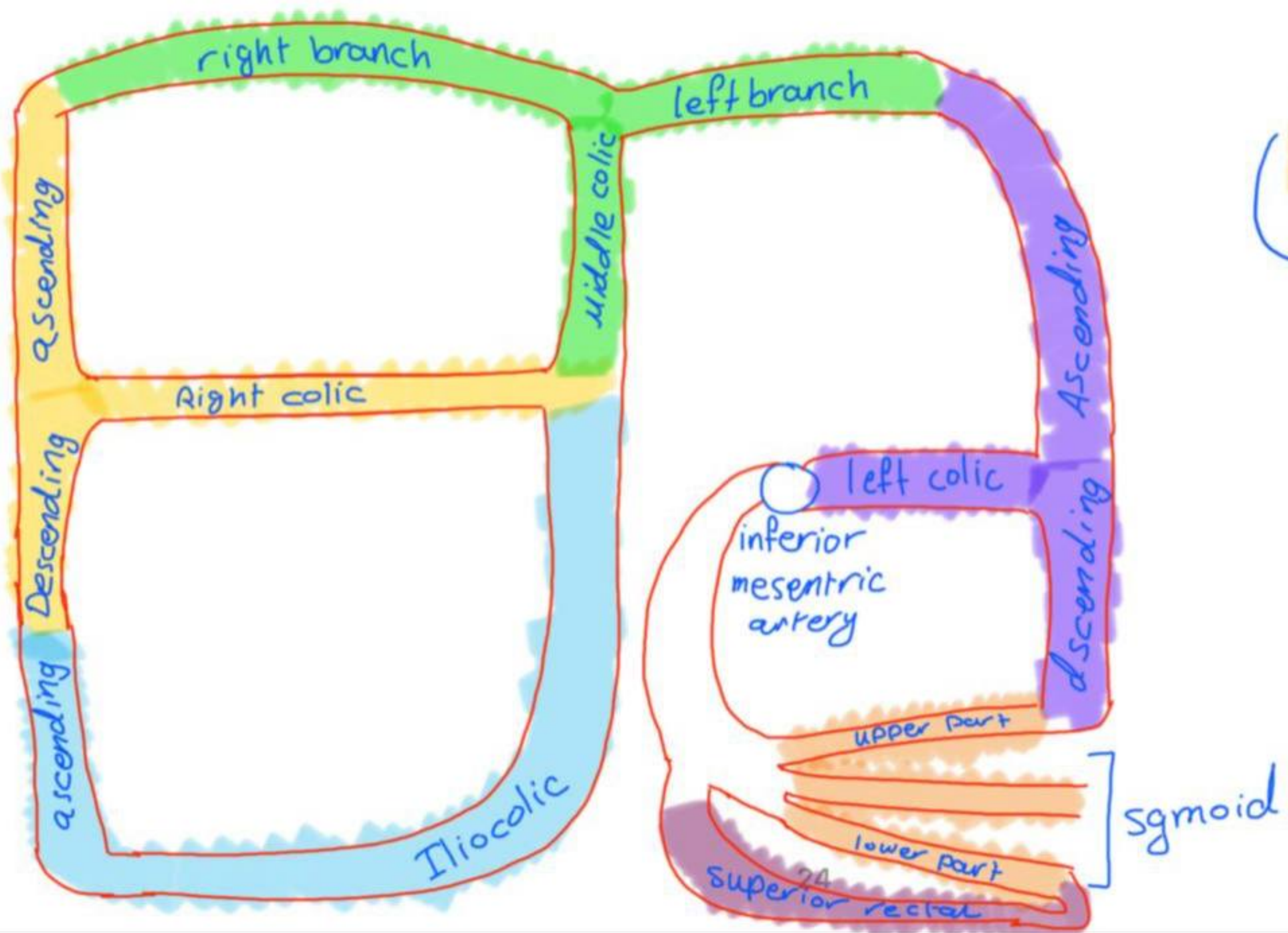

دس لاس سیکل  
 (Marginal artery)