## Family medicine

Introduction; 4 Skills of family physician

Dm:

Treatment of microalbuminurea: ACE,ARBs Fasting blood glucose in diabetic :80-130 Post prandial:<180

Dyslipidemia Patint with risk12% and with persistent elevation IdI and triglyceride Treatment? Write another ASCVD risk enhancing factor

Dyspepsia Case of burning snsation ...?GERD TREATMENT: lifestyle modification and PPI

OSTEOPOROSIS Picture of dowagerS hump

Headache Case : most severe headache in my life? Red flags/ when to suspect secondary cause of headache/ when to image a headache Dizziness

Picture of positive head impulse test ..?

DDx: Peripheral cause mostly (vestibular nuritis)

Fatigue Case of fatigue with snoring at sleep: obstructive sleep apnea

URTI

Case of bacterial pharvnaitis and what is the centor score?

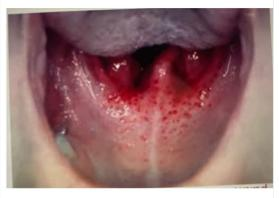

:Chest pain ECG of pericarditis ;And write what do you see in ecg ...... Diffuse st elevation and t inversion and

Geriatric Picture of frailty diagram

(HTN Patient with stage 2 hypertension Management Basic labs

Abdominal pain 45 years old female present with sudden abdominal pain at RIF and anorexia Differential Diognosis

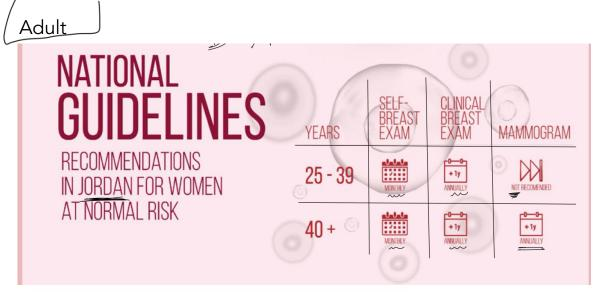

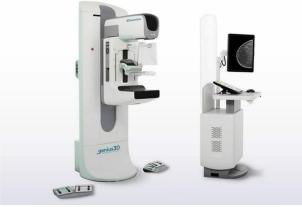

9. according to the mammogram machine in the picture :

A) age for this test regarding Jordanian guidelines :

40

B) mention other 2 screening test for normal conditions:

Monthly breast self examination, annual clinical breast examination , US , biopsy

تقريبا مثل نظام هذا السؤال