

MSS - Histology

Archive

Lecture 4

Integumentary system-Skin



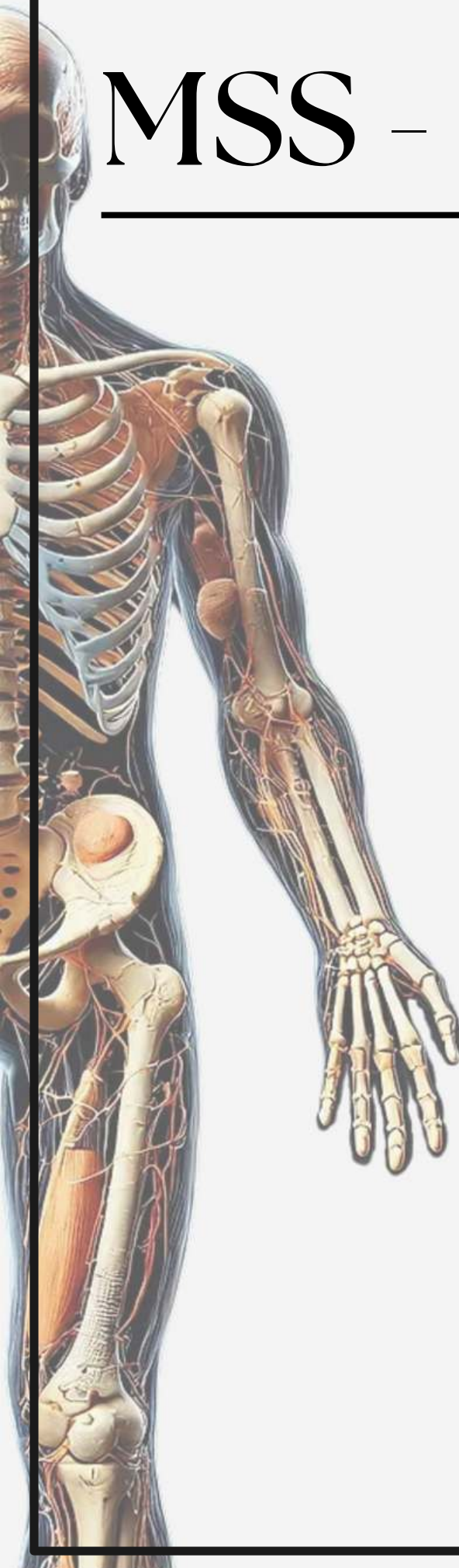

Histology - lecture (4)

Melanocytes are located in :

- A- Stratum corneum.
- B- Stratum granulosa.
- C- Stratum lucidum.
- D- Stratum spinosum.
- E- Stratum basale.

Answer: E

Which layer of the epidermis called prickle cell layer :

- A- Basale.
- B- Spinosum. C- Granulosum.
- D- Lucidum. E- Corneum.

Answer: B

Melanin is in all of the following except :

- A- Hair. B- Nail.
- C- Skin. D- Spinal cord.

Answer: D

Wrong about hair :

- A. hard keratin
- b. Soft keratin
- c. from dead keratinised cells
- D. all of the following

Answer: B

Histology - lecture (4)

The MELANIN Stain found in all of these ; except :

- A. Skin
- B. Hair
- C. Iris
- D. Spinal cord
- E. Brain stem

ANSWER: D

Which of these skin layers is only found in thick skin:

- a) Stratum corneum
- b) Stratum basale
- c) Stratum spinosum
- d) Stratum lucidum

Answer: D

Which receptor from the following is not found in epidermis?

- A) free nerve ending
- B) merckel cells
- C) messienner corpuscles
- D) hair follicle receptors

Answer: C

يقول الإمام الشَّعْبِيُّ -رَحِمَهُ اللهُ- في كتابه "روضة العقلاء":

«يَا طَلَّابَ الْعِلْمِ لَا تَطْلُبُوا الْعِلْمَ بِسَفَاهَةٍ وَطَيْبِشِ اَطْلُبُوهُ بِسَكِينَةٍ وَوَقَارٍ وَتَوَدَّةٍ»