

---

# RS lab

archive

Corrected By :

Mohammed  
aldahamsha



كان حاط السهم على SVC



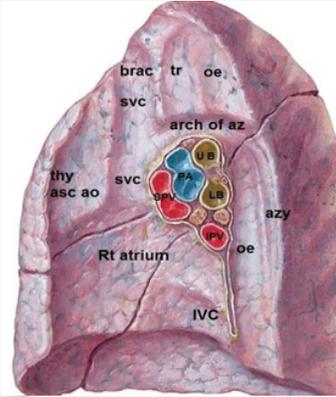

Identify  
C.DIPHTHERIA -



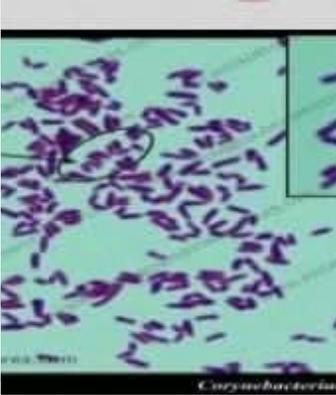

Adenocarcinoma

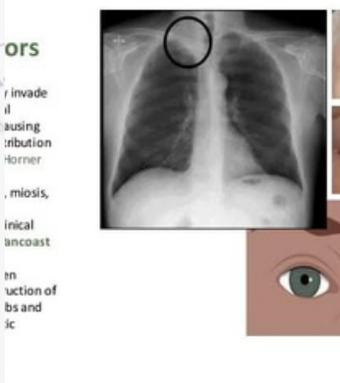

ORS  
r invade  
il  
suing  
tribution  
Horner  
, miosis,  
inical  
anacoast  
bn  
uction of  
bs and  
ic

الطب والجراحة  
البنية

Identify

**Pseudomonas aeruginosa -**

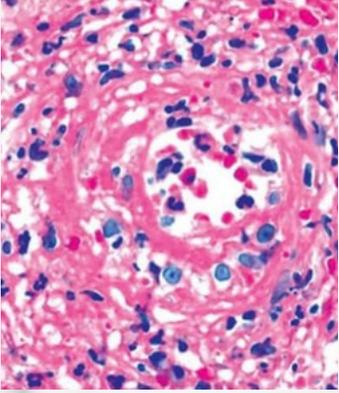

**fetal lung**



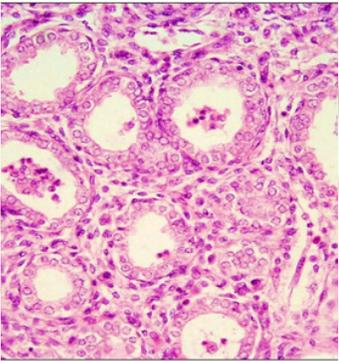

Identify

**Schaumann bodies -**

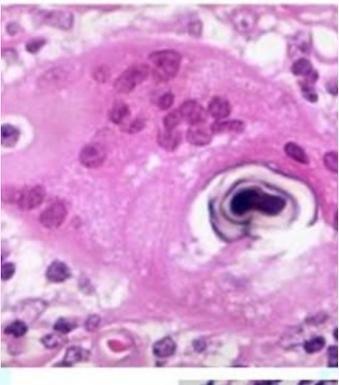

Identify

**B. pertussis**

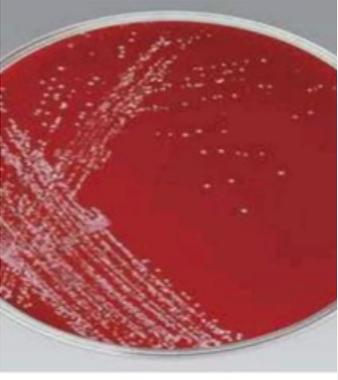

**bronchial obstruction**



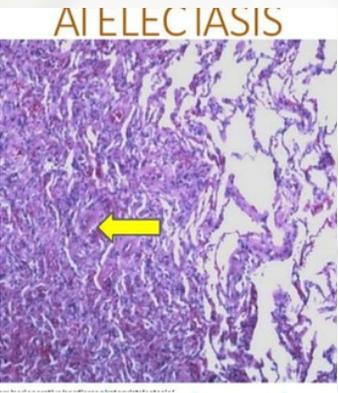

Identify

**-Dust cell**



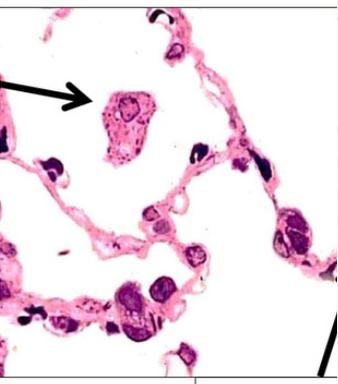

الطب والجراحة  
الجنينة

?Which stage of inflammatory response

congestion-

Red hepatization-

Gray hepatization-

✓ Resolution-

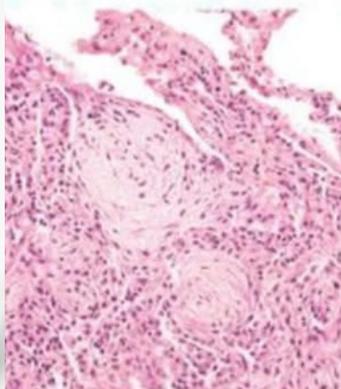

terminal bronchiole -

✓ bronchiole -

Respiratory bronchiole -

اتوقع هيك كانت الخيارات



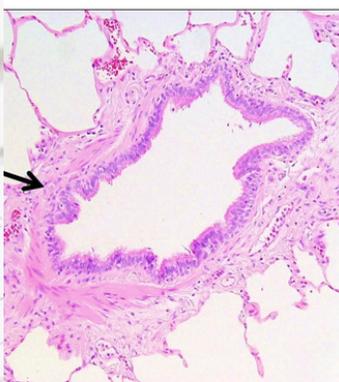

Identify

multilamellar bodies -



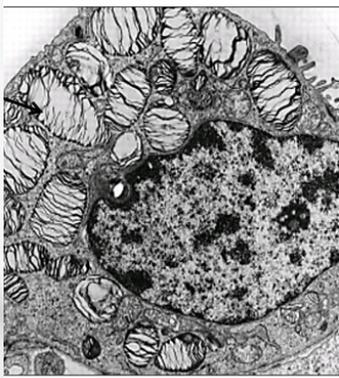

الطب والجراحة  
لجنة

## Carcioid



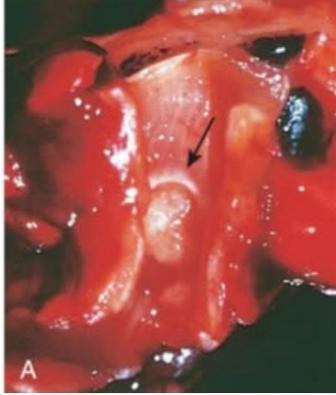

All of the following true except

- Clubbing of the fingers will appear in few weeks
  - can be secondary to bronchogenic carcinoma
  - can healing without intervention
- اتوقع هيك كان الخيار



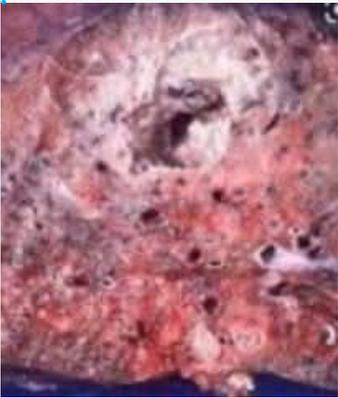

الطب والجرافة  
لجنة



- Sterile filter paper with *C. diphtheriae* antitoxin



- Sterile filter paper with *C. diphtheriae* toxin

- Known toxigenic *C. diphtheriae*

- Unknown (patient's sample)

- Known nontoxigenic *C. diphtheriae*

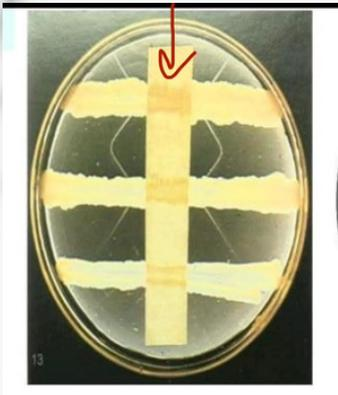

what layer C is germinl



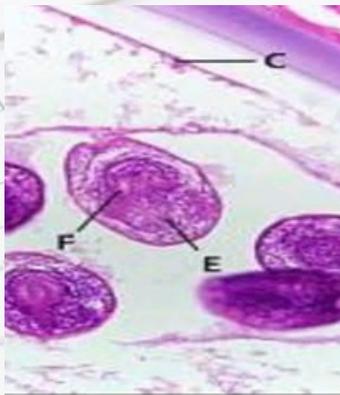

Wich of the following describes this phenomenon

- H influenzae



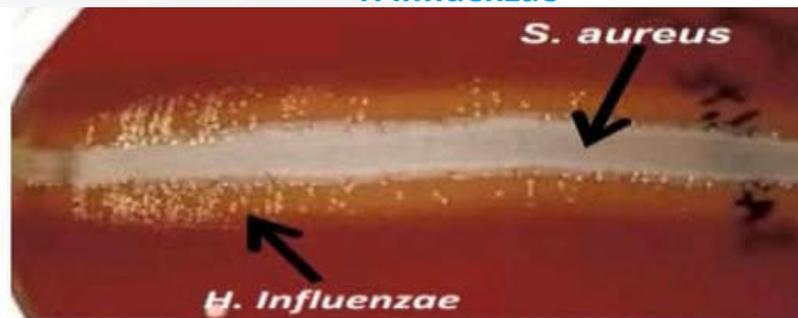

*H. Influenzae* grow around *S. aureus* utilizing X & V factors released from hemolyzed RBCs



## M. Tuberculosis



(L J agar)

### Physio:

-Alveolar venti:

4200ml

-What is the maximal vol. of air breathed/minute

Maximal breathing capacity

-What is not true regarding FEV<sub>1</sub>/VC ratio? مع صورته

Is increased in asthma

-what is correct about inspiratory capacity? مع

صورته

3500ml

## Sinus



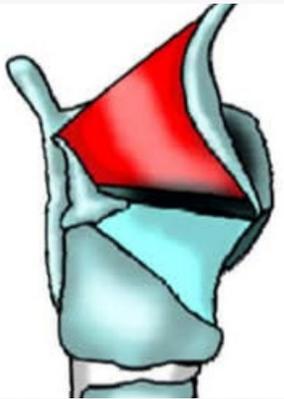

## Posterior cricoarytenoid



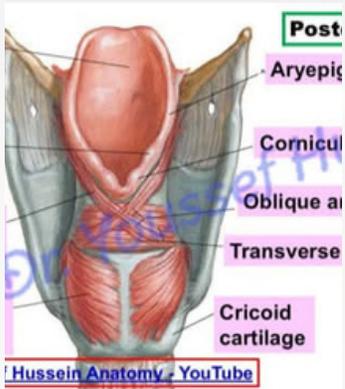

### True about this ligament

- articulate with tubercle of same rib number

اشي زي هيڪ مو ذاكرة بالضبط

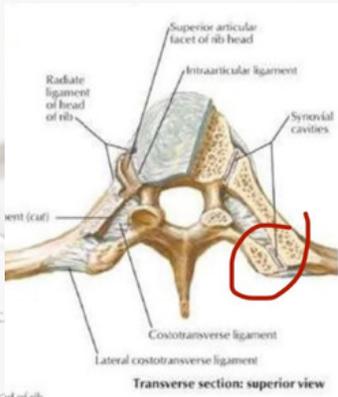

### Identify

- transversus muscle



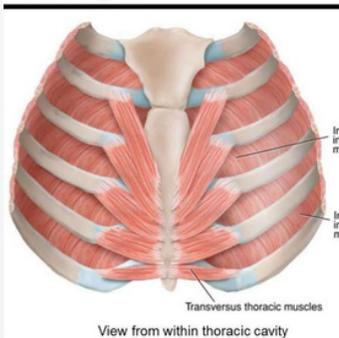

# superior meatus

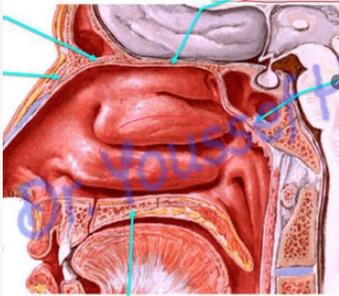

palate separating it from oral c



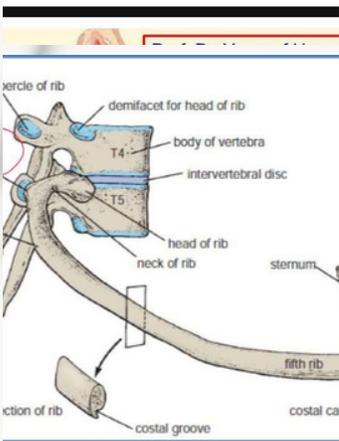

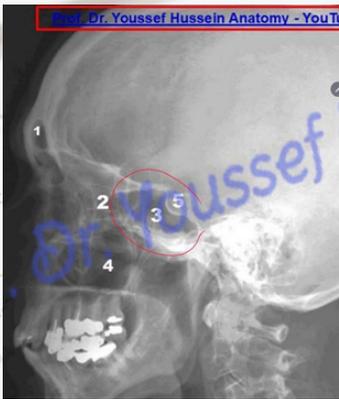

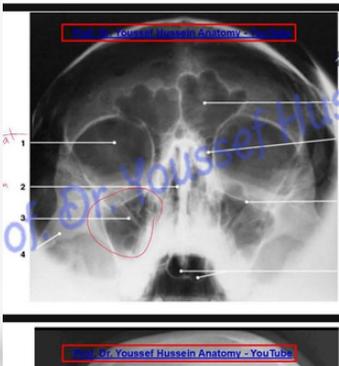

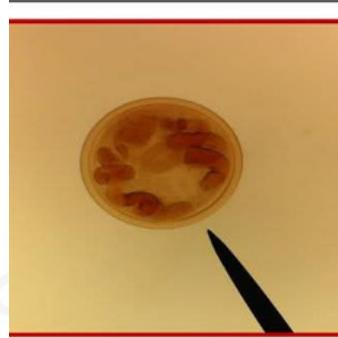

ysted metacercaria (I.S)

most important feature - clin...





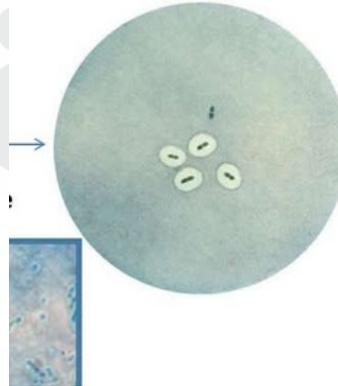

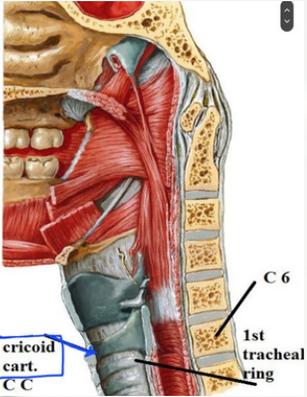

***Paragonimus westermani***  
 (Oriental lung fluke)

D.S

طول

**Geographical distribution :**

in the far East of Asia  
 Korea, China, Philippines حفظ  
 Central & South America.



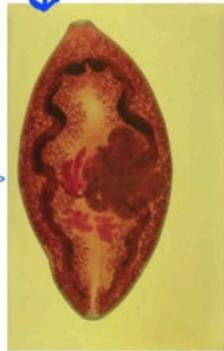

**Site :** Lung in cyst like pockets.

**Des:-** Flat worm, Flat body, one segment

الطب والجراحة  
 الجبنة

Medical card .

Name \_\_\_\_\_ Date of birth \_\_\_\_\_

Gender \_\_\_\_\_

Address \_\_\_\_\_

Date of call \_\_\_\_\_