**Q1- diagnosis  
tratment  
identify the 3arows**



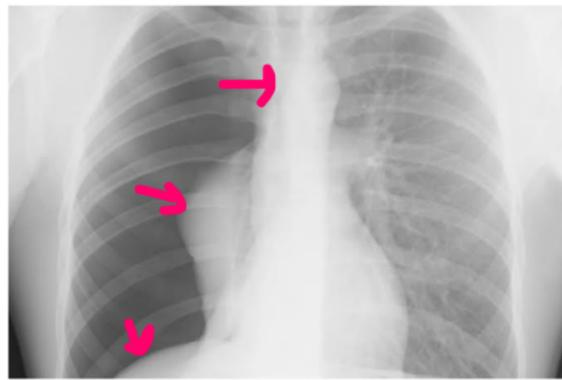

**Q2- diagnosis  
2 complication  
best position for examination  
investigation for deep abscess**





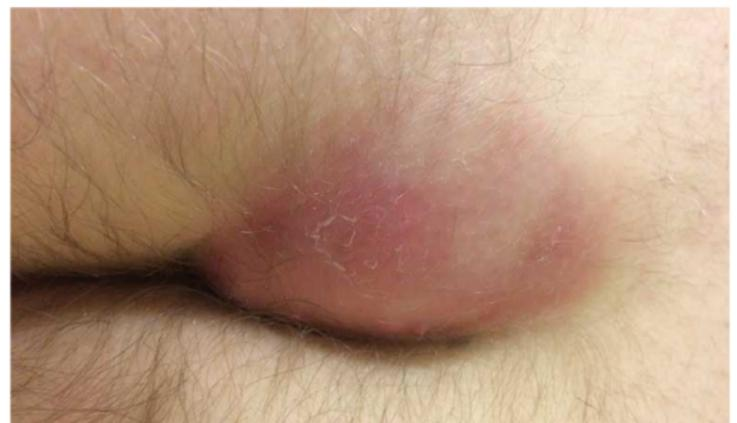

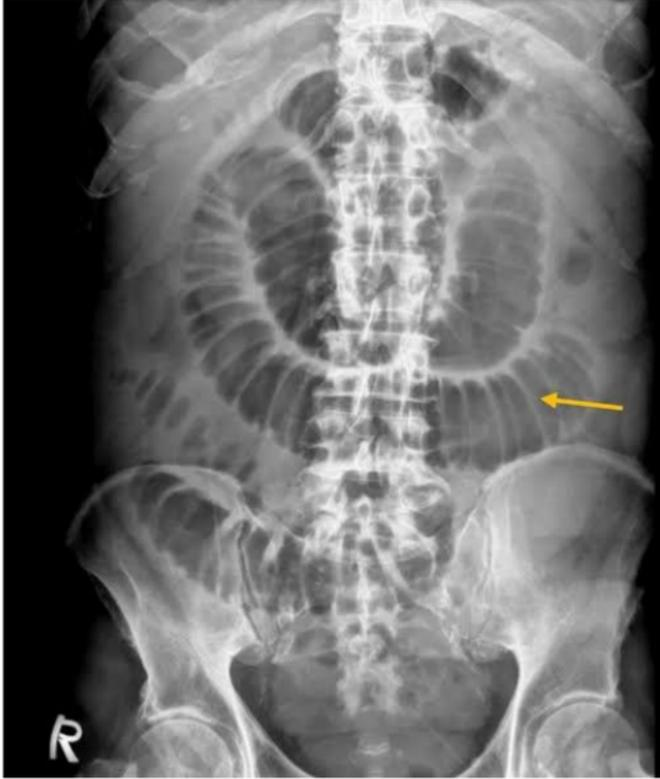

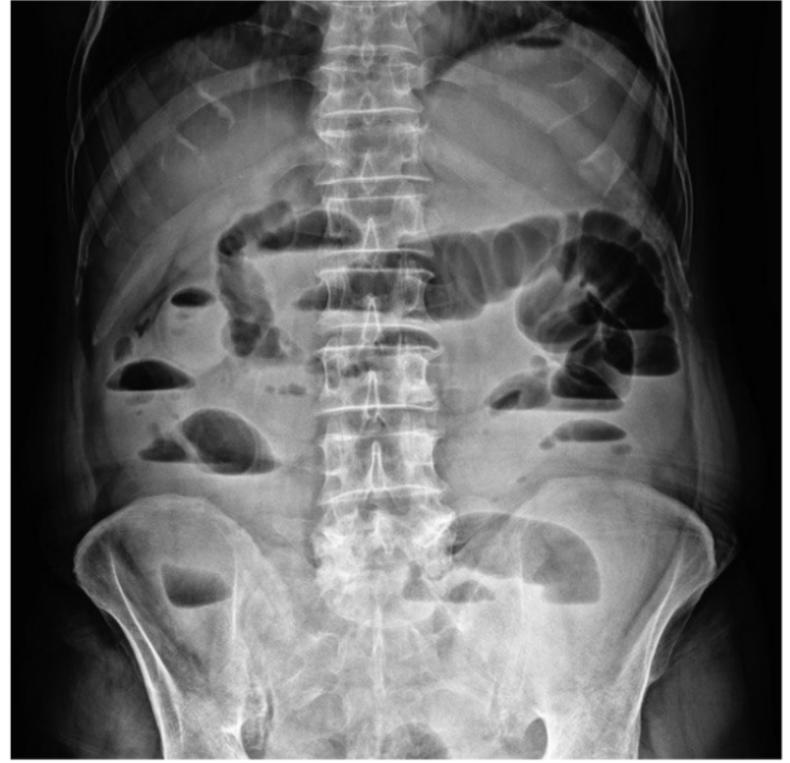

has multiple previous surgery

Q3- diagnosis

2 finding on x ray

cause

which best management for this case conservative or surgical



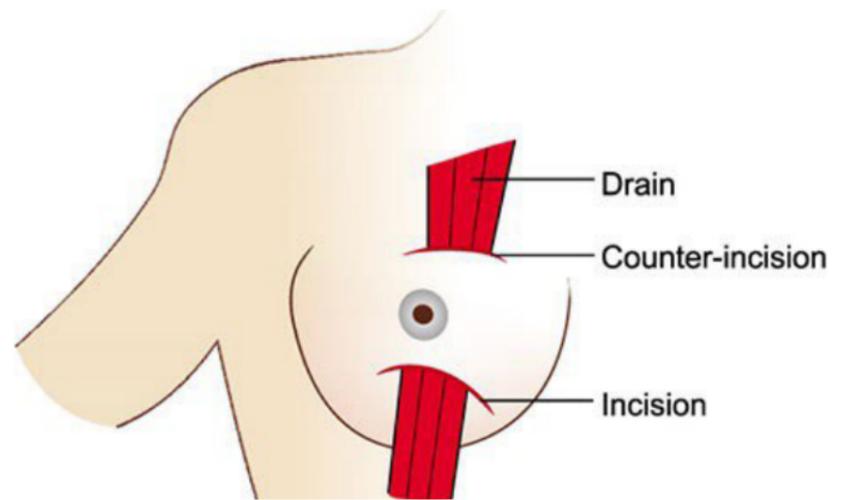

Q4- diagnosis

what the causative organism

what the surgical procedure has been done

what the name of the structure

the type of drain

