

Ophthalmology mini osce
rawh 31.Dec



Case 1

Q1: DIAGNOSIS:
CAPILLARY HEMANGIOMA

Q2: DRUG OF CHOICE:
SYSTEMIC PROPRANOLOL

Q3: BEST DESCRIPTION OF PROGNOSIS:
PROGRESSIVE GROWTH FOLLOWED BY SPONTANEOUS INVOLUTION**

Q4: MOST REFRACTIVE ERROR ASSOCIATED WITH :
ASTIGMATISM **
ANISOTROPIA ONLY
MYOPIA
HYPEROPIA

Q5: COMPLICATION :?
DEPRETIVE AMBLIOPIA



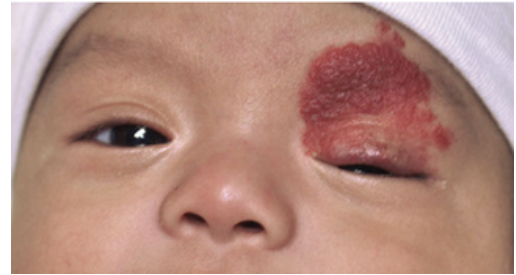

Case 2

Q6: DDX?
NEOVASCULAR GLAUCOMA

Q7: M.C UNDERLYING CAUSE ?
DIABETIC RETINOPATHY

Q8: COMPLICATION :
FIBROVASCULAR DEVELOPMENT THAT CAUSE CLOSED ANGLE GLUCOUMA

Q9: TTT?
PANRETINAL PHOTOCOAGULATION+ ANTI VEGF



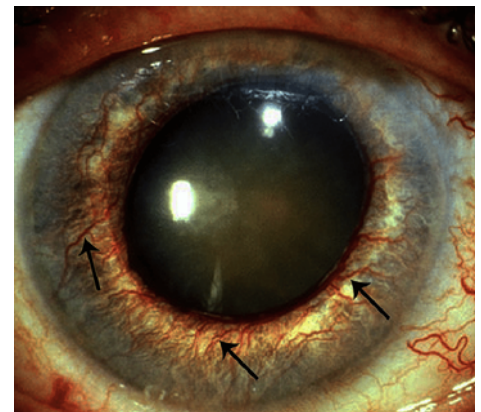

Q10: PAINLESS SWELLING IN UPPER LED :
CHALEZION

Case 3 **PUSTULE OF MOLL**

Q11: PATHOPHYSIOLOGY:
CHRONIC LIPOGRANULOMATOUS **
VIRAL INFECTION OF MEBOMIAN GLAND
BACTERIAL INFECTION



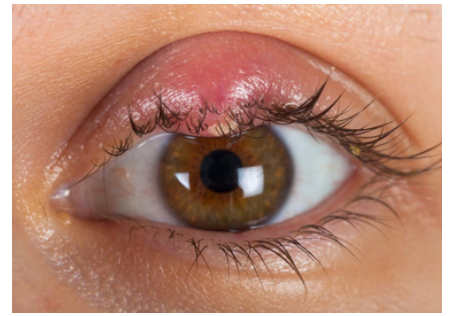

Q12: FIRST LINE OF MANAGEMENT :
WARM COMPRESS **
TOPICAL ANTI VIRAL

113: CASE SENARIO ,, DIAGNOSES:
CENTRAL ARTERY OCCLUSION

Case 4

Q14: CAUSE OF THIS APPEARANCE:
PRESERVATION OF CHOROID NETWORK



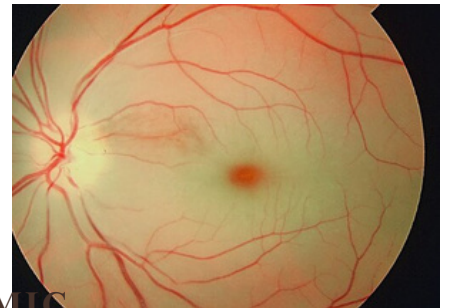

Q15: MOST COMMON ASSOCIATED SYSTEMIC DISEASE:

CAROTID ATHEROMA*

DM

HTN

Q16: TURE ABOUT PROGRESSION:
CAUSE PERMANENT VISION LOSS IN MOST CASES

Q17: FIRST URGENT TREATMENT:

OCCULAR MASSAGE .. **

HIGH DOSE CORTICOSTEROIDS

Q18: THIS PIC PRESENTS:

Case 5 **HYPHEMA**

Q19: FIRST INVESTIGATION YOU WOULD DO :
MEASURE IOP



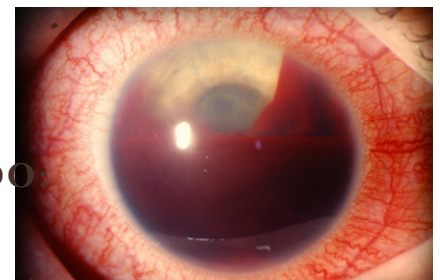

Q20: MOST COMMON COMPLICATION ASSOCIATED WITH TRAUMATIC TYPE :

REBLEEDING **

CHOROID RUPTURE

RETINAL DETACHMENT

Case 6

**Q21: PT COME WITH ITCHING REDNESS ...
MOST LIKELY ?**

VERNAL CONJUNCTIVITIS**

BACTERIAL INFECTION

VIRAL INFECTION

ALLERGIC CONJUNCTIVITIS(ACUTE)

CONJUNCTIVITIS DUE TO CONSTANT CONTACT LENSE USE



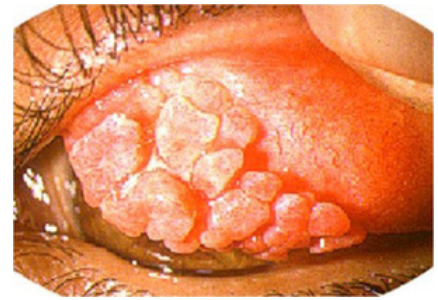

**Q22: COMMONLY ASSOCIATED WITH :
ECZEMA ATOPY ASTHMA**

Q23: MANAGEMENT:

TOPICAL ANTIHISTAMINE & MAST CELL STABILIZERS **

SURGICAL REMOVAL OF THE PAPPILY

Case 7

Q24: DDX?

CONJUNCTIVAL NEVI

Q25: HOW TO DISTINGUISH IT FROM MELANOMA?

BLOOD VESSELS FEEDING

CONTAINS INTRALESIONAL CYSTS**

REACH CORNEA

APPEARS AT OLDER AGES

...

Q26: TREATMENT ??

NO TREATMENT& FOLLOW UP *

SURGERY

CHEMOTHERAPY

RADIOTHERAPY



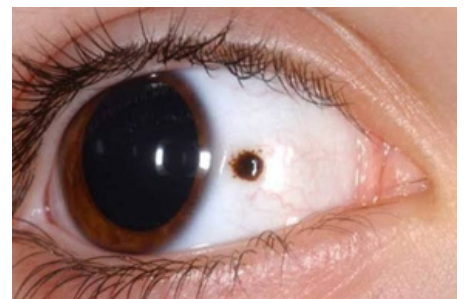

DONE BY :

BARAA AHMAD & ALA' SARAIRAH