# 1) Maxillary right central incisor x4



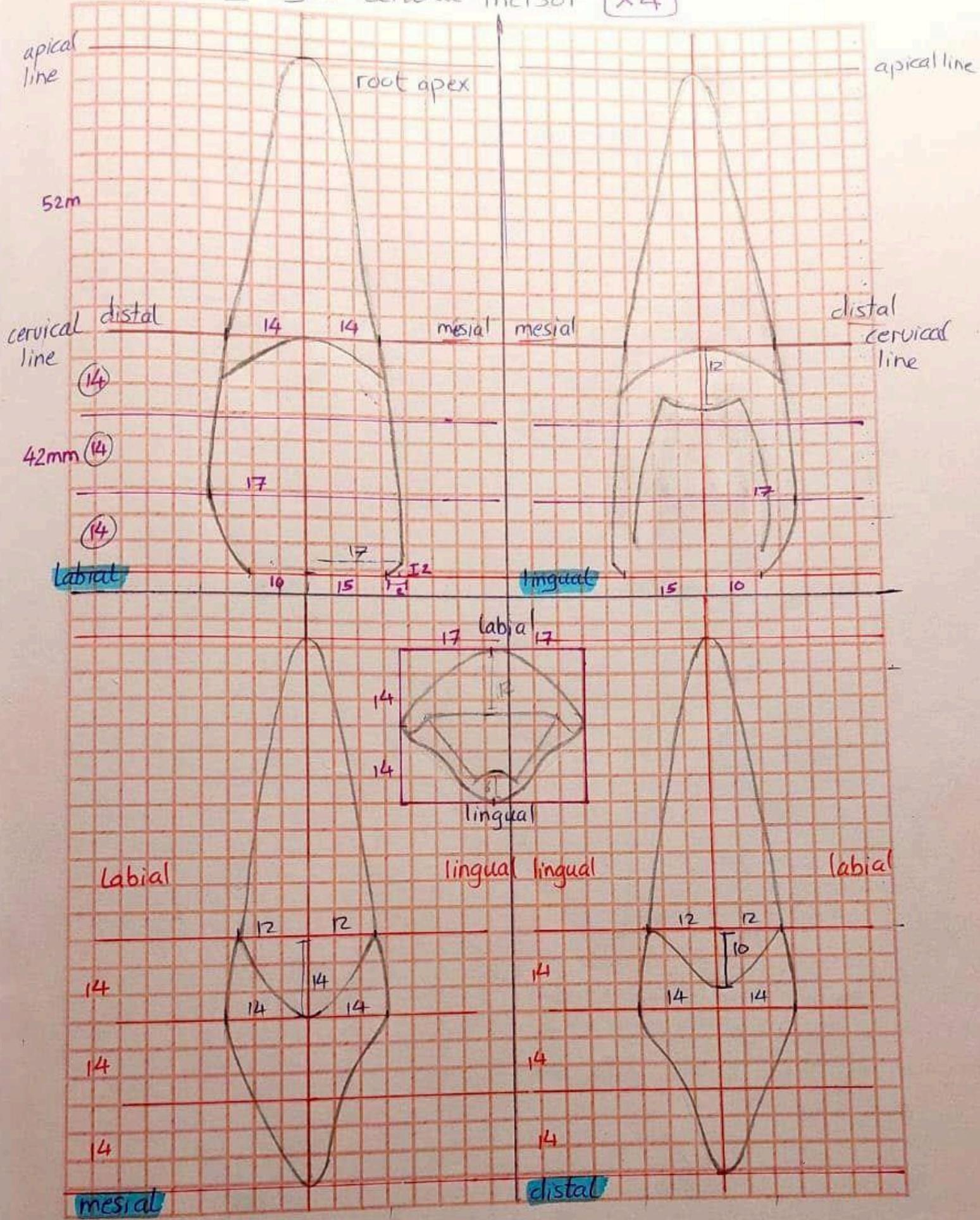

Maxillary left central incisor x4

52

42



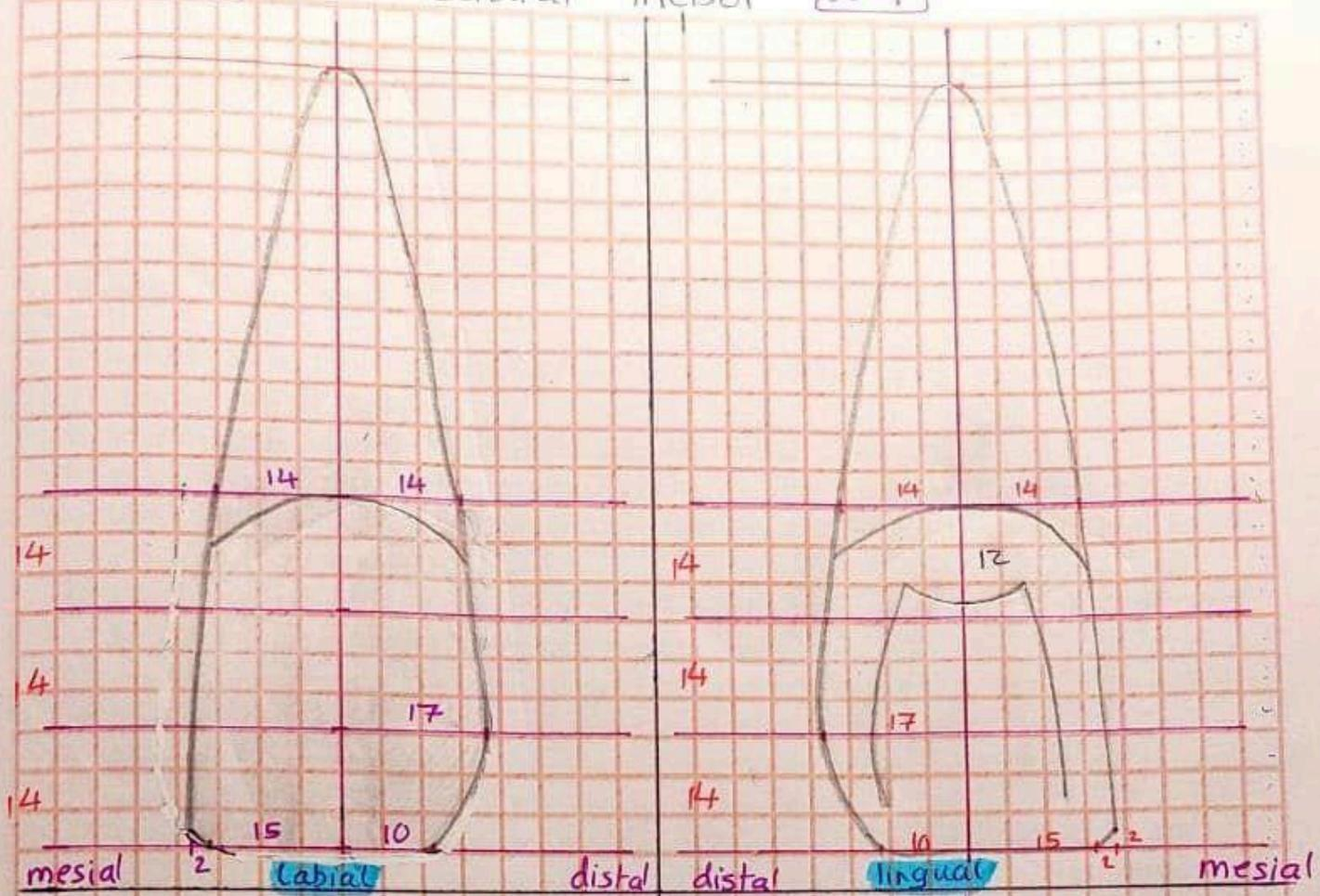

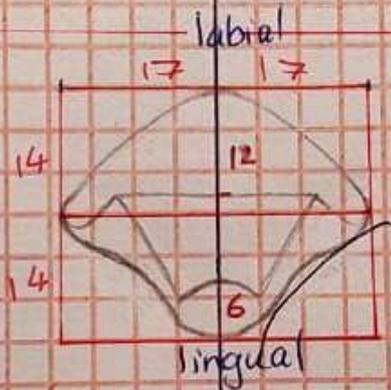

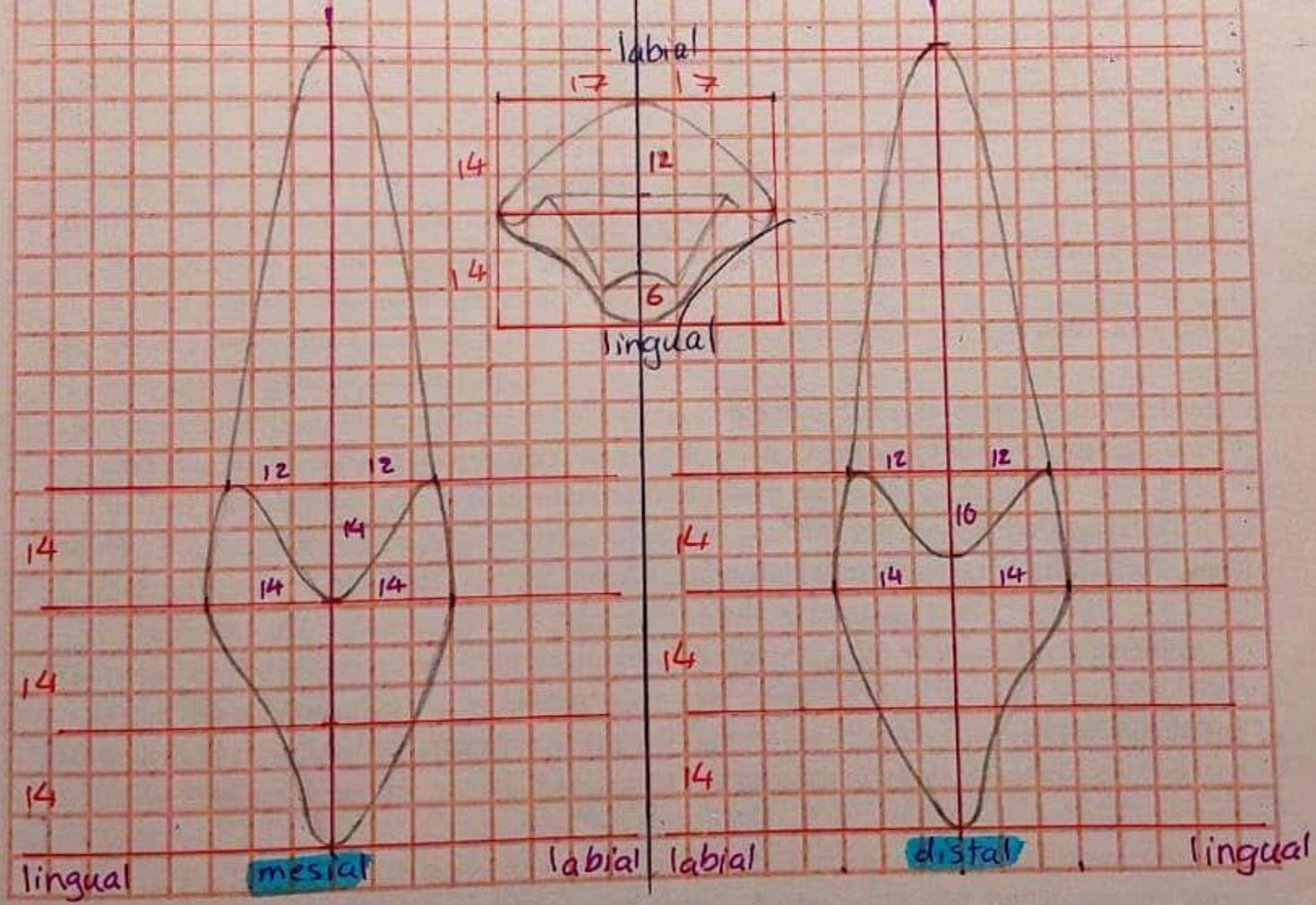

# 3] The right Maxillary Canine \*4]

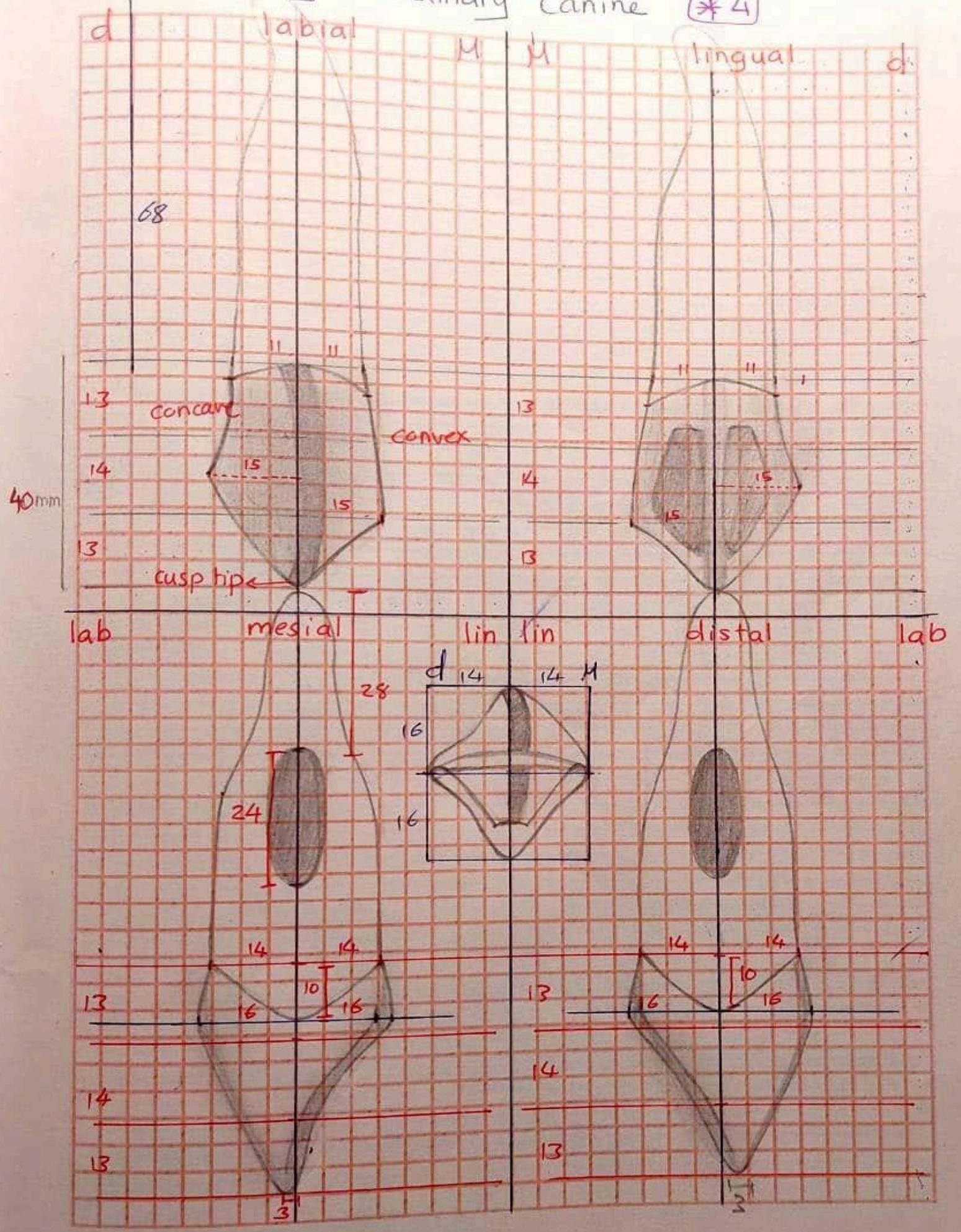

# 13 the left Maxillary canine

\* 4

M labial d' d lingual M

68



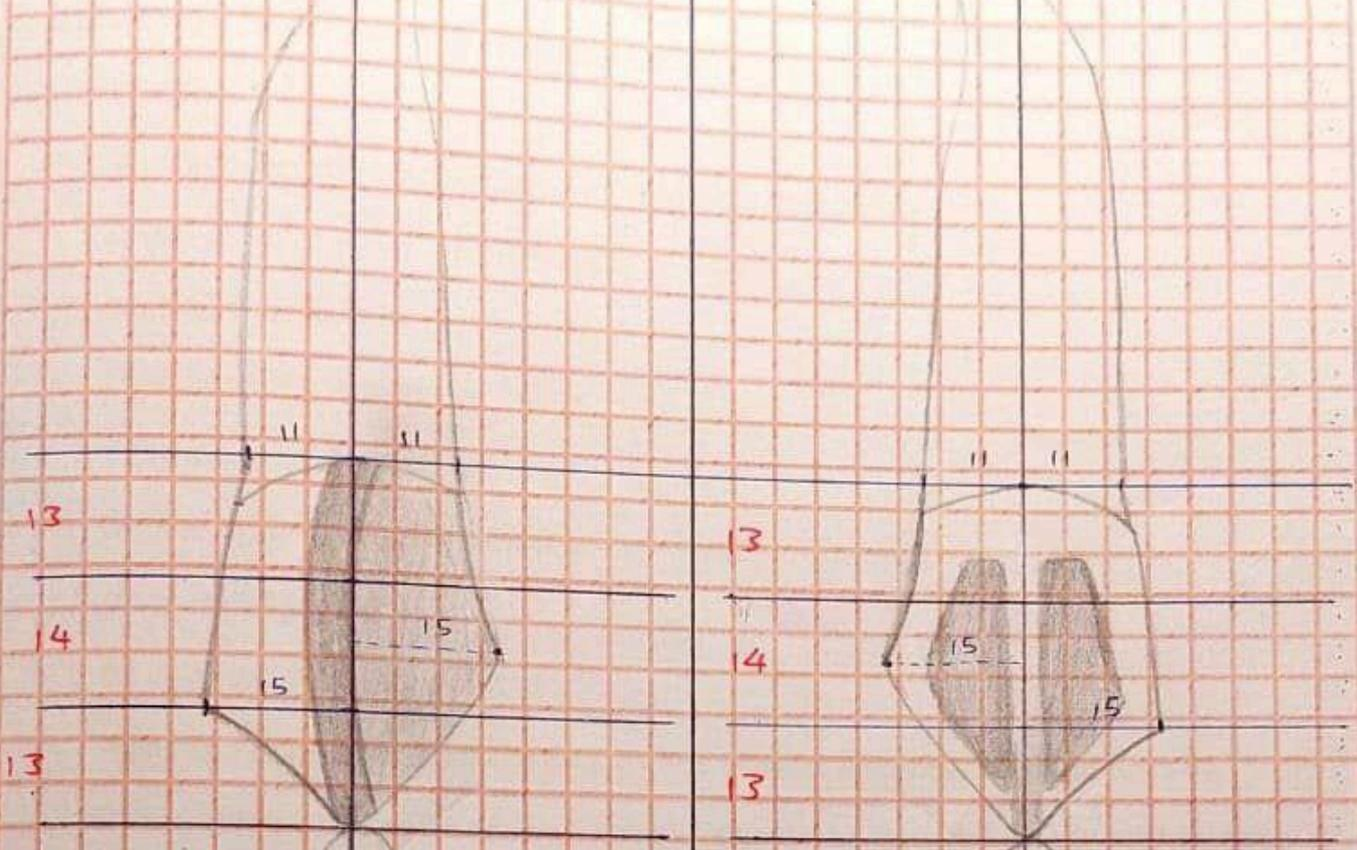

40

22

lin mesial M lab lab d distal lin

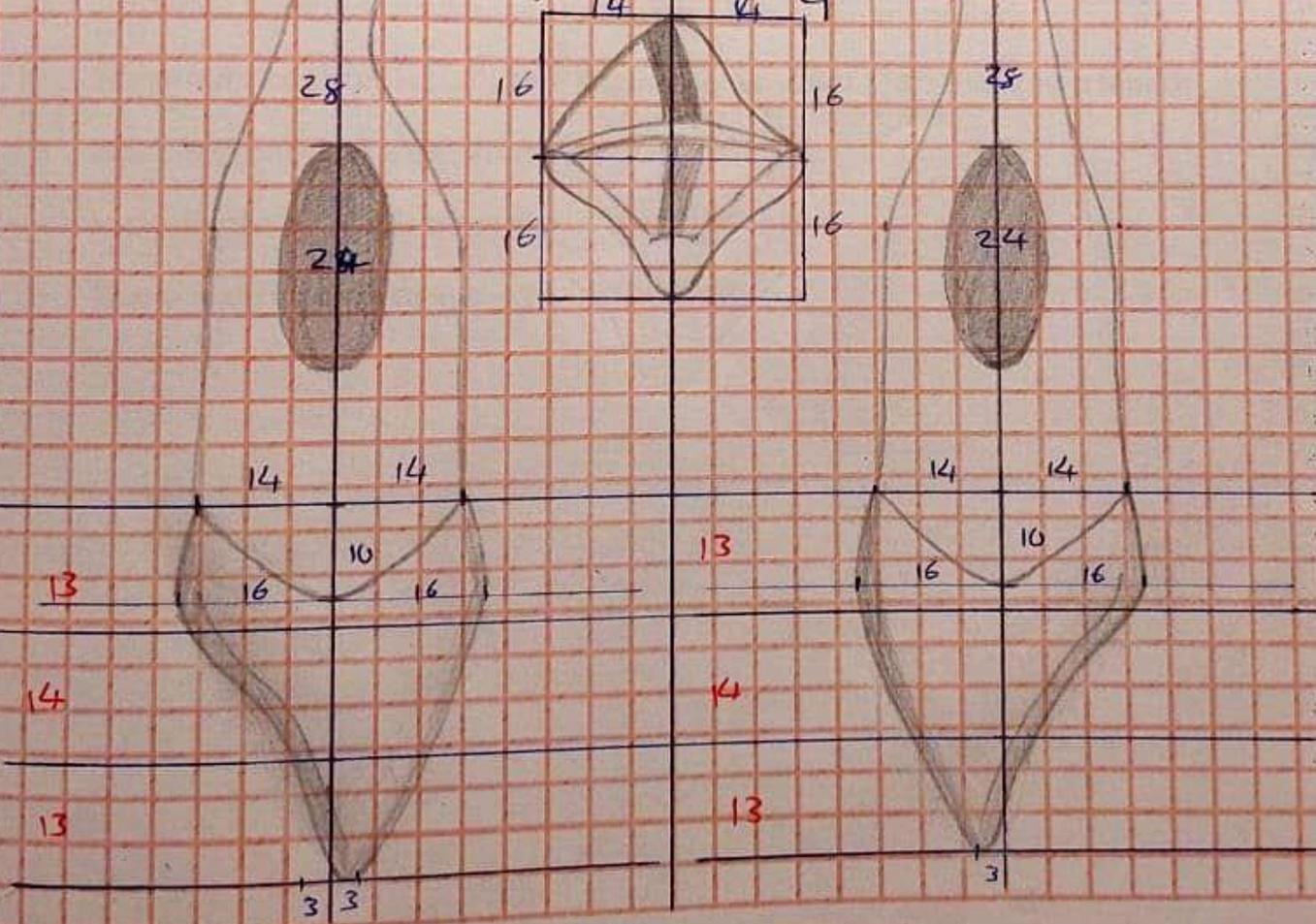

40

# 4) Maxillary Right first premolar \*4



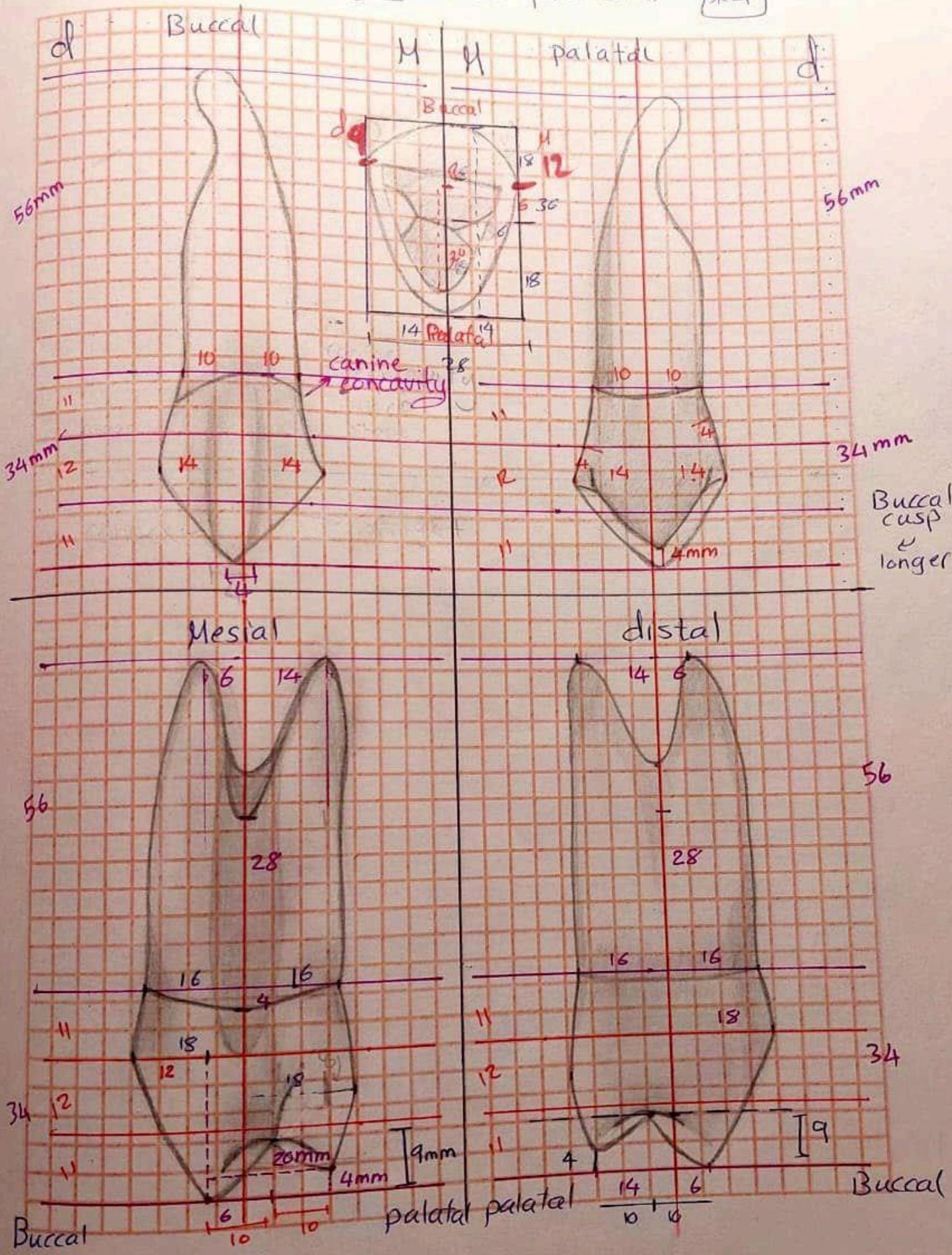

47 Mandibular right Permanent first premolar \*4



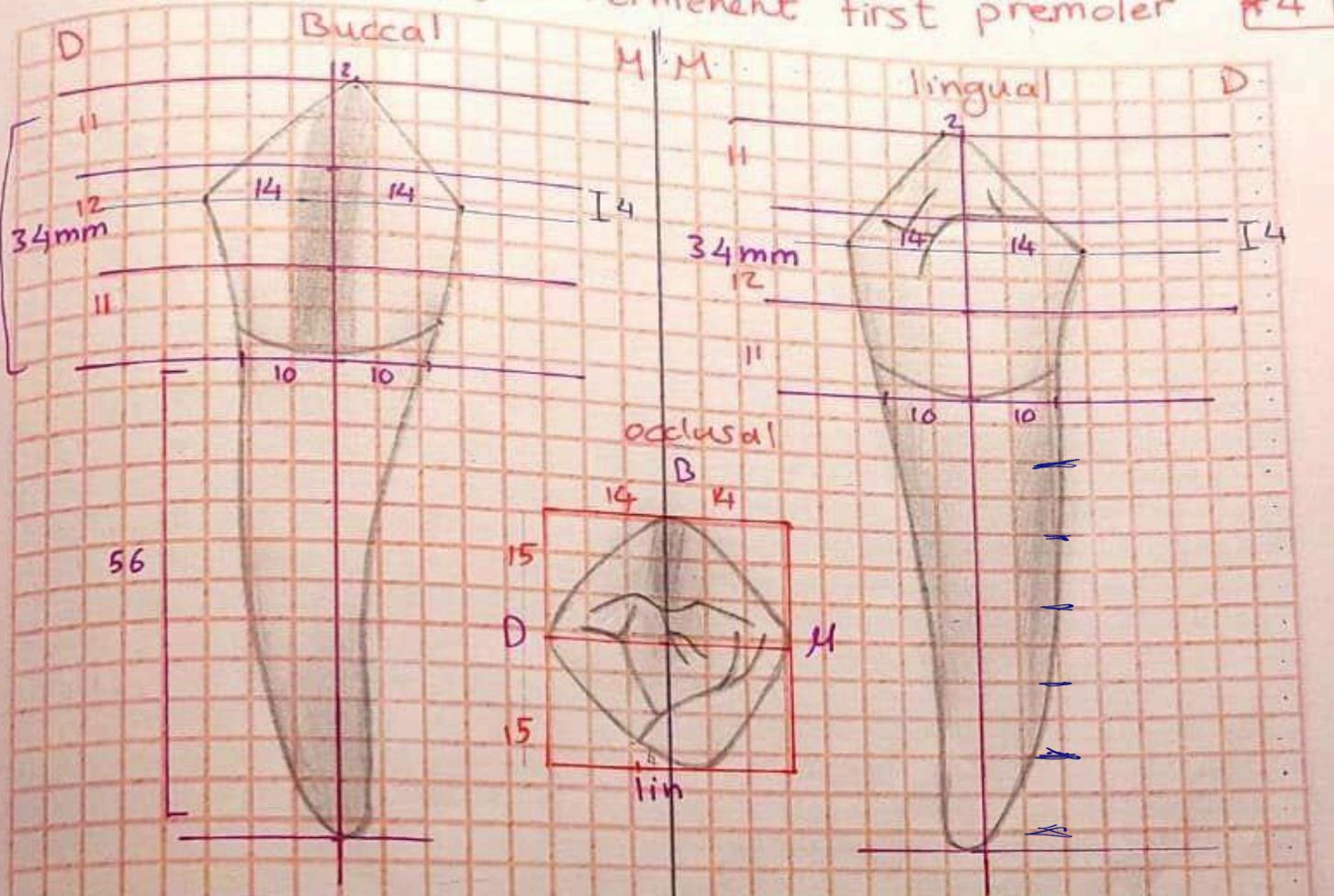

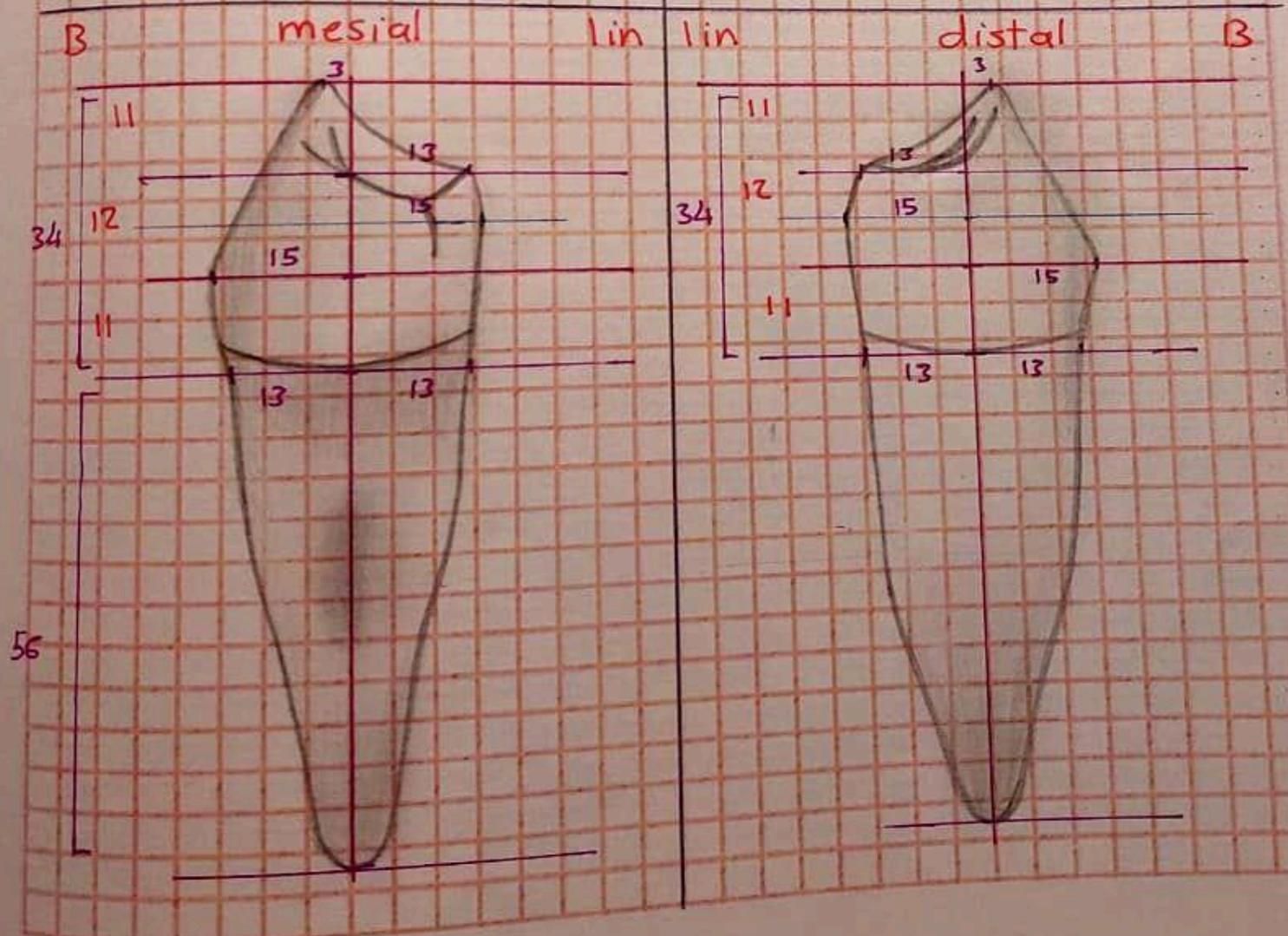

# 6) Maxillary Permanent Right first Molar \*3



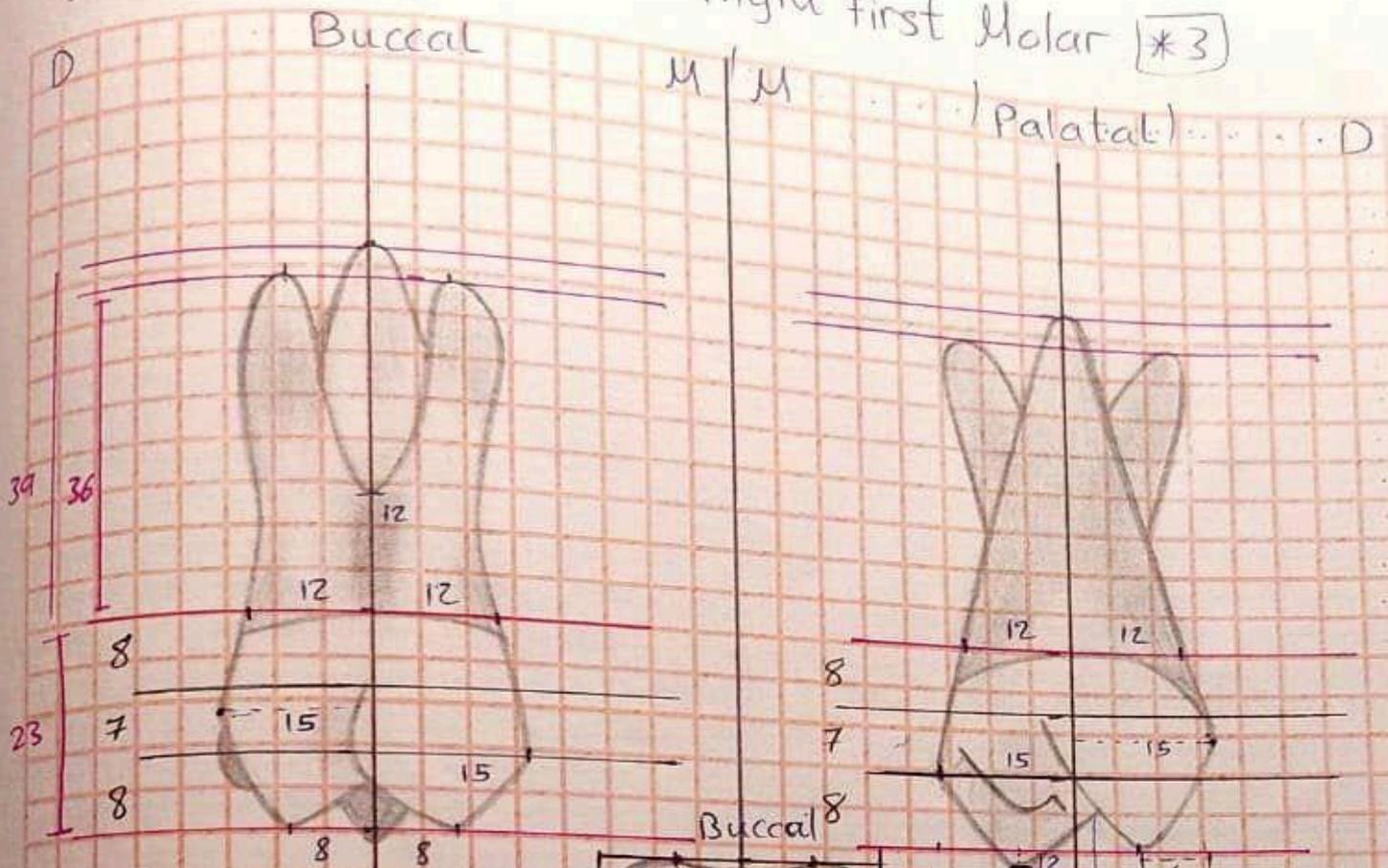

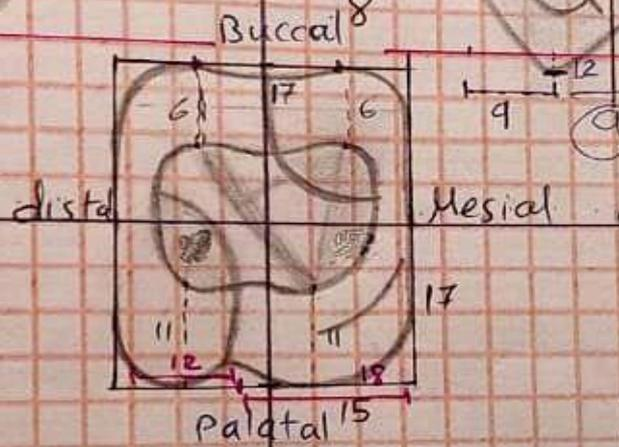

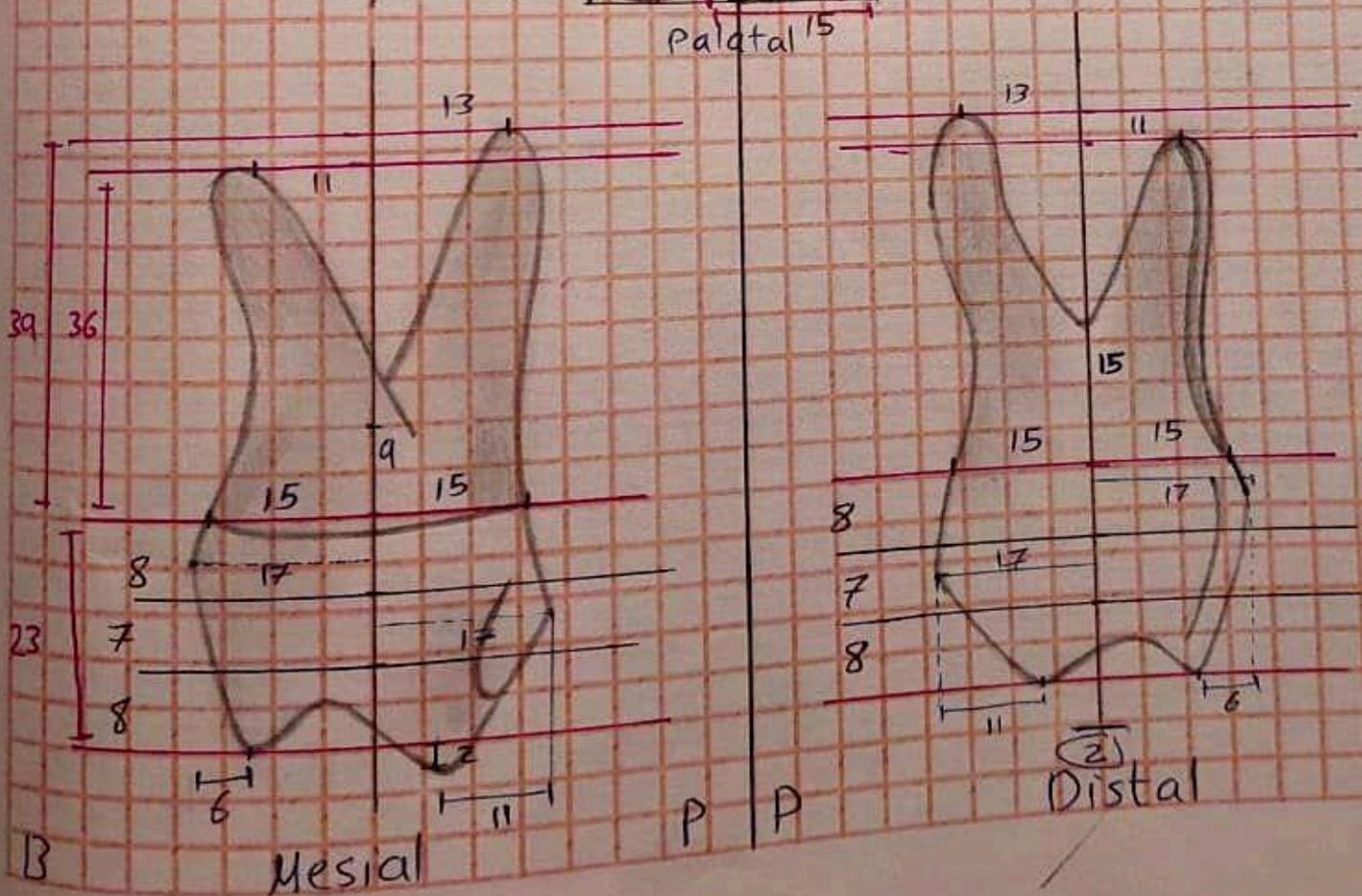

67 Mandibular Right Permanent First Molar x3

