

PHARYNGEAL APPARATUS 1



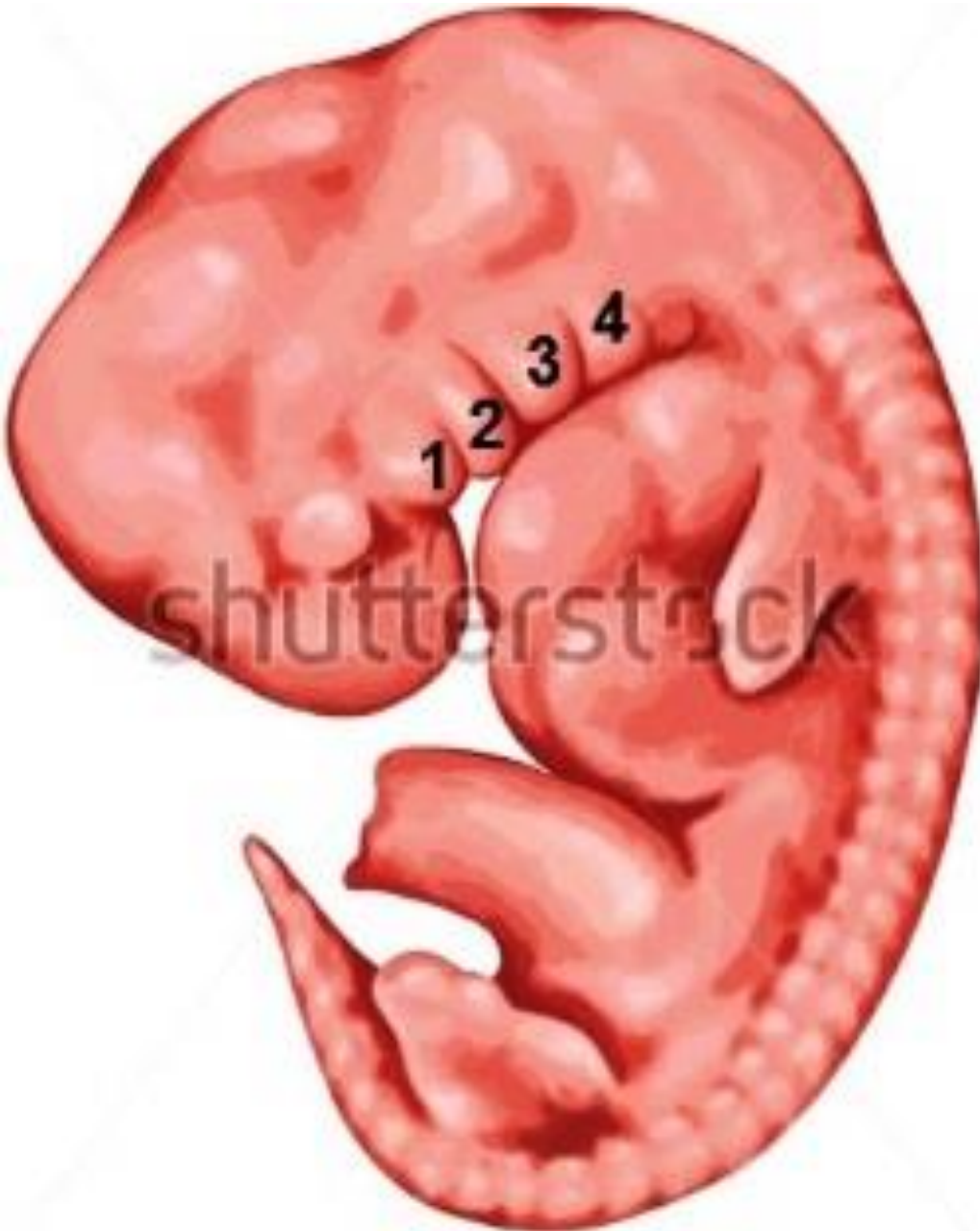

BY

DR ABULMAATY MOHAMED
ASSISTANT PROFESSOR
ANATOMY & EMBRYOLOGY
MUTAH UNIVERSITY

REV.

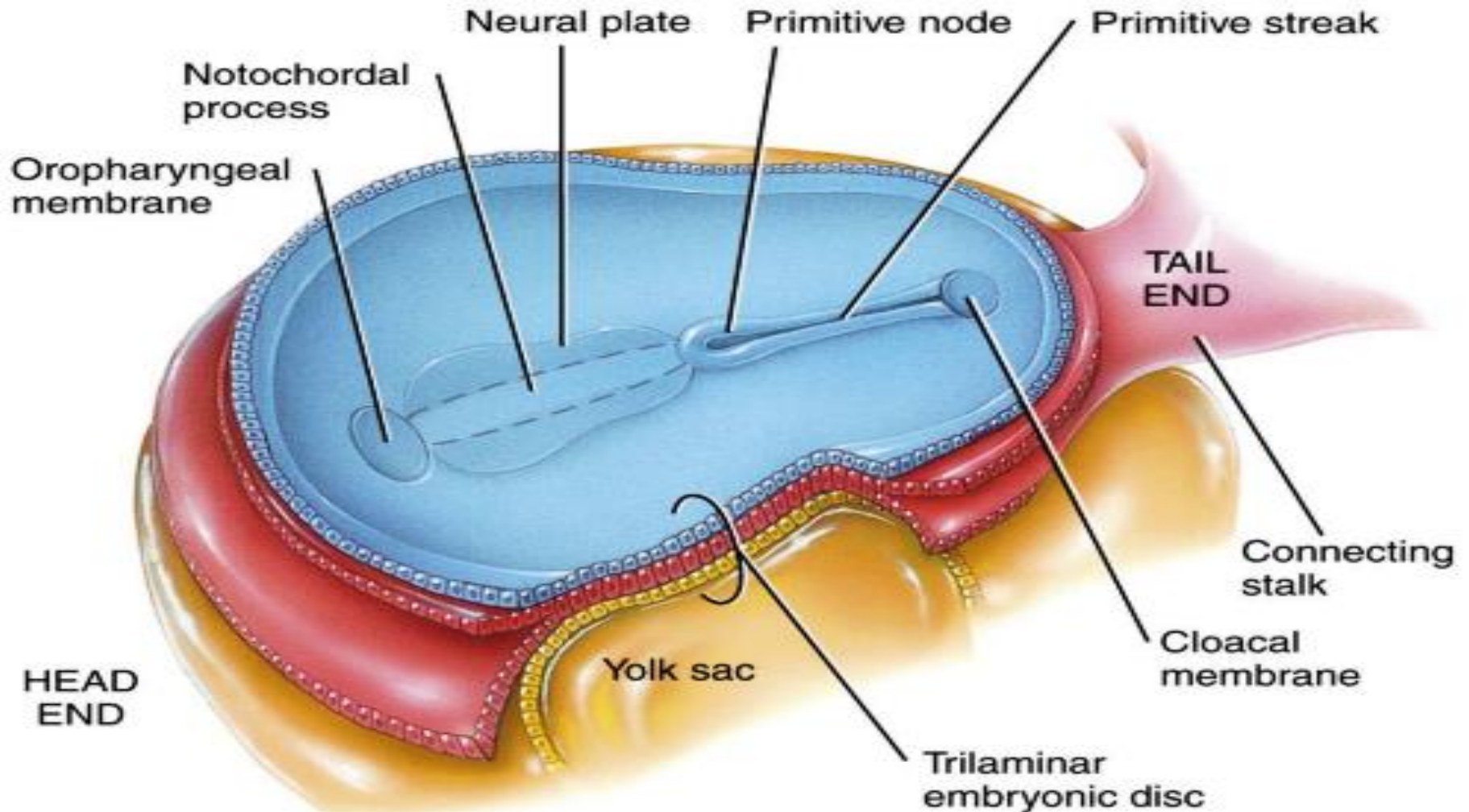

(a) Dorsal and partial sectional views of trilaminar embryonic disc, about 16 days after fertilization

REV.



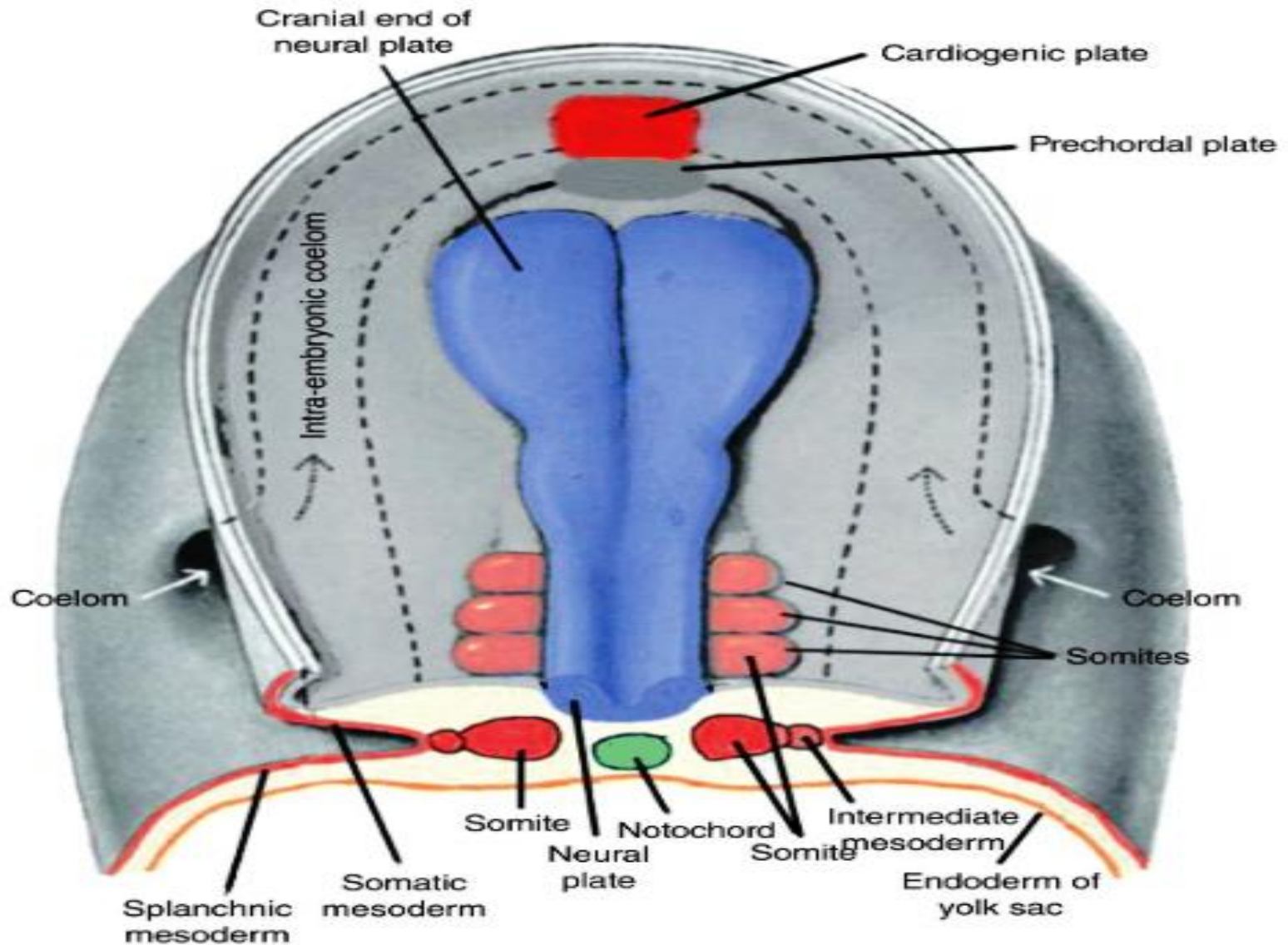

REV.







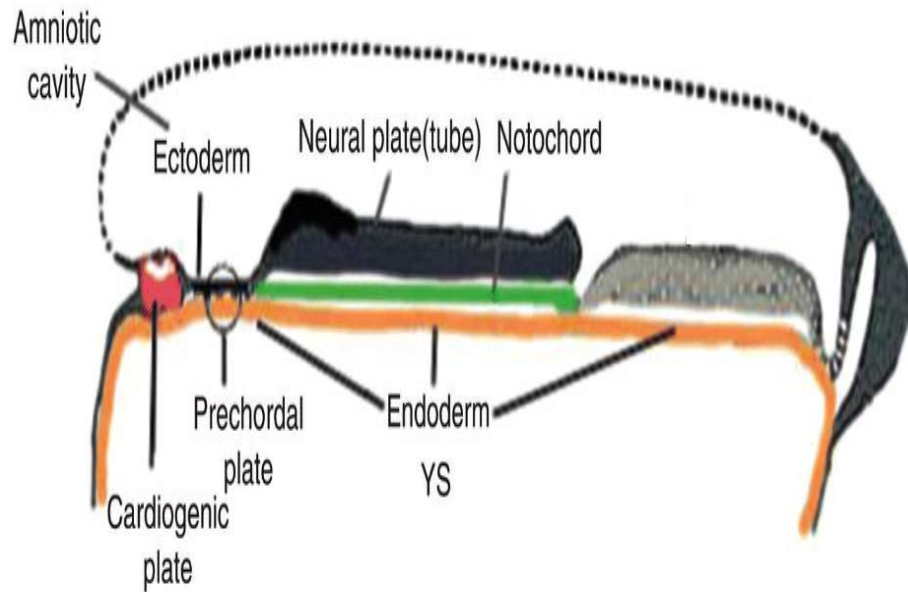

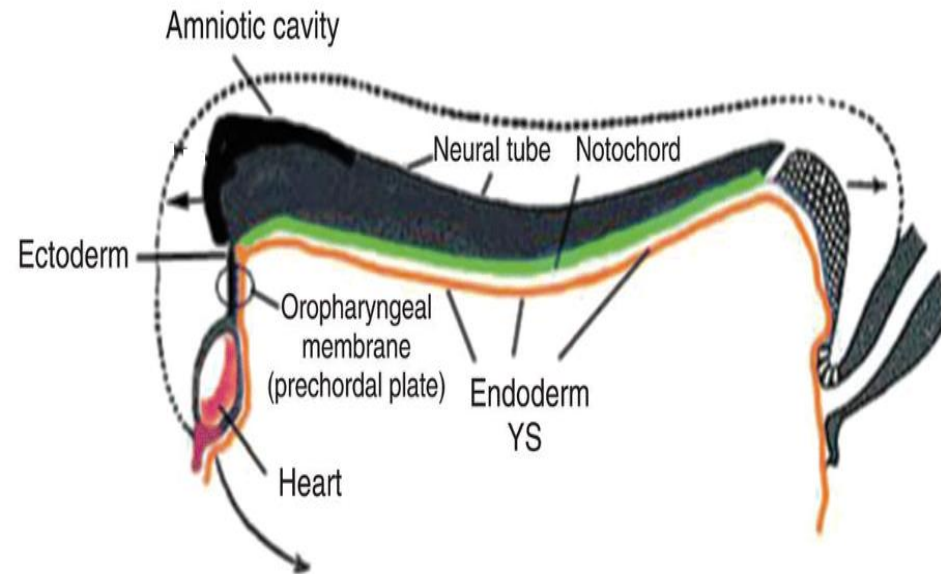

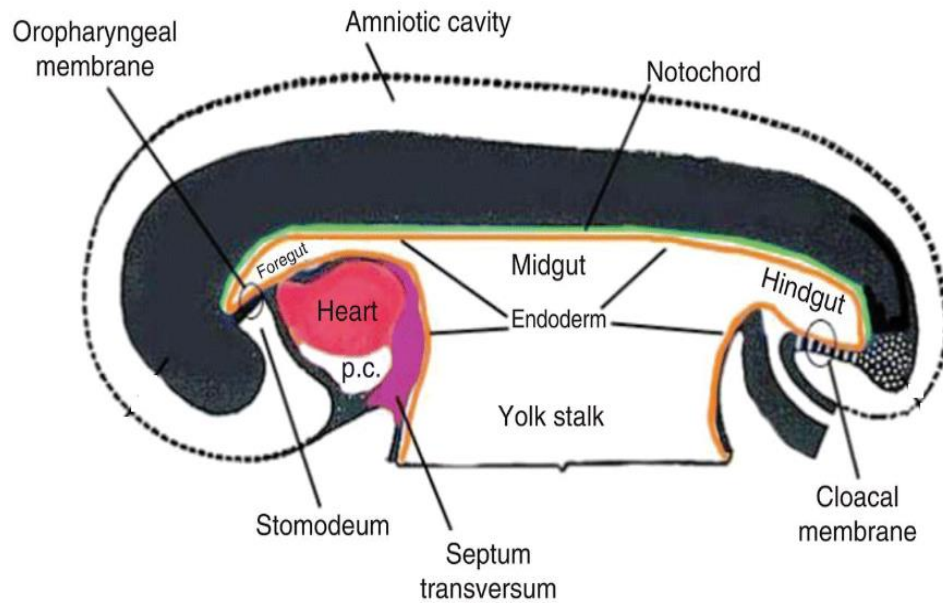

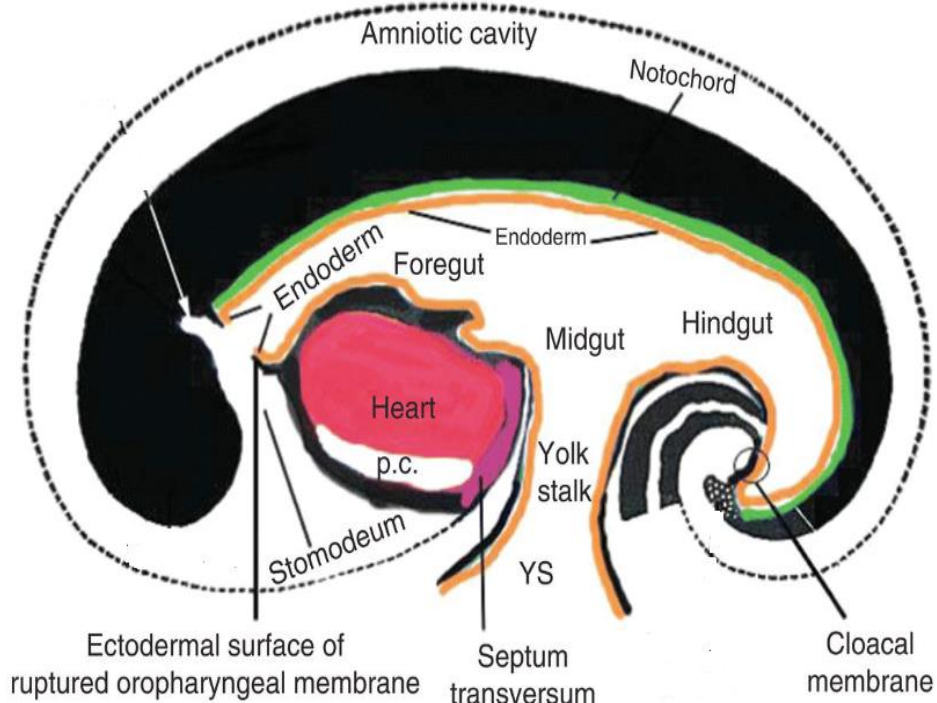

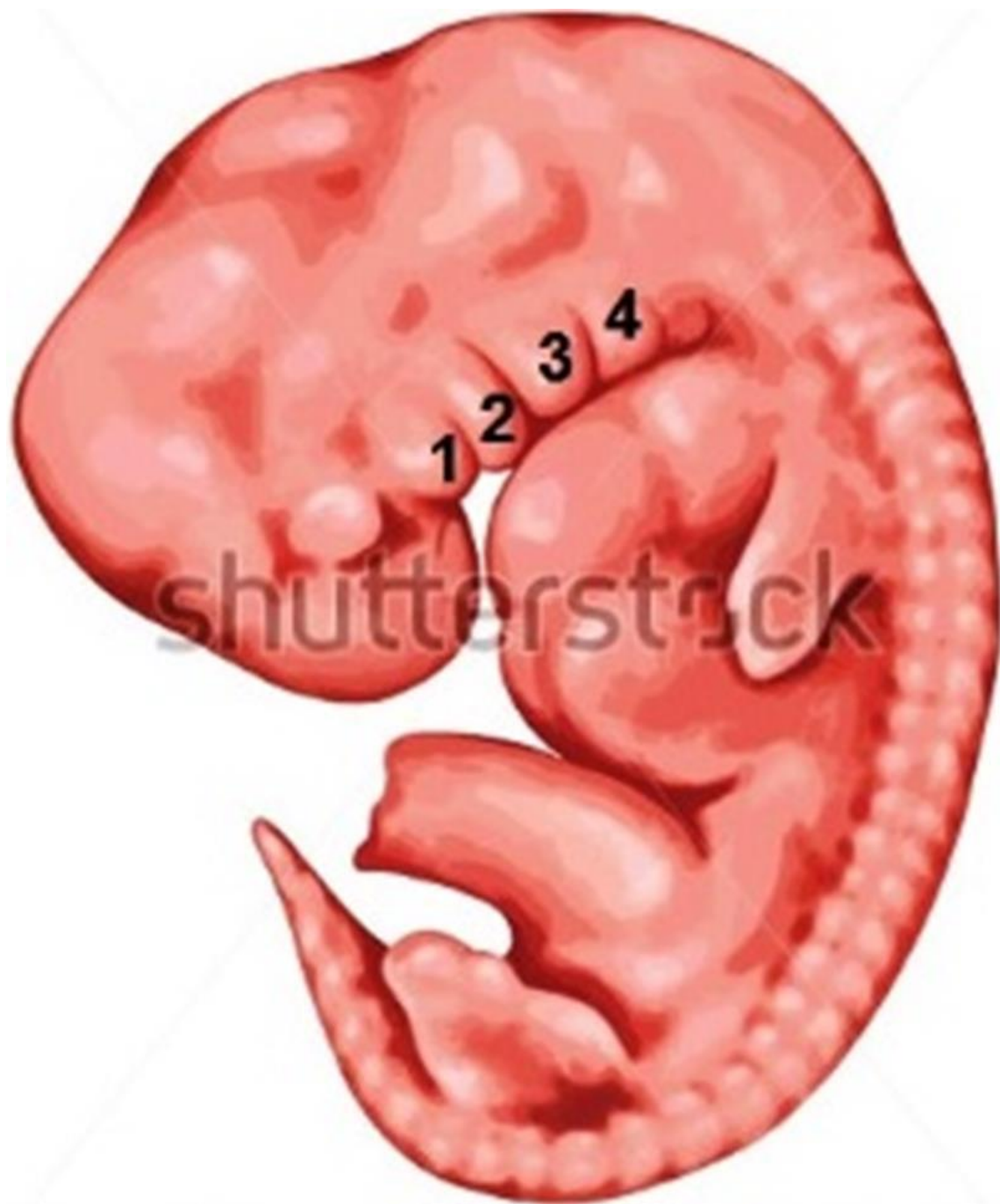

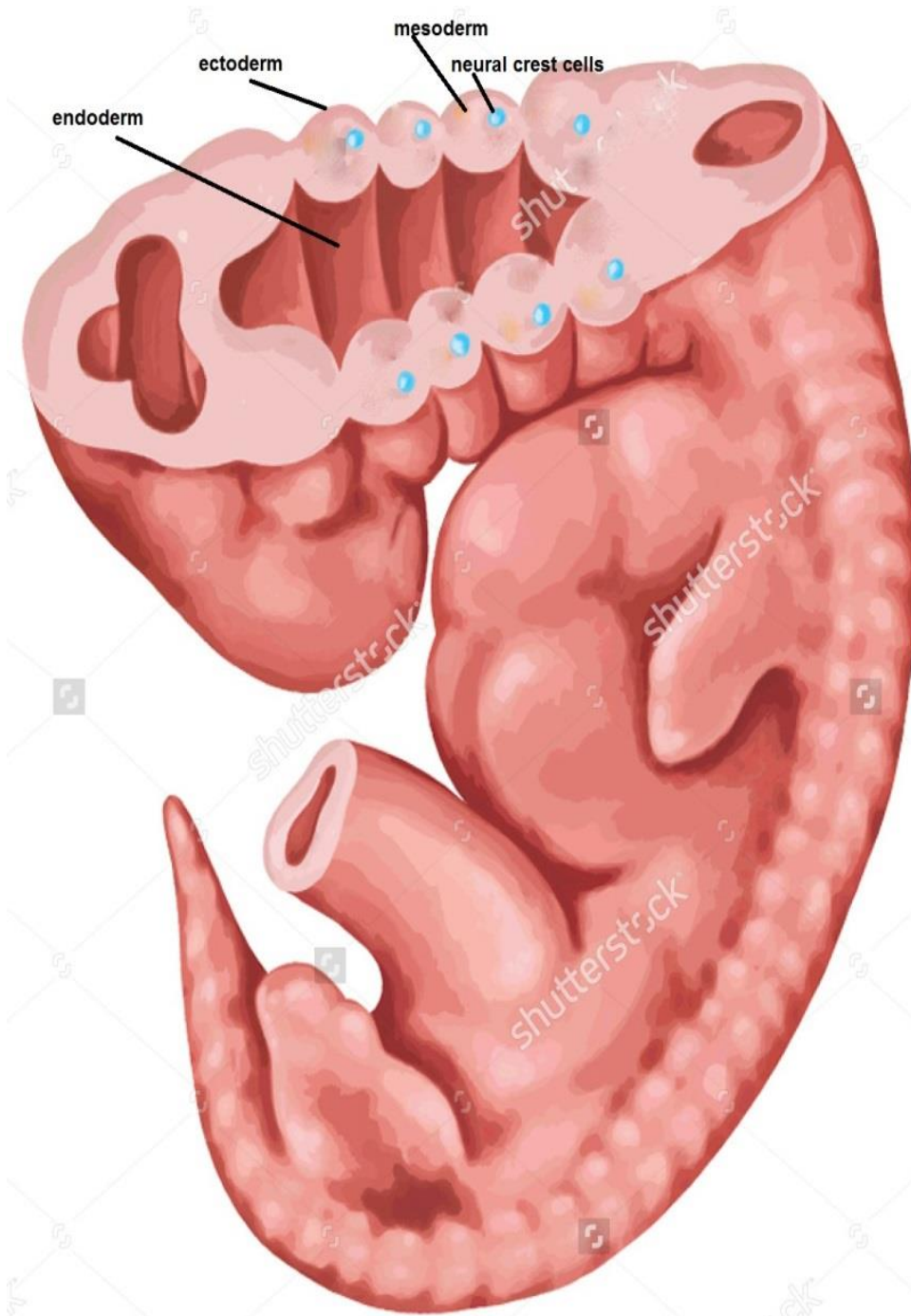

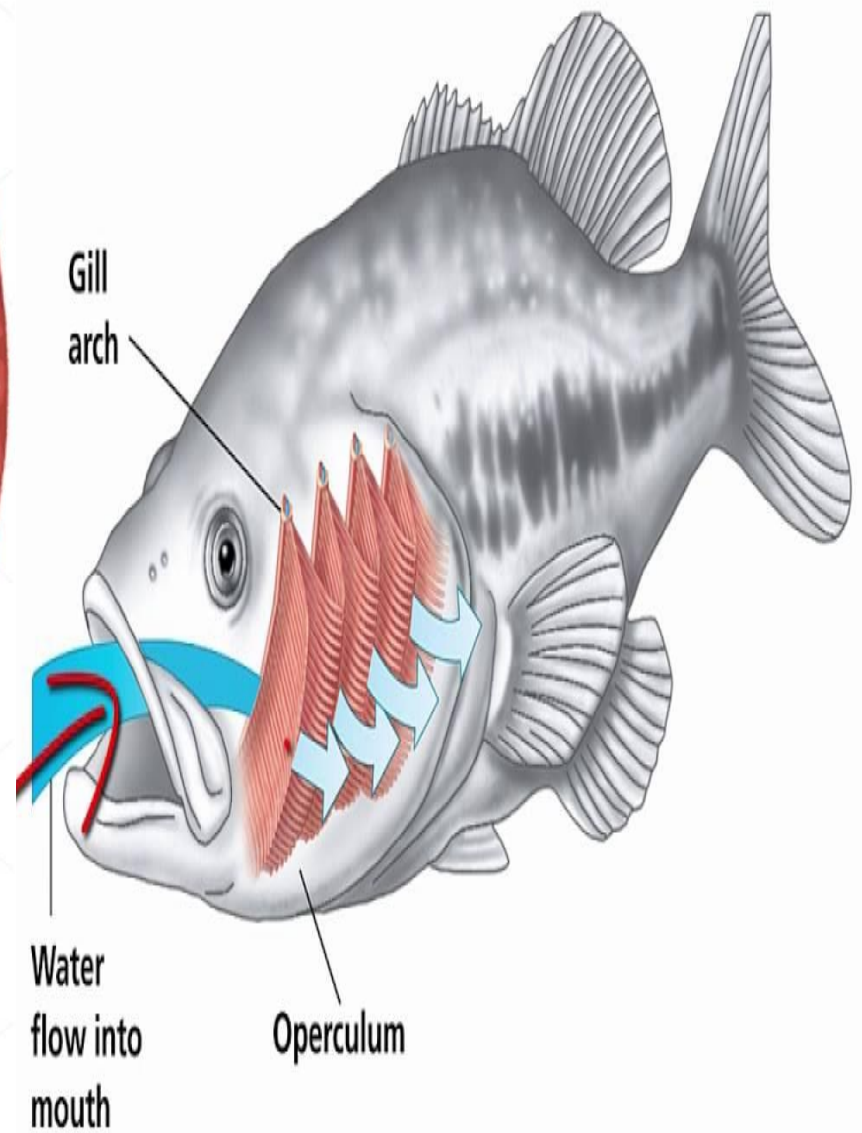

PHARYNGEAL ARCHES

Def.: 6 pairs of cylindrical thickenings in side wall of primitive pharynx

Formation:

- thickening of the mesoderm in side wall of primitive pharynx at 6 sites
- neural crest cells migrate to the core of mesoderm of the arch

Structure: from inside to outside

- endoderm of primitive pharynx
- mesoderm
- core of neural crest cells
- ectoderm of side of neck



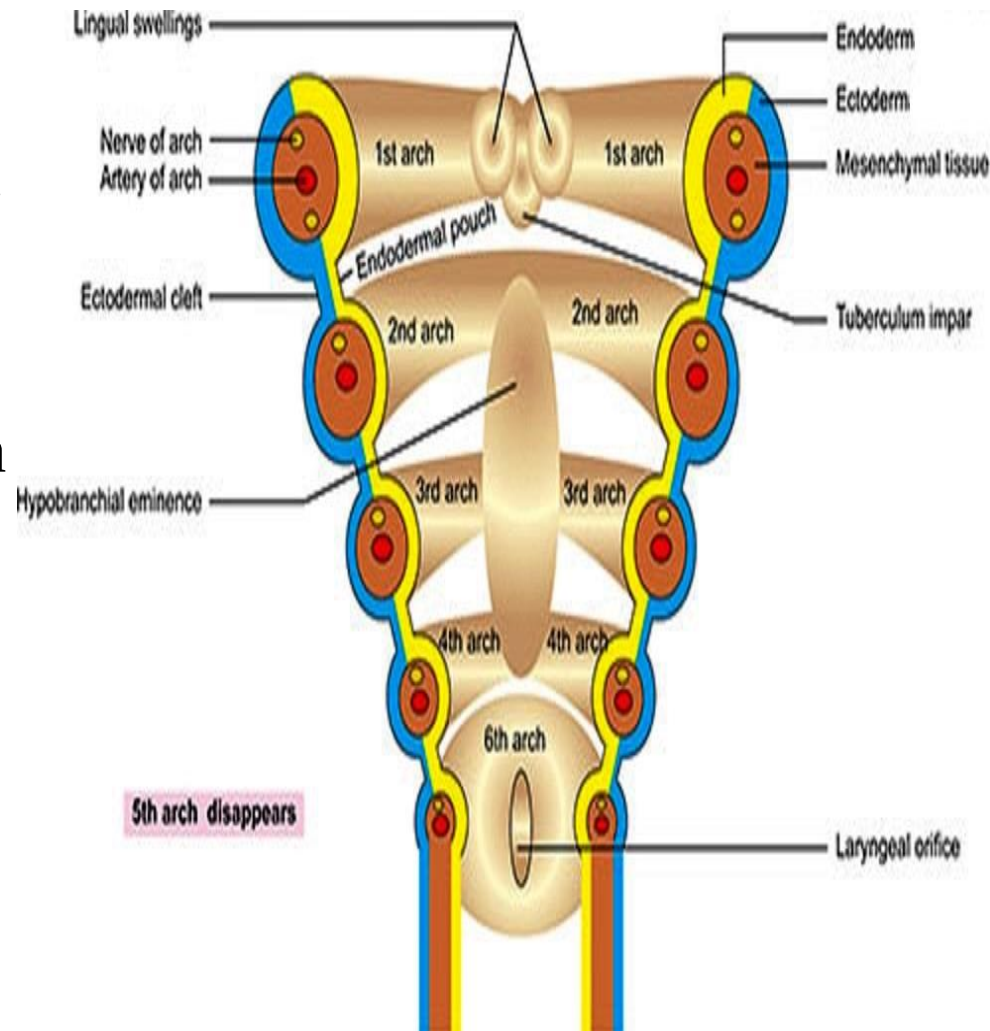

PHARYNGEAL ARCHES

Features:

- They appear in craniocaudal order as the 1st arch is the most cranial and the 6th arch is the most caudal
N.B. 1st arch is called mandibular arch
2nd arch is called hyoid arch
- Internally They are separated from each other by grooves called pharyngeal pouches that are lined by endoderm
- Externally they are separated from each other by grooves called pharyngeal clefts that are lined by ectoderm



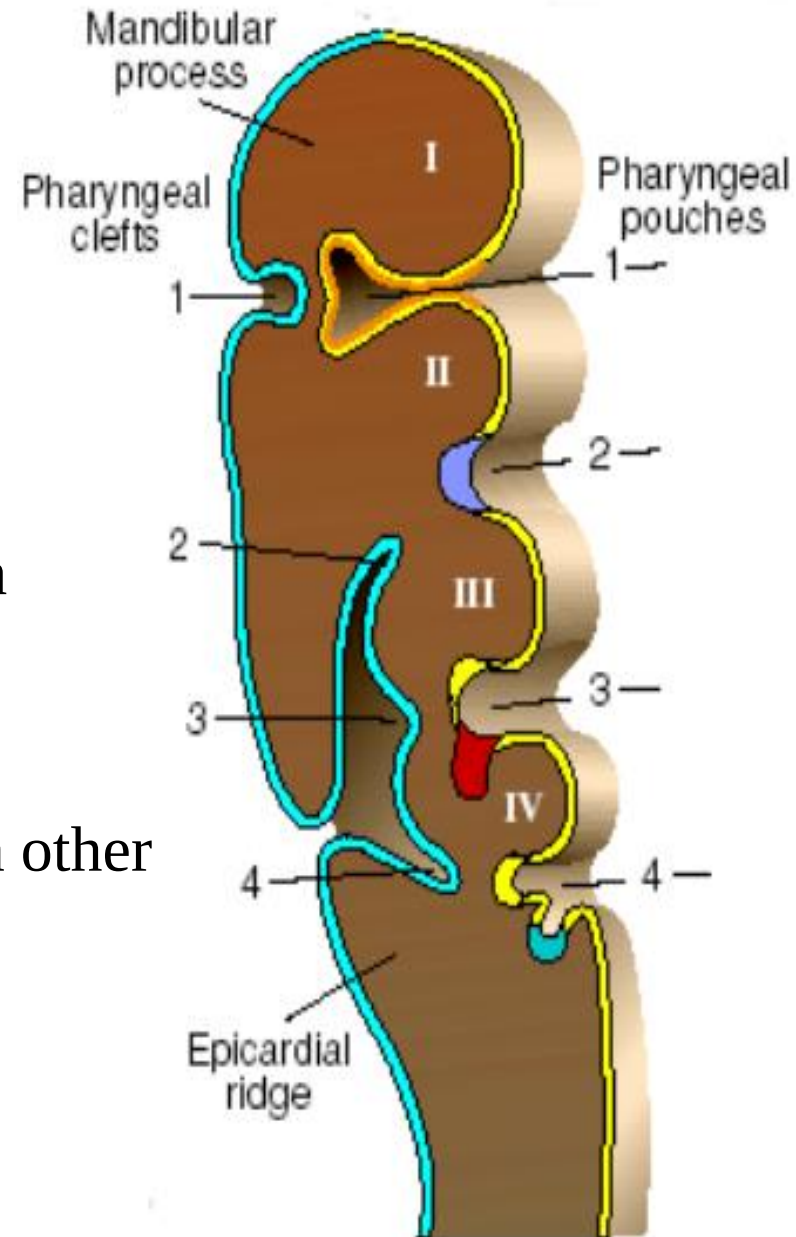

PHARYNGEAL ARCHES

Features:

- 5th arch is rudimentary & disappear
- 6th arch is not prominent
- 1st arch is the most prominent
- The 2nd arch grow caudally over the other arches forming cervical sinus on side of neck



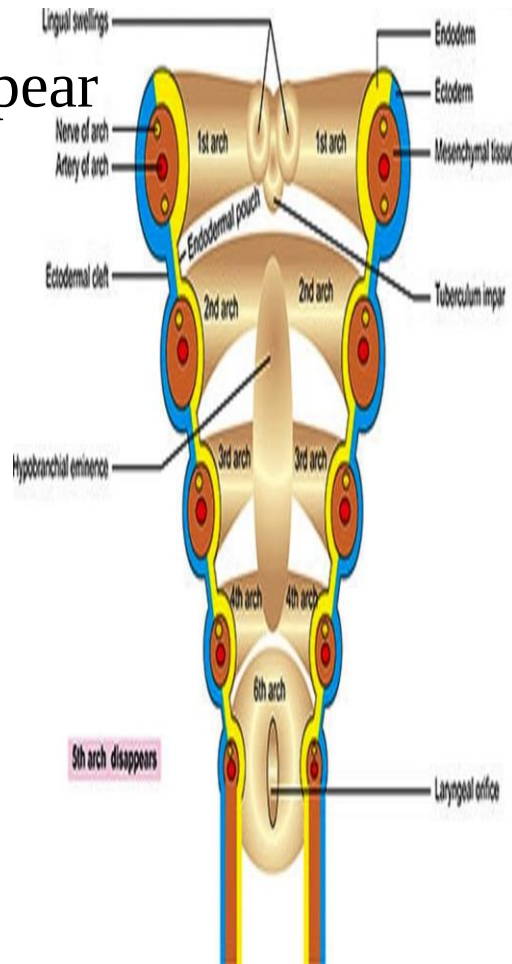

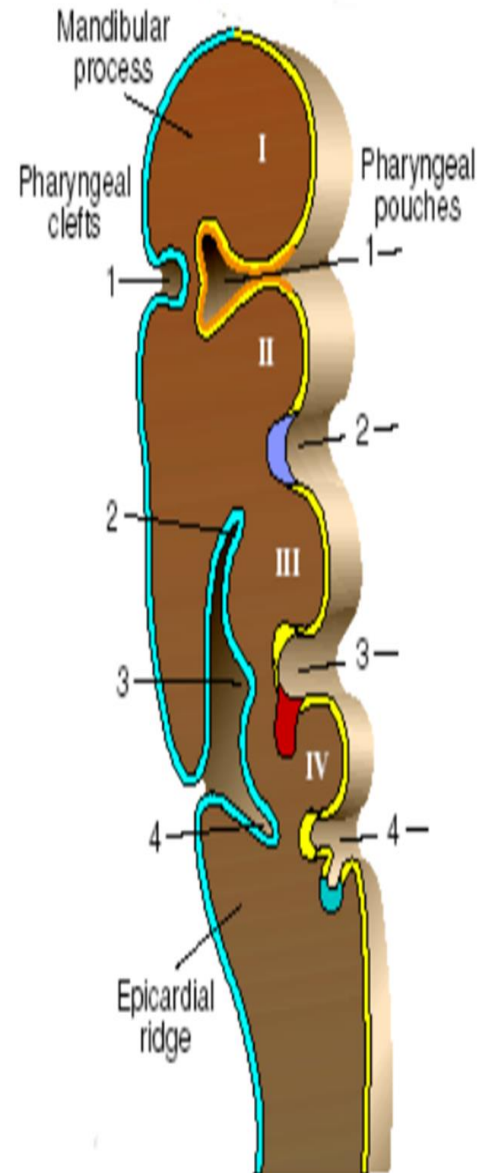

PHARYNGEAL ARCHES

Fate:

- The neural crest cells:-

forms the skeletal component of neck & face

- The mesoderm:-

form the muscular component of neck & face

- The Ectoderm:-

forms the skin of side of neck & face

N.B: muscular component of each arch has its own

- blood supply: one of aortic arches

- nerve // : cranial nerves

1st supplied by mandibular of trigeminal n.

2nd // // facial n.

3rd // // glossopharyngeal n.

4th // // superior laryngeal of vagus n.

6th // // recurrent laryngeal of vagus n.



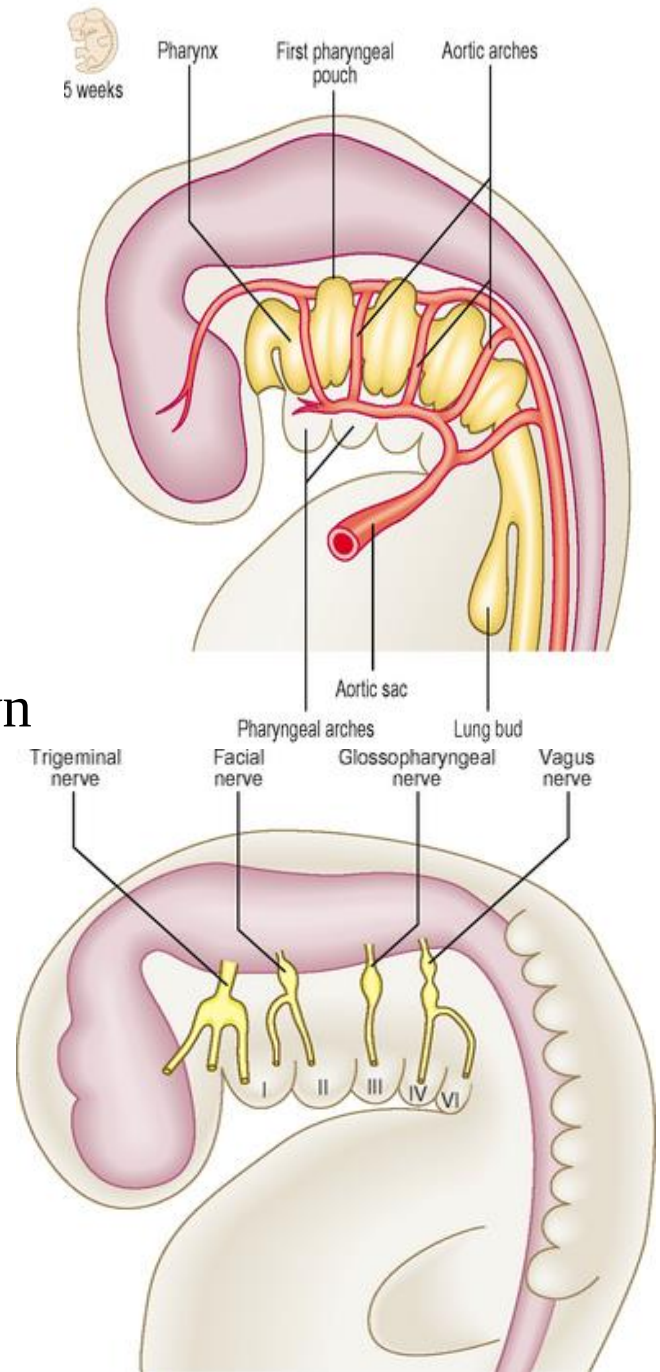

PHARYNGEAL ARCHES

Derivatives

1st pharyngeal arch:

skeletal component:

arise from (Meckel's cartilage)

incus, malleus

ant. lig. of malleus

sphenomandibular lig.

Mandible, maxilla,
zygomatic bone , temporal bone

muscular component

medial pterygoid, lateral pterygoid

masseter, temporalis

tensor palate & tympani

mylohyoid & ant. belly of digastric



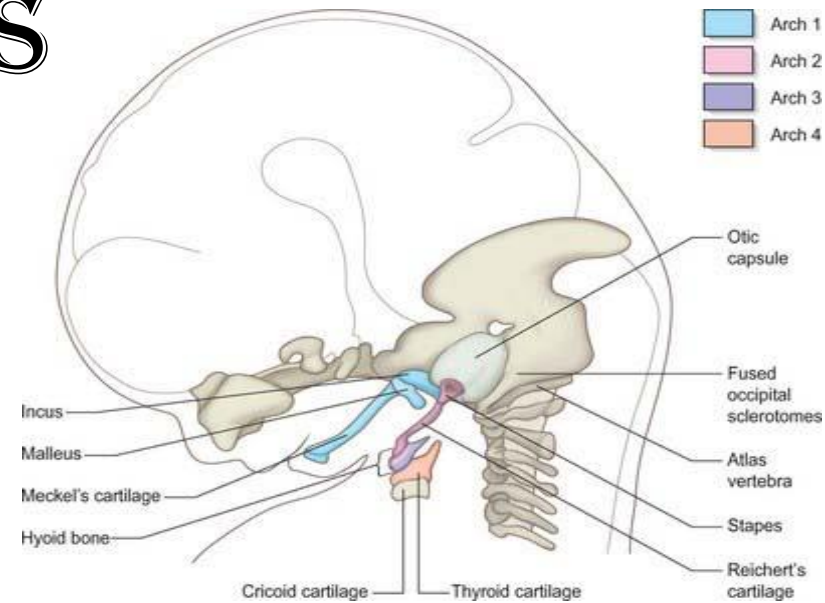

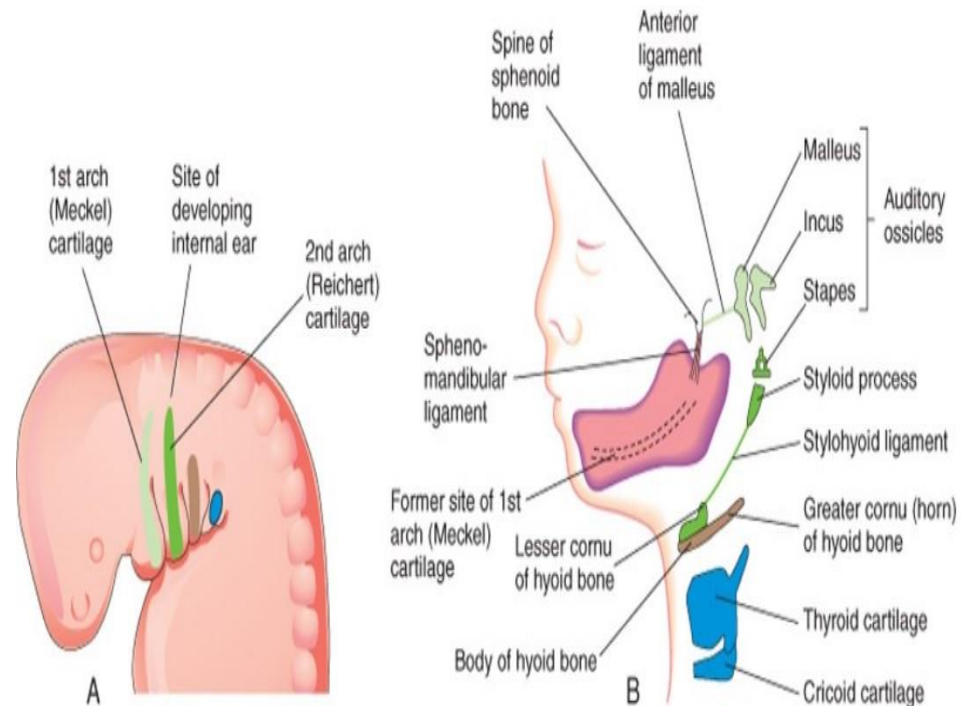

PHARYNGEAL ARCHES

Derivatives

2nd pharyngeal arch

skeletal component: Reichert's cartilage

stapes

styloid process

stylohyoid lig

lesser horn & upper part of body of hyoid

muscular component

occipito frontalis

muscle of face

stapedius

stylohyoid

post. belly of digastric

platysma



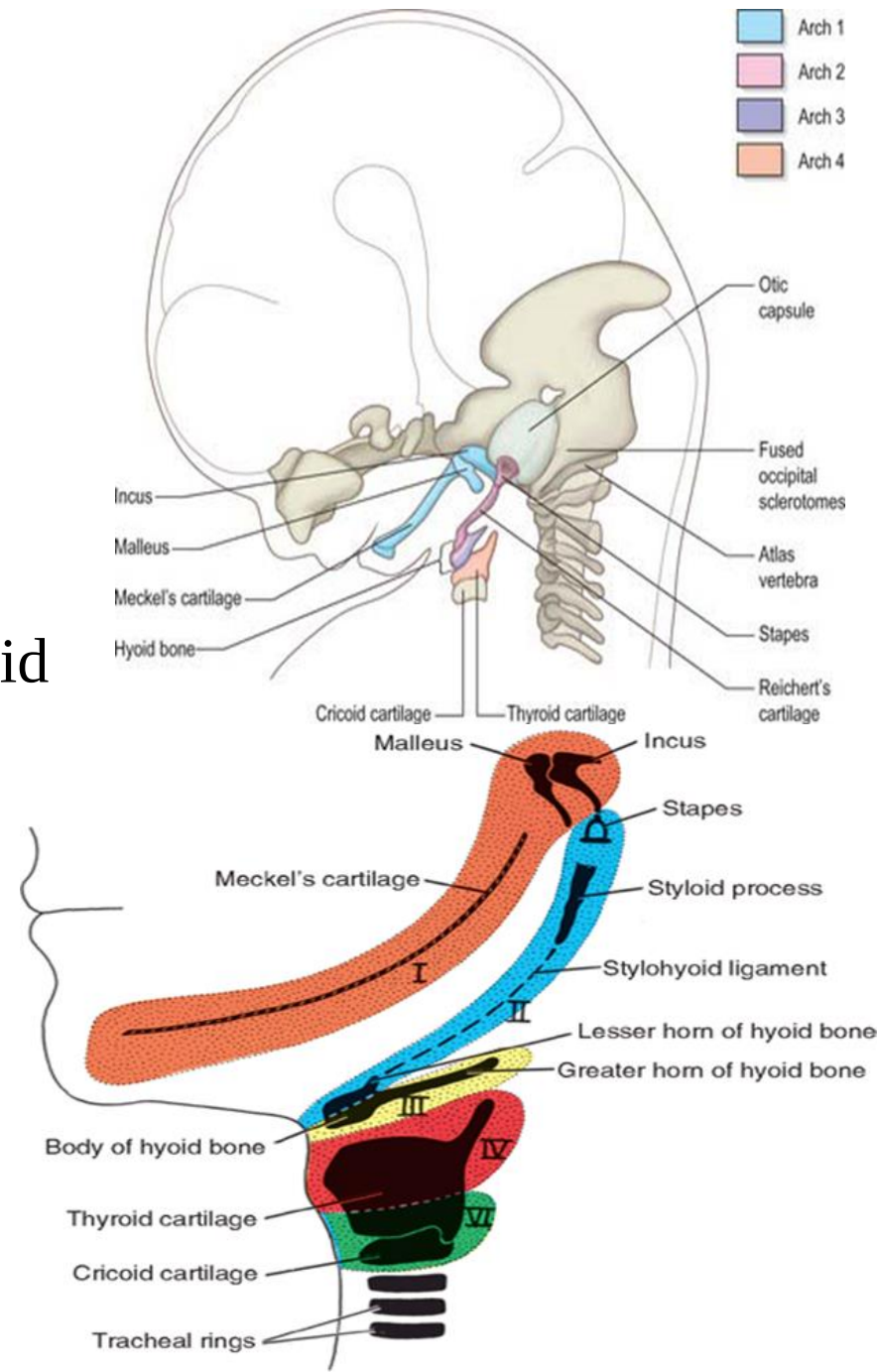

PHARYNGEAL ARCHES

Derivatives

3rd pharyngeal arch

skeletal component:

greater horn & lower part of body of hyoid bone

muscular component :-stylopharyngeus

4th & 6th pharyngeal arch

skeletal component :- cartilage of larynx except epiglottis

muscular component of the 4th arch

cricothyroid muscle of larynx

constrictor muscles of pharynx

muscular components of 6th pharyngeal arch

All muscles of larynx except cricothyroid



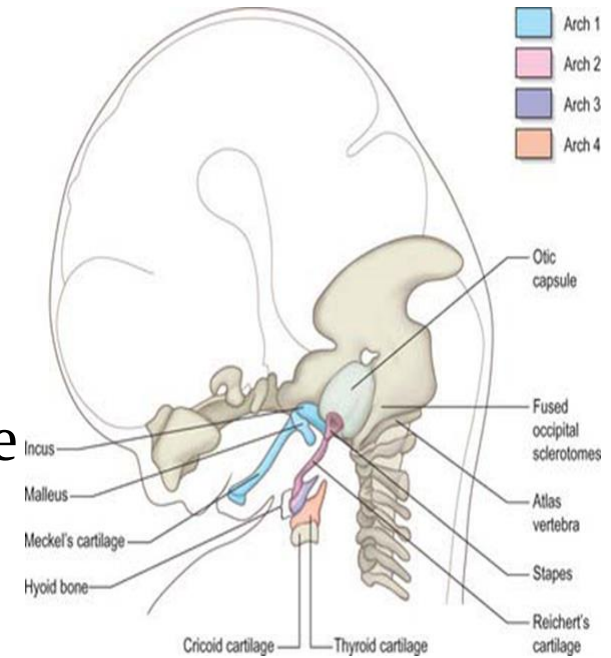

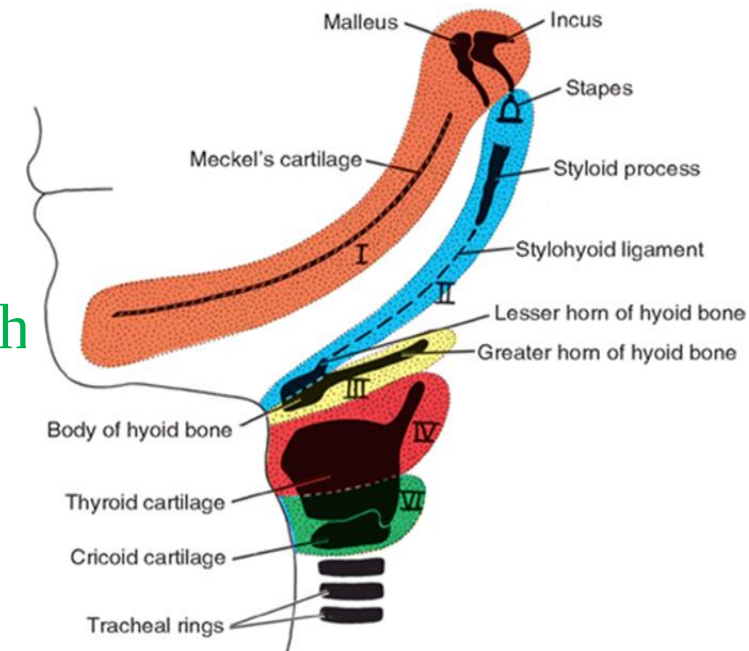

PHARYNGEAL ARCHES

Congenital anomalies of 1st pharyngeal arch

Treacher-Collins syndrome

- Deformed ear.
- Hypoplasia of the zygomatic bone.
- Defect of the lower eye lid.

Pierre Robin syndrome

- Abnormalities of the ear and eye.
- Hypoplasia of the mandible.
- Cleft palate.
- a tongue that falls back in the throat, and difficulty breathing



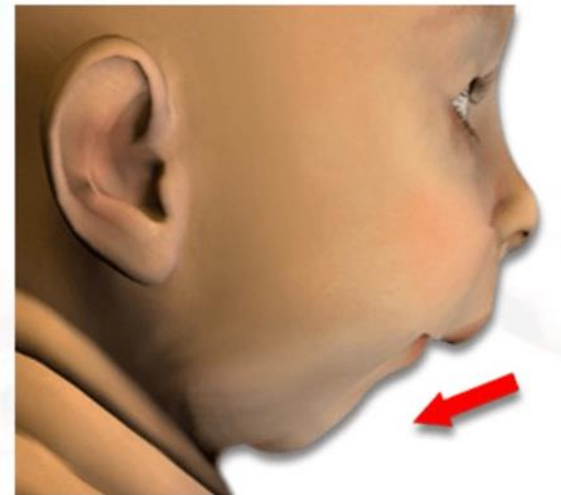

THANK