# PRACTICAL 5

DR. DALIA M. BIRAM

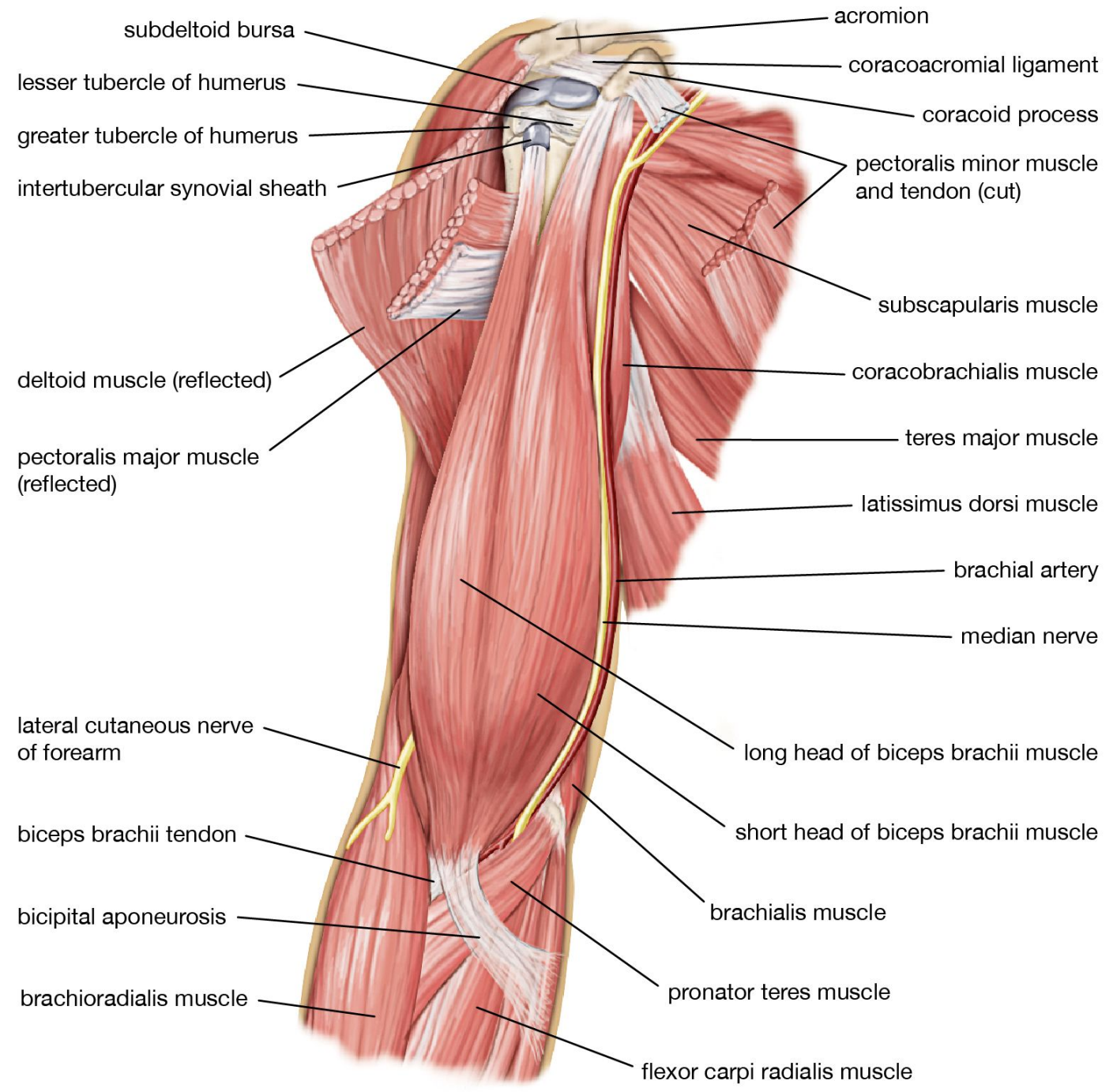

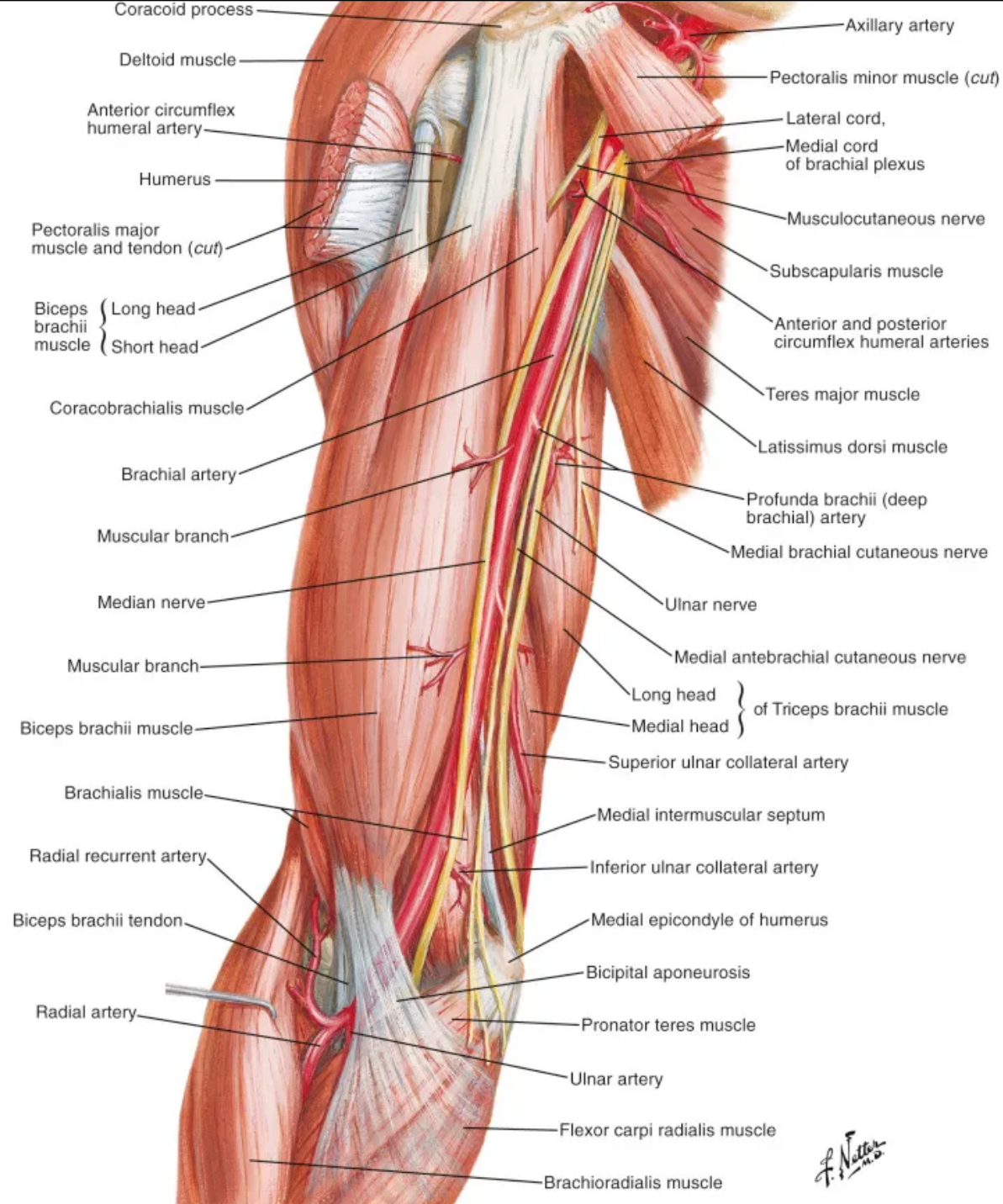

*F. Netter M.D.*



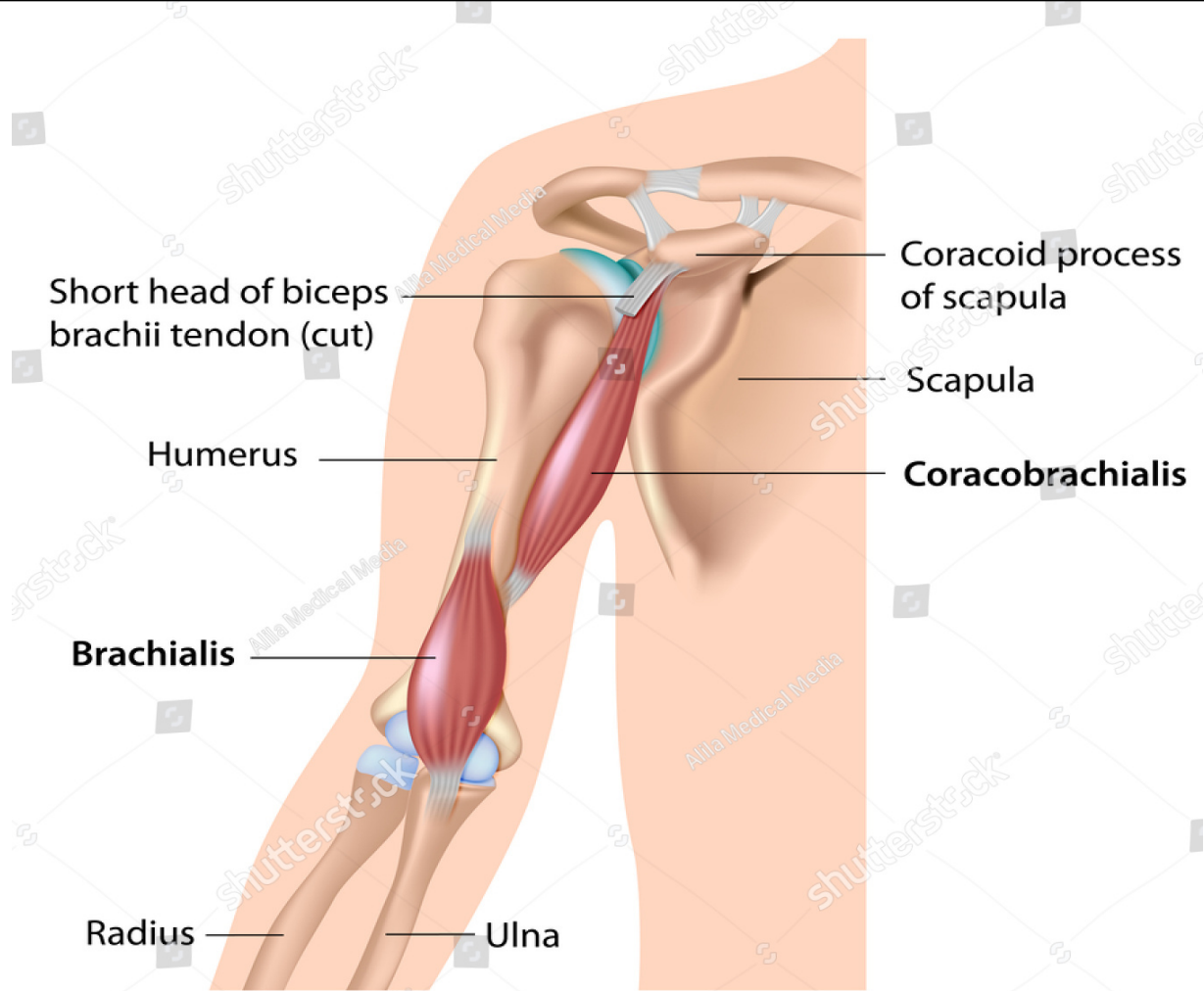

**Deep Muscles of Arm**  
*(right arm, anterior view)*



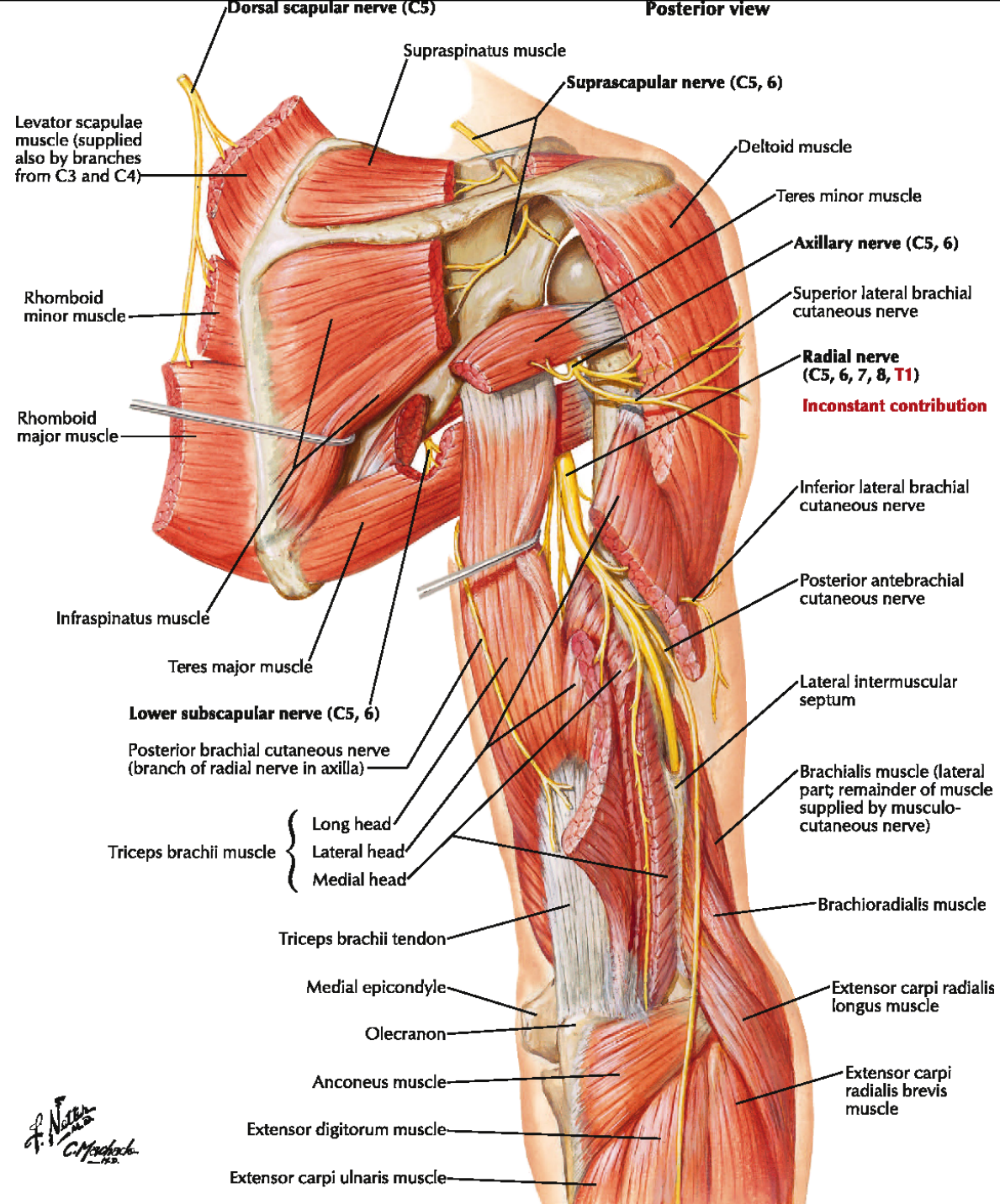

*F. Netter M.D.*  
C. Machado M.D.



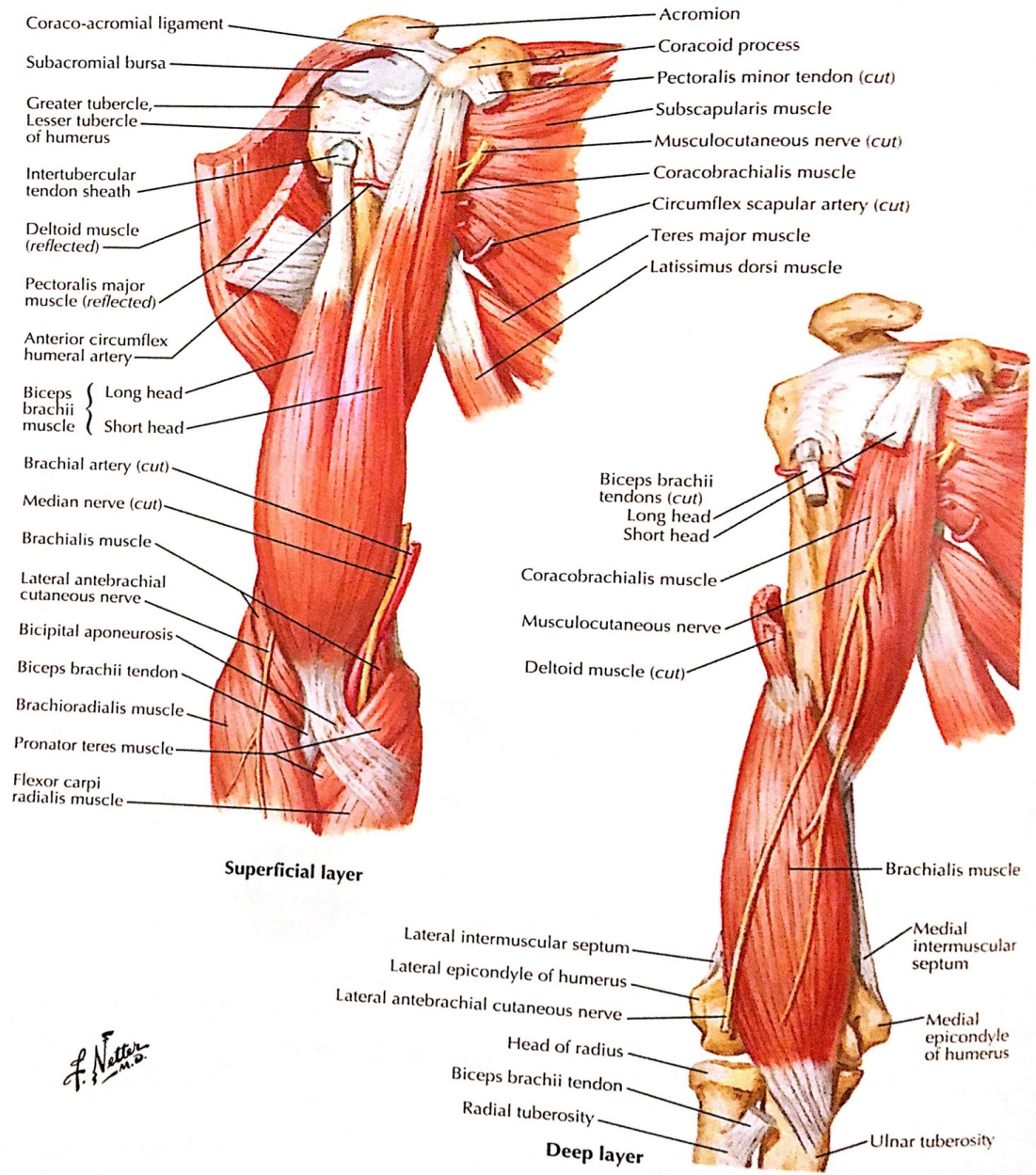

F. Netter M.D.



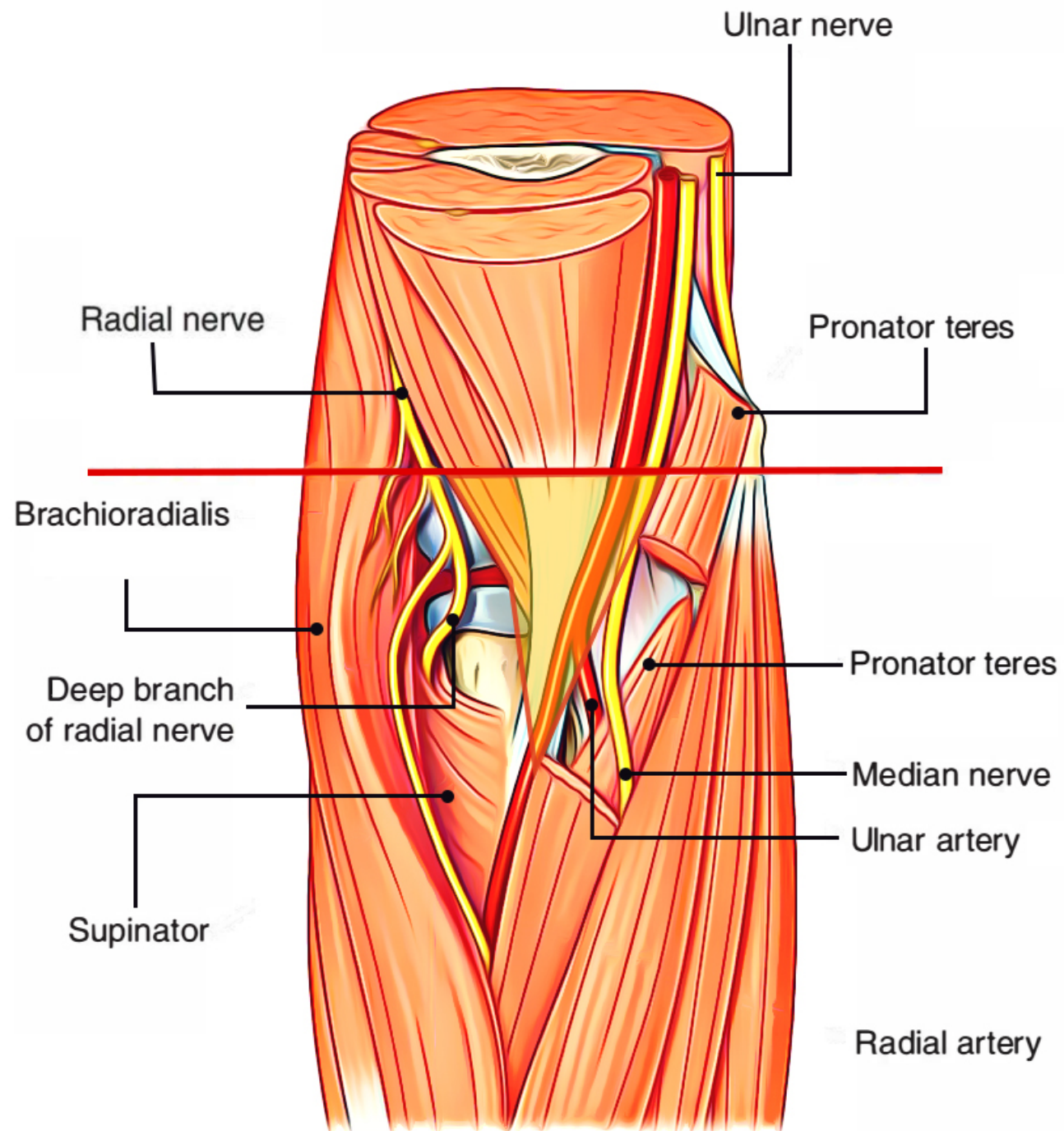

# ELBOW JOINT

Bones of Right Elbow Joint

