

You are logged in as ايمان سالم حسن الرفوع  
120201503400

e. Peroneus longus

Question **28**

Not yet answered

Marked out of 1.00

  Flag question

The structure with star is



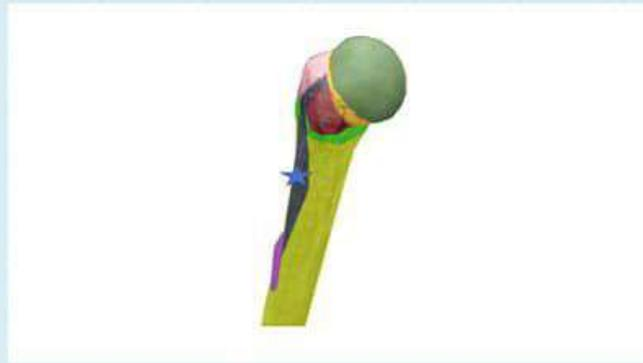

Select one:

- a. Radial groove
- b. Deltoid Tuberosity
- c. Femur shaft
- d. Bicipital groove
- e. Condylar ridge

Next page

You are logged in as ايمان سالم حسن الرفوع  
120201503400

### Question 14

Not yet answered

Marked out of 1.00

Flag question

What is the labelled structure?



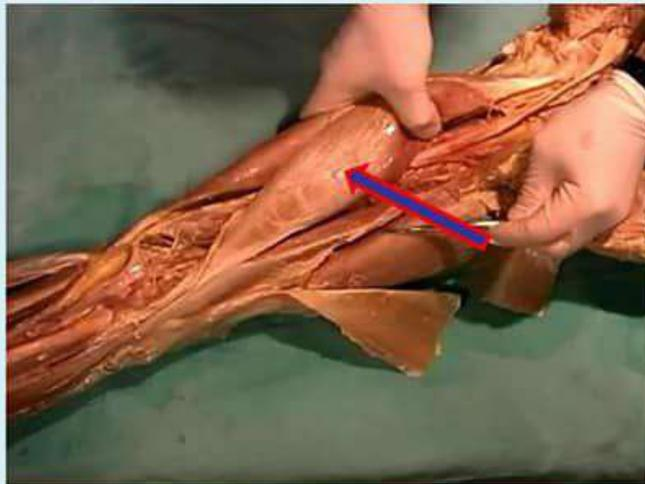

Select one:

- a. Semimembranosus
- b. Short head of biceps
- c. Semitendinosus
- d. Biceps
- e. Long head of biceps

### Question 15

Not yet answered

Marked out of 1.00

Flag question



You are logged in as ايمان سالم حسن الرفوع  
120201503400

c. Long head of biceps

### Question 10

Not yet answered

Marked out of 1.00

Flag question

Which label corresponds to the  
CORACOBRACHIALIS muscle?



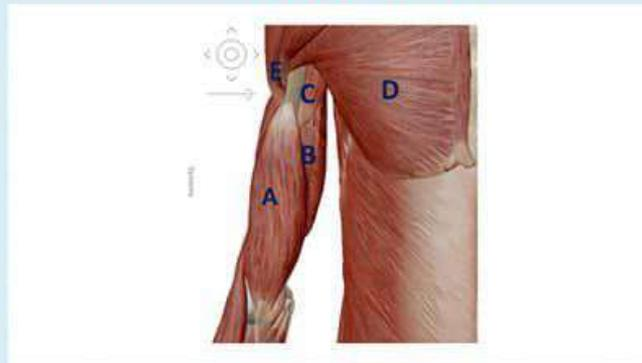

Select one:

- a. A
- b. B
- c. C
- d. D
- e. E

### Question 11

Not yet answered



You are logged in as ايمان سالم حسن الرفوع  
120201503400

- c. Obturator nerve
- d. Genitofemoral
- e. Lumbosacral trunk

### Question 34

Not yet answered

Marked out of 1.00

Flag question

The blue end of the clavicle in this figure is



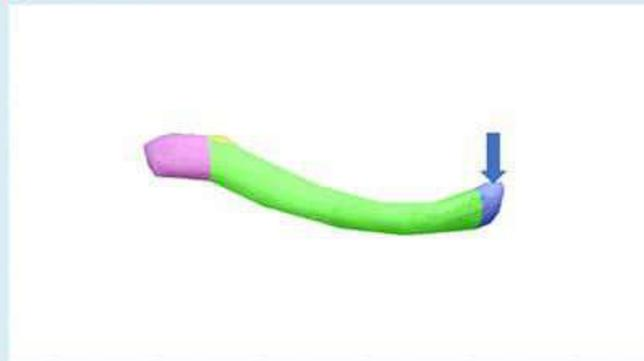

Select one:

- a. Sternal end.
- b. Lateral end.
- c. Acromial end.
- d. Superior end.
- e. Lower end

You are logged in as ايمان سالم حسن الرفوع  
120201503400

**Question 23**

Not yet answered

Marked out of 1.00

Flag question

All the labeled structures in the figure related to the Distal end of the humerus EXCEPT:



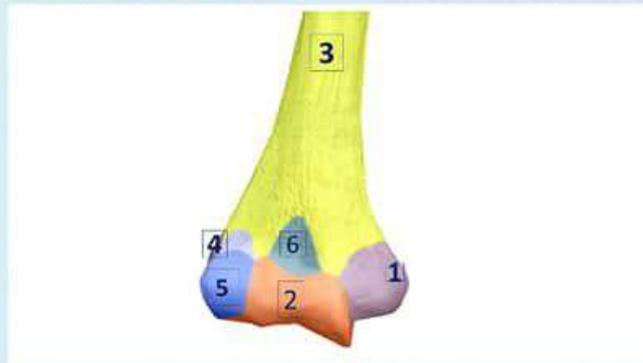

Select one:

- a. 1
- b. 6
- c. 4
- d. 3
- e. 5

**Question 24**

You are logged in as ايمان سالم حسن الرفوع  
120201503400

#### Question 4

Not yet answered

Marked out of 1.00

Flag question

Structure B is?



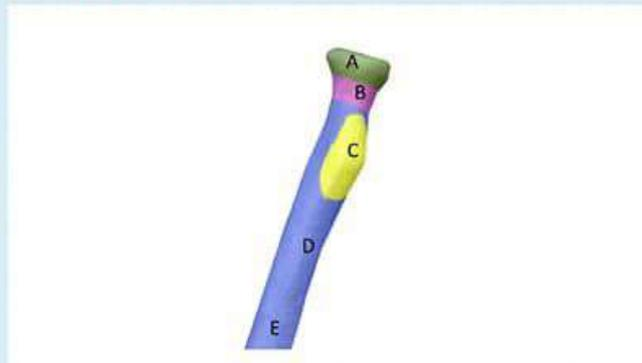

Select one:

- a. Neck of radius
- b. Head of radius
- c. Shaft
- d. Radial ligament
- e. Insertion of Biceps

Next page

You are logged in as ايمان سالم حسن الرفوع  
120201503400

What is the labelled structure?



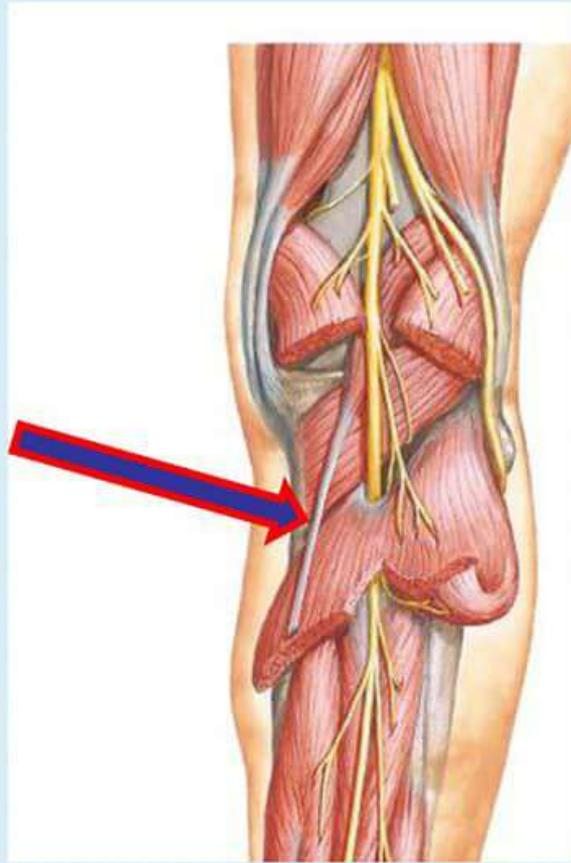

Select one:

- a. Soleus
- b. Plantaris
- c. Lateral head of gastrocnemius
- d. Posterior tibial nerve
- e. Medial head of gastrocnemius

Question **36**

Not yet answered



You are logged in as ايمان سالم حسن الرفوع

120201503400

# علم التشريح الدفعة الاولى 2020-2021

## Question 25

Not yet answered

Marked out of 1.00

Flag question

Bicipital tuberosity is structure?



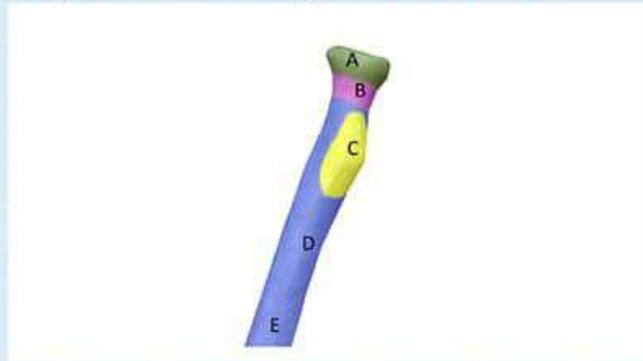

Select one:

- a. A
- b. B
- c. C
- d. D
- e. E

## Question 26

You are logged in as ايمان سالم حسن الرفوع  
120201503400

Question **16**

Not yet answered

Marked out of 1.00

Flag question

What is the labelled structure?



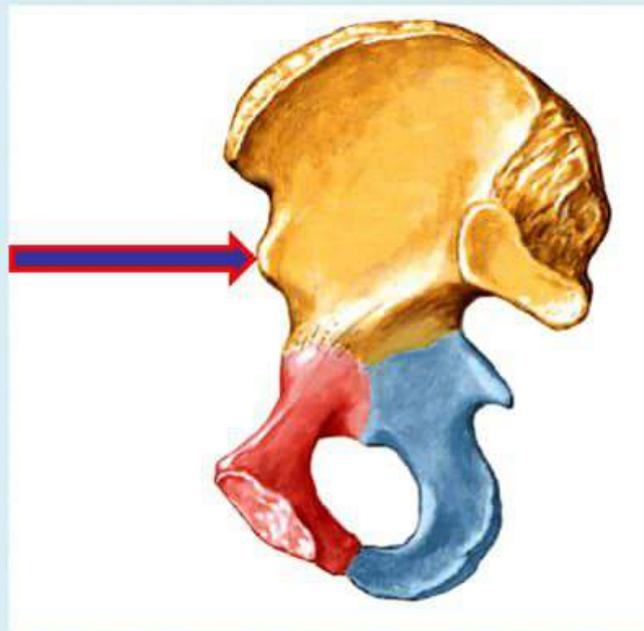

Select one:

- a. Posterior superior iliac spine
- b. Anterior superior iliac spine
- c. Iliopectineal eminence
- d. Anterior inferior iliac spine
- e. Posterior inferior iliac spine

You are logged in as ايمان سالم حسن الرفوع

120201503400

2021 2020 اولى

Question **33**

Not yet answered

Marked out of 1.00

Flag question

What is the labelled structure?



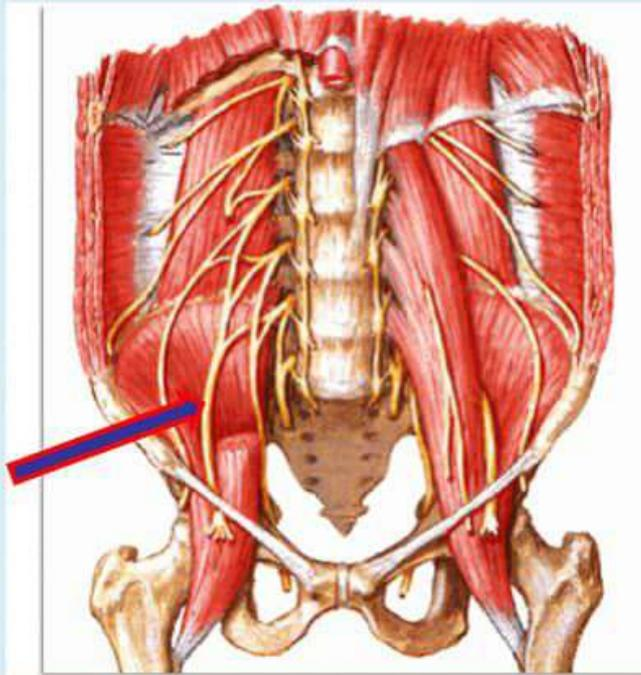

Select one:

- a. Femoral nerve
- b. Lateral cutaneous nerve of the thigh
- c. Obturator nerve
- d. Genitofemoral
- e. Lumbocecal trunk

You are logged in as ايمان سالم حسن الرفوع  
120201503400

Question **27**

Not yet answered

Marked out of 1.00

Flag question

What is the labelled structure?



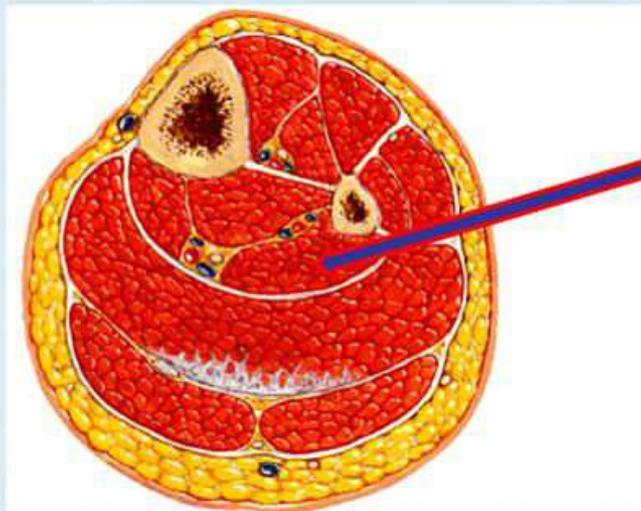

Select one:

- a. Tibialis posterior
- b. Flexor hallucis longus
- c. Soleus
- d. Flexor digitorum longus
- e. Peroneus longus

Question **28**

Not yet answered



You are logged in as ايمان سالم حسن الرفوع  
120201503400

gastrocnemius

Question **18**

Not yet answered

Marked out of 1.00

Flag question

The type of this BONE is:



Select one:

- a. Flat bone
- b. Long bone
- c. Short bone
- d. Irregular bone
- e. Sesamoid bone

Question **19**

Not yet answered

Marked out of 1.00

You are logged in as ايمان سالم حسن الرفوع  
120201503400

- c. Soleus
- d. Flexor digitorum longus
- e. Peroneus longus

### Question 28

Not yet answered

Marked out of 1.00

Flag question

The structure with star is



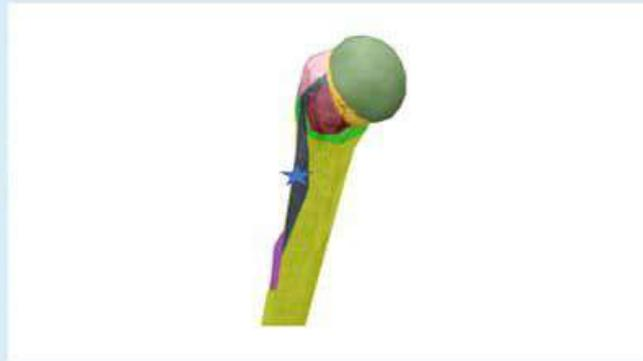

Select one:

- a. Radial groove
- b. Deltoid Tuberosity
- c. Femur shaft
- d. Bicipital groove
- e. Condylar ridge

You are logged in as ايمان سالم حسن الرفوع

120201503400

Marked out of 1.00

Flag question

What is the labelled structure?

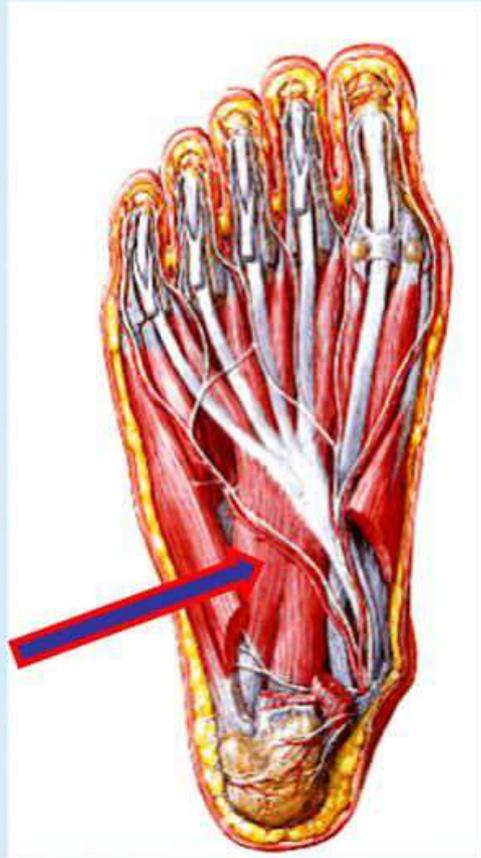

Select one:

- a. Flexor digitorum accessories
- b. Oblique head of adductor hallucis
- c. Flexor digitorum brevis
- d. The 2nd lumbricals
- e. Abductor digiti minimi brevis

You are logged in as ايمان سالم حسن الرفوع  
120201503400

What is the labelled structure?



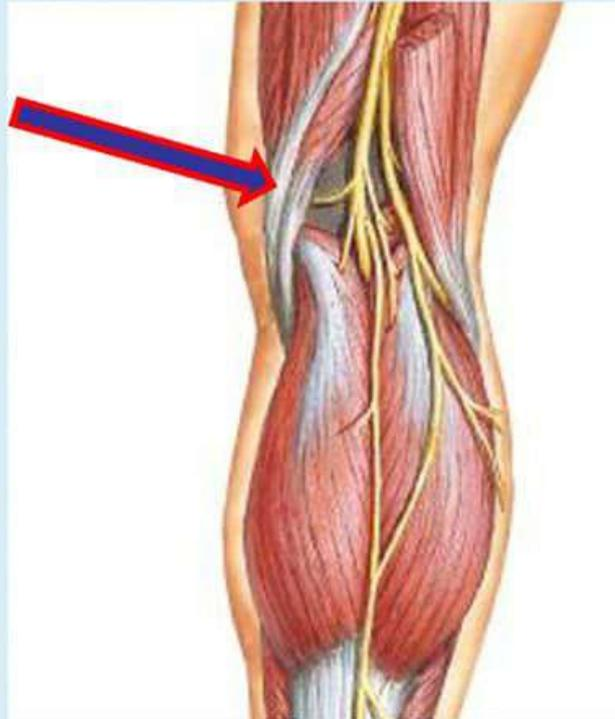

Select one:

- a. Biceps
- b. Semitendinosus
- c. Lateral head of gastrocnemius
- d. Semimembranosus
- e. Medial head of gastrocnemius

Question **18**

Not yet answered

Marked out of 1.00



You are logged in as ايمان سالم حسن الرفوع  
120201503400

e. Gluteus Medius

Question **39**

Not yet answered

Marked out of 1.00

Flag question

STRUCTURE 1 is:



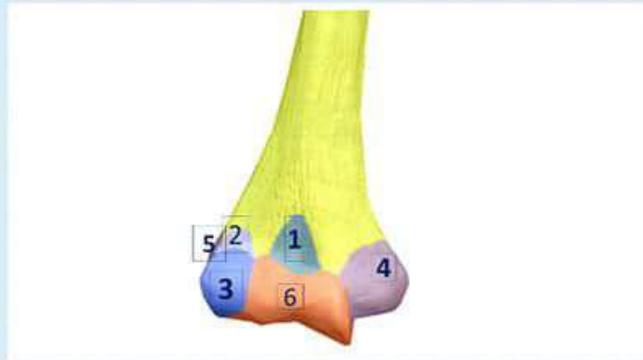

Select one:

- a. Coronoid fossa
- b. Olecranon fossa
- c. Radial fossa
- d. Medial epicondyle
- e. Lateral epicondyle

Question **40**

Not yet answered

Marked out of 1.00

You are logged in as ايمان سالم حسن الرفوع  
120201503400

The blue structure (starred) is



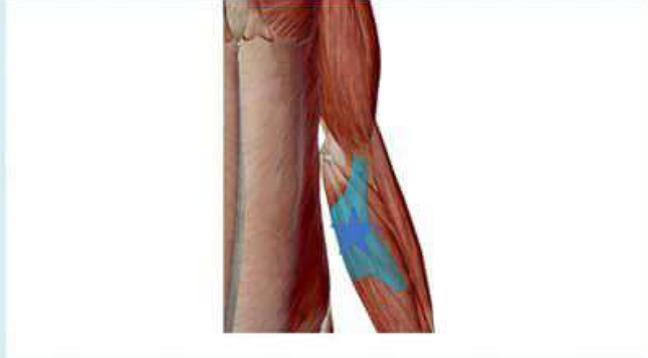

Select one:

- a. Biceps brachii.
- b. Bicipital aponeurosis.
- c. Bicipital tendon.
- d. Short head of biceps
- e. Long head of biceps

### Question 10

Not yet answered

Marked out of 1.00

Flag question

Which label corresponds to the  
CORACOBRACHIALIS muscle?



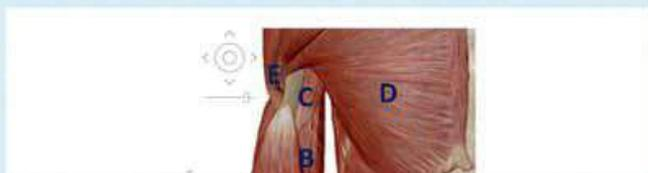

You are logged in as ايمان سالم حسن الرفوع  
120201503400

Question **37**

Not yet answered

Marked out of 1.00

Flag question

What is the labelled structure?

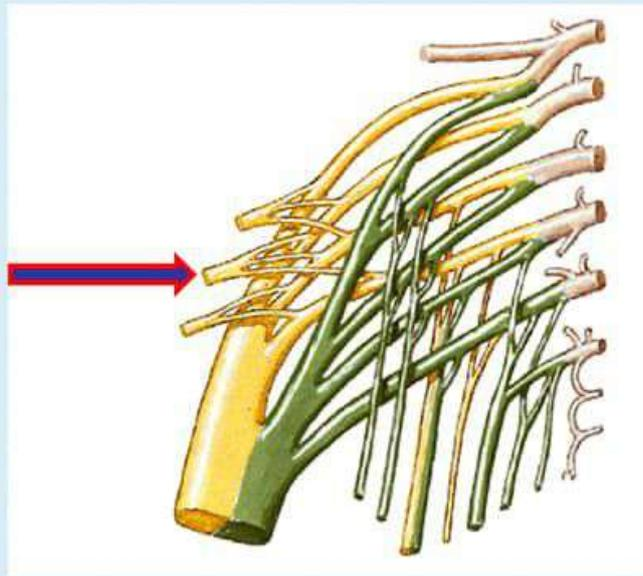

Select one:

- a. Posterior cutaneous nerve of thigh
- b. Inferior gluteal nerve
- c. Nerve to piriform
- d. Sciatic nerve
- e. Superior gluteal nerve

You are logged in as ايمان سالم حسن الرفوع  
120201503400

What is the labelled structure?



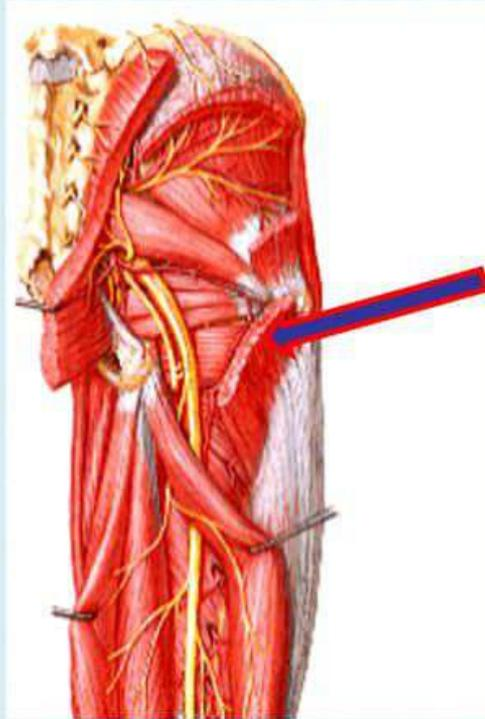

Select one:

- a. Gluteus maximus
- b. Superior gemellus
- c. Gluteus minimums
- d. Piriform
- e. Quadratus femoris

Question 7

Not yet answered

Marked out of 1.00

Flag question



You are logged in as ايمان سالم حسن الرفوع  
120201503400

Question **36**

Not yet answered

Marked out of 1.00

Flag question

In this figure, MEDIAL CONDYLE of the femur is number



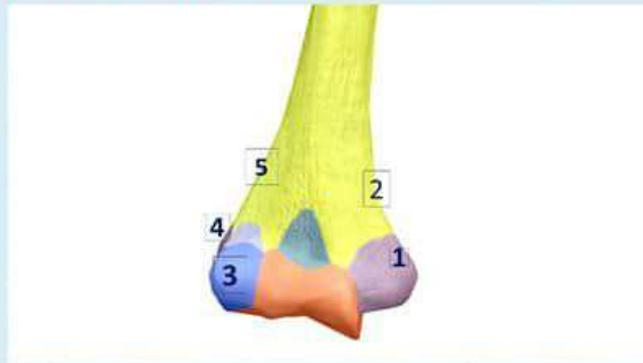

Select one:

- a. 1
- b. 2
- c. 3
- d. 4
- e. 5

Next page