Bones .. Origin and Insertion of the Lower Limb

BY: **حسان الراوي**

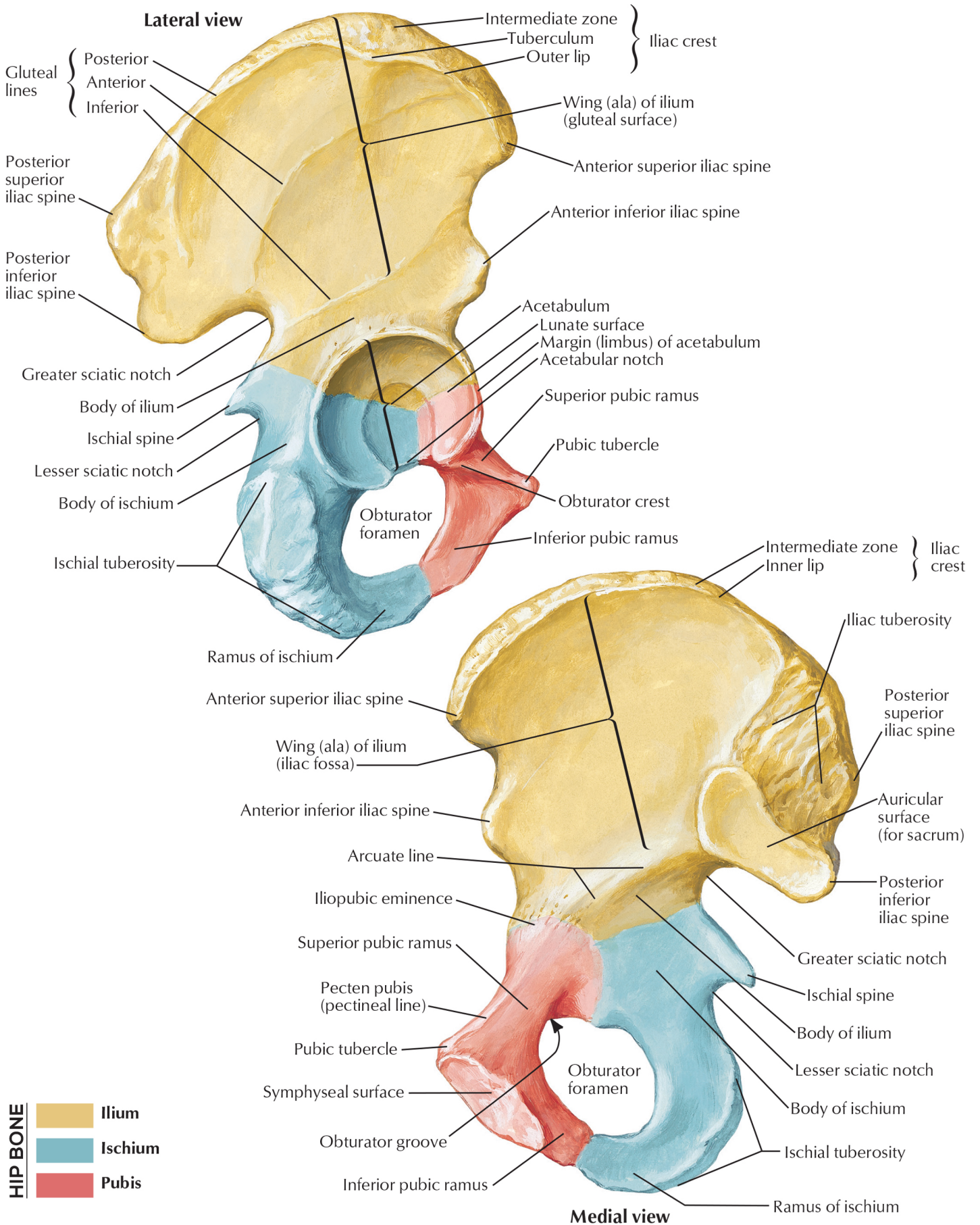

F E M U R





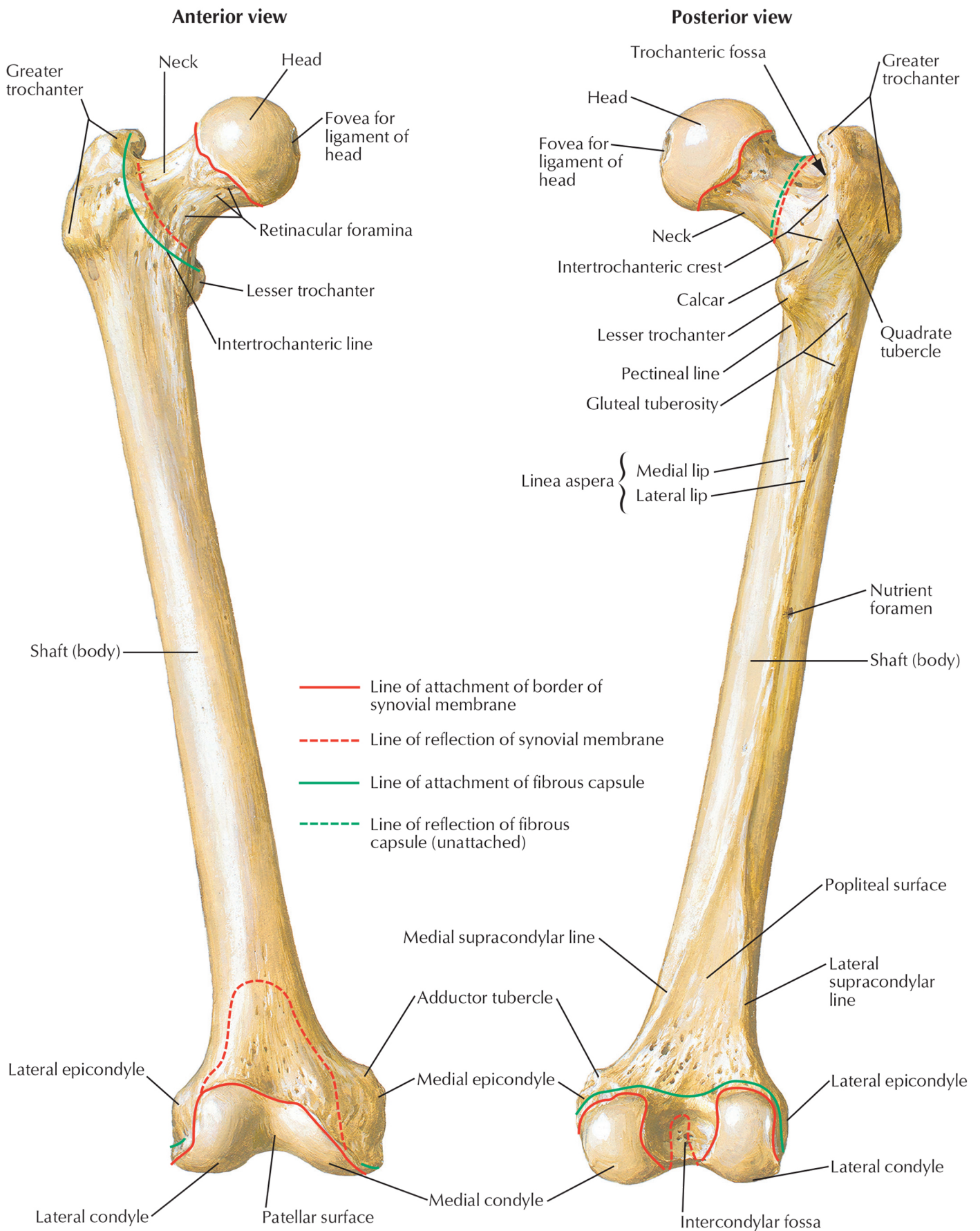

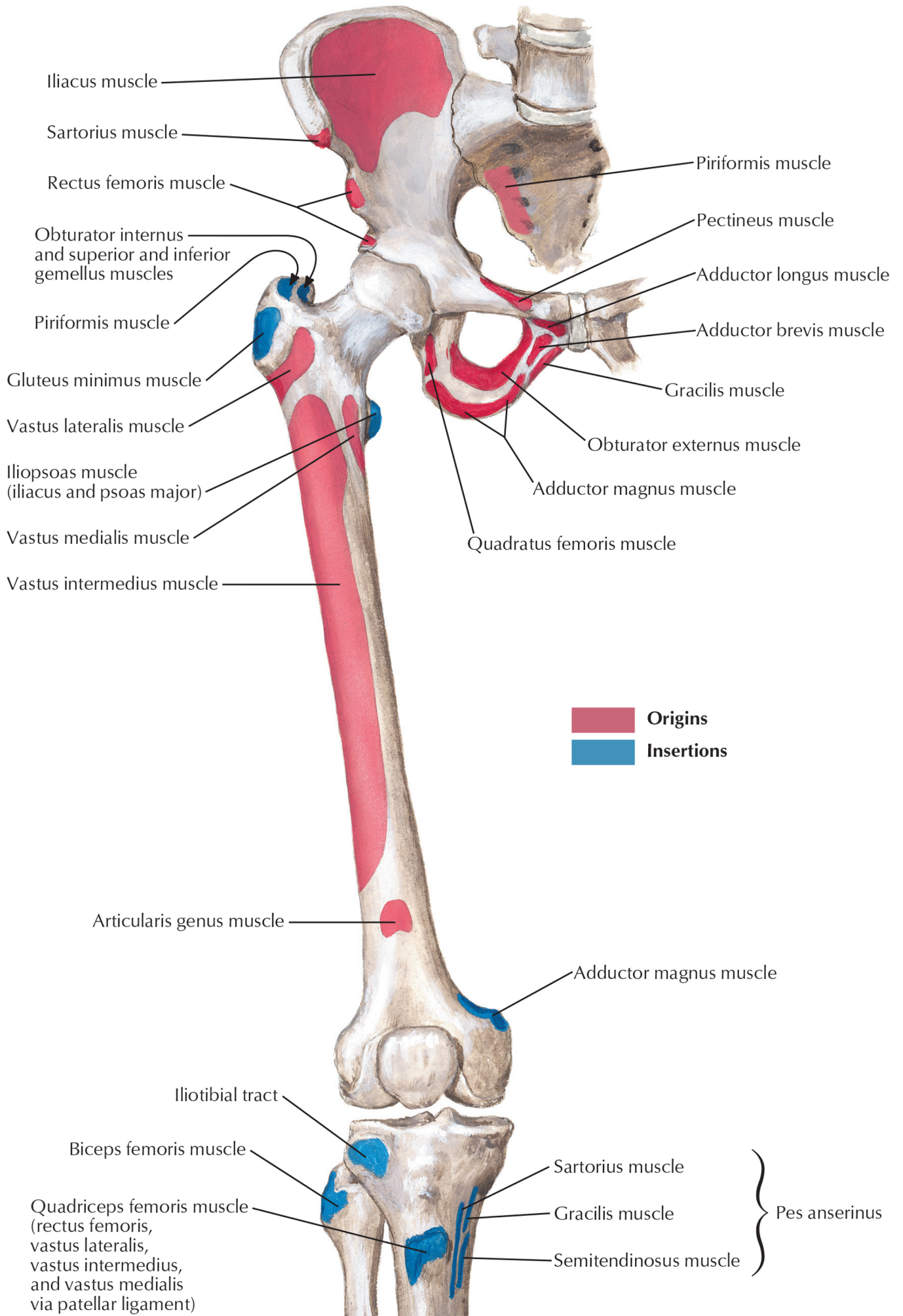

A N T E R I O R V I E W



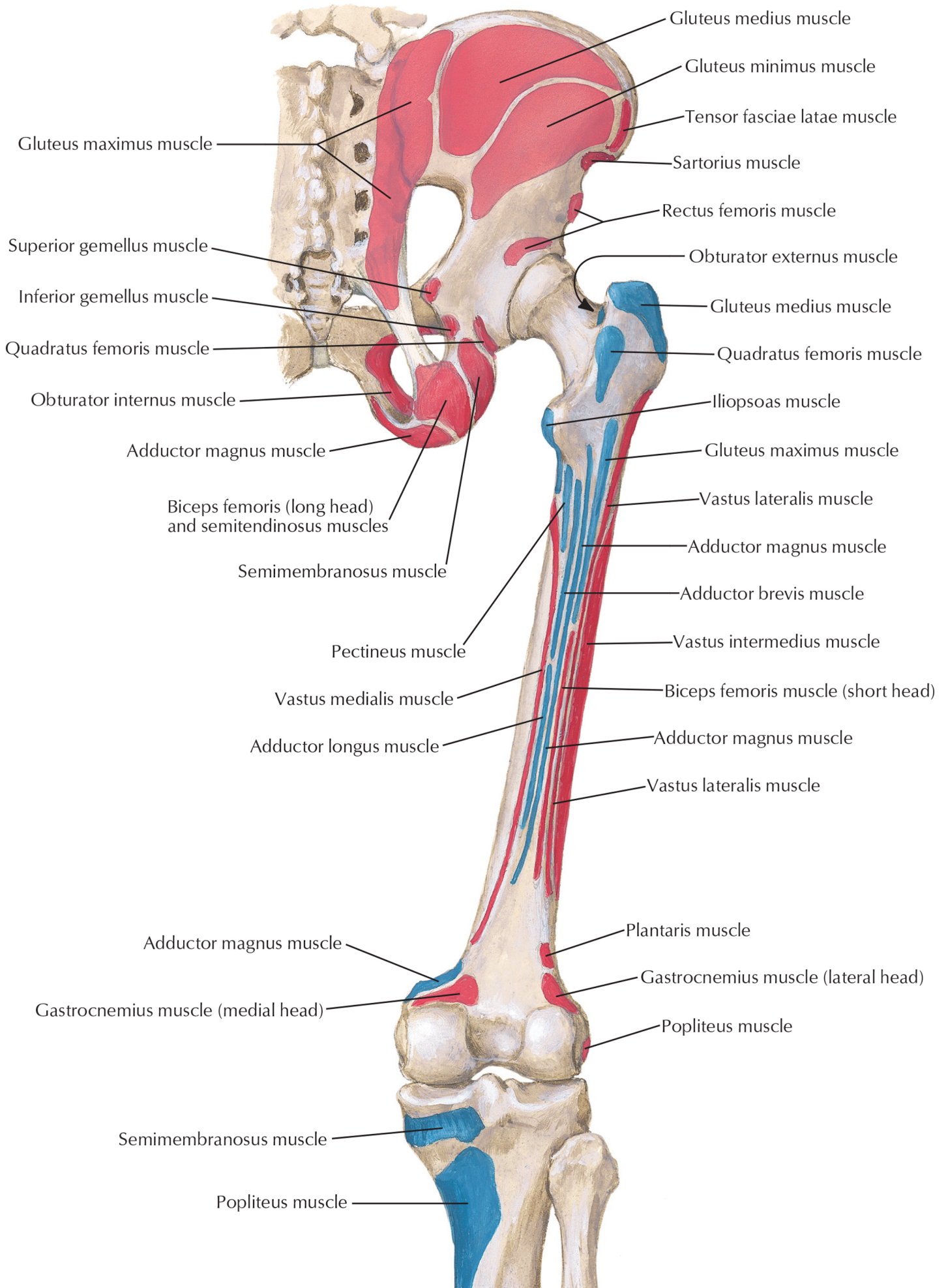

P O S T I O R V I E W

TIBIA AND FIBULA

Bones of right leg

Anterior view

Posterior view





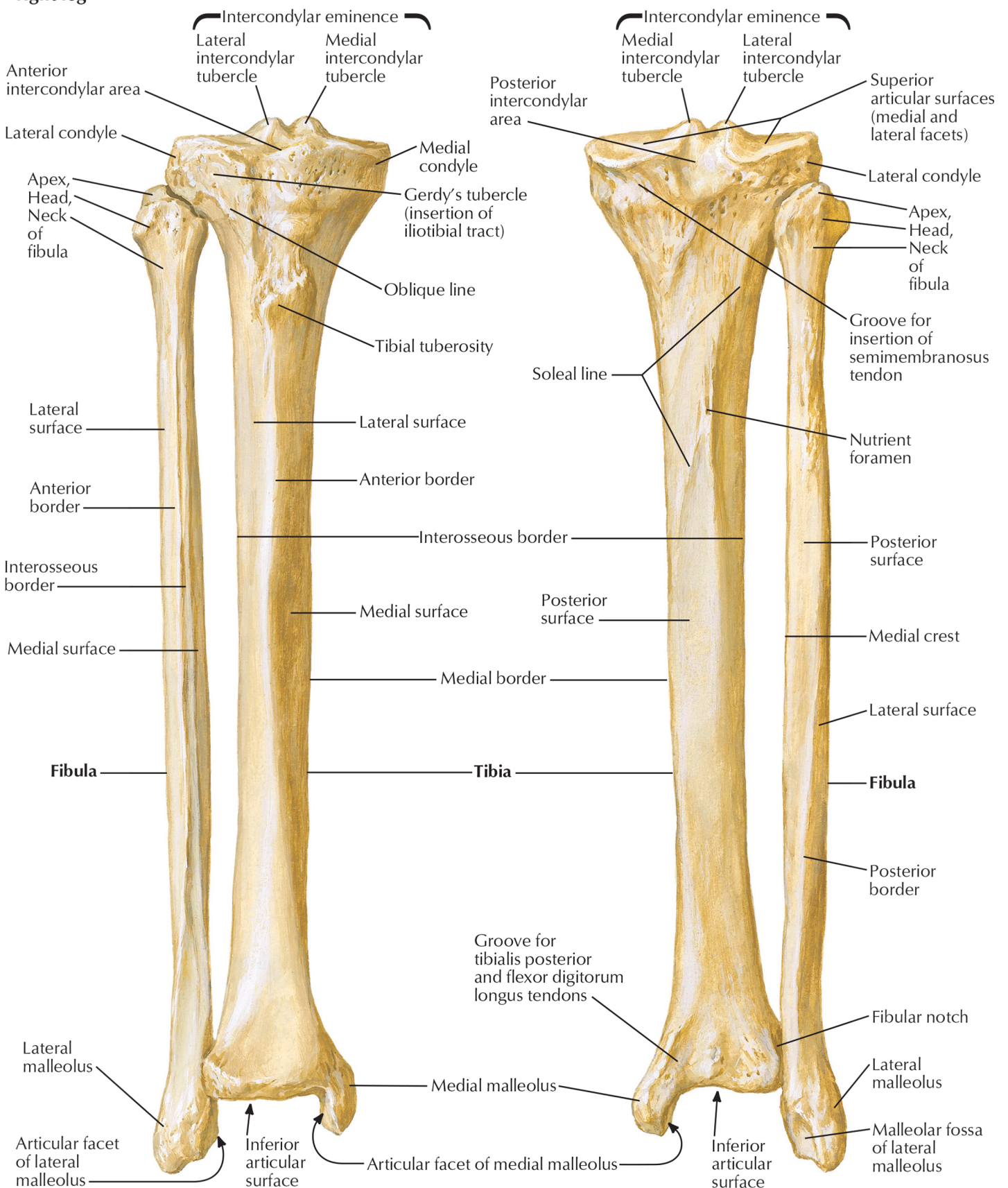

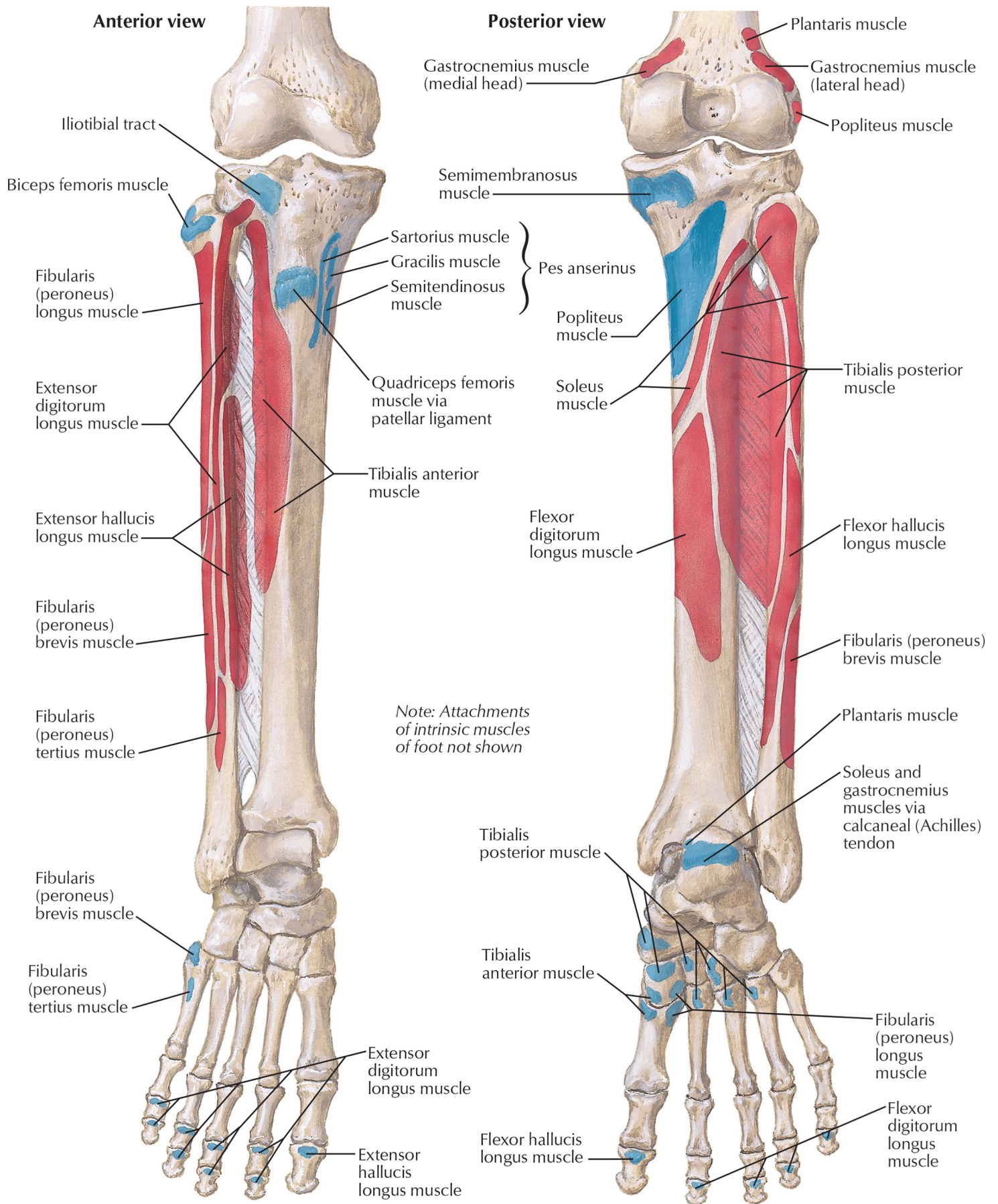

FOOT



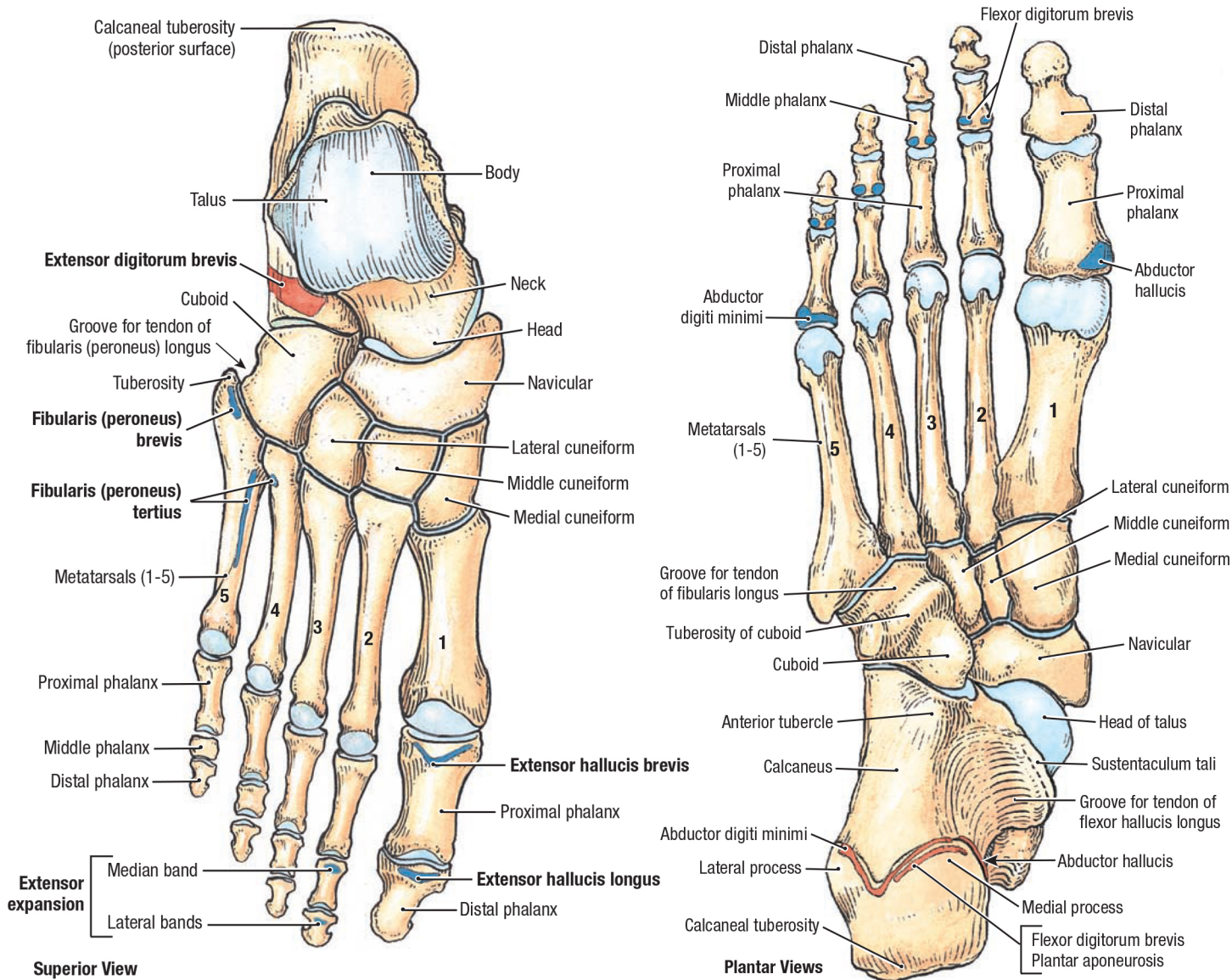

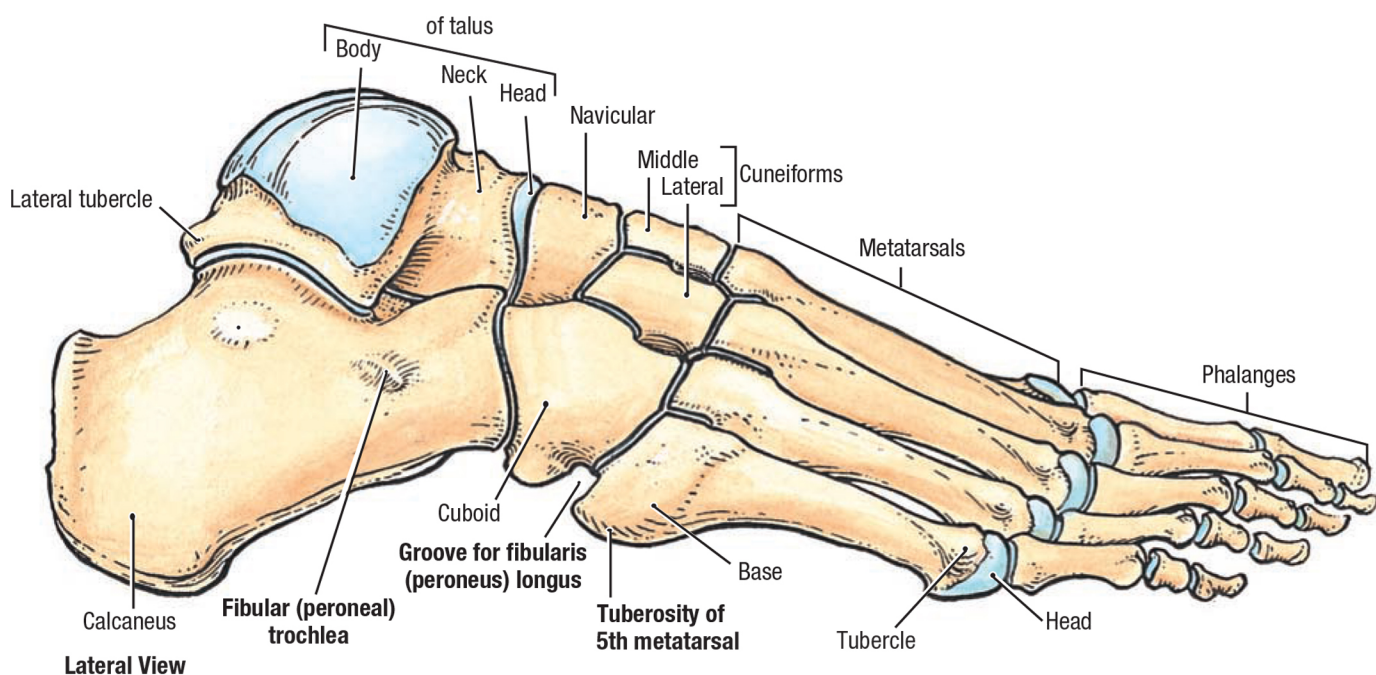

Bones of the left foot

A from above (dorsum) **B** from below (plantar surface)



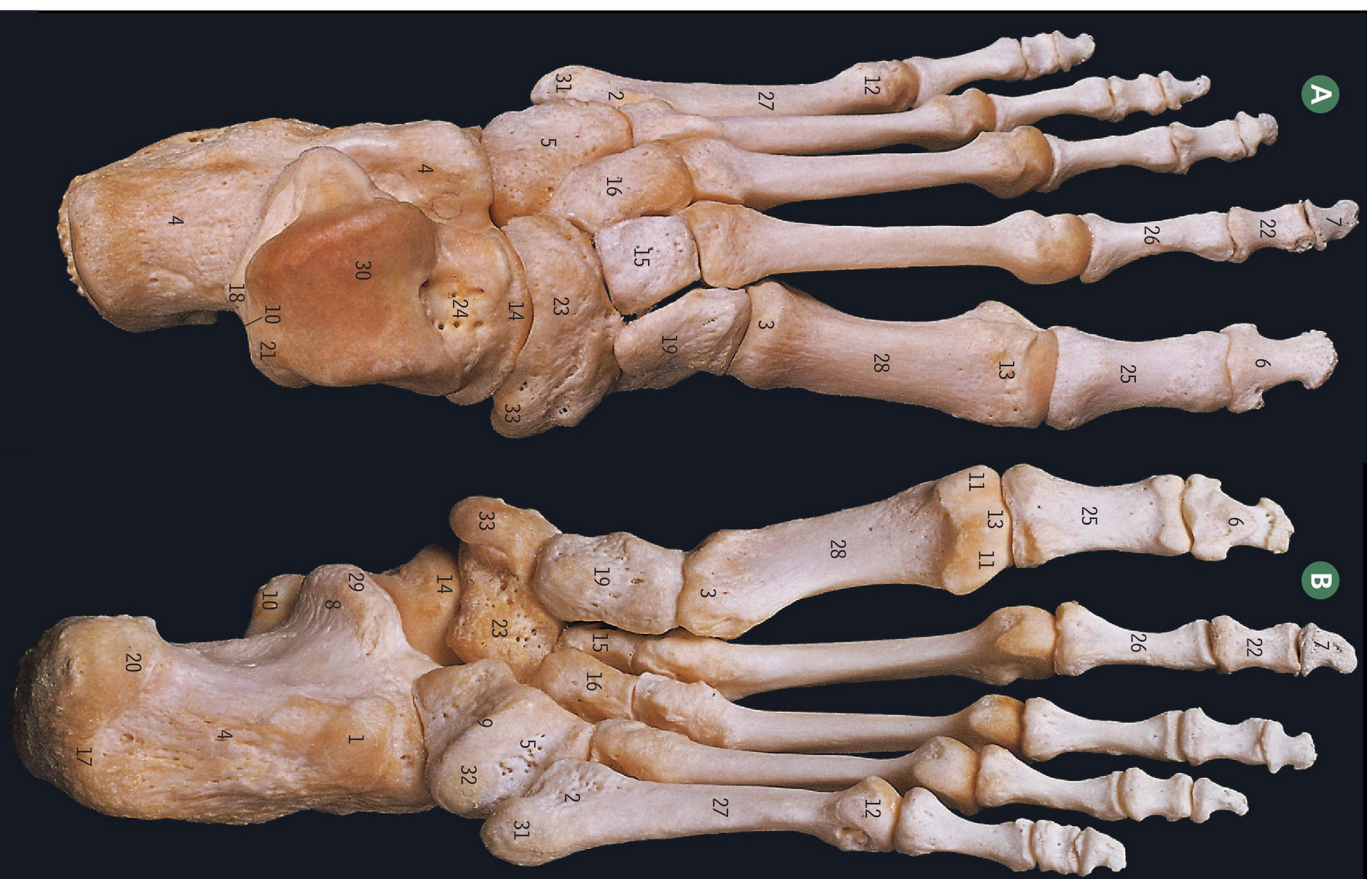

Bones of the left foot



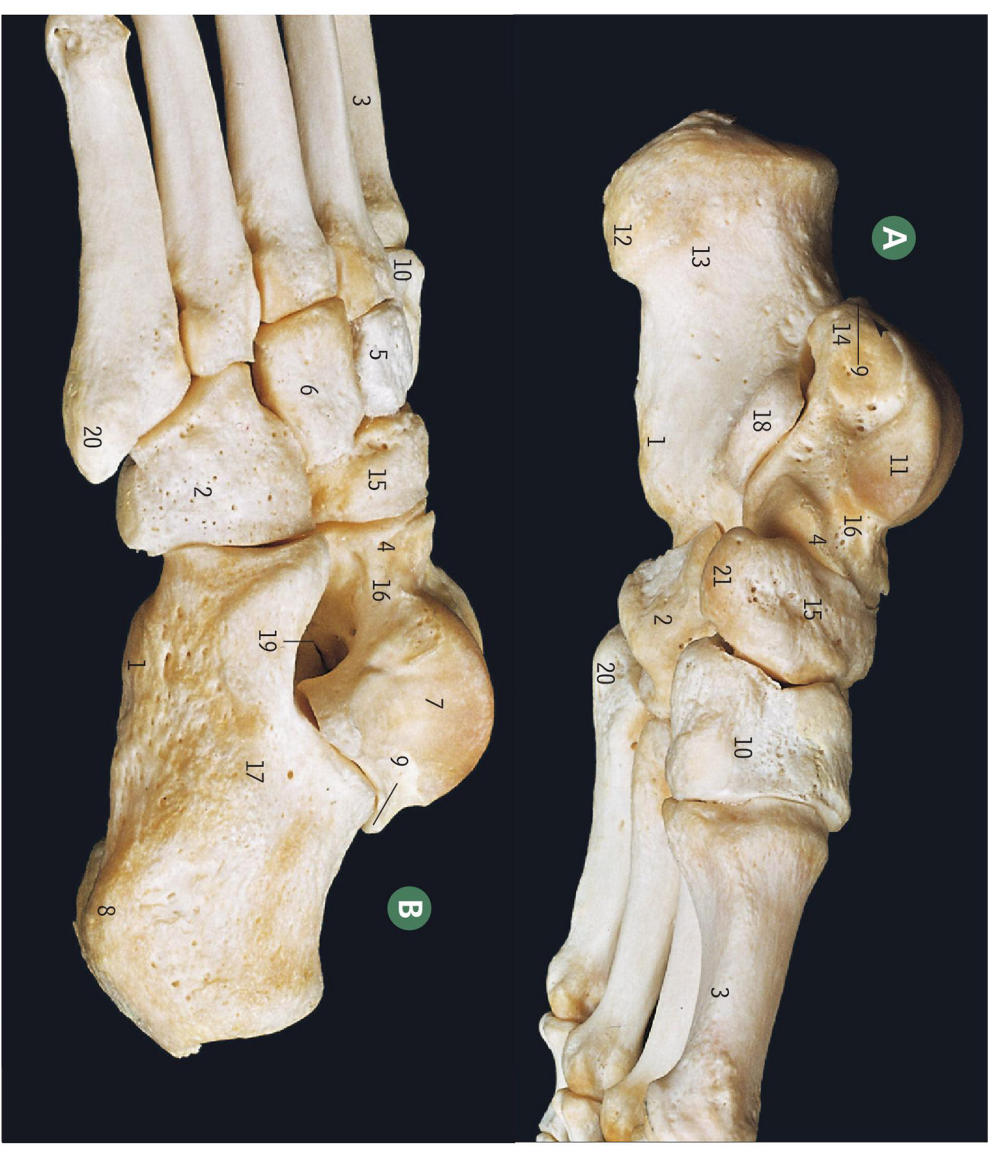

A from the medial side

B from the lateral side