thoracic wall veins

anterior

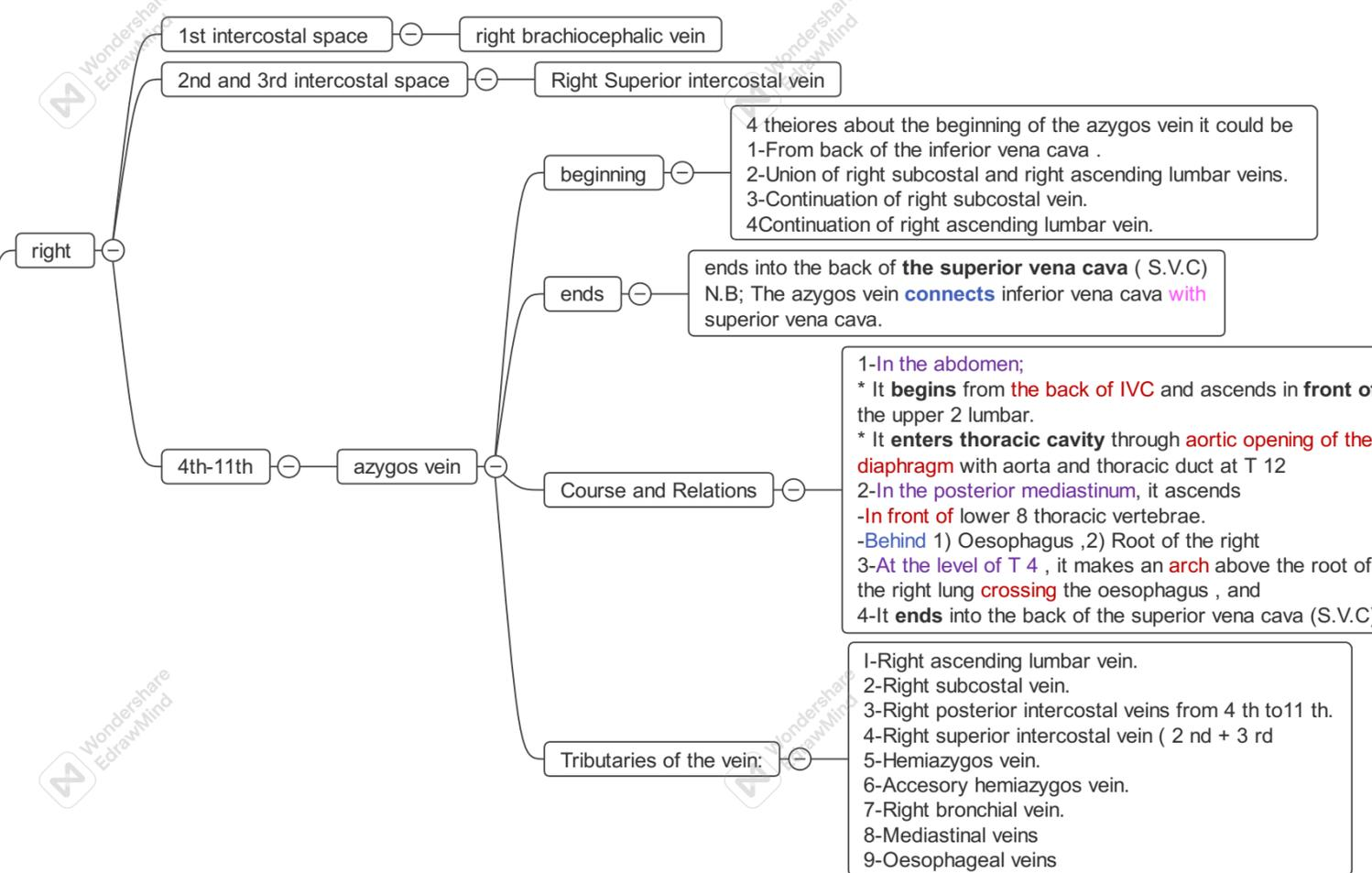

left



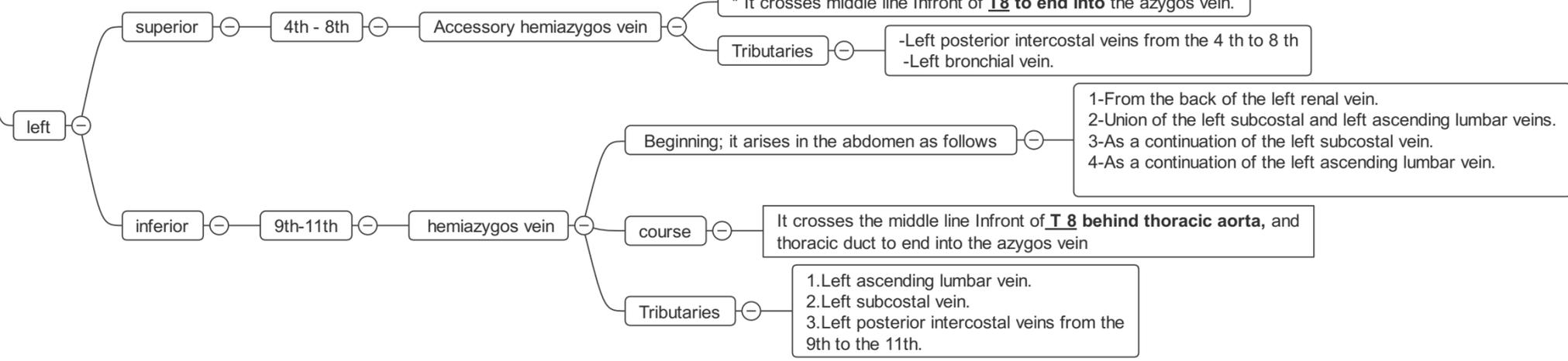

posterior

Posterior Intercostal Veins	
Right side	left side
- First vein ends into right <b>brachio-cephalic vein.</b>	- First vein ends into left <b>brachio-cephalic vein.</b>
- 2nd and 3rd veins: form the right <b>superior intercostal vein</b> which ends in <b>arch of azygos vein</b>	- 2nd and 3rd veins: form the left <b>superior intercostal vein</b> which ends into <b>left brachio-cephalic vein</b>
- 4th till 11 <sup>th</sup> and subcostal vein: end into <b>azygos vein</b>	- Left 4th to 8th: end in accessory hemiazygos vein.
	- 9th to 11 <sup>th</sup> and subcostal vein: end in hemiazygos vein



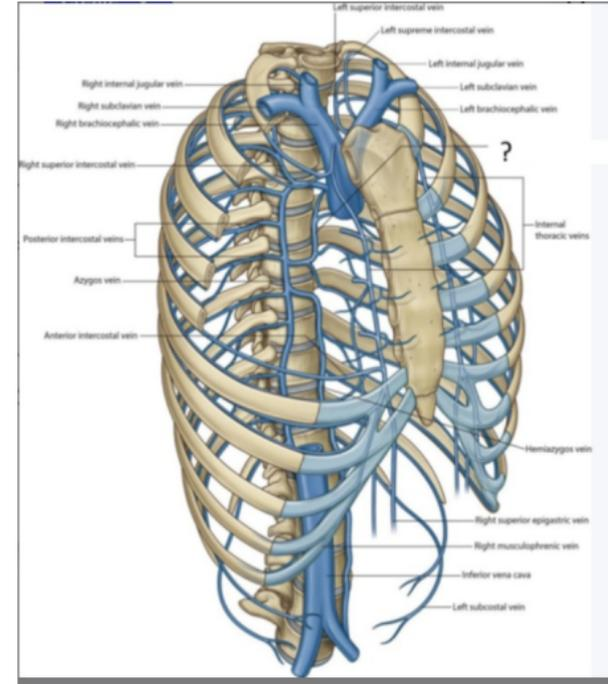

Wondershare  
EdrawMind